

Color Fundus Photography Analysis: Co-evolution of Data, Preprocessing, and Modeling toward Multimodal AI

Yu Li^{a,1}, Wengan He^{a,b,*,1}, Wenhui Xu^{b,1}, Lihong Jiang^{b,1}, Fan Xiao^a, Zhuohang Huang^a, Yuanzhu Liang^a, Jiayi Liu^a, Yuxi Chen^a and Yongsheng Luo^{a,*}

^aZhuhai College of Science and Technology, Zhuhai, Guangdong, China

^bZhuhai UNO technology Co., Ltd., Zhuhai, Guangdong, China

ARTICLE INFO

Keywords:

Color fundus photography; Dataset; Preprocessing; Convolutional neural networks; Unimodal global modeling; Multimodal systems

ABSTRACT

Color Fundus Photography (CFP) serves as a primary, non-invasive diagnostic modality for high-throughput population screening of ophthalmic and systemic diseases. While existing comprehensive surveys offer valuable perspectives on task-specific algorithms, they remain limited in their analytical integration, often presenting enumerative summaries of datasets and auxiliary preprocessing rather than a systematic synthesis linking these engineering lifecycles to emerging algorithmic paradigms. This review addresses this critical gap by providing an integrated overview of CFP artificial intelligence through the continuous, tri-axial interplay of dataset evolution, preprocessing paradigms, and modeling frameworks. Our analysis reveals that the dataset landscape has expanded from early single-center cohorts with sparse, task-specific categorical labels to massive, multi-center registries characterized by cross-modal pairings and uncured, heterogeneous longitudinal profiles. Concurrently, CFP preprocessing has transitioned from traditional auxiliary adjustments to neural network-driven data-engineering pipelines, hardware-aware token pruning, and advanced self-supervised tabular imputation for incomplete electronic health records (EHRs). Meanwhile, algorithmic backbones have evolved from inductive-biased local convolutional neural networks (CNNs) to unconstrained global reasoning foundation systems, linearized state space models (SSMs), and cross-modally aligned expert architectures. At the multimodal frontier, cutting-edge systems align intra-image ocular phenotypes with heterogeneous EHRs and longitudinal patient histories, effectively dismantling the systemic visual isolation inherent to unimodal computer vision. Ultimately, this review establishes that the upper bound of clinical diagnostic reliability is determined by collaborative optimization across data lifecycles, rigorous structural preprocessing, and multimodal context synthesis, offering a strategic roadmap to overcome unresolved challenges in cross-domain generalization and resource-constrained edge deployment.

1. Introduction

Fundus diseases are among the leading causes of blindness worldwide [1]. Epidemiological studies indicate that diseases such as diabetic retinopathy (DR), glaucoma, and age-related macular degeneration (AMD) continue to rise globally, driven by population aging and the increasing prevalence of diabetes, severely threatening visual health and quality of life [2–4]. The fundus not only serves as a key non-invasive window for observing blood vessels and nerves, but changes in its morphology and function are also closely associated with a range of systemic diseases, including hypertension, diabetes, and chronic kidney disease [1, 5, 6], thereby extending the value of fundus imaging data beyond the field of ophthalmology.

Among various fundus imaging techniques, Color Fundus Photography (CFP) is widely used for basic screening and auxiliary diagnosis due to its simplicity, non-invasiveness, and ability to quickly capture a large field of view (up to 150°–200°) [7, 8]. It has become widely adopted in screening-oriented settings in non-invasive imaging diagnosis systems [5, 6]. Compared to Optical Coherence Tomography (OCT) or Fundus Fluorescein Angiography (FFA), CFP is more cost-effective and easier to perform, making it particularly suitable for population screening in areas with limited medical resources [8]. Furthermore, the feasibility of non-mydriatic CFP using smartphones for DR screening has been validated, further strengthening the advantages of this technology in portable and large-scale screening [9].

*Corresponding author.

Email address: wenganhe@icloud.com (W. He)

¹These authors contributed equally to this work.

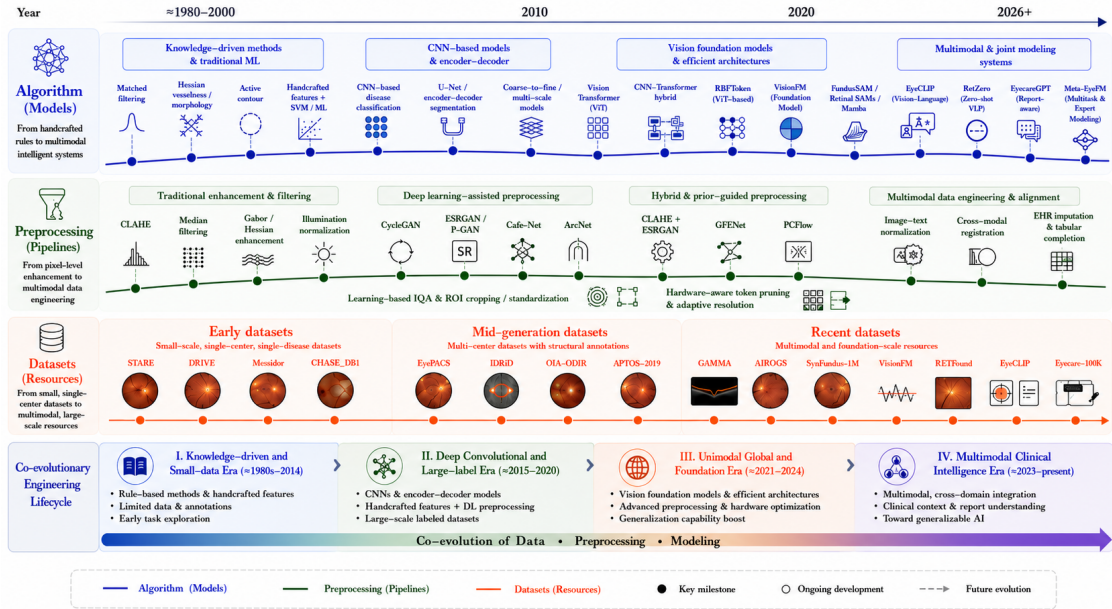

Figure 1: Evolution of Fundus Datasets, Preprocessing, and Algorithm.

However, practical challenges in CFP analysis—including low contrast, uneven illumination, color distortion, tissue occlusion, and specular reflection artifacts—often compromise the stability of automated analytical pipelines and the robustness of diagnostic models [10–12]. To surmount these obstacles, researchers have devoted substantial efforts to advancing intelligent CFP analysis by focusing on three core axes: data construction, preprocessing methodologies, and algorithm design. Driven by advances in medical imaging acquisition technology, image processing techniques, and artificial intelligence, substantial progress has been achieved across all three axes. From the perspective of dataset construction, the field has evolved from early small-scale resources primarily characterized by single-disease labels or single-structure annotations (e.g., STARE [13, 14], Messidor [15]) toward datasets featuring the coexistence of multiple annotation types, including image-level, pixel-level, and structure-level annotations (e.g., IDRiD [16], LMOD [17]). Subsequently, metadata and longitudinal follow-up information have been incorporated to capture disease progression and inter-individual variability (e.g., SMDG-19 [18]). Building upon these advances, several recent datasets have further integrated multimodal information, forming large-scale, multi-center, and multimodal data resources (e.g., Eyecare-100K [19], SynFundus-1M [20]), thereby providing more diverse training signals and improving cross-scenario generalization performance. In terms of preprocessing, methodologies have progressed from traditional filtering and enhancement methods (such as CLAHE [21], median filtering (MF) [12, 22]) to data-driven learning-based approaches (such as CycleGAN [23, 24]), and has further formed hybrid frameworks that combine the advantages of both [25–27], partially mitigating image-quality variations and improving input consistency for downstream models. At the algorithmic level, analytical paradigms have gradually evolved from traditional machine learning [28, 29] to deep models represented by convolutional neural networks (CNNs) [30, 31] and Vision Transformer (ViT) [32], and have further expanded to foundational segmentation models (such as Segment Anything Model (SAM) [33]), multimodal large models including large image-based multimodal models (LMMs) [34] and vision-language models (VLMs) [19, 20, 35]. These advancements have improved reported performance on several benchmark tasks such as disease classification, detection and segmentation, while also making notable progress in interpretability, interactivity, and clinical adaptability. The evolution of CFP data, preprocessing methods, and algorithm models along these three axes is illustrated in Figure 1.

With respect to the aforementioned topics, existing review studies have evolved from task-specific summaries of conventional CFP analysis methods to broader surveys of deep learning-based and multimodal CFP analysis. Early work by Fraz et al. [36] focused primarily on retinal blood vessel segmentation, systematically reviewing traditional vessel extraction methodologies in two-dimensional CFPs, including filtering-based, model-based, tracking-based, and

early machine learning approaches. Although this survey provided an important methodological foundation for CFP analysis, its scope was largely restricted to vessel segmentation and predated the rapid development of modern CNNs, Vision Transformers, and foundation models. Subsequently, Litjens et al. [37] reviewed the rise of deep learning in medical image analysis more broadly, covering classification, detection, segmentation, registration, and other tasks across different medical imaging modalities. However, because this review was not specifically centered on CFP, it did not provide a detailed synthesis of fundus-specific datasets, preprocessing pipelines, disease-oriented tasks, or ophthalmic clinical scenarios. Li et al. [38] further narrowed the focus to CFP analysis and summarized deep learning applications in lesion segmentation, biomarker segmentation, disease diagnosis, and image synthesis, while also organizing a set of publicly available datasets. This work represented a major shift from traditional feature engineering toward data-driven CFP analysis; nevertheless, its discussion was still mainly organized around established deep learning tasks and CNN-dominated paradigms, with limited coverage of more recent developments such as diffusion models, lightweight deployment strategies, prompt-free and prompt-based foundation models, and large vision-language models. More recently, Sheng et al. [39] extended the discussion to multimodal retinal image analysis by categorizing datasets according to imaging modalities and reviewing supported tasks, methods, and evaluation metrics. This survey reflects the increasing importance of multimodal data and benchmarking in retinal AI research. However, its emphasis is mainly on multimodal-in-image retina datasets and task-method organization, rather than on the historical evolution of fundus datasets, the role of preprocessing strategies, or the interaction between data characteristics and algorithmic generalization. In parallel, Dharmaseelan et al. [40] investigated retinal image registration methods from a highly task-specific perspective, comparing several deep learning-based registration pipelines under consistent experimental settings. While such work is valuable for understanding registration performance, its scope is necessarily narrow and does not address broader CFP analysis tasks such as classification, detection, segmentation, synthesis, and foundation-model-based analysis.

Taken together, these reviews show a clear progression from traditional retinal structure analysis to deep learning, fundus-specific applications, multimodal retina analysis, and task-specific registration studies. Despite these contributions, existing reviews remain limited in their analytical integration. At the dataset level, most studies mainly provide enumerative summaries of public CFP datasets, with insufficient synthesis of their evolution in task coverage, annotation granularity, data scale, and modality composition. In particular, recent datasets have expanded from conventional CFP datasets for vessel segmentation, lesion detection, and disease grading to large-scale pretraining datasets, multimodal ophthalmic datasets, and image-text datasets; however, this transition has not been systematically organized in previous reviews. In terms of preprocessing, existing surveys usually mention quality control, normalization, enhancement, cropping, and registration only as auxiliary procedures, with limited discussion of learning-based or neural network-driven preprocessing methods. At the algorithmic level, prior reviews still mainly emphasize CNN-based methods or early Vision Transformer variants, whereas recent paradigms such as self-supervised learning, contrastive learning, diffusion models, foundation models, and vision-language or large medical multimodal models have not been sufficiently synthesized. Therefore, a unified review linking dataset evolution, preprocessing strategies, and algorithmic development remains lacking. Our review addresses this gap by providing an integrated synthesis of CFP analysis with particular attention to datasets, preprocessing, and emerging algorithmic paradigms.

To address the aforementioned research gaps, this review provides a systematic overview of advances in deep learning for CFP analysis from three complementary perspectives: datasets, preprocessing, and algorithms. It examines the intrinsic relationships among these components and analyzes their combined impact on model generalization and clinical applicability. Specifically, this review establishes a structured review framework spanning data, preprocessing, and algorithmic dimensions, tracing the developmental trajectories of relevant methods and highlighting representative works. In addition, by synthesizing existing studies, it summarizes and distills several unresolved common challenges in the field, including multi-center variability and annotation quality constraints at the data level; the relatively high computational cost of certain preprocessing methods, along with risks of artifact introduction and over-enhancement at the preprocessing level; and persistent limitations at the algorithmic level related to cross-domain generalization, uncertainty modeling, multimodal fusion, and engineering-oriented deployment. These analyses aim to provide reference directions for future research and practical translation into real-world clinical settings.

The remainder of this review is organized as follows. Section 2 presents a stage-wise review of CFP datasets, systematically examining the characteristics and limitations of early, intermediate, and contemporary datasets, and outlining an evolutionary framework for dataset development. Section 3 provides a comprehensive review of preprocessing techniques for CFP, categorizing them into traditional preprocessing methods, deep learning-assisted

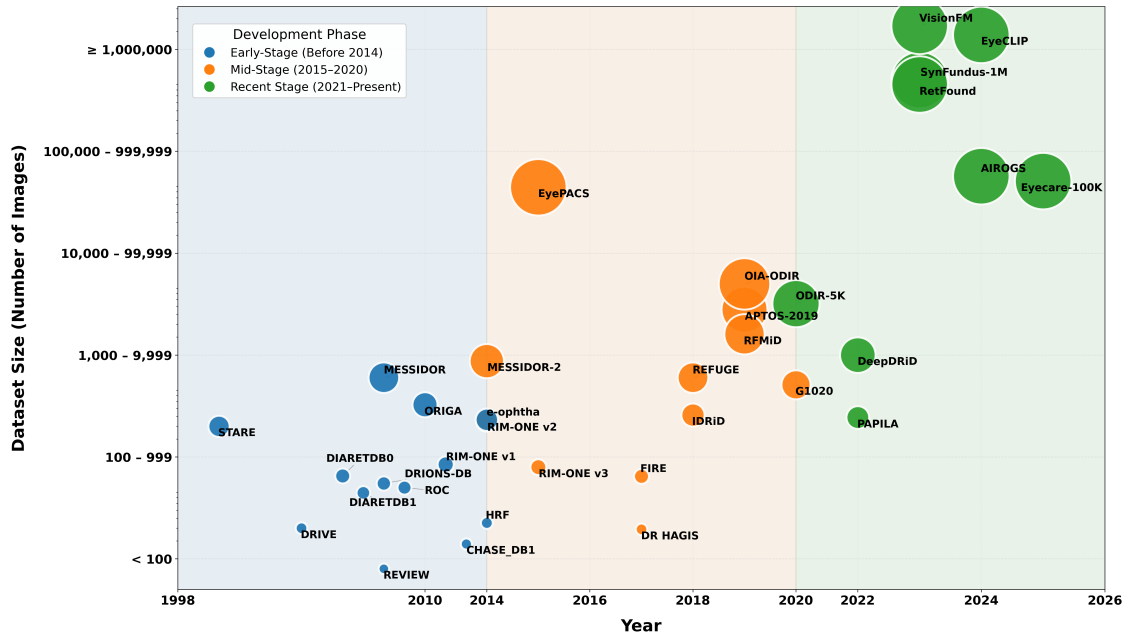

Figure 2: Evolution of Fundus Datasets.

preprocessing approaches, and hybrid preprocessing strategies that integrate traditional and deep learning techniques; the characteristics and limitations of each category are analyzed, and their impacts on classification, detection, and segmentation tasks are evaluated. Section 4 reviews the evolution of algorithmic models, ranging from early machine learning methods to the application of CNNs, Transformers, and multimodal learning models, and discusses their influence on CFP analysis as well as future development trends. Finally, Section 5 summarizes the review and outlines directions for future research.

2. Datasets

As a core non-invasive imaging modality in ophthalmic diagnosis, the development of intelligent analysis techniques for CFP is highly dependent on the availability of high-quality, large-scale datasets with multi-task annotations. To visually characterize the evolutionary trajectory of public datasets, figure 2 presents a visual summary of representative datasets released between 1998 and 2025, with time on the horizontal axis and dataset scale on the vertical axis. This visualization highlights the expansion of datasets from hundreds to hundreds of thousands of images and the accompanying shift in task formulation from single-structure segmentation to disease grading, multi-task learning, and multimodal integration.

Within this overarching framework, we further summarize the detailed attributes of publicly available datasets in Table 1 (the complete dataset list is shown in Appendix 1), including sample size, task type, annotation content, and label format, thereby providing a detailed reference basis for the subsequent stage-wise analysis.

Table 1
Summary of the Dataset (Representative subset).

No.	Dataset	Size	Task	Annotation	Label	Year	Ref
1	STARE	400	Vessel segmentation, multi-disease classification	Vessel contour; DR, glaucoma, and other diseases (13 classes)	Image-level, Pixel-level	2000	[13, 14]
2	DRIVE	40	Vessel segmentation	Vessel contour	Pixel-level	2004	[28]
3	Messidor	1.2K	DR grading, DME risk assessment	DR grade; DME risk	Image-level	2008	[15]
4	DIARETDB0	130	DR classification, lesion detection	MA, HE, EX, SE references; DR label	Image-level	2006	[41, 42]
5	DIARETDB1	89	DR classification, lesion detection	MA, HE, EX, SE references; DR label	Polygon-level, Image-level	2007	[42, 43]
6	CHASE_DB1	28	Vessel segmentation	Vessel contour	Pixel-level	2012	[44]
7	HRF (High-Resolution Fundus)	45	Vessel segmentation, OD localization	Vessel contours; OD location and diameter	Pixel-level, Bounding box-level (circular)	2013	[45]
8	Diabetic Retinopathy Detection (EyePACS/Kaggle)	88,696	DR grading	Five-level DR grades	Image-level	2015	[46]
9	FIRE (Fundus Image Registration Dataset)	129	Image registration	Corresponding control point pairs	Point-level	2017	[47]
10	DR HAGIS	39	Vessel segmentation	Vessel contours	Pixel-level	2017	[48]
11	IDRiD (Indian Diabetic Retinopathy Image Dataset)	516	Lesion segmentation, OD segmentation, fovea detection, DR grading; DME grading	MA, HE, EX, SE contours, OD contour, disc center, fovea localization, DR and DME grades	Image-level, Pixel-level, Point-level	2018	[16]
12	APTOS-2019 Blindness Detection	5,590	DR grading	Five-level DR grades	Image-level	2019	[49]
13	OIA-ODIR	10,000	Multi-disease classification	Normal, DR, glaucoma, cataract, AMD, HR, myopia, and other diseases	Image-level	2019	[50]
14	AIROGS (Artificial Intelligence for Robust Glaucoma Screening)	113,893	Glaucoma grading	Referable glaucoma, non-referable glaucoma, ungradable	Image-level	2024	[51]
15	GAMMA (Glaucoma Grading from Multi-Modality Images + OCT) Challenge)	300 pairs (fundus Images + OCT)	Glaucoma grading; OD and OC segmentation; fovea localization	Normal, early glaucoma, progressive glaucoma; fovea coordinates; OD and OC contours	Image-level, Pixel-level, Point-level	2022	[52]
16	OCTA-Fundus-DR	222 (111 OCTA and 111 fundus)	DR grading	No DR, mild DR, moderate DR	Image-level	2023	[53]
17	SynFundus-1M	1,000,000	Foundation model pretraining; multi-disease diagnosis	Natural language diagnostic descriptions	Image-text pair; Image-level	2023	[20]
18	Eyecare-100K	102,000 image-text pairs	Visual question answering; report generation; diagnosis and grading; lesion localization	Classification/grading labels; QA pairs	Image-text pair	2025	[19]
19	EyeCLIP Pretraining Data	2,777,593 images ; 11,180 reports	Vision-language pretraining	Mostly unlabeled images; angiography reports with structured keywords	Image-text pair	2024	[35]
20	RETFound Pretraining Data	Fundus: 904,170; OCT: 736,442	Retinal foundation model pretraining	Unlabeled	None	2023	[54]
21	VisionFM Pretraining Data	3,396,918	General ophthalmic foundation model pretraining	Unlabeled	None	2023	[55]

Abbreviations: DME, diabetic macular edema; HR, hypertensive retinopathy; MA, microaneurysms; HE, hemorrhages; EX, exudates; SE, soft exudates; OD, optic disc; OC, optic cup.

A synthesis of the datasets summarized in Table 1 reveals pronounced differences across different time periods along three key dimensions: sample scale, task objectives, and annotation strategies. Early datasets were generally limited in size and focused on pixel-level annotations of basic anatomical structures, such as retinal vessels. Since 2015, driven by the substantially increased demand for large-scale training data in deep learning methods, fundus image datasets have rapidly expanded to the order of tens of thousands of images. During this period, task emphasis gradually shifted toward image-level annotations centered on disease screening and grading, while multi-disease recognition and finer-grained lesion- and structure-level annotations began to be introduced. In more recent years, these trends have further accelerated, with datasets increasingly emphasizing broader multi-disease coverage, multi-source information integration, and applications in more complex clinical scenarios, forming the basis for the stage-wise analysis presented in the following sections.

2.1. Development of Datasets

Based on the stage-wise characteristics of dataset development, fundus image datasets are categorized into three periods: the early stage (before 2014), the intermediate stage (2015 to 2020), and the recent stage (2021 to the present).

2.1.1. Early Stage

Fundus image datasets released prior to 2014 are characterized by small sample sizes, single-structure annotations, and a primary focus on single diseases. These early repositories served as foundational validation resources for traditional image processing and early machine learning algorithms, with research tasks heavily concentrated on retinal vessel segmentation, optic disc localization, and preliminary screening for diabetic retinopathy (DR). Figure 3 presents representative examples from the DRIVE dataset, providing an intuitive illustration of the original fundus image appearance and the corresponding manually annotated vessel masks characteristic of this stage. Most data repositories from this foundational stage were derived from isolated screening programs or single hospital-based settings, resulting in constrained population coverage and centralized demographic distributions. In terms of disease scope, the data landscape primarily gravitated toward DR—exemplified by cohorts such as Messidor [15], DIARETDB0 [41, 42], and DIARETDB1 [42, 43]—while a distinct subset emphasized vascular structure modeling and geometric analysis, including STARE [13, 14], DRIVE [28], CHASE_DB1 [44], and HRF [45].

Regarding annotations, early datasets predominantly relied on manual labeling by a small group of ophthalmic experts, ensuring basic reliability through double reading or multi-expert consensus strategies. However, annotation formats varied widely across different repositories—encompassing bitmap masks, circular bounding boxes, and point-based coordinate labels—which introduced severe engineering friction for cross-dataset transfer learning and joint multi-cohort training. Furthermore, systematic alignment with contemporary unified clinical standards, such as the International Clinical Diabetic Retinopathy (ICDR) scale or the Early Treatment Diabetic Retinopathy Study (ETDRS) guidelines, was largely absent, and structured patient-level clinical metadata (e.g., BMI, blood glucose levels, and blood pressure longitudinal tracks) were rarely integrated. Data cleaning procedures were also seldom explicitly documented, typically relying implicitly on basic image quality thresholds inherent to clinical acquisition devices, with only a minimal fraction enforcing rigorous quality filtering or field-of-view standardization. To preserve the analytical fluidity of this section while providing exhaustive structural parameters—including specific sample sizes, resolution ranges, and modality configurations—a comprehensive matrix detailing the individual profiles of these foundational datasets is synthesized in Appendix 2. Synthesizing this multi-era paradigm shift, while these early data repositories played a crucial pioneering role in structural modeling and early task exploration, they exhibited severe inherent limitations in sample scale, disease and structural coverage, annotation consistency, clinical information availability, and data standardization.

2.1.2. Intermediate Stage

As the architectural advantages of convolutional neural networks (CNNs) in medical image analysis became increasingly evident, early datasets designed primarily for localized, small-scale algorithmic validation grew fundamentally inadequate to satisfy the high-capacity training requirements and hunger for statistical consistency inherent to deep architectures. Consequently, the period between 2015 and 2020 witnessed a major paradigm shift, marked by the development of intermediate-stage fundus image repositories characterized by accelerated sample volumes, diversified task topologies, and expanded disease coverage. Compared with the preceding era, dataset capacities underwent an order-of-magnitude expansion, transitioning from hundreds of rudimentary images to massive repositories containing

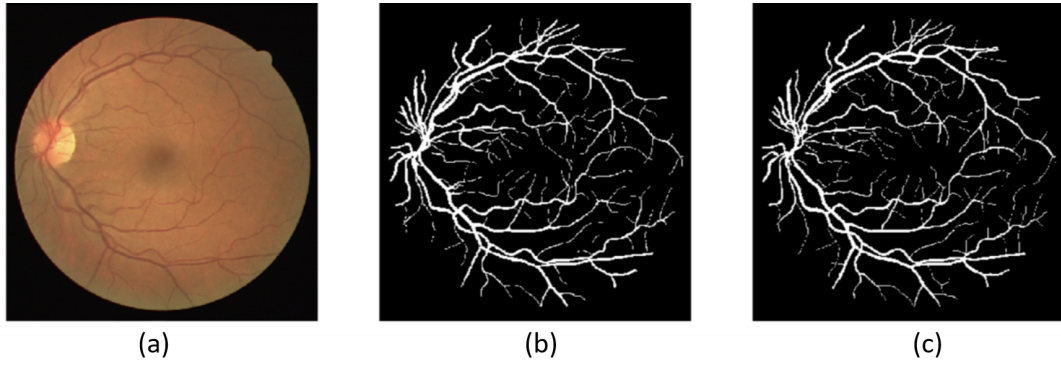

Figure 3: Example images from the DRIVE dataset [28]. (a) Original RGB fundus image; (b) Manual vessel annotation by Expert 1; (c) Manual vessel annotation by Expert 2.

tens of thousands of samples, though localized small- and medium-scale cohorts continued to coexist for specialized downstream verification.

In terms of task taxonomies, these intermediate-stage datasets primarily prioritized image-level classification and staging to provide robust data foundations for screening and diagnostic deep networks. Concurrently, more granular annotation schemes tailored for object detection, localized bounding, and pixel-level parsing were progressively integrated into mainstream registries. For instance, the IDRiD dataset [16] advanced beyond standard diagnostic classification by offering both pixel-level lesion segmentation masks and spatial coordinates for target detection of vital anatomical landmarks, such as the macular center, as illustrated in Fig.4. Meanwhile, highly specialized, task-specific cohorts were strategically retained to benchmark niche mathematical challenges, including DR HAGIS [48] for automated vascular tortuosity analysis and FIRE [47] for multimodal retinal image registration. Regarding clinical coverage, while diabetic retinopathy (DR) remained the predominant diagnostic pivot—with pivotal cohorts like APTOS-2019 [49] and EyePACS [46] providing extensive, multi-class severity grading (see Fig.5)—the data scope began transitioning from single-disease isolation toward multi-disease diagnostic formulations. This multi-label evolution is exemplified by the OIA-ODIR dataset [50], which comprehensively encapsulates diverse ocular pathologies across a single cohort, including pathological myopia, glaucoma, cataracts, and comorbid diabetic conditions (see Fig.6).

For a highly structured architectural breakdown of this transitional era, including granular cross-tabulations of sensor modalities, sample scales, and multi-task annotation properties, readers are referred to the exhaustive taxonomy matrix synthesized in Appendix 3. Overall, while this intermediate epoch marked a critical evolutionary leap from unconstrained methodological exploration to large-scale data support for deep learning, severe limitations persisted regarding inter-observer annotation consistency, the availability of holistic clinical metadata, and cross-dataset evaluation standardization. These systemic constraints introduced latent domain shifts and generalization bottlenecks, explicitly laying the groundwork for the subsequent era of generalized, strictly standardized, and cross-modally aligned registries.

2.1.3. Recent Stage

Since 2021, the construction of retinal fundus image datasets has undergone a radical paradigm shift, transitioning from isolated image repositories into highly complex, multidimensional, and interconnected data organization ecosystems. Driven by the training demands of foundational AI models, real-world clinical datasets from this contemporary epoch exhibit unprecedented expansion in terms of sample scale, demographic representation, and cross-center heterogeneity. Strikingly, population screening cohorts such as AIROGS [51] have scaled beyond the critical threshold of one hundred thousand samples for the first time, consolidating data across more than 500 global screening centers to mitigate geographical bias and enhance cross-domain resilience. Concurrently, the programmatic configuration of disease taxonomies has evolved from single-condition isolation toward dense multi-disease diagnostic matrices. This multi-label maturation is epitomized by the EyeCLIP dataset [35], which encompasses 17 distinct ophthalmic and systemic conditions within a unified framework, effectively facilitating the learning of shared pathological representations.

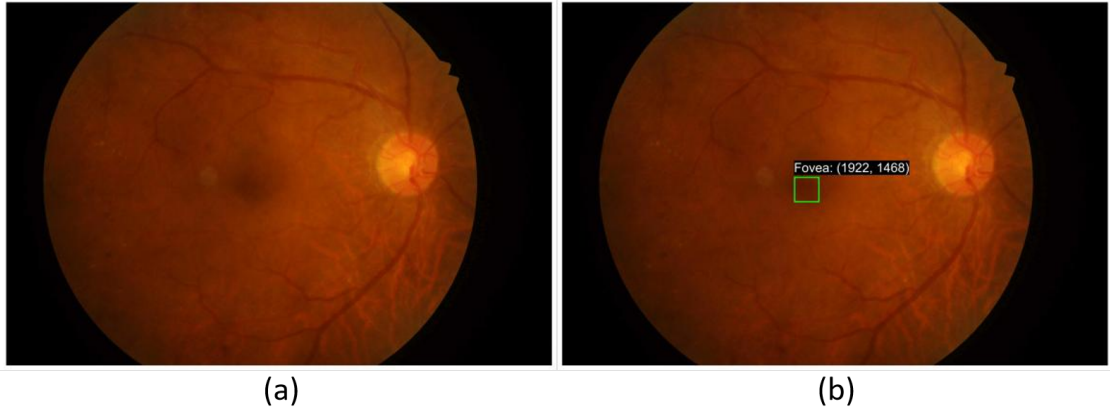

Figure 4: Example of foveal center detection in the IDRiD dataset [16]. (a) Original; (b) Annotated.



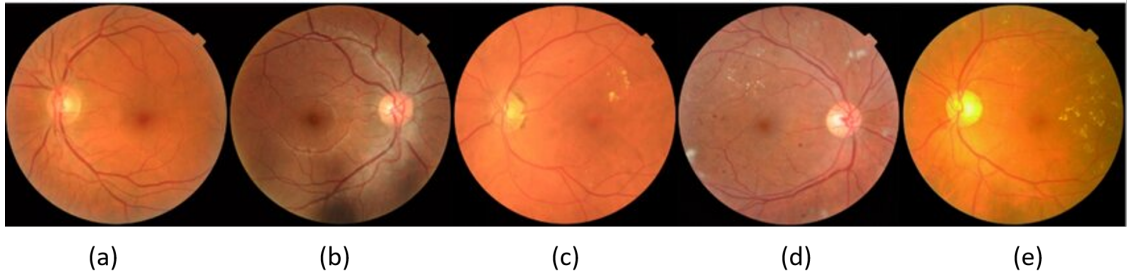

Figure 5: Examples from the EyePACS dataset [46]. (a) No DR; (b) Mild; (c) Moderate; (d) Severe; (e) PDR (Proliferative DR).

To dismantle the systemic information bottlenecks and visual isolation inherent to single-modality clinical reasoning, the contemporary frontier has witnessed an explosion of multimodal and cross-modally aligned registries. These advanced data ecosystems are split into two primary integration trajectories: first, the co-indexed synthesis of 2D retinal surface topographies with 3D structural tomographies, such as optical coherence tomography (OCT), optical coherence tomography angiography (OCTA), and fundus fluorescein angiography (FFA), as represented by the OCTA-Fundus-DR [53] and GAMMA [52] cohorts; second, the strategic pairing of high-resolution images with unstructured textual data—including clinical narratives, expert diagnostic reports, and longitudinal electronic health records (EHRs)—as exemplified by Eyecare-100K [19], RETFound [54], and VisionFM [55]. This structural shift promotes the evolution of ophthalmic data foundations toward multi-task generative paradigms (see Fig.7 and Fig.8). Furthermore, generative synthetic and pretraining-oriented data generators, such as SynFundus-1M [20], have emerged to alleviate the acute scarcity of rare pathological tokens, providing entirely new synthesized data channels for self-supervised pretraining.

Correspondingly, at the data curation level, recent registries have instituted highly formalized, automated processing pipelines encompassing image quality artifact screening, advanced deduplication, and multi-tier cryptographic anonymization. However, the introduction of non-image textual data has introduced severe methodological vulnerabilities. While multimodal frameworks have begun integrating natural language processing (NLP) filters for textual denoising and structural normalization, these pipelines remain predominantly ad-hoc and heuristic. Regarding annotations and systemic quality control, while these datasets enforce multi-expert consensus and rigorous arbitration mechanisms to sustain basic visual label reliability, extending such quantitative quality control to non-image modalities remains an unresolved bottleneck. Constrained by the immense semantic complexity of medical text and prohibitive annotation overheads, current frameworks rely heavily on sampling-based manual reviews or downstream outcome-level validation, lacking the systematized, quantitative inter-observer consistency metrics that standardize contemporary image annotations. Moreover, according to publicly available documentation, a substantial majority of

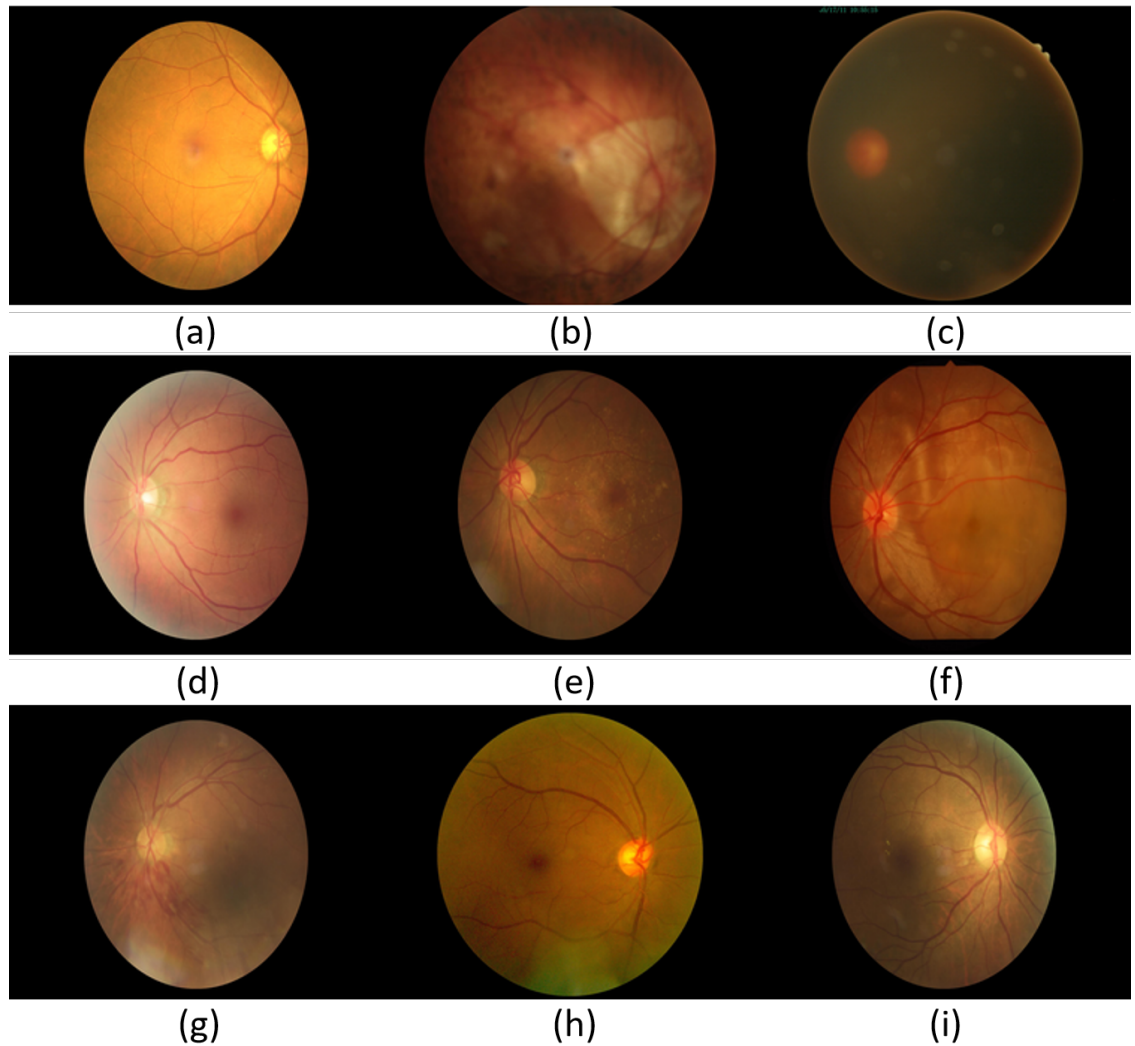

Figure 6: Examples of fundus image classification in the OIA-ODIR dataset [50]. (a) Normal; (b) Pathological Myopia; (c) Cataract; (d) DR; (e) AMD; (f) Central Retinal Artery Occlusion; (g) Branch Retinal Artery Occlusion; (h) Glaucoma; (i) HR.

recent cohorts only state in principle that their annotations adhere to widely accepted clinical conventions, whereas only a select few explicitly delineate their standard criteria, such as the strict adherence of OCTA-Fundus-DR to the Early Treatment Diabetic Retinopathy Study (ETDRS) guidelines.

To bridge the conceptual synthesis of this cutting-edge landscape with its exhaustive engineering parameters, a comprehensive multidimensional metadata matrix encapsulating sample scale, modal combinations, and clinical standard designations across these recent registries is cataloged in Appendix 4. Taken together, the continuous, tri-axial evolution of dataset landscapes from pre-2014 small-scale structural validation, through the 2015-2020 deep learning data support, and culminating in the post-2021 multimodal foundation ecosystems, underscores a fundamental truth in ophthalmic artificial intelligence: the performance upper bound of downstream diagnostic systems is intrinsically governed by the scale, structural diversity, and clinical standardization of the underlying data foundation. This evolutionary trajectory establishes that resolving cross-modal uncertainty propagation and enforcing hardware-aware data-engineering pipelines represent the critical prerequisites for the next generation of generalizable, deployable expert architectures.

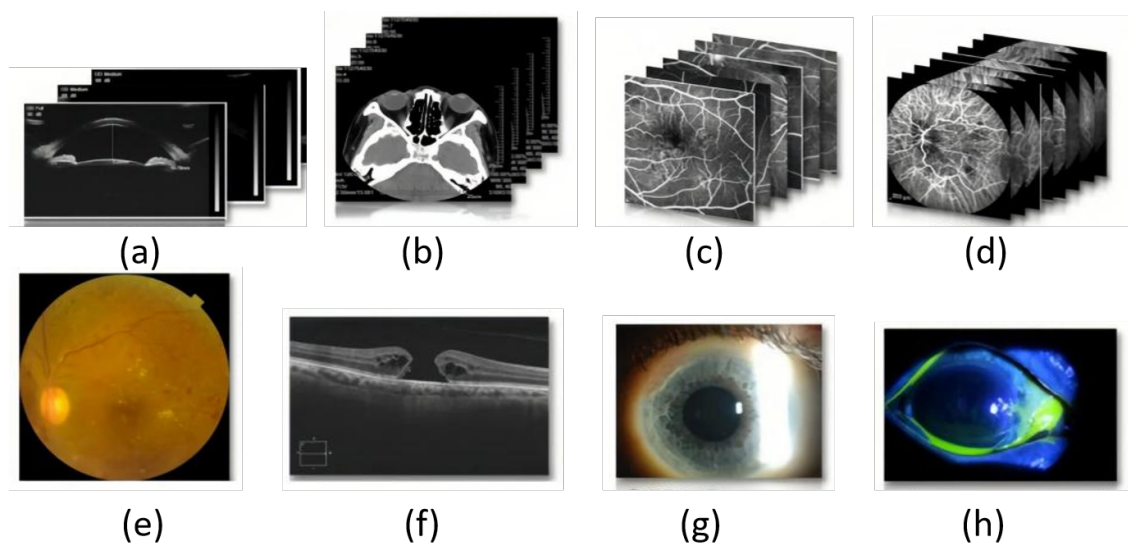

Figure 7: Examples of multimodal data in the Eyecare-100K dataset [19]. (a) UBM; (b) CT; (c) FFA; (d) ICGA; (e) Fundus; (f) OCT; (g) Slit-Lamp; (h) Fluorescein staining.



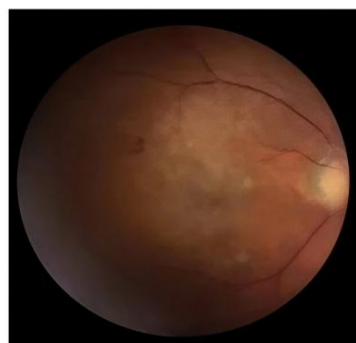

The primary macular pathology is an epiretinal membrane (ERM), visible as a cellophane-like sheen or wrinkling over the macular area.

Figure 8: Examples of image-text pairs in the Eyecare-100K dataset [19].

2.2. Limitations and Future Directions

An analysis of these three stages indicates that retinal fundus image datasets have undergone substantial technological advancement and task expansion. From early-stage resources characterized by single diseases, single tasks, and limited scale, they have evolved into contemporary datasets featuring multi-disease coverage, multi-task design, and large-scale data volumes, with increasing integration of multimodal information. This evolution has laid a solid foundation for the training and validation of deep learning models in retinal image analysis.

Despite recent advances in dataset scale and annotation quality, current retinal fundus datasets still face notable limitations in supporting real-world clinical applications, particularly with respect to annotation consistency, semantic and modality coverage, data distribution, and image quality.

2.2.1. Limitations

Annotation Consistency and Label Reliability

Annotation consistency and label reliability constitute major challenges for current public fundus image datasets [56, 57]. Discrepancies in annotation specifications across different datasets, together with subjective differences among experts in the recognition of pathological features and in the application of decision thresholds, may lead to systematic inconsistencies in annotation outcomes. For example, in the Retinopathy Online Challenge(ROC) dataset, different experts exhibit varying sensitivity levels in detecting MA [58]; similarly, substantial inter-grader variability

has been reported in the delineation of the cup-disc boundary, which in turn leads to increased variability in cup-to-disc ratio (CDR) measurements [59]. In addition, some datasets provide insufficient transparency regarding annotation workflows, lacking systematic cross-validation and arbitration procedures. These deficiencies compromise annotation consistency and label reliability, introducing uncertainty into model training and evaluation[56].

With the emergence of multimodal ophthalmic datasets, label reliability has encountered new challenges. For instance, textual labels derived from large language models without rigorous human oversight are susceptible to hallucination-induced errors [19, 35]. Moreover, the lack of structured alignment and a unified labeling framework across different modalities further constrains the applicability of such datasets in multimodal tasks [54, 55].

Semantic Information and Modality Coverage

When extending toward complex clinical tasks, publicly accessible datasets remain insufficient in terms of semantic richness and modality coverage[60]. Most currently available public datasets provide only images and basic labels, while lacking comprehensive patient-level systemic health indicators—such as body mass index (BMI), blood pressure, and blood glucose—as well as longitudinal follow-up information[61]. This limitation hampers the development of association modeling that bridges retinal findings with systemic health conditions. Among publicly accessible datasets, TREND is one of the few that incorporates partial clinical parameters, though its sample size remains limited [62]. Furthermore, while certain multimodal datasets provide OCT or FFA images, the number of jointly annotated multimodal datasets is limited, which constrains research on cross-modal relationships.[63].

Data Distribution and Imaging Biases

Fundus image datasets commonly exhibit multiple sources of bias, including imbalanced disease class distributions, heterogeneous geographic origins, and variations in imaging devices, all of which substantially impair the generalization capability of learning-based models. In most datasets, healthy cases or common conditions (e.g., early-stage DR) dominate the sample composition, whereas severe pathologies and rare diseases are markedly underrepresented [35], which results in a pronounced degradation of recognition performance for these classes. In parallel, anatomical variations across populations from different regions, which manifest as differences in optic disc size and retinal vascular morphology, introduce additional domain shifts [64, 65]. Discrepancies among imaging devices from different manufacturers, including variations in spatial resolution, spectral response, and noise characteristics, further alter lesion appearance and visual contrast, which can enhance model generalization across diverse devices but also increase complexity in specific device-specific application scenarios[66].

2.2.2. Future Directions

To address the aforementioned challenges, the construction of fundus photograph datasets requires systematic upgrades across annotation frameworks, modality coverage, and data distribution..

In terms of annotation, a unified annotation standard should be established to clearly define disease grading, structural boundaries, and lesion definitions. Consistency in annotation can be strengthened through expert consensus and AI-assisted verification, providing reliable supervisory signals for downstream learning models.

Regarding information structure and modality coverage, structured collection of clinical metadata can be leveraged to build associative databases linking fundus findings with systemic health, while promoting spatial registration and semantic alignment between fundus images and heterogeneous data sources such as OCT and clinical reports, thereby improving the consistency between imaging data and corresponding textual descriptions and providing high-quality supervisory signals for multimodal pretraining models.

At the level of sample distribution and data sources, a combination of clinically targeted data acquisition and algorithmic strategies, such as difficult case sampling and synthetic data augmentation, should be adopted to mitigate class imbalance and improve model performance on rare lesions and clinically high risk targets. Meanwhile, establishing collaborative networks across multiple clinical centers and imaging devices can expand coverage across diverse populations and acquisition systems, thereby reducing generalization risks induced by geographic and device related biases.

3. Preprocessing Techniques for Color Fundus Images

Fundus color images are inevitably affected by imaging conditions and inter-subject variability, and therefore often suffer from quality degradations such as insufficient contrast, non-uniform illumination, noise contamination, and artifact occlusion. These issues substantially constrain the reliability of a wide range of downstream tasks, such as clinical diagnosis and lesion detection. From the perspective of technological evolution, preprocessing methods

3.1.1. Contrast and Brightness Adjustment Methods

Within traditional preprocessing methods, contrast and brightness adjustment plays a key role in optimizing the gray-level distribution and luminance uniformity of fundus images[72]. This category includes contrast enhancement methods such as histogram equalization (HE) and its variants (AHE, CLAHE)[73], luminance adjustment strategies like gamma correction or Retinex method[72], and fundamental operations including channel extraction (CE), normalization (Norm), and color correction[74].

Global HE is a classical technique for image contrast enhancement. Although it can improve overall contrast, it often leads to gray-level distortion and loss of fine details in color fundus images [73]. In 1987, Pizer et al. proposed adaptive histogram equalization (AHE), which enhances contrast by performing HE over local regions. However, in medical images, AHE tends to amplify noise in homogeneous areas [73]. In low-contrast or low-illumination regions, it may further reduce the visibility of fine vessels and even misclassify noise as small lesions [68]. Subsequently, contrast-limited adaptive histogram equalization (CLAHE) was introduced by incorporating a clipping threshold to suppress excessive local histogram amplification, thereby achieving a better balance between contrast enhancement and noise control. Further extensions of CLAHE include Rayleigh-distribution-based CLAHE(R-CLAHE) [75], and exposure-based sub-image histogram equalization (ESIHE, also referred to as EB-SIHE) [68]. These approaches introduce statistical distribution constraints, or exposure-aware mechanisms, enabling the enhancement strength to be dynamically adjusted according to local luminance levels. This design enhances details in dark regions while suppressing over-enhancement in bright regions, thereby improving overall luminance balance and structural readability.

In addition to contrast enhancement, luminance adjustment strategies constitute a crucial component of fundus image preprocessing. Common approaches include gamma correction, which performs nonlinear mapping of pixel intensities to enhance dark regions and improve overall brightness uniformity [72], and Retinex-based methods, which decompose images into illumination and reflectance components, suppress uneven lighting, and enhance structural details [72].

Subsequently, fundamental operations include channel extraction (CE), normalization (Norm), and color correction. Previous studies have shown that the green channel provides more stable contrast for vessels and exudates, and using only the green channel can improve vessel detection rates on certain datasets[12, 25], although such single-channel strategies may weaken multispectral complementary information and are unfavorable for hemorrhagic lesions that rely on features from the red channel [12]. Normalization reduces luminance variations caused by differences in imaging devices and exposure conditions by unifying pixel value scales, thereby improving model training stability [67]. Color and luminance correction methods compensate for imaging condition variability through brightness-contrast perturbation, adjustments in the HSV color space, or independent multi-channel correction, enhancing model adaptability to multi-source fundus data. Nevertheless, inappropriate parameter settings may introduce color distortion or attenuate discriminative features [76–78].

To further illustrate the visual differences among various contrast enhancement strategies when applied to the same fundus image, Figure 10 presents a comparative visualization of the processing results obtained using several representative methods.

3.1.2. Smoothing and Denoising Methods

In traditional fundus image preprocessing, smoothing and denoising methods primarily aim to suppress imaging noise and artifacts so as to improve the stability and robustness of subsequent vessel or lesion analysis. The core challenge lies in effectively reducing noise while preserving high-frequency details such as fine vessels and lesion boundaries. According to the processing domain, these methods can be broadly categorized into spatial-domain filtering and frequency-domain filtering approaches.

Spatial-domain filtering operates directly on pixel neighborhoods in the pixel domain and can be further divided into linear and nonlinear filtering methods. Linear filtering reduces spatial noise through linear transformations, with representative techniques including mean filtering, Gaussian filtering(GSF), and Wiener filtering(WF). Mean filtering achieves rapid smoothing by averaging local neighborhoods but tends to blur critical details such as vessel edges and optic disc boundaries [79]. Gaussian filtering introduces distance-based weighting, resulting in more stable smoothing performance; however, it may still attenuate fine anatomical structures [80]. Wiener filtering adaptively adjusts the degree of smoothing based on local statistical characteristics, offering a better trade-off between noise suppression and detail preservation [79, 81].

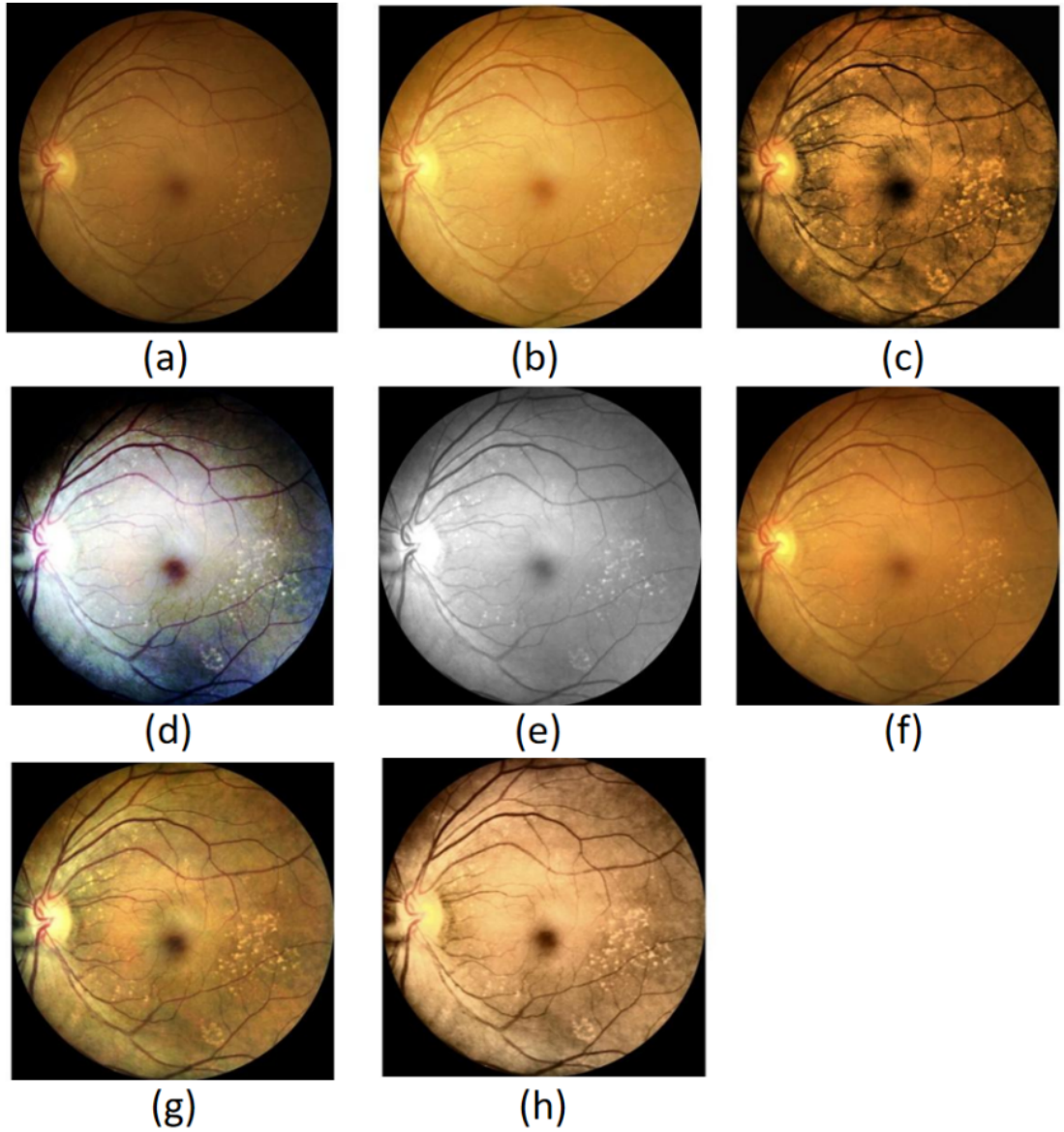

Figure 10: Comparison of methods for adjusting contrast and brightness effects. (a) Original image; (b) HE; (c) AHE; (d) ESIHE; (e) Green channel; (f) Normalization; (g) CLAHE; (h) R-CLAHE.

Among nonlinear filtering methods, median filtering [22] is effective in removing impulse (salt-and-pepper) noise while maintaining edge sharpness, but it falters when the probability of impulse noise occurrence becomes high[82]. Representative improved variants include weighted median filtering(WMF) [83], adaptive median filtering(AMF)[82], and anisotropic diffusion filtering(ADF) [84]. These methods enhance structural preservation by introducing weighting mechanisms, adaptive window sizes, or diffusion control strategies. However, these nonlinear filtering methods may still introduce detail blurring or structural attenuation under high noise conditions, and their performance often depends on appropriate parameter or window-size selection.

Frequency-domain filtering emphasizes frequency and directional characteristics to enhance oriented fine structures. For instance, the Gabor filter(GF) proposed by Daugman enhances local feature representation using multi-orientation and multi-frequency kernels [85]. Subsequent multi-directional Gabor fusion methods integrate responses from different orientations via directional score fusion, improving vessel continuity and traceability in crossing and

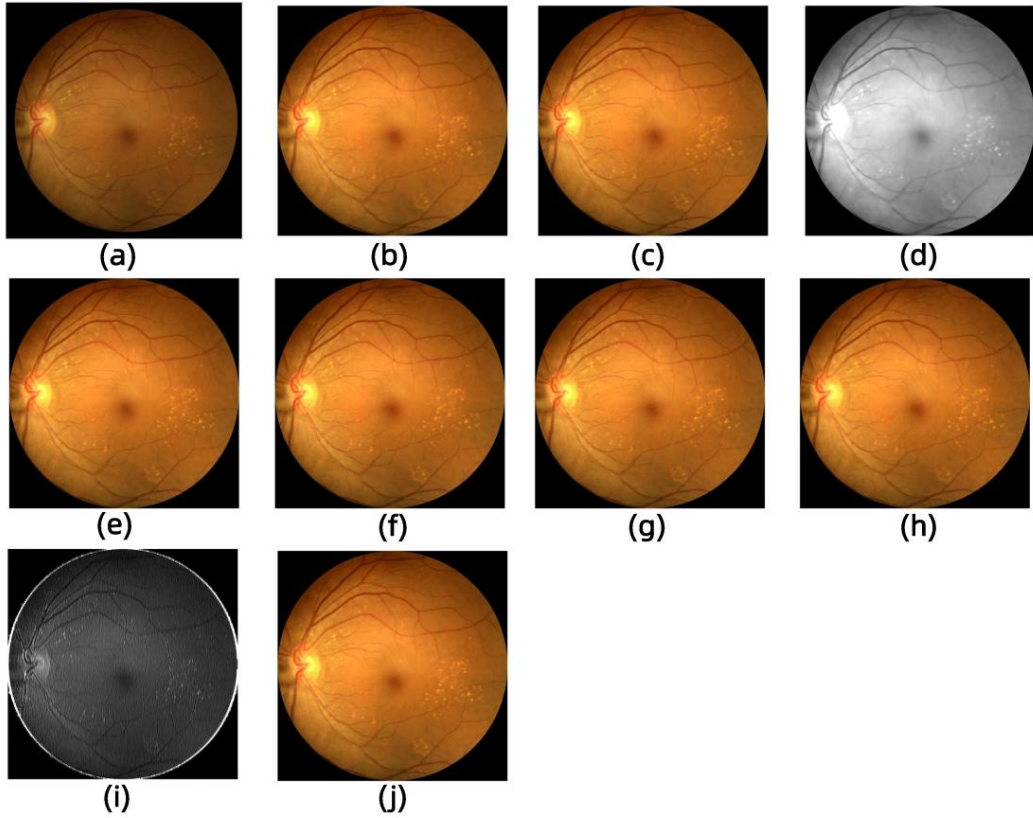

Figure 11: Comparison of smoothing and denoising methods. (a) Original image; (b) Mean filter; (c) Gaussian filter; (d) Wiener filter; (e) Median filter; (f) Weighted median filter; (g) Adaptive median filter; (h) Anisotropic diffusion filter; (i) Gabor filter; (j) Stationary wavelet transform.

bifurcation regions [86]. In addition, some studies have introduced multiscale transform-domain denoising strategies. For example, approaches based on the stationary wavelet transform (SWT) [87] employ shift-invariant decomposition and threshold-based reconstruction to mitigate vessel artifacts induced by conventional wavelet transforms and to achieve stable suppression of mixed noise. Despite these advantages, these methods remain sensitive to frequency, orientation, or threshold parameter selection, potentially attenuating fine structural details under different imaging conditions.

To provide an intuitive comparison of the effects of different smoothing and denoising methods on noise suppression and structural preservation in fundus images, Figure 11 compares the processing results of several representative algorithms.

3.1.3. Structure and Edge Enhancement Methods

Structure and edge enhancement methods aim to reinforce the spatial morphology and boundary information of target structures such as blood vessels and lesions, thereby improving the separability between regions of interest and the background [88, 89].

Early studies predominantly relied on gradient operators and differential operators to achieve edge enhancement, such as the Laplacian of Gaussian (LoG) and the Canny operator, which extract continuous edges via zero-crossing detection and gradient constraints, respectively [69]. In addition, some studies approached the problem from the perspective of second-order structural modeling by introducing vessel enhancement methods based on the eigenvalue analysis of the Hessian matrix, which emphasize the ridge-like structures of retinal vessels by characterizing their local curvature properties [90]. Meanwhile, other works incorporated structure visualization and directional enhancement strategies; for example, Emboss filtering highlights spatial relief features by generating topographic maps that illustrate

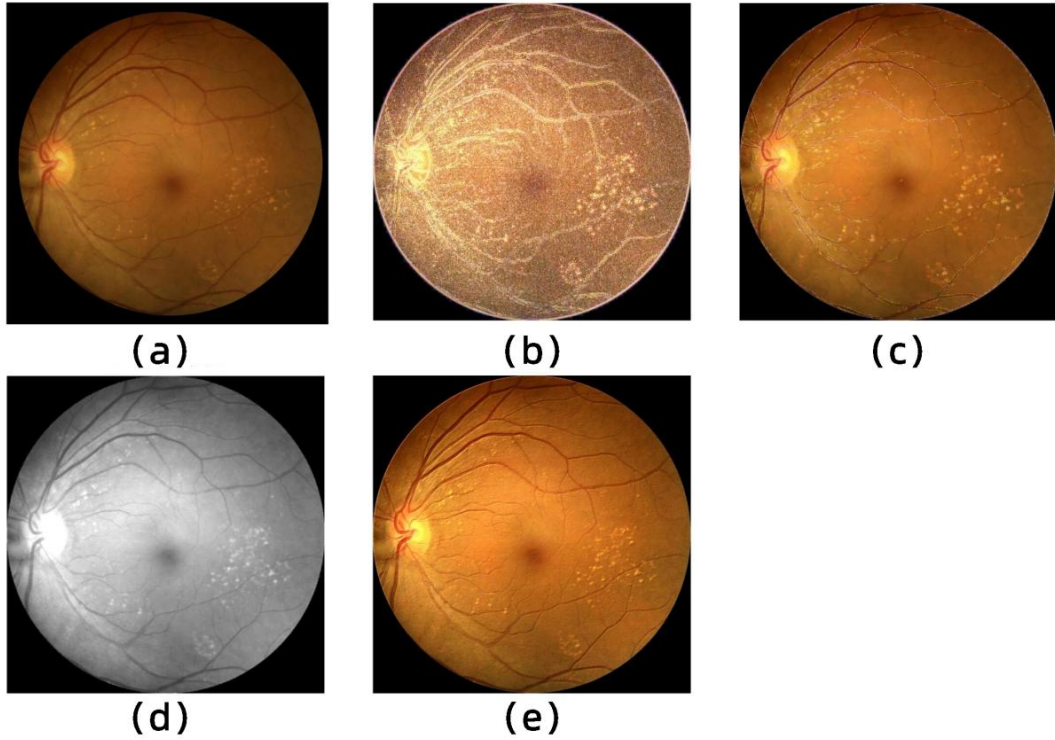

Figure 12: Comparison of structure and edge enhancement methods. (a) Original image; (b) LoG; (c) Canny operator; (d) Multiscale vessel enhancement based on the Hessian matrix; (e) Embossing.

elevations and depressions in the retinal posterior pole [91]. However, these traditional structure and edge enhancement methods are often sensitive to noise, illumination variations, and parameter settings, which may lead to pseudo-edge generation, weak responses to low-contrast vessels, or loss of fine structural details. To provide an intuitive comparison of the effects of different structure and edge enhancement methods on reinforcing vessel and lesion contours in fundus images, Figure 12 presents the processing results of several representative algorithms.

3.1.4. Combination strategies of traditional preprocessing

Given the limitations of individual traditional preprocessing methods, some studies have combined multiple enhancement, denoising, and structural processing strategies to improve overall preprocessing performance. To address insufficient brightness distribution and contrast, Gupta et al. combined adaptive gamma correction with quantile-weighted histogram equalization in the Lab color space to maintain color consistency [92]; Zhou et al. adopted a cascade of gamma correction and CLAHE on the luminance channel to enhance low-illumination details [93].

Meanwhile, several studies jointly applied contrast enhancement and noise removal to improve the stability of enhancement results. Desiani et al. combined luminance adjustment and contrast enhancement methods such as gamma correction and CLAHE with median or Gaussian filtering to suppress noise amplification [94]. Subudhi et al. employed a serial pipeline of median filtering, resizing, grayscale conversion, and PSO-optimized enhancement to achieve simultaneous noise suppression and vessel structure reinforcement [95]. Shailesh Kumar [96], Badgujar [97], and Naveed [98] applied denoising filters such as Non-Local Adaptive Fuzzy Switching Median Filter (NAFSM), Block-Matching and 3D Filtering (BM3D), or non local means (NLM) in conjunction with histogram equalization methods including HE, ADHE, CLAHE, or ESIHE to enhance low-intensity structures and improve structural continuity while suppressing mixed noise. In addition, Khawaja et al. combined probabilistic patch-based denoising with SVD and CLAHE enhancement to suppress amplified noise and improve retinal vessel detail preservation [99].

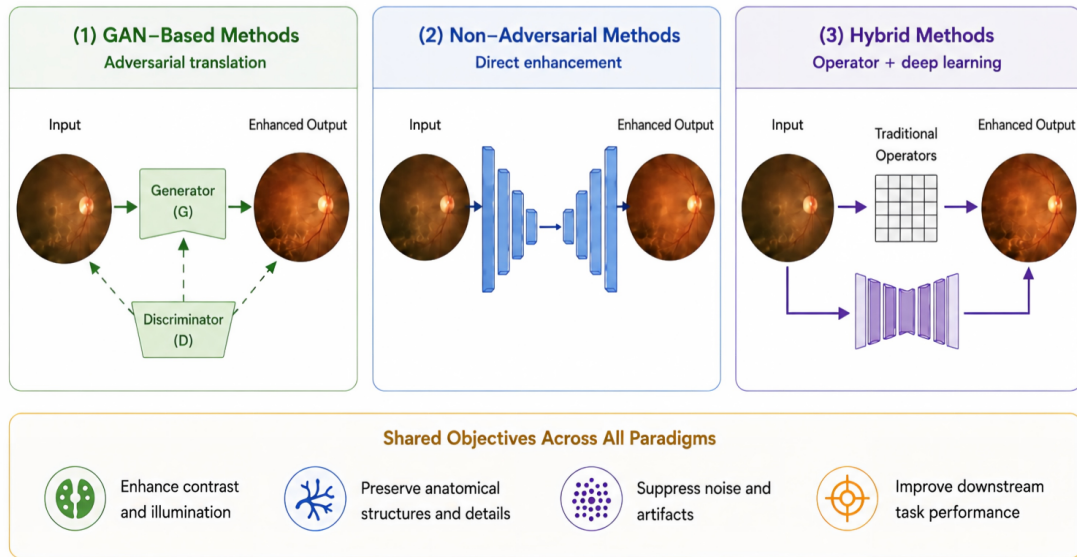

Figure 13: Illustration of Deep Learning-Assisted Preprocessing Methods.

These hybrid strategies partially compensate for the limitations of individual preprocessing methods by jointly improving contrast enhancement, noise suppression, and structural preservation. However, their performance still depends on appropriate parameter coordination and may vary across different imaging conditions and lesion distributions.

3.2. Deep Learning-Assisted Preprocessing Methods

Traditional preprocessing methods commonly utilize manually designed operators and fixed parameter settings. Although effective in specific scenarios, they often suffer from limited adaptability, parameter sensitivity, and detail loss under complex imaging conditions [74, 100]. In contrast, deep learning-based preprocessing methods can automatically learn complex intensity distributions and structural representations from large-scale fundus datasets, enabling more robust enhancement and detail preservation through end-to-end optimization [38, 80, 101]. Accordingly, deep learning-assisted preprocessing methods are categorized in this review into GAN-based methods, non-adversarial methods, and hybrid preprocessing methods integrating traditional operators with deep learning frameworks, as shown in Figure 13.

3.2.1. GAN-Based Preprocessing Methods

Generative adversarial networks (GANs), through the adversarial training mechanism between generators and discriminators, have demonstrated strong capabilities in complex image domain translation tasks, and are particularly well suited for applications such as artifact removal, super-resolution reconstruction, and distribution correction in fundus imaging [23, 24, 102]. In fundus color image preprocessing, CycleGAN [24] and its variant StillGAN [103] enable cross-domain mapping without paired data and have been widely applied to image quality enhancement and domain adaptation tasks; these methods effectively suppress common artifacts such as haze, eyelash occlusion, and specular reflections, while largely preserving key anatomical structures including blood vessels and the optic disc. Building upon this framework, subsequent studies have introduced optimal transport constraints and structural consistency regularization to further improve the stability of distribution migration and the fidelity of anatomical structures [104, 105].

With respect to adversarial learning-based preprocessing, Progressive GAN with Triplet Loss (P-GAN) further extends GANs to high-magnification super-resolution reconstruction of fundus images; by adopting progressive training and incorporating triplet loss, it effectively alleviates detail blurring in high-scale super-resolution, and the generated high-resolution images outperform multiple traditional super-resolution methods in downstream tasks such as microaneurysm detection [106]. Meanwhile, several general GAN-based super-resolution approaches, including ESRGAN, P-SRGAN, RankSRGAN, DUS-GAN, IGAN, and Real-ESRGAN, have also been introduced into fundus image enhancement studies. Jia et al. conducted a systematic comparison of these methods and proposed a GAN-based

super-resolution framework guided by vascular structural priors, aiming to mitigate vessel detail blurring and structural distortion commonly observed in fundus scenarios [102]. In addition, by refining loss functions and training strategies, CycleGAN has been further enhanced for stable cross-domain mapping, enabling unlabeled source-domain fundus images to be transformed into the target-domain distribution and thereby serving as a data distribution correction step prior to diagnosis [23].

3.2.2. *Non-Adversarial Preprocessing Methods*

Non-adversarial deep learning-based preprocessing methods, including CNN- and transformer-based architectures, have demonstrated strong capability in suppressing noise and preserving structural details in fundus images [101, 107, 108].

In terms of noise suppression, Shen et al. proposed cofe-Net, which constructs a degradation model to correct uneven illumination while preserving retinal anatomical structures [108]. Lee et al. developed an attention-based U-Net framework for fundus image enhancement, in which paired low-quality and high-quality images were constructed and multiple degradation types, including blur, haze, and low illumination, were simulated to improve the quality of fundus images under complex degradation conditions [107]. Ye et al. employed Retinex theory to decompose images and optimize the illumination component, effectively addressing non-uniform illumination while simultaneously improving downstream vessel segmentation performance [101].

Regarding structural preservation, Pazo et al. introduced a dual-Transformer residual network, DTRSRN, which integrates global contextual modeling with fine-grained feature extraction, thereby enhancing vascular structure preservation in super-resolution reconstruction [109]. Li et al. designed an unsupervised framework termed ArcNet, which simulates degradation processes, incorporates high-frequency structural constraints, and combines domain adaptation strategies to achieve annotation-free restoration of cataract-affected fundus images [110]. In addition, Vasa et al. proposed an optimal transport-based retinal image enhancement paradigm in deep feature space, which effectively suppresses noise while minimizing over-correction of pathological regions and anatomical structures [111].

3.3. *Hybrid Preprocessing Methods*

As shown in Appendix E, single traditional preprocessing techniques exhibit limited generalization capability under complex degradation scenarios. In contrast, purely deep learning-based enhancement models provide stronger nonlinear modeling capacity but typically rely heavily on large-scale datasets and substantial computational resources. To balance structural priors with data-driven learning advantages, recent studies have explored hybrid preprocessing strategies that integrate traditional image processing techniques with deep learning models.

One category involves serial hybrid architectures. For instance, Alwakid et al. combined CLAHE with ESRGAN for image enhancement in DR grading tasks before feeding the output into a classification network [112]. Similarly, Bhoopal et al. employed a serial approach using a joint CLAHE and GAN preprocessing pipeline, where CLAHE enhances local contrast and the GAN further restores fine details [113].

Another category consists of embedded hybrid enhancement models. Within this group, Xu et al. proposed PCFlow, which embeds traditional high-frequency filtering operators into a deep learning network to extract retinal structures as constraints, utilizing invertible pyramid normalizing flows to achieve end-to-end hierarchical enhancement in the frequency domain [114]. Additionally, Li et al. introduced GFENet, which extracts High-Frequency Maps (HFM) via Gaussian high-pass filtering and embeds them into a deep enhancement network as frequency-domain self-supervised signals [115].

3.4. *Multi-modal Preprocess*

Characteristics and Architectural Evolution

The paradigmatic shift of fundus color image (CFP) analysis from isolated visual feature extraction toward multimodal collaborative intelligence—as prominently evidenced by heterogeneous cohorts like GAMMA [52], OCTA-Fundus-DR [53], and Eyecare-100K [19]—has fundamentally expanded the mathematical definition and engineering execution of preprocessing workflows. In this advanced data landscape, preprocessing has transcended conventional single-modality pixel manipulation, evolving into a multi-axial framework tasked with standardizing cross-modal information.

For million-scale, self-supervised retinal foundation architectures such as RETFound [54] and VisionFM [55], explicit handcrafted illumination correction and heuristic contrast enhancements have largely been internalized through

massive pretraining, shifting the primary visual preprocessing pivot toward structural, hardware-aware input preparation. This includes localized patch tokenization, dynamic resolution scaling, and token pruning designed to bypass the quadratic computational complexity inherent to self-attention mechanisms without sacrificing micro-pathological sensitivity. Concurrently, the inclusion of text-paired expert diagnostic reports and report-paired corpora, exemplified by SynFundus-1M [20] and EyeCLIP [35], has integrated natural language processing (NLP) heuristics directly into the data preparation lifecycle. Here, preprocessing demands rigorous clinical text normalization, vocabulary filtering, and prompt template crafting to transmute highly unstructured, free-text clinical narratives into structured, semantic tokens compatible with downstream cross-modal alignment layers.

Emerging Trends

Beyond text-image pairing, contemporary multi-modal engineering increasingly gravitates toward two sophisticated trends: cross-modal spatial synchronization and self-supervised tabular imputation. The integration of multi-modality structural imaging (e.g., fundus photographs combined with 3D-OCT or OCTA [53]) necessitates precise spatial co-registration, shifting preprocessing toward rigid and non-rigid anatomical alignment protocols to preserve physical and geometric consistency during multi-source feature fusion. Furthermore, as fundus expert systems increasingly assimilate longitudinal electronic health records (EHRs) and systemic clinical risk factors, preprocessing must confront the acute sparsity and irregular sampling inherent to real-world clinical variables. The emerging trend in processing these tabular streams involves abandoning brittle, heuristic mean/median fillers in favor of self-supervised masked modeling and generative adversarial imputation networks, thereby empowering the data foundation to natively sustain clinical uncertainty without degrading diagnostic sensitivity.

Persistent Bottlenecks and Methodological Tensions

Despite its theoretical potential, this multi-modal preprocessing paradigm exposes critical methodological vulnerabilities that constrain real-world clinical translation. A primary bottleneck stems from the lack of reporting standards and unified criteria for clinical text and tabular curation. Ophthalmic text normalization heavily relies on ad-hoc, center-specific NLP rules, which inadvertently introduces severe semantic domain shifts and restricts the cross-center generalizability of multimodal models compared to their unimodal visual counterparts.

Most fundamentally, a severe tension persists regarding uncalibrated uncertainty propagation. Sub-optimal data imputation or flawed prompt templates applied to highly sparse EHR data or low-quality visual inputs often introduce artificial semantic noise and structural artifacts. These upstream preprocessing imperfections are catastrophically amplified across heterogeneous fusion layers, inevitably propagating into uninterpretable cross-modal hallucinations and compromised decision transparency. Because current evaluation protocols lack quantitative metrics to assess the independent robustness and reproducibility of the preprocessing pipeline itself, this high-dimensional data preparation phase remains a "black box," severely impeding the sustainable deployment of multimodal ophthalmic AI in resource-constrained primary screening workflows.

3.5. Limitations and Future Directions

3.5.1. Limitations

To provide a rigorous engineering appraisal for real-world expert system deployment, the intrinsic vulnerabilities of current color fundus photography (CFP) preprocessing paradigms are synthesized across three core engineering dimensions: parameter volatility, structural distortion, and cross-modal uncertainty cascades.

Parameter Volatility and Domain Adaptability in Classical and Hybrid Schemes

Traditional mathematical operators, including contrast-limited adaptive histogram equalization (CLAHE) and Gabor filtering, alongside their serial hybrid configurations, suffer from an acute dependency on empirical parameter configurations such as clip thresholds, window sizes, and directional orientations. Because these parameters are typically optimized on specific, homogeneous datasets, their performance deteriorates sharply when confronted with multi-center clinical data characterized by non-uniform illumination and sensor-specific variations. Inappropriate tuning frequently triggers gray-level distortions or amplifies background noise, which downstream models misinterpret as micro-pathological lesions. This parameter fragility has recently escalated into the multimodal domain. Current text normalization and prompt template engineering for unstructured expert reports rely heavily on ad-hoc, center-specific natural language processing (NLP) heuristics. These brittle text-filtering rules fail to accommodate semantic variations across multi-center electronic health records (EHRs), introducing severe linguistic domain shifts that undermine system stability.

Structural Distortion, Artificial Artifacts, and Black-Box Obfuscation in Deep Enhancements

While data-driven models offer powerful nonlinear mapping for artifact removal and illumination correction, they introduce substantial risks of structural distortion. Generative adversarial networks (GANs) operating without rigorous geometric regularizations are prone to hallucinating or obliterating fine-grained pathological structures, such as early-stage microaneurysms or subtle drusen clusters, in pursuit of macro-level visual smoothness. Furthermore, deep filtering and super-resolution architectures often blur vessel boundaries in low-contrast peripheral retinal regions. Crucially, as preprocessing moves from explicit pixel manipulation to implicit deep feature space optimization, such as token pruning or neural Retinex decomposition, the preprocessing phase itself effectively becomes a black box. Existing evaluation frameworks rely on unstandardized, heterogeneous visual metrics like peak signal-to-noise ratio (PSNR) and structural similarity index measure (SSIM) that correlate poorly with downstream diagnostic accuracy, rendering the independent robustness of the data preparation phase unquantifiable and uninterpretable to clinicians.

Heterogeneous Noise and Cascading Uncertainty Propagation in Multimodal Curation

The cutting-edge transition to multimodal ophthalmic expert systems has shifted the preprocessing bottleneck from single-modality pixels to high-dimensional heterogeneous data synchronization. This multi-modal curation vulnerability is fundamentally driven by a dual-faceted engineering friction across distinct clinical spaces.

On the spatial dimension, anatomical co-registration discrepancies severely compromise visual-structural alignment. The rigid and non-rigid alignment protocols required to synchronize 2D fundus photographs with 3D structural modalities—such as optical coherence tomography (OCT) or optical coherence tomography angiography (OCTA)—frequently disintegrate when confronting severe pathological distortions, thereby injecting geometric alignment noise into the visual stream. Concurrently, on the clinical dimension, acute tabular sparsity and irregular sampling undermine the systemic fidelity of longitudinal patient histories within electronic health record (EHR) cohorts. The deployment of brittle, heuristic mean or median imputation during data preparation introduces artificial statistical artifacts that actively dissociate data distributions from true pathophysiological correlations.

Crucially, when these uncalibrated visual, structural, and tabular discrepancies intersect within downstream heterogeneous fusion layers, the localized noises undergo catastrophic compound amplification. This systemic error propagation ultimately culminates in uninterpretable cross-modal hallucinations within large multimodal models (LMMs), fundamentally dismantling the clinical trustworthiness of the expert system.

3.5.2. Future Directions

To bridge the gap between theoretical algorithmic capacity and high-throughput primary care deployment, future research must transition from post-hoc, isolated input fixes to a unified, hardware-aware, and causally-aligned preprocessing framework along three strategic trajectories.

Adaptive Multi-Axial Conditioning and Standardized Clinical NLP Pipelines

Future preprocessing paradigms must discard empirical parameter tuning in favor of self-adaptive, data-driven image enhancement strategies. By embedding reinforcement learning or continuous optimization loops, the enhancement intensity, contrast thresholds, and localized regions-of-interest (ROIs) should automatically calibrate according to the degradation coefficients of the input image. In parallel, this standardized adaptability must extend to non-image modalities. The ophthalmic community must establish unified, open-source benchmarks for clinical text normalization and medical prompt engineering. Developing robust, standardized medical NLP preprocessing pipelines is an absolute prerequisite to dismantle semantic domain barriers and unlock generalizable multimodal synthesis across heterogeneous global registries.

Precision Pathological Preservation and Robust Self-Supervised Tabular Imputation

Achieving an absolute balance between noise suppression and high-frequency structural fidelity remains paramount. Future architectures should integrate explicit anatomical structural priors, such as vessel topology graphs or optic disc boundary constraints, directly into deep enhancement and spatial co-registration pipelines to prevent generative hallucinations. To resolve the acute sparsity of longitudinal clinical variables, data preparation frameworks must abandon heuristic statistical imputation. Instead, research should leverage advanced self-supervised masked modeling and generative adversarial imputation networks natively designed for tabular streams. This methodology will empower the data foundation to handle highly incomplete clinical data streams gracefully, isolating structural noise and sustaining clinical uncertainty before the data enters downstream cross-modal reasoning backbones.

Lightweight, Hardware-Aware Preprocessing for Resource-Constrained Edge Deployment

The prohibitive computational footprint and memory overhead imposed by processing ultra-high-resolution fundus images alongside long-form textual reports represent a massive deployment barrier. Future expert system engineering must optimize joint preprocessing-modeling workflows to facilitate edge-device translation in community screening.

Rather than treating efficiency as a post-hoc compression step, lightweight, unsupervised visual corrections must be embedded directly into edge-computing hardware or camera firmware.

More importantly, hardware-aware edge preprocessing modules, such as automated micro-lesion ROI cropping and dynamic multi-resolution scaling, must work in tight synergy with token pruning, dynamic sparse attention, and linearized sequence scan topologies like State Space Models (SSMs) and Mamba. By passing raw high-resolution images through a lightweight ROI crop or high-pass filter before sending the streamlined tokens to a linear Mamba backbone, the processing complexity can be reduced from a quadratic $O(N^2)$ scaling to a linear $O(N)$ relationship relative to the sequence length. This holistic coordination will drastically lower engineering overhead, ensuring sustainable, high-throughput deployment in low-resource primary care screening scenarios.

4. Methodological Evolution of CFP Analysis Algorithms

The evolution of CFP analysis algorithms cannot be thoroughly understood as an isolated algorithmic phenomenon; rather, it represents a deep paradigm shift from hand-crafted prior modeling to data-driven latent representation learning [7, 116], and from vision-centric localized feature extraction to global contextual reasoning and clinical intelligence [54, 117–119]. Crucially, this algorithmic trajectory has been continuously mirrored by, and entangled with, a parallel evolution in image and data preparation strategies. To systematically untangle the co-evolutionary dependencies across these methodological epochs, this section structures the field into four distinct paradigm shifts, analyzed through the holistic lens of joint data-preprocessing-algorithm pipelines:

1. The Knowledge-Driven Paradigm: Characterized by explicit mathematical modeling and handcrafted prior descriptors [7], where algorithms were strictly dependent on rigid, deterministic pixel-level preprocessing configurations—such as contrast-limited adaptive histogram equalization (CLAHE), illumination correction, and binary field-of-view masking—to suppress imaging noise and guarantee feature stability.

2. The Deep Convolutional Paradigm: Institutionalizing end-to-end convolutional neural networks (CNNs) for robust representation learning [116], which simultaneously shifted the preprocessing axis from manual pixel manipulation to scalable, neural network-driven data engineering, including automated image quality assessment (IQA) screening networks, localized region-of-interest (ROI) detection, and extensive online geometric and semantic data augmentations.

3. The Unimodal Global and Foundation Paradigm: Overcoming the intrinsic inductive biases of localized receptive fields via Vision Transformers (ViTs) and State Space Models (SSMs) [54, 119, 120], a stage wherein traditional explicit image-enhancement preprocessing became progressively internalized and mitigated through massive self-supervised pretraining, while forcing a preprocessing pivot toward hardware-aware patch tokenization, dynamic resolution scaling, and token-pruning pipelines.

4. The Multimodal Joint Modeling Paradigm: Oriented toward real-world clinical decision-making through the explicit alignment of multi-source heterogeneous evidence [117, 118], which fundamentally expanded the definition of preprocessing beyond the visual domain to encompass structured diagnostic text standardization, prompt template crafting, and advanced missing-value tabular imputation for electronic health records (EHRs).

To systematically illustrate this technological progression, Figure 14 presents the evolutionary roadmap of CFP analysis methods, spanning from knowledge-driven approaches and convolutional neural networks to vision-based foundation models and multimodal medical AI systems. By decoding each milestone through its representative architectures, data dependencies, and operational workflows, this comprehensive analysis aims to uncover the systemic engineering logic that has propelled CFP analysis from isolated "perceptual image enhancement" to holistic, deployment-ready "clinical reasoning expert systems."

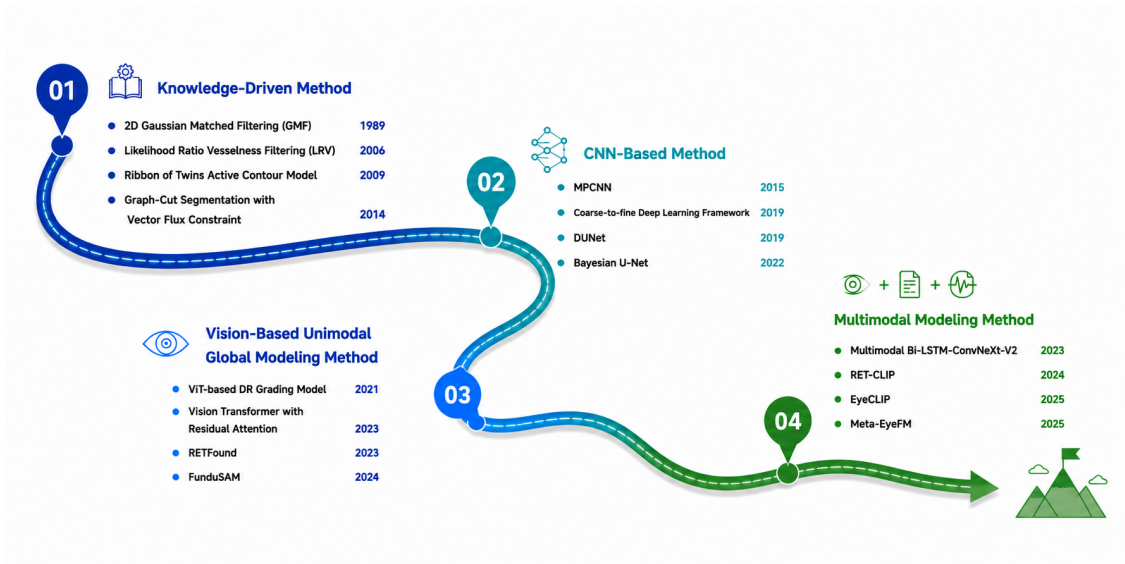

Figure 14: Evolution of CFP Analysis Algorithm.

Table 2: Representative Algorithms in the Evolution of CFP Analysis

Method	Task	Target	Preprocessing	Dataset	Performance
2D Gaussian Matched Filtering [121]	Detection	Retinal vessels	Mean filtering for noise suppression; field-of-view masking; automatic threshold segmentation using between-class variance maximization	DRIVE	Acc = 0.877, AUC = 0.788
Mathematical Morphology with Curvature Evaluation [122]	Segmentation	Retinal vessels	Noise suppression; connectivity-based morphological reconstruction; intensity normalization	STARE	Sen = 0.675, Spe = 0.957, AUC = 0.904
Ridge-Based Vessel Segmentation Using Profile-Based Measurement [28]	Segmentation	Retinal vessels	Green-channel intensity extraction; local mean-variance normalization; multi-scale Gaussian derivative computation	Utrecht; Hoover	Utrecht: Acc = 0.944, AUC = 0.952; Hoover: Acc = 0.952, AUC = 0.961
Ribbon of Twins Active Contour Model [123]	Segmentation	Retinal vessels	Morphological centerline initialization; removal of spurious branches and junction artifacts	DRIVE; STARE; REVIEW	DRIVE: Sen = 0.732; HRIS: vessel width error = 0.420 pixels
Graph-Cut Segmentation with Vector Flux Constraint [124]	Segmentation	Retinal vessels and optic disc	Intensity inversion; adaptive histogram equalization; morphological opening; distance-transform-based vector field initialization	DRIVE; STARE	DRIVE: Sen = 0.751, Acc $\approx$ 0.947; STARE: Sen = 0.789, Acc = 0.944, FPR = 0.037
Wavelet Transform with k-Nearest Neighbor Classification [125]	Classification	Diabetic retinopathy	Median filtering; adaptive histogram equalization; green-channel extraction; optic disc removal	DIARETDB1	Acc = 0.950, Sen = 0.926, Spe = 0.876, Precision = 0.961
Line Operator with Linear SVM Classification [126]	Segmentation	Retinal vessels	Inverted green-channel extraction; field-of-view correction	DRIVE; STARE	DRIVE: AUC = 0.963, Acc = 0.960; STARE: AUC = 0.968, Acc = 0.965
Multiscale Gabor Filtering with GMM Segmentation [127]	Segmentation	Retinal vessels	Green-channel extraction; contrast enhancement	DRIVE	AUC = 0.974, Sen = 0.965, Spe = 0.971
Fully Connected Conditional Random Field Segmentation [128]	Segmentation	Retinal vessels	NR	DRIVE; STARE; CHASE_DB1; HRF	DRIVE: Sen = 0.790, Spe = 0.968; STARE: Sen = 0.768, Spe = 0.974; CHASE_DB1: Sen = 0.728, Spe = 0.951; HRF: Sen = 0.787, Spe = 0.958
Ensemble Classification-Based Vessel Segmentation [129]	Segmentation	Retinal vessels	Green-channel extraction; contrast normalization	DRIVE; STARE	DRIVE: AUC = 0.975, Acc = 0.948, Sen = 0.741, Spe = 0.981; STARE: AUC = 0.977, Acc = 0.953, Sen = 0.755, Spe = 0.976
W-Net [130]	Segmentation	Optic disc and optic cup	Region-of-interest cropping; contrast enhancement using CLAHE; Gaussian filtering; polar coordinate transformation	REFUGE; DRISHTI-GS; RIM-ONE r3; Private dataset	REFUGE: OD (OE = 0.068, F1 = 0.964, Spe = 0.986, Sen = 0.974, Acc = 0.982), OC (OE = 0.178, F1 = 0.900, Spe = 0.995, Sen = 0.905, Acc = 0.987); DRISHTI-GS: OD (OE = 0.054, F1 = 0.971, Spe = 0.994, Sen = 0.958, Acc = 0.981), OC (OE = 0.233, F1 = 0.858, Spe = 0.983, Sen = 0.925, Acc = 0.972); RIM-ONE r3: OD (OE = 0.049, F1 = 0.975, Spe = 0.986, Sen = 0.981, Acc = 0.984), OC (OE = 0.237, F1 = 0.863, Spe = 0.986, Sen = 0.895, Acc = 0.972); Private dataset: OD (OE = 0.051, F1 = 0.974, Spe = 0.990, Sen = 0.967, Acc = 0.983), OC (OE = 0.255, F1 = 0.843, Spe = 0.989, Sen = 0.879, Acc = 0.976)
Coarse-to-fine deep learning framework [131]	Segmentation	Optic disc	Removal of non-retinal background; field-of-view cropping; image normalization; data augmentation using image flipping and rotation	CFI; DIARETDB0; DIARETDB1; DRIONS-DB; DRIVE; MESSIDOR; ORIGA	Overall (n = 2978): IoU = 0.891, DSC = 0.939, Acc = 0.970, Sen = 0.944

Table 2: Representative Algorithms in the Evolution of CFP Analysis (continued)

Method	Task	Target	Preprocessing	Dataset	Performance
Bayesian U-Net [132]	Segmentation	Optic disc	Pseudo-label generation using Hough transform; Gaussian filtering; morphological opening; Canny edge detection; morphological dilation; zero padding and resizing to 640×640	DRISHTI-GS; RIM-ONE; REFUGE validation set; REFUGE test set	DRISHTI-GS: Acc = 0.997, Sen = 0.983, Spe = 0.997, IoU = 0.895, DSC = 0.944, HD = 3.615, ASD = 3.394; RIM-ONE: Acc = 0.992, Sen = 0.974, Spe = 0.992, IoU = 0.783, DSC = 0.876, HD = 4.993, ASD = 8.886; REFUGE validation set: Acc = 0.997, Sen = 0.965, Spe = 0.997, IoU = 0.829, DSC = 0.903, HD = 4.043, ASD = 7.343; REFUGE test set: Acc = 0.997, Sen = 0.973, Spe = 0.997, IoU = 0.819, DSC = 0.896, HD = 4.049, ASD = 6.954
SEGAN [133]	Segmentation	Retinal vessels	Intensity normalization; dataset-specific resolution adjustment using downsampling; spatial padding; data augmentation using rotation and flipping	DRIVE; STARE; CHASE_DB1; HRF	DRIVE: Sen = 0.829, Spe = 0.981, Precision = 0.840, Acc = 0.956, AUC = 0.983, G = 0.902, F1 = 0.835; STARE: Sen = 0.881, Spe = 0.978, Precision = 0.795, Acc = 0.967, AUC = 0.986, G = 0.928, F1 = 0.836; CHASE_DB1: Sen = 0.844, Spe = 0.978, Precision = 0.801, Acc = 0.963, AUC = 0.987, G = 0.908, F1 = 0.822; HRF: Sen = 0.831, Spe = 0.973, Precision = 0.812, Acc = 0.956, AUC = 0.969, G = 0.899, F1 = 0.821
DA-Res2UNet [134]	Segmentation	Retinal vessels	Removal of non-retinal borders; gamma correction; grayscale conversion; CLAHE; Z-score normalization	DRIVE; CHASE_DB1; STARE	DRIVE: Acc = 0.970, Spe = 0.985, Sen = 0.820, AUC = 0.987, MCC = 0.812, F1 = 0.827; CHASE_DB1: Acc = 0.977, Spe = 0.989, Sen = 0.808, AUC = 0.991, MCC = 0.804, F1 = 0.816; STARE: Acc = 0.976, Spe = 0.989, Sen = 0.814, AUC = 0.988, MCC = 0.823, F1 = 0.835
ViT-based DR grading model [135]	Classification	DR	Histogram equalization; image translation augmentation; random rotation	Kaggle Diabetic Retinopathy Detection	Acc = 0.914, Sen = 0.926, Spe = 0.977, AUC = 0.988, F1 = 0.923, Precision = 0.928, QWK = 0.935
Swin-MCSFNet [136]	Classification	Fundus image quality	Removal of non-retinal borders; image resizing to 256×256 ; random vertical flipping; random horizontal flipping; random rotation from -180° to 180° ; intensity normalization	EyeQ; OIA-ODIR; EyePACS	EyeQ: Acc = 0.877, F1 = 0.776, Precision = 0.792, Recall = 0.766, AUC (micro) = 0.930, AUC (Good) = 0.960, AUC (Usable) = 0.810, AUC (Reject) = 0.960; OIA-ODIR: Acc = 0.798, F1 = 0.644, Precision = 0.639, Recall = 0.665; EyePACS: Acc = 0.749, F1 = 0.627, Precision = 0.616, Recall = 0.664
RETFound [54]	Classification / Prediction	Ophthalmic and systemic diseases	NR	APTOS-2019; IDRiD; MESSIDOR-2; Glaucoma Fundus; PAPILA; Retina; JSIEC; OCTID; UK Biobank; MEH-AlzEye	DR classification: APTOS-2019 (AUC = 0.943), IDRiD (AUC = 0.822), MESSIDOR-2 (AUC = 0.884); Wet AMD 1-year conversion prediction: CFP (AUC = 0.862), OCT (AUC = 0.799); 3-year systemic disease prediction: myocardial infarction (CFP AUC = 0.737), heart failure (CFP AUC = 0.794), ischemic stroke (CFP AUC = 0.754), Parkinson's disease (CFP AUC = 0.669)
FunduSAM [137]	Segmentation	Optic disc and optic cup	Image centering; optic-disc ROI cropping; alignment; polar coordinate transformation; inverse polar-coordinate transformation of output mask	REFUGE	REFUGE: Optic disc (DSC = 0.961, IoU = 0.882), optic cup (DSC = 0.867, IoU = 0.789)
Serp-Mamba [120]	Segmentation	Retinal vessels	Exclusion of invalid regions using official masks; uniform resizing to 1024×1024	PRIME-FP20; MU-VS Center A; MU-VS Center B	PRIME-FP20: DSC = 0.690, IoU = 0.529, MCC = 0.684, BM = 0.658; MU-VS Center A: DSC = 0.611, IoU = 0.440, MCC = 0.601, BM = 0.584; MU-VS Center B: DSC = 0.571, IoU = 0.401, MCC = 0.563, BM = 0.539

Table 2: Representative Algorithms in the Evolution of CFP Analysis (continued)

Method	Task	Target	Preprocessing	Dataset	Performance
FLAIR [138]	Detection / Classification	Retinal pathology and disease categories	Image resizing to 512×512 ; zero padding for rectangular images; intensity normalization to $[0, 1]$; data augmentation using horizontal flipping, random rotation within $[-5^\circ, 5^\circ]$, scaling within $[0.9, 1.1]$, and color jittering	MESSIDOR; FIVES; REFUGE; 20x3; ODIR200x3; MMAC; ACRIMA; DeepDRiD; MMAC-B; RP-MHL-2; CAT-MYA-2	Domain-shift zero-shot: MESSIDOR (ACA = 0.604, Kappa = 0.772), FIVES (ACA = 0.735), REFUGE (ACA = 0.920); unseen-category zero-shot: 20x3 (ACA = 0.983), ODIR200x3 (ACA = 0.667), MMAC (ACA = 0.400); linear-probe ACA: MESSIDOR = 0.719, FIVES = 0.879, REFUGE = 0.843, 20x3 = 1.000, ODIR = 0.935, MMAC = 0.740, average = 0.852
RetiZero [118]	Classification / Retrieval	Common and rare fundus diseases	Text standardization to a unified prompt template; retention of only text precisely matched to color fundus photographs; exclusion of blurred, overexposed, underexposed, montage, local-field, monochromatic, and externally annotated images; label denoising	EYE-15; EYE-52; H1; H2; H3; rH1; rH2; rH3; SiMES; SINDI	Zero-shot classification: EYE-15 (Top-1/Top-3/Top-5 = 0.442/0.702/0.840), EYE-52 (Top-1/Top-3/Top-5 = 0.360/0.626/0.756); retrieval: EYE-15 (Top-1/Top-3/Top-5 = 0.854/0.928/0.950), EYE-52 (Top-1/Top-3/Top-5 = 0.726/0.843/0.886); internal-domain AUC: H1/H2/H3 = 0.997/0.980/0.993; few-shot AUC = 0.967/0.859/0.942; cross-domain internal AUC: rH1/rH2/rH3 = 0.998/0.986/0.990; external test AUC ≥ 0.912 ; clinical assistance accuracy: 0.552–0.628
DeepDR Plus [139]	Prediction	DR progression risk	Exclusion of ungradable images; image resizing to 512×512 for pretraining and fine-tuning; extraction of two 512×512 crops per iteration; data augmentation using random compression, random blurring, brightness jittering, contrast jittering, random gamma correction, additive Gaussian noise, and random rotation	DRPS; ECHM; WTHM; NDSP; CUHK-STDR; PUDM; SEED; SiDRP; BJHC	Internal validation: fundus model (C-index = 0.823), combined model (C-index = 0.833), metadata model (C-index = 0.696); external cohorts: fundus model (C-index = 0.786–0.802); 1-year progression prediction: internal fundus model (C-index = 0.823–0.862, IBS = 0.049–0.161), external cohorts (C-index = 0.804–0.837, IBS = 0.066–0.170); 1-year AUC: internal = 0.826–0.865, external = 0.722–0.863; R^2 = 0.678; mean individualized screening interval = 31.970 months; screening frequency reduction = 0.625; VTDR delayed detection rate = 0.002
FedMHA-DR [140]	Classification	DR	Image resizing to 224×224 ; minority-class augmentation using rotation, flipping, and mild color jittering; additional augmentation during training using rotation within $\pm 15^\circ$, flipping, and mild brightness and contrast adjustment; class-weighted loss; per-round feature regeneration and normalization for electronic health record variables	RetinaMNIST	AUC = 0.764, F1 = 0.711, Precision = 0.705, Recall = 0.718
Time-Series VLM for DR Forecasting [141]	Prediction	Referable DR or maculopathy progression	Use of current macula-centered fundus image; automatic generation of twenty semantically equivalent prompt templates; random sampling of historical sequence length; appending prior best-corrected visual acuity and previous diabetic retinopathy grade when available	Internal hold-out test set	1-year: AUC = 0.691, Acc = 0.631, F1 = 0.365, Sen = 0.725, Spe = 0.535; 2-year: AUC = 0.674, Acc = 0.611, F1 = 0.357, Sen = 0.609, Spe = 0.591; 3-year: AUC = 0.671, Acc = 0.610, F1 = 0.382, Sen = 0.595, Spe = 0.543

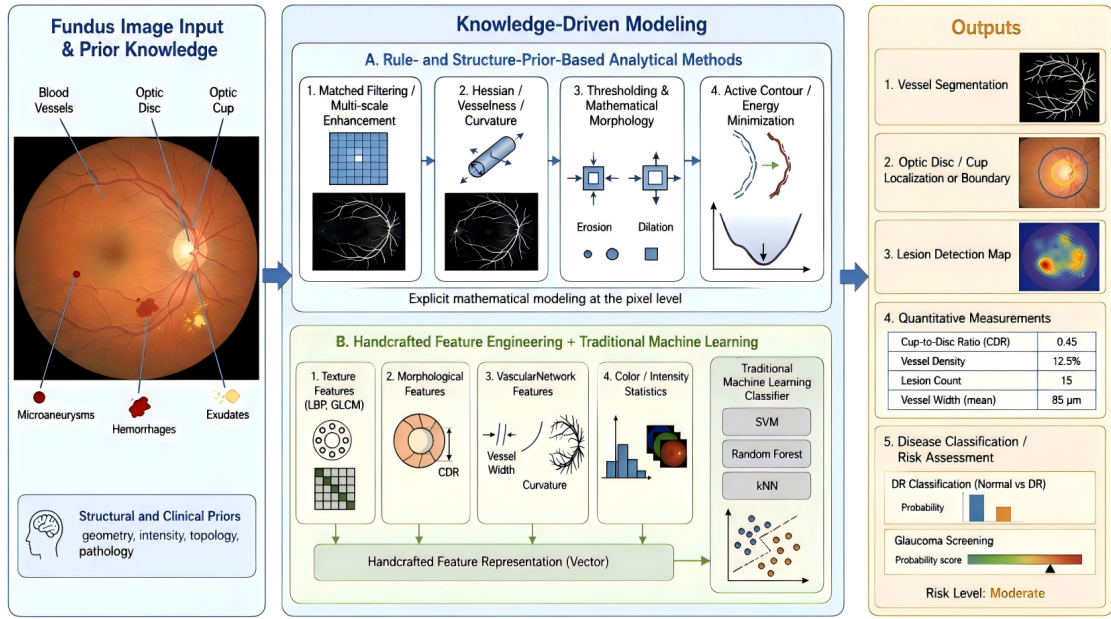

Figure 15: Knowledge-driven CFP Analysis Pipeline.

4.1. Knowledge-Driven Methods

Prior to the widespread adoption of deep learning approaches, CFP analysis predominantly relied on knowledge-driven analytical paradigms, as summarized in previous surveys and reviews [7, 142, 143]. In this stage, ophthalmic expert knowledge was incorporated into algorithm design by translating retinal anatomical and pathological priors into explicit rules or computable features. For retinal vessel analysis, early methods modeled vessels using matched filtering [14, 144], ridge- or profile-based representations [28], mathematical morphology [122, 145], vesselness or curvature-related responses [146, 147], and active contour models [123]. Optic disc localization and segmentation were often based on brightness, shape, and morphological priors [124, 148]. These studies were mainly evaluated on early public datasets, with primary attention devoted to vessel segmentation on DRIVE, STARE, REVIEW, and CHASE_DB1 [28, 123, 145, 149], optic disc localization and segmentation on DRIVE and DIARETDB1 [124, 148], and limited morphological quantification tasks such as vessel width measurement on REVIEW [123]. Overall, although these methods offered clear interpretability and well-defined mechanisms, their performance was often sensitive to handcrafted parameter settings, image quality, illumination variation, and acquisition conditions [145, 147, 150].

Rule- and Structure-Prior-Based Analytical Methods

Early studies predominantly adopted explicit mathematical modeling approaches to directly characterize the geometric morphology, intensity distribution, and topological properties of fundus structures [14, 122, 143, 145]. Representative techniques include vessel enhancement methods based on matched filtering or multi-scale enhancement [14, 144, 147], structure extraction approaches grounded in thresholding and mathematical morphology [14, 145], as well as vessel-like structure detection methods incorporating Hessian-based or curvature-related information [122, 144, 146]. These methods typically operate at the pixel level and do not rely on large-scale annotated data for training, thereby demonstrating clear feasibility in early research settings with limited samples [14, 121, 122, 145]; however, they are inherently sensitive to image quality, parameter configurations, and acquisition conditions, and often struggle to maintain robust performance in scenarios involving complex noise, low contrast, or variations in imaging conditions [146, 147].

Methods Based on Handcrafted Feature Engineering and Traditional Machine Learning

With the introduction of statistical learning theory, research gradually evolved toward a two-stage analytical framework of “feature extraction–classifier learning” [126, 142, 151]. Under this paradigm, handcrafted features—such as texture descriptors, morphological characteristics, color statistics, and vascular network representations—are first extracted from CFP [125, 142, 152], and subsequently fed into support vector machines, ensemble learning models,

or other conventional classifiers to accomplish disease recognition and structural discrimination [125, 126, 153]. Compared with purely rule-based methods, this approach integrates explicit feature representation with statistical classifiers, thereby advancing tasks such as glaucoma screening, diabetic retinopathy detection, and vascular analysis [125, 129, 151–154]; however, its feature design remains heavily constrained by task-specific definitions and empirical assumptions, resulting in limited robustness and generalization across varying data distributions and imaging conditions [155].

Stage Summary and Methodological Limitations

Knowledge-driven methods for CFP analysis historically established a foundational cornerstone in early research, providing the structural templates and methodological basis for vessel segmentation, lesion characterization, and quantitative morphometry [7, 121, 142, 143]. However, their core bottleneck stems from a profound dependence on handcrafted priors and an absolute, deterministic reliance on manual pixel-level preprocessing paradigms. Fixed morphological rules and manually engineered feature descriptors are inherently insufficient to capture the intense non-linear complexity and heterogeneous manifestations of retinal pathologies, particularly when lesions present with high variability in scale, contrast, morphology, and imaging contexts [151]. Consequently, the operational success of these traditional frameworks was entirely entangled with brittle, expert-designed pre-processing stages—including global illumination correction, localized contrast enhancement via CLAHE, and binary field-of-view masking—along with dataset-specific heuristic parameter tuning [145, 147, 150]. This tight coupling between hand-crafted preprocessing and rigid algorithmic execution rendered the entire pipeline highly vulnerable to image quality degradation and data distribution shifts. These coupled limitations, in turn, defined a restrictive methodological boundary, directly catalyzing the subsequent paradigm shift toward data-driven systems capable of transferring processing burdens from explicit pixel manipulation to learning hierarchical, discriminative representations directly from raw visual pixels [116, 151].

4.2. CNN Based Methods

Against this background, convolutional neural networks (CNNs) were systematically introduced into fundus color image analysis with the advancement of computational resources, the accumulation of task-specific public datasets, and the successful transfer of deep learning techniques from natural image analysis to medical imaging [116, 151]. These studies were evaluated on representative datasets corresponding to different algorithmic tasks, including disease recognition and lesion detection [156–158], retinal vessel segmentation on DRIVE, STARE, CHASE_DB1, and HRF [159–161], and optic disc/cup segmentation on MESSIDOR, ORIGA, REFUGE, DRISHTI-GS, and RIM-ONE [130, 162, 163]. Methodologically, CNNs introduced an end-to-end representation learning paradigm, in which the traditionally separated stages of handcrafted feature extraction and prediction were integrated within a unified deep network architecture [116, 156, 157]. Concurrently, this algorithmic evolution catalyzed a programmatic shift in pre-processing paradigms, transitioning from rigid manual pixel tuning to highly scalable, learning-based data engineering pipelines. Rather than relying on manually designed low-level features, CNN-based models learned discriminative visual representations directly from raw pixels through supervised hierarchical convolutional encoding [156, 157, 164]. To sustain the training convergence and robustness of these data-hungry backbones, contemporary preprocessing established systematized pipelines encompassing deep-learning-based automated image quality assessment (IQA) to filter motion artifacts, localized region-of-interest (ROI) detection to standardize visual inputs, and extensive online geometric and color-space data augmentations to explicitly counteract severe class imbalances. This multi-axial shift marks a fundamental transition in CFP analysis from knowledge-driven feature engineering to data-driven representation learning, and establishes a unified data-preprocessing-algorithmic foundation for subsequent architectural innovations focusing on network depth, multi-scale representation, pixel-level segmentation, and deployment efficiency [116, 164, 165].

Deep Representation Learning and Residual Learning

In the early phase of applying CNNs to fundus color image analysis, studies mainly examined whether deep networks could learn clinically discriminative representations from fundus images without relying on handcrafted features, particularly in diabetic retinopathy and glaucoma recognition [156–158], as summarized in subsequent reviews [116]. With the development of deeper CNN architectures in general computer vision, fundus studies increasingly adopted deep convolutional backbones for disease recognition and lesion analysis [156–158, 164]. However, increasing network depth also introduced optimization difficulties, motivating the use of residual learning [31], channel recalibration mechanisms, and more stable modular or compound-scaled designs [166, 167]. These architectural advances improved the trainability and representational capacity of CNNs, and established reusable

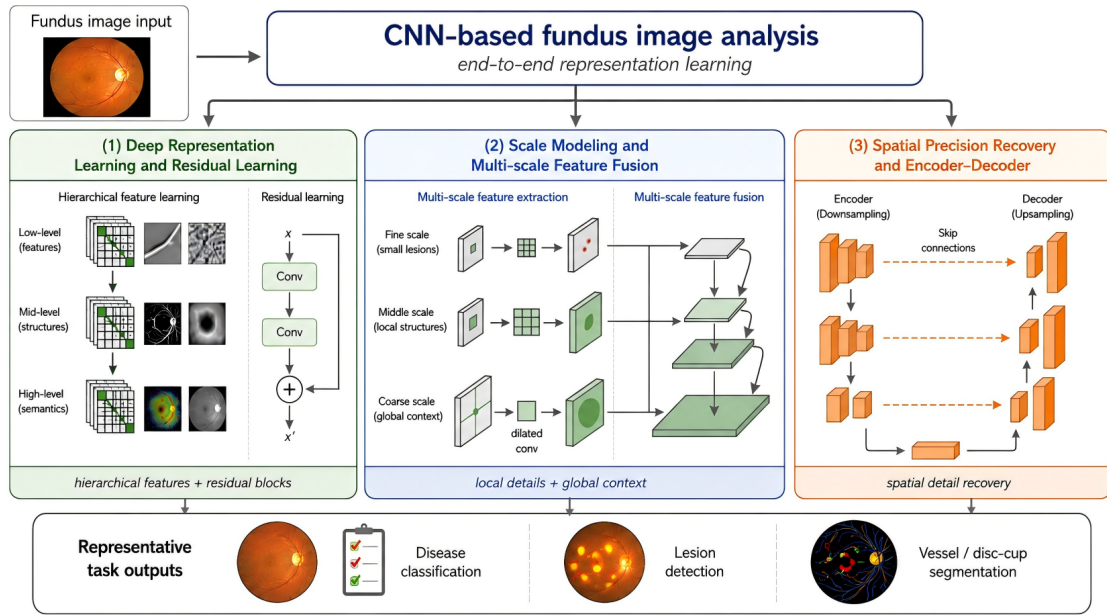

Figure 16: CNN-based End-to-end Representation Learning for CFP Analysis.

backbone architectures for subsequent CFP analysis tasks, including disease classification, lesion analysis, and structure segmentation [164, 165].

Scale Modeling and Multi-Scale Feature Fusion

Once CNN backbones had been widely adopted, scale heterogeneity became a central methodological challenge in CFP analysis. Micro-lesions, fine vascular structures, and larger anatomical targets such as the optic disc and optic cup often coexist within the same image, making single-path feature extraction insufficient for capturing both fine-grained local details and broader contextual cues [159, 160, 162]. This observation imposed more stringent requirements on receptive field design for small structures such as retinal vessels [159–161], feature pyramid-based modeling for lesion-related detection tasks such as diabetic macular edema [168], and cross-level feature fusion for larger anatomical targets such as the optic disc and optic cup [130, 162]. In response, multi-scale modeling became a key direction in CNN-based CFP analysis, with representative designs including bi-directional feature pyramid and attention-based fusion for diabetic macular edema detection [168], parallel or multi-resolution feature extraction pathways for retinal vessel representation [159, 160], and hierarchical feature fusion strategies for optic disc/cup analysis [130, 162]. These designs enabled CNNs to better integrate local structural details and global contextual information, thereby supporting scale-sensitive fundus analysis tasks, including lesion detection [168], retinal vessel segmentation [159–161], and joint analysis of the optic disc and optic cup [130, 162].

Spatial Precision Recovery and Encoder–Decoder

Beyond scale adaptation, pixel-level fundus image analysis further requires precise spatial recovery. CNNs were therefore increasingly extended from image-level recognition and detection to dense prediction tasks, including retinal vessel segmentation [169] and optic disc/cup segmentation [162, 163, 170]. Compared with classification tasks, these tasks impose substantially higher demands on spatial localization accuracy, because fine vascular structures and anatomical boundaries must be preserved at the pixel level [163, 169, 170]. However, standard CNN architectures inevitably lose spatial details during repeated downsampling operations, thereby limiting their effectiveness in modeling fine-grained structures [171–173]. To address this issue, encoder–decoder architectures were introduced into fundus image segmentation, building on symmetric downsampling–upsampling pathways and skip connections to combine high-level semantic information with progressively restored spatial resolution [171, 173]. In fundus applications, such designs and their variants have been used to preserve fine vascular structures [169, 174] and delineate the boundaries of the optic disc and optic cup [130, 162, 163]. As a result, CNN-based CFP analysis was extended from image-level recognition to pixel-level structural interpretation.

Stage Summary and Methodological Boundaries

The proliferation of convolutional neural networks (CNNs) fundamentally institutionalized a mature and efficient data-driven representation framework in CFP analysis, directly driven by critical breakthroughs in deep representation learning, scale adaptation, and spatial precision recovery. Through these architectural advances [156, 157], CNNs substantially elevated automated diagnostics from coarse image-level disease recognition [116, 130, 164] to fine-grained, pixel-level structural interpretation [162, 163, 169]. Bound to their local inductive biases and hierarchical feature extraction mechanisms, CNN-based topologies retain favorable computational efficiency compared with global modeling architectures, remaining highly practical for mainstream high-throughput screening and dense segmentation scenarios. Simultaneously, the operational reliability of these networks remained tightly coupled with scalable data engineering preprocessing pipelines, where deep automated image quality assessment (IQA) networks and localized region-of-interest (ROI) cropping served as essential components to standardize visual inputs and control clinical noise.

Nevertheless, the methodological boundaries of this paradigm remain distinctly constrained. At the algorithmic level, the core computational backbone relies on convolutional operations restricted by local receptive fields, which dictates that long-range spatial dependencies can only be captured indirectly through deep stacking or multi-scale feature aggregation [119]. This structural limitation becomes increasingly pronounced when critical diagnostic cues are loosely distributed across distinct anatomical regions, or when localized lesions necessitate joint contextual reasoning with the global retinal landscape. Parallely, at the preprocessing level, conventional online data augmentations (e.g., rigid spatial rotations and basic intensity shifts) and heuristic quality-control filters fail to fundamentally resolve severe cross-center style variations and heterogeneous vendor domain shifts. Compounded by a rigid reliance on high-quality annotated cohorts, persistent sensitivity to population shifts, and constrained interpretability, these multi-axial bottlenecks collectively demarcate the performance ceiling of CNN-driven expert systems, inevitably motivating the subsequent paradigm transition toward global contextual modeling and self-adaptive foundation paradigms [51, 116, 151].

4.3. Vision-Based Unimodal Global Modeling Methods

While convolutional neural networks establish an efficient framework for localized retinal features, their reliance on local receptive fields introduces a locality bias, necessitating deep stacking or multi-scale aggregation to capture long-range spatial dependencies [116, 119]. This structural limitation becomes evident in complex diagnostic scenarios requiring cross-regional contextual reasoning, such as glaucoma staging or global lesion-to-context synthesis [119, 165]. Against this backdrop, the Vision Transformer (ViT) was introduced to reformulate fundus images as token sequences via self-attention mechanisms, shifting the algorithmic paradigm from local hierarchical representation toward explicit global modeling [175]. Crucially, this algorithmic transition has been heavily fueled by self-supervised visual pretraining on million-scale, unlabeled heterogeneous data resources (e.g., RETFound [54] and SynFundus-1M [20]), which enables modern ophthalmic vision foundation models (VFMs) to learn highly generalized retinal representations that transfer efficiently to diverse downstream clinical tasks.

Correspondingly, this algorithmic leap profoundly reframed the role of preprocessing pipelines, shifting the engineering focus from semantic image preservation to hardware-aware computational adaptation. In this paradigm, traditional explicit image enhancement (e.g., contrast tuning or structural filtering) became increasingly neutralized, as foundation architectures internalized domain and sensor variability through massive pretraining. Instead, the preprocessing axis pivoted toward token-level structural preparation, introducing specialized patch tokenization, dynamic multi-resolution scaling, and flexible token-pruning strategies designed explicitly to reconcile the catastrophic quadratic computational and memory overhead of processing high-resolution fundus photographs. Recent research within this vision-only foundation paradigm has further branched into recovering fine-grained structures via dense prediction [176–178], evaluating domain adaptation limits [179–181], and adopting state space models (SSMs) [120, 182]. In these emergent SSM/Mamba pipelines, the definition of preprocessing has uniquely expanded to encompass advanced multi-directional sequence scan trajectories to flatten two-dimensional fundus topological maps into linear tracking streams. Together, these cross-axial developments extend unimodal CFP analysis from local representations to self-adaptive global modeling, establishing the final performance ceiling of pure vision before transitioning to multimodal AI.

Global Modeling as the Fundamental Computational Unit

The key transformation introduced by ViT lies in reformulating two-dimensional images as sequences of “tokens”. The standard pipeline typically involves partitioning a fundus image into non-overlapping patches of fixed size, projecting each patch linearly into a patch token, and incorporating positional encoding to preserve spatial structural

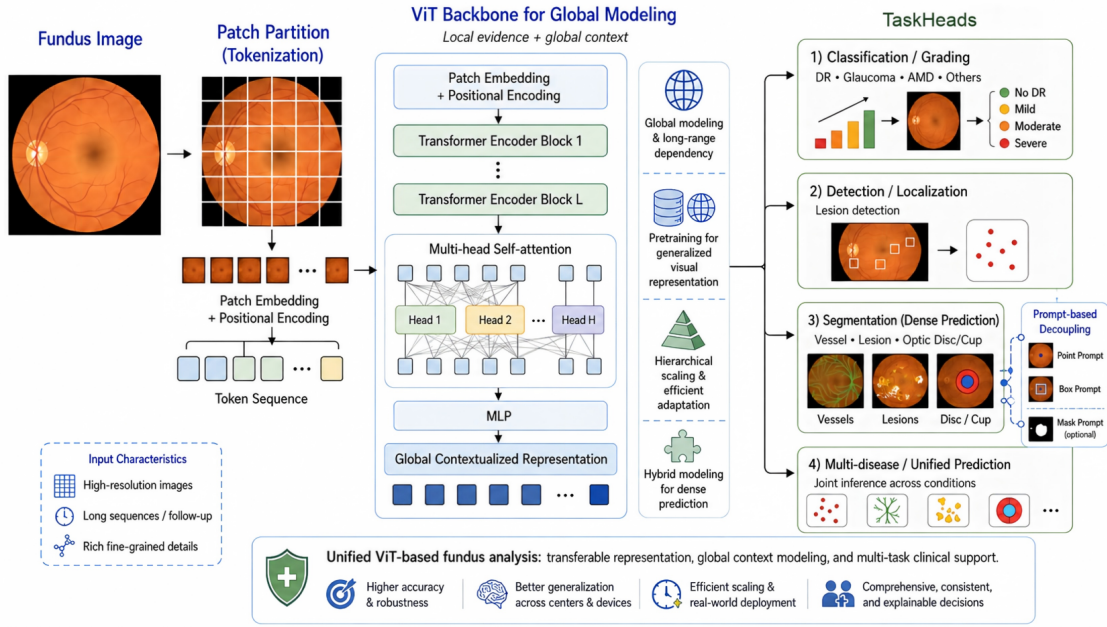

Figure 17: Vision-Based Unimodal Global Modeling Methods.

information. The resulting token sequence is then fed into a Transformer encoder, where multi-head self-attention explicitly computes the relationships between any given token and all others, enabling the integration of local evidence and global context in a single step [175, 183]. This modeling paradigm provides a more direct mechanism for capturing cross-regional relationships in tasks such as glaucoma assessment, diabetic retinopathy grading, and multi-disease recognition, and further establishes global structural relationships as a central, learnable component within the network [119, 135, 184, 185].

Data Efficiency and Pretraining Paradigm

Compared with CNNs, ViTs weaken strong inductive biases such as translation invariance, and therefore typically rely more heavily on large-scale data, data augmentation, and regularization strategies to learn stable visual priors [175, 186].

As a result, the “pretraining–fine-tuning” paradigm has become a crucial bridge for introducing ViTs into medical imaging and fundus-related tasks: models are first pretrained on large-scale natural image datasets or unlabeled retinal images to acquire general-purpose representations, and subsequently fine-tuned on target fundus datasets to adapt to specific tasks and label systems [54, 186, 187]. In scenarios characterized by limited annotations or long-tailed class distributions, self-supervised learning further amplifies the value of this paradigm. In particular, strategies such as masked image modeling—where patches are masked and reconstructed—encourage the model to learn more transferable structural and contextual semantics [188]. In the context of fundus imaging, such pretraining approaches provide more robust initialization for few-shot fine-tuning, reduce dependence on ImageNet-based pretrained weights, and enhance cross-dataset adaptability [54, 187].

Computational Complexity Constraints and Hierarchical Adaptation

The computational complexity of native self-attention typically grows quadratically with the number of tokens, leading to a substantial increase in inference cost and memory consumption when processing high-resolution fundus images [175, 183, 189]. In response to this practical constraint, a central direction of architectural evolution has been to preserve the “global relational modeling capability” while maintaining “acceptable computational cost”. Representative approaches include dynamic computation compression based on adaptive tokens [189], complexity control through hierarchical or progressively structured token representations [183, 185], and the design of efficient Transformer variants tailored for real-world fundus imaging tasks [190]. These developments highlight that the practical deployment of Transformer-based models in fundus image analysis must jointly consider high-resolution inputs, resource constraints, and the requirements of clinical workflows [190].

Local Detail Recovery and Dense Prediction

In fundus imaging tasks, a substantial portion of critical evidence manifests as fine-grained structures or boundary information, such as thin vascular networks, optic disc and optic cup boundaries, and various micro-lesions associated with diabetic retinopathy. However, the patch-based tokenization in ViT may cause these subtle structures to be fragmented, diluted, or weakened at early stages of representation [175, 176]. To mitigate this issue, researchers have progressively integrated Transformer architectures into dense prediction frameworks. On one hand, encoder designs have been enhanced through local structure augmentation, texture-aware modeling, and finer-grained cross-layer feature fusion [177, 178, 191]; on the other hand, the U-shaped architectural paradigm has been adopted in the decoder to restore spatial resolution and boundary precision, enabling applications such as vessel segmentation, lesion segmentation, and joint optic disc/cup segmentation [176, 178, 191]. The central objective of this line of research is to ensure that global relational modeling capabilities effectively contribute to precise localization of fine anatomical and pathological structures [176–178].

CNN–Transformer Hybrid Modeling

Although ViTs demonstrate clear advantages in global modeling, their relatively weak local inductive biases often necessitate convolutional components to effectively capture fine-grained textures and subtle structural details; conversely, pure CNNs struggle to explicitly model long-range cross-regional dependencies [175, 192, 193]. To leverage the complementary strengths of both paradigms, CNN–Transformer hybrid architectures have gradually emerged as an important direction in fundus image analysis. Such approaches typically adopt a collaborative design in which convolutional modules are responsible for local representation, while Transformer modules capture global relationships. Through mechanisms such as dual-branch architectures, hierarchical coupling, or feature-level interactions, these models enable joint modeling of local details and global dependencies [175, 192, 193]. In tasks such as diabetic retinopathy grading and vessel segmentation, this hybrid strategy often demonstrates more robust and well-balanced performance [192–194].

General Visual Representation and Task Decoupling

Following the significant enhancement of global modeling capabilities brought by ViT and its variants, another key shift in unimodal vision lies in “task decoupling”. Traditional deep learning approaches typically follow a paradigm of “one model per task,” whereas the introduction of foundation models seeks to learn more generalizable visual representations through large-scale unified pretraining, and to partially decouple downstream tasks from model parameters via lightweight adaptation mechanisms [54, 181]. In CFP analysis, this direction is reflected both in retinal foundation models designed for disease detection [54], and in general-purpose vision models—exemplified by Segment Anything—that can perform segmentation via prompt-driven mechanisms, along with their adaptations to fundus imaging tasks [137, 179, 180]. It is important to note, however, that general-purpose representations do not necessarily guarantee stable performance gains in medical scenarios. When foundation models are primarily trained on natural image distributions, they may exhibit insufficient sensitivity to low-contrast regions, micro-scale targets, and domain-specific artifacts commonly found in medical images. Moreover, their performance often depends heavily on prompt quality, interaction strategies, and domain adaptation approaches [137, 180, 181]. Therefore, at the level of this review, such approaches are more appropriately positioned as a “paradigm upgrade in unimodal visual modeling” while they substantially enhance model generality and transferability, their effective integration into fundus imaging applications still requires domain-specific data, well-designed prompting protocols, and rigorous reliability evaluation to achieve a clinically viable closed-loop system [54, 137, 181].

Efficient Sequence Modeling and Long-Range Dependency

With global modeling becoming a foundational capability, efficiency has once again emerged as a critical constraint for clinical deployment. When processing high-resolution images or longer sequences, Vision Transformers incur rapidly increasing computational and memory costs as sequence length grows. In contrast, state space models (SSMs) and their visual variants (e.g., the Mamba family) provide an alternative pathway for long-range dependency modeling with near-linear complexity, enabled by selective state spaces and recurrent state updates [195]. In the context of fundus color image analysis, this line of research is currently reflected primarily in high-resolution vascular structure modeling and efficient long-range association scenarios. Works such as Serp-Mamba, HM-Mamba, and HCM have demonstrated their potential from perspectives including high-resolution ultra-widefield scanning laser ophthalmoscopy (UWF-SLO) vessel continuity, multi-scale tubular structure modeling, and semi-supervised hybrid CNN–Mamba segmentation, respectively [120, 182, 196]. However, as an emerging architectural paradigm, existing fundus-related studies remain largely concentrated on method-level performance comparisons within specific segmentation benchmarks. Evidence regarding cross-center generalization, external validation, and standardized engineering reporting remains limited

[120, 182, 196]. Therefore, a more cautious positioning in this review is that SSM/Mamba-based approaches represent a promising new paradigm for high-resolution and long-range dependency modeling in fundus image analysis, yet their true clinical benefits still require further confirmation through more rigorous external validation and standardized evaluation frameworks [197–199].

Capability Spillover Driven by Global Modeling

Once global relational modeling becomes a foundational capability, the value of unimodal visual models extends beyond improvements in single-task accuracy, toward supporting more comprehensive functionalities aligned with clinical workflows. In multi-disease or comorbidity-related recognition scenarios, models are able to integrate diverse pathological cues distributed across the entire image within a single inference process, thereby enabling joint decision-making that more closely resembles real clinical practice [54, 200]. In tasks involving cross-regional structural evidence, such global representations are also more conducive to aggregating dispersed information and forming stable inferences [119]. In “gatekeeping” tasks such as image quality assessment, global representations facilitate the holistic evaluation of factors including blurring, occlusion, specular reflection, and field-of-view deficiencies, thereby reducing the likelihood of invalid samples entering downstream diagnostic pipelines [136, 201]. In disease progression prediction, long-term risk modeling based on unimodal visual inputs has begun to demonstrate potential, providing more stable visual cues for follow-up analysis and prognostic assessment [54, 139].

Stage Summary and Methodological Boundaries

In perspective, the architectural evolution of unimodal visual modeling driven by Vision Transformers does not represent a simplistic obsolescence of CNNs, but rather a profound paradigm maturation centered on the explicit formulation of global dependencies. This technological trajectory unfolds across multiple critical dimensions, including data efficiency via self-supervised pretraining, computational feasibility via streamlined attention, and fine-grained structural fidelity via advanced dense prediction frameworks [175, 177, 178, 190]. Against this background, vision foundation models (VFM) have substantially expanded the horizons of generalized representation learning [54, 181], while state space models (SSMs) fundamentally restructure the computational paradigm to reconcile the efficiency bottlenecks associated with high-resolution inputs and long-range sequence modeling [120, 182], collectively establishing a new performance ceiling for unimodal CFP analysis. Crucially, this algorithmic progression was paralleled by a strategic redirection of preprocessing pipelines; as foundation architectures internalized domain and sensor variability through massive pretraining, the engineering focus shifted from traditional manual pixel enhancement to hardware-aware computational adaptation, introducing architectural-level patch tokenization, dynamic multi-resolution scaling, and sequence scan trajectories.

Nevertheless, the methodological boundaries of this paradigm remain distinct. The computational and memory footprints imposed by high-resolution CFP images persist as formidable barriers to large-scale deployment; although efficient attention mechanisms and linearized SSM preprocessing alleviate quadratic complexity to some extent, achieving deterministic performance gains across heterogeneous imaging devices still heavily relies on rigorous engineering reporting and external validation [120, 175, 190]. Furthermore, the intrinsic patch-based tokenization mechanism within ViTs inherently dampens sensitivity to minute pathological structures; while dense prediction decoders and hybrid topologies actively counteract this degradation, they inevitably incur substantial architectural overhead [175, 177, 178, 192, 193]. Most fundamentally, even when equipped with augmented global reasoning and robust token-level segmentation capacities, unimodal vision-centric systems operate under a closed-world assumption bounded strictly by intra-image evidence. They lack the capacity for explicit alignment with critical external clinical context—such as patient histories, systemic examination findings, and demographic risk factors. This systemic visual isolation, coupled with the inability of pure visual preprocessing to capture non-image risk markers, logically motivates the subsequent transition toward multimodal joint-modeling and heterogeneous data preparation paradigms [54, 202, 203].

4.4. Multimodal-Modeling Methods

As unimodal visual modeling approaches its structural and performance limits, its inherent constraints become evident. In real-world clinical settings, disease grading and risk stratification typically require integrating multimodal evidence—including imaging findings, patient history, laboratory results, and systemic biomarkers. Consequently, analytical paradigms relying solely on visual input are inherently limited in fully characterizing disease states [117, 204, 205]. To reconcile these boundaries, the research focus has shifted from “intra-visual modeling” toward the “joint modeling of heterogeneous information.” This algorithmic transition is seamlessly coupled with an evolution in

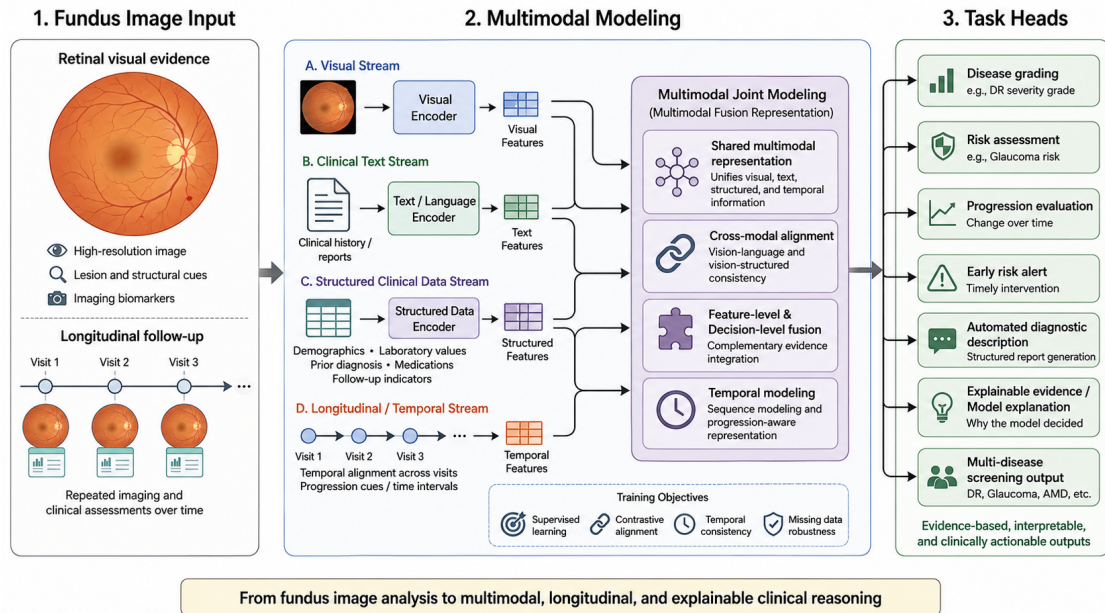

Figure 18: Multimodal Modeling Framework for CFP Analysis.

the data dimension toward text-paired and EHR-integrated ocular cohorts, as exemplified by the report-paired corpora in RET-CLIP [202] and EyeCLIP [203], and the longitudinal clinical risk factors in DeepDR Plus [139].

Inevitably, this multi-modal expansion has forced a profound paradigm shift in preprocessing pipelines, stretching the definition of data preparation far beyond explicit pixel manipulation to encompass heterogeneous cross-modal standardization. Within this advanced lifecycle, preprocessing has evolved into a critical multi-axial workflow to sustain semantic alignment. It demands text-level preprocessing—including text normalization and prompt template crafting—to standardize unstructured clinical diagnostic reports, alongside self-supervised missing-value imputation to resolve the severe sparseness inherent to tabular electronic health records (EHRs). By leveraging these robustly preprocessed data resources, the training objective transitions from isolated visual representation to cross-modal semantic alignment and multi-source collaborative inference [117, 202, 203]. Building upon this tri-axial transition, this section systematically reviews multimodal models according to their methodological evolution.

Vision–Language Joint Modeling

An important direction in multimodal fundus analysis is vision–language joint modeling. Such approaches integrate visual encoders with language models or text encoders, enabling fundus color images to be mapped into a shared representation space that supports text generation, semantic retrieval, and language-based reasoning [138, 203, 206]. Unlike conventional visual models that primarily output classification or grading results, vision–language models aim to explicitly organize visual evidence in natural language form, thereby providing outputs that are more aligned with clinical communication in terms of result presentation, interaction, and interpretability [206–208]. In fundus imaging tasks, these models have been applied to image–text alignment pretraining, automatic generation of diagnostic descriptions, knowledge-enhanced disease recognition, and the construction of analysis interfaces that approximate conversational usage scenarios [138, 202, 203, 208]. By structuring visual evidence through language, such models partially address the limitation of traditional deep learning systems that “produce conclusions without explaining the reasoning process,” and lay the groundwork for downstream applications such as report generation, human–AI collaborative annotation, and clinical question answering [203, 206, 208].

From a methodological perspective, however, vision–language joint modeling still faces several key challenges. The quality of language outputs is highly dependent on the alignment between images and text, as well as on the organization of domain knowledge; when visual evidence is insufficient or training corpora are biased, models may generate descriptions that appear plausible but lack sound medical justification. In addition, the absence of unified standards for language output formats, evaluation metrics, and safety constraints across different studies makes it

difficult to directly compare performance and reliability [206, 209]. Accordingly, in the context of CFP analysis, vision–language models are more appropriately regarded as an emerging direction for capability expansion rather than a fully mature and clinically reliable solution [203, 206, 209].

Vision–Structured Clinical Data Fusion

Beyond language information, the joint modeling of fundus color images with structured clinical data represents another important trajectory in the evolution of multimodal methodologies. Such approaches typically incorporate numerical and categorical variables—such as patient age, sex, disease duration, laboratory indicators, risk factors, and prior diagnoses—into the learning and inference process alongside visual features [117, 140, 204]. Compared with purely image-based analysis, this paradigm more closely reflects real-world clinical decision-making, where diagnostic judgments are formed through the integration of imaging evidence and patient-specific contextual information [117, 204]. In tasks such as diabetic retinopathy grading, risk assessment, and related predictive modeling, the fusion of visual and structured data often helps mitigate ambiguities inherent in image-only interpretation, and provides more robust decision support in borderline cases or risk stratification scenarios [117, 140, 204]. From an implementation perspective, existing studies primarily explore feature-level fusion and attention-guided fusion strategies, aiming to effectively exploit complementary information from different modalities within a unified latent space [117, 140, 204].

It should be noted, however, that structured clinical data exhibit substantial variability across centers in terms of availability, completeness, and recording standards. Issues such as missing data and modality absence may significantly affect model training and generalization performance [210]. Furthermore, multimodal learning may suffer from modality imbalance, where one modality dominates the optimization process, thereby limiting the effective utilization of others [211]. Consequently, while vision–structured clinical data fusion has demonstrated clear potential, its robustness under varying data quality conditions and degrees of modality completeness still requires more systematic evaluation.

Longitudinal Multimodal Joint Modeling

In the management and follow-up of chronic ocular diseases, diagnostic and intervention decisions often rely on the integrated analysis of information collected at multiple time points. Compared with single-visit assessments, longitudinal multimodal modeling seeks to jointly analyze fundus color images from different time points together with corresponding textual records, clinical indicators, or other auxiliary examinations, in order to capture the dynamic progression of disease [141, 212–214]. Such approaches typically treat the temporal dimension as an additional modeling axis, employing sequence modeling, temporal attention, or time-aware multimodal fusion mechanisms to align and jointly infer visual and non-visual information along the time axis [141, 213, 214]. In tasks such as diabetic retinopathy progression assessment, age-related macular degeneration (AMD) progression prediction, and glaucoma progression monitoring, longitudinal multimodal models have demonstrated potential advantages in trend identification, risk stratification, and early warning [141, 212–214]. However, longitudinal multimodal modeling imposes higher requirements on data completeness and consistency. Missing time points, absent modalities, and heterogeneity in clinical records within follow-up data may significantly affect model training and generalization performance [210]. In addition, modality imbalance in multimodal learning may weaken the effective collaboration among different information sources [211]. Consequently, compared with static multimodal fusion, longitudinal modeling is more dependent on standardized data construction, temporal external validation, and transparent reporting frameworks [197, 198].

Stage Summary and Methodological Boundaries

Ultimately, the transition into the multimodal artificial intelligence era establishes a critical inflection point in CFP analysis, effectively shifting the paradigm from "vision-driven perception" to "joint modeling of heterogeneous information". By incorporating language and structured clinical data, models demonstrate capabilities beyond unimodal approaches in result representation, risk stratification, and longitudinal assessment, thereby aligning automated analysis more closely with real-world clinical decision-making processes [117, 203, 204, 213, 214]. Simultaneously, this architectural leap relies on a fundamentally reshaped preprocessing infrastructure, where the robust standardization of non-image evidence – specifically advanced structured text normalization and self-supervised missing-value tabular imputation – serves as the mathematical prerequisite for coherent cross-modal alignment.

Nevertheless, this stage is characterized by clearly defined methodological boundaries. Multimodal models are highly sensitive to data alignment and quality, and their generalization across centers is typically more challenging than that of unimodal approaches [117, 210]. At the preprocessing level, the persistent sparsity, irregular sampling, and structural noise inherent to longitudinal electronic health records (EHRs) mean that sub-optimal data imputation or flawed prompt crafting can severely degrade downstream feature fusion. Furthermore, the complementary contributions of

different modalities and the precise sources of performance gains are not always readily interpretable, and modality imbalance may further diminish the benefits of joint modeling [140, 211]. In addition, existing studies still exhibit limitations in reproducibility, evaluation design, and reporting standards, which constrain direct comparisons across methods [197–199]. Consequently, multimodal methodologies remain in a phase where exploration and standardization advance in parallel, and their maturation in practical applications depends on more systematic data construction, rigorous heterogeneous preprocessing frameworks, and comprehensive clinical validation.

4.5. Summary

This chapter systematically reviews the methodological evolution of color fundus photography (CFP) analysis algorithms since the early 2000s, tracing a historical trajectory from knowledge-driven explicit modeling to data-driven convolutional representations, global contextual modeling, and ultimately multimodal collaborative intelligence. This technological paradigm shift does not represent a simplistic linear replacement of obsolete techniques, but rather a continuous, tri-axial realignment of data foundations, preprocessing paradigms, and modeling priorities engineered to reconcile the intrinsic constraints of each developmental milestone.

Methodologically, this historical evolution unfolds through successive paradigm-level reconfigurations. The inaugural transition from handcrafted morphological priors to inductive-biased convolutional networks transferred the feature-extraction burden to deep models, simultaneously restructuring preprocessing from rigid manual pixel tuning—such as heuristic contrast enhancement and masking—into scalable, automated data-engineering pipelines. This convolutional dominance subsequently yielded to global relational modeling represented by Vision Transformers, a shift that systematically overcame local receptive field constraints. Within this unimodal global paradigm, traditional explicit image enhancement became increasingly internalized through massive self-supervised pretraining, shifting the preprocessing axis toward architectural-level structural preparation, including hardware-aware patch tokenization and dynamic multi-resolution scaling. As pure visual modeling approached its performance ceiling, the frontier inevitably expanded toward multimodal joint architectures by embedding text-paired and electronic health record (EHR) integrated ocular cohorts. Consequently, the definition of preprocessing underwent a radical abstraction beyond the visual domain to encompass structured clinical text standardization and self-supervised missing-value tabular imputation, ultimately transitioning the analytical focus from the isolated image toward the entirety of robustly prepared clinical evidence.

Despite these substantial architectural advances, the current technological landscape remains bounded by profound, interlocking methodological tensions. A primary discord exists between model expressiveness and clinical generalizability, where severe performance degradation under multi-center and multi-device conditions reveals that deep networks still capitalize on distribution-specific statistical artifacts rather than invariant pathophysiological representations, underscoring the necessity for domain-agnostic preprocessing safeguards. This bottleneck is further compounded by a critical tension between automated precision and decision trustworthiness, where emergent cross-modal and foundation architectures introduce risks of hallucinated outputs and uncalibrated uncertainty propagation, vulnerabilities heavily amplified by upstream structural noise and unaligned cross-modal preprocessing synchronizations. Most fundamentally, a severe friction persists between theoretical algorithmic capacity and practical deployment constraints, as parameter-heavy systems impose prohibitive computational footprints. This operational reality firmly establishes efficiency-oriented preprocessing, token-level data management, and resource awareness as intrinsic engineering design constraints rather than post hoc empirical optimizations.

In conclusion, future breakthroughs in CFP analysis will not stem from the continuous stacking of increasingly complex model architectures, but from a systematic reconfiguration of its collective methodological foundations. Achieving robust cross-domain deployment, interrogable decision mechanisms, and resource-efficient clinical translation fundamentally demands the coordinated optimization of data lifecycles, rigorous preprocessing frameworks, standardized evaluation protocols, and algorithmic backbones. As the discipline transitions toward paradigm-level consolidation, establishing unified, reproducible, and clinically aligned evaluation frameworks constitutes an absolute prerequisite for unlocking the long-term clinical utility and technological sustainability of artificial intelligence in real-world ophthalmic workflows.

5. Conclusion and Future Outlook

5.1. Conclusion

This review has systematically charted the multi-dimensional landscape of Color Fundus Photography (CFP) analysis, decoding its technological trajectory through the continuous, tri-axial interplay of dataset evolution, preprocessing paradigms, and algorithmic frameworks.

Initially, the domain was anchored by localized clinical tasks, operating on small-scale, public diagnostic datasets (e.g., DRIVE, MESSIDOR) with sparse annotations. To address fundamental image variability within these tightly bounded cohorts, traditional preprocessing techniques relied heavily on handcrafted pixel-level transformations—such as global histogram equalization and localized contrast-limited adaptive augmentation (CLAHE)—which served as a vital pipeline to feeding knowledge-driven, hand-crafted algorithms. These early methodologies laid the foundational structural understandings for retinal geometric descriptors but were chronically vulnerable to brittle cross-dataset generalization.

Concurrently, the sudden transition into the deep convolutional era was fueled by a landmark consolidation and scaling of multi-disease data repositories (e.g., EyePACS, APTOS). This data explosion necessitated a programmatic shift in data preparation, introducing robust semantic data augmentation and automated quality control pipelines to mitigate sensor artifacts and class imbalances. Backed by these rigorous data engineering pipelines, convolutional neural networks (CNNs) institutionalized end-to-end representation learning and multi-scale feature aggregation, successfully elevating automated CFP analysis from macro image-level screening to precise pixel-level structural segmentation.

More recently, the ongoing paradigm shift has pushed the boundaries toward open-world foundation learning and heterogeneous evidence synthesis. In the unimodal visual domain, the emergence of million-scale pretraining datasets has catalyzed a decisive departure from specialized pipelines. Facilitated by advanced token-level interactions and linear-complexity tracking, Vision Transformers (ViTs), Vision Foundation Models (VFM), and State Space Models (SSMs) have effectively bypassed the localized inductive biases of CNNs, establishing a new performance ceiling capable of robust zero-shot downstream task adaptation.

At the contemporary frontier, the field has aggressively dismantled the systemic visual isolation inherent to unimodal systems. The data dimension has fundamentally evolved from isolated raw visual pixels into highly integrated, text-paired, and EHR-linked multi-modal registries (exemplified by advanced cross-modal frameworks like RET-CLIP, EyeCLIP, and DeepDR Plus). This data-dimension evolution has forced a paradigm shift in data preparation—transitioning from traditional spatial image enhancements to structured text standardization, automated prompt templates, and missing-value tabular imputation. Consequently, contemporary algorithmic frameworks have evolved from isolated visual representation to deep cross-modal semantic alignment and multi-source collaborative reasoning.

In synthesis, this comprehensive review reveals that the upper bound of clinical diagnostic performance in CFP analysis is no longer bounded strictly by pixel-resolution scaling or algorithmic parameter depth, but rather by the collaborative optimization across the entire life cycle of data curation, structural quality assurance, and multimodal context synthesis. Bridging the gap between benchmark-centric performance and real-world clinical deployment remains the ultimate milestone for the next generation of ophthalmic artificial intelligence.

5.2. Future Outlook

To further accelerate the transition of automated CFP analysis from theoretical benchmarks into safe, reliable, and holistic clinical deployment, future research must converge on multiple deeply interconnected, multi-dimensional frontiers.

Unified Multimodal Standardization and Missing-Value Robustness constitutes the primary imperative as the data dimension transitions from unimodal images to heterogeneous vision-language-EHR cohorts. The field currently suffers from acute non-standardization, siloed registries, and severe missingness in clinical variables, demanding rigorous benchmarks for multimodal data curation that focus on standardized text normalization for expert diagnostic reports and robust cross-modal alignment protocols. Methodologically, instead of relying on brittle heuristic imputations for tabular electronic health records, future architectures must integrate deep generative imputation and self-supervised masked modeling to natively handle highly incomplete clinical data streams without sacrificing diagnostic certainty.

This heterogeneous data alignment is inextricably linked to the need for High-Fidelity Localized Tokenization Balanced with Edge-Computing Preprocessing. While VFM and SSM variants offer unprecedented global contextual

reasoning, their intrinsic patch-based tokenization mechanisms naturally dilute fine-grained sensitivity to minute micro-pathological structures, such as early-stage microaneurysms or subtle drusen clusters. Conversely, feeding ultra-high-resolution fundus images directly into deep foundation backbones incurs prohibitive computational overhead. Future engineering must therefore develop joint pipelines where lightweight, hardware-aware preprocessing modules—such as localized region-of-interest cropping or automated high-pass contrast enhancement—work in synergy with hybrid, multi-granularity model architectures. Exploring token pruning, dynamic sparse attention, and tailored linear Mamba topologies is paramount to facilitating resource-constrained edge-device deployment in high-throughput community screening scenarios.

Beyond the refinement of baseline architectures, Generative Counterfactual Augmentation for Data-Scarce Ocular Pathologies represents a critical frontier to remedy the persistent data scarcity for rare ophthalmic diseases and specific systemic cardiovascular or renal manifestations in the fundus. Future paradigms should shift from basic spatial data augmentation toward state-of-the-art latent diffusion models (LDMs) capable of generating anatomically coherent, high-fidelity synthetic fundus photographs. Crucially, these generative frameworks should be deployed as tools for counterfactual evaluation. By synthesizing controllable, step-by-step lesion progressions on specific longitudinal patient backgrounds, researchers can build bias-free causal validation frameworks to systematically assess model fairness across diverse ethnic populations and rare clinical phenotypes.

Ultimately, the technical viability of these paradigms must be validated through Explainable Cross-Modal Synergy and Causal Clinical Alignment. Ophthalmic multimodal AI must transcend simplistic late-fusion heuristics or uninterpretable black-box token concatenation. Future research must prioritize the development of deeply aligned, cross-modal generative architectures—such as specialized ophthalmic Large Multimodal Models (LMMs)—capable of generating structured, clinically rigorous diagnostic rationales. This requires implementing explicit cross-attention mechanisms that anchor textual clinical tokens directly to pixel-level visual evidence. More importantly, future visual-clinical architectures should integrate causal graphical models to ensure that the alignment between ocular phenotypes and systemic risks reflects true pathological causation rather than superficial statistical correlations, thereby fostering absolute clinical trust in real-world decision-making workflows.

Declaration of generative AI and AI-assisted technologies in the writing process

During the preparation of this work, the author(s) used generative AI tools in order to check and improve the grammar and clarity of the text. After using this tool/service, the author(s) reviewed and edited the content as needed and take(s) full responsibility for the content of the published article.

Acknowledgments

The authors are grateful to the support of the Guangdong Key Disciplines Project (2024ZDJS137).

CRedit authorship contribution statement

Yongsheng Luo: Data curation, Formal analysis, Visualization, Writing – original draft, Writing – review & editing, Conceptualization. **Wengan He:** Data curation, Formal analysis, Visualization, Writing – original draft, Writing – review & editing, Supervision, Project administration, Conceptualization. **Wenhui Xu:** Data curation, Formal analysis, Visualization, Writing – original draft, Writing – review & editing. **Lihong Jiang:** Data curation, Formal analysis, Visualization, Writing – original draft, Writing – review & editing. **Fan Xiao:** Data curation, Writing – original draft. **Zhuohang Huang:** Data curation, Writing – original draft. **Yuanzhu Liang:** Data curation, Writing – original draft. **Jiayi Liu:** Data curation, Writing – original draft. **Yuxi Chen:** Data curation, Writing – original draft. **Yu Li:** Funding acquisition, Supervision, Project administration, Conceptualization.

A. Summary of the Dataset

Table 3: Summary of the Dataset

No.	Dataset	Size	Task	Annotation	Label	Year	Ref.
1	STARE	400	Vessel segmentation	Vessel contour	Pixel-level	2000	[13, 14]
2	DRIVE	40	Vessel segmentation	Vessel contour	Pixel-level	2004	[28]
3	Messidor	1.2K	DR grading, DME risk assessment	DR grade, DME risk	Image-level	2008	[15]
4	Messidor-2	1,748	DR grading, DME classification	Five-level DR grades, Presence of DME	Image-level	2014	[15, 215]
5	DIARETDB0	130	DR classification, lesion detection	MA, HE, EX, SE references, DR label	Point-level, Image-level	2006	[41, 42]
6	DIARETDB1	89	DR classification, lesion detection	MA, HE, EX, SE references, DR label	Polygon-level, Image-level	2007	[42, 43]
7	DIARETDB1 v2.1	89	DR classification, lesion detection	MA, HE, EX, SE references, DR label	Polygon-level, Image-level	2012	[216]
8	DRIONS-DB	110	ONH segmentation	OD contours	Pixel-level	2008	[217]
9	REVIEW	16	Vessel segmentation, width measurement	Vessel contour	Pixel-level	2008	[218]
10	ROC	100	MA detection	Location and radius of MA	Bounding box (circular)	2009	[58]
11	ORIGA	650	OD and OC segmentation	OC and OD contours, CDR, ISNT rule, disc size/tilt, RNFL defects, disc HE, PPA (α/β), disc notching	Image-level, Pixel-level	2010	[219]
12	CHASE_DB1	28	Vessel segmentation	Vessel contour	Pixel-level	2012	[44]
13	HRF (High-Resolution Fundus)	45	Vessel segmentation, OD localization	Vessel contours, OD location and diameter	Pixel-level, Bounding box-level (circular)	2013	[45]
14	ACHIKO-K	258	Glaucoma classification, OD and OC segmentation, pathological sign detection, longitudinal analysis	Glaucoma label, OC and OD contour, HE, ONH drusen; disc notching, PPA, optic nerve cupping, lamina cribrosa visibility, etc.	Image-level, Pixel-level	2013	[220]
15	RITE (derived from DRIVE)	40	Artery and vein segmentation	Artery and vein contours	Pixel-level	2013	[221]
16	e-optha	463	DR lesion segmentation	MA and EX contours	Pixel-level	2013	[215]
17	Drishti-GS	101	OD and OC segmentation, glaucoma classification	OC and OD contours, Presence of glaucoma	Pixel-level, Image-level	2014	[222]
18	Diabetic Retinopathy Detection (EyePACS/Kaggle)	88,696	DR grading	Five-level DR grades	Image-level	2015	[46]
19	Diabetic Retinopathy 2015 Data Colored Resized (derived from EyePACS)	35,126	DR grading	Five-level DR grades	Image-level	2015	[223]
20	FIRE (Fundus Image Registration Dataset)	129	Image registration	Corresponding control point pairs	Point-level	2017	[47]
21	DR HAGIS	39	Vessel segmentation	Vessel contours	Pixel-level	2017	[48]
22	IDRiD (Indian Diabetic Retinopathy Image Dataset)	516	Lesion segmentation, OD segmentation, fovea detection, DR grading; DME grading	MA, HE, EX, SE contours, OD contour, disc center, fovea localization, DR and DME grades	Image-level, Pixel-level, Point-level	2018	[16]
23	APTOS-2019 Blindness Detection	5,590	DR grading	Five-level DR grades	Image-level	2019	[49]

Table 3: Summary of the Dataset (continued)

No.	Dataset	Size	Task	Annotation	Label	Year	Ref.
24	Retinal Fundus Multi-disease Image Dataset (RFMiD)	3,200	Multi-disease classification	Normal, DR, glaucoma, and other diseases (46 classes)	Image-level	2019	[224]
25	OIA-ODIR	10,000	Multi-disease classification	Normal, DR, glaucoma, cataract, AMD, HR, myopia, and other diseases	Image-level	2019	[50]
26	Diabetic Retinopathy 224×224 Gaussian Filtered	3,662	DR grading	Five-level DR grades	Image-level	2019	[225]
27	Diabetic Retinopathy (resized)	35,126	DR grading	Five-level DR grades	Image-level	2019	[226]
28	Diabetic Retinopathy Diagnosis Dataset	1,505	DR classification	Presence of DR	Image-level	2019	[227]
29	AVRDB	100	Artery and vein segmentation	Artery and vein contours	Pixel-level	2019	[228]
30	RIM-ONE v1	169	Glaucoma grading, ONH segmentation	ONH contours, glaucoma grades	Pixel-level, Image-level	2011	[229]
31	RIM-ONE v2	455	OD segmentation	Disc contours	Pixel-level	2014	[229]
32	RIM-ONE v3	159	OD and OC segmentation	OD and OC contours	Pixel-level	2015	[229]
33	RIM-ONE DL	485	Glaucoma classification	Presence of glaucoma	Image-level	2020	[229]
34	IOSTAR	30	Vessel segmentation	Vessel contours	Pixel-level	2015	[230]
35	RC-SLO	40	Vessel segmentation	Vessel contours	Pixel-level	2015	[230]
36	KORA-S4	Not publicly available (2,840 participants)	AMD grading	AMD grades	Image-level	2016	[231]
37	REFUGE	1,200	Glaucoma classification, OD and OC segmentation	Presence of glaucoma, OD and OC contours, fovea location	Image-level, Pixel-level	2018	[232]
38	LAG	5,824	Glaucoma classification	Presence of glaucoma, attention maps	Image-level, Attention-level	2019	[233]
39	G1020	1,020	Glaucoma classification, OD and OC segmentation, CDR computation, neuroretinal rim analysis	Glaucoma labels, OD and OC contours, OD bounding box; vertical CDR, neuroretinal rim in four quadrants	Image-level, Pixel-level, Bounding box-level	2020	[234]
40	ADAM	1,200	AMD classification, OD and lesion segmentation	Presence of AMD, OD contours, fovea coordinates, five lesion contours	Image-level, Pixel-level	2020	[57]
41	Hypertension & Hypertensive Retinopathy	1,424	HR classification	Presence of HR	Image-level	2020	[235]
42	Diabetic Retinopathy Balanced (derived from Diabetic Retinopathy (resized))	34,792	DR grading	Five-level DR grades	Image-level	2020	[236]
43	FIVES	800	Vessel segmentation, multi-disease classification, image quality assessment	Vessel contours, disease labels (healthy, AMD, DR, glaucoma), image quality scores (illumination/color distortion, blur, low contrast)	Pixel-level, Image-level	2021	[237]
44	Predicting Human Eye Diseases	601	Multi-disease classification	Normal, cataract, glaucoma, and other diseases	Image-level	2021	[238]
45	TREND Database	82	Vessel segmentation, image quality assessment	Vessel contours, image quality grades, clinical information	Pixel-level, Image-level	2021	[62]

Table 3: Summary of the Dataset (continued)

No.	Dataset	Size	Task	Annotation	Label	Year	Ref.
46	Eye Diseases Classification (derived from IDRiD, Ocular Recognition, HRF, etc.)	4,217	Multi-disease classification	Normal, DR, cataract, glaucoma	Image-level	2021	[239]
47	ODIR5K Classification (derived from OIA-ODIR)	6,393	Multi-disease classification	Normal, DR, glaucoma, cataract, AMD, HR, myopia, and other diseases	Image-level	2021	[240]
48	Deep-learning-based Segmentation of Fundus Photographs	Segmentation: 369; Classification: 287	Subretinal fluid segmentation, CSC classification	SRF contours, Presence of CSC	Pixel-level, Image-level	2021	[241]
49	Brasil Glaucoma BrG	2,000	Glaucoma classification, OD and OC segmentation	Presence of Glaucoma, OD and OC contours	Image-level, Pixel-level	2021	[242]
50	SMDG-19 (Standardized Multi-Channel Dataset for Glaucoma)	Fundus: 12,449; OCT: 80	Glaucoma classification, vessel segmentation, OD and OC segmentation	Glaucoma labels, vessel contours, OD and OC contours, clinical data, OCT-based OD and OC boundaries	Image-level, Pixel-level	2023	[18]
51	Retinal Fundus Image 50k	57,110	Multi-disease classification	Normal, cataract, DR, glaucoma, HR, myopia, AMD	Image-level	2024	[243]
52	Fundus Glaucoma Detection Data (derived from SMDG-19)	17,242	Glaucoma classification	Presence of glaucoma	Image-level	2023	[244]
53	Ocular Toxoplasmosis Fundus Images Dataset	412	Toxoplasmosis classification; lesion segmentation	Healthy, active, inactive lesions; lesion contours	Image-level; Pixel-level	2023	[245]
54	Retina Blood Vessel Dataset	100	Vessel segmentation	Vessel contours	Pixel-level	2023	[246]
55	DeepDRiD	2,000	DR grading; image quality assessment	Five-level DR grades; quality scores; clinical information	Image-level	2022	[247]
56	Eye Disease Image Dataset	5,318	Multi-disease classification	DR, glaucoma, high myopia, etc. (10 classes)	Image-level	2024	[248]
57	Evaluation benchmark for natural robustness evaluation of retinal vessel segmentation models (derived from DRIVE, STARE, and CHASE_DB1)	46,750	Vessel segmentation	Vessel contours	Pixel-level	2024	[249]
58	Diagnosis of Diabetic Retinopathy	5,556	DR classification	Presence of DR	Image-level	2024	[250]
59	Fundus Image Dataset for Retinopathy of Prematurity (ROP)	1,099	ROP grading	Five-level ROP grades	Image-level	2024	[251]
60	Fundus-AVSeg	100	Vessel segmentation	Vessel contours	Pixel-level	2024	[252]

Table 3: Summary of the Dataset (continued)

No.	Dataset	Size	Task	Annotation	Label	Year	Ref.
61	AIROGS (Artificial Intelligence for Robust Glaucoma Screening)	113,893	Glaucoma grading	Referable glaucoma, non-referable glaucoma, ungradable	Image-level	2024	[51]
62	PAPILA	488	Glaucoma classification; OD and OC segmentation	Presence of glaucoma; OD and OC contours	Image-level; Pixel-level	2022	[253]
63	GAMMA (Glaucoma Grading from Multi-Modality Images Challenge)	300 pairs (fundus + OCT)	Glaucoma grading; OD and OC segmentation; fovea localization	Normal, early glaucoma, progressive glaucoma; fovea coordinates; OD and OC contours	Image-level; Pixel-level; Point-level	2022	[52]
64	LMOD	Multi-modal (surgical: 2,256; OCT: 3,859; SLO: 10,000; eye photos: 2,432; fundus: 3,386)	Anatomical recognition; disease diagnosis; visual-language question answering	Multi-source annotations including anatomical structures, lesion localization, free-text descriptions, disease grading, biomarkers	Image-level; Pixel-level; Bounding box-level; Text-level	2025	[17]
65	NTUH-Hsinchu Glaucoma Dataset	1,155	Glaucoma grading; CDR and RNFL prediction	Normal, pre-perimetric glaucoma, glaucoma; demographic data	Image-level	2022	[254]
66	OCTA-Fundus-DR	222 (111 OCTA + 111 fundus)	DR grading	No DR, mild DR, moderate DR	Image-level	2023	[53]
67	FundusTuning-CN (paired with ODIR-5K)	6,393 images (100k text instructions)	Visual question answering; visual dialogue	Image labels; diagnostic, treatment, and prevention text	Image-level; Text-level	2024	[34]
68	SynFundus-1M	1,000,000	Foundation model pretraining; disease diagnosis	Natural language diagnostic descriptions; region readability labels	Image-level; Text-level	2023	[20]
69	Eyecare-100K	102,000 image-text pairs	Visual question answering; report generation; diagnosis and grading; lesion localization	Classification/grading labels; QA pairs	Image-level; Text-level	2025	[19]
70	EyeCLIP Pretraining Data	2,777,593 images; 11,180 reports	Vision-language pretraining	Mostly unlabeled images; angiography reports with structured keywords	Image-level; Text-level	2024	[35]
71	RETFound Pretraining Data	Fundus: 904,170; OCT: 736,442	Retinal foundation model pretraining	Unlabeled	None	2023	[54]
72	VisionFM Pretraining Data	3,396,918	General ophthalmic foundation model pretraining	Unlabeled	None	2023	[55]
73	ACRIMA	705	Glaucoma classification	Presence of glaucoma	Image-level	2021	[255]
74	Chaksu	1,345	OC and OD segmentation; glaucoma classification	Presence of glaucoma; OC and OD boundaries	Pixel-level; Image-level	2022	[256]

B. Early-Stage Fundus Datasets Before 2014

Table 4: Early-Stage Fundus Datasets (Before 2014)

No.	Dataset	Source (Centers)	Source (Country / Institution)	Acquisition Device	Resolution	Disease Coverage	Limitations	Ref
1	STARE	Single-center	USA (UCSD, California)	TopCon TRV-50 fundus camera	605 × 700	Vessel-related	Low resolution, subjective annotations, limited sample size	[13, 14]
2	Messidor	Multi-center	France (Lariboisière Hospital Paris; St Étienne Medical Faculty; LaTIM-CHRU Brest)	Topcon TRC NW6 fundus camera with 3CCD video camera	1440×960; 2240×1488; 2304×1536	DR and DME	Large resolution variation, limited lesion annotations	[15]
3	Messidor-2	Multi-center	France (Lariboisière Hospital Paris; St Étienne Medical Faculty; LaTIM-CHRU Brest; Brest University Hospital)	Topcon TRC NW6	1440×960; 2240×1488; 2304×1536	DR and DME	Class imbalance; limited population diversity	[15, 215]
4	DRIVE	Single-center	Netherlands	Canon CR5	768 × 584	Vessel-related	limited sample size, limited disease types	[28]
5	DIARETDB0	Single-center	Finland (Kuopio University Hospital)	Not reported	1500 × 1152	DR	limited sample size, inconsistent annotations, variable image quality, limited population diversity	[41, 42]
6	DIARETDB1	Single-center	Finland (Kuopio University Hospital)	ZEISS FF 450plus with Nikon F5 digital camera	1500 × 1152	DR	limited sample size, inconsistent annotations, variable quality, limited population diversity	[42, 43]
7	DRIONS-DB	Single-center	Spain (Miguel Servet Hospital)	Not reported	600 × 400	OD-related	limited sample size, limited annotation diversity	[217]
8	ROC	Multi-center	NR	Topcon NW100, NW200; Canon CR5-45NM	768×576; 1058×1061; 1389×1383	MA-related	Heterogeneous image quality, cross-device variability	[58]
9	CHASE_DB1	Single-center	UK (London)	Nidek NM-200-D fundus camera	1280 × 960	Vessel-related	Uneven illumination, low vessel-background contrast, central vessel reflex in arterioles, limited sample size	[44]
10	e-optha	Multi-center	France (OPHDIA network)	Not reported	1440×960 to 3504×2336	DR-related lesions	Inconsistent resolution, limited sample size	[215]
11	HRF (High-Resolution Fundus)	Single-center	Germany (University of Erlangen)	Canon CR-1	3504 × 2336	Vessel- and OD-related	Limited sample size, limited acquisition diversity	[45]
12	RITE	Single-center	Netherlands	Canon CR5	768 × 584	Vessel-related	Low resolution, limited sample size, limited disease types	[221]
13	Drishti-GS1	Single-center	India (Aravind Eye Hospital)	Not reported	2896 × 1944	Glaucoma	Limited sample size, limited disease types	[222]
14	ORIGA	Single-center	Singapore Eye Research Institute	Not reported	Not reported	Glaucoma	Limited sample size, limited annotation diversity	[219]
15	ACHIKO-K	Single-center	South Korea (Asan Medical Center)	Nikon D80, D90	640×480; 2144×1424; 3216×2136	Glaucoma	Limited sample size, limited population diversity	[220]
16	REVIEW	Single-center	UK (Sunderland Eye Infirmary)	Canon 60UV film camera; Zeiss fundus camera; JVC 3CCD camera	Multiple (3584×2438, etc.)	Vessel-related	Limited sample size, partial vessel annotation (not full network)	[218]
17	RIM-ONE v1	Multi-center	Spain	Nidek AFC-210 with Canon EOS 5D Mark II	2144 × 1424	Glaucoma	Limited dataset size, limited population diversity	[229]
18	RIM-ONE v2	Multi-center	Spain	Nidek AFC-210 with Canon EOS 5D Mark II	2144 × 1424	Glaucoma	Limited dataset size, limited population diversity	[229]

Table 4: Early-Stage Fundus Datasets (Before 2014) (continued)

No.	Dataset	Source (Centers)	Source (Country / Institution)	Acquisition Device	Resolution	Disease Coverage	Limitations	Ref
19	DiaRetDB1 v2.1	Multi-center	Finland	Not reported	Not reported	DR	Limited dataset size, not strictly pixel-level annotations	[216]

C. Mid-Stage Fundus Datasets (2015–2020)

Table 5: Mid-Stage Fundus Datasets (2015–2020)

No.	Dataset	Source (Centers)	Source (Country / Institution)	Acquisition Device	Resolution	Disease Coverage	Limitations	Ref.
1	Diabetic Retinopathy 2015 Data Colored Resized (derived from DR Detection)	Multi-center	EyePACS	Not reported	224 × 224	DR	Low image resolution	[223]
2	Diabetic Retinopathy Detection (EyePACS/Kaggle)	Multi-center	EyePACS	Not reported	Multi-resolution	DR	Cross-device variability; image artifacts; defocus; under/over-exposure	[46]
3	DR HAGIS	Multi-center	UK (NHS)	Canon CR DGI; Topcon TRC-NW6s; TRC-NW8	Multiple (4752×3168, etc.)	Vessel-related	Limited sample size; no healthy samples; single-expert annotation	[48]
4	FIRE	Single-center	Greece (Papageorgiou Hospital)	Nidek AFC-210 fundus camera	2912 × 2912	Non-disease-oriented	Limited sample size	[47]
5	IDRiD	Single-center	India (Sushrusha Eye Clinic)	Kowa VX-10a fundus camera	4288 × 2848	DR and DME	Limited sample size; single-source data	[16]
6	APTOS-2019 Blindness Detection	Multi-center	India (Aravind Eye Care System)	Not reported	Multi-resolution	DR	Only image-level DR grading; lack of lesion-level annotations	[49]
7	Diabetic Retinopathy (resized)	Multi-center	EyePACS	Not reported	1024 × 1024	DR	Resizing may degrade fine lesion details	[226]
8	Diabetic Retinopathy 224×224 Gaussian Filtered	Multi-center	EyePACS	Not reported	224 × 224	DR	Gaussian filtering and resizing may cause detail loss	[225]
9	Diabetic Retinopathy Diagnosis Dataset	Not reported	Not reported	Not reported	Multi-resolution	DR	Lack of disease labels	[227]
10	OIA-ODIR	Multi-center	China (Shangong Medical Technology)	Canon, Zeiss, Kowa, etc.	Multi-resolution	Multi-disease (normal, DR, glaucoma, cataract, AMD, HR, myopia, etc.)	Class imbalance; cross-device variability	[50]
11	RFMiD	Single-center	India (Sushrusha Eye Clinic)	Topcon OCT-2000; Kowa VX-10; Topcon TRC-NW300	2144 × 1424; 4288 × 2848; 2048 × 1536	Multi-disease (46 diseases)	Cross-device variability; inconsistent resolution	[224]
12	AVRDB	Single-center	Pakistan (AFIO)	Topcon TRC-NW8	1504 × 1000	Vessel-related	Extremely limited sample size; single-region population; no disease grading	[228]
13	RIM-ONE DL	Multi-center	Spain	Nidek AFC-210 fundus camera with Canon EOS 5D Mark II	Not reported	Glaucoma	Limited population diversity; no glaucoma severity grading	[229]
14	Hypertension & Hypertensive Retinopathy	Not reported	Not reported	Not reported	800 × 800	HR	Lack of dataset description; no severity grading	[235]
15	Diabetic Retinopathy Balanced (derived from Diabetic Retinopathy resized)	Multi-center	EyePACS	Not reported	512 × 512	DR	Resizing may cause detail loss	[236]
16	REFUGE	Multi-center	Spain (Granada)	Zeiss Visucam 500; Canon CR-2	2124×2056; 1634×1634	Glaucoma	Large resolution variation; low proportion of glaucoma samples	[232]
17	G1020	Single-center	Germany (private clinic)	Not reported	1944×2108 to 2426×3007	Glaucoma	Single-center data; limited diversity	[234]

Table 5: Mid-Stage Fundus Datasets (2015–2020) (continued)

No.	Dataset	Source (Centers)	Source (Country / Institution)	Acquisition Device	Resolution	Disease Coverage	Limitations	Ref.
18	LAG	Single-center	China (Beijing Tongren Hospital)	Not reported	500×500	Glaucoma	Single-center data; limited generalizability; no pixel-level annotation	[233]
19	KORA-S4	Single-center	Germany (Augsburg region)	Topcon TRC-NW5S	768×576	AMD	Limited ethnic diversity; lack of longitudinal data	[231]
20	ADAM	Single-center	China (Zhongshan Ophthalmic Center)	Zeiss Visucam 500; Canon CR-2	2124×2056 ; 1444×1444	AMD	Imbalanced subtype distribution	[57]
21	IOSTAR	Multi-center	China and Netherlands	Scanning Laser Ophthalmoscopy	1024×1024	Vessel-related	Limited sample size; high acquisition cost	[230]
22	RC-SLO	Multi-center	China and Netherlands	Scanning Laser Ophthalmoscopy	360×320	Vessel-related	Complex image conditions (artifacts, crossings, reflections)	[230]
23	RIM-ONE v3	Multi-center	Spain	Nidek AFC-210 fundus camera with Canon EOS 5D Mark II	2144×1424	Glaucoma	Limited sample size; limited population diversity	[229]

D. Recent Stage Fundus Datasets (2021–Present)

Table 6: Recent Stage Fundus Datasets (2021–Present)

No.	Dataset	Source (Centers)	Source (Country / Institution)	Acquisition Device	Resolution	Disease Coverage	Limitations	Ref.
1	FIVES	Single-center	China (Second Hospital, University)	Affiliated Zhejiang Topcon TRC-NW8 fundus camera	2048 × 2048	Multi-disease (AMD, DR, glaucoma)	Limited population diversity; single acquisition setting	[237]
2	Predicting Human Eye Diseases	Not reported	Not reported	Not reported	2464 × 1632	Multi-disease (cataract, glaucoma)	Unclear data source; limited sample size; uncertain annotation quality; narrow disease spectrum	[238]
3	TREND Database	Single-center	Montenegro (University of Montenegro)	MiS HORUS Scope DEC 200	2560 × 1920	Non-disease-oriented	Limited sample size; only young healthy subjects; limited population diversity	[62]
4	eye_diseases_classification (derived from IDRiD, Oculur recognition, HRF etc.)	Multi-center	Not reported	Not reported	Multi-resolution	Multi-disease (DR, cataract, glaucoma, normal)	Heterogeneous sources; inconsistent annotation standards	[239]
5	ODIR5K_Classification	Multi-center	China (487 hospitals across 26 provinces)	Not reported	224 × 224	Multi-disease (DR, glaucoma, cataract, AMD, hypertension, myopia, etc.)	Resolution reduction may cause detail loss; class imbalance; no pixel-level annotations	[240]
6	Deep-learning-based Segmentation of Fundus Photographs (CSCR)	Single-center	South Korea (Aerospace Medical Center)	Not reported	256 × 256	Single disease focus (CSC)	Limited sample size; weak annotation characteristics	[241]
7	Brasil Glaucoma (BrG)	Multi-center	Brazil	Welch Allyn 11820 ophthalmoscope	400 × 400	Single disease focus (glaucoma)	Single device; low resolution; no disease stage annotation	[242]
8	SMDG-19	Multi-center	Not reported	Not reported	512 × 512	Single disease focus (glaucoma)	Class imbalance; inconsistent annotation quality	[18]
9	Fundus Dataset	Multi-center	Not reported	Not reported	1596×990; 3680×3288	Multi-disease (DR, glaucoma, cataract, AMD, hypertension, myopia, etc.)	Unclear data source; insufficient dataset description	[257]
10	Retinal Fundus Image 50K	Multi-center	Not reported	Not reported	512–1024	Multi-disease (DR, glaucoma, cataract, AMD, hypertension, myopia)	Unclear source; class imbalance	[243]
11	Fundus Glaucoma Detection Data (PyTorch format, derived from SMDG-19)	Multi-center	Not reported	Not reported	512 × 512	Single disease focus (glaucoma)	Class imbalance; inconsistent annotation quality	[244]
12	Ocular Toxoplasmosis Fundus Images	Multi-center	Paraguay (Hospital de Clínicas; Pediatric Hospital)	ZEISS VISUCAM 500; Pictor Plus-Portable Ophthalmic Camera	2124×2056; 1536×1152	Single disease focus (toxoplasmosis)	Limited sample size; limited diversity; class imbalance	[245]
13	Retina Blood Vessel Dataset	Multi-center	Not reported	Not reported	512 × 512	Multi-disease (DR, AMD)	Low resolution; limited sample size	[246]
14	Eye Disease Image Dataset	Multi-center	Bangladesh	Topcon TL-211; TRC-50DX	2004 × 1690	Multi-disease (DR, glaucoma, macular scar, optic disc edema, CSC, retinal detachment, retinitis pigmentosa, myopia)	Majority augmented data; regional bias	[248]

Table 6: Recent Stage Fundus Datasets (2021–Present) (continued)

No.	Dataset		Source (Centers)	Source (Country / Institution)	Acquisition Device	Resolution	Disease Coverage	Limitations	Ref.
15	Evaluation benchmark for natural robustness evaluation of retinal vessel segmentation models (derived from DRIVE, STARE, and CHASE_DB1)		Multi-center	Not reported	Not reported	Multiple	Multi-disease (hypertension, glaucoma)	Inconsistent resolution; limited DR, diversity	[249]
16	ROP Dataset		Single-center	China (Shenzhen Eye Hospital)	RetCam; SW-8000; Nautilus system	512 × 512	Single disease focus (ROP)	Class imbalance	[251]
17	Diagnosis of Diabetic Retinopathy		Not reported	Not reported	Not reported	224 × 224	Single disease focus (DR)	Lack of lesion-level annotations	[250]
18	Fundus-AVSeg		Single-center	China (Shenzhen Eye Hospital)	ZEISS VISUCAM200; Canon fundus cameras	2656×1992; 1280×1280	Multi-disease (DR, AMD, glaucoma)	No disease labels; limited clinical applicability	[252]
19	AIROGS		Multi-center	USA (500 centers)	Canon, Topcon, Nidek, etc.	120–1024	Multi-disease (DR, AMD, glaucoma)	Geographic bias; domain shift between training and testing	[51]
20	PAPILA		Single-center	Spain	Topcon TRC-NW400	2576 × 1934	Single disease focus (glaucoma)	Missing clinical variables; class imbalance	[253]
21	GAMMA		Single-center	China (Zhongshan Ophthalmic Center)	Topcon OCT; Kowa; TRC-NW400	Multi-modal	Single disease focus (glaucoma)	Limited population diversity	[52]
22	LMOD		Multi-center	Not reported	Not reported	Multi-resolution	Multi-disease (glaucoma, macular hole, cataract, DR, among others)	Incomplete modality coverage; potential bias	[17]
23	NTUH-Hsinchu Glaucoma Dataset		Single-center	China (NTUH Hsinchu Branch)	Zeiss VISUCAM 524	1620 × 1440	Single disease focus (glaucoma)	Limited sample size; demographic imbalance	[254]
24	OCTA-Fundus-DR		Single-center	India	Centervue Eidon; Optovue OCTA	Multi-modal	Single disease focus (DR)	Limited sample size	[53]
25	FundusTuning-CN (used in conjunction with ODIR-5K)		Single-center	China (Beijing Tongren Hospital)	Not reported	Multi-resolution	Multi-disease (DR, AMD, glaucoma, myopia, cataract)	Non-clinical-grade annotations; limited label consistency	[34]
26	SynFundus-1M		Multi-center	China	Not reported	Multi-resolution	Multi-disease (DR, AMD, optic nerve abnormalities, chorioretinal diseases, degenerative myopia, DME, epiretinal membrane, glaucoma, hypertensive retinopathy, pathological myopia, RVO)	Noisy labels (AI-generated); limited rare cases	[20]
27	Eyecare-100K		Multi-center	Global	Not reported	Multi-resolution	Multi-disease (common fundus diseases)	Modality imbalance; LLM-generated text may introduce hallucination	[19]
28	EyeCLIP Data	Pretraining	Multi-center	China and global datasets	Multiple devices	Multi-resolution	Multi-disease (common ocular diseases and 17 rare diseases)	Text generation noise; long-tail scarcity; missing systemic labels	[35]
29	RETFund Data	Pretraining	Single-center	UK (Moorfields Eye Hospital)	Topcon; Optos; Heidelberg	Multi-resolution	Multi-disease (DR, glaucoma, AMD, among others)	Limited population diversity; limited modalities	[54]
30	VisionFM Data	Pretraining	Multi-center	Global (26 countries)	Multiple devices	Not reported	Multi-disease (DR, glaucoma, AMD, cataract, myopia, RVO, RD, HR)	Synthetic data artifacts; loss of 3D information; limited rare disease coverage	[55]

Table 6: Recent Stage Fundus Datasets (2021–Present) (continued)

No.	Dataset	Source (Centers)	Source (Country / Institution)	Acquisition Device	Resolution	Disease Coverage	Limitations	Ref.
31	ACRIMA	Single-center	Spain	Not reported	178–1420	Single disease focus (glaucoma)	Limited sample size; lack of detailed annotations	[255]
32	Chaksu	Single-center	India	Mobile fundus cameras	Multiple	Single disease focus (glaucoma)	Limited population diversity	[256]

E. Comprehensive Summary of Preprocessing Methods for Fundus Color Images

Table 7: Comprehensive Summary of Preprocessing Methods for Fundus Color Images

No.	Category	Method	Principle	Advantages	Limitations	References
1	Traditional preprocessing methods	Contrast (HE)	enhancement	Adjusts the image histogram to make gray-level distribution more uniform	Enhances overall image contrast	May cause grayscale distortion and detail loss [73]
2	Traditional preprocessing methods	Contrast (AHE)	enhancement	Adaptively computes histograms in local regions	Enhances local contrast	Over-amplifies noise in homogeneous regions [73]
3	Traditional preprocessing methods	Contrast (CLAHE)	enhancement	Limits local histogram contrast and interpolates results	Suppresses over-enhancement and stabilizes local contrast improvement	Depends on parameter settings [73]
4	Traditional preprocessing methods	Contrast (ESIHE spatial histogram equalization)	enhancement	Optimizes clipping threshold to balance gray-level stretching	Improves adaptability to low exposure and suppresses noise	Limits contrast enhancement range [258]
5	Traditional preprocessing methods	Contrast (Rayleigh CLAHE)	enhancement distribution	Dynamically adjusts clipping threshold based on Rayleigh distribution	Enhances illumination adaptability while preserving color and reducing artifacts and noise amplification	Depends on parameter settings [12, 75]
6	Traditional preprocessing methods	Contrast (Channel extraction)	enhancement	Extracts the most informative color channel	Focuses on key information and simplifies processing, improving lesion discriminability	May lose multispectral information [154]
7	Traditional preprocessing methods	Contrast (Normalization)	enhancement	Standardizes brightness and color distribution	Reduces imaging variation and unifies data scale	Parameter-dependent and difficult to eliminate complex noise [79]
8	Traditional preprocessing methods	Brightness (Random Brightness Adjustment, RBA)	adjustment	Randomly adjusts global brightness	Enhances illumination diversity and robustness	May cause feature distortion and ignore spatial variation, leading to local information loss [78]
9	Traditional preprocessing methods	Brightness (Hue Saturation Value, HSV)	adjustment	Adjusts hue and saturation distribution	Reduces color bias and enhances regional contrast	May weaken bright lesions or marker features [76]
10	Traditional preprocessing methods	Brightness (Iterative Robust Homomorphic Surface Fitting, IRHSF)	adjustment	Separates illumination and reflectance components, with channel-wise correction to remove wavelength-dependent attenuation	Suppresses illumination interference and enhances structural stability	May introduce reflectance estimation bias [77]
11	Traditional preprocessing methods	Smoothing & denoising – spatial filtering – linear (Mean filter)		Replaces central pixel with average gray value of neighborhood	Efficiently reduces Gaussian noise with low computational cost	Blurs vessels and lesion edges [79]
12	Traditional preprocessing methods	Smoothing & denoising – spatial filtering – linear (Gaussian filter)		Applies distance-weighted averaging for smoothing	Robust to uniform noise	Weakens contrast of fine structures such as vessels [79]
13	Traditional preprocessing methods	Smoothing & denoising – spatial filtering – linear (Wiener filter)		Dynamically adjusts filter coefficients based on minimum mean square error	Balances denoising and deblurring while preserving details	Strongly depends on noise power estimation [79, 81]
14	Traditional preprocessing methods	Smoothing & denoising – spatial filtering – nonlinear (Median filter)		Sorts neighborhood values and replaces center with median	Effectively removes salt-and-pepper noise while preserving edges	Weak for Gaussian noise; may damage details at high noise density [12, 22]

Table 7: Comprehensive Summary of Preprocessing Methods for Fundus Color Images (continued)

No.	Category	Method	Principle	Advantages	Limitations	References
15	Traditional pre-processing methods	Smoothing & denoising – spatial filtering – nonlinear (Weighted median filter)	Assigns weights to neighborhood pixels and replaces center with weighted median after removing extremes	Better preservation of retinal structures and effective salt-and-pepper noise removal	May lose fine structures at high noise density; weak for Gaussian noise; increased complexity with larger windows	[12, 259]
16	Traditional pre-processing methods	Smoothing & denoising – spatial filtering – nonlinear (Adaptive median filter)	Dynamically adjusts filtering window size	Effective denoising while preserving details under high noise density	Enlarged window causes blurring under high noise density	[12, 82]
17	Traditional pre-processing methods	Smoothing & denoising – spatial filtering – nonlinear (Anisotropic diffusion filter)	Controls diffusion based on image gradient; denoises flat regions while preserving edges	Removes noise while preserving edges and details; improves uneven illumination	Depends on parameter settings	[12]
18	Traditional pre-processing methods	Smoothing & denoising – frequency filtering (Gabor filter)	Uses Gaussian-modulated sinusoidal functions to extract directional texture features	Enhances vessel directional features	Depends on parameter settings	[154]
19	Traditional pre-processing methods	Smoothing & denoising – Stationary Wavelet Transform denoising	Uses translation-invariant multi-scale wavelet decomposition without downsampling and threshold reconstruction	Reduces translation artifacts and preserves structural continuity	Improper threshold selection may weaken fine vessels	[87]
20	Traditional pre-processing methods	Structure & edge enhancement (Single-scale Hessian eigenvalue analysis)	Computes Hessian eigenvalues to enhance ridge-like vessel structures	Improves vessel-background contrast without complex parameter tuning	Weak response to low-contrast vessels; cannot distinguish noise from vessels; affected by illumination and pathology	[90]
21	Traditional pre-processing methods	Structure & edge enhancement (Emboss)	Simulates embossed effect using grayscale gradient	Intuitively visualizes spatial structure	Produces pseudo-edges and reduces real details	[91]
23	Traditional pre-processing methods	Structure & edge enhancement (Laplacian of Gaussian, LoG)	Combines Gaussian smoothing with second-order derivative for edge detection	Improves edge localization accuracy	Sensitive to noise; prone to double edges	[69]
24	Traditional pre-processing methods	Structure & edge enhancement (Canny operator)	Uses gradient computation and non-maximum suppression for edge detection	Produces continuous and refined edges	Threshold-dependent; unstable for weak edges	[69, 260]
25	Traditional pre-processing methods	Combination methods (Morphological reflection suppression, Wiener filtering, contrast consistency enhancement, dual-threshold strategy)	Applies morphological reflection suppression, homomorphic filtering, and Wiener filtering to correct illumination and noise; enhances vessel continuity using contrast consistency and dual-threshold strategy	Addresses uneven illumination and low contrast; unsupervised adaptability; balances denoising and detail preservation; computationally efficient	Parameter-dependent; limited performance on severe pathology; weak for non-Gaussian noise; may cause local imbalance under extreme illumination	[261]
26	Traditional pre-processing methods	Combination methods (Gamma correction and CLAHE)	Combines gamma correction and CLAHE to balance illumination and enhance low-light details	Low computational cost; suitable for large-scale processing; avoids color distortion; improves low-light visibility	Fixed gamma limits adaptability; ineffective for extreme blur or noise; limited vessel/lesion enhancement	[93]
27	Traditional pre-processing methods	Combination methods (Illumination correction, Mahalanobis distance discrimination, and global spatial entropy-based contrast enhancement)	Based on scattering imaging model; integrates illumination correction, Mahalanobis discrimination, and contrast enhancement for joint optimization	Solves uneven illumination, low contrast, and color distortion; enhances fine vessels and lesions; strong generalization	Depends on threshold selection; may lose foreground in very low contrast; computationally complex	[262]
28	Traditional pre-processing methods	Combination methods (NLM filtering and CLAHE)	Uses NLM to suppress Gaussian noise while preserving microaneurysms, then applies CLAHE for contrast enhancement	Effective for microaneurysm detection; simple pipeline	Depends on channel selection; weak for multiplicative speckle noise; improper CLAHE parameters may cause over-enhancement	[97]

Table 7: Comprehensive Summary of Preprocessing Methods for Fundus Color Images (continued)

No.	Category	Method	Principle	Advantages	Limitations	References
29	Traditional pre-processing methods	Combination methods (ES-BM3D, CLAHE and coherence enhancement)	Applies ES-BM3D for denoising, CLAHE for contrast enhancement, and coherence enhancement for vessel continuity	Performs well under mixed noise; preserves vessel details and continuity	Sensitive to parameters; poor adaptability to severe pathology	[98]
30	Traditional pre-processing methods	Combination methods (Structure-adaptive filtering (SAF) and mathematical morphology (MM))	Combines guided filtering and coherence-enhancing diffusion; enhances vessels via morphological closing and removes background noise	Effective for vessels of different scales; suitable for low-contrast images	Parameter-dependent; limited performance on pathological images	[263]
31	Traditional hybrid preprocessing methods	Combination methods (PPB, NLM, SVD, and GLM)	Combines PPB and NLM for denoising; uses SVD and GLM to enhance vessel segmentation	Strong mixed-noise suppression; preserves fine vessels; high segmentation accuracy	Long iterative process; depends on noise model; weak robustness under extreme illumination	[99]
32	Traditional hybrid preprocessing methods	Combination methods (Median filtering, matched filter/PSO+matched filter/filtered FDOG)	Uses median filtering for denoising; PSO optimizes matched filters (MF or MF-FDOG) for vessel enhancement	Automatic parameter optimization; improves detection of fine vessels	Poor performance for low-contrast, broken, or extremely thin vessels	[95]
33	Traditional hybrid preprocessing methods	Combination methods (Gamma correction, CLAHE, Gaussian/Median filtering)	Multi-stage pipeline for brightness and contrast optimization followed by smoothing	Significantly improves contrast and detail visibility	Limited enhancement for fine vessels; parameter-dependent; slight edge blurring; weak robustness for low-quality images	[94]
34	Traditional hybrid preprocessing methods	Combination methods (NAFSM/BM3D and HE/AHE/CLAHE/ESIHE)	Combines denoising (NAFSM/BM3D) with histogram-based contrast enhancement	Strong denoising and improved low-contrast visibility	Complex pipeline; fixed parameters; lacks adaptability	[96]
35	Traditional hybrid preprocessing methods	Combination methods (Gamma correction and HE in Lab space)	Performs gamma correction and HE in Lab color space	Preserves color consistency; enhances global and local contrast	CDF sensitive in severe pathology; gamma adaptability reduced; requires color space conversion; may amplify background noise in dark regions	[92]
36	Deep learning-assisted preprocessing methods	GAN-based (CycleGAN)	Utilizes two inverse generators to translate images between domains without paired data, while enforcing cycle-consistency loss to preserve content	Effectively preserves retinal anatomical structures and reduces interference from artifacts and domain discrepancies in downstream lesion detection tasks; enables flexible unsupervised learning	Limited by resolution; limited capability in handling severe artifacts; strong dependence on training data; high computational cost	[23, 24]
37	Deep learning-assisted preprocessing methods	GAN-based (StillGAN)	Treats low-quality and high-quality images as two independent domains and introduces local structural and illumination constraints to jointly learn global features and local details	Enables effective enhancement of multiple medical image types under unpaired settings while preserving structure and illumination	High computational cost; may introduce artifacts and color shifts; sensitive to parameter settings	[103]
38	Deep learning-assisted preprocessing methods	GAN-based (OTRE framework)	Employs optimal transport (OT) to preserve structure and regularized enhancement (RE) to optimize outputs, achieving unsupervised retinal image enhancement	Strong structural preservation; end-to-end unsupervised learning; good generalization and robustness	High computational cost; assumes all input images are usable and does not consider severely corrupted image screening	[104]

Table 7: Comprehensive Summary of Preprocessing Methods for Fundus Color Images (continued)

No.	Category	Method	Principle	Advantages	Limitations	References
39	Deep learning-assisted preprocessing methods	GAN-based (OTEGAN framework)	Based on optimal transport theory, maximizes information preservation and introduces lesion-consistent resampling strategy; adopts a U-shaped generator and efficient channel attention modules to improve image quality	Effectively avoids lesion distortion and false vessel generation; lightweight architecture with lower training and deployment cost	High computational cost; assumes all input images are usable and does not consider severely corrupted image screening	[105]
40	Deep learning-assisted preprocessing methods	GAN-based (P-GAN)	Starts from low resolution and progressively increases network depth with smooth layer transitions; incorporates normalization and minibatch discrimination to stabilize high-resolution image generation	Enables ultra-high magnification super-resolution reconstruction and clearly restores microaneurysm morphology	High computational cost; limited by resolution; limited capability in handling severe artifacts; strong dependence on training data	[106]
41	Deep learning-assisted preprocessing methods	GAN-based (ESRGAN)	Utilizes residual-in-residual dense blocks (RRDB) without batch normalization to extract features, combined with relativistic discriminator and improved perceptual loss for adversarial training-based super-resolution	Improves image quality discrimination and generates higher-quality images	High computational cost; may introduce structural distortions	[102]
42	Deep learning-assisted preprocessing methods	GAN-based (P-SRGAN)	Employs progressive training to generate high-resolution images from low resolution and introduces triplet loss to optimize image quality	Gradually reconstructs high-resolution images in super-resolution tasks and restores more details and critical features such as microaneurysms	High computational cost; limited capability in reconstructing low-quality images	[102]
43	Deep learning-assisted preprocessing methods	GAN-based (RankSRGAN)	Introduces ranking constraints based on perceptual metrics and a learned ranker to optimize the generator on top of SRGAN, producing more visually natural super-resolution images	Improves visual quality and perceptual optimization	High computational cost; dependent on data quality; may introduce artifacts	[102]
44	Deep learning-assisted preprocessing methods	GAN-based (DUS-GAN)	Enhances low-resolution images using GAN without supervised training and introduces mean opinion score (MOS) loss to improve perceptual quality	Unsupervised training; adaptable to various degradations; improves visual quality	High computational cost; long training time; may introduce artifacts; dependent on data quality	[102]
45	Deep learning-assisted preprocessing methods	GAN-based (IGAN)	Constructs a deep network using Inception-style parallel convolutions and dilated convolutions; incorporates spectral normalization to stabilize training and mitigate mode collapse while improving fidelity	Multi-scale feature extraction enhances detail representation; alleviates mode collapse and improves generation performance	High computational cost; complex model architecture; limited performance in complex scenarios	[102]
46	Deep learning-assisted preprocessing methods	GAN-based (Real-ESRGAN)	Builds a high-order degradation model to simulate real-world distortions; adopts RRDB generator and spectral-normalized U-Net discriminator; trained on purely synthetic data for real-world blind super-resolution	Strong generalization in real scenarios; no reliance on paired data; excellent visual quality	High computational cost; limited robustness under severe degradation; risk of over-sharpening details	[102]
47	Deep learning-assisted preprocessing methods	Non-GAN decomposition-based network	(A) Based on Retinex theory, decomposes images into illumination and reflectance components to correct non-uniform illumination while preserving details	Effectively corrects uneven illumination while preserving details and color information; improves vessel segmentation accuracy	High computational cost; dependent on supervision quality; limited to illumination decomposition and does not address other degradations	[101]

Table 7: Comprehensive Summary of Preprocessing Methods for Fundus Color Images (continued)

No.	Category	Method	Principle	Advantages	Limitations	References
48	Deep learning-assisted preprocessing methods	Non-GAN (DTRSRN)	Integrates Swin Transformer for global context modeling and residual CNN for detail extraction; employs fractal dimension as quantitative supervision to preserve vascular morphology for high-precision super-resolution	Effectively preserves fine vascular morphology	Complex model architecture; large number of parameters; high computational cost	[109]
49	Deep learning-assisted preprocessing methods	Non-GAN (COFE-Net)	Simulates real degradation processes in fundus images and constructs a clinically oriented enhancement network	Suppresses uneven illumination and blur while preserving anatomical structures and pathological features	Strong dependence on training data; limited capability in handling severely degraded images; high computational cost	[108]
50	Deep learning-assisted preprocessing methods	Non-GAN (A deep learning-based framework for retinal fundus image enhancement)	Constructs datasets using real paired high- and low-quality fundus images; simulates degradation via data augmentation and applies customized CNN for automatic enhancement	Automated processing; adaptable to multiple degradations	Strong dependence on training data; limited capability in handling severely degraded images; high computational cost	[107]
51	Deep learning-assisted preprocessing methods	Non-GAN (ArcNet)	Requires no labeled data; extracts high-frequency components to preserve retinal structure; trained on synthetic data and adapted to real cataract fundus images	Eliminates dependence on annotations; effectively restores clarity in cataract fundus images	Dependent on synthetic data and high-frequency priors; limited performance for severely opaque images; high computational cost	[110]
52	Deep learning-assisted preprocessing methods	Non-GAN (Context-Aware OT)	Models fundus image enhancement as an unpaired distribution alignment problem; leverages deep contextual features and optimal transport distance to map low-quality images to high-quality ones	Better preserves local structures; reduces artifacts; supports unpaired training	Limited by resolution; limited capability in handling severe artifacts; strong dependence on training data; high computational cost	[111]
53	Hybrid preprocessing methods	Sequential (CLAHE and ESRGAN-based preprocessing)	Applies CLAHE to enhance image contrast, followed by ESRGAN for super-resolution reconstruction	Enhances details and contrast, effectively improving model learning capability	High computational cost; slow inference speed; may introduce hallucination artifacts	[112]
54	Hybrid preprocessing methods	Sequential (CLAHE and GAN-based preprocessing)	CLAHE enhances local contrast, while GAN further restores details	Improves visibility of DR-related features and enhances classification performance	May introduce over-enhancement and artifacts; high computational cost	[113]
55	Hybrid preprocessing methods	Embedded (PCFlow)	Embeds traditional high-frequency filtering operators into a deep learning network, extracts retinal structures as constraints, and employs invertible pyramid normalizing flows for end-to-end frequency-domain hierarchical enhancement	Combines advantages of traditional operators and deep learning methods	Limited capability in handling extremely low-quality images; strong dependence on high-quality annotated datasets	[114]
56	Hybrid preprocessing methods	Embedded (GFENet)	Uses Gaussian high-pass filtering to extract high-frequency maps (HFM), which are embedded as frequency-domain self-supervised signals into a deep enhancement network	Preserves vascular structures; does not require paired data; strong generalization capability	High computational cost; limited capability in handling severely degraded images	[115]

F. Performance Comparison of Preprocessing Techniques

Table 8: Performance Comparison of Preprocessing Techniques

Category	Method	Dataset	PSNR (dB)	AMBE	SNR	Entropy	MSE	SSIM	Sen (%)	Spec (%)	Acc (%)	Ref.
Traditional preprocessing methods	HE	Not reported	7.0327	–	–2.1674	4.1383	–	–	–	–	–	[68]
Traditional preprocessing methods	ADHE	Not reported	22.1576	–	–0.1772	5.1255	–	–	–	–	–	[68]
Traditional preprocessing methods	CLAHE	DRIVE	29.6413	–	–	4.8494	255.02	0.86	–	–	–	[21]
Traditional preprocessing methods	Rayleigh CLAHE	DIARETDB	–	–	–	5.9846–6.1790	–	–	–	–	–	[75]
Traditional preprocessing methods	ESIHE	Not reported	15.5006	–	–0.1570	4.5129	–	–	–	–	–	[68]
Traditional preprocessing methods	Combination methods (BM3D and ESIHE)	DIARETDB1	16.6203	26.9654	4.0196	6.4381	–	–	–	–	–	[96]
Traditional preprocessing methods	Combination methods (Median filtering and matched filter-FDOG)	DRIVE	58.33	–	–	–	0.093	–	16.639	96.85	89.233	[95]
Traditional preprocessing methods	Combination methods (Median filtering, matched filter, and PSO)	DRIVE	59.35	–	–	–	0.071	–	34.516	97.161	91.105	[95]
Traditional preprocessing methods	Combination methods (Median filtering and matched filter)	DRIVE	58.17	–	–	–	0.095	–	17.54	95.976	88.363	[95]
Deep learning-based preprocessing	Retinex decomposition network	Kaggle Diabetic Retinopathy Detection Challenge	25.05	–	–	–	–	0.9119	–	–	–	[101]
Deep learning-based preprocessing	P-SRGAN	EYEPACS	46.1	–	–	–	–	0.91	0.89	–	0.96	[106]

Abbreviations: PSNR, peak signal-to-noise ratio; AMBE, absolute mean brightness error; SNR, signal-to-noise ratio; MSE, mean squared error; SSIM, structural similarity index; Sen, sensitivity; Spec, specificity; Acc, accuracy.

G. Explicit Structural Modeling Methods with Mathematical Priors

Table 9: Explicit Structural Modeling Methods with Mathematical Priors

Method	Task	Target	Preprocessing	Dataset	Performance
2D Gaussian Matched Filtering [121]	Detection	Retinal vessels	Mean filtering for noise suppression; field-of-view masking; automatic threshold segmentation using between-class variance maximization	DRIVE	Acc = 0.877, AUC = 0.788
Matched Gaussian Filtering with Kalman Tracking [264]	Detection	Retinal vessels	Gaussian smoothing combined with second-order derivative-based response enhancement	NR	NR
Piecewise Threshold Probing of Matched Filter Response [14]	Segmentation	Retinal vessels	Response normalization; global threshold segmentation; morphological thinning and endpoint initialization	In-house dataset	At TPR $\approx$ 0.750, FPR reduced by 15 $\times$; standard Acc/AUC not reported
Mathematical Morphology with Curvature Evaluation [122]	Segmentation	Retinal vessels	Noise suppression; connectivity-based morphological reconstruction; intensity normalization	STARE	Sen = 0.675, Spe = 0.957, AUC = 0.904
Ridge-Based Vessel Segmentation Using Profile-Based Measurement [28]	Segmentation	Retinal vessels	Green-channel intensity extraction; local mean-variance normalization; multi-scale Gaussian derivative computation	Utrecht; Hoover	Utrecht: Acc = 0.944, AUC = 0.952; Hoover: Acc = 0.952, AUC = 0.961
Likelihood Ratio Vesselness Filtering [147]	Detection	Retinal vessels	Multi-scale Gaussian derivative analysis; orientation and scale selection; non-maximum suppression	DRIVE	Acc = 0.880
Centerline Detection with Morphological Reconstruction [145]	Segmentation	Retinal vessels	Illumination normalization using large-kernel mean filtering; directional linear filtering for vessel enhancement	DRIVE; STARE	DRIVE: Acc = 0.946; STARE: Acc = 0.952
Multiscale Differential Geometry with Region Growing [265]	Segmentation	Retinal vessels	Green-channel contrast enhancement; multi-scale Gaussian convolution for differential structure analysis; adaptive threshold determination	STARE	Acc = 0.960 ± 0.010 , Sen (TPR) = 0.720 ± 0.070 , FPR = 0.020 ± 0.010
Ribbon of Twins Active Contour Model [123]	Segmentation	Retinal vessels	Morphological centerline initialization; removal of spurious branches and junction artifacts	DRIVE; STARE; REVIEW	DRIVE: Sen = 0.732; HRIS: vessel width error = 0.420 pixels
Fourier Cross-Sectional Profile-Based Vessel Detection [266]	Detection	Retinal vessels	Green-channel extraction for vessel-to-background contrast enhancement	STARE; ARIA	ROC analysis reported; quantitative metrics unavailable
Morphological Bit-Plane-Based Vessel Segmentation [150]	Segmentation	Retinal vessels	Region-of-interest masking; background normalization via mean filtering; vessel skeleton initialization	DRIVE; STARE	Average: Acc = 0.942; DRIVE: Sen = 0.730, Spe = 0.974; STARE: Sen = 0.732, Spe = 0.966
Finite Element Binary Level Set Method [267]	Segmentation	Retinal vessels	Gaussian matched filtering for vessel enhancement; morphological opening for removal of nonvascular structures	DRIVE; STARE	DRIVE: Acc = 0.951; STARE: Acc = 0.952, Sen = 0.753, Spe = 0.981; Kappa = 0.740
Graph-Cut Segmentation with Vector Flux Constraint [124]	Segmentation	Retinal vessels and optic disc	Intensity inversion; adaptive histogram equalization; morphological opening; distance-transform-based vector field initialization	DRIVE; STARE	DRIVE: Sen = 0.751, Acc $\approx$ 0.947; STARE: Sen = 0.789, Acc = 0.944, FPR = 0.037
Trainable Combination of Shifted Filter Responses [149]	Segmentation	Retinal vessels	Green-channel extraction; region-of-interest masking; contrast enhancement using adaptive histogram equalization	DRIVE; STARE; CHASE_DB1	DRIVE: Acc = 0.944, Sen = 0.766, Spe = 0.970, AUC = 0.961; STARE: Acc = 0.950, Sen = 0.772, Spe = 0.970, AUC = 0.956; CHASE_DB1: Acc = 0.939, Sen = 0.759, Spe = 0.959, AUC = 0.949
Cognitive Hierarchical Graph-Based Segmentation [268]	Segmentation	Retinal vessels	Illumination correction using Gaussian low-pass filtering; multi-scale black top-hat enhancement	DRIVE; STARE	DRIVE: Acc = 0.934, Sen = 0.850, Spe = 0.944; STARE: Acc = 0.924, Sen = 0.633, Spe = 0.950
Improved Multiscale Matched Filtering [269]	Segmentation	Retinal vessels	Illumination correction using spline-based modeling; contrast equalization; green-channel extraction	DRIVE; STARE; HRF	DRIVE: Acc = 0.934, Sen = 0.706, Spe = 0.969, AUC = 0.952; STARE: Acc = 0.934, Sen = 0.785, Spe = 0.951, AUC = 0.957; HRF-Healthy: Acc = 0.954, AUC = 0.974

Table 9: Explicit Structural Modeling Methods with Mathematical Priors (continued)

Method	Task	Target	Preprocessing	Dataset	Performance
Adaptive Morphological Optic Disc Segmentation [148]	Segmentation	Optic disc	Bright-lesion suppression using morphological reconstruction; top-hat contrast enhancement; morphological opening and closing operations	DRIVE; DIARETDB1	DRIVE: localization success rate = 1.000, Overlap = 0.415; DIARETDB1: success rate = 0.978, Overlap = 0.437, mean absolute distance = 8.310 ± 4.050 pixels

Abbreviations: Acc, accuracy; AUC, area under the receiver operating characteristic curve; Sen, sensitivity; Spe, specificity; FPR, false positive rate; TPR, true positive rate; NR, not reported.

Notes: Results are reported in a unified format for consistency across studies, with only representative metrics retained for comparison. Some performance metrics (e.g., [121], [122], [147]) were not reported in the original papers and were extracted from the review study [143].

H. Implicit Pattern Learning Methods with Handcrafted Features

Table 10: Implicit Pattern Learning Methods with Handcrafted Features

Method	Task	Target	Preprocessing	Dataset	Performance
Wavelet Transform with k-Nearest Neighbor Classification [125]	Classification	Diabetic retinopathy	Median filtering; adaptive histogram equalization; green-channel extraction; optic disc removal	DIARETDB1	Acc = 0.950, Sen = 0.926, Spe = 0.876, Precision = 0.961
Machine Learning Ensemble with Majority Voting [270]	Classification	Age-related macular degeneration	Adaptive contrast enhancement; histogram equalization; resolution interpolation; region-of-interest extraction; contour detection; image scaling	Private dataset (n = 864)	AUC = 0.959, Acc = 0.969, F1 = 0.937, Sen = 0.937, Spe = 0.979
Multilevel Segmentation with GLCM and Entropy Features [271]	Classification	Age-related macular degeneration	Image resizing to 256×256 ; brightness adjustment; contrast enhancement; Gaussian filtering	REFUGE2018	Acc = 0.937, F1 = 0.937, Sen = 0.933, Spe = 0.940
Logistic Regression Classification [272]	Classification	Glaucoma	Image resizing to 800 pixels; optic disc cropping to 240×240	Internal dataset (n = 464)	Acc (overall) = 0.772, Acc (advanced) = 0.986, Acc (early) = 0.730
Pixel-Wise k-Nearest Neighbor Classification [273]	Segmentation	Retinal vessels	Green-channel extraction; feature normalization	DRIVE	AUC = 0.929, Acc = 0.942, Kappa = 0.715
Ridge-Based Vessel Segmentation Using Profile-Based Measurement [152]	Segmentation	Retinal vessels	Green-channel extraction; local intensity normalization	Utrecht; Hoover	Utrecht: AUC = 0.952, Acc = 0.944; Hoover: AUC = 0.961, Acc = 0.952
Morlet Wavelet and Gaussian Mixture Model Vessel Segmentation [154]	Segmentation	Retinal vessels	Green-channel inversion; aperture correction; intensity normalization	DRIVE; STARE	DRIVE: AUC = 0.960, Acc = 0.947; STARE: AUC = 0.965, Acc = 0.947
Line Operator with Linear SVM Classification [126]	Segmentation	Retinal vessels	Inverted green-channel extraction; field-of-view correction	DRIVE; STARE	DRIVE: AUC = 0.963, Acc = 0.960; STARE: AUC = 0.968, Acc = 0.965
Scale-Space Vessel Segmentation [274]	Segmentation	Retinal vessels	Adaptive histogram equalization; field-of-view masking	DRIVE	Spe = 0.948, Kappa = 0.807
Multiscale Gabor Filtering with GMM Segmentation [127]	Segmentation	Retinal vessels	Green-channel extraction; contrast enhancement	DRIVE	AUC = 0.974, Sen = 0.965, Spe = 0.971
Wavelet, Curvelet, and Hessian Features with SVM [275]	Segmentation	Retinal vessels	Green-channel extraction; intensity normalization; median filtering; adaptive thresholding	DRIVE	Acc = 0.933, Sen = 0.776
Fuzzy Artificial Bee Colony Optimization Segmentation [276]	Segmentation	Retinal vessels	Field-of-view masking	DRIVE	AUC = 0.956, Acc = 0.960
Radial Projection with Semi-Supervised SVM Segmentation [277]	Segmentation	Retinal vessels	Green-channel extraction; contrast enhancement	DRIVE; STARE	DRIVE: Acc = 0.943, Sen = 0.741, Spe = 0.975; STARE: Acc = 0.950, Sen = 0.729, Spe = 0.976
Leung-Malik Filter Bank with Hierarchical Learning [278]	Segmentation	Retinal vessels	Green-channel extraction	DRIVE; STARE	DRIVE: AUC = 0.955, Acc = 0.903; STARE: AUC = 0.971, Acc = 0.927
Major Vessel Extraction with Subimage Classification [152]	Segmentation	Retinal vessels	Green-channel extraction; high-pass filtering; top-hat reconstruction	DRIVE; STARE; CHASE_DB1	DRIVE: AUC = 0.962, Acc = 0.952, Sen = 0.725, Spe = 0.983; STARE: AUC = 0.969, Acc = 0.951, Sen = 0.772, Spe = 0.973
Fully Connected Conditional Random Field Segmentation [128]	Segmentation	Retinal vessels	NR	DRIVE; STARE; CHASE_DB1; HRF	DRIVE: Sen = 0.790, Spe = 0.968; STARE: Sen = 0.768, Spe = 0.974; CHASE_DB1: Sen = 0.728, Spe = 0.951; HRF: Sen = 0.787, Spe = 0.958
Ensemble Classification-Based Vessel Segmentation [129]	Segmentation	Retinal vessels	Green-channel extraction; contrast normalization	DRIVE; STARE	DRIVE: AUC = 0.975, Acc = 0.948, Sen = 0.741, Spe = 0.981; STARE: AUC = 0.977, Acc = 0.953, Sen = 0.755, Spe = 0.976

Table 10: Implicit Pattern Learning Methods with Handcrafted Features (continued)

Method	Task	Target	Preprocessing	Dataset	Performance
Hierarchical Feature Extraction with Ensemble Learning [279]	Segmentation	Retinal vessels	Illumination correction; vessel contrast enhancement	DRIVE; STARE	DRIVE: Acc = 0.977, Sen = 0.817, Spe = 0.973, AUC = 0.948; STARE: Acc = 0.981, Sen = 0.810, Spe = 0.979, AUC = 0.975
Automated Retinal Image Quality Assessment [280]	Classification	Fundus image quality	Green-channel extraction; intensity normalization	UK Biobank	AUC = 0.903, Sen = 0.953, Spe = 0.913
Ensemble Retinal Vessel Segmentation [281]	Segmentation	Retinal vessels	Green-channel extraction	DRIVE; RIS	DRIVE: Acc = 0.962, Sen = 0.746, Spe = 0.984; RIS: Acc = 0.954, Sen = 0.832, Spe = 0.961

Abbreviations: Acc, accuracy; AUC, area under the receiver operating characteristic curve; Sen, sensitivity; Spe, specificity; Precision, positive predictive value; F1, F1-score; IoU, intersection over union; DSC, Dice similarity coefficient; MCC, Matthews correlation coefficient; Kappa, Cohen's kappa coefficient; NR, not reported.

Notes: Results are reported in a unified format for consistency across studies; only representative metrics are retained for comparison.

I. Deep Learning Methods with Convolutional Neural Networks

Table 11: Deep Learning Methods with Convolutional Neural Networks

Method	Task	Target	Preprocessing	Dataset	Performance
MPCNN [169]	Segmentation	Retinal vessels	No explicit preprocessing; green-channel extraction	DRIVE	Acc = 0.947, AUC = 0.975, TPR = 0.728, FPR = 0.022
Asymmetric deep learning network [163]	Segmentation	Optic disc	Background removal; field-of-view cropping and resizing to 256×256 ; image normalization; data augmentation using random flipping, translation, and rotation	MESSIDOR; ORIGA; REFUGE	Global: DSC = 0.938, IoU = 0.885, MCC = 0.938; Local disc region: DSC = 0.974, IoU = 0.949, MCC = 0.959
W-Net [130]	Segmentation	Optic disc and optic cup	Region-of-interest cropping; contrast enhancement using CLAHE; Gaussian filtering; polar coordinate transformation	REFUGE; DRISHTI-GS; RIM-ONE r3; Private dataset	REFUGE: OD (OE = 0.068, F1 = 0.964, Spe = 0.986, Sen = 0.974, Acc = 0.982), OC (OE = 0.178, F1 = 0.900, Spe = 0.995, Sen = 0.905, Acc = 0.987); DRISHTI-GS: OD (OE = 0.054, F1 = 0.971, Spe = 0.994, Sen = 0.958, Acc = 0.981), OC (OE = 0.233, F1 = 0.858, Spe = 0.983, Sen = 0.925, Acc = 0.972); RIM-ONE r3: OD (OE = 0.049, F1 = 0.975, Spe = 0.986, Sen = 0.981, Acc = 0.984), OC (OE = 0.237, F1 = 0.863, Spe = 0.986, Sen = 0.895, Acc = 0.972); Private dataset: OD (OE = 0.051, F1 = 0.974, Spe = 0.990, Sen = 0.967, Acc = 0.983), OC (OE = 0.255, F1 = 0.843, Spe = 0.989, Sen = 0.879, Acc = 0.976)
Coarse-to-fine deep learning framework [131]	Segmentation	Optic disc	Removal of non-retinal background; field-of-view cropping; image normalization; data augmentation using image flipping and rotation	CFI; DIARETDB0; DIARETDB1; DRIONS-DB; DRIVE; MESSIDOR; ORIGA	Overall (n = 2978): IoU = 0.891, DSC = 0.939, Acc = 0.970, Sen = 0.944
SU-Net [170]	Segmentation	Optic disc and optic cup	Coarse segmentation; contour coordinate transformation; cropping of contour neighborhood regions; geometric parameter perturbation for data augmentation; random cropping and scaling	MESSIDOR; DRISHTI-GS	MESSIDOR: Disc (E = 0.040, D = 0.979), Cup (E = 0.145, D = 0.920); DRISHTI-GS: Disc (E = 0.047, D = 0.976), Cup (E = 0.163, D = 0.907), CDR error = 0.047, AUC = 0.935
MGAN [282]	Segmentation	Arteries and veins	Image resizing to 512×512 ; random patch extraction of size 256×256 ; data augmentation using flipping, rotation, and translation	LEI-CENTRAL; AV-DRIVE	LEI-CENTRAL: BACC = 0.932, Sen = 0.922, Spe = 0.941, DiceV = 0.666, DiceA = 0.624; AV-DRIVE: BACC = 0.955, Sen = 0.936, Spe = 0.973, DiceV = 0.794, DiceA = 0.755
Bayesian U-Net [132]	Segmentation	Optic disc	Pseudo-label generation using Hough transform; Gaussian filtering; morphological opening; Canny edge detection; morphological dilation; zero padding and resizing to 640×640	DRISHTI-GS; RIM-ONE; REFUGE validation set; REFUGE test set	DRISHTI-GS: Acc = 0.997, Sen = 0.983, Spe = 0.997, IoU = 0.895, DSC = 0.944, HD = 3.615, ASD = 3.394; RIM-ONE: Acc = 0.992, Sen = 0.974, Spe = 0.992, IoU = 0.783, DSC = 0.876, HD = 4.993, ASD = 8.886; REFUGE validation set: Acc = 0.997, Sen = 0.965, Spe = 0.997, IoU = 0.829, DSC = 0.903, HD = 4.043, ASD = 7.343; REFUGE test set: Acc = 0.997, Sen = 0.973, Spe = 0.997, IoU = 0.819, DSC = 0.896, HD = 4.049, ASD = 6.954
PY-Net [162]	Segmentation	Optic disc and optic cup	NR	REFUGE; DRISHTI-GS; RIM-ONE r3	RIM-ONE r3: OD (DSC = 0.961, IoU = 0.926, Sen = 0.958, Acc = 0.968), OC (DSC = 0.929, IoU = 0.874, Sen = 0.932, Acc = 0.990); DRISHTI-GS: OD (DSC = 0.971, IoU = 0.944, Sen = 0.969, Acc = 0.998), OC (DSC = 0.934, IoU = 0.876, Sen = 0.946, Acc = 0.998); REFUGE: OD (IoU = 0.932, DSC = 0.965, Acc = 0.999, Sen = 0.975), OC (IoU = 0.885, DSC = 0.939, Acc = 1.000, Sen = 0.937)
Joint segmentation model [283]	Segmentation	Arteries and veins	Illumination correction using median filtering; construction of six-channel input representation	DRIVE; MESSIDOR; CT-DRIVE	A/V classification: Sen = 0.937, Spe = 0.929; Vessel segmentation: Acc $\approx$ 0.948

Table 11: Deep Learning Methods with Convolutional Neural Networks (continued)

Method	Task	Target	Preprocessing	Dataset	Performance
BCE3-U-Net [284]	Segmentation	Arteries and veins	Global contrast enhancement; local intensity normalization; Gaussian low-pass filtering	RITE test set; DRIVE test set	RITE test set: arteries (AUC-ROC = 0.974 ± 0.002 , AUC-PR = 0.813 ± 0.007), veins (AUC-ROC = 0.980 ± 0.001 , AUC-PR = 0.870 ± 0.004), vessels (AUC-ROC = 0.983 ± 0.000 , AUC-PR = 0.928 ± 0.001), A/V classification (Sen = 0.875 ± 0.021 , Spe = 0.909 ± 0.007 , Acc = 0.892 ± 0.007 , AUC-ROC = 0.956 ± 0.004), vessel/background (Sen = 0.791 ± 0.012 , Spe = 0.987 ± 0.001 , Acc = 0.962 ± 0.001 , AUC-ROC = 0.983 ± 0.000); DRIVE test set: AUC-ROC = 0.978 ± 0.000 , AUC-PR = 0.910 ± 0.001
MCU-Net [285]	Segmentation	Retinal vessels	Intensity normalization; median filtering; contrast enhancement; multi-scale feature representation construction	Duke; Private dataset; DRIVE	Duke: F1 = 0.799, Sen = 0.801, Spe = 0.986, Acc = 0.975, AUC = 0.987; Private dataset: F1 = 0.753, Sen = 0.749, Spe = 0.988, Acc = 0.976, AUC = 0.986; DRIVE: F1 = 0.819, Sen = 0.802, Spe = 0.985, Acc = 0.969, AUC = 0.983
NUA-Net [160]	Segmentation	Retinal vessels	Color space transformation from RGB to Lab; CLAHE applied to luminance channel; conversion back to RGB; green-channel extraction; normalization to [0,1]; random patch cropping; data augmentation using flipping and rotation	DRIVE; STARE; CHASE_DB1; HRF; IOSTAR	DRIVE: Sen = 0.806, Spe = 0.986, Acc = 0.971, AUC = 0.988; STARE: Sen = 0.851, Spe = 0.990, Acc = 0.979, AUC = 0.994; CHASE_DB1: Sen = 0.811, Spe = 0.986, Acc = 0.975, AUC = 0.988; HRF: Sen = 0.855, Spe = 0.974, Acc = 0.965, AUC = 0.982; IOSTAR: Sen = 0.839, Spe = 0.975, Acc = 0.965, AUC = 0.982; PR-AUC: DRIVE = 0.916, STARE = 0.947
BTS-DSN [174]	Segmentation	Retinal vessels	Data augmentation using rotation, flipping, and scaling; patch-based training by dividing images into multiple regions; dataset-specific resolution adjustment	DRIVE; STARE; CHASE_DB1	DRIVE: Sen = 0.789, Spe = 0.980, Acc = 0.956, AUC = 0.981, MCC = 0.796, F1 = 0.825; STARE: Sen = 0.821, Spe = 0.984, Acc = 0.967, AUC = 0.986, MCC = 0.822, F1 = 0.842; CHASE_DB1: Sen = 0.789, Spe = 0.980, Acc = 0.963, AUC = 0.984, MCC = 0.773, F1 = 0.798
SSANet [159]	Segmentation	Retinal vessels	Zero-mean unit-variance normalization; data augmentation using random rotation, brightness adjustment, contrast scaling, and color augmentation	DRIVE; STARE; CHASE_DB1; HRF	DRIVE: Acc = 0.957, Spe = 0.975, Sen = 0.835, AUC = 0.982; STARE: Acc = 0.976, Spe = 0.986, Sen = 0.854, AUC = 0.992; CHASE_DB1: Acc = 0.978, Spe = 0.987, Sen = 0.852, AUC = 0.992; HRF: AUC = 0.910, F1 = 0.822
SID2Net [161]	Segmentation	Retinal vessels	Green-channel extraction; mean intensity subtraction; global threshold post-processing	DRIVE; STARE	DRIVE: Acc = 0.952, Sen = 0.843, Spe = 0.968, F1 = 0.816, MCC = 0.791, G = 0.903, FS = 0.834, AUC = 0.975; STARE: Acc = 0.962, Sen = 0.863, Spe = 0.973, F1 = 0.823, MCC = 0.804, G = 0.916, FS = 0.845, AUC = 0.982
Four-class U-Net [286]	Classification	Arteries and veins	Region-of-interest padding; local contrast enhancement; background suppression using Gaussian smoothing; dataset mean-standard deviation normalization; data augmentation using cropping, rotation, flipping, and elastic deformation	DRIVE; HRF	DRIVE: vessel segmentation Acc = 0.968; A/V discrimination zone 3 (Acc = 0.943, F1 = 0.943), zone 1 (Acc = 0.939, F1 = 0.938), zone 4 (Acc = 0.944, F1 = 0.944); HRF: Det% vessel = 0.807, full-image Acc = 0.968, full-image F1 = 0.969
SEGAN [133]	Segmentation	Retinal vessels	Intensity normalization; dataset-specific resolution adjustment using downsampling; spatial padding; data augmentation using rotation and flipping	DRIVE; STARE; CHASE_DB1; HRF	DRIVE: Sen = 0.829, Spe = 0.981, Precision = 0.840, Acc = 0.956, AUC = 0.983, G = 0.902, F1 = 0.835; STARE: Sen = 0.881, Spe = 0.978, Precision = 0.795, Acc = 0.967, AUC = 0.986, G = 0.928, F1 = 0.836; CHASE_DB1: Sen = 0.844, Spe = 0.978, Precision = 0.801, Acc = 0.963, AUC = 0.987, G = 0.908, F1 = 0.822; HRF: Sen = 0.831, Spe = 0.973, Precision = 0.812, Acc = 0.956, AUC = 0.969, G = 0.899, F1 = 0.821
DUNet [287]	Segmentation	Retinal vessels	Conversion to single-channel representation; intensity normalization; CLAHE; gamma correction; random patch cropping	DRIVE; STARE; CHASE_DB1; HRF; SYNTHE	DRIVE: PPV = 0.853, TPR = 0.796, TNR = 0.980, Acc = 0.957, F1 = 0.824, AUC = 0.980; STARE: PPV = 0.878, TPR = 0.760, TNR = 0.988, Acc = 0.964, F1 = 0.814, AUC = 0.983; CHASE_DB1: PPV = 0.763, TPR = 0.816, TNR = 0.975, Acc = 0.961, F1 = 0.788, AUC = 0.980; HRF: PPV = 0.859, TPR = 0.746, TNR = 0.987, Acc = 0.965, AUC = 0.983; SYNTHE: PPV = 0.851, TPR = 0.649, TNR = 0.982, Acc = 0.935, F1 = 0.736, AUC = 0.940

Table 11: Deep Learning Methods with Convolutional Neural Networks (continued)

Method	Task	Target	Preprocessing	Dataset	Performance
Strided-CNN [288]	Segmentation	Retinal vessels	Illumination correction using morphological closing; channel-wise background correction; PCA-based grayscale conversion; contrast enhancement; noise suppression	DRIVE; STARE; CHASE_DB1; HRF	DRIVE: Sen = 0.870, Spe = 0.985, Acc = 0.956, AUC = 0.986, DSC = 0.985, IoU = 0.948; STARE: Sen = 0.848, Spe = 0.986, Acc = 0.968, AUC = 0.988, DSC = 0.981, IoU = 0.946; HRF: Sen = 0.829, Spe = 0.961, Acc = 0.962, AUC = 0.985, DSC = 0.979, IoU = 0.939; CHASE_DB1: Sen = 0.886, Spe = 0.982, Acc = 0.976, AUC = 0.985, DSC = 0.981, IoU = 0.939
DA-Res2UNet [134]	Segmentation	Retinal vessels	Removal of non-retinal borders; gamma correction; grayscale conversion; CLAHE; Z-score normalization	DRIVE; CHASE_DB1; STARE	DRIVE: Acc = 0.970, Spe = 0.985, Sen = 0.820, AUC = 0.987, MCC = 0.812, F1 = 0.827; CHASE_DB1: Acc = 0.977, Spe = 0.989, Sen = 0.808, AUC = 0.991, MCC = 0.804, F1 = 0.816; STARE: Acc = 0.976, Spe = 0.989, Sen = 0.814, AUC = 0.988, MCC = 0.823, F1 = 0.835

Abbreviations: Acc, accuracy; AUC, area under the receiver operating characteristic curve; AUC-PR, area under the precision-recall curve; Sen, sensitivity; Spe, specificity; Precision, positive predictive value when reported as precision; DSC, Dice similarity coefficient; IoU, intersection over union; MCC, Matthews correlation coefficient; HD, Hausdorff distance; ASD, average surface distance; BACC, balanced accuracy; PPV, positive predictive value; TPR, true positive rate; TNR, true negative rate; PR-AUC, area under the precision-recall curve; NR, not reported.

Notes: Results are reported in a unified format for consistency across studies; only formatting and notation have been standardized, without altering the original reported content.

J. Representation Learning Methods with Visual Unimodal Data

Table 12: Representation Learning Methods with Visual Unimodal Data

Method	Task	Target	Preprocessing	Dataset	Performance
ViT-based DR grading model [135]	Classification	DR	Histogram equalization; image translation augmentation; random rotation	Kaggle Diabetic Retinopathy Detection	Acc = 0.914, Sen = 0.926, Spe = 0.977, AUC = 0.988, F1 = 0.923, Precision = 0.928, QWK = 0.935
Vision Transformer with Residual Attention [184]	Classification	DR	Random resizing to 512×512 ; random horizontal flipping; random vertical flipping; random rotation	DDR; IDRiD	DDR: Acc (Class 0/1/2/3/4/5) = 0.828/0.964/0.779/0.988/0.958/0.975, AUC = 0.902, AA = 0.915, AUC (Class 0/1/2/3/4/5) = 0.998/0.613/0.951/0.946/0.974/0.929; IDRiD: Acc (Class 0/1/2/3/4) = 0.806/0.981/0.728/0.913/0.971
VMLRI [187]	Classification	DR	Image cropping; uniform resizing; random horizontal flipping; random rotation; consistent augmentation for pretraining and fine-tuning	APTOS	Acc = 0.934, Sen = 0.973, Spe = 0.954, AUC = 0.985
ViT-AMD [289]	Classification	AMD	Image resizing to 224×224	Retinal Image Bank; iChallenge-AMD	Acc = 0.742; Normal: Sen = 0.824, Spe = 0.880, F1 = 0.799, Precision = 0.774; Dry AMD: Sen = 0.760, Spe = 0.794, F1 = 0.700, Precision = 0.649; Wet AMD: Sen = 0.640, Spe = 0.938, F1 = 0.726, Precision = 0.838
STMF-DRNet [290]	Classification	DR	Removal of black background; image resizing to 512×512 ; CLAHE; Gaussian smoothing; class-specific augmentation using flipping and scaling	DDR; EyePACS; APTOS-2019; Clinical dataset	DDR: Acc = 0.879, Sen = 0.816, Spe = 0.849, F1 = 0.891, Kappa = 0.890; EyePACS: Acc = 0.863, Sen = 0.808, Spe = 0.896, F1 = 0.877, Kappa = 0.841; APTOS-2019: Acc = 0.855, Sen = 0.810, Spe = 0.904, F1 = 0.859, Kappa = 0.872; Clinical dataset: Acc = 0.770, Sen = 0.770, Spe = 0.942, F1 = 0.770, Kappa = 0.877
Swin-MCSFNet [136]	Classification	Fundus quality	Removal of non-retinal borders; image resizing to 256×256 ; random vertical flipping; random horizontal flipping; random rotation from -180° to 180° ; intensity normalization	EyeQ; OIA-ODIR; EyePACS	EyeQ: Acc = 0.877, F1 = 0.776, Precision = 0.792, Recall = 0.766, AUC (micro) = 0.930, AUC (Good) = 0.960, AUC (Usable) = 0.810, AUC (Reject) = 0.960; OIA-ODIR: Acc = 0.798, F1 = 0.644, Precision = 0.639, Recall = 0.665; EyePACS: Acc = 0.749, F1 = 0.627, Precision = 0.616, Recall = 0.664
DR-MobileViT [190]	Classification	DR	Image resizing to 224×224 ; normalization to [0,1]; CLAHE; random rotation within $\pm 30^\circ$; horizontal flipping; brightness adjustment	APTOS-2019; MESSIDOR-2	APTOS-2019: Sen = 0.920, Spe = 0.880, AUC = 0.950, QWK = 0.890; MESSIDOR-2: Sen = 0.890, Spe = 0.860, AUC = 0.930, QWK = 0.870
DR-EfficientFormer [190]	Classification	DR	Image resizing to 224×224 ; normalization to [0,1]; CLAHE; random rotation within $\pm 30^\circ$; horizontal flipping; brightness adjustment	APTOS-2019; MESSIDOR-2	APTOS-2019: Sen = 0.900, Spe = 0.870, AUC = 0.940, QWK = 0.870; MESSIDOR-2: Sen = 0.870, Spe = 0.850, AUC = 0.920, QWK = 0.850
DR-SwinTiny [190]	Classification	DR	Image resizing to 224×224 ; normalization to [0,1]; CLAHE; random rotation within $\pm 30^\circ$; horizontal flipping; brightness adjustment	APTOS-2019; MESSIDOR-2	APTOS-2019: Sen = 0.910, Spe = 0.890, AUC = 0.950, QWK = 0.880; MESSIDOR-2: Sen = 0.880, Spe = 0.870, AUC = 0.930, QWK = 0.860
Swin Transformer with Multi-Wavelet [291]	Classification	DR	Data augmentation; image resizing; automatic cropping	APTOS-2019	Binary classification: Acc = 0.970, Sen = 0.952, Spe = 0.952, F1 = 0.987; Five-class classification: Acc = 0.820, Sen = 0.802, Spe = 0.902
TCDDU-Net [178]	Segmentation	Retinal vessels	Grayscale conversion; zero-mean normalization; CLAHE; gamma correction; normalization by division by 255; random cropping into 48×48 patches	DRIVE; STARE; CHASE_DB1	DRIVE: Acc = 0.970, Sen = 0.826, Spe = 0.984, AUC = 0.987, F1 = 0.827; STARE: Acc = 0.974, Sen = 0.792, Spe = 0.988, AUC = 0.986, F1 = 0.816; CHASE_DB1: Acc = 0.972, Sen = 0.819, Spe = 0.982, AUC = 0.985, F1 = 0.784
SURVS [292]	Segmentation	Retinal vessels	Grayscale conversion; gamma correction; Laplacian-of-Gaussian filtering; Otsu thresholding; morphological opening and closing; dataset-specific cropping, padding, and resizing	DRIVE; STARE; CHASE_DB1	DRIVE: Acc = 0.967, Sen = 0.855, Spe = 0.976; STARE: Acc = 0.967, Sen = 0.858, Spe = 0.974; CHASE_DB1: Acc = 0.957, Sen = 0.845, Spe = 0.967
TD Swin-UNet [177]	Segmentation	Retinal vessels	Image resizing to 448×448 ; CLAHE; gamma correction; normalization to [-1,1]; random horizontal and vertical flipping	DRIVE; CHASE_DB1	DRIVE: Acc = 0.966, Sen = 0.848, Spe = 0.984, F1 = 0.865; CHASE_DB1: Acc = 0.976, Sen = 0.852, Spe = 0.987, F1 = 0.852

Table 12: Representation Learning Methods with Visual Unimodal Data (continued)

Method	Task	Target	Preprocessing	Dataset	Performance
PCAT-UNet [191]	Segmentation	Retinal vessels	Uniform resizing to 512×512 ; field-of-view masking; histogram stretching; Gaussian transformation; random rotation; random horizontal flipping; gamma-based contrast enhancement	DRIVE; STARE; CHASE_DB1	DRIVE: Acc = 0.962, Sen = 0.858, Spe = 0.993, AUC = 0.987, F1 = 0.816; STARE: Acc = 0.980, Sen = 0.870, Spe = 0.994, AUC = 0.995, F1 = 0.884; CHASE_DB1: Acc = 0.981, Sen = 0.849, Spe = 0.997, AUC = 0.993, F1 = 0.827
SGAT-Net [293]	Segmentation	Retinal vessels	Image resizing to 2048×2048 ; partition into 512×512 patches; grayscale conversion and normalization; CLAHE; gamma correction; flipping; rotation; translation; scaling; additive Gaussian noise; random brightness adjustment	FIVES; DRIVE; STARE; CHASE_DB1	FIVES: Acc = 0.989, AUC = 0.947, F1 = 0.905, IoU = 0.835, Sen = 0.916, Spe = 0.993; DRIVE: Acc = 0.966, AUC = 0.911, F1 = 0.833, Sen = 0.863, Spe = 0.977; STARE: Acc = 0.976, F1 = 0.851, Sen = 0.893, Spe = 0.983; CHASE_DB1: Acc = 0.978, F1 = 0.849, Sen = 0.870, Spe = 0.986
HT-Net [192]	Segmentation	Retinal vessels	Dataset-specific augmentation using random rotation, color jittering, additive Gaussian noise, and flipping; dataset-specific cropping and resizing	DRIVE; CHASE_DB1; STARE	DRIVE: Acc = 0.970, Sen = 0.826, Spe = 0.984, AUC = 0.987, F1 = 0.828; CHASE_DB1: Acc = 0.975, Sen = 0.848, Spe = 0.983, AUC = 0.990, F1 = 0.815; STARE: Acc = 0.977, Sen = 0.848, Spe = 0.987, AUC = 0.993, F1 = 0.846
CoVi-Net [193]	Segmentation	Retinal vessels	Reshaping to 512×512 during training; random rotation; horizontal flipping; vertical flipping; random erasing; additive Gaussian noise; gamma correction; histogram equalization; image sharpening; color, contrast, and brightness enhancement	DRIVE; CHASE_DB1; STARE	DRIVE: Acc = 0.970, Sen = 0.835, Spe = 0.983, AUC = 0.988, F1 = 0.828, F = 0.875, Ccon = 0.999, A = 0.956, L = 0.916; CHASE_DB1: Acc = 0.976, Sen = 0.845, Spe = 0.984, AUC = 0.990, F = 0.835, Ccon = 0.999, A = 0.929, L = 0.900; STARE: Acc = 0.976, Sen = 0.831, Spe = 0.989, AUC = 0.992, F = 0.903, Ccon = 0.999, A = 0.968, L = 0.934
RetinaLiteNet [294]	Segmentation	Retinal vessels and optic disc	Extensive augmentation including dropout, additive white noise, gamma correction, histogram equalization, blurring, elastic deformation, flipping, shearing, sharpening, saturation enhancement, rotation, compression simulation, zooming, contrast enhancement, shifting, random cropping, padding, grid distortion, optical distortion, CLAHE, and random brightness adjustment; image resizing to 512×512	DRIVE; IOSTAR	DRIVE-vessel: Sen = 0.784, Spe = 0.980, AUC = 0.970, F1 = 0.806, IoU = 0.675; DRIVE-optic disc: Sen = 0.940, Spe = 0.970, AUC = 0.990, F1 = 0.933, IoU = 0.880; IOSTAR-vessel: Sen = 0.775, Spe = 0.972, AUC = 0.980, F1 = 0.801, IoU = 0.676; IOSTAR-optic disc: Sen = 0.765, Spe = 0.999, AUC = 0.990, F1 = 0.854, IoU = 0.749
EfficientNet-Swin Transformer Hybrid Network [295]	Classification	DR	Image cropping; Gaussian smoothing; color-space cropping with Gaussian smoothing; automatic cropping; center cropping; random rotation; translation; flipping; scaling; random cropping; brightness and contrast adjustment; resizing to $256 \times 256 \times 3$ followed by center cropping to $224 \times 224 \times 3$	APTOS-2019	Acc = 0.970, Sen = 0.950, Spe = 0.980, AUC = 0.970, F1 = 0.960, Precision = 0.980
CNN-Transformer Network [194]	Fusion	Classification	DR	APTOS-2019; IDRiD	APTOS-2019: Acc = 0.943, Sen = 0.910, Spe = 0.958, AUC = 0.964, F1 = 0.924; IDRiD: Acc = 0.959, Sen = 0.939, Spe = 0.977, AUC = 0.958, F1 = 0.957
RETFound [54]	Classification / Prediction	Ophthalmic and systemic diseases	NR	APTOS-2019; IDRiD; MESSIDOR-2; Glaucoma Fundus; PAPILA; Retina; JSIEC; OCTID; UK Biobank; MEH-AlzEye	DR classification: APTOS-2019 (AUC = 0.943), IDRiD (AUC = 0.822), MESSIDOR-2 (AUC = 0.884); Wet AMD 1-year conversion prediction: CFP (AUC = 0.862), OCT (AUC = 0.799); 3-year systemic disease prediction: myocardial infarction (CFP AUC = 0.737), heart failure (CFP AUC = 0.794), ischemic stroke (CFP AUC = 0.754), Parkinson's disease (CFP AUC = 0.669)
GlanceSeg [296]	Segmentation	Microaneurysms	Gaze-area generation using Gaussian function; binary attention-map generation for ROI extraction; ROI cropping and enhancement; fusion of feature texture map and morphological boundary descriptor saliency map; dataset-specific resizing	IDRiD; Retinal-Lesions	IDRiD: zero-shot (DSC = 0.368, AUPR = 0.552), fine-tuning (DSC = 0.394, AUPR = 0.571); Retinal-Lesions: AUPR = 0.682

Table 12: Representation Learning Methods with Visual Unimodal Data (continued)

Method	Task	Target	Preprocessing	Dataset	Performance
FunduSAM [137]	Segmentation	Optic disc and optic cup	Image centering; optic-disc ROI cropping; alignment; polar coordinate transformation; inverse polar-coordinate transformation of output mask	REFUGE	REFUGE: Optic disc (DSC = 0.961, IoU = 0.882), optic cup (DSC = 0.867, IoU = 0.789)
Serp-Mamba [120]	Segmentation	Retinal vessels	Exclusion of invalid regions using official masks; uniform resizing to 1024×1024	PRIME-FP20; MU-VS Center A; MU-VS Center B	PRIME-FP20: DSC = 0.690, IoU = 0.529, MCC = 0.684, BM = 0.658; MU-VS Center A: DSC = 0.611, IoU = 0.440, MCC = 0.601, BM = 0.584; MU-VS Center B: DSC = 0.571, IoU = 0.401, MCC = 0.563, BM = 0.539
HM-Mamba [182]	Segmentation	Retinal vessels	Overlapping tile-based patch extraction with patch size 256×256 and stride 128; color perturbation; random horizontal flipping; random vertical flipping; random rotation	DRIVE; CHASE_DB1; STARE; IOSTAR; LES-AV	DRIVE: Acc = 0.975, Sen = 0.832, Spe = 0.990, AUC = 0.913, F1 = 0.833, IoU = 0.716; CHASE_DB1: Acc = 0.976, Sen = 0.821, Spe = 0.987, AUC = 0.909, F1 = 0.820, IoU = 0.684; STARE: Acc = 0.979, Sen = 0.815, Spe = 0.986, AUC = 0.900, F1 = 0.824, IoU = 0.689; IOSTAR: Acc = 0.978, Sen = 0.839, Spe = 0.985, AUC = 0.915, F1 = 0.831, IoU = 0.712; LES-AV: Acc = 0.982, Sen = 0.830, Spe = 0.993, AUC = 0.914, F1 = 0.843, IoU = 0.729
CRMA-UNet [297]	Segmentation	Retinal vessels	NR	DRIVE; STARE; CHASE_DB1; HRF; IOSTAR	DRIVE: Acc = 0.972, Sen = 0.846, Spe = 0.989, F1 = 0.839, MSE = 0.031; STARE: Acc = 0.974, Sen = 0.885, Spe = 0.983, F1 = 0.833, MSE = 0.032; CHASE_DB1: Acc = 0.981, Sen = 0.860, Spe = 0.991, F1 = 0.859, MSE = 0.012; HRF: Acc = 0.976, Sen = 0.859, Spe = 0.993, F1 = 0.862; IOSTAR: Acc = 0.976, Sen = 0.894, Spe = 0.987, F1 = 0.847
MM-UNet [298]	Segmentation	Retinal vessels	Dataset-specific resizing	DRIVE; STARE	DRIVE: Acc = 0.983, Sen = 0.893, Spe = 0.991, F1 = 0.896; STARE: Acc = 0.988, Sen = 0.918, Spe = 0.994, F1 = 0.918
HCM [196]	Segmentation	Retinal vessels	Cropping into 224×224 patches; random horizontal flipping; random vertical flipping; additive Gaussian noise; grid distortion; optical distortion	DRIVE; CHASE_DB1; STARE	DRIVE: Sen = 0.822, Spe = 0.985, DSC = 0.825, IoU = 0.702; CHASE_DB1: Sen = 0.852, Spe = 0.985, DSC = 0.814, IoU = 0.686; STARE: Sen = 0.783, Spe = 0.989, DSC = 0.805, IoU = 0.676

Abbreviations: Acc, accuracy; AUC, area under the receiver operating characteristic curve; AUPR, area under the precision-recall curve; Sen, sensitivity; Spe, specificity; F1, F1-score; Precision, positive predictive value; Recall, recall; IoU, intersection over union; DSC, Dice similarity coefficient; QWK, quadratic weighted kappa; MCC, Matthews correlation coefficient; MSE, mean squared error; NR, not reported.

Notes: Results are reported in a unified format for consistency across studies. Only the metrics explicitly provided in the source table are retained and standardized.

K. Multimodal Fusion Modeling Methods with Multimodal Data

Table 13: Multimodal Fusion Modeling Methods with Multimodal Data

Method	Task	Target	Preprocessing	Dataset	Performance
FLAIR [138]	Detection / Classification	Retinal pathology and disease categories	Image resizing to 512×512 ; zero padding for rectangular images; intensity normalization to [0, 1]; data augmentation using horizontal flipping, random rotation within $[-5^\circ, 5^\circ]$, scaling within [0.9, 1.1], and color jittering	MESSIDOR; FIVES; REFUGE; 20x3; ODIR200x3; MMAC; ACRIMA; DeepDRiD; MMAC-B; RP-MHL-2; CAT-MYA-2	Domain-shift zero-shot: MESSIDOR (ACA = 0.604, Kappa = 0.772), FIVES (ACA = 0.735), REFUGE (ACA = 0.920); unseen-category zero-shot: 20x3 (ACA = 0.983), ODIR200x3 (ACA = 0.667), MMAC (ACA = 0.400); linear-probe ACA: MESSIDOR = 0.719, FIVES = 0.879, REFUGE = 0.843, 20x3 = 1.000, ODIR = 0.935, MMAC = 0.740, average = 0.852
RET-CLIP [202]	Classification	DR, glaucoma, and ocular diseases	Image resizing to 512×512 ; random cropping followed by resizing to 224×224 ; random horizontal flipping; color jittering; intensity normalization; text correction including punctuation normalization, abbreviation restoration, language standardization, and manual grammatical revision	IDRiD; APTOS-2019; PAPILA; Glaucoma Fundus; JSIEC; Retina; RFMID; ODIR	IDRiD: AUC = 0.863, AUPR = 0.630; APTOS-2019: AUC = 0.951, AUPR = 0.748; PAPILA: AUC = 0.853, AUPR = 0.754; Glaucoma Fundus: AUC = 0.958, AUPR = 0.889; JSIEC: AUC = 0.999, AUPR = 0.972; Retina: AUC = 0.942, AUPR = 0.871; RFMID: AUC = 0.946, AUPR = 0.581; ODIR: AUC = 0.917, AUPR = 0.715
EyeCLIP [203]	Classification / Retrieval / Visual Question Answering	Ocular and systemic diseases	Field-of-view-based cropping followed by resizing to 224×224 ; random resized cropping; color jittering; horizontal flipping; pretraining data quality control based on separable-vessel ratio thresholds; hierarchical medical concept extraction from reports using keyword mapping and regular-expression parsing	IDRiD; APTOS-2019; MESSIDOR-2; PAPILA; Glaucoma Fundus; JSIEC; Retina; OCTID; OCTDL; AngioReport; Retina Image Bank; OphthalVQA; UK Biobank	Zero-shot classification: DR (AUC = 0.681–0.757), glaucoma (AUC = 0.721, AUPR = 0.684), multi-disease (AUC = 0.660, AUPR = 0.688), OCTID (AUC = 0.800), OCTDL (AUC = 0.776); systemic disease prediction: stroke (AUC = 0.641, AUPR = 0.627), dementia (AUC = 0.536, AUPR = 0.572), PD (AUC = 0.580, AUPR = 0.616), MI (AUC = 0.596, AUPR = 0.582); cross-modal retrieval: AngioReport (t2i = 0.441, i2i = 0.407, i2t = 0.443), Retina Image Bank (t2i = 0.502, i2i = 0.433, i2t = 0.509)
RetiZero [118]	Classification / Retrieval	Common and rare fundus diseases	Text standardization to a unified prompt template; retention of only text precisely matched to color fundus photographs; exclusion of blurred, overexposed, underexposed, montage, local-field, monochromatic, and externally annotated images; label denoising	EYE-15; EYE-52; H1; H2; H3; rH1; rH2; rH3; SIC; SUSTech; SiMES; SINDI	Zero-shot classification: EYE-15 (Top-1/Top-3/Top-5 = 0.442/0.702/0.840), EYE-52 (Top-1/Top-3/Top-5 = 0.360/0.626/0.756); retrieval: EYE-15 (Top-1/Top-3/Top-5 = 0.854/0.928/0.950), EYE-52 (Top-1/Top-3/Top-5 = 0.726/0.843/0.886); internal-domain AUC: H1/H2/H3 = 0.997/0.980/0.993; few-shot AUC = 0.967/0.859/0.942; cross-domain internal AUC: rH1/rH2/rH3 = 0.998/0.986/0.990; external test AUC ≥ 0.912 ; clinical assistance accuracy: 0.552–0.628
Meta-EyeFM [207]	Multitask	Ocular and systemic diseases with related fundus signs	NR	SEED; external datasets	Router: Acc = 0.968, Macro F1 = 0.921; disease detection AUC: DR = 0.974, AMD = 0.912, MMD = 0.988, glaucoma = 0.942, cataract = 0.939, diabetes = 0.808, hypertension = 0.798, CKD = 0.848; severity grading AUC: mild NPDR = 0.820, moderate/severe NPDR = 0.964, PDR = 0.989, early AMD = 0.916, late AMD = 0.992, MMD Cat1 = 0.954, Cat2 = 0.986, Cat3/4 = 0.887, cataract = 0.917, visually significant cataract = 0.960; sign recognition AUC: microaneurysm = 0.820, laser scar = 0.990, hard exudates = 0.956, soft exudates = 0.934, macular edema = 0.987, drusen = 0.779, pigmentary abnormalities = 0.893, tessellation = 0.953, diffuse chorioretinal atrophy = 0.971
MDF-MLLM [299]	Classification	Acquired and inherited retinal diseases	Image resizing to $3 \times 512 \times 512$; element-wise normalization by division by 255; watermark-region processing using grayscale conversion, threshold segmentation, morphological dilation, mask removal, and fast marching inpainting; unified prompt initialization	Hold-out test set	Acc = 0.940; acquired diseases: Precision = 1.000, Recall = 0.920, F1 = 0.960; inherited diseases: Precision = 1.000, Recall = 0.970, F1 = 0.990

Table 13: Multimodal Fusion Modeling Methods with Multimodal Data (continued)

Method	Task	Target	Preprocessing	Dataset	Performance
DeepDR Plus [139]	Prediction	DR progression risk	Exclusion of ungradable images; image resizing to 512 × 512 for pretraining and fine-tuning; extraction of two 512 × 512 crops per iteration; data augmentation using random compression, random blurring, brightness jittering, contrast jittering, random gamma correction, additive Gaussian noise, and random rotation	DRPS; ECHM; WTHM; NDSP; CUHK-STD; PUDM; SEED; SiDRP; BJHC	Internal validation: fundus model (C-index = 0.823), combined model (C-index = 0.833), metadata model (C-index = 0.696); external cohorts: fundus model (C-index = 0.786–0.802); 1-year progression prediction: internal fundus model (C-index = 0.823–0.862, IBS = 0.049–0.161), external cohorts (C-index = 0.804–0.837, IBS = 0.066–0.170); 1-year AUC: internal = 0.826–0.865, external = 0.722–0.863; R^2 = 0.678; mean individualized screening interval = 31.970 months; screening frequency reduction = 0.625; VTDR delayed detection rate = 0.002
Multimodal Bi-LSTM-ConvNeXt-V2 [204]	Prediction	Glaucoma progression	Visual field and retinal nerve fiber layer image resizing to 224 × 224; normalization using ImageNet mean and standard deviation; red-green-blue image storage; intensity scaling; one-hot encoding of race; zero-mean unit-variance normalization for age, mean deviation, and retinal nerve fiber layer thickness; nearest-neighbor temporal matching within a ±6-month tolerance for missing visits	Five-fold cross-validation test fold	Acc = 0.947, AUC = 0.975 ± 0.015, F1 = 0.887
MLPResNet50 [117]	Classification	DR	Image preprocessing using random cropping with variable scale and aspect ratio, resizing to 448 × 448, random horizontal flipping, color jittering, and normalization; tabular preprocessing using last-observation-carried-forward imputation, global median imputation, zero filling for binary features, separate encoding for missing categories, removal of features with missing rate greater than 90%, standardization of numerical features, and ordinal encoding of categorical features; weighted random sampling during training	EVIREd; mBRset	BRset; EVIREd best fusion: Acc = 0.634, one-vs-rest AUC = 0.892/0.786/0.803/0.869/0.578/0.986, Weighted F1 = 0.626, Kappa = 0.807; BRset: Acc = 0.659, AUC = 0.912/0.836/0.777/0.910/0.913, Weighted F1 = 0.659, Kappa = 0.764; mBRset: Acc = 0.632, AUC = 0.850/0.683/0.843/0.969/0.958, Weighted F1 = 0.601, Kappa = 0.771
Multimodal LBP-LSTM [205]	Detection / Classification	DR	Local binary pattern texture extraction from fundus and optical coherence tomography images; data augmentation for all modalities; feature-dimension normalization to 2000; multimodal feature concatenation with electronic health record features	NR	Acc = 0.960, AUC = 0.990, Sen = 0.950, Spe = 0.970
FedMHA-DR [140]	Classification	DR	Image resizing to 224 × 224; minority-class augmentation using rotation, flipping, and mild color jittering; additional augmentation during training using rotation within ±15°, flipping, and mild brightness and contrast adjustment; class-weighted loss; per-round feature regeneration and normalization for electronic health record variables	RetinaMNIST	AUC = 0.764, F1 = 0.711, Precision = 0.705, Recall = 0.718
Time-Series VLM for DR Forecasting [141]	Prediction	Referable or maculopathy progression	Use of current macula-centered fundus image; automatic generation of twenty semantically equivalent prompt templates; random sampling of historical sequence length; appending prior best-corrected visual acuity and previous diabetic retinopathy grade when available	Internal hold-out test set	1-year: AUC = 0.691, Acc = 0.631, F1 = 0.365, Sen = 0.725, Spe = 0.535; 2-year: AUC = 0.674, Acc = 0.611, F1 = 0.357, Sen = 0.609, Spe = 0.591; 3-year: AUC = 0.671, Acc = 0.610, F1 = 0.382, Sen = 0.595, Spe = 0.543
TV-LSTM [214]	Prediction	Late AMD progression	Selection of AREDS Field 2 images; random selection of the left image from stereo pairs; exclusion of ungradable images; cropping of macula-centered square regions; resizing to 224 × 224; recoding of the age-related macular degeneration severity scale into a binary outcome; additive encoding of fifty-two single-nucleotide polymorphisms by minor allele count	AREDS	AUC-ROC = 0.948, AUC-PR = 0.859

Table 13: Multimodal Fusion Modeling Methods with Multimodal Data (continued)

Method	Task	Target	Preprocessing	Dataset	Performance
TIMM-ProRS [212]	Classification / Prediction	DR and severity 5-year progression risk	Contrast enhancement using CLAHE; Gaussian denoising; image resizing to 224×224 ; min-max normalization of biomarkers; data augmentation using rotation within $\pm 15^\circ$, flipping, and brightness variation within $\pm 20\%$; exclusion of blurred images using variance-of-Laplacian thresholding	APTOS-2019; Messidor-2; RFMiD; EyePACS; Messidor-1	Classification: APTOS-2019 (AUC = 0.970, Acc = 0.978, F1 = 0.960, Sen = 0.989, Spe = 0.993, QWK = 0.950), Messidor-2 (AUC = 0.950, Acc = 0.964, F1 = 0.950, Sen = 0.976, Spe = 0.989, QWK = 0.930), EyePACS (AUC = 0.960, Acc = 0.967, F1 = 0.960, Sen = 0.981, Spe = 0.990, QWK = 0.940), Messidor-1 (AUC = 0.940, Acc = 0.962, F1 = 0.950, Sen = 0.973, Spe = 0.987, QWK = 0.920), RFMiD (AUC = 0.970, Acc = 0.972, F1 = 0.960, Sen = 0.980, Spe = 0.985, QWK = 0.950); progression prediction: C-index = 0.890, Brier score = 0.100
Fundus-CRF Multimodal Fusion Model [213]	Classification / Prediction	Cardiovascular disease risk	Exclusion of images with retinal or vitreous pathology and low-quality images; conversion of full-resolution images to JPEG format; center cropping; random horizontal and vertical flipping; random rotation within 30° ; brightness adjustment; scaling augmentation; resizing to 448×448 ; normalization of age, systolic blood pressure, total cholesterol, and high-density lipoprotein	SMC; UK Biobank	Internal validation: AUC = 0.781, Acc = 0.683, Sen = 0.871, Spe = 0.508, PPV = 0.621, NPV = 0.810; external validation: AUC = 0.872; external validation after training on full SMC: AUC = 0.882; external validation with uncertainty quantification: AUC = 0.905; future event association: HR = 6.280

Abbreviations: Acc, accuracy; AUC, area under the receiver operating characteristic curve; AUPR, area under the precision-recall curve; Sen, sensitivity; Spe, specificity; Precision, positive predictive value when reported as precision in the original study; Recall, recall; F1, F1-score; IoU, intersection over union; DSC, Dice similarity coefficient; Kappa, Cohen's kappa; QWK, quadratic weighted kappa; C-index, concordance index; IBS, integrated Brier score; HR, hazard ratio; PPV, positive predictive value; NPV, negative predictive value; NR, not reported; DR, diabetic retinopathy; AMD, age-related macular degeneration; MMD, myopic macular degeneration; CKD, chronic kidney disease; PD, Parkinson's disease; MI, myocardial infarction; CLAHE, contrast-limited adaptive histogram equalization.

Notes: Results are presented in a unified format for cross-study comparison. Only representative metrics are retained for methods with extensive multi-task evaluations. NR indicates that the corresponding information was not reported in the original source.

References

- [1] M. Gupta, S. Gupta, G. Palanisamy, J. S. Nisha, V. Goutham, S. Arun Kumar, K. Gavaskar, G. R. Naik, A comprehensive survey on detection of ocular and non-ocular diseases using color fundus images, *IEEE Access* 12 (2024) 194296–194321.
- [2] Organization, W. Health, Visual impairment and blindness, 2015. URL: <https://web.archive.org/web/20150512062236/http://www.who.int/mediacentre/factsheets/fs282/en/>.
- [3] Y.-C. Tham, X. Li, T. Y. Wong, H. A. Quigley, T. Aung, C.-Y. Cheng, Global prevalence of glaucoma and projections of glaucoma burden through 2040: A systematic review and meta-analysis, *Ophthalmology* 121 (2014) 2081–2090.
- [4] W. L. Wong, X. Su, X. Li, C. M. G. Cheung, R. Klein, C.-Y. Cheng, T. Y. Wong, Global prevalence of age-related macular degeneration and disease burden projection for 2020 and 2040: a systematic review and meta-analysis, *The Lancet Global Health* 2 (2014) e106–e116.
- [5] A. Grzybowski, K. Jin, J. Zhou, X. Pan, M. Wang, J. Ye, T. Y. Wong, Retina fundus photograph-based artificial intelligence algorithms in medicine: A systematic review, *Ophthalmol Ther* 13 (2024) 2125–2149.
- [6] K. Zhang, X. Liu, J. Xu, J. Yuan, W. Cai, T. Chen, K. Wang, Y. Gao, S. Nie, X. Xu, et al., Deep-learning models for the detection and incidence prediction of chronic kidney disease and type 2 diabetes from retinal fundus images, *Nat Biomed Eng* 5 (2021) 533–545.
- [7] R. Besenczi, J. Tóth, A. Hajdu, A review on automatic analysis techniques for color fundus photographs, *Comput. Struct. Biotechnol. J.* 14 (2016) 371–384.
- [8] A. Nagiel, R. A. Lalane, S. R. Sadda, S. D. Schwartz, Ultra-widefield fundus imaging: a review of clinical applications and future trends, *Retina* 36 (2016) 660–678.
- [9] M. K. Bhardwaj, S. Stratton, S. Roh, J. Luna, P. R. Cotran, D. J. Ramsey, Smartphone-based nonmydriatic fundus imaging to detect diabetic retinopathy, *Invest. Ophthalmol. Vis. Sci.* 65 (2024) 1761–1761.
- [10] M. König, P. Seeböck, B. S. Gerendas, G. Mylonas, R. Winklhofer, I. Dimakopoulou, U. M. Schmidt-Erfurth, Quality assessment of color fundus and fluorescein angiography images using deep learning, *British Journal of Ophthalmology* 108 (2024) 98–104.
- [11] C. Shi, J. Lee, G. Wang, X. Dou, F. Yuan, B. Zee, Assessment of image quality on color fundus retinal images using the automatic retinal image analysis, *Sci Rep* 12 (2022) 10455.
- [12] P. Bindhya, C. Jegan, V. Raj, A review on methods of enhancement and denoising in retinal fundus images, *International Journal of Computer Science and Engineering* 8 (2020) 1–9.
- [13] A. Hoover, M. Goldbaum, Locating the optic nerve in a retinal image using the fuzzy convergence of the blood vessels, *IEEE Trans Med Imaging* 22 (2003) 951–958.
- [14] A. Hoover, V. Kouznetsova, M. Goldbaum, Locating blood vessels in retinal images by piecewise threshold probing of a matched filter response, *IEEE Transactions on Medical Imaging* 19 (2000) 203–210.
- [15] E. Decencière, X. Zhang, G. Cazuguel, B. Lay, B. Cochener, C. Trone, P. Gain, J.-R. Ordóñez-Varela, P. Massin, A. Erginay, et al., Feedback on a publicly distributed image database the messidor database, *Image Analysis & Stereology* 33 (2014) 231–234.
- [16] P. Porwal, S. Pachade, R. Kamble, M. Kokare, G. Deshmukh, V. Sahasrabudhe, F. Meriaudeau, Indian diabetic retinopathy image dataset (idrid): A database for diabetic retinopathy screening research, *Data* 3 (2018) 25.
- [17] Z. Qin, Y. Yin, D. Campbell, X. Wu, K. Zou, N. Liu, Y. C. Tham, X. J. Zhang, Q. Chen, Lmod: A large multimodal ophthalmology dataset and benchmark for large vision-language models, in: *Findings of the Association for Computational Linguistics: NAACL 2025*, 2025, pp. 2501–2522.
- [18] R. Kiefer, M. Abid, J. Steen, M. R. Ardali, E. Amjadi, A catalog of public glaucoma datasets for machine learning applications: A detailed description and analysis of public glaucoma datasets available to machine learning engineers tackling glaucoma-related problems using retinal fundus images and oct images., in: *Proceedings of the 2023 7th International Conference on Information System and Data Mining*, 2023, pp. 24–31.
- [19] S. Li, T. Lin, L. Lin, W. Zhang, J. Liu, X. Yang, J. Li, Y. He, X. Song, J. Xiao, et al., Eyecaregpt: Boosting comprehensive ophthalmology understanding with tailored dataset, benchmark and model, in: *Proceedings of the 33rd ACM International Conference on Multimedia*, 2025, pp. 3893–3902.
- [20] F. Shang, J. Fu, Y. Yang, H. Huang, J. Liu, L. Ma, Synfundus: A synthetic fundus images dataset with millions of samples and multi-disease annotations, *arXiv preprint arXiv:2312.00377* 3 (2023).
- [21] O. Sule, S. Viriri, Contrast enhancement of rgb retinal fundus images for improved segmentation of blood vessels using convolutional neural networks, *J Digit Imaging* 36 (2023) 414–432.
- [22] T. Huang, G. Yang, G. Tang, A fast two-dimensional median filtering algorithm, *IEEE Transactions on Acoustics, Speech, and Signal Processing* 27 (1979) 13–18.
- [23] Z. Sadok, M. Akil, R. Kachouri, A. Ahaitouf, Diabetic retinopathy screening within unlabeled dataset based on least squares cycle-gan domain transfer, in: *2024 IEEE Thirteenth International Conference on Image Processing Theory, Tools and Applications (IPTA)*, IEEE, 2024, pp. 1–7.
- [24] T. K. Yoo, J. Y. Choi, H. K. Kim, Cyclegan-based deep learning technique for artifact reduction in fundus photography, *Graefes Arch Clin Exp Ophthalmol* 258 (2020) 1631–1637.
- [25] N. J. Mohan, R. Murugan, T. Goel, P. Roy, Fast and robust exudate detection in retinal fundus images using extreme learning machine autoencoders and modified kaze features, *J Digit Imaging* 35 (2022) 496–513.
- [26] W. T. Song, I.-C. Lai, Y.-Z. Su, A statistical robust glaucoma detection framework combining retinex, cnn, and doe using fundus images, *IEEE Access* 9 (2021) 103772–103783.
- [27] X. Wang, D. Gong, Y. Chen, Z. Zong, M. Li, K. Fan, L. Jia, Q. Cao, Q. Liu, Q. Yang, Hybrid cnn-mamba model for multi-scale fundus image enhancement, *Biomed Opt Express* 16 (2025) 1104–1117.
- [28] J. Staal, M. D. Abràmoff, M. Niemeijer, M. A. Viergever, B. Van Ginneken, Ridge-based vessel segmentation in color images of the retina, *IEEE Trans Med Imaging* 23 (2004) 501–509.

- [29] A. R. Vittorino, G. Immanuel, S. Y. Prasetyo, E. S. Purwanto, Machine learning approaches for diabetic retinopathy classification utilizing gabor, lbp, and hog feature extraction, in: 2024 Beyond Technology Summit on Informatics International Conference (BTS-I2C), IEEE, 2024, pp. 697–702.
- [30] T. Shyamalee, D. Meedeniya, Attention u-net for glaucoma identification using fundus image segmentation, in: 2022 international conference on decision aid sciences and applications (DASA), IEEE, 2022, pp. 6–10.
- [31] C.-L. Lin, K.-C. Wu, Development of revised resnet-50 for diabetic retinopathy detection, BMC Bioinformatics 24 (2023) 157.
- [32] R. Fan, K. Alipour, C. Bowd, M. Christopher, N. Brye, J. A. Proudfoot, M. H. Goldbaum, A. Belghith, C. A. Girkin, M. A. Fazio, et al., Detecting glaucoma from fundus photographs using deep learning without convolutions: Transformer for improved generalization, Ophthalmol Sci 3 (2023) 100233.
- [33] R. B. Bhardwaj, D. A. Haneef, Use of segment anything model (sam) and medsam in the optic disc segmentation of colour retinal fundus images: experimental finding, Indian J. Health Care Med. Pharm. Pract. 4 (2023) 82–93.
- [34] Z. Deng, W. Gao, C. Chen, Z. Niu, Z. Gong, R. Zhang, Z. Cao, F. Li, Z. Ma, W. Wei, L. Ma, Ophglm: An ophthalmology large language-and-vision assistant, Artificial Intelligence in Medicine 157 (2024) 103001.
- [35] D. Shi, W. Zhang, J. Yang, S. Huang, X. Chen, M. Yusufu, K. Jin, S. Lin, S. Liu, Q. Zhang, et al., Eyeclip: A visual–language foundation model for multi-modal ophthalmic image analysis, arXiv preprint arXiv:2409.06644 (2024).
- [36] M. M. Fraz, P. Remagnino, A. Hoppe, B. Uyyanonvara, A. R. Rudnicka, C. G. Owen, S. A. Barman, Blood vessel segmentation methodologies in retinal images—a survey, Comput Methods Programs Biomed 108 (2012) 407–433.
- [37] G. Litjens, T. Kooi, B. E. Bejnordi, A. A. A. Setio, F. Ciompi, M. Ghafoorian, J. A. Van Der Laak, B. Van Ginneken, C. I. Sánchez, A survey on deep learning in medical image analysis, Med. Image Anal. 42 (2017) 60–88.
- [38] T. Li, W. Bo, C. Hu, H. Kang, H. Liub, K. Wanga, H. Fuc, Applications of deep learning in fundus images: A review, Medical Image Analysis 69 (2021) 101971.
- [39] H. Sheng, H. Du, X. Shen, S. Wang, X. Yu, Multimodal retina image analysis survey: datasets, tasks and methods, in: Proceedings of the Thirty-Fourth International Joint Conference on Artificial Intelligence, 2025, pp. 10650–10659.
- [40] T. Dharmaseelan, N. Sinha, S. Ashraf, K. Daneshvar, Y. W. Chan, N. Pontikos, An investigative study of methods for retinal image registration, medRxiv (2025) 2025–12.
- [41] T. Kauppi, V. Kalesnykiene, J.-K. Kamarainen, L. Lensu, I. Sorri, H. Uusitalo, H. Kälviäinen, J. Pietilä, Diaretdb0: Evaluation database and methodology for diabetic retinopathy algorithms, Machine Vision and Pattern Recognition Research Group, Lappeenranta University of Technology, Finland 73 (2006) 1–17.
- [42] T. Kauppi, J.-K. Kämäräinen, L. Lensu, V. Kalesnykiene, I. Sorri, H. Uusitalo, H. Kälviäinen, Constructing benchmark databases and protocols for medical image analysis: diabetic retinopathy, Computational and Mathematical Methods in Medicine 2013 (2013) 368514.
- [43] R. Kälviäinen, H. Uusitalo, Diaretdb1 diabetic retinopathy database and evaluation protocol, in: Medical image understanding and analysis, volume 2007, Citeseer, 2007, p. 61.
- [44] Child Heart and Health Study in England (CHASE), Chase-db1 dataset, 2012. URL: <https://datasetninja.com/chase-db1>.
- [45] A. Budai, R. Bock, A. Maier, J. Hornegger, G. Michelson, Robust vessel segmentation in fundus images, International Journal of Biomedical Imaging 2013 (2013) 154860.
- [46] Kaggle, Diabetic retinopathy detection (eyepacs), 2015. URL: <https://www.kaggle.com/c/diabetic-retinopathy-detection/data>.
- [47] C. Hernandez-Matas, X. Zabulis, A. Triantafyllou, P. Anyfanti, S. Douma, A. A. Argyros, Fire: fundus image registration dataset, J. Model. Ophthalmol. 1 (2017) 16–28.
- [48] S. Holm, G. Russell, V. Nourrit, N. McLoughlin, Dr hags—a fundus image database for the automatic extraction of retinal surface vessels from diabetic patients, Journal of Medical Imaging 4 (2017) 014503.
- [49] Kaggle, Aptos 2019 blindness detection, 2019. URL: <https://www.kaggle.com/c/aptos2019-blindness-detection/data>.
- [50] N. Li, T. Li, C. Hu, K. Wang, H. Kang, A benchmark of ocular disease intelligent recognition: One shot for multi-disease detection, in: International symposium on benchmarking, measuring and optimization, Springer, 2020, pp. 177–193.
- [51] C. De Vente, K. A. Vermeer, N. Jaccard, H. Wang, H. Sun, F. Khader, D. Truhn, T. Aimyshev, Y. Zhanibekuly, T.-D. Le, et al., Airos: Artificial intelligence for robust glaucoma screening challenge, IEEE Trans Med Imaging 43 (2024) 542–557.
- [52] J. Wu, H. Fang, F. Li, H. Fu, F. Lin, J. Li, Y. Huang, Q. Yu, S. Song, X. Xu, et al., Gamma challenge: glaucoma grading from multi-modality images, Medical Image Analysis 90 (2023) 102938.
- [53] P. Bidwai, S. Gite, A. Gupta, K. Pahuja, K. Kotecha, Multimodal dataset using octa and fundus images for the study of diabetic retinopathy, Data in Brief 52 (2024) 110033.
- [54] Y. Zhou, M. A. Chia, S. K. Wagner, M. S. Ayhan, D. J. Williamson, R. R. Struyven, T. Liu, M. Xu, M. G. Lozano, P. Woodward-Court, et al., A foundation model for generalizable disease detection from retinal images, Nature 622 (2023) 156–163.
- [55] J. Qiu, J. Wu, H. Wei, P. Shi, M. Zhang, Y. Sun, L. Li, H. Liu, H. Liu, S. Hou, et al., Visionfm: A multi-modal multi-task vision foundation model for generalist ophthalmic artificial intelligence, arXiv preprint arXiv:2310.04992 (2023).
- [56] V. Conquer, T. Lambolais, G. Andrade-Miranda, B. Magnier, Comprehensive review of open-source fundus image databases for diabetic retinopathy diagnosis, Sensors 25 (2025) 5658.
- [57] H. Fang, F. Li, H. Fu, X. Sun, X. Cao, F. Lin, J. Son, S. Kim, G. Quellec, S. Matta, et al., Adam challenge: Detecting age-related macular degeneration from fundus images, IEEE Transactions on Medical Imaging 41 (2022) 2828–2847.
- [58] M. Niemeijer, B. Van Ginneken, M. J. Cree, A. Mizutani, G. Quellec, C. I. Sánchez, B. Zhang, R. Hornero, M. Lamard, C. Muramatsu, et al., Retinopathy online challenge: automatic detection of microaneurysms in digital color fundus photographs, IEEE Trans Med Imaging 29 (2009) 185–195.
- [59] M. D. Abramoff, W. L. Alward, E. C. Greenlee, L. Shuba, C. Y. Kim, J. H. Fingert, Y. H. Kwon, Automated segmentation of the optic disc from stereo color photographs using physiologically plausible features, Invest. Ophthalmol. Vis. Sci. 48 (2007) 1665–1673.

- [60] S. M. Khan, X. Liu, S. Nath, E. Korot, L. Faes, S. K. Wagner, P. A. Keane, N. J. Sebire, M. J. Burton, A. K. Denniston, A global review of publicly available datasets for ophthalmological imaging: barriers to access, usability, and generalisability, *The Lancet Digital Health* 3 (2021) e51–e66.
- [61] Z. Li, L. Wang, X. Wu, J. Jiang, W. Qiang, H. Xie, H. Zhou, S. Wu, Y. Shao, W. Chen, Artificial intelligence in ophthalmology: the path to the real-world clinic, *Cell Reports Medicine* 4 (2023).
- [62] N. Popovic, S. Vujosevic, M. Radunović, M. Radunović, T. Popovic, Trend database: Retinal images of healthy young subjects visualized by a portable digital non-mydiatic fundus camera, *PLoS One* 16 (2021) e0254918.
- [63] D. Vamsidhar, S. Kolhar, S. Patil, S. Kumar, Advancements in ophthalmology healthcare using multimodal ai: a systematic review of methods, applications, and future directions, *Discover Artificial Intelligence* (2026).
- [64] X. Li, W. L. Wong, C. Y.-I. Cheung, C.-Y. Cheng, M. K. Ikram, J. Li, K. S. Chia, T. Y. Wong, Racial differences in retinal vessel geometric characteristics: a multiethnic study in healthy asians, *Invest Ophthalmol Vis Sci* 54 (2013) 3650–3656.
- [65] M. I. Seider, R. Y. Lee, D. Wang, M. Pekmezci, T. C. Porco, S. C. Lin, Optic disk size variability between african, asian, white, hispanic, and filipino americans using heidelberg retinal tomography, *J Glaucoma* 18 (2009) 595–600.
- [66] M. Y. Yip, G. Lim, Z. W. Lim, Q. D. Nguyen, C. C. Chong, M. Yu, V. Bellema, Y. Xie, X. Q. Lee, H. Hamzah, et al., Technical and imaging factors influencing performance of deep learning systems for diabetic retinopathy, *NPJ Digit Med* 3 (2020) 40.
- [67] Y. Yi, D. Zhang, Observation model based retinal fundus image normalization and enhancement, in: 2011 4th International Congress on Image and Signal Processing, volume 2, IEEE, 2011, pp. 719–723.
- [68] S. K. Yadav, S. Kumar, B. Kumar, R. Gupta, Comparative analysis of fundus image enhancement in detection of diabetic retinopathy, in: 2016 IEEE region 10 humanitarian technology conference (R10-HTC), IEEE, 2016, pp. 1–5. doi:10.1109/r10-htc.2016.7906814.
- [69] M. Tavakoli, F. Kalantari, A. Golestaneh, Comparing different preprocessing methods in automated segmentation of retinal vasculature, in: 2017 IEEE Nuclear science symposium and medical imaging conference (NSS/MIC), IEEE, 2017, pp. 1–8.
- [70] M. R. K. Mookiah, U. R. Acharya, C. K. Chua, C. S. Lim, E. Y. K. Ng, A. Laude, Computer-aided diagnosis of diabetic retinopathy: A review, *Computers in Biology and Medicine* 43 (2013) 2136–2155.
- [71] S. B. Sayadia, Y. Elloumi, R. Kachouri, M. Akil, A. B. Abdallah, M. H. Bedoui, Automated method for real-time amd screening of fundus images dedicated for mobile devices, *Medical & Biological Engineering & Computing* 60 (2022) 1449–1479.
- [72] S. Zhang, C. A. Webers, T. T. Berendschot, Computational single fundus image restoration techniques: a review, *Frontiers in Ophthalmology* 4 (2024) 1332197.
- [73] S. M. Pizer, E. P. Amburn, J. D. Austin, R. Cromartie, A. Geselowitz, T. Greer, B. ter Haar Romeny, J. B. Zimmerman, K. Zuiderveld, Adaptive histogram equalization and its variations, *Computer vision, graphics, and image processing* 39 (1987) 355–368.
- [74] S. Joshi, P. Karule, Review of preprocessing techniques for fundus image analysis, *Adv Model Anal B* 60 (2017) 593–612.
- [75] T. Jintasuttisak, S. Intajag, Color retinal image enhancement by rayleigh contrast-limited adaptive histogram equalization, in: 2014 14th international conference on control, automation and systems (ICCAS 2014), IEEE, 2014, pp. 692–697.
- [76] Giancardo, Luca, Automated fundus images analysis techniques to screen retinal diseases in diabetic patients, Ph.D. thesis, Université de Bourgogne, 2011.
- [77] H. Narasimha-Iyer, A. Can, B. Roysam, V. Stewart, H. L. Tanenbaum, A. Majerovics, H. Singh, Robust detection and classification of longitudinal changes in color retinal fundus images for monitoring diabetic retinopathy, *IEEE Trans Biomed Eng* 53 (2006) 1084–1098.
- [78] W. Nazih, A. O. Aseeri, O. Y. Atallah, S. El-Sappagh, Vision transformer model for predicting the severity of diabetic retinopathy in fundus photography-based retina images, *IEEE Access* 11 (2023) 117546–117561.
- [79] B. Jähne, Digital image processing, Springer, 2005.
- [80] V. Mayya, S. K. S. U. Kulkarni, D. K. Surya, U. R. Acharya, An empirical study of preprocessing techniques with convolutional neural networks for accurate detection of chronic ocular diseases using fundus images, *Appl Intell (Dordr)* 53 (2023) 1548–1566.
- [81] V. Ramya, R. Jayaparvathy, Intensified u-net architecture for segmentation of diabetic retinopathy in retinal image processing, *Traitement du Signal* 42 (2025) 1685–1695.
- [82] H. Hwang, R. A. Haddad, Adaptive median filters: new algorithms and results, *IEEE Transactions on Image Processing* 4 (1995) 499–502.
- [83] S. S. Manek, H. Tjandrasa, Metode soft weighted median filter untuk perbaikan segmentasi citra dengan noise, 2018.
- [84] S. Gayathri, S. Joseph Jawhar, Enhancement in the vision of branch retinal artery occluded images using boosted anisotropic diffusion filter – an ophthalmic assessment, *IETE Journal of Research* 68 (2020) 2707–2715.
- [85] Y. Hayashi, T. Nakagawa, Y. Hatanaka, A. Aoyama, M. Kakogawa, T. Hara, H. Fujita, T. Yamamoto, Detection of retinal nerve fiber layer defects in retinal fundus images using gabor filtering, in: *Medical Imaging 2007: Computer-Aided Diagnosis*, volume 6514, SPIE, 2007, pp. 936–943.
- [86] E. Bekkers, R. Duits, T. Berendschot, B. ter Haar Romeny, A multi-orientation analysis approach to retinal vessel tracking, *Journal of Mathematical Imaging and Vision* 49 (2014) 583–610.
- [87] A. F. M. Hani, T. A. Soomro, I. Faye, N. Kamel, N. Yahya, Denoising methods for retinal fundus images, in: 2014 5th international conference on intelligent and advanced systems (ICIAS), IEEE, 2014, pp. 1–6.
- [88] R. Dhar, R. Gupta, K. Baishnab, An analysis of canny and laplacian of gaussian image filters in regard to evaluating retinal image, in: 2014 International Conference on Green Computing Communication and Electrical Engineering (ICGCEE), IEEE, 2014, pp. 1–6.
- [89] A. D. Mayangsari, I. W. P. Agung, A systematic literature review: Performance comparison of edge detection operators in medical images, *Jurnal ELTIKOM: Jurnal Teknik Elektro, Teknologi Informasi dan Komputer* 8 (2024) 9–25.
- [90] X. Yin, B. W. Ng, J. He, Y. Zhang, D. Abbott, Accurate image analysis of the retina using hessian matrix and binarisation of thresholded entropy with application of texture mapping, *PLoS One* 9 (2014) e95943.
- [91] A. M. Kolomeyer, B. C. Szirth, K. S. Shahid, G. Pelaez, N. V. Nayak, A. S. Khouri, Software-assisted analysis during ocular health screening, *Telemedicine and e-Health* 19 (2013) 2–6.

- [92] B. Gupta, M. Tiwari, Color retinal image enhancement using luminosity and quantile based contrast enhancement, *Multidimensional Systems and Signal Processing* 30 (2019) 1829–1837.
- [93] M. Zhou, K. Jin, S. Wang, J. Ye, D. Qian, Color retinal image enhancement based on luminosity and contrast adjustment, *IEEE Trans Biomed Eng* 65 (2018) 521–527.
- [94] A. Desiani, M. Adrezo, A. M. Alfani, B. Suprihatin, et al., A hybrid system for enhancement retinal image reduction, in: *2021 International Conference on Informatics, Multimedia, Cyber and Information System (ICIMCIS)*, 2021, pp. 80–85. doi:10.1109/icimcis53775.2021.9699259.
- [95] A. Subudhi, S. Pattnaik, S. Sabut, Blood vessel extraction of diabetic retinopathy using optimized enhanced images and matched filter, *Journal of Medical Imaging* 3 (2016) 044003–044003.
- [96] S. Kumar, S. Choudhary, R. Gupta, B. Kumar, Performance evaluation of joint filtering and histogram equalization techniques for retinal fundus image enhancement, in: *2018 5th IEEE Uttar Pradesh section international conference on electrical, electronics and computer engineering (UPCON)*, IEEE, 2018, pp. 1–5.
- [97] R. D. Badgular, P. J. Deore, Region growing based segmentation using forstner corner detection theory for accurate microaneurysms detection in retinal fundus images, in: *2018 Fourth International Conference on Computing Communication Control and Automation (ICCCUBEA)*, IEEE, 2018, pp. 1–5. doi:10.1109/ICCCUBEA.2018.8697671.
- [98] K. Naveed, F. Daud, H. A. Madni, M. A. Khan, T. M. Khan, S. S. Naqvi, Towards automated eye diagnosis: An improved retinal vessel segmentation framework using ensemble block matching 3d filter, *Diagnostics* 11 (2021) 114.
- [99] A. Khawaja, T. M. Khan, K. Naveed, S. S. Naqvi, N. U. Rehman, S. Junaid Nawaz, An improved retinal vessel segmentation framework using frangi filter coupled with the probabilistic patch based denoiser, *IEEE Access* 7 (2019) 164344–164361.
- [100] J. Lin, J. Zheng, B. Lin, A review of deep learning for fundus image enhancement, *Discover Computing* 28 (2025) 233.
- [101] L. Ye, X. Fu, A. Liu, Z.-J. Zha, A decomposition-based network for non-uniform illuminated retinal image enhancement, in: *2021 15th International Symposium on Medical Information and Communication Technology (ISMICT)*, IEEE, 2021, pp. 59–64. doi:10.1109/ismict51748.2021.9434912.
- [102] Y. Jia, G. Chen, H. Chi, Retinal fundus image super-resolution based on generative adversarial network guided with vascular structure prior, *Scientific Reports* 14 (2024) 22786.
- [103] Y. Ma, J. Liu, Y. Liu, H. Fu, Y. Hu, J. Cheng, H. Qi, Y. Wu, J. Zhang, Y. Zhao, Structure and illumination constrained gan for medical image enhancement, *IEEE Transactions on Medical Imaging* 40 (2021) 3955–3967.
- [104] W. Zhu, P. Qiu, O. M. Dumitrascu, J. M. Sobczak, M. Farazi, Z. Yang, K. Nandakumar, Y. Wang, Otre: Where optimal transport guided unpaired image-to-image translation meets regularization by enhancing, in: *International Conference on Information Processing in Medical Imaging*, Springer, 2023, pp. 415–427.
- [105] W. Zhu, P. Qiu, M. Farazi, K. Nandakumar, O. M. Dumitrascu, Y. Wang, Optimal transport guided unsupervised learning for enhancing low-quality retinal images, in: *2023 IEEE 20th International Symposium on Biomedical Imaging (ISBI)*, IEEE, 2023, pp. 1–5.
- [106] D. Mahapatra, B. Bozorgtabar, R. Garnavi, Image super-resolution using progressive generative adversarial networks for medical image analysis, *Computerized Medical Imaging and Graphics* 71 (2019) 30–39.
- [107] K. G. Lee, S. J. Song, S. Lee, H. G. Yu, D. I. Kim, K. M. Lee, A deep learning-based framework for retinal fundus image enhancement, *PLoS One* 18 (2023) e0282416.
- [108] Z. Shen, H. Fu, J. Shen, L. Shao, Modeling and enhancing low-quality retinal fundus images, *IEEE Trans Med Imaging* 40 (2021) 996–1006.
- [109] E. E. Pazo, S. Moutari, F. Gao, L. Hu, M. Usama, X. Li, J. Liu, Structure-preserving super-resolution of retinal fundus images via a dual-transformer residual network, *Frontiers in Medicine* 12 (2026) 1730678.
- [110] H. Li, H. Liu, Y. Hu, H. Fu, Y. Zhao, H. Miao, J. Liu, An annotation-free restoration network for cataractous fundus image, *IEEE Transactions on Medical Imaging* 41 (2022) 1699–1710.
- [111] V. K. S. Vasa, P. Qiu, W. Zhu, Y. Xiong, O. Dumitrascu, Y. Wang, Context-aware optimal transport learning for retinal fundus image enhancement, in: *Proceedings of the Winter Conference on Applications of Computer Vision*, 2025, pp. 4016–4025.
- [112] G. Alwakid, W. Gouda, M. Humayun, Deep learning-based prediction of diabetic retinopathy using clahe and esrgan for enhancement, *Healthcare* 11 (2023) 863.
- [113] S. Bhoopal, M. Rao, C. H. Krishnappa, Enhanced diabetic retinopathy detection and classification using fundus images with resnet50 and clahe-gan, *Indonesian Journal of Electrical Engineering and Computer Science* 35 (2024) 366–377.
- [114] K. Xu, Z. Liang, W. Wei, H. Chen, Y. Jin, Fundus image enhancement with pyramid conditional flow, *IEEE Journal of Biomedical and Health Informatics* 30 (2026) 413–424.
- [115] H. Li, H. Liu, H. Fu, Y. Xu, H. Shu, K. Niu, Y. Hu, J. Liu, A generic fundus image enhancement network boosted by frequency self-supervised representation learning, *Medical Image Analysis* 90 (2023) 102945.
- [116] M. Badar, M. Haris, A. Fatima, Application of deep learning for retinal image analysis: A review, *Comput. Sci. Rev.* 35 (2020) 100203.
- [117] A. Rezaei, S. Matta, R. Zeghlache, P.-H. Conze, C. Lepicard, P. Deman, L. Borderie, D. Cosette, S. Bonnin, A. Couturier, et al., Automated multimodal severity assessment of diabetic retinopathy using ultra-widefield color fundus photography and clinical tabular data, *Biomedical Signal Processing and Control* 112 (2026) 108673.
- [118] M. Wang, T. Lin, A. Lin, K. Yu, Y. Peng, L. Wang, C. Chen, K. Zou, H. Liang, M. Chen, et al., Enhancing diagnostic accuracy in rare and common fundus diseases with a knowledge-rich vision-language model, *Nature Communications* 16 (2025) 5528.
- [119] E. E. Hwang, D. Chen, Y. Han, L. Jia, J. Shan, Multi-dataset comparison of vision transformers and convolutional neural networks for detecting glaucomatous optic neuropathy from fundus photographs, *Bioengineering* 10 (2023) 1266.
- [120] H. Wang, Y. Chen, W. Chen, H. Xu, H. Zhao, B. Sheng, H. Fu, G. Yang, L. Zhu, Serp-mamba: Advancing high-resolution retinal vessel segmentation with selective state-space model, *IEEE Transactions on Medical Imaging* (2025).
- [121] S. Chaudhuri, S. Chatterjee, N. Katz, M. Nelson, M. Goldbaum, Detection of blood vessels in retinal images using two-dimensional matched filters, *IEEE Transactions on medical imaging* 8 (1989) 263–269.

- [122] F. Zana, J.-C. Klein, Segmentation of vessel-like patterns using mathematical morphology and curvature evaluation, *IEEE transactions on image processing* 10 (2001) 1010–1019.
- [123] B. Al-Diri, A. Hunter, D. Steel, An active contour model for segmenting and measuring retinal vessels, *IEEE Transactions on Medical imaging* 28 (2009) 1488–1497.
- [124] A. Salazar-Gonzalez, D. Kaba, Y. Li, X. Liu, Segmentation of the blood vessels and optic disk in retinal images, *IEEE journal of biomedical and health informatics* 18 (2014) 1874–1886.
- [125] J. Kaur, P. Kaur, Automated computer-aided diagnosis of diabetic retinopathy based on segmentation and classification using k-nearest neighbor algorithm in retinal images, *The Computer Journal* 66 (2023) 2011–2032.
- [126] E. Ricci, R. Perfetti, Retinal blood vessel segmentation using line operators and support vector classification, *IEEE transactions on medical imaging* 26 (2007) 1357–1365.
- [127] A. Osareh, B. Shadgar, Automatic blood vessel segmentation in color images of retina, *Iranian Journal of Science and Technology* 33 (2009) 191.
- [128] J. I. Orlando, E. Prokofyeva, M. B. Blaschko, A discriminatively trained fully connected conditional random field model for blood vessel segmentation in fundus images, *IEEE Transactions on Biomedical Engineering* 64 (2016) 16–27.
- [129] M. M. Fraz, P. Remagnino, A. Hoppe, B. Uyyanonvara, A. R. Rudnicka, C. G. Owen, S. A. Barman, An ensemble classification-based approach applied to retinal blood vessel segmentation, *IEEE Trans. Biomed. Eng.* 59 (2012) 2538–2548.
- [130] X. Yuan, L. Zhou, S. Yu, M. Li, X. Wang, X. Zheng, A multi-scale convolutional neural network with context for joint segmentation of optic disc and cup, *Artificial Intelligence in Medicine* 113 (2021) 102035.
- [131] L. Wang, H. Liu, Y. Lu, H. Chen, J. Zhang, J. Pu, A coarse-to-fine deep learning framework for optic disc segmentation in fundus images, *Biomedical Signal Processing and Control* 51 (2019) 82–89.
- [132] H. Xiong, S. Liu, R. V. Sharan, E. Coiera, S. Berkovsky, Weak label based bayesian u-net for optic disc segmentation in fundus images, *Artificial Intelligence in Medicine* 126 (2022) 102261.
- [133] Y. Zhou, Z. Chen, H. Shen, X. Zheng, R. Zhao, X. Duan, A refined equilibrium generative adversarial network for retinal vessel segmentation, *Neurocomputing* 437 (2021) 118–130.
- [134] R. Liu, T. Wang, X. Zhang, X. Zhou, Da-res2unet: Explainable blood vessel segmentation from fundus images, *Alexandria Engineering Journal* 68 (2023) 539–549.
- [135] J. Wu, R. Hu, Z. Xiao, J. Chen, J. Liu, Vision transformer-based recognition of diabetic retinopathy grade, *Medical Physics* 48 (2021) 7850–7863.
- [136] C. Huang, Y. Jiang, X. Yang, C. Wei, H. Chen, W. Xiong, H. Lin, X. Wang, T. Tian, H. Tan, Enhancing retinal fundus image quality assessment with swin-transformer-based learning across multiple color-spaces, *Translational Vision Science & Technology* 13 (2024) 8.
- [137] J. Yu, Y. Nie, F. Qi, W. Liao, H. Cai, Fundusam: A specialized deep learning model for enhanced optic disc and cup segmentation in fundus images, in: *2024 IEEE International Conference on Bioinformatics and Biomedicine (BIBM)*, IEEE, 2024, pp. 3955–3960.
- [138] J. Silva-Rodriguez, H. Chakor, R. Kobbi, J. Dolz, I. B. Ayed, A foundation language-image model of the retina (flair): Encoding expert knowledge in text supervision, *Medical Image Analysis* 99 (2025) 103357.
- [139] L. Dai, B. Sheng, T. Chen, Q. Wu, R. Liu, C. Cai, L. Wu, D. Yang, H. Hamzah, Y. Liu, et al., A deep learning system for predicting time to progression of diabetic retinopathy, *Nature Medicine* 30 (2024) 584–594.
- [140] J. Ezembu, R. Orji, O. Oyeboode, Multi-modal data fusion with federated multi-head attention for diabetic retinopathy severity classification, 2025. URL: <https://doi.org/10.21203/rs.3.rs-8191406/v1>. doi:10.21203/rs.3.rs-8191406/v1, preprint.
- [141] G. Zhang, J. Huo, M. J. Cardoso, T. L. Jackson, C. Bergeles, et al., A time-series vision–language model for predicting progression of diabetic retinopathy, in: *NeurIPS 2025 Workshop on Learning from Time Series for Health*, 2025.
- [142] K. Mittal, V. M. A. Rajam, Computerized retinal image analysis—a survey, *Multimed. Tools Appl.* 79 (2020) 22389–22421.
- [143] K. B. Khan, A. A. Khaliq, A. Jalil, M. A. Iftikhar, N. Ullah, M. W. Aziz, K. Ullah, M. Shahid, A review of retinal blood vessels extraction techniques: challenges, taxonomy, and future trends, *Pattern Analysis and Applications* 22 (2019) 767–802.
- [144] A. F. Frangi, W. J. Niessen, K. L. Vincken, M. A. Viergever, Multiscale vessel enhancement filtering, in: *International conference on medical image computing and computer-assisted intervention*, Springer, 1998, pp. 130–137.
- [145] A. M. Mendonca, A. Campilho, Segmentation of retinal blood vessels by combining the detection of centerlines and morphological reconstruction, *IEEE Trans. Med. Imaging* 25 (2006) 1200–1213.
- [146] L. C. Rodrigues, M. Marengoni, Segmentation of optic disc and blood vessels in retinal images using wavelets, mathematical morphology and hessian-based multi-scale filtering, *Biomedical signal processing and control* 36 (2017) 39–49.
- [147] M. Sofka, C. V. Stewart, Retinal vessel centerline extraction using multiscale matched filters, confidence and edge measures, *IEEE transactions on medical imaging* 25 (2006) 1531–1546.
- [148] D. Welfer, J. Scharcanski, C. M. Kitamura, M. M. Dal Pizzol, L. W. Ludwig, D. R. Marinho, Segmentation of the optic disk in color eye fundus images using an adaptive morphological approach, *Computers in Biology and Medicine* 40 (2010) 124–137.
- [149] G. Azzopardi, N. Strisciuglio, M. Vento, N. Petkov, Trainable cosfire filters for vessel delineation with application to retinal images, *Med. Image Anal.* 19 (2015) 46–57.
- [150] M. M. Fraz, A. Basit, S. Barman, Application of morphological bit planes in retinal blood vessel extraction, *Journal of digital imaging* 26 (2013) 274–286.
- [151] Y. Jeong, Y.-J. Hong, J.-H. Han, Review of machine learning applications using retinal fundus images, *Diagnostics* 12 (2022) 134.
- [152] S. Roychowdhury, D. D. Koozekanani, K. K. Parhi, Blood vessel segmentation of fundus images by major vessel extraction and subimage classification, *IEEE journal of biomedical and health informatics* 19 (2014) 1118–1128.
- [153] R. Bock, J. Meier, L. G. Nyúl, J. Hornegger, G. Michelson, Glaucoma risk index: automated glaucoma detection from color fundus images, *Medical Image Analysis* 14 (2010) 471–481.

- [154] J. V. Soares, J. J. Leandro, R. M. Cesar, H. F. Jelinek, M. J. Cree, Retinal vessel segmentation using the 2-d gabor wavelet and supervised classification, *IEEE Transactions on Medical Imaging* 25 (2006) 1214–1222.
- [155] J. Mo, L. Zhang, Multi-level deep supervised networks for retinal vessel segmentation, *International journal of computer assisted radiology and surgery* 12 (2017) 2181–2193.
- [156] D. S. W. Ting, C. Y.-L. Cheung, G. Lim, G. S. W. Tan, N. D. Quang, A. Gan, H. Hamzah, R. Garcia-Franco, I. Y. San Yeo, S. Y. Lee, et al., Development and validation of a deep learning system for diabetic retinopathy and related eye diseases using retinal images from multiethnic populations with diabetes, *Jama* 318 (2017) 2211–2223.
- [157] H. Pratt, F. Coenen, D. M. Broadbent, S. P. Harding, Y. Zheng, Convolutional neural networks for diabetic retinopathy, *Procedia computer science* 90 (2016) 200–205.
- [158] Z. Gao, J. Li, J. Guo, Y. Chen, Z. Yi, J. Zhong, Diagnosis of diabetic retinopathy using deep neural networks, *IEEE Access* 7 (2021) 3978–5154.
- [159] K. J. Noh, S. J. Park, S. Lee, Scale-space approximated convolutional neural networks for retinal vessel segmentation, *Computer Methods and Programs in Biomedicine* 178 (2019) 237–246.
- [160] R. Zhao, Q. Li, J. Wu, J. You, A nested u-shape network with multi-scale upsample attention for robust retinal vascular segmentation, *Pattern Recognition* 120 (2021) 107998.
- [161] Z. Zhuo, J. Huang, K. Lu, D. Pan, S. Feng, A size-invariant convolutional network with dense connectivity applied to retinal vessel segmentation measured by a unique index, *Computer methods and programs in biomedicine* 196 (2020) 105508.
- [162] R. Bhattacharya, R. Hussain, A. Chatterjee, D. Paul, S. Chatterjee, D. Dey, Py-net: Rethinking segmentation frameworks with dense pyramidal operations for optic disc and cup segmentation from retinal fundus images, *Biomed. Signal Process. Control* 85 (2023) 104895.
- [163] L. Wang, J. Gu, Y. Chen, Y. Liang, W. Zhang, J. Pu, H. Chen, Automated segmentation of the optic disc from fundus images using an asymmetric deep learning network, *Pattern Recognition* 112 (2021) 107810.
- [164] M. Nawaz, T. Nazir, A. Javed, U. Tariq, H.-S. Yong, M. A. Khan, J. Cha, An efficient deep learning approach to automatic glaucoma detection using optic disc and optic cup localization, *Sensors* 22 (2022) 434.
- [165] E. Arrieta-Rodriguez, J. Araque-Gallardo, N. P. Barrios, O. L. T. Forero, M. C. Bonfante, E. De-La-Hoz-Franco, M. Gamarra, J. Escorcia-Gutierrez, Deep learning for glaucoma classification and grading: A comprehensive review on fundus imaging approaches, *IEEE Access* (2025).
- [166] J. Hu, L. Shen, G. Sun, Squeeze-and-excitation networks, in: *Proceedings of the IEEE conference on computer vision and pattern recognition*, 2018, pp. 7132–7141.
- [167] M. Tan, Q. Le, Efficientnet: Rethinking model scaling for convolutional neural networks, in: *International conference on machine learning*, PMLR, 2019, pp. 6105–6114.
- [168] N. Mukherjee, S. Sengupta, M. N. Ahmed, S. I. Yaqoob, M. R. Hussain, A. T. Zamani, Bi-directional hybrid attention feature pyramid network for detecting diabetic macular edema in retinal fundus images, *IEEE access* (2025).
- [169] M. Melinscak, P. Prentas, S. Loncaric, Retinal vessel segmentation using deep neural networks., in: *VISAPP* (1), 2015, pp. 577–582.
- [170] Z. Xie, T. Ling, Y. Yang, R. Shu, B. J. Liu, Optic disc and cup image segmentation utilizing contour-based transformation and sequence labeling networks, *Journal of Medical Systems* 44 (2020) 96.
- [171] A. Septiarini, H. Hamdani, E. Setyaningsih, E. Junirianto, F. Utaminigrum, Automatic method for optic disc segmentation using deep learning on retinal fundus images, *Healthcare Informatics Research* 29 (2023) 145–151.
- [172] A. E. Ilesanmi, T. Ilesanmi, G. A. Gbotoso, A systematic review of retinal fundus image segmentation and classification methods using convolutional neural networks, *Healthcare Analytics* 4 (2023) 100261.
- [173] K. Ren, L. Chang, M. Wan, G. Gu, Q. Chen, An improved u-net based retinal vessel image segmentation method, *Heliyon* 8 (2022).
- [174] S. Guo, K. Wang, H. Kang, Y. Zhang, Y. Gao, T. Li, Bts-dsn: Deeply supervised neural network with short connections for retinal vessel segmentation, *Int. J. Med. Inform.* 126 (2019) 105–113.
- [175] K. Han, Y. Wang, H. Chen, X. Chen, J. Guo, Z. Liu, Y. Tang, A. Xiao, C. Xu, Y. Xu, et al., A survey on vision transformer, *IEEE transactions on pattern analysis and machine intelligence* 45 (2022) 87–110.
- [176] S. Huang, J. Li, Y. Xiao, N. Shen, T. Xu, Rtnet: relation transformer network for diabetic retinopathy multi-lesion segmentation, *IEEE Transactions on Medical Imaging* 41 (2022) 1596–1607.
- [177] A. Li, M. Sun, Z. Wang, Td swin-unet: Texture-driven swin-unet with enhanced boundary-wise perception for retinal vessel segmentation, *Bioengineering* 11 (2024) 488.
- [178] N. Lv, L. Xu, Y. Chen, W. Sun, J. Tian, S. Zhang, Tcddu-net: combining transformer and convolutional dual-path decoding u-net for retinal vessel segmentation, *Scientific Reports* 14 (2024) 25978.
- [179] J. Ma, Y. He, F. Li, L. Han, C. You, B. Wang, Segment anything in medical images, *Nature Communications* 15 (2024) 654.
- [180] P. Shi, J. Qiu, S. M. D. Abaxi, H. Wei, F. P.-W. Lo, W. Yuan, Generalist vision foundation models for medical imaging: A case study of segment anything model on zero-shot medical segmentation, *Diagnostics* 13 (2023) 1947.
- [181] W. Khan, S. Leem, K. B. See, J. K. Wong, S. Zhang, R. Fang, A comprehensive survey of foundation models in medicine, *IEEE Reviews in Biomedical Engineering* 19 (2026) 283–304.
- [182] T. Wang, D. Tian, H. Zhao, J. Liu, W. Wang, C. Li, G. Liu, Hierarchical multi-scale mamba with tubular structure-aware convolution for retinal vessel segmentation, *Entropy* 27 (2025) 862.
- [183] L. Yuan, Y. Chen, T. Wang, W. Yu, Y. Shi, Z.-H. Jiang, F. E. Tay, J. Feng, S. Yan, Tokens-to-token vit: Training vision transformers from scratch on imagenet, in: *Proceedings of the IEEE/CVF international conference on computer vision*, 2021, pp. 558–567.
- [184] Z. Gu, Y. Li, Z. Wang, J. Kan, J. Shu, Q. Wang, Classification of diabetic retinopathy severity in fundus images using the vision transformer and residual attention, *Computational Intelligence and Neuroscience* 2023 (2023) 1305583.
- [185] D. N. Radhakrishnan, A. P. Vinod, V. Ravindran, Eye disease identification using pyramid vision transformer, in: *AIP Conference Proceedings*, volume 3237, AIP Publishing LLC, 2025, p. 030018.

- [186] A. Steiner, A. Kolesnikov, X. Zhai, R. Wightman, J. Uszkoreit, L. Beyer, How to train your vit? data, augmentation, and regularization in vision transformers, arXiv preprint arXiv:2106.10270 (2021).
- [187] Y. Yang, Z. Cai, S. Qiu, P. Xu, Vision transformer with masked autoencoders for referable diabetic retinopathy classification based on large-size retina image, PLOS ONE 19 (2024) e0299265.
- [188] K. He, X. Chen, S. Xie, Y. Li, P. Dollár, R. Girshick, Masked autoencoders are scalable vision learners, in: Proceedings of the IEEE/CVF conference on computer vision and pattern recognition, 2022, pp. 16000–16009.
- [189] H. Yin, A. Vahdat, J. M. Alvarez, A. Mallya, J. Kautz, P. Molchanov, A-vit: Adaptive tokens for efficient vision transformer, in: Proceedings of the IEEE/CVF conference on computer vision and pattern recognition, 2022, pp. 10809–10818.
- [190] Y. Saadna, S. Mezzoudj, M. Khelifa, Efficient transformer architectures for diabetic retinopathy classification from fundus images: Dr-mobilevit, dr-efficientformer, and dr-swintiny, Informatica 49 (2025).
- [191] D. Chen, W. Yang, L. Wang, S. Tan, J. Lin, W. Bu, Pcat-unet: Unet-like network fused convolution and transformer for retinal vessel segmentation, PLOS ONE 17 (2022) e0262689.
- [192] X. Hu, L. Wang, Y. Li, Ht-net: A hybrid transformer network for fundus vessel segmentation, Sensors 22 (2022) 6782.
- [193] M. Jiang, Y. Zhu, X. Zhang, Covi-net: A hybrid convolutional and vision transformer neural network for retinal vessel segmentation, Computers in Biology and Medicine 170 (2024) 108047.
- [194] K. Rezaee, F. Farnami, Innovative approach for diabetic retinopathy severity classification: An ai-powered tool using cnn-transformer fusion, Journal of Biomedical Physics & Engineering 15 (2024) 137.
- [195] A. Gu, T. Dao, Mamba: Linear-time sequence modeling with selective state spaces, arXiv preprint arXiv:2312.00752 (2023).
- [196] Y. Liu, G. Zhang, Y. Yang, W. Gong, X. Liu, Hcm: A hybrid cnn-mamba architecture for semi-supervised retinal vessel segmentation, in: Proceedings of the 2025 International Conference on Artificial Intelligence and Educational Systems, 2025, pp. 406–412.
- [197] G. S. Collins, K. G. M. Moons, P. Dhiman, R. D. Riley, A. L. Beam, B. Van Calster, M. Ghassemi, X. Liu, J. B. Reitsma, M. van Smeden, A.-L. Boulesteix, J. C. Camaradou, L. A. Celi, S. Denaxas, A. K. Denniston, B. Glocker, R. M. Golub, H. Harvey, G. Heinze, M. M. Hoffman, A. P. Kengne, E. Lam, N. Lee, E. W. Loder, L. Maier-Hein, B. A. Mateen, M. D. McCradden, L. Oakden-Rayner, J. Ordish, R. Parnell, S. Rose, K. Singh, L. Wynants, P. Logullo, Tripod+ai statement: updated guidance for reporting clinical prediction models that use regression or machine learning methods, BMJ 385 (2024).
- [198] T. Hernandez-Boussard, S. Bozkurt, J. P. Ioannidis, N. H. Shah, Minimar (minimum information for medical ai reporting): Developing reporting standards for artificial intelligence in health care, Journal of the American Medical Informatics Association 27 (2020) 2011–2015.
- [199] A. Reinke, G. Grab, L. Maier-Hein, Challenge results are not reproducible, in: BVM Workshop, Springer, 2023, pp. 198–203.
- [200] T. Geetha, C. Hema, Deep learning-based joint analysis of diabetic retinopathy and glaucoma in retinal fundus images, Scientific Reports 16 (2026) 3133.
- [201] M. D. Abràmoff, P. T. Lavin, M. Birch, N. Shah, J. C. Folk, Pivotal trial of an autonomous ai-based diagnostic system for detection of diabetic retinopathy in primary care offices, NPJ digital medicine 1 (2018) 39.
- [202] J. Du, J. Guo, W. Zhang, S. Yang, H. Liu, H. Li, N. Wang, Ret-clip: A retinal image foundation model pre-trained with clinical diagnostic reports, in: International conference on medical image computing and computer-assisted intervention, Springer Nature Switzerland, 2024, pp. 709–719.
- [203] D. Shi, W. Zhang, J. Yang, S. Huang, X. Chen, P. Xu, K. Jin, S. Lin, J. Wei, M. Yusufu, et al., A multimodal visual–language foundation model for computational ophthalmology, npj Digital Medicine 8 (2025) 381.
- [204] Y. C. Lee, J. Cha, I. Shim, W.-Y. Park, S. W. Kang, D. H. Lim, H.-H. Won, Multimodal deep learning of fundus abnormalities and traditional risk factors for cardiovascular risk prediction, npj Digital Medicine 6 (2023) 14.
- [205] K. D. K. Wardhani, S. Kasim, A. Erianda, R. Hassan, Deep learning-based method in multimodal data for diabetic retinopathy detection, International Journal on Advanced Science, Engineering & Information Technology 14 (2024).
- [206] I. Hartsock, G. Rasool, Vision-language models for medical report generation and visual question answering: A review, Frontiers in artificial intelligence 7 (2024) 1430984.
- [207] Z. Da Soh, Y. Bai, K. Yu, Y. Zhou, X. Lei, S. Thakur, Z. Lee, L. C. L. Phang, Q. Peng, C. C. Xue, et al., An integrated language-vision foundation model for conversational diagnostics and triaging in primary eye care, Cell Reports Medicine 6 (2025) 102476.
- [208] Z. Li, D. Song, Z. Yang, D. Wang, F. Li, X. Zhang, P. E. Kinahan, Y. Qiao, Visionunite: A vision-language foundation model for ophthalmology enhanced with clinical knowledge, IEEE Transactions on Pattern Analysis and Machine Intelligence (2025).
- [209] P. Chotcomwongse, P. Ruamviboonsuk, A. Grzybowski, Utilizing large language models in ophthalmology: the current landscape and challenges, Ophthalmol. Ther. 13 (2024) 2543–2558.
- [210] A. Bhandari, S. Tyagi, A comparative evaluation of handling missing data points and modalities in electronic health records, Int. J. Med. Inform. 147 (2021) 106302.
- [211] X. Peng, Y. Wei, A. Deng, D. Wang, D. Hu, Balanced multimodal learning via on-the-fly gradient modulation, in: Proceedings of the IEEE/CVF conference on computer vision and pattern recognition, 2022, pp. 8238–8247.
- [212] S. Kar, A. A. S. Akib, A. Hasib, S. Yaser, A. B. Azim, Temporal-enhanced interpretable multi-modal prognosis and risk stratification framework for diabetic retinopathy (timm-prors), in: International Conference on Computational Intelligence and Soft Computing, Springer, 2025, pp. 271–284.
- [213] M. Moradi, J. Cao-Xue, M. Eslami, M. Wang, T. Elze, N. Zebardast, Multimodal deep learning for longitudinal prediction of glaucoma progression using sequential rnfl, visual field, and clinical data, medRxiv (2025) 2025–10.
- [214] J. Zhang, C. Zhao, L. Zeng, H. Huang, Y. Ding, W. Chen, Tv-istm: Multimodal deep learning for predicting the progression of late age-related macular degeneration using longitudinal fundus images and genetic data, AI Sensors 1 (2025) 6.
- [215] E. Decenciere, G. Cazuguel, X. Zhang, G. Thibault, J.-C. Klein, F. Meyer, B. Marcotegui, G. Quellec, M. Lamard, R. Danno, et al., Teleophtha: Machine learning and image processing methods for teleophthalmology, Irbm 34 (2013) 196–203.

- [216] T. Kauppi, J.-K. Kamarainen, L. Lensu, V. Kalesnykiene, I. Sorri, H. Uusitalo, H. Kälviäinen, A framework for constructing benchmark databases and protocols for retinopathy in medical image analysis, in: *International Conference on Intelligent Science and Intelligent Data Engineering*, Springer, 2012, pp. 832–843.
- [217] E. J. Carmona, M. Rincón, J. García-Feijoó, J. M. Martínez-de-la Casa, Identification of the optic nerve head with genetic algorithms, *Artif Intell Med* 43 (2008) 243–59.
- [218] B. Al-Diri, A. Hunter, D. Steel, M. Habib, T. Hudaib, S. Berry, A reference data set for retinal vessel profiles, in: *2008 30th Annual International Conference of the IEEE Engineering in Medicine and Biology Society*, IEEE, 2008, pp. 2262–2265.
- [219] Z. Zhang, F. S. Yin, J. Liu, W. K. Wong, N. M. Tan, B. H. Lee, J. Cheng, T. Y. Wong, Origa-light: An online retinal fundus image database for glaucoma analysis and research, in: *2010 Annual international conference of the IEEE engineering in medicine and biology*, IEEE, 2010, pp. 3065–3068.
- [220] Z. Zhang, J. Liu, F. Yin, B.-H. Lee, D. W. K. Wong, K. R. Sung, Achiko-k: Database of fundus images from glaucoma patients, in: *2013 IEEE 8th conference on industrial electronics and applications (ICIEA)*, IEEE, 2013, pp. 228–231.
- [221] M. I. Meyer, A. Galdran, P. Costa, A. M. Mendonça, A. Campilho, Deep convolutional artery/vein classification of retinal vessels, in: *International Conference Image Analysis and Recognition*, Springer, 2018, pp. 622–630.
- [222] J. Sivaswamy, S. Krishnadas, G. D. Joshi, M. Jain, A. U. S. Tabish, Drishti-gs: Retinal image dataset for optic nerve head (onh) segmentation, in: *2014 IEEE 11th international symposium on biomedical imaging (ISBI)*, IEEE, 2014, pp. 53–56.
- [223] Sovitrath, Diabetic retinopathy 2015 data colored resized, 2015. URL: <https://www.kaggle.com/datasets/sovittrath/diabetic-retinopathy-2015-data-colored-resized>.
- [224] S. Pachade, P. Porwal, D. Thulkar, M. Kokare, G. Deshmukh, V. Sahasrabuddhe, L. Giancardo, G. Quellec, F. Mériaudeau, Retinal fundus multi-disease image dataset (rfmid): A dataset for multi-disease detection research, *Data* 6 (2021) 14.
- [225] Sovitrath, Diabetic retinopathy 224x224 gaussian filtered, 2019. URL: <https://www.kaggle.com/datasets/sovittrath/diabetic-retinopathy-224x224-gaussian-filtered>.
- [226] tanlikesmath, Diabetic retinopathy (resized), 2019. URL: <https://www.kaggle.com/datasets/tanlikesmath/diabetic-retinopathy-resized/data>.
- [227] Stark, Harshit, Diabetic retinopathy diagnosis dataset, 2021. URL: <https://www.kaggle.com/datasets/harshitstark/diabetic-retinopathy-diagnosis-dataset?select=DRD+Dataset>.
- [228] S. Akbar, T. Hassan, M. U. Akram, U. U. Yasin, I. Basit, Avrd: annotated dataset for vessel segmentation and calculation of arteriovenous ratio, in: *Proceedings of the International Conference on Image Processing, Computer Vision, and Pattern Recognition (IPCV)*, The Steering Committee of The World Congress in Computer Science, Computer ..., 2017, pp. 129–134.
- [229] F. J. Fumero Batista, T. Diaz-Aleman, J. Sigut, S. Alayon, R. Arnay, D. Angel-Pereira, Rim-one dl: A unified retinal image database for assessing glaucoma using deep learning, *Image Analysis & Stereology* 39 (2020) 161–167.
- [230] C. Guo, M. Szemenyei, Y. Yi, Y. Xue, W. Zhou, Y. Li, Dense residual network for retinal vessel segmentation, in: *ICASSP 2020-2020 IEEE International Conference on Acoustics, Speech and Signal Processing (ICASSP)*, IEEE, 2020, pp. 1374–1378.
- [231] C. Brandl, V. Breinlich, K. J. Stark, S. Enzinger, M. Aßenmacher, M. Olden, F. Grassmann, J. Graw, M. Heier, A. Peters, et al., Features of age-related macular degeneration in the general adults and their dependency on age, sex, and smoking: results from the german kora study, *PLOS ONE* 11 (2016) e0167181.
- [232] J. I. Orlando, H. Fu, J. B. Breda, K. Van Keer, D. R. Bathula, A. Diaz-Pinto, R. Fang, P.-A. Heng, J. Kim, J. Lee, et al., Refuge challenge: A unified framework for evaluating automated methods for glaucoma assessment from fundus photographs, *Medical Image Analysis* 59 (2020) 101570.
- [233] L. Li, M. Xu, X. Wang, L. Jiang, H. Liu, Attention based glaucoma detection: A large-scale database and cnn model, in: *Proceedings of the IEEE/CVF conference on computer vision and pattern recognition*, 2019, pp. 10571–10580.
- [234] M. N. Bajwa, G. A. P. Singh, W. Neumeier, M. I. Malik, A. Dengel, S. Ahmed, G1020: A benchmark retinal fundus image dataset for computer-aided glaucoma detection, in: *2020 International Joint Conference on Neural Networks (IJCNN)*, IEEE, 2020, pp. 1–7.
- [235] J. J. Wang, E. Rochtchina, G. Liew, A. G. Tan, T. Y. Wong, S. R. Leeder, W. Smith, A. Shankar, P. Mitchell, The long-term relation among retinal arteriolar narrowing, blood pressure, and incident severe hypertension, *American Journal of Epidemiology* 168 (2008) 80–88.
- [236] Tandon, Kushagra, Diabetic retinopathy balanced dataset, 2020. URL: <https://www.kaggle.com/datasets/kushagratandon12/diabetic-retinopathy-balanced>.
- [237] K. Jin, X. Huang, J. Zhou, Y. Li, Y. Yan, Y. Sun, Q. Zhang, Y. Wang, J. Ye, Fives: A fundus image dataset for artificial intelligence based vessel segmentation, *Sci Data* 9 (2022) 475.
- [238] F. A. D. Santos, Predicting human eye diseases, 2019. URL: <https://www.kaggle.com/datasets/fabianogalaxy/dataset-with-cataracts-images>.
- [239] Doddi, G. Venkat, Eye diseases classification, 2021. URL: <https://www.kaggle.com/datasets/gunavenkatdoddi/eye-diseases-classification/data>.
- [240] T. Ahamed, Odir5k classification, 2021. URL: <https://www.kaggle.com/datasets/tanjemahamed/odir5k-classification>.
- [241] T. K. Yoo, B. Y. Kim, H. K. Jeong, H. K. Kim, D. Yang, I. H. Ryu, Simple code implementation for deep learning-based segmentation to evaluate central serous chorioretinopathy in fundus photography, *Transl Vis Sci Technol* 11 (2022) 22.
- [242] C. P. Bragança, J. M. Torres, C. P. d. A. Soares, L. O. Macedo, Detection of glaucoma on fundus images using deep learning on a new image set obtained with a smartphone and handheld ophthalmoscope, *Healthcare* 10 (2022) 2345.
- [243] Raj, Gautam, Retinal fundus image 50k, 2024. URL: <https://www.kaggle.com/datasets/gautamrajiitk/retinal-fundus-image-50k>.
- [244] Sabari, Fundus glaucoma detection data (pytorch format), 2021.
- [245] O. Cardozo, V. Ojeda, R. Parra, J. C. Mello-Román, J. L. V. Noguera, M. García-Torres, F. Divina, S. A. Grillo, C. Villalba, J. Facon, et al., Dataset of fundus images for the diagnosis of ocular toxoplasmosis, *Data Brief* 48 (2023) 109056.

- [246] A. W. Ibrahim, Retina blood vessel, 2022. URL: <https://www.kaggle.com/datasets/abdallahwagih/retina-blood-vessel>.
- [247] R. Liu, X. Wang, Q. Wu, L. Dai, X. Fang, T. Yan, J. Son, S. Tang, J. Li, Z. Gao, et al., Deepdrid: Diabetic retinopathy-grading and image quality estimation challenge, *Patterns* 3 (2022) 100512.
- [248] J. Li, L. Wang, Y. Gao, Q. Liang, L. Chen, X. Sun, H. Yang, Z. Zhao, L. Meng, S. Xue, et al., Automated detection of myopic maculopathy from color fundus photographs using deep convolutional neural networks, *Eye and Vision* 9 (2022) 13.
- [249] G. Gojić, Evaluation benchmark for natural robustness evaluation of retinal vessel segmentation models, 2024. doi:10.5281/zenodo.12659652.
- [250] P. K. Darabi, Diagnosis of diabetic retinopathy, 2023. URL: <https://www.kaggle.com/datasets/pkdarabi/diagnosis-of-diabetic-retinopathy>. doi:10.13140/RG.2.2.13037.19688.
- [251] X. Zhao, S. Chen, S. Zhang, Y. Liu, Y. Hu, D. Yuan, L. Xie, X. Luo, M. Zheng, R. Tian, et al., A fundus image dataset for intelligent retinopathy of prematurity system, *Sci Data* 11 (2024) 543.
- [252] Z. Deng, W. Gao, Z. Gong, R. Gan, L. Chen, S. Zhang, L. Ma, A fundus image dataset for ai-based artery-vein vessel segmentation, *Sci Data* 12 (2025) 1298.
- [253] O. Kovalyk, J. Morales-Sánchez, R. Verdú-Monedero, I. Sellés-Navarro, A. Palazón-Cabanes, J.-L. Sancho-Gómez, Papila: Dataset with fundus images and clinical data of both eyes of the same patient for glaucoma assessment, *Sci Data* 9 (2022) 291.
- [254] W. S. Lim, H.-Y. Ho, H.-C. Ho, Y.-W. Chen, C.-K. Lee, P.-J. Chen, F. Lai, J.-S. R. Jang, M.-L. Ko, Use of multimodal dataset in ai for detecting glaucoma based on fundus photographs assessed with oct: focus group study on high prevalence of myopia, *BMC Med Imaging* 22 (2022) 206.
- [255] S. Ovreiu, E.-A. Paraschiv, E. Ovreiu, Deep learning & digital fundus images: Glaucoma detection using densenet, in: 2021 13th international conference on electronics, computers and artificial intelligence (ECAI), IEEE, 2021, pp. 1–4.
- [256] J. H. Kumar, C. S. Seelamantula, J. Gagan, Y. S. Kamath, N. I. Kuzhuppilly, U. Vivekanand, P. Gupta, S. Patil, Chákṣu: A glaucoma specific fundus image database, *Scientific Data* 10 (2023) 70.
- [257] A. S. Küren, Fundus dataset, 2023. URL: <https://www.kaggle.com/datasets/ahmetselekuren/fundus-dataset>.
- [258] K. Singh, R. Kapoor, Image enhancement using exposure based sub image histogram equalization, *Pattern Recognition Letters* 36 (2014) 10–14.
- [259] D. R. Brownrigg, The weighted median filter, *Communications of the ACM* 27 (1984) 807–818.
- [260] J. Canny, A computational approach to edge detection, *IEEE Transactions on Pattern Analysis and Machine Intelligence* 8 (2009) 679–698.
- [261] H. Abdushkour, T. A. Soomro, A. Ali, F. Ali Jandan, H. Jelinek, F. Memon, F. Althobiani, S. Mohammed Ghonaim, M. Irfan, Enhancing fine retinal vessel segmentation: Morphological reconstruction and double thresholds filtering strategy, *PLoS One* 18 (2023) e0288792.
- [262] L. Xiong, H. Li, L. Xu, An enhancement method for color retinal images based on image formation model, *Comput Methods Programs Biomed* 143 (2017) 137–150.
- [263] K. Nisha, G. Sreelekha, S. P. Savithri, P. Mohanachandran, A. Vinekar, Fusion of structure adaptive filtering and mathematical morphology for vessel segmentation in fundus images of infants with retinopathy of prematurity, in: 2017 IEEE 30th Canadian Conference on Electrical and Computer Engineering (CCECE), IEEE, 2017, pp. 1–6.
- [264] O. Chutatape, L. Zheng, S. M. Krishnan, Retinal blood vessel detection and tracking by matched gaussian and kalman filters, in: Proceedings of the 20th annual international conference of the IEEE engineering in medicine and biology society. vol. 20 biomedical engineering towards the year 2000 and beyond (cat. no. 98ch36286), volume 6, IEEE, 1998, pp. 3144–3149.
- [265] M. E. Martinez-Perez, A. D. Hughes, S. A. Thom, K. H. Parker, Improvement of a retinal blood vessel segmentation method using the insight segmentation and registration toolkit (itk), in: 2007 29th Annual International Conference of the IEEE Engineering in Medicine and Biology Society, IEEE, 2007, pp. 892–895.
- [266] T. Zhu, Fourier cross-sectional profile for vessel detection on retinal images, *Computerized Medical Imaging and Graphics* 34 (2010) 203–212.
- [267] Z. Guo, P. Lin, G. Ji, Y. Wang, Retinal vessel segmentation using a finite element based binary level set method, *Inverse Problems & Imaging* 8 (2014) 459.
- [268] R. Al Shehhi, P. R. Marpu, W. L. Woon, An automatic cognitive graph-based segmentation for detection of blood vessels in retinal images, *Math. Probl. Eng.* 2016 (2016) 7906165.
- [269] J. Odstreilik, R. Kolar, A. Budai, J. Hornegger, J. Jan, J. Gazarek, T. Kubena, P. Cernosek, O. Svoboda, E. Angelopoulou, Retinal vessel segmentation by improved matched filtering: evaluation on a new high-resolution fundus image database, *IET Image Processing* 7 (2013) 373–383.
- [270] A. A. Abd El-Khalek, H. M. Balaha, N. S. Alghamdi, M. Ghazal, A. T. Khalil, M. E. A. Abo-Elsoud, A. El-Baz, A concentrated machine learning-based classification system for age-related macular degeneration (amd) diagnosis using fundus images, *Sci. Rep.* 14 (2024) 2434.
- [271] V. Rajinikanth, R. Sivakumar, D. J. Hemanth, S. Kadry, J. R. Mohanty, S. Arunmozhi, N. S. M. Raja, N. G. Nhu, Automated classification of retinal images into amd/non-amd class—a study using multi-threshold and gaussian-filter enhanced images, *Evolutionary Intelligence* 14 (2021) 1163–1171.
- [272] J. M. Ahn, S. Kim, K.-S. Ahn, S.-H. Cho, K. B. Lee, U. S. Kim, A deep learning model for the detection of both advanced and early glaucoma using fundus photography, *PLoS One* 13 (2018) e0207982.
- [273] M. Niemeijer, J. Staai, B. Van Ginneken, M. Loog, M. D. Abramoff, Comparative study of retinal vessel segmentation methods on a new publicly available database, in: Medical imaging 2004: image processing, volume 5370, SPIE, 2004, pp. 648–656.
- [274] A. Anzalone, F. Bizzarri, M. Parodi, M. Storace, A modular supervised algorithm for vessel segmentation in red-free retinal images, *Comput. Biol. Med.* 38 (2008) 913–922.
- [275] L. Xu, S. Luo, A novel method for blood vessel detection from retinal images, *Biomedical Engineering Online* 9 (2010) 14.
- [276] C. A. Lupascu, D. Tego, E. Trucco, Fabc: retinal vessel segmentation using adaboost, *IEEE Transactions on Information Technology in Biomedicine* 14 (2010) 1267–1274.

- [277] X. You, Q. Peng, Y. Yuan, Y.-m. Cheung, J. Lei, Segmentation of retinal blood vessels using the radial projection and semi-supervised approach, *Pattern Recognition* 44 (2011) 2314–2324.
- [278] E. S. Varnousfaderani, S. Yousefi, C. Bowd, A. Belghith, M. H. Goldbaum, Vessel delineation in retinal images using leung-malik filters and two levels hierarchical learning, in: *AMIA Annual Symposium Proceedings*, volume 2015, 2015, p. 1140.
- [279] S. Wang, Y. Yin, G. Cao, B. Wei, Y. Zheng, G. Yang, Hierarchical retinal blood vessel segmentation based on feature and ensemble learning, *Neurocomputing* 149 (2015) 708–717.
- [280] R. Welikala, M. Fraz, P. Foster, P. Whincup, A. R. Rudnicka, C. G. Owen, D. P. Strachan, S. A. Barman, U. B. Eye, V. Consortium, et al., Automated retinal image quality assessment on the uk biobank dataset for epidemiological studies, *Computers in biology and medicine* 71 (2016) 67–76.
- [281] C. Zhu, B. Zou, Y. Xiang, J. Cui, H. Wu, An ensemble retinal vessel segmentation based on supervised learning in fundus images, *Chinese Journal of Electronics* 25 (2016) 503–511.
- [282] A. E. Chowdhury, G. Mann, W. H. Morgan, A. Vukmirovic, A. Mehnert, F. Sohel, Msganet-rav: A multiscale guided attention network for artery-vein segmentation and classification from optic disc and retinal images, *Journal of Optometry* 15 (2022) S58–S69.
- [283] F. Girard, C. Kavalec, F. Cheriet, Joint segmentation and classification of retinal arteries/veins from fundus images, *Artificial Intelligence in Medicine* 94 (2019) 96–109.
- [284] J. Morano, Á. S. Hervella, J. Novo, J. Rouco, Simultaneous segmentation and classification of the retinal arteries and veins from color fundus images, *Artificial Intelligence in Medicine* 118 (2021) 102116.
- [285] G. Sun, X. Liu, X. Yu, Multi-path cascaded u-net for vessel segmentation from fundus fluorescein angiography sequential images, *Computer Methods and Programs in Biomedicine* 211 (2021) 106422.
- [286] R. Hemelings, B. Elen, I. Stalmans, K. Van Keer, P. De Boever, M. B. Blaschko, Artery–vein segmentation in fundus images using a fully convolutional network, *Computerized Medical Imaging and Graphics* 76 (2019) 101636.
- [287] Q. Jin, Z. Meng, T. D. Pham, Q. Chen, L. Wei, R. Su, Dunet: A deformable network for retinal vessel segmentation, *Knowledge-Based Systems* 178 (2019) 149–162.
- [288] T. A. Soomro, A. J. Afifi, J. Gao, O. Hellwich, L. Zheng, M. Paul, Strided fully convolutional neural network for boosting the sensitivity of retinal blood vessels segmentation, *Expert Systems with Applications* 134 (2019) 36–52.
- [289] N. T. Le, T. Le Truong, S. Deelertpaiboon, W. Srisiri, P. F. Pongsachareonnont, D. Suwajanakorn, A. Mavichak, R. Itthipanichpong, W. Asdornwiset, W. Benjapolakul, et al., Vit-amd: A new deep learning model for age-related macular degeneration diagnosis from fundus images, *International Journal of Intelligent Systems* 2024 (2024) 3026500.
- [290] Y. Liu, D. Yao, Y. Ma, H. Wang, J. Wang, X. Bai, G. Zeng, Y. Liu, Stmf-drnet: A multi-branch fine-grained classification model for diabetic retinopathy using swin-transformerv2, *Biomedical Signal Processing and Control* 103 (2025) 107352.
- [291] R. A. Dihin, E. AlShemmary, W. Al-Jawher, Diabetic retinopathy classification using swin transformer with multi wavelet, *Journal of Kufa for Mathematics and Computer* 10 (2023) 167–172.
- [292] T. Wang, Q. Dai, Survs: A swin-unet and game theory-based unsupervised segmentation method for retinal vessel, *Computers in Biology and Medicine* 166 (2023) 107542.
- [293] J. Lin, X. Huang, H. Zhou, Y. Wang, Q. Zhang, Stimulus-guided adaptive transformer network for retinal blood vessel segmentation in fundus images, *Medical Image Analysis* 89 (2023) 102929.
- [294] M. Mehmood, M. Alsharari, S. Iqbal, I. Spence, M. Fahim, Retinalitenet: A lightweight transformer based cnn for retinal feature segmentation, in: *Proceedings of the IEEE/CVF conference on computer vision and pattern recognition*, 2024, pp. 2454–2463.
- [295] H. Xu, X. Shao, D. Fang, F. Huang, A hybrid neural network approach for classifying diabetic retinopathy subtypes, *Frontiers in Medicine* 10 (2024) 1293019.
- [296] H. Jiang, M. Gao, Z. Liu, C. Tang, X. Zhang, S. Jiang, W. Yuan, J. Liu, Glanceseg: Real-time microaneurysm lesion segmentation with gaze-map-guided foundation model for early detection of diabetic retinopathy, *IEEE Journal of Biomedical and Health Informatics* (2024).
- [297] Y. Liu, E. Xia, C. Sun, Z. Zhou, Crma-unet: Cnn+resmamba-based and attentional mechanisms for retinal vessel segmentation, *Expert Systems with Applications* (2025) 129286.
- [298] J. Liu, Y. Zeng, J. Liang, Y. Yang, Y. Zhang, E. Cai, X. Sheng, H. Cai, Mm-unet: Morph mamba u-shaped convolutional networks for retinal vessel segmentation, *arXiv preprint arXiv:2511.02193* (2025).
- [299] J. Jordan, M. A. Lor, P. Koulen, M.-L. Shyu, S.-C. Chen, Mdf-mlm: Deep fusion through cross-modal feature alignment for contextually aware fundoscopic image classification, *arXiv preprint arXiv:2509.21358* (2025).