

OvAi Focus: AI-based Multi-class Segmentation of Functional Ovaries and Adnexal Masses in Gynecological Ultrasound

Niccolò Tallone^{1,*†}, Francesca Salis^{1,†}, Pio Raffaele Fina^{1,†}, Roberta Massobrio², Rosilari Bellacosa Marotti¹, Daniele Conti¹, Luca Fuso², Luca Mariani², Annamaria Ferrero², Alessandro Arena³, Stefano Cosma⁴, Dan Grisaru⁵, Angelo Lacalandra⁷, Renato Seracchioli³, Marianna Roccio⁶ and Federica Gerace¹

¹SynDiag s.r.l., Turin, Italy

²Academic Division of Gynecology and Obstetrics, University of Turin, Azienda Ospedaliera Ordine Mauriziano, Turin, Italy

³Division of Gynaecology and Human Reproduction Physiopathology, IRCCS Azienda Ospedaliero-Universitaria di Bologna, Bologna, Italy

⁴Obstetric and Gynecology Unit, Ospedale Sant'Anna, Department of Surgical Sciences, University of Turin, Turin, Italy

⁵Tel Aviv Sourasky Medical Center, Tel Aviv, Israel

⁶Obstetric and Gynecology Unit, Policlinico San Matteo di Pavia, Pavia, Italy

⁷Obstetric and Gynecology Unit, Presidio Ospedaliero Ospedale Martini, Turin, Italy

Abstract

Ovarian cancer is the deadliest gynecological malignancy; accurate and objective segmentation of adnexal masses and functional ovaries in ultrasound (US) remains challenging due to operator variability and morphological complexity. We present OvAi Focus (SynDiag s.r.l., Italy), a stand-alone AI software medical device that performs multi-class semantic segmentation of functional ovaries and adnexal masses, distinguishing cystic from solid components. The system was trained and independently validated on a multicenter dataset of 1,081 adult women from 6 centers across Italy and Israel. Segmentation achieved DICE scores of 0.87 (complete lesion), 0.85 (cystic), 0.68 (solid), and 0.62 (functional ovary), in line with or superior to state-of-the-art approaches across heterogeneous acquisition settings.

Keywords

ovarian cancer, ultrasound segmentation, medical device, deep learning, adnexal masses

1. Introduction

Ovarian cancer is the eighth most common cancer and eighth leading cause of cancer death among women worldwide, with 324,603 new cases and 206,956 deaths estimated globally in 2022 [1, 2]. The asymptomatic nature of adnexal masses in the vast majority of cases increases the difficulty of early-stage detection. This is especially critical for malignant lesions diagnosed at stages III–IV, where the survival rate drops to 17–39% [3, 4]. Moreover, the healthy ovary exhibits high physiological and morphological variability, thus making the discrimination of pathological findings more complex.

Ultrasound (US) is the primary imaging modality for gynecological evaluation; however, its diagnostic accuracy largely depends on the operator's experience and subjective interpretation [5]. The International Ovarian Tumor Analysis (IOTA) group introduced standardized terminology, predictive models, and risk stratification tools [6, 7, 8, 9, 10] to overcome these limitations. Despite the efforts, their application is still influenced by the experience level, limiting broader adoption outside specialized centers [11].

In the last decades, several AI-based approaches have targeted whole-lesion segmentation and benign/malignant classification [12, 13, 14]: Barcroft et al. [12] achieved DICE 0.85–0.88 for whole-mass

Ital-IA 2026: 6th National Conference on Artificial Intelligence, organized by CINI, June 18-19, 2026, Rome, Italy

*Corresponding author.

†These authors contributed equally.

✉ niccolo.tallone@syndiag.ai (N. Tallone); francesca.salis@syndiag.ai (F. Salis); pio.fina@syndiag.ai (P. R. Fina)



© 2026 Copyright for this paper by its authors. Use permitted under Creative Commons License Attribution 4.0 International (CC BY 4.0).

delineation; Whitney et al. [13] proposed a U-Net-based model with median DICE 0.91, without quantitative validation of solid and cystic component separation; Dai et al. [14] reported DICE 0.887 (internal) and 0.819 (external) for full-mass delineation, and DICE 0.69 ± 0.26 for healthy ovary segmentation on static images. Conversely, the simultaneous segmentation of solid and cystic components alongside functional ovary delineation has not been jointly addressed or validated in a multicenter pipeline.

This paper presents OvAi Focus, an AI software medical device that fills this gap by providing multi-class segmentation of functional ovaries and adnexal mass components, distinguishing cystic from solid regions.

2. Materials & Methods

2.1. OvAi Focus

OvAi Focus is a stand-alone software medical device designed to support clinicians in describing functional ovaries and characterizing adnexal lesions.

2.1.1. Segmentation Module

The module operates as a cascade of two sub-modules (Figure 1).

Fan-Beam sub-module. Built on DeepLabV3+ [15] with an EfficientNet-B0 encoder [16], this sub-module performs binary semantic segmentation to distinguish the foreground (interior of the fan-beam cone) from the background (the complementary area of the image).

Medical imaging data frequently contains non-anatomical information burned into the pixel data, such as Protected Health Information (PHI) and acquisition settings (e.g., probe orientation markers, depth, and gain values). In US imaging, this information typically resides in the background area outside the fan-beam cone. As demonstrated in prior literature [17, 18], deep learning models may exploit these non-anatomical cues to form spurious correlations with the target variable, a phenomenon known as Shortcut Learning [19], thereby hindering generalization. The Fan-Beam module addresses this by automatically detecting and isolating the fan-beam cone, ensuring that downstream processing operates exclusively on the masked foreground containing clinically relevant data.

Organ Segmentation sub-module. Built on a U-Net [20] with an EfficientNet-B3 encoder [16], this sub-module accepts the cropped ROI from the Fan-Beam mask and classifies pixels into three categories: functional ovary, cystic adnexal mass components, and solid adnexal mass components. Predicted masks are overlaid on the US data for clinical review.

2.1.2. Training

Both models were trained in a supervised setting on US data (images and videos) paired with manually annotated ground-truth masks. Hyperparameters (batch size, learning rate, number of epochs) were selected via k-fold cross-validation; final production models were retrained on the full training set and evaluated on an independent held-out test set to ensure unbiased performance estimates.

2.2. Dataset and Ethics

Patients were prospectively and retrospectively enrolled from September 2019 to August 2025 across 6 clinical centers in Italy and Israel (A.O. Ordine Mauriziano di Torino, A.O.U. Città della Salute e della Scienza Ospedale Sant’Anna, Presidio Ospedaliero Ospedale Martini, IRCCS AOU Policlinico Sant’Orsola Malpighi, Policlinico San Matteo di Pavia, and Tel Aviv Sourasky Medical Center), following IRB approval at each site and the Declaration of Helsinki. A subset of 1,081 adult women was selected (mean age 52.45 ± 16.40 years), including cases with functional ovaries only, adnexal masses

SEGMENTATION MODULE

A. FAN BEAM SEGMENTATION



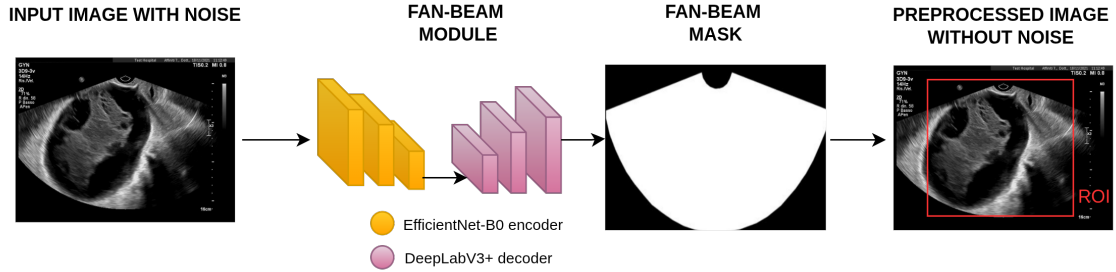

B. ORGAN SEGMENTATION

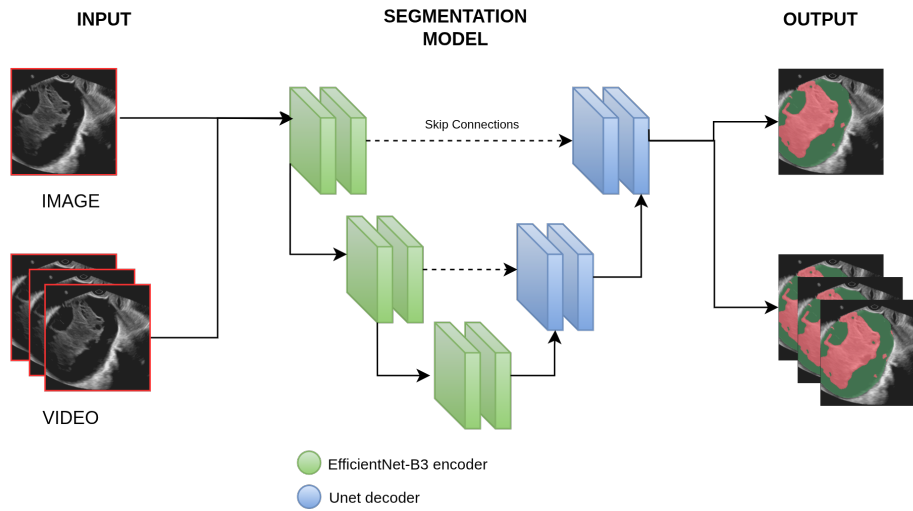

Figure 1: Segmentation module: Fan-Beam (A) and Organ Segmentation (B) sub-modules.

only, and both. Data were acquired on multiple commercial sonograph platforms (Philips, GE, Samsung) using transvaginal and/or transabdominal probes.

The segmentation dataset comprised 1,004 clinical cases: training set of 745 cases (499 adnexal masses only, 135 functional ovaries only, 111 with both structures) for a total of 1,801 items (804 videos, 997 images; 1,180 B-mode, 621 Doppler); independent test set of 259 cases (175 adnexal masses only, 47 functional ovaries only, 37 with both structures) for a total of 676 items (364 videos, 312 images; 420 B-mode, 256 Doppler).

2.3. Evaluation

Segmentation performance was evaluated by comparing predicted masks against manually annotated ground-truth masks. A clinical team trained and supervised by expert gynecologists labeled ground-truth masks of functional ovaries, cystic components, and solid components using the Labelbox platform (Labelbox Inc., USA); each mask was individually reviewed by an expert medical doctor. Performance metrics (IoU, DICE, Precision, Recall) were aggregated via micro-averaging [21], which pools all pixels across the dataset and weights contributions proportionally to structure size, thereby reflecting expected performance over the full dataset rather than overemphasizing rare or atypical cases.

3. Results

Table 1 reports segmentation performance on the independent test set. The model achieved DICE 0.87 for the complete lesion, 0.85 for cystic components, 0.68 for solid components, and 0.62 for functional ovary. All metrics follow a consistent trend across categories, confirming the robustness of the evaluation.

Table 1
Segmentation performance on the independent test set.

Metric	Lesion solid	Lesion cystic	Complete lesion	Functional ovary
IoU	0.51	0.74	0.77	0.45
DICE	0.68	0.85	0.87	0.62
Precision	0.75	0.85	0.90	0.63
Recall	0.62	0.85	0.85	0.61

4. Discussion

Segmentation results are in line with or superior to comparable state-of-the-art approaches. The model achieved its best results for cystic components (DICE 0.85, IoU 0.74), attributable to the homogeneous content and clearer US boundaries characteristic of cystic regions. Solid components were more challenging (DICE 0.68, IoU 0.51), reflecting their heterogeneous echogenic patterns and less well-defined borders. To our knowledge, no reference values exist in the literature for solid and cystic component segmentation separately, highlighting the novelty of this contribution.

Complete lesion DICE (0.87) is comparable to Dai et al. [14] (0.89 internal, 0.82 external), Barcroft et al. [12] (0.85), and Whitney et al. [13] (0.91 median). Functional ovary DICE (0.62) falls within the uncertainty range of Dai et al. (0.69 ± 0.26), despite our dataset including both images and videos and a higher prevalence of mass cases (83% of the cohort) relative to functional ovaries (30%), and despite the lack of sharp anatomical boundaries and high inter-patient morphological variability of the ovary. All metrics exhibit a consistent trend across categories, confirming that relative segmentation performance is independent of the metric adopted and that observed differences reflect the intrinsic US characteristics of each structure.

5. Conclusion

OvAi Focus is the first validated AI software medical device to simultaneously segment functional ovaries and adnexal mass components (cystic and solid) in gynecological US. Validated on an independent multicenter dataset of 1,081 patients, it achieves state-of-the-art whole-lesion segmentation and extends multi-class delineation to solid and cystic components separately — a task not previously validated in the literature. Strengths include multicenter design, independent test sets, strict data-leakage prevention, and heterogeneous acquisition settings. Future work will expand dataset diversity, integrate the device into prospective clinical workflows, and extend validation to additional segmentation targets.

Declaration on Generative AI

During the preparation of this work, the authors used Gemini (Google) in order to: Grammar and spelling check. After using this tool, the authors reviewed and edited the content as needed and take full responsibility for the publication’s content.

References

- [1] G. Caruso, S. J. Weroha, W. Cliby, Ovarian cancer: a review, *Jama* (2025).
- [2] International Agency for Research on Cancer (IARC) and World Health Organization, Ovary cancer fact sheet – globocan 2022, <https://gco.iarc.who.int/media/globocan/factsheets/cancers/25-ovary-fact-sheet.pdf>, 2024. Accessed: 2026-02-04.
- [3] R. Kamal, S. Hamed, S. Mansour, Y. Mounir, S. Abdel Sallam, Ovarian cancer screening—ultrasound; impact on ovarian cancer mortality, *The British journal of radiology* 91 (2018) 20170571.
- [4] K. H. Lu, Screening for ovarian cancer in asymptomatic women, *Jama* 319 (2018) 557–558.
- [5] D. Fischerova, D. Cibula, Ultrasound in gynecological cancer: is it time for re-evaluation of its uses?, *Current Oncology Reports* 17 (2015) 28.
- [6] D. Timmerman, L. Valentin, T. Bourne, W. Collins, H. Verrelst, I. Vergote, Terms, definitions and measurements to describe the sonographic features of adnexal tumors: a consensus opinion from the international ovarian tumor analysis (iota) group, *Ultrasound in Obstetrics and Gynecology: The Official Journal of the International Society of Ultrasound in Obstetrics and Gynecology* 16 (2000) 500–505.
- [7] D. Timmerman, A. C. Testa, T. Bourne, L. Ameye, D. Jurkovic, C. Van Holsbeke, D. Paladini, B. Van Calster, I. Vergote, S. Van Huffel, et al., Simple ultrasound-based rules for the diagnosis of ovarian cancer, *Ultrasound in Obstetrics and Gynecology: The Official Journal of the International Society of Ultrasound in Obstetrics and Gynecology* 31 (2008) 681–690.
- [8] D. Timmerman, B. Van Calster, A. Testa, L. Savelli, D. Fischerova, W. Froyman, L. Wynants, C. Van Holsbeke, E. Epstein, D. Franchi, et al., Predicting the risk of malignancy in adnexal masses based on the simple rules from the international ovarian tumor analysis group, *American journal of obstetrics and gynecology* 214 (2016) 424–437.
- [9] B. Van Calster, K. Van Hoorde, L. Valentin, A. C. Testa, D. Fischerova, C. Van Holsbeke, L. Savelli, D. Franchi, E. Epstein, J. Kaijser, et al., Evaluating the risk of ovarian cancer before surgery using the adnex model to differentiate between benign, borderline, early and advanced stage invasive, and secondary metastatic tumours: prospective multicentre diagnostic study, *Bmj* 349 (2014).
- [10] R. F. Andreotti, D. Timmerman, L. M. Strachowski, W. Froyman, B. R. Benacerraf, G. L. Bennett, T. Bourne, D. L. Brown, B. G. Coleman, M. C. Frates, et al., O-rads us risk stratification and management system: a consensus guideline from the acr ovarian-adnexal reporting and data system committee, *Radiology* 294 (2020) 168–185.
- [11] E. Meys, I. Rutten, R. Kruitwagen, B. Slangen, S. Lambrechts, H. Mertens, E. Nolting, D. Boskamp, T. Van Gorp, Simple rules, not so simple: the use of international ovarian tumor analysis (iota) terminology and simple rules in inexperienced hands in a prospective multicenter cohort study, *Ultraschall in der Medizin-European Journal of Ultrasound* 38 (2017) 633–641.
- [12] J. F. Barcroft, K. Linton-Reid, C. Landolfo, M. Al-Memar, N. Parker, C. Kyriacou, M. Munaretto, M. Fantauzzi, N. Cooper, J. Yazbek, et al., Machine learning and radiomics for segmentation and classification of adnexal masses on ultrasound, *npj Precision Oncology* 8 (2024) 41.
- [13] H. M. Whitney, R. Yoeli-Bik, J. S. Abramowicz, L. Lan, H. Li, R. E. Longman, E. Lengyel, M. L. Giger, Ai-based automated segmentation for ovarian/adnexal masses and their internal components on ultrasound imaging, *Journal of Medical Imaging* 11 (2024) 044505–044505.
- [14] W.-L. Dai, Y.-N. Wu, Y.-T. Ling, J. Zhao, S. Zhang, Z.-W. Gu, L.-P. Gong, M.-N. Zhu, S. Dong, S.-C. Xu, et al., Development and validation of a deep learning pipeline to diagnose ovarian masses using ultrasound screening: a retrospective multicenter study, *EClinicalMedicine* 78 (2024).
- [15] L.-C. Chen, Y. Zhu, G. Papandreou, F. Schroff, H. Adam, Encoder-decoder with atrous separable convolution for semantic image segmentation, in: *Proceedings of the European conference on computer vision (ECCV)*, 2018, pp. 801–818.
- [16] M. Tan, Q. Le, Efficientnet: Rethinking model scaling for convolutional neural networks, in: *International conference on machine learning*, PMLR, 2019, pp. 6105–6114.
- [17] C. Vasquez-Venegas, C. Wu, S. Sundar, R. Proa, F. J. Beloy, J. R. Medina, M. McNichol, K. Parvata-

- neni, N. Kurtzman, F. Mirshawka, et al., Detecting and mitigating the clever hans effect in medical imaging: a scoping review, *Journal of Imaging Informatics in Medicine* 38 (2025) 2563–2579.
- [18] C. Ong Ly, B. Unnikrishnan, T. Tadic, T. Patel, J. Duhamel, S. Kandel, Y. Moayedi, M. Brudno, A. Hope, H. Ross, et al., Shortcut learning in medical ai hinders generalization: method for estimating ai model generalization without external data, *NPJ digital medicine* 7 (2024) 124.
 - [19] R. Geirhos, J.-H. Jacobsen, C. Michaelis, R. Zemel, W. Brendel, M. Bethge, F. A. Wichmann, Shortcut learning in deep neural networks, *Nature Machine Intelligence* 2 (2020) 665–673.
 - [20] O. Ronneberger, P. Fischer, T. Brox, U-net: Convolutional networks for biomedical image segmentation, in: *International Conference on Medical image computing and computer-assisted intervention*, Springer, 2015, pp. 234–241.
 - [21] A. Reinke, M. D. Tizabi, M. Baumgartner, M. Eisenmann, D. Heckmann-Nötzel, A. E. Kavur, T. Räd-sch, C. H. Sudre, L. Acion, M. Antonelli, et al., Understanding metric-related pitfalls in image analysis validation, *Nature methods* 21 (2024) 182–194.