

3D MRI-Based Alzheimer’s Disease Classification Using Multi-Modal 3D CNN with Leakage-Aware Subject-Level Evaluation

Md Sifat*, Sania Akter*, Akif Islam*, Md. Ekramul Hamid*,
Abu Saleh Musa Miah†, Najmul Hassan†, Md Abdur Rahim‡, Jungpil Shin†

*University of Rajshahi, Rajshahi, Bangladesh

†University of Aizu, Aizuwakamatsu, Japan

‡Pabna University of Science and Technology, Pabna, Bangladesh

midsifat371@gmail.com, saniaaker@gmail.com, iamakifislam@gmail.com, ekram_hamid@ru.ac.bd
musa@u-aizu.ac.jp, d8225102@u-aizu.ac.jp, rahim@pust.ac.bd, jpshin@u-aizu.ac.jp

Abstract—Deep learning has become an important tool for Alzheimer’s disease (AD) classification from structural MRI. Many existing studies analyze individual 2D slices extracted from MRI volumes, while clinical neuroimaging practice typically relies on the full three-dimensional structure of the brain. From this perspective, volumetric analysis may better capture spatial relationships among brain regions that are relevant to disease progression. Motivated by this idea, this work proposes a multi-modal 3D convolutional neural network for AD classification using raw OASIS-1 MRI volumes. The model combines structural T1 information with gray matter, white matter, and cerebrospinal fluid probability maps obtained through FSL FAST segmentation in order to capture complementary neuroanatomical information. The proposed approach is evaluated on the clinically labelled OASIS-1 cohort using 5-fold subject-level cross-validation, achieving a mean accuracy of $72.34\% \pm 4.66\%$ and a ROC-AUC of 0.7781 ± 0.0365 . GradCAM visualizations further indicate that the model focuses on anatomically meaningful regions, including the medial temporal lobe and ventricular areas that are known to be associated with Alzheimer’s-related structural changes. To better understand how data representation and evaluation strategies may influence reported performance, additional diagnostic experiments were conducted on a slice-based version of the dataset under both slice-level and subject-level protocols. These observations help provide context for the volumetric results. Overall, the proposed multi-modal 3D framework establishes a reproducible subject-level benchmark and highlights the potential benefits of volumetric MRI analysis for Alzheimer’s disease classification.

Index Terms—Alzheimer’s disease, MRI classification, subject-level splitting, multi-modal 3D CNN, OASIS-1

I. INTRODUCTION

Alzheimer’s disease (AD) is the most common form of dementia and a major global health challenge, affecting more than 55 million people worldwide [1]. Because AD is progressive and irreversible, earlier and more reliable diagnosis remains important for clinical monitoring, treatment planning, and supportive care. Structural magnetic resonance imaging (MRI) is therefore widely used in AD research because it can reveal neuroanatomical changes associated with disease progression, including hippocampal atrophy, cortical thinning, and ventricular enlargement [2].

Deep learning has become a popular approach for automated AD classification from MRI, with many studies reporting very high accuracies on public datasets such as OASIS-1 [3]. However, high numerical performance does not necessarily imply meaningful clinical learning. A central question therefore arises: are these models truly learning disease-relevant neuroanatomical patterns, or are they relying on surrounding image characteristics, preprocessing artefacts, and subject-specific cues? This question is especially important in medical imaging, where strong predictive performance alone does not guarantee clinically meaningful learning.

One important factor influencing reported performance is how MRI data are partitioned. Because a volumetric MRI contains many highly similar 2D slices from the same subject, slice-level splitting can place related slices across training, validation, and test sets. In such patient-dependent settings, a model may appear highly accurate while failing to generalize at the subject level [4], [5]. A second concern involves dataset construction. Publicly redistributed versions of OASIS-1, especially Kaggle-derived slice datasets, are convenient to use but do not always clearly document subject selection, preprocessing, or label handling. In some cases, unlabeled subjects may effectively be treated as healthy controls, introducing further uncertainty into reported results.

Motivated by these concerns, this work proposes a leakage-aware multi-modal 3D CNN for Alzheimer’s disease classification using raw OASIS-1 MRI volumes. The model integrates structural T1 information with tissue probability maps derived from segmentation to capture complementary neuroanatomical signals. To better understand discrepancies reported in the literature, we additionally conduct diagnostic experiments using slice-based datasets under different evaluation protocols.

The main contributions of this paper are as follows:

- 1) We propose a multi-modal 3D CNN for Alzheimer’s disease classification from raw OASIS-1 MRI volumes, integrating T1 intensity with GM, WM, and CSF probability maps.

- 2) We establish a leakage-aware subject-level evaluation protocol using 5-fold stratified cross-validation on the clinically labelled OASIS-1 cohort.
- 3) We provide interpretability analysis using GradCAM to examine whether model decisions align with known Alzheimer’s-related anatomical regions.
- 4) We report supporting diagnostic observations on a slice-based Kaggle-derived dataset to illustrate how evaluation protocols can affect reported performance.

II. RELATED WORK

Deep learning has become a widely used approach for Alzheimer’s disease (AD) classification from structural MRI. Recent studies have explored a range of architectures, including convolutional neural networks, transformer-based models, and hybrid designs. For example, Al-malki et al. [6] proposed a hybrid ResNet101–ViT architecture for four-class AD staging and reported 98.7% accuracy on OASIS-1. Keles et al. [7] combined pseudo-color transformation with a Vision Transformer and reported 99.79% accuracy with perfect AUC. Dag et al. [8] introduced a lightweight CNN operating on sagittal MRI slices and achieved 97–98% accuracy, while Ullah et al. [9] combined ResNet50 and ViT features through adaptive attention and reported 99.42% accuracy. Other studies have explored alternative feature representations, such as topological feature fusion with DenseNet121 [10].

Many of these approaches operate on two-dimensional slices extracted from volumetric MRI scans. Slice-based representations are computationally efficient and allow models to learn from a large number of training samples derived from each MRI volume, which has contributed to their popularity in the literature. However, several methodological studies have noted that evaluation strategies can influence the reported performance when working with slice-based data. In particular, when multiple highly similar slices originate from the same subject, partitioning the dataset at the slice level may lead to higher reported accuracy compared to protocols that evaluate generalization at the subject level.

This observation has been discussed in prior neuroimaging studies. Tufail et al. [11] evaluated several deep architectures on OASIS-1 using subject-level cross-validation and reported accuracies between 63% and 65%. Similarly, Yagis et al. [12] compared multiple CNN models and observed a decrease in accuracy when transitioning from slice-level to subject-level evaluation protocols. Other analyses have also emphasized the importance of carefully designing data partitioning strategies for volumetric medical imaging datasets [4], [5]. These works suggest that considering the subject as the primary unit of evaluation may provide a more clinically meaningful estimate of model generalization in MRI-based studies.

Interpretability has also become an important aspect of AD classification research. Visualization techniques such as GradCAM [13] are often used to examine the brain regions that contribute to model predictions. In AD-related MRI analysis, meaningful activation is typically expected in regions such as the hippocampus, medial temporal lobe, entorhinal

TABLE I
CLINICAL DEMENTIA RATING (CDR) CATEGORIES USED IN OASIS-1

CDR Value	Clinical Category
0.0	Non-demented
0.5	Very mild dementia
1.0	Mild dementia
2.0	Moderate dementia

cortex, and ventricular areas that are associated with disease progression [2]. Such analyses can help determine whether the learned representations align with known neuroanatomical patterns.

A. Research Gap

Although many deep learning models have reported strong performance for AD classification, several methodological aspects remain underexplored. First, while slice-based approaches are widely used and computationally efficient, volumetric MRI inherently contains three-dimensional structural relationships that may not be fully captured by individual slices. Second, differences in evaluation protocols across studies make direct comparison of reported results challenging. Finally, relatively few studies examine whether model predictions correspond to clinically meaningful anatomical regions.

Motivated by these considerations, this work investigates Alzheimer’s disease classification using a multi-modal 3D convolutional neural network applied directly to raw OASIS-1 MRI volumes. By integrating structural T1 images with gray matter, white matter, and cerebrospinal fluid probability maps and evaluating the model using subject-level cross-validation, the proposed approach aims to provide a reproducible volumetric benchmark while also examining the anatomical plausibility of model predictions through GradCAM analysis.

III. METHODOLOGY

This section presents the proposed leakage-aware multi-modal 3D CNN for Alzheimer’s disease classification from raw OASIS-1 MRI volumes. The method is designed to preserve volumetric neuroanatomical structure, integrate complementary tissue-based information, and evaluate performance under strict subject-level validation.

A. Dataset Description

1) *Raw OASIS-1 Overview*: The Open Access Series of Imaging Studies (OASIS-1) [3] is a widely used public neuroimaging dataset containing cross-sectional T1-weighted structural MRI scans from 416 subjects aged 18–96 years. Among these, 100 subjects over the age of 60 were clinically diagnosed with very mild to moderate Alzheimer’s disease. Dementia severity in OASIS-1 is annotated using the Clinical Dementia Rating (CDR) scale, which categorizes subjects into non-demented, very mild, mild, and moderate dementia groups, as summarized in Table I.

2) *Labelled Subset Used in This Study*: Although OASIS-1 contains 416 subjects with 436 MRI scans, only 235 subjects have available CDR annotations suitable for supervised dementia classification. The remaining subjects do not include CDR labels and were therefore excluded from the experiments. The resulting clinically labelled cohort used in this study is summarized in Table II. This subset forms the basis of the raw-volume experiments reported later in this work.

3) *Kaggle-Derived OASIS-1 Slice Dataset*: A widely used Kaggle redistribution of OASIS-1 provides the data as pre-extracted 2D JPEG slices instead of the original 3D MRI volumes. To examine its relationship with the raw dataset, subject identifiers were traced from slice captions and compared with the clinically labelled OASIS-1 cohort used in this study. The class-wise composition of the Kaggle-derived dataset is summarized in Table III.

The Kaggle dataset contains 366 unique subjects, whereas the clinically labelled raw OASIS-1 subset used in this study includes 235 subjects. This difference indicates that the re-distributed slice dataset does not correspond exactly to the labelled raw cohort and may reflect differences in subject inclusion or preprocessing procedures. Visual inspection of the slices also suggests the presence of residual skull boundaries and background regions that may influence 2D model behavior.

B. Problem Formulation

The clinically labelled OASIS-1 subset used in this study contains 235 subjects with Clinical Dementia Rating (CDR) annotations. Because the Moderate Dementia category contains only two subjects, fine-grained multi-class subject-level evaluation is not statistically stable. Therefore, the task is formulated as a binary classification problem in which subjects with $CDR = 0$ are assigned to the *Non-Demented* class and all subjects with $CDR > 0$ are grouped into a single *Demented* class. This yields 135 Non-Demented and 100 Demented subjects.

C. Raw MRI Preprocessing Pipeline

The proposed method operates directly on raw T1-weighted NIfTI volumes from the OASIS-1 dataset [3]. Each MRI volume originally has a spatial size of $256 \times 256 \times 128$. To generate anatomically aligned multi-modal inputs, preprocessing was performed using ANTsPy 0.6.1 and FSL.

N4 bias-field correction was first applied to reduce intensity non-uniformity [14]. Non-brain tissues were then removed using FSL BET [15], followed by affine registration to the MNI152 template using FSL FLIRT for spatial alignment

TABLE II
DISTRIBUTION OF THE CLINICALLY LABELLED OASIS-1 COHORT

CDR	Label	N	Mean Age	Mean MMSE	Male	Female
0.0	Non-demented	135	69.07	29.10	38	97
0.5	Very mild AD	70	76.21	25.64	31	39
1.0	Mild AD	28	77.75	21.68	9	19
2.0	Moderate AD	2	82.00	15.00	1	1

TABLE III
DISTRIBUTION OF THE KAGGLE-DERIVED OASIS-1 SLICE DATASET

Class	Unique Subjects	Total Slices
Non-demented	285	67,222
Very mild dementia	58	13,725
Mild dementia	21	5,002
Moderate dementia	2	488
Total	366	86,437

across subjects. Tissue segmentation was subsequently performed with FSL FAST [16] to obtain gray matter (GM), white matter (WM), and cerebrospinal fluid (CSF) probability maps.

Finally, the bias-corrected T1 image and the three tissue probability maps were normalized and stacked into a four-channel representation. After preprocessing, each subject is represented as a 3D tensor of size $(91 \times 109 \times 91 \times 4)$ corresponding to T1, GM, WM, and CSF.

D. Supporting Diagnostic Experiments on the Slice-Based Dataset

To provide additional context for the raw-volume results and to examine how evaluation protocols affect reported performance, two supporting diagnostic experiments were conducted on the Kaggle-derived OASIS-1 slice dataset. In the first experiment, slices were split at the slice level, replicating a common setting in the literature. In the second experiment, strict subject-level separation was enforced using a 70/15/15 subject-level train, test, validation split, ensuring that no subject appeared in more than one partition.

E. Proposed Multi-Modal 3D CNN

The proposed model is a multi-modal 3D convolutional neural network that takes four complementary inputs from each MRI volume: the bias-corrected T1 image and the corresponding gray matter (GM), white matter (WM), and cerebrospinal fluid (CSF) probability maps. As shown in Fig. 1, the network follows a late-fusion design in which each modality is processed independently before the learned features are combined for final classification.

This design is motivated by the different roles of the input channels. The T1 volume preserves structural intensity information, while the GM, WM, and CSF maps provide tissue-specific cues that may reflect Alzheimer’s-related changes more explicitly. In particular, gray matter loss and ventricular CSF enlargement are well-known structural markers of disease progression [2]. Processing each modality separately therefore allows the network to learn features that are better matched to the characteristics of each signal before fusion [17]–[19].

Each modality-specific branch is implemented as a lightweight 3D CNN with three Conv3D–BatchNorm–ReLU blocks having output channels of 16, 32, and 64, respectively [20], [21]. Max-pooling is applied after the first two blocks, and a final global average pooling layer produces a compact 64-dimensional embedding for each modality [22]. The four embeddings are then concatenated into a 256-dimensional fused representation, which is passed through a

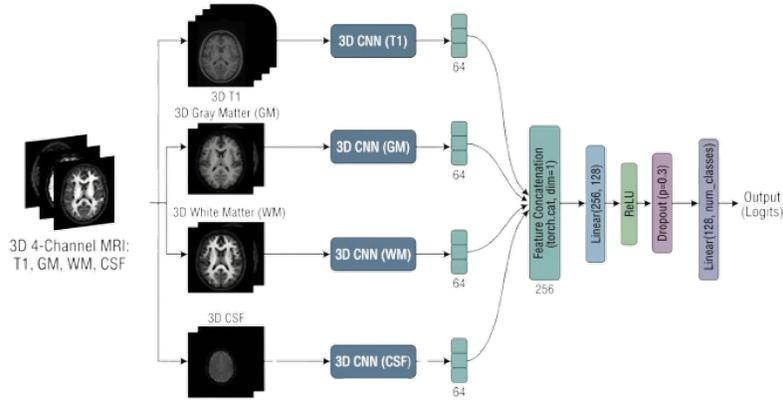

Fig. 1. Overview of the proposed multi-modal 3D CNN architecture, where modality-specific encoders process T1, GM, WM, and CSF inputs independently and their learned representations are fused through a shared late-fusion classification head for binary dementia classification.

shared classification head consisting of Linear(256 \rightarrow 128), ReLU, Dropout($p = 0.30$), and Linear(128 \rightarrow 2) layers. Dropout is used to improve regularization and reduce co-adaptation among fused features [23].

Overall, the proposed architecture learns both modality-specific structural patterns and their joint interactions, providing a compact and interpretable framework for Alzheimer’s disease classification from raw volumetric MRI.

F. Training and Leakage-Aware Evaluation Protocol

The proposed model was evaluated on all 235 clinically labelled subjects using 5-fold stratified cross-validation. This protocol was designed to preserve the class distribution of the dataset, maintaining an approximately 57:43 ratio between Non-demented and Demented subjects in each fold. In each iteration, one fold, containing about 47 subjects, was held out for testing, while the remaining subjects were further divided into training and validation subsets using a 90/10 split.

A new model was trained independently for every fold so that each subject appeared in the test set exactly once across the full evaluation. To ensure strict subject-level separation, a post-hoc intersection check was also performed, confirming that no subject appeared simultaneously in the training, validation, and test partitions of any fold. This protocol was adopted to provide a more reliable estimate of subject-level generalization.

Fig. 2. Preprocessed multi-channel MRI input. Channel 0: bias-corrected T1 image; Channels 1–3: GM, WM, and CSF probability maps from FSL FAST segmentation.

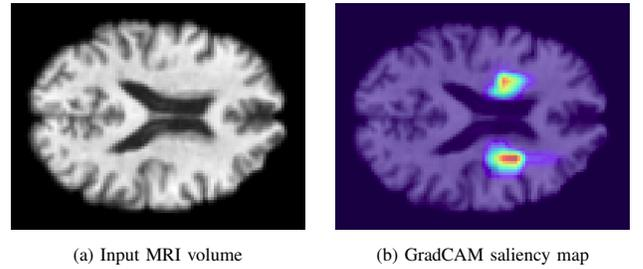

Fig. 3. Qualitative comparison between an input MRI volume and its corresponding GradCAM visualization in the proposed multi-modal 3D framework.

G. Interpretability Analysis

To examine whether the proposed model relied on anatomically meaningful patterns, GradCAM [13] was applied to the trained 3D network. The resulting saliency maps were analyzed qualitatively to assess whether model attention was concentrated in brain regions commonly associated with Alzheimer’s disease, such as the medial temporal lobe and ventricular areas, rather than irrelevant borders or background structures.

IV. RESULTS AND DISCUSSION

A. Results of the Proposed Multi-Modal 3D CNN on Raw OASIS-1

The proposed multi-modal 3D CNN achieved a mean accuracy of $72.34\% \pm 4.66\%$ and a mean ROC-AUC of 0.7781 ± 0.0365 under 5-fold subject-level cross-validation on raw OASIS-1 MRI volumes. These results provide a reproducible subject-level benchmark for Alzheimer’s disease classification using volumetric MRI and multi-modal structural inputs.

As shown in Table IV, performance remains reasonably stable across folds, with the strongest results observed in Folds 1 and 4 and the weakest in Fold 3. The fold-wise results suggest that the model identifies Non-demented subjects more reliably than Demented subjects, indicating that missed positive cases

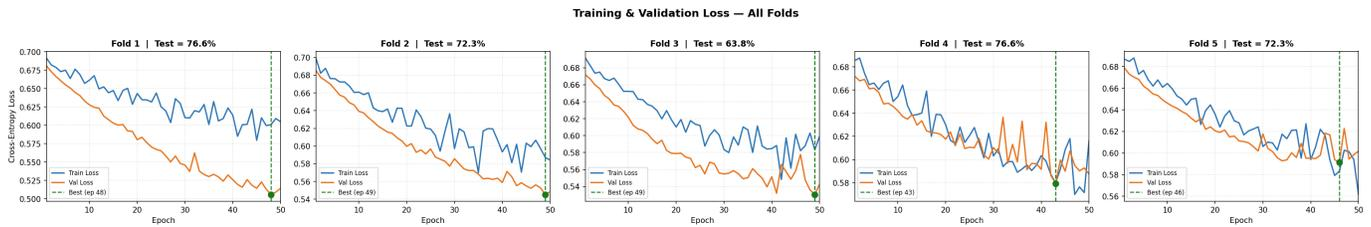

Fig. 4. Training and validation loss curves across the five subject-level cross-validation folds of the proposed multi-modal 3D CNN. The dashed vertical line in each panel marks the epoch of the selected best checkpoint for that fold.

remain an important limitation in the current binary screening setting.

Most importantly, the GradCAM visualization in Fig. 3 shows activation concentrated around medial temporal and ventricular regions that are more consistent with known Alzheimer’s-related structural changes. This suggests that the proposed model captures anatomically meaningful patterns that are more clearly localized in relevant brain regions than those observed in the supporting slice-based experiments. The training dynamics were also stable across folds, as illustrated in Fig. 4.

B. Supporting Diagnostic Experiments on the Slice-Based Dataset

To provide additional context for the final raw-volume results, we also conducted two supporting diagnostic experiments on the Kaggle-derived slice dataset.

1) *Slice-Level Evaluation*: Under the original slice-level evaluation setting, the replicated slice-based pipeline achieved 99.19% test accuracy. While this result appears highly competitive, it was obtained in a setting where highly similar slices from the same subject may appear across training and testing partitions.

The GradCAM example in Fig. 5 shows attention concentrated near borders and surrounding regions rather than clearly localized neuroanatomical structures. This observation motivates further examination under stricter subject-level evaluation.

2) *Subject-Level Evaluation on the Slice Dataset*: After enforcing strict subject-level separation (70/15/15), the accuracy dropped to 79.25% on the 53-subject test set. In addition, class-wise performance became less balanced: the majority

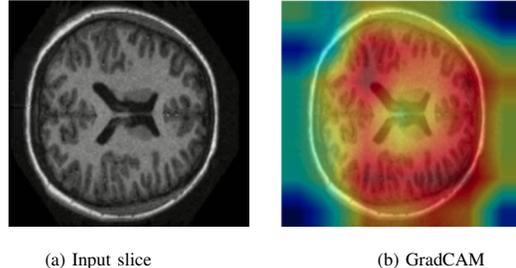

Fig. 5. Slice-level evaluation: input MRI slice and corresponding GradCAM map.

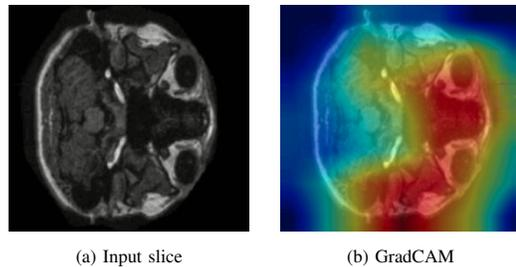

Fig. 6. Subject-level evaluation: input MRI slice and corresponding GradCAM map.

Non-demented class remained easier to identify, whereas Mild Dementia and Very Mild Dementia were more difficult to classify, resulting in a macro-F1 score of 0.435.

Compared with slice level, this subject-level setting provides a more realistic estimate of slice-based generalization. However, the GradCAM example in Fig. 6 still suggests attention around border and background regions, indicating that the slice representation may remain sensitive to superficial cues. These supporting experiments provide context for the stronger anatomical plausibility observed in the final raw-volume multi-modal model.

C. Performance and Anatomical Plausibility of the Proposed Model

Table V places the proposed model in the context of prior subject-level studies on OASIS-1. Compared with earlier 2D slice-based approaches, the proposed multi-modal 3D CNN achieves stronger performance under a similarly strict subject-level evaluation setting. This suggests that combining volumetric T1 information with GM, WM, and CSF probability maps

TABLE IV
PER-FOLD AND MEAN PERFORMANCE OF THE PROPOSED MULTI-MODAL 3D CNN

Fold	Accuracy (%)	ROC-AUC
Fold 1	76.6	0.7759
Fold 2	72.3	0.7926
Fold 3	63.8	0.7093
Fold 4	76.6	0.8130
Fold 5	72.3	0.8000
Mean	72.34 ± 4.66	0.7781 ± 0.0365

helps capture useful structural patterns for Alzheimer’s disease classification.

Beyond numerical performance, the model also shows more meaningful attention patterns. GradCAM visualizations indicate that the network focuses on medial temporal and ventricular regions, which are known to be associated with Alzheimer’s-related structural changes [2]. In contrast, the supporting slice-based experiments often showed stronger activation near borders and background regions, even after subject-level separation. Together, these findings suggest that the proposed volumetric model provides not only a reproducible subject-level benchmark, but also a more anatomically grounded basis for MRI-based AD classification.

D. Clinical Relevance of the Proposed Model

In medical imaging, overly optimistic performance estimates can create a misleading impression of reliability. From this perspective, the proposed model’s ROC-AUC of 0.7781 provides a more credible estimate of discriminative ability under strict subject-level evaluation. In addition, the proposed model’s GradCAM maps highlight medial temporal and ventricular regions that are more consistent with known Alzheimer’s-related structural changes [2]. Although this does not establish clinical readiness, it provides a more trustworthy foundation for future work on MRI-based Alzheimer’s disease classification.

V. CONCLUSION

This paper presented a multi-modal 3D CNN for Alzheimer’s disease classification from raw OASIS-1 MRI volumes under strict subject-level evaluation. By integrating structural T1 images with gray matter, white matter, and cerebrospinal fluid probability maps, the proposed approach provides a more volumetric and anatomically grounded framework for MRI-based analysis. GradCAM visualizations further suggest that the model attends to clinically relevant brain regions. Supporting slice-based experiments also highlight that data representation and evaluation protocol can influence reported results. Although the study is limited by the relatively small labelled cohort, the binary problem formulation, and the lightweight architecture, it provides a reproducible basis for future work on 3D MRI-based Alzheimer’s disease classification.

TABLE V
COMPARISON WITH SUBJECT-LEVEL STUDIES ON OASIS-1

Study	Dataset	Model	Input / Split	Acc. (%)
Tufail et al. [11]	OASIS-1 (416)	InceptionV3, Xception	2D slices, subject-level 5-fold CV	63–65
Yagis et al. [12]	OASIS-1 (200)	VGG16, VGG19, ResNet-18	2D slices, subject-level split	66
Ours	OASIS-1 (235)	Multi-modal CNN	3D 3D volumes, 5-fold subject CV	72.34

REFERENCES

- [1] World Health Organization, “Dementia,” WHO Fact Sheet, Mar. 2023. [Online]. Available: <https://www.who.int/news-room/fact-sheets/detail/dementia>
- [2] C. R. Jack *et al.*, “NIA-AA research framework: Toward a biological definition of Alzheimer’s disease,” *Alzheimer’s & Dementia*, vol. 14, no. 4, pp. 535–562, 2018.
- [3] D. S. Marcus *et al.*, “Open access series of imaging studies (OASIS): Cross-sectional MRI data in young, middle aged, nondemented, and demented older adults,” *Journal of Cognitive Neuroscience*, vol. 19, no. 9, pp. 1498–1507, 2007.
- [4] E. Olivetti *et al.*, “Effect of data leakage in brain MRI classification using 2D convolutional neural networks,” *Scientific Reports*, vol. 11, p. 22544, 2021.
- [5] D. J. Rumala, “How you split matters: Data leakage and subject characteristics studies in longitudinal brain MRI analysis,” 2023, arXiv preprint arXiv:2309.00350; MICCAI FAIMI 2023.
- [6] H. Almalki, A. O. Khadidos, N. Alhebaishi, and E. M. Senan, “Early detection of Alzheimer’s disease progression stages using hybrid of CNN and transformer encoder models,” *Scientific Reports*, vol. 15, p. 16799, 2025.
- [7] F. Ahmed, “Colormap-enhanced vision transformers for MRI-based multiclass Alzheimer’s disease classification,” Dec. 2025, arXiv preprint arXiv:2512.16964. [Online]. Available: <https://arxiv.org/abs/2512.16964>
- [8] A. Dag *et al.*, “ADNet: A CNN model for Alzheimer’s disease diagnosis on OASIS-1 dataset,” *Karamanoglu Mehmetbey University Journal of Engineering and Natural Sciences*, Mar. 2025.
- [9] I. Ullah *et al.*, “Hybrid deep learning architecture with adaptive feature fusion for multi-stage Alzheimer’s disease classification,” *Brain Sciences*, vol. 15, no. 6, p. 612, 2025.
- [10] F. Ahmed, “Hybrid topological and deep feature fusion for accurate MRI-based Alzheimer’s disease severity classification,” 2026, arXiv preprint arXiv:2602.00956. [Online]. Available: <https://arxiv.org/abs/2602.00956>
- [11] A. B. Tufail *et al.*, “Binary classification of Alzheimer’s disease using sMRI imaging modality and deep learning,” *Journal of Digital Imaging*, 2020, pMC7573078.
- [12] E. Yagis *et al.*, “Effect of data leakage in brain MRI classification using 2D convolutional neural networks,” *Scientific Reports*, vol. 11, 2021, pMC8604922.
- [13] R. R. Selvaraju *et al.*, “Grad-CAM: Visual explanations from deep networks via gradient-based localization,” in *Proc. IEEE International Conference on Computer Vision (ICCV)*, 2017, pp. 618–626.
- [14] N. J. Tustison *et al.*, “N4ITK: Improved N3 bias correction,” *IEEE Transactions on Medical Imaging*, vol. 29, no. 6, pp. 1310–1320, 2010.
- [15] S. M. Smith *et al.*, “Advances in functional and structural MR image analysis and implementation as FSL,” *NeuroImage*, vol. 23, pp. S208–S219, 2004.
- [16] Y. Zhang *et al.*, “Segmentation of brain MR images through a hidden Markov random field model and the expectation-maximization algorithm,” *IEEE Transactions on Medical Imaging*, vol. 20, no. 1, pp. 45–57, 2001.
- [17] T. Baltrušaitis, C. Ahuja, and L.-P. Morency, “Multimodal machine learning: A survey and taxonomy,” *IEEE Transactions on Pattern Analysis and Machine Intelligence*, vol. 41, no. 2, pp. 423–443, 2019.
- [18] Z. Kong *et al.*, “Multi-modal data Alzheimer’s disease detection based on 3D convolution,” *Biomedical Signal Processing and Control*, vol. 75, p. 103293, 2022.
- [19] T. Yousaf *et al.*, “A multimodal vision transformer for interpretable fusion of functional and structural neuroimaging data,” *Human Brain Mapping*, vol. 45, no. 17, 2024.
- [20] N. J. Dhinagar *et al.*, “3D CNNs for classification of Alzheimer’s and Parkinson’s disease with T1-weighted brain MRI,” in *Proc. SPIE Medical Information Processing and Analysis*, vol. 12088, 2021, p. 120880W.
- [21] X. Zhang *et al.*, “Classification of the stages of Alzheimer’s disease based on three-dimensional lightweight neural networks,” *PeerJ Computer Science*, vol. 11, p. e2897, 2025.
- [22] M. Lin, Q. Chen, and S. Yan, “Network in network,” in *Proc. International Conference on Learning Representations (ICLR)*, 2014.
- [23] N. Srivastava *et al.*, “Dropout: A simple way to prevent neural networks from overfitting,” *Journal of Machine Learning Research*, vol. 15, pp. 1929–1958, 2014.