
Establishing dermatopathology encyclopedia *DermpathNet* with Artificial Intelligence-Based Workflow[‡]

Ziyang Xu^{1,†}, Mingquan Lin^{2,†}, Yiliang Zhou², Zihan Xu², Seth J. Orlow³, Shane A. Meehan^{3,4}, Alexandra Flamm^{1,4,*}, Ata S. Moshiri^{1,4,*}, Yifan Peng^{2,*}

¹Perelman Department of Dermatology, NYU Grossman School of Medicine, New York, USA

²Department of Population Health Sciences, Weill Cornell Medicine, New York, USA

³Division of Dermatopathology, Mount Sinai Health, New York, USA

⁴Division of Dermatopathology, Perelman Department of Dermatology, NYU Grossman School of Medicine, New York, USA

*Corresponding author(s): alexandra.flamm@nyulangone.org, ata.moshiri@nyulangone.org, yip4002@med.cornell.edu

[†]These authors contributed equally to this work

Abstract

Accessing high-quality, open-access dermatopathology image datasets for learning and cross-referencing is a common challenge for clinicians and dermatopathology trainees. To establish a comprehensive open-access dermatopathology dataset for educational, cross-referencing, and machine-learning purposes, we employed a hybrid workflow to curate and categorize images from the PubMed Central (PMC) repository. We used specific keywords to extract relevant images, and classified them using a novel hybrid method that combined deep learning-based image modality classification with figure caption analyses. Validation on 651 manually annotated images demonstrated the robustness of our workflow, with an F-score of 89.6% for the deep learning approach, 61.0% for the keyword-based retrieval method, and 90.4% for the hybrid approach. We retrieved over 7,772 images across 166 diagnoses and released this fully annotated dataset, reviewed by board-certified dermatopathologists. Using our dataset as a challenging task, we found the current image analysis algorithm from OpenAI inadequate for analyzing dermatopathology images. In conclusion, we have developed a large, peer-reviewed, open-access dermatopathology image dataset, *DermpathNet*, which features a semi-automated curation workflow.

Background & Summary

Clinicians, as well as dermatology and pathology trainees, often struggle to access high-quality, open-access dermatopathology image datasets for diagnostic or educational purposes¹⁻⁶. Physical or digital slides used for teaching are typically proprietary to a specific institution and may include patient identifiers, restricting their broader use⁷⁻⁹. Some sites, such as VisualDx, offer a limited collection of dermatopathology images but require a user subscription¹⁰. Others, like Pathologyoutline.com, provide only a small number of images illustrating classic disease features¹¹. While PathPresenter offers high-resolution digital collections of scanned slides that can be uploaded by any user, not all cases on the platform are peer-reviewed, which may affect reliability¹².

[‡]Accepted by *Scientific Data*.

In this study, we developed a pipeline to accelerate the automated construction of a dermatopathology image dataset using the PubMed Central Open Access Subset (PMC-OA) as our source¹³. PMC-OA is a free, peer-reviewed, open-access platform that hosts an extensive range of biomedical information¹⁴. Specifically, we curated and cataloged images from PMC-OA that correspond to common benign and malignant cutaneous neoplasms, aiming to create a comprehensive dermatopathology dataset for educational purposes, cross-referencing, and machine learning applications. Our approach leveraged a deep learning (DL)-enabled algorithm to facilitate the identification and organization of relevant images. Additionally, we evaluated and compared the precision and recall metrics of traditional keyword-based retrieval against those of our DL-based retrieval algorithms.

Methods

Constructing DermPath Lexicon

We began by compiling a comprehensive list of benign and malignant cutaneous neoplasms to serve as our diagnoses of interest for this proof-of-concept study. We first compiled an initial lexicon with 12 categories, based on input from subject matter experts (SMEs). Next, we searched for symptoms in the UMLS Metathesaurus (version 2023AB) in the English language, using vocabulary sources of “SNOMEDCT_US” and “MeSH”. We included concepts that can be strictly matched in UMLS, along with their narrower concepts (children).

Collecting candidate images from PMC-OA

Using the PubMed API (Entrez Programming Utilities¹⁵), we then searched for PMC-OA articles containing relevant keywords in their titles or abstracts. For instance, the query term for identifying articles related to Angiokeratoma was “Angiokeratoma [Title/Abstract].” The E-utilities tool retrieved the PubMed Central ID (PMCID) for each relevant article, which serves as the unique reference number within the PMC-OA repository.

Next, we used these PMCIDs to obtain the full-text articles in XML format, which adheres to the NISO standard DTD for article publishing¹⁶. We then parsed the XML files to extract figures and their corresponding legends. When figures were presented as compounds containing multiple panels, we separated them into individual panels using an existing deep-learning model developed by Yao et al¹⁷.

Determine dermatopathology-specific images using a hybrid approach

Because the majority of figures retrieved from PMC-OA articles were not dermatopathology images, we developed a hybrid algorithm to accurately identify the relevant image modality. This approach combines a deep learning-based image modality classifier with keyword-based retrieval from the figure captions (**Figure 1**).

Development of image modality classification (DL classifier). First, we trained a deep learning-based image modality classifier using the ImageCLEF 2016 dataset (**Table 1**)¹⁸. Our model architecture was based on DenseNet-121, pre-trained on ImageNet¹⁹. We replaced the original classification layer with a fully connected layer followed by a sigmoid activation function, enabling the model to output the probability of an input image being a pathology image. All images were resized to $224 \times 224 \times 3$ to standardize input dimensions.

We grouped the ImageCLEF 2016 image modality labels into a binary classification scheme for training. Specifically, the “Dermatopathology” class (referred to as ‘light microscopy’ in <https://www.imageclef.org/2016/medical>) was designated as the positive category, and all other modality classes (including radiology, microscopy, and generic biomedical illustrations) were combined into a single

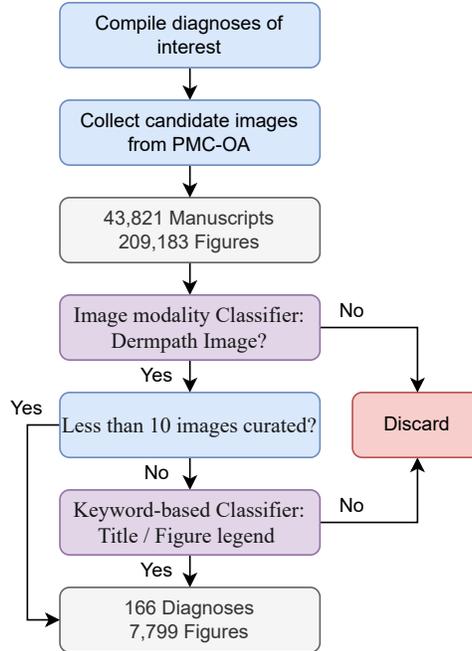

Figure 1: Overview of the Artificial Intelligence empowered workflow for semi-automated retrieval of dermatopathology images from PubMed Central (PMC).

Table 1: Total number of dermatopathology and non-dermatopathology images in the ImageCLEF2016 dataset used for training and validation of the AI image modality classifier used in this study.

	Training	Test
Dermatopathology	696	405
Other image modalities	6,080	3,761
<i>Total</i>	6,776	4,166

“non-pathology” category. This enabled us to train the DL classifier as a binary model.

The models were implemented in Keras with a TensorFlow backend and optimized using the Adam optimizer with a learning rate of 5×10^{-5} . Stochastic image augmentation was applied at three levels: (1) random rotation between 0° and 10° , (2) random translation along the x- and y-axes by up to 10% of the image width or height, and (3) random horizontal and vertical flipping. We evaluated the model’s performance on the ImageCLEF 2016 dataset using precision, recall, and F-score metrics.

Development of a keyword-based classifier. To ensure the highest quality figures for each diagnosis, we implemented an additional filtering step when more than 10 images were retrieved for a particular diagnosis of interest. In these cases, we further screened pathology images based on the presence of specific keywords, such as “H and E”, in the figure legends (**Table 2**). If any of these keywords were found in the corresponding figure legend or manuscript title, the image was deemed relevant to that diagnosis.

Development of a hybrid classifier. Given that more images are retrieved for specific diagnoses than others (depending on the rarity of the diagnoses), we further combined the DL classifier with keyword-based classification. A common diagnosis is one that corresponds to equal or more than 10 images retrieved for the diagnosis, and a less common diagnosis is one with fewer than 10 images retrieved. For common diagnoses, we required retrieved images to be identified by both a DL classifier *AND* keyword-based retrieval. For

Table 2: Keywords used to identify dermatopathology images based on their corresponding figure legends.

H & E	x4	Low power	x10
H and E	x4	Lower power	x10
H&E	4x	Lower-power	x50
hematoxylin and eosin	4x	Nuclei	x50
hematoxylin-eosin	50x	Pathologic	x20
high magnification	100x	Pathology	x20
High power	10x	Pattern	50x
Higher power	10x	Immunofluorescence	x200
Higher-power	100x		200x
Histopathologic	20x		x200
Histopathology	20x		400x
IHC	200x		x400
Immunohistochemistry	x100		400x
low magnification	x100		x400

less common diagnoses, we attempted to maximize the number of retrieved images by relaxing the selection process to allow the retrieved image to be identified by either the DL classifier **OR** keywords.

Quality control of a human-labeled dermatopathology gold standard. To evaluate the performance of the hybrid algorithm, we created a human-labeled gold-standard dataset containing 651 images across six different diagnoses: deep penetrating nevus, fibroepithelioma of Pinkus, glomus tumor, kaposiform hemangioendothelioma, spiradenoma, and warty dyskeratoma. This dataset enabled us to differentiate between pathology images and non-pathology images. Two board-certified dermatopathologists validate the gold-standard dataset. As they have a relatively simple task of differentiating between pathology images and non-pathology images, the inter-reader agreement is 100%.

Performance assessment using the human-labeled dermatopathology gold standard. To evaluate the performance of the hybrid algorithm, we created a human-labeled gold-standard dataset containing 651 images across six different diagnoses: deep penetrating nevus, fibroepithelioma of Pinkus, glomus tumor, kaposiform hemangioendothelioma, spiradenoma, and warty dyskeratoma. This dataset enabled us to differentiate between pathology images and non-pathology images. Images identified as pathology by either the DL-based classifier or the keyword-based approach were compared against this gold standard. We measured the precision, recall, and F-score for each diagnosis to assess the effectiveness of the classification algorithms.

Data Record

The DermPathNet dataset is distributed as a compressed archive containing images (`images.zip`), along with three structured metadata files²⁰. All images are consistently named according to the filename field recorded in the metadata. The file `metadata_figures.csv` links each image to its source article and disease annotation, containing information such as the PubMed Central identifier (`pmcid`), the associated disease label, the filename, and the original figure caption. The file `metadata_ontology.csv` provides standardized disease information using controlled vocabularies, including disease, category, type, UMLS, preferred Name, MESH, and synonyms. The file `metadata_articles.csv` documents the article-level attributes from which the images were derived, including the `pmcid` and `pmid`, article title, publishing journal, and license information. Together, these resources allow users to explore DermPathNet at the level of individual images, disease categories, or source articles, while also ensuring transparent documentation of licensing for all included content.

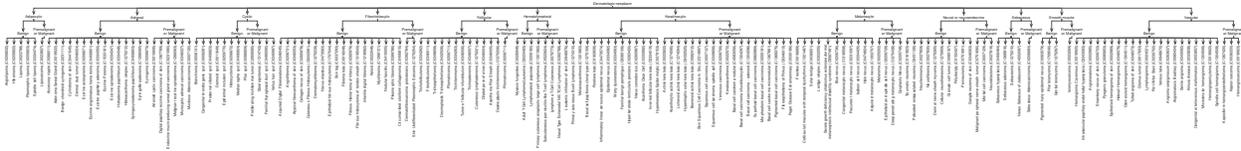

Figure 2: Glossary of benign and malignant cutaneous neoplasms of interest for which corresponding articles/images were retrieved and hosted in *DermpathNet*.

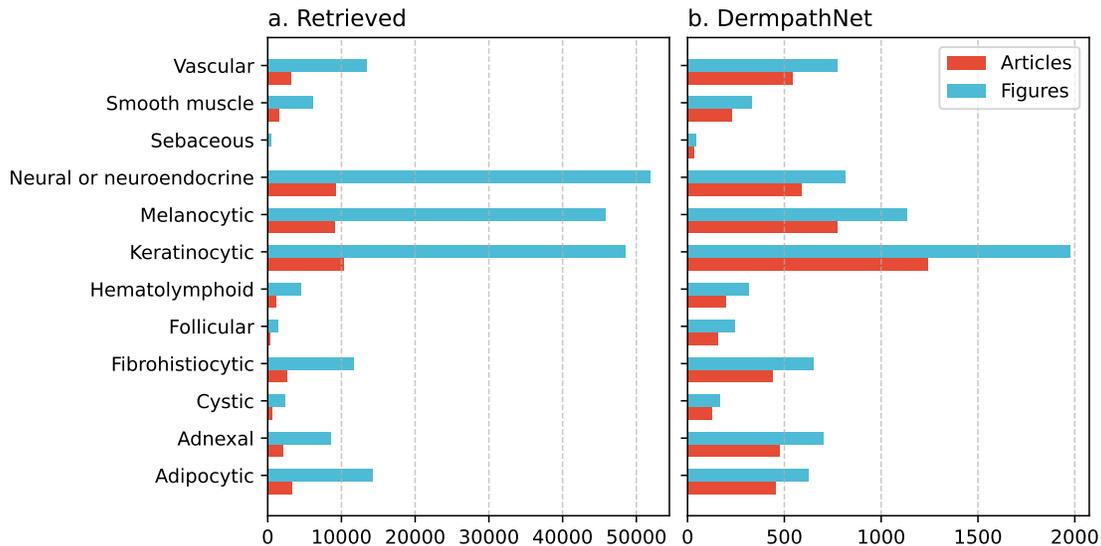

Figure 3: Number of articles and images downloaded from PMC-OA pre-filter and published in *DermpathNet* amongst different categories of cutaneous neoplasms.

The DermPath lexicon is an ontology graph consisting of 12 symptom categories, 190 finer-grained Unified Medical Language System (UMLS) concepts, and their synonyms (**Figure 2**). The list of benign and malignant cutaneous neoplasms of interest includes: keratinocytic, cystic, melanocytic, adnexal, follicular, sebaceous, neural or neuroendocrine, smooth muscle, fibrohistiocytic, adipocytic, vascular, hematolymphoid, and metastatic.

We searched the PMC repository to identify articles of interest and determine whether they contained diagnoses of interest in either the title or abstract. We downloaded all corresponding figures, resulting in the curation of 43,821 articles and 209,183 figures (**Figure 3a**). Most extracted articles and figures fell into the keratinocytic, melanocytic, and neural/neuroendocrine categories, while the least were found in the sebaceous and follicular categories. With the hybrid workflow, we retrieved 7,772 images (**Figure 3b**). Board-certified dermatopathologists subsequently review all images before being deposited in our dataset.

Technical validation

We developed two approaches to retrieve pathology images from downloaded PMC image datasets: a DL-based and a keyword-based classifier. **Figure 4** shows that the DL image modality classifier, compared to keyword-based search, retrieved images with similar precision (0.874 vs. 0.823, not significant), higher recall (0.931 vs. 0.585, not significant), and higher F-score (0.896 vs. 0.610, p-value 0.04). Given that more images are retrieved for specific diagnoses than others (depending on the rarity of the diagnoses), we further improved the precision and recall of the retrieval processes by combining the DL classifier with the keyword-based one. For common diagnoses, we required retrieved images to be identified by both a DL

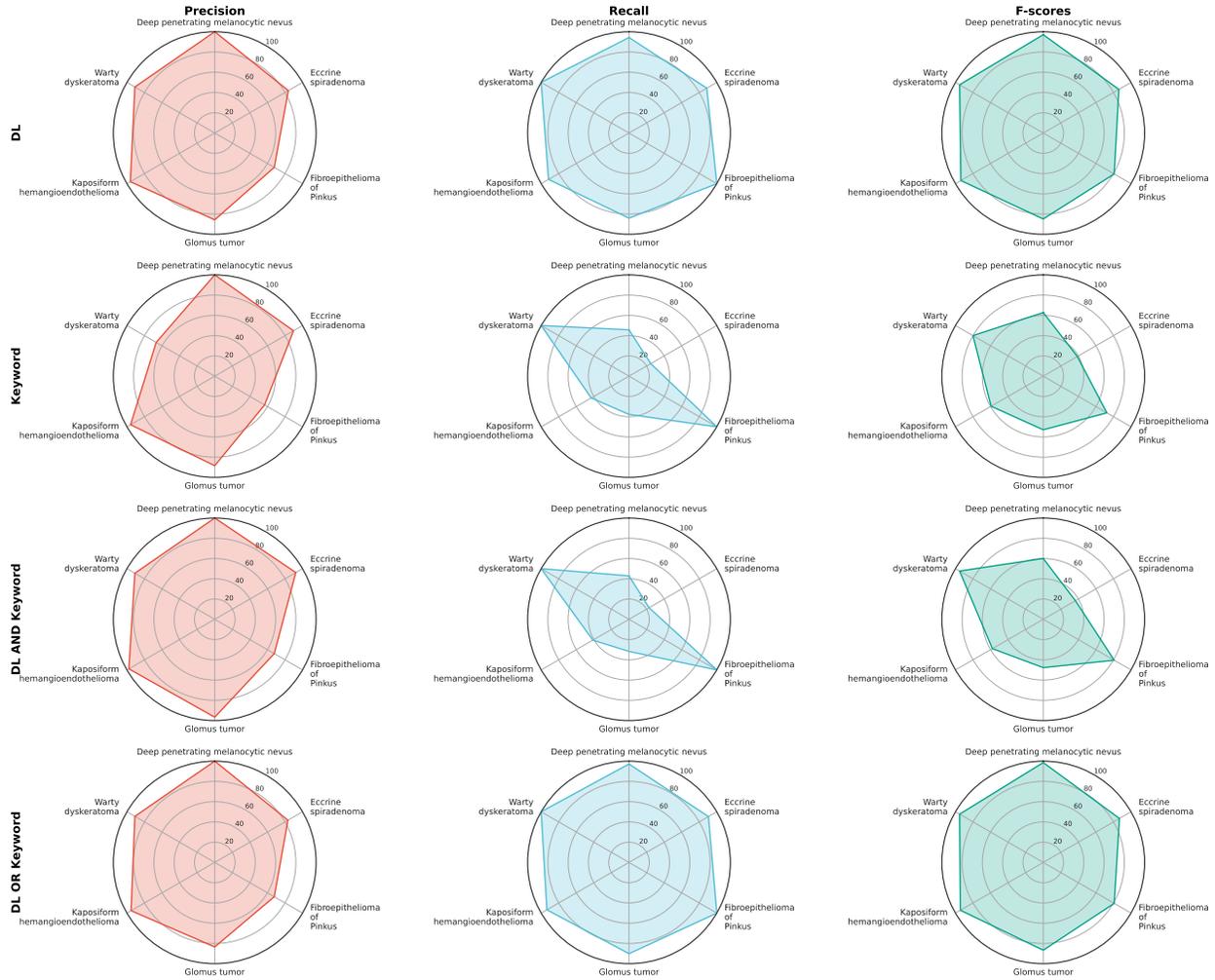

Figure 4: Comparison of precision, recall, and F-scores across 6 categories of cutaneous neoplasms.

classifier **AND** keywords. This approach results in a precision of 0.909, a recall of 0.564, and an F-score of 0.631. For less common diagnoses, we allowed the retrieved image to be identified by either the DL classifier **OR** keywords. This alternative approach yields a precision of 0.868, a recall of 0.952, and an F-score of 0.938.

Discussion

Evaluating GPT-4v with test images from *DermpathNet*.

Our dataset was primarily designed for educational use by clinicians, trainees and researchers, enabling exposure to a diverse set of dermatopathology images for learning and cross-referencing. To illustrate the potential of *DermpathNet*, we performed exploratory trials using GPT-4v’s ability to render correct diagnoses for a set of randomly selected dermatopathology images. Here, we selected 12 different diagnoses of interest, such as angiokeratoma, clear cell acanthoma, and cutaneous lymphadenoma, each representing a distinct type of cutaneous neoplasm. High-resolution images corresponding to these diagnoses were retrieved from *DermpathNet* and subsequently validated by board-certified dermatopathologists, resulting in a test dataset of 87 images (**Table 3**). We then evaluated GPT-4v’s diagnostic accuracy on these images under two different testing scenarios (**Figure 5**). To prevent GPT-4v from accessing article-identifying informa-

a. Prompt to read images and generate T/F predictions

Carefully review the image and identify whether the lesion type I provided to you is present in the image. Upon detection, structure your summary as follows:
1. Judgment: Clearly state whether the statement is 'True' or 'False'.
2. Reasoning: Provide a brief explanation for your judgment, detailing why you categorized an observation as a particular error type.
This is the lesion type:

b. Prompt to read images and generate predicted type of lesions (Open-ended)

Carefully review the image and identify the type of lesion that occurs in the image. If you think there is no lesion, you can state none in the judgment section in the summary and leave blank for the rest. Upon detection, structure your summary as follows:
1. Judgment: Clearly state the type of lesion.
2. Reasoning: Provide a brief explanation for your judgment, detailing why you categorized an observation as a particular lesion type.

c. Prompt to read images and generate predicted type of lesions (Multiple-Choices)

Carefully review the image and identify the type of lesion that occurs in the image, focusing specifically on the following types: Clear Cell Acanthoma, Eccrine poroma, Cutaneous Lymphadenoma, Hibernoma, Syringoma, Angiokeratoma, Granular Cell Tumor, Fibroepithelioma of Pinkus, Dermatofibrosarcoma Protuberans, Pilomatricoma, Nodular fasciitis, and syringocystadenoma papilliferum. If you think there is no lesion, you can state None in the judgment section in the summary and leave blank for the rest. Upon detection, structure your summary as follows:
1. Judgment: Clearly state the type of lesion.
2. Reasoning: Provide a brief explanation for your judgment, detailing why you categorized an observation as a particular lesion type.

Figure 5: Prompts used to assess the image analysis module in GPT-4v in answering True/False, Open-ended, or Multiple-choice questions using randomly selected images from *DermPathNet*.

tion embedded in filenames, all images were renamed prior to evaluation. This ensured that the model’s predictions were based solely on image content rather than metadata such as PubMed identifiers.

Task 1: True/False questions. To construct the dataset, we first split the images of each diagnosis d ; $d \in \{1, 2, \dots, 6\}$ evenly into two groups: $\{img_d^1, img_d^2\}$. For each diagnosis d , the positive samples consisted of $\{img_d^1\}$, while the negative samples were randomly selected from $\bigcup_{d' \neq d} \{img_{d'}^2\}$. This approach ensured an equal balance of positive and negative samples for each diagnostic category. For example, the “angiokeratoma” dataset was constructed using 11 images from the angiokeratoma category and 11 additional images randomly chosen from other categories. Each resulting dataset (comprising 22 images in total) was then input into the GPT-4v model (accessed March 30, 2024), along with the prompt: “Review the image and identify if angiokeratoma occurs in the image.”

Task 2: Open-ended and multiple-choice questions. The same dataset was used to evaluate GPT-4v’s performance on open-ended and multiple-choice question formats. Each image was input into GPT-4v with the appropriate prompts (“Review the image and identify the type of lesion that occurs in the image, focusing specifically on [list]” and “Review the image and identify the type of lesion that occurs in the image”). To assess performance, we calculated precision, recall, and F-score for both types of questions. For each image, a true positive was recorded when GPT-4v correctly identified an image with a disease of interest (e.g., angiokeratoma), a false positive when it labeled a non-angiokeratoma image as “angiokeratoma,” and a false negative when it failed to identify an angiokeratoma image. These metrics provided a comprehensive assessment of GPT-4v’s diagnostic accuracy across both response formats.

The GPT-4v model achieved a micro-average precision of 0.30, a recall of 0.07, and an F-score of 0.12 across

Table 3: Number of randomly selected DermPathNet images in each category.

Category	Number of Images
Angiokeratoma	11
Granular Cell Tumor	9
Cutaneous Lymphadenoma	8
Dermatofibrosarcoma Protuberans	8
Clear Cell Acanthoma	7
syringocystadenoma Papilliferum	7
Eccrine poroma	6
Hibernoma	6
Syringoma	6
Pilomatocoma	6
Nodular Fasciitis	5
Fibroepithelioma of Pinkus	4
<i>Total</i>	83

all 12 categories in the True/false challenge study. Notably, GPT-4v achieved the highest performance in the angiokeratoma category, with an F-score of 0.33. On the other hand, GPT-4v achieved an F-score of 0 when evaluating eccrine poroma, cutaneous lymphadenoma, hibernoma, syringoma, granular cell tumor, fibroepithelioma of pinkus, dermatofibrosarcoma protuberans, or nodular fasciitis. In the open-ended challenge, GPT-4v achieved a precision, recall, and F-score of 0 for all diagnoses. In the multiple-choice challenge, it scored a precision of 0.07, a recall of 1, and an F-score of 0.13 (Figure 6 and Table 4).

The significant gap in performance metrics was further confirmed when GPT-4v was asked to explain its answers. When the file name contained article-identifying information, GPT-4v relied on clinical information from articles to arrive at the correct diagnosis. After anonymizing file names, GPT-4V continued to show inadequate diagnostic performance, underscoring broader limitations of current multimodal LLMs in this domain. These exploratory findings highlight the pitfalls of relying on contextual artifacts. More positively, they also point to the potential of *DermPathNet* to serve not only as an educational resource for clinicians and trainees, but also as a benchmark dataset to guide future development and training of multimodal models for pathology images.

Data Availability

The data can be found at: <https://doi.org/10.5281/zenodo.17288670>.

Data Provenance and Licensing Statement

All images in DermPathNet were obtained exclusively from the PubMed Central Open Access Subset (<https://pmc.ncbi.nlm.nih.gov/tools/openftlist/>), which includes only articles released under licenses that permit reuse and redistribution.

Data Maintenance and Versioning Plan Statement

DermPathNet will be maintained as a living resource with scheduled updates. Each update will incorporate newly available images (if applicable), quality control refinements, and metadata improvements. All changes will be versioned, with detailed changelogs documenting additions or modifications. The dataset will be permanently archived on Zenodo, providing DOI-based access to all versions to ensure long-term accessibility and usability for the research community.

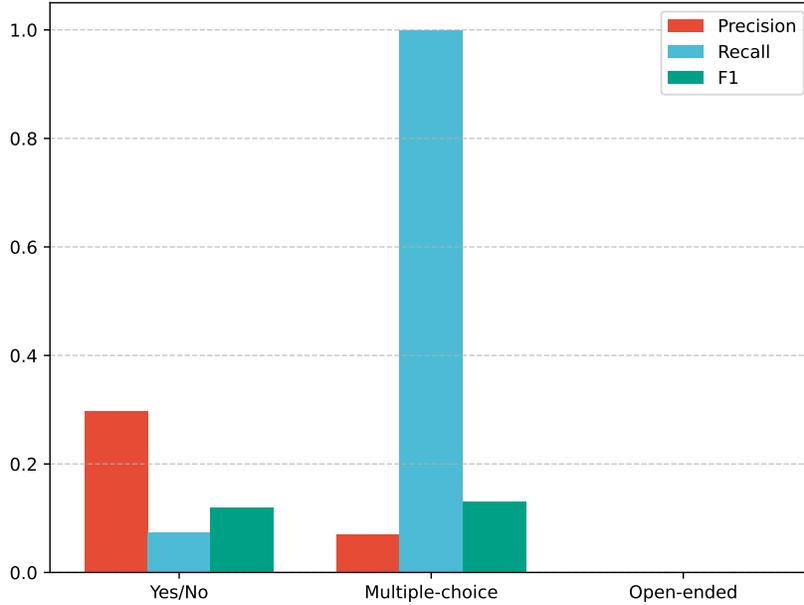

Figure 6: Comparison of precision, recall, and F-scores in True/False, Open-ended, and Multiple-choice challenge settings for the image analysis module in GPT-4v using randomly selected dermatopathology images in *DermpathNet*.

Table 4: Raw data in performance metrics (precision, recall, and F-score) of GPT-4v in True/False questions using randomly selected *DermpathNet* images.

Disease	Precision	Recall	F-score
Angiokeratoma	0.429	0.273	0.333
Granular Cell Tumor	0.000	0.000	0.000
Cutaneous Lymphadenoma	0.000	0.000	0.000
Dermatofibrosarcoma Protuberans	0.000	0.000	0.000
Clear Cell Acanthoma	1.000	0.143	0.250
syringocystadenoma Papilliferum	1.000	0.167	0.286
Eccrine Poroma	0.000	0.000	0.000
Hibernoma	0.000	0.000	0.000
Syringoma	0.000	0.000	0.000
Pilomatocoma	1.000	0.167	0.286
Nodular Fasciitis	0.000	0.000	0.000
Fibroepithelioma of Pinkus	0.000	0.000	0.000
<i>micro-average</i>	0.298	0.074	0.119

Code Availability

The codes can be found at: <https://github.com/bionlplab/DermpathNet>.

Acknowledgements

This work was supported by the National Science Foundation Career Grant (2145640) and National Institutes of Health (R01LM014306). The funder had no role in the design and conduct of the study; collection, management, analysis, and interpretation of the data; preparation, review, or approval of the manuscript; and decision to submit the manuscript for publication.

Author Contributions

Study concepts/study design, **Z.X., Y.P.**; manuscript drafting or manuscript revision for important intellectual content, all authors; approval of final version of the submitted manuscript, all authors; agrees to ensure any questions related to the work are appropriately resolved, all authors; literature research, **Z.X.**; experimental studies, **Z.X., M.L., Y.Z., Z.X.**; human evaluation, **Z.X., S.J.O., S.A.M.**; data interpretation and statistical analysis, **Z.X., M.L., Y.Z., Y.P.**; and manuscript editing, all authors.

Competing Interests

None declared.

References

- [1] Neda Shahriari, Jane Grant-Kels, and Michael J Murphy. Dermatopathology education in the era of modern technology. *J. Cutan. Pathol.*, 44(9):763–771, September 2017. ISSN 0303-6987,1600-0560. doi: 10.1111/cup.12980.
- [2] David Wen, Saad M Khan, Antonio Ji Xu, Hussein Ibrahim, Luke Smith, Jose Caballero, Luis Zepeda, Carlos de Blas Perez, Alastair K Denniston, Xiaoxuan Liu, and Rubeta N Matin. Characteristics of publicly available skin cancer image datasets: a systematic review. *Lancet Digit. Health*, 4(1):e64–e74, January 2022. ISSN 2589-7500. doi: 10.1016/S2589-7500(21)00252-1.
- [3] P Lee, C-F Chen, H-T Wan, W-S Jian, M-H Hsu, S Syed-Abdul, C-W Huang, Y-C Huang, Y-T Lin, T-J Chen, Y-H Wu, and Y-C Li. iSlide: a 'big picture' interactive teledermatopathology e-learning system. *Br. J. Dermatol.*, 172(3):692–699, March 2015. ISSN 0007-0963,1365-2133. doi: 10.1111/bjd.13274.
- [4] Danielle Rinck, Martin Dittmer, Daniel Tinker, Kristin Smith, and Gillian Heinecke. National resident survey in dermatopathology: The role of slide scanners in resident learning. *J. Cutan. Pathol.*, 50(12): 1078–1082, December 2023. ISSN 0303-6987,1600-0560. doi: 10.1111/cup.14538.
- [5] Josef Feit, Werner Kempf, Hana Jedlicková, and Günter Burg. Hypertext atlas of dermatopathology with expert system for epithelial tumors of the skin. *J. Cutan. Pathol.*, 32(6):433–437, July 2005. ISSN 0303-6987,1600-0560. doi: 10.1111/j.0303-6987.2005.00291.x.
- [6] Abbi Ward, Jimmy Li, Julie Wang, Sriram Lakshminarasimhan, Ashley Carrick, Bilson Campana, Jay Hartford, Pradeep K Sreenivasaiiah, Tiya Tiyasirisokchai, Sunny Virmani, Renee Wong, Yossi Matias, Greg S Corrado, Dale R Webster, Margaret Ann Smith, Dawn Siegel, Steven Lin, Justin Ko, Alan Karthikesalingam, Christopher Semturs, and Pooja Rao. Creating an empirical dermatology dataset through crowdsourcing with web search advertisements. *JAMA Netw. Open*, 7(11):e2446615, 4 November 2024. ISSN 2574-3805. doi: 10.1001/jamanetworkopen.2024.46615.
- [7] Richard W Brown, Vincent Della Speranza, Janice O Alvarez, Richard N Eisen, David P Frishberg, Juan Rosai, Jerry Santiago, Janet Tunnicliffe, Carol Colasacco, Christina Lacchetti, and Nicole E Thomas. Uniform labeling of blocks and slides in surgical pathology: Guideline from the college of

- american pathologists pathology and laboratory quality center and the national society for histotechnology. *Arch. Pathol. Lab. Med.*, 139(12):1515–1524, December 2015. ISSN 0003-9985,1543-2165. doi: 10.5858/arpa.2014-0340-SA.
- [8] Petr Holub, Heimo Müller, Tomáš Bíl, Luca Pireddu, Markus Plass, Fabian Prasser, Irene Schlünder, Kurt Zatloukal, Rudolf Nenutil, and Tomáš Brázdil. Privacy risks of whole-slide image sharing in digital pathology. *Nat. Commun.*, 14(1):2577, 4 May 2023. ISSN 2041-1723. doi: 10.1038/s41467-023-37991-y.
- [9] Stephen M Moore, David R Maffitt, Kirk E Smith, Justin S Kirby, Kenneth W Clark, John B Freymann, Bruce A Vendt, Lawrence R Tarbox, and Fred W Prior. De-identification of medical images with retention of scientific research value. *Radiographics*, 35(3):727–735, May 2015. ISSN 0271-5333,1527-1323. doi: 10.1148/rg.2015140244.
- [10] Emily Vardell and Carmen Bou-Crick. VisualDx: a visual diagnostic decision support tool. *Med. Ref. Serv. Q.*, 31(4):414–424, 2012. ISSN 0276-3869,1540-9597. doi: 10.1080/02763869.2012.724287.
- [11] Nat Pernick. What’s new in pathology newsletter by PathologyOutlines.com. *J. Pathol. Transl. Med.*, 55(2):159–160, March 2021. ISSN 2383-7837,2383-7845. doi: 10.4132/jptm.2021.03.08.
- [12] Peter J Schüffler, Luke Geneslaw, D Vijay K Yarlagadda, Matthew G Hanna, Jennifer Samboy, Evangelos Stamelos, Chad Vanderbilt, John Philip, Marc-Henri Jean, Lorraine Corsale, Allyne Manzo, Neeraj H G Paramasivam, John S Ziegler, Jianjiong Gao, Juan C Perin, Young Suk Kim, Umeshkumar K Bhanot, Michael H A Roehrl, Orly Ardon, Sarah Chiang, Dilip D Giri, Carlie S Sigel, Lee K Tan, Melissa Murray, Christina Virgo, Christine England, Yukako Yagi, S Joseph Sirintrapun, David Klimstra, Meera Hameed, Victor E Reuter, and Thomas J Fuchs. Integrated digital pathology at scale: A solution for clinical diagnostics and cancer research at a large academic medical center. *J. Am. Med. Inform. Assoc.*, 28(9):1874–1884, 13 August 2021. ISSN 1067-5027,1527-974X. doi: 10.1093/jamia/ocab085.
- [13] Donald C Comeau, Chih-Hsuan Wei, Rezarta Islamaj Doğan, and Zhiyong Lu. PMC text mining subset in BioC: about three million full-text articles and growing. *Bioinformatics*, 35(18):3533–3535, 15 September 2019. ISSN 1367-4803,1367-4811. doi: 10.1093/bioinformatics/btz070.
- [14] Peace Ossom Williamson and Christian I J Minter. Exploring PubMed as a reliable resource for scholarly communications services. *J. Med. Libr. Assoc.*, 107(1):16–29, January 2019. ISSN 1536-5050,1558-9439. doi: 10.5195/jmla.2019.433.
- [15] Eric Sayers. A general introduction to the E-utilities. <https://www.ncbi.nlm.nih.gov/books/NBK25497/>, 17 November 2022.
- [16] Jeffrey Beck. NISO Z39.96The journal article tag suite (JATS): What happened to the NLM DTDs? *J. Electron. Publ.*, 14(1), 2011. ISSN 1080-2711. doi: 10.3998/3336451.0014.106.
- [17] Tianyuan Yao, Chang Qu, Quan Liu, Ruining Deng, Yuanhan Tian, Jiachen Xu, Aadarsh Jha, Shunxing Bao, Mengyang Zhao, Agnes B Fogo, Bennett A Landman, Catie Chang, Haichun Yang, and Yuankai Huo. Compound figure separation of biomedical images with side loss. In *Lecture Notes in Computer Science*, Lecture notes in computer science, pages 173–183. Springer International Publishing, Cham, 2021. ISBN 9783030882099,9783030882105. doi: 10.1007/978-3-030-88210-5_16.
- [18] Alba G Seco De Herrera, Stefano Bromuri, Roger Schaer, and Henning Müller. Overview of the medical tasks in ImageCLEF 2016. *CLEF Working Notes. Evora, Portugal*, 2016.
- [19] Jia Deng, Wei Dong, Richard Socher, Li-Jia Li, Kai Li, and Li Fei-Fei. ImageNet: A large-scale hierarchical image database. In *2009 IEEE Conference on Computer Vision and Pattern Recognition*, pages 248–255, June 2009. doi: 10.1109/CVPR.2009.5206848.

[20] Ziyang Xu, Mingquan Lin, Yiliang Zhou, Zihan Xu, Seth J. Orlow, Shane A. Meehan, Alexandra Flamm, Ata S. Moshiri, and Yifan Peng. DermpathNet. *Zenodo*, 2025. doi: 10.5281/zenodo.17288670.