

# GOUHFI 2.0: A Next-Generation Toolbox for Brain Segmentation and Cortex Parcellation at Ultra-High Field MRI

Marc-Antoine Fortin<sup>1\*</sup>, Anne Louise Kristoffersen<sup>1</sup>,  
and Pål Erik Goa<sup>1,2</sup>

<sup>1</sup> Department of Physics, Norwegian University of Science and Technology, Trondheim, Norway

<sup>2</sup> Department of Radiology and Nuclear Medicine, St. Olavs Hospital HF, Trondheim, Norway

\*Correspondence: marc.a.fortin@ntnu.no

January 15, 2026

**Keywords:** UHF-MRI, Neuroimaging, Brain Segmentation, Cortex Parcellation, Deep Learning, Domain Randomization, Volumetry.

**Abstract:** Despite Ultra-High Field MRI (UHF-MRI) being increasingly used in large-scale neuroimaging studies, automatic segmentation and parcellation remain challenging due to signal inhomogeneities, varying contrast and resolution, and the lack of tools optimized for UHF-MRI. Traditional software packages such as *FastSurferVINN* or *SynthSeg*<sup>+</sup> often yield suboptimal results when applied directly to UHF images, which has limited region-based quantitative analyses. Building upon this need, we propose GOUHFI 2.0, a new implementation of GOUHFI that incorporates greater training data variation and introduces added functionalities, including cortical parcellation and volumetry.

GOUHFI 2.0 preserves the contrast- and resolution-agnostic properties of the original toolbox while introducing two independently trained segmentation tasks based on the 3D U-Net architecture. The first network segments brain images of any contrast, resolution or field strength into 35 labels, using the domain randomization approach with a dataset composed of 238 subjects of varied resolutions, field strengths and populations. Using the same training dataset, the second network performs the parcellation of the cortex into 62 labels following

the Desikan–Killiany–Tourville (DKT) protocol.

When evaluated across multiple datasets, GOUHFI 2.0 demonstrated improved segmentation accuracy relative to the original toolbox, particularly in heterogeneous populations, and its ability to generate reliable cortical parcellations. Additionally, the added integrated volumetry pipeline enabled the derivation of results consistent with those obtained using standard volumetry procedures.

In summary, GOUHFI 2.0 offers a comprehensive, contrast- and resolution-agnostic solution for brain segmentation and parcellation across field strengths. This positions GOUHFI 2.0 as a versatile tool for researchers working at UHF-MRI, making it the first Deep Learning (DL) toolbox capable of robust cortical parcellation at UHF-MRI.

## 1 Introduction

Historically, the only option that offered both whole-brain segmentation and cortical parcellation was *FreeSurfer* for T1w images at 1.5 and 3T. With the increased availability and affordability of GPU hardware, several neuroscientists have replaced *FreeSurfer* by its DL-equivalent *FastSurfer*, reducing by 25 times (or even more) computation time (Henschel et al., 2020). Additionally, since sub-millimeter resolution has become increasingly available, a more recent variation of *FastSurfer*, named *FastSurferVINN*, was proposed. *FastSurferVINN* segments T1w images acquired at 1.5 or 3T at native resolution (Henschel et al., 2022). Both *FreeSurfer* and *FastSurfer* propose to segment the whole-brain into 35 subcortical regions as originally defined in Fischl et al., 2002 and the cortex into 62 regions (31 for each hemisphere) following the DKT atlas (Klein & Tourville, 2012).

As a result, over the past two decades, *FreeSurfer*, and more recently *FastSurferVINN*, have become the gold standard for automatic brain segmentation and cortical parcellation for T1w images at 1.5-3T and have been extensively used and validated by the neuroimaging community (Bloch & Friedrich, 2021; Chiu & Fang, 2024; Khadhraoui et al., 2022; Zughayyar et al., 2025).

Another important neuroimaging toolbox is the Advanced Normalization Tools (ANTs) which has been broadly utilized to study and analyze brain MR images (Avants et al., 2009). Lately, a novel implementation of the toolbox employing Deep Learning (DL) has been made available under the names of ANTsRNet/ANTsPyNet corresponding to R and Python implementations of the tool respectively (Tustison et al., 2021). While the automatic brain segmentation available through these tools segments the brain into six tissue classes (Cerebrospinal Fluid (CSF), Gray Matter/Cortex (GM), White Matter (WM), deep GM, brainstem and cerebellum) compared to 35 for *FastSurferVINN*, the tool

`antspynet.desikan_killiany_tourville_labeling` enables the parcellation of the cortex under the DKT convention, mimicking the *FastSurferVINN* ecosystem.

More recently, a novel automatic brain segmentation technique, called *SynthSeg<sup>+</sup>* (also available in the *FreeSurfer* ecosystem), has been proposed where a novel DL approach called domain randomization (DR) is used to train a model using synthetic images (Billot, Magdamo, et al., 2023). Following the same labeling convention as defined by *FreeSurfer*, *SynthSeg<sup>+</sup>* is able to segment the brain and cortex in a few minutes like *FastSurfer*. The main difference with *FastSurfer* resides in *SynthSeg<sup>+</sup>*'s ability to segment images of any contrast or resolution with a fixed output resolution of 1.0 mm<sup>3</sup>, allowing the use of non-T1w contrasts or lower resolution images as input. *SynthSeg<sup>+</sup>* allows neuroscientists with clinical images acquired with lower image quality than usually acquired in research environments to be used for quantitative analyses like volumetry, which have been impossible previously. Even if proposed recently, the DR approach applied to brain segmentation has been used by several segmentation tools, showing promising avenues for the development of novel techniques for a varied range of applications (Fortin, Kristoffersen, et al., 2025; Gibson et al., 2024; Valabregue et al., 2024).

While the previously mentioned techniques have been successfully applied and validated, none of them have been widely applied to UHF-MRI (i.e.,  $\geq 7\text{T}$ ). UHF-MRI has been increasingly available in the last decade and used for large neuroimaging studies like the Human Connectome Project (HCP) (Van Essen et al., 2012). Despite its several advantages, like higher SNR, contrast and spatial resolution, UHF images typically suffer from significant transmit radiofrequency (RF) inhomogeneities compared to lower fields (Trattnig et al., 2018). This results in significant signal and contrast inhomogeneities observed across the image. Although recent developments in parallel transmit (pTx) RF pulses have substantially improved this issue (Gras et al., 2017), their use remains limited and yet to be applied to large neuroimaging studies.

This inaccessibility to large datasets with homogeneous UHF images has considerably limited the development of DL-based techniques for T1w UHF images. Only one technique, *CEREBRUM-7T*, has been designed for T1w images acquired with 7T MRI (Svanera et al., 2021). However, without fine-tuning or retraining, *CEREBRUM-7T* only segments (0.63mm)<sup>3</sup> T1w MP2RAGE images from the Glasgow dataset with a matrix shape of 256 $\times$ 352 $\times$ 224. Moreover, the images are only segmented into six labels as similarly done by ANTsPyNet. Alternatively, studies have been compelled to use 3T-designed tools like *FreeSurfer* on 7T data by implementing extensive preprocessing on the images (Zaretskaya et al., 2018). While adapting 3T tools can be a temporary solution for UHF, they do not provide a reliable long-term solution for most studies, especially when they include a substantial number of subjects. Indeed, segmentation results using these tools are frequently unsatisfactory, requiring important visual quality

assurance (QA) and extremely time-consuming manual corrections.

Considering this lack of automatic segmentation methods developed for UHF-MRI, we have recently proposed GOUHFI: Generalized and Optimized segmentation tool for Ultra-High Field Images (Fortin, Kristoffersen, et al., 2025). By integrating and refining the DR strategy from *SynthSeg*<sup>+</sup> with datasets more tailored to the UHF context for training and testing, GOUHFI proposes an inhomogeneity-resistant, contrast- and resolution-agnostic brain segmentation tool capable of segmenting the brain into 35 labels following the *FreeSurfer* label convention. Considering there is yet to be a standard high-resolution at UHF and many variations of T1w protocols are used in the community, the contrast and resolution agnosticity of GOUHFI revealed itself as a promising tool for segmenting UHF images, especially in cases with significant signal inhomogeneities. GOUHFI is available online as an open-source toolbox at the following address: <https://github.com/mafordin/GOUHFI>.

In its original deployment, no cortex parcellation was developed as part of GOUHFI. This has limited its relevance for UHF neuroimaging studies, particularly functional MRI (fMRI), where this step is frequently performed. Additionally, to the best of our knowledge, no tool is currently capable and designed to robustly perform high quality automatic cortex parcellation following the DKT convention at UHF-MRI.

While extensively validated on six contrasts and seven resolutions at 3T, 7T and 9.4T, GOUHFI was mainly validated on healthy and young adults. However, the STRAT-PARK dataset (Stige et al., 2024), which comprises patients with Parkinson's disease (PDP) and age-matched healthy controls (HC), was used to evaluate GOUHFI in a clinical cohort setting. While GOUHFI performed well in most subjects, few exposed GOUHFI's limitations. More precisely, subjects with substantially enlarged lateral ventricles (also frequently observed for healthy but older brain anatomies), were challenging for GOUHFI. Indeed, proper delineation of the caudate, thalamus and hippocampus adjacent to large ventricles was sub-optimal, resulting in poor identification of the actual borders between the neighboring regions. While impacting a minority of test cases, this observation raised the need for a more exhaustive validation on non-healthy and older brain anatomies for GOUHFI.

With the increasing adoption of UHF-MRI in the neuroimaging community for large-scale studies like the HCP, the lack of robust automatic cortical parcellation and the limitations of GOUHFI in segmenting aged brains underscore the need for further development and improvement of the toolbox.

In this work, we present GOUHFI 2.0, a novel, modified and improved version of the originally proposed tool, where automatic brain segmentation and cortex parcellation are performed with two trained DL models using a training corpus with increased anatomy variety including aged and demented subjects. Additionally, GOUHFI 2.0 integrates a volumetry pipeline estimating volumes of individual structures

as well as total intracranial volume (TIV), thereby providing a complete solution for segmentation and volumetric analyses without relying on external softwares.

In summary, we first demonstrate how GOUHFI 2.0 was developed in contrast to the original GOUHFI. We then present analyses assessing: (1) the contrast-agnostic performance of GOUHFI 2.0 at UHF compared to its predecessor, (2) its robustness in clinical cohorts of Parkinson’s Disease and SpinoCerebellar Ataxias (SCA) patients at 7T, (3) the accuracy of its TIV estimations against gold-standard and competing techniques, and (4) its cortical parcellation accuracy against manual delineations at 3T, benchmarked against existing tools. Finally, we provide a discussion of these analyses, together with the current limitations of GOUHFI 2.0 and directions for future work.

## 2 Methods

### 2.1 Datasets

Most of the data used in this study are the same as in Fortin, Kristoffersen, et al., 2025. An overview of all these datasets is provided in Table 1 below, where the training and test datasets are described. In this study, three datasets were added, one for training and two for testing, and are presented in the following subsections.

Table 1: Summary of the datasets used for training and testing in this work. The new datasets are in bold. The table lists the field strength, resolution, contrast, subject type, vendor, and number of subjects. ASD: Autism Spectrum Disorder, AD: Alzheimer’s Disease, PDP: Parkinson’s Disease Patients, SCA: SpinoCerebellar Ataxia.

Training Datasets							
Dataset	Field Strength	Resolution		Contrast	Subjects	Vendor	N
HCP-YA	3T	(0.7 mm) <sup>3</sup>		T1w/T2w	Healthy	Siemens	80
SCAIFIELD	7T (pTx)	(0.6 mm) <sup>3</sup>	T1w, MPRAGE <sub>like</sub> , MPM-T1w,-MTw,-PDw		Healthy	Siemens	31
UltraCortex	9.4T (1Tx)	(0.6 mm) <sup>3</sup>		T1w	Healthy	Siemens	15
ABIDE-II ETHZ	3T	(0.9 mm) <sup>3</sup>		T1w	ASD	Philips	34
ABIDE-II EMC	3T	(0.9 mm) <sup>3</sup>		T1w	ASD	GE	46
<b>OASIS2</b>	1.5T	1 mm <sup>3</sup>		T1w	Healthy & AD	Siemens	32
Test Datasets							
Dataset	Field Strength	Resolution		Contrast	Subjects	Vendor	N
<b>OASIS-TRT-20</b>	1.5T	1 mm <sup>3</sup>		T1w	Healthy	Siemens	20
HCP-YA	3T	(0.7 mm) <sup>3</sup>		T1w/T2w	Healthy	Siemens	20
SCAIFIELD	7T (pTx)	(0.6 mm) <sup>3</sup>	T1w, MPRAGE <sub>like</sub> , MPM-T1w,-MTw,-PDw		Healthy	Siemens	10
<b>SCAIFIELD-NPC</b>	7T (pTx)	(0.6 mm) <sup>3</sup>	T1w, MPRAGE <sub>like</sub> , MPM-T1w,-MTw,-PDw		SCA	Siemens	3
STRAT-PARK	7T (1Tx)	(0.75 mm) <sup>3</sup>		T1w	PDP/Healthy	Siemens	45

### 2.1.1 Open Access Series of Imaging Studies: OASIS2 & OASIS1-Test-Retest

A subset of 32 subjects from the Open Access Series of Imaging Studies 2 (OASIS2) (Marcus et al., 2007) was selected in order to increase the anatomical variation in the training dataset by adding demented and non-demented subjects aged between 72 and 97 years old. For each subject, a  $1.0 \text{ mm}^3$  T1w MPRAGE was acquired with a 1.5T Vision scanner (Siemens Healthineers, Erlangen, Germany). Subjects were selected based on the presence of substantially enlarged ventricles, creating anatomical variations impossible to create through the generation of synthetic images with the generative model. The complete OASIS2 dataset and information about the dataset can be accessed online<sup>1</sup>.

A second subset of the OASIS data was utilized for testing GOUHFI 2.0. The manually delineated cortical parcellation done on 20 subjects from the OASIS1-Test-Retest (OASIS-TRT-20) dataset, also known as the MindBoggle-101 dataset (Klein & Tourville, 2012), was used. The manual delineations were made from a  $1.0 \text{ mm}^3$  T1w MPRAGE and follow the DKT protocol (31 cortical labels per hemisphere), which is the same protocol used by *FastSurferVINN*. To the best of our knowledge, this is the only set of manually segmented cortex parcellations following this protocol available online<sup>2</sup>.

### 2.1.2 SCAFIELD-NPC: Spinocerebellar Ataxia - Norwegian Patient Cohort

In this study, we used the SCAFIELD Norwegian Patient Cohort (SCAFIELD-NPC) as a test dataset. While the imaging protocol is exactly the same as for the SCAFIELD protocol, the difference resides in the fact that it only includes three SCA subjects instead of healthy controls. This dataset was used to qualitatively assess the performance of *FastSurferVINN*, *SynthSeg*<sup>+</sup> and GOUHFI 2.0 in a clinical cohort acquired at 7T.

Each study was approved by the local review boards of each site/institution and participants of the individual studies signed a written informed consent form before scanning. Complete ethic statements are available at each respective study web pages and publications.

In total, the training corpus was composed of 238 different subjects from the HCP (n=80), SCAFIELD (n=31), UltraCortex (n=15), ABIDE-II (n=80) and OASIS2 (n=32) datasets.

---

<sup>1</sup><https://sites.wustl.edu/oasisbrains/home/oasis-2/>

<sup>2</sup><https://mindboggle.info/data.html>

## 2.2 Data processing

Except for the modifications mentioned below, the rest of the processing of the training data was kept untouched from that described in the original GOUHFI publication and refer the reader to it (Fortin, Kristoffersen, et al., 2025).

### 2.2.1 Initial training label maps creation with *FastSurferVINN*

All T1w images used in this study were segmented using *FastSurferVINN* (Henschel et al., 2022) (v2.3.0) with the `-seg_only` flag in order to produce automatic whole brain segmentations into 95 labels (33 subcortical labels and 62 cortex labels following the DKT labeling protocol). The list of labels produced by *FastSurferVINN*, and used in this work, is available in Table 5 of Appendix A of Henschel et al., 2022.

### 2.2.2 Creation of new training label maps for brain segmentation and cortex parcellation for GOUHFI 2.0

In comparison to the original GOUHFI, no "Extra-Cerebral" label was added to the training label maps for brain segmentation for GOUHFI 2.0. Instead, the original CSF label was modified by adding all unassigned voxels inside the brain segmentation mask provided by *FastSurferVINN* as CSF (i.e., all voxels not assigned to any label inside the intracranial space were then assigned to CSF). Moreover, no dilation was performed as originally done for the original GOUHFI. Regarding the cortex parcellation, the cortex segmentation (one cortex label for each hemisphere, no subdivision) and its corresponding parcellation (cortex subdivision into 62 labels) were extracted from the *FastSurferVINN* label map. Both training data creation processes are shown in Figure 1.

### 2.2.3 Training datasets: Brain segmentation and cortex parcellation

In contrast with its original implementation, GOUHFI 2.0 now utilizes two 3D U-Nets (Ronneberger et al., 2015) where one network is used for the brain segmentation task and the other one for the cortex parcellation. Regarding the first network (A in Figure 2), the training label maps were used to generate synthetic images following the domain randomization (DR) approach proposed in Billot, Greve, et al., 2023 adapted to the UHF-MRI context as explained in Fortin, Kristoffersen, et al., 2025. While the training corpus consisted of synthetic images, the validation set was composed of the corresponding real masked T1w image for each subject, except for the HCP-YA and SCAIFIELD, where the coregistered

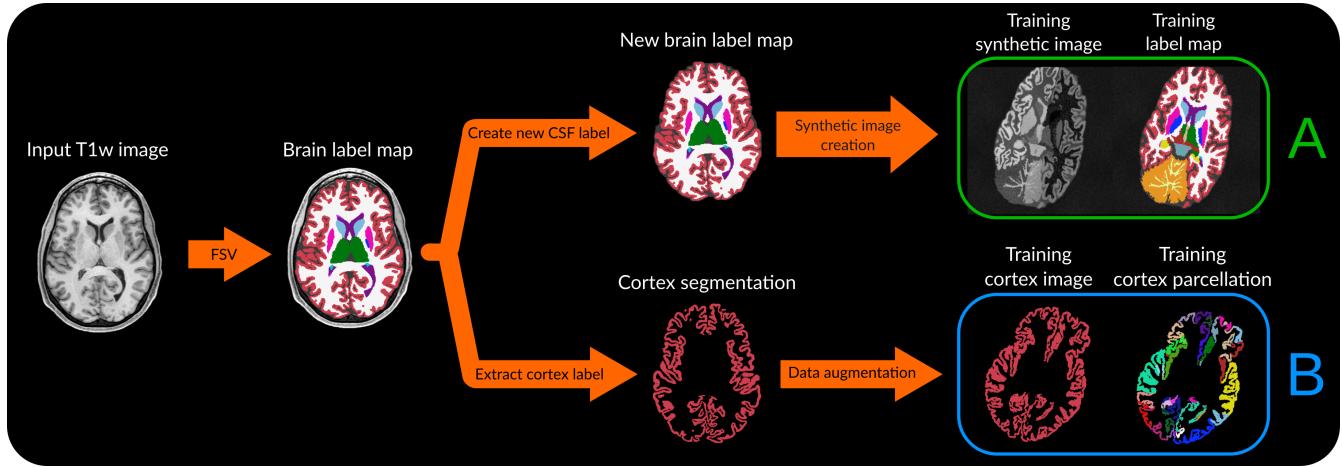

Figure 1: Pipeline to create the training data for both 3D U-Nets used in GOUHFI 2.0. For all training cases, the T1w image is segmented using *FastSurferVINN* (FSV) at native image resolution. The label map is then used for two things. On one side, the CSF label is modified to include all unassigned brain voxels present inside the brain mask. This new label map is then fed into the generative model to create the domain randomized synthetic image and corresponding label map. This enables to create a dataset of synthetic images (A) for training a contrast agnostic 3D U-Net for brain segmentation. Separately, the cortex segmentation is extracted from the label map by masking all remaining labels. This cortex segmentation, with its corresponding parcellation, are fed into the same domain randomization model as (A) without incorporating signal inhomogeneity since these are label maps and not images. This results in a second training dataset (B) used to train a 3D U-Net to perform cortex parcellation from an input cortex segmentation.

T2w and PDw images were used. Validating the model on real MR images allows to check if the model is able to learn domain-agnostic features that translates well into the actual intended usage with real MR images and avoids learning features specific to synthetic images only.

Moreover, Henschel et al., 2022 showed that enlarging the training corpus was the key factor for improving both performance and generalizability of DL segmentation models. Motivated by this, we designed two training dataset variants for the brain segmentation task in GOUHFI 2.0. The first variant, GOUHFI 2.0-n1, followed the original GOUHFI strategy, where one synthetic image was generated per input label map for the generative model (238 synthetic images). Since the generation procedure synthesizes images with widely varying contrasts, artifacts, and anatomical shapes, a second variant where two synthetic images per input label map was tested. This second variant, named GOUHFI 2.0-n2, had a total of 476 synthetic images in its training corpus.

For the second U-Net, (B in 2), the training corpus was composed of label maps with only the cortex label as training data. Indeed, this network was not trained to segment images, but to subdivide the cortex label into 62 labels (or parcellations). No synthetic image was used for this model, but the same random spatial augmentation process was used to generate the unrealistically augmented training cortex labels. In other words, the same DR approach was used except that the random generation of signal inhomogeneity was disabled since the training inputs were label maps with discrete values and not images. For this training dataset, the 238 augmented cortex labels were used.

A schematic of both training corpus can be seen in Figure 2

## 2.3 Deep Learning Framework of GOUHFI 2.0

### 2.3.1 Network architecture & Training setup

The nnU-Net framework (v2.4.1) was used to implement the two 3D U-Nets with residual encoders (Isensee et al., 2021, 2024). The first U-Net doing the brain segmentation into 35 labels was composed of six layers with 32, 64, 128, 256, 320 and 320 features, using Leaky ReLU (Maas et al., 2013),  $3 \times 3 \times 3$  kernel size, patch size of  $224 \times 160 \times 192$  and a batch size of 2. The loss function was the sum of the soft Dice and cross-entropy losses (Drozdzal et al., 2016). The median resolution of the training dataset was set to  $(0.8 \text{ mm})^3$ , which was then used as the training resolution for both U-Nets. For the first model using synthetic training images, 3D cubic spline and linear interpolation with one-hot encoding were used for resampling the training images and label maps respectively. For the second model using only the cortex label maps as training images, no normalization on the input label maps was done with 3D

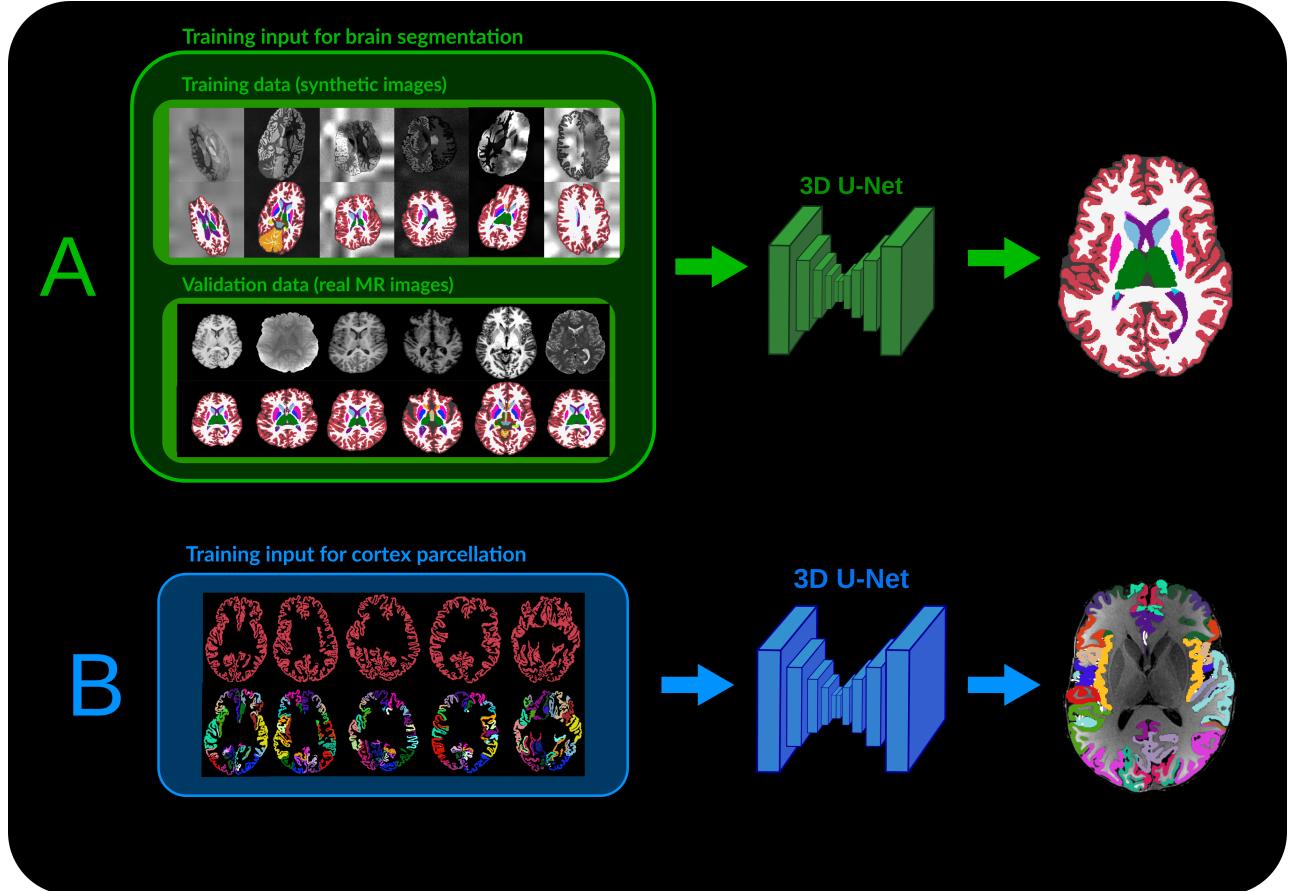

Figure 2: Training datasets used for both 3D U-Nets trained as part of GOUHFI 2.0. Dataset A corresponds to the training dataset used for the contrast-agnostic brain segmentation task as done for the original GOUHFI. One important detail for dataset A is that the training data is composed of synthetic images whereas the validation data is composed of real MR images in order to reflect the true usage domain with real MR images. Alternatively, dataset B consists only of discrete label maps where a single cortex segmentation label is used as training "image" and its corresponding cortex parcellation with 62 labels is the training label map.

linear interpolation with one-hot encoded for resampling both the training label maps and corresponding cortex parcellation label maps to the median training resolution. A more detailed description of all steps performed by the nnU-Net framework can be found in Isensee et al., 2021.

Both U-Nets were trained following identical hyper-parameters. Using 5-fold cross-validation, the 238 subjects were randomly separated in five training datasets with 80% of the subjects assigned as training and the remaining 20% as validation. For each fold, 500 epochs were used, where one epoch was defined as 250 random mini-batches fed to the network. An early stop criterion set to 60 consecutive epochs without improvement to the validation pseudo dice score. The AdamW optimizer (Loshchilov, 2017) was utilized with a base learning rate (LR) of  $3 \times 10^{-4}$  decaying following the poly LR scheduler. The training lasted approximately three days and was done using an NVIDIA Ampere A40 GPU with 48 Gb of VRAM.

### 2.3.2 Inference

Since the cortex parcellation model (the second U-Net) uses the cortex segmentation generated by the first brain segmentation model, the second model needs to be ran after the first. In other words, the user can only do brain segmentation alone without executing the cortex parcellation, but not the other way around.

Since 5-fold cross-validation was used, an ensembling strategy where the softmax outputs from all five models are averaged together was used to produce a single "hard" label map for each U-Net. Inference, post-processing and resampling (if using a different resolution from the training one) took approximately 60 seconds per case for both models together in total. Figure 3 shows the overall pipeline proposed with GOUHFI 2.0.

## 2.4 Evaluation

### 2.4.1 Competing methods

For brain segmentation, *FastSurferVINN* (v2.3.0) (Henschel et al., 2022), *SynthSeg<sup>+</sup>* (Billot, Magdamo, et al., 2023) and the original GOUHFI were used for qualitative comparison with the two variants of GOUHFI 2.0. For the quantitative comparison, *FastSurferVINN* was excluded due to its limitations at UHF and inability to segment non-T1w contrasts. While all above-mentioned methods segment at native input image resolution, *SynthSeg<sup>+</sup>* generates segmentation outputs at a standardized resolution of 1.0

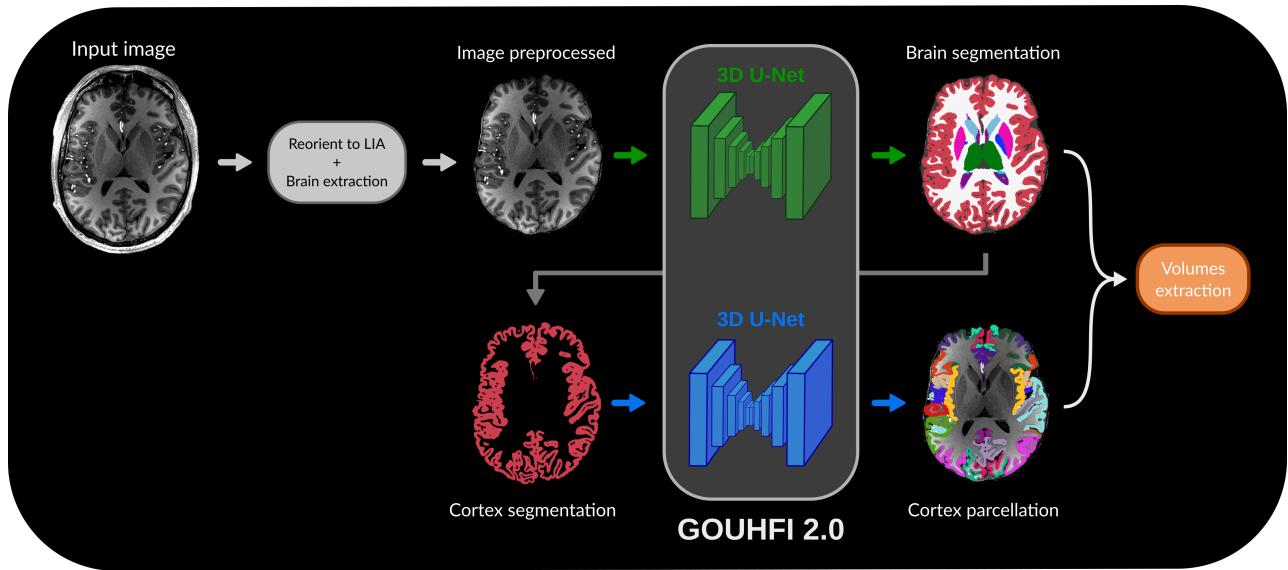

Figure 3: GOUHFI 2.0 processing pipeline. By using an image of any contrast, resolution and even field strength, one can obtain (1) a whole brain segmentation into 35 labels following the *FreeSurfer* lookup table and (2) cortex parcellation into 62 labels (31 per hemisphere) following the Desikan-Killiany-Tourville (DKT) convention. The volume of every structure in the output brain segmentation and cortex parcellation are calculated and exported for subsequent quantitative analyses. While not developed as part of GOUHFI 2.0, the reorientation and brain extraction steps are implemented in the toolbox, making it a completely standalone solution for brain neuroimaging analyses like *FreeSurfer*/*FastSurferVINN* or *SynthSeg<sup>+</sup>*.

mm<sup>3</sup>, independent of the input resolution. Consequently, to obtain label maps at native resolution and allow quantitative comparisons, the same external up-sampling strategy using one-hot encoded 3D linear interpolation for label maps as done for GOUHFI was implemented in-house for *SynthSeg<sup>+</sup>*'s label maps. For cortex parcellation, the mentioned methods were used, in addition to ANTsPyNet (Tustison et al., 2021).

## 2.4.2 Quantitative evaluation

In order to assess the quality of the segmentations produced by GOUHFI 2.0, the Dice-Sørensen Similarity Coefficient (DSC) (Dice, 1945; Sorensen, 1948), which measures the overlap between two segments (with a value of 1 being a perfect overlap between the two segments) was computed with the following equation:

$$DSC = \frac{2 \times |G \cap P|}{G + P} \quad (1)$$

where G is the ground truth segment, and P is the predicted segment to be compared.

Moreover, the Average Surface Distance (ASD) (Reinke et al., 2024), where a value of 0 represents a perfect alignment of both surfaces evaluated, was computed with the following equation:

$$ASD = \frac{\sum_{i=1}^{N_G} d_{G \rightarrow P, i} + \sum_{i=1}^{N_P} d_{P \rightarrow G, i}}{N_G + N_P} \quad . \quad (2)$$

Herein,  $d_{G \rightarrow P, i}$  is the distance from point  $i$  on the surface of the ground truth segment to its nearest point on the surface of the predicted segment;  $d_{P \rightarrow G, i}$  is the distance from point  $i$  on the surface of the predicted segment to its nearest point on the surface of the ground truth segment;  $N_G$  and  $N_P$  are the total number of points on the ground truth and predicted surfaces respectively.

For calculating DSC and ASD, the choroid plexus and WM-hypointensities were excluded since *SynthSeg<sup>+</sup>* does not segment these labels. Consequently, the lateral and inferior lateral ventricles (both hemispheres) were also excluded since both regions are directly impacted by the presence of the choroid plexus label. Finally, the CSF was also excluded since *SynthSeg<sup>+</sup>* and GOUHFI 2.0 use different definitions of CSF. In case a label was missing in a label map (i.e., not segmented), DSC and ASD values were set to 0 and NaN respectively.

For the cortex parcellation, 52 cortical labels were used out of the 62 segmented in order to include

*SynthSeg<sup>+</sup>* in the quantitative assessment. Indeed, *SynthSeg<sup>+</sup>* follows the labeling convention used by *FreeSurfer* with 68 cortical structures, whereas GOUHFI 2.0, *FastSurferVINN* and ANTsPyNet follow the DKT labeling protocol with 62 cortical labels. From an ad hoc inspection of both labeling conventions, 10 labels had to be excluded in order to avoid negatively impacting the overlap with the ground truth.

#### 2.4.3 Total intracranial volume estimation and volumetry analysis

The volume of individual brain structures was computed by summing all voxels present in the final label maps and multiplying it by the voxel size. For the total intracranial volume (TIV), all structures were summed together. In order to assess the TIV estimation from both GOUHFI 2.0 variants, the computed TIV values were compared with the estimation from *SynthSeg<sup>+</sup>* and SPM12 (Ashburner, 2012), the latter being considered the gold standard technique (Malone et al., 2015).

As part of the assessment of modifying the training corpus for GOUHFI 2.0, the same volumetric study as performed for the original GOUHFI was done on the STRAT-PARK clinical cohort with PDP at 7T. For both HC and PDP, the mean group volume for the putamen, amygdala and hippocampus, normalized by TIV, were computed based on the segmentations produced by *FastSurferVINN* (reference), GOUHFI 2.0 and *SynthSeg<sup>+</sup>*. These ROIs were selected based on the literature for PD (Geng et al., 2006; Junqué et al., 2005; Pieperhoff et al., 2022). A Mann-Whitney U test (Mann & Whitney, 1947) with Bonferroni-corrected p-values (Bonferroni, 1936) was computed to measure the statistical differences between each group.

## 3 Results

### 3.1 GOUHFI 2.0: Addressing challenges in older and clinical cohorts

Figure 4 shows the performance of all segmentation techniques tested for a PDP subject acquired at 1 Tx 7T MP2RAGE. In cases where subjects would exhibit enlarged ventricles either due to pathology or age, GOUHFI revealed two main limitations unique to it. First, as shown in the blue arrows in Figure 4, GOUHFI segmented the caudate and some parts of the thalamus inside the lateral ventricles for one subject. It is important to mention that this behavior was only observed in one subject in the STRAT-PARK dataset (out of 45). Moreover, the other limitation of GOUHFI was its frequent, although not systematic, poor delineation of the boundary between the hippocampus and inferior lateral ventricles (red/yellow/green arrows on Figure 4). For both variants of GOUHFI 2.0, none of these limitations

were observed. However, a slightly improved hippocampus segmentation and inhomogeneity resistance (orange arrow) was observed for GOUHFI 2.0-n2 compared to GOUHFI 2.0-n1.

### 3.2 SCAIFIELD: Comparing GOUHFI's variants in healthy controls at 7T

A coronal slice of an N4-MPRAGE image from two healthy subjects in the SCAIFIELD dataset is shown in Figure 5 for all segmentation techniques tested in this work. For subject A, the delineation of cerebellum WM and cortex is shown, with a special focus on the inferior cerebellum WM branches. All GOUHFI variants demonstrated an improved identification compared to *FastSurferVNN* and *SynthSeg<sup>+</sup>*, with a slight but detectable improvement for GOUHFI 2.0-n2. Moreover, GOUHFI and *SynthSeg<sup>+</sup>* over-detection of superior cerebellum WM (orange arrows) appeared to be substantially reduced with both GOUHFI 2.0 variants. For subject B, although the inferior cerebellar white matter branches are still visible (yellow arrows), particular attention is drawn to the delineation of the inferior cerebellar cortex (red arrows). The GOUHFI 2.0-n1 variant was the only technique that repeatedly faced problems to properly delineate the inferior cerebellum cortex. That issue was not present in the original GOUHFI. Overall, GOUHFI 2.0-n2 demonstrated the best cerebellum WM branches identification while not being affected by the suboptimal cerebellum cortex segmentation, as was the case for GOUHFI 2.0-n1.

In order to quantitatively assess the differences in segmentation between the original GOUHFI and the two new variants, the median and interquartile range (IQR) for the DSC and ASD for several brain regions for the N4-MPRAGE and MPRAGE<sub>like</sub> (Fortin, Stirnberg, et al., 2025) were computed, and are listed in Table 2. The two variants of GOUHFI 2.0 showed highly similar performance, markedly outperforming *SynthSeg<sup>+</sup>* for all labels with a difference of 6 DSC points on average and close to double the ASD values. GOUHFI 2.0-n2 has the highest DSC and ASD values compared to GOUHFI.

Additionally, the DSC and ASD values were computed against GOUHFI for the MPM-MTw, MPM-PDw and MPM-T1w contrasts and are reported in Tables 6, 7 and 8 respectively in Appendix 6.1. The same trend was observed, with GOUHFI 2.0-n2 consistently achieving the best DSC and ASD values overall, followed closely by GOUHFI 2.0-n1, while *SynthSeg<sup>+</sup>* was outperformed. Ultimately, both variants of GOUHFI 2.0 demonstrated highly comparable performance with the original GOUHFI for the brain segmentation task.

Ultimately, the GOUHFI 2.0-n2 variant was selected as the optimal variant, as it (1) resolved the limitation related to enlarged ventricles, (2) provided the most accurate delineation of the cerebellum WM and cortex, and (3) achieved all of this while preserving the overall high performance of the original GOUHFI. Consequently, the GOUHFI 2.0-n1 variant was disregarded for the remaining analyses.

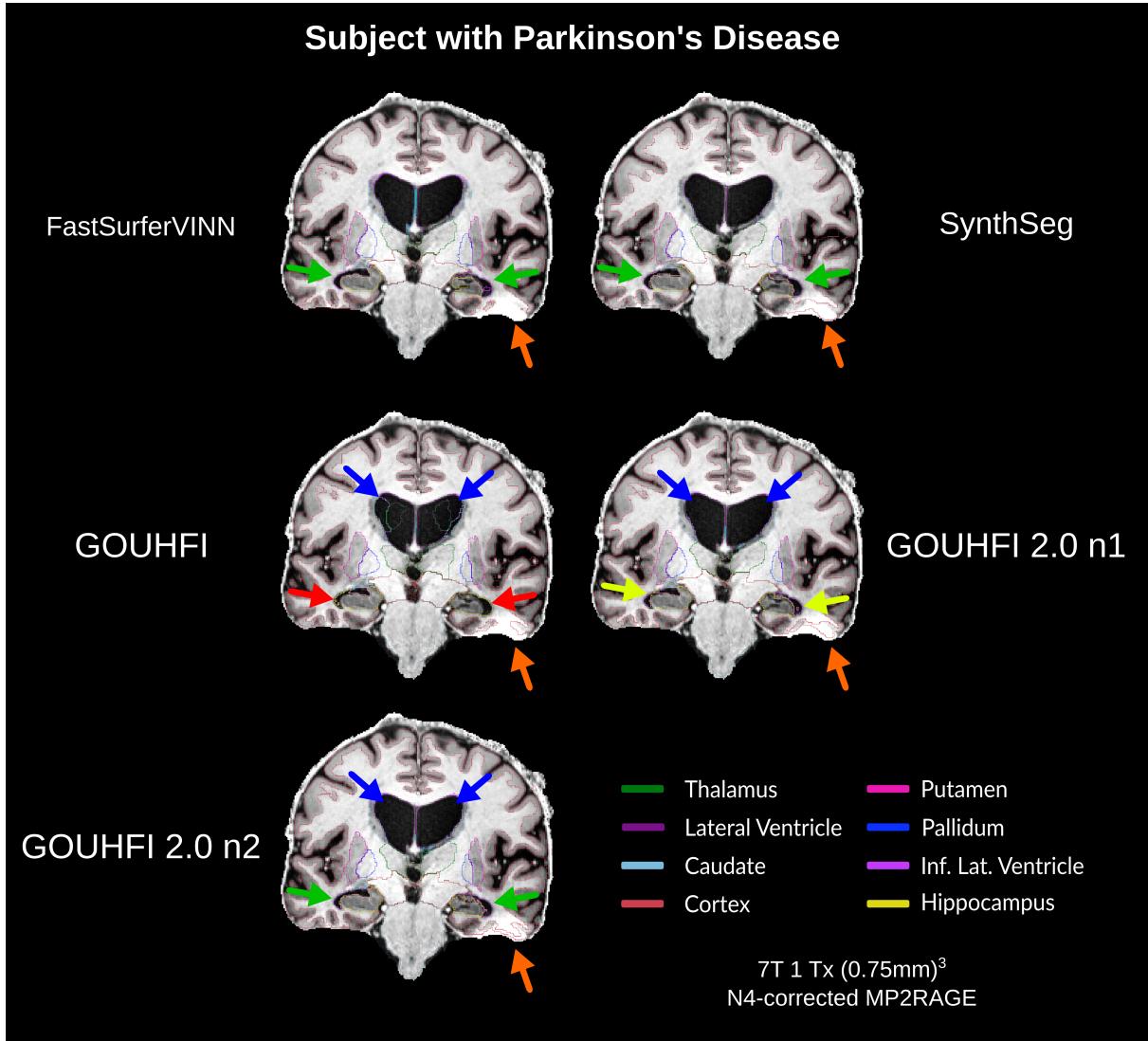

Figure 4: Figure presenting the differences in segmentations between *FastSurferVINN*, *SynthSeg*<sup>+</sup>, GOUHFI, GOUHFI 2.0-n1 and GOUHFI 2.0-n2, computed from an N4-corrected MP2RAGE image highly affected by signal inhomogeneities. The example is from a PDP subject in the STRAT-PARK dataset, exhibiting substantial ventricular enlargement. Red, yellow and green arrows point to the quality of the hippocampus-inferior lateral ventricle delineations across techniques. Blue arrows demonstrate the repeated improvement of the segmentation of enlarged ventricles throughout GOUHFI’s versions. Orange arrows demonstrate the performance of the different algorithms regarding the segmentation of the cortex in presence of highly inhomogeneous signal.

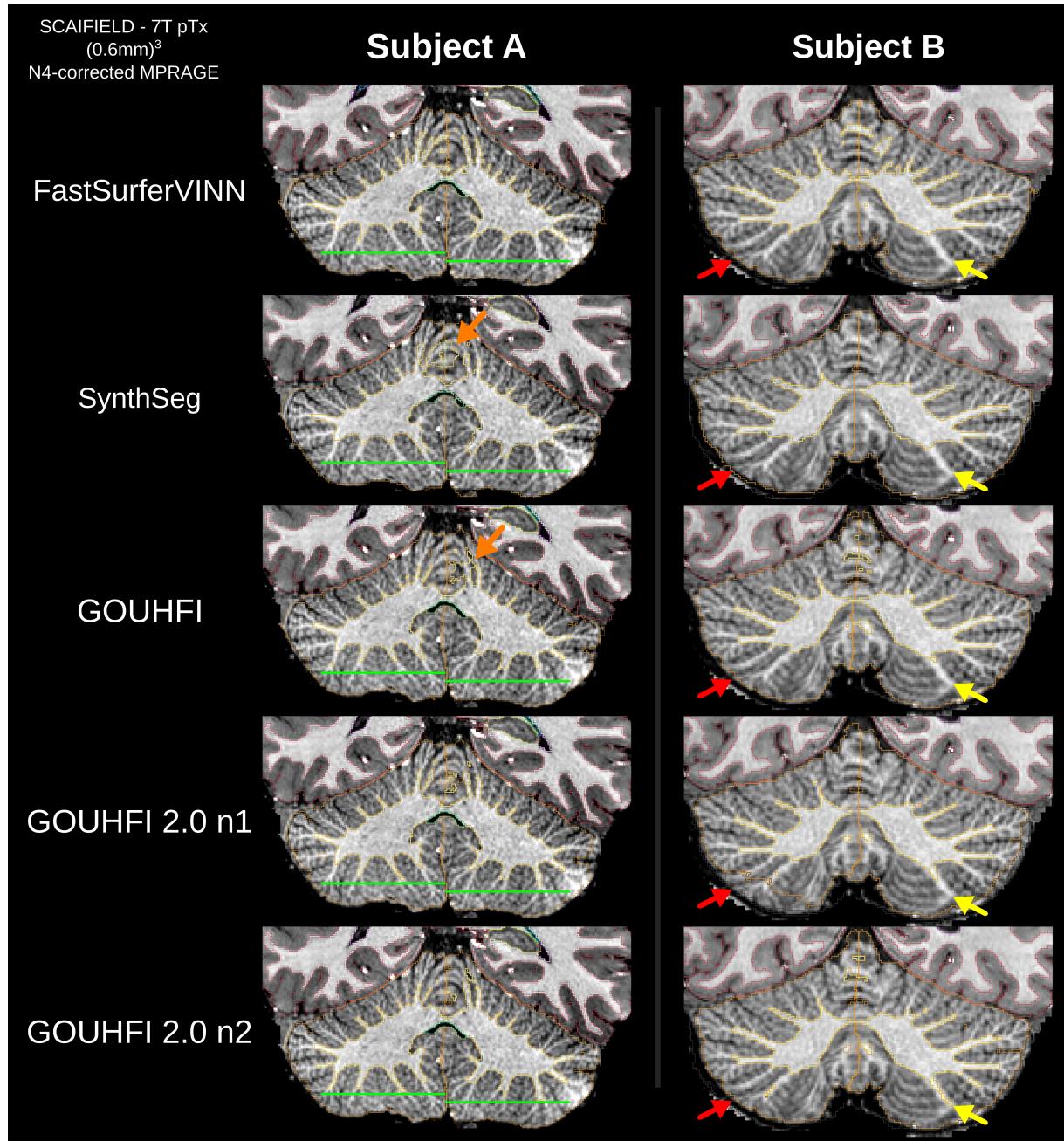

Figure 5: Figure demonstrating the difference in cerebellum segmentations between *FastSurferVINN*, *SynthSeg*<sup>+</sup>, GOUHFI, GOUHFI 2.0-n1 and GOUHFI 2.0-n2 computed from the N4-corrected MPRAGE image for two healthy subjects in the SCAIFIELD dataset. For subject A, the green horizontal lines correspond to the most inferior cerebellar WM branches detected by GOUHFI 2.0-n2 for both hemispheres. The lines for GOUHFI 2.0-n2 are reproduced for every method for comparison. The orange arrows show errors in cerebellar WM segmentation. For subject B, red arrows show the mislabeling of the cerebellar cortex by GOUHFI 2.0-n1 compared to the other techniques. Yellow arrows compare the segmentation of one cerebellar WM branch between techniques.

Table 2: Median DSC and ASD values (with IQR) computed for the N4-MPRAGE and MPRAGE<sub>like</sub> in the SCAFIELD dataset (n=10) using GOUHFI 2.0-n1, GOUHFI 2.0-n2 and *SynthSeg*<sup>+</sup>. The ground truth is the segmentation created by GOUHFI. The highest DSC (and lowest ASD) values among the three methods for each structure are shown in bold.

DSC	N4-MPRAGE			MPRAGE <sub>like</sub>		
	GOUHFI 2.0-n1	GOUHFI 2.0-n2	<i>SynthSeg</i> <sup>+</sup>	GOUHFI 2.0-n1	GOUHFI 2.0-n2	<i>SynthSeg</i> <sup>+</sup>
WM	<b>0.98 [0.98, 0.98]</b>	<b>0.98 [0.98, 0.98]</b>	0.93 [0.92, 0.93]	0.98 [0.98, 0.98]	<b>0.99 [0.98, 0.99]</b>	0.92 [0.92, 0.93]
Cortex	<b>0.95 [0.95, 0.95]</b>	<b>0.95 [0.95, 0.95]</b>	0.88 [0.87, 0.88]	0.95 [0.95, 0.96]	<b>0.96 [0.96, 0.97]</b>	0.87 [0.85, 0.88]
Putamen	<b>0.97 [0.97, 0.97]</b>	<b>0.97 [0.97, 0.97]</b>	0.92 [0.92, 0.92]	<b>0.97 [0.96, 0.97]</b>	<b>0.97 [0.97, 0.97]</b>	0.91 [0.90, 0.92]
Thalamus	<b>0.96 [0.95, 0.97]</b>	<b>0.96 [0.96, 0.97]</b>	0.92 [0.91, 0.93]	<b>0.97 [0.96, 0.97]</b>	<b>0.97 [0.96, 0.98]</b>	0.93 [0.92, 0.94]
Pallidum	0.93 [0.92, 0.95]	<b>0.95 [0.94, 0.95]</b>	0.88 [0.86, 0.88]	0.93 [0.92, 0.95]	<b>0.95 [0.94, 0.96]</b>	0.88 [0.86, 0.89]
Cerebellum WM	<b>0.94 [0.94, 0.95]</b>	<b>0.94 [0.94, 0.94]</b>	0.88 [0.87, 0.89]	0.94 [0.94, 0.95]	<b>0.96 [0.95, 0.96]</b>	0.88 [0.88, 0.89]
Cerebellum Cortex	0.94 [0.94, 0.95]	<b>0.95 [0.95, 0.96]</b>	0.93 [0.91, 0.93]	<b>0.96 [0.95, 0.96]</b>	<b>0.96 [0.95, 0.96]</b>	0.91 [0.90, 0.91]
<b>Average (27 labels)</b>	<b>0.95 [0.93, 0.96]</b>	<b>0.95 [0.93, 0.96]</b>	0.89 [0.87, 0.93]	0.95 [0.93, 0.96]	<b>0.96 [0.94, 0.97]</b>	0.89 [0.86, 0.92]

ASD [mm]	N4-MPRAGE			MPRAGE <sub>like</sub>		
	GOUHFI 2.0-n1	GOUHFI 2.0-n2	<i>SynthSeg</i> <sup>+</sup>	GOUHFI 2.0-n1	GOUHFI 2.0-n2	<i>SynthSeg</i> <sup>+</sup>
WM	<b>0.11 [0.10, 0.11]</b>	<b>0.11 [0.11, 0.12]</b>	0.34 [0.33, 0.35]	0.11 [0.11, 0.12]	<b>0.08 [0.07, 0.09]</b>	0.34 [0.33, 0.36]
Cortex	<b>0.16 [0.15, 0.16]</b>	0.17 [0.15, 0.18]	0.36 [0.36, 0.37]	0.15 [0.14, 0.15]	<b>0.13 [0.12, 0.13]</b>	0.38 [0.38, 0.39]
Putamen	<b>0.17 [0.15, 0.18]</b>	<b>0.17 [0.16, 0.18]</b>	0.44 [0.43, 0.46]	0.17 [0.16, 0.19]	<b>0.15 [0.14, 0.17]</b>	0.48 [0.43, 0.53]
Thalamus	<b>0.26 [0.23, 0.32]</b>	0.27 [0.22, 0.29]	0.49 [0.46, 0.56]	0.25 [0.23, 0.28]	<b>0.21 [0.18, 0.25]</b>	0.45 [0.41, 0.51]
Pallidum	0.30 [0.23, 0.35]	<b>0.25 [0.19, 0.27]</b>	0.50 [0.45, 0.56]	0.32 [0.23, 0.34]	<b>0.22 [0.17, 0.26]</b>	0.49 [0.41, 0.57]
Cerebellum WM	<b>0.25 [0.25, 0.28]</b>	0.33 [0.29, 0.40]	0.57 [0.52, 0.65]	<b>0.22 [0.20, 0.23]</b>	0.24 [0.20, 0.30]	0.49 [0.46, 0.52]
Cerebellum Cortex	0.39 [0.37, 0.42]	<b>0.38 [0.35, 0.42]</b>	0.52 [0.51, 0.57]	<b>0.33 [0.30, 0.36]</b>	0.36 [0.34, 0.39]	0.66 [0.61, 0.70]
<b>Average (27 labels)</b>	<b>0.23 [0.16, 0.31]</b>	<b>0.23 [0.17, 0.33]</b>	0.45 [0.36, 0.55]	0.23 [0.17, 0.30]	<b>0.20 [0.14, 0.30]</b>	0.47 [0.38, 0.57]

### 3.3 SCAFIELD-NPC: Assessment of segmentation methods in SCA subjects

While the previous results section used healthy subjects at 7T, the performance of GOUHFI 2.0-n2 against *FastSurferVINN* and *SynthSeg*<sup>+</sup> for three SCA subtypes are shown in Figure 6 with a special focus on the cerebellum. All techniques struggled to accurately segment the cerebellar WM and cortex for the three SCA subjects. While *FastSurferVINN* had the best overall delineation of the cortex-CSF boundary, it systematically missed some inferior sections for all subjects. Moreover, inferior WM seemed particularly challenging to identify for *FastSurferVINN* compared to the two other techniques. Conversely, *SynthSeg*<sup>+</sup> and GOUHFI 2.0-n2 over-segmented the superior cerebellar WM, with *SynthSeg*<sup>+</sup> exhibiting a more pronounced error. Overall, *SynthSeg*<sup>+</sup> successfully identified all cerebellar cortex regions, but consistently over-segmented them across all test cases. For the second subject, GOUHFI 2.0-n2 mislabeled some brain cortex voxels as cerebellum cortex.

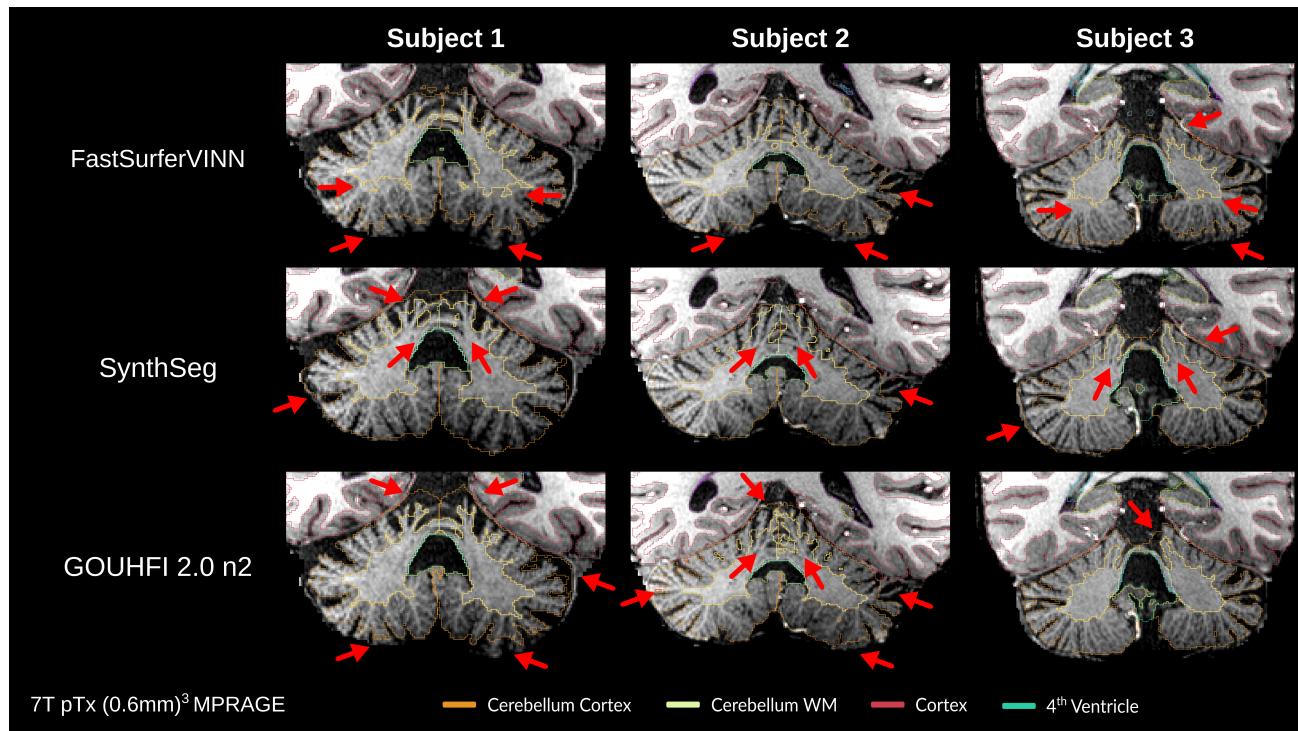

Figure 6: Brain segmentation results produced by *FastSurferVINN* (top row), *SynthSeg*<sup>+</sup> (middle row) and GOUHFI 2.0-n2 (bottom row) for SCA subjects overlaid on a zoomed-in coronal view of the MPRAGE used as input (not N4-corrected). All images and segmentations have a resolution of  $(0.6 \text{ mm})^3$ . Red arrows show segmentation irregularities and errors.

### 3.4 TIV estimation

The TIV estimations from GOUHFI 2.0-n1, GOUHFI 2.0-n2 and *SynthSeg*<sup>+</sup> compared to the reference SPM12 are shown in Figure 7. Overall, all three techniques generated TIV values larger than SPM12 except for GOUHFI 2.0-n1 which tended to underestimate at large TIV values. All techniques had a Pearson's correlation coefficient ( $r$ ) above 0.75, demonstrating a strong positive linear correlation with SPM12, with GOUHFI 2.0-n2 being the lowest at 0.766 and *SynthSeg*<sup>+</sup> the highest at 0.897. On the dataset-specific level, all techniques calculated TIV values larger than SPM12 except for both contrasts for the HCP. For the HCP, both versions of GOUHFI 2.0 gave values slightly smaller than SPM12 whereas *SynthSeg*<sup>+</sup> produced larger values, especially for the HCP-T1w. The MPM-PDw and MPM-MTw had substantially larger TIV estimates than SPM12 and were the only datasets with  $r < 0.9$ .

### 3.5 7T Parkinson's Disease volumetry: Impact of an expanded training dataset

The results from the same volumetric analysis as done in Fortin, Kristoffersen, et al., 2025 are shown in Figure 8 A). Overall, the same consistent decrease trend between HC and PDP as observed for the original GOUHFI for the putamen, hippocampus and amygdala was observed for GOUHFI 2.0-n2. It was only for putamen that all techniques presented a statistically significant difference between both HC and PDP sub-groups. For *SynthSeg*<sup>+</sup>, the median volumes measured were systematically larger than the rest. The p-values calculated are reported in Table 3. In addition, since TIV estimation is part of the GOUHFI 2.0 toolbox, an independent volumetry analysis with normalized volume values were performed without the use of SPM12. The same volumetric analysis, using TIV estimates from GOUHFI2.0-n2 and *SynthSeg*<sup>+</sup>, is shown in Figure 8 B), with corresponding p-values reported in Table 3. Albeit smaller than the normalized volumes reported using SPM12, the new normalized volumes resulted in the same statistical significance for the putamen. For both *FastSurferVINN* and the original GOUHFI, the TIV was not calculated independently due to differing definitions for the CSF label. An additional figure showing the volumetry results for the original GOUHFI, GOUHFI 2.0-n2 with TIV from SPM12 and GOUHFI 2.0-n2 with independent TIVs is provided in Appendix 6.2.

### 3.6 GOUHFI 2.0: Cortex parcellation performance

The quantitative assessment of GOUHFI 2.0's cortical parcellation against manual cortical delineations are reported in Table 4. GOUHFI 2.0 ranked second behind *FastSurferVINN* regarding median DSC and

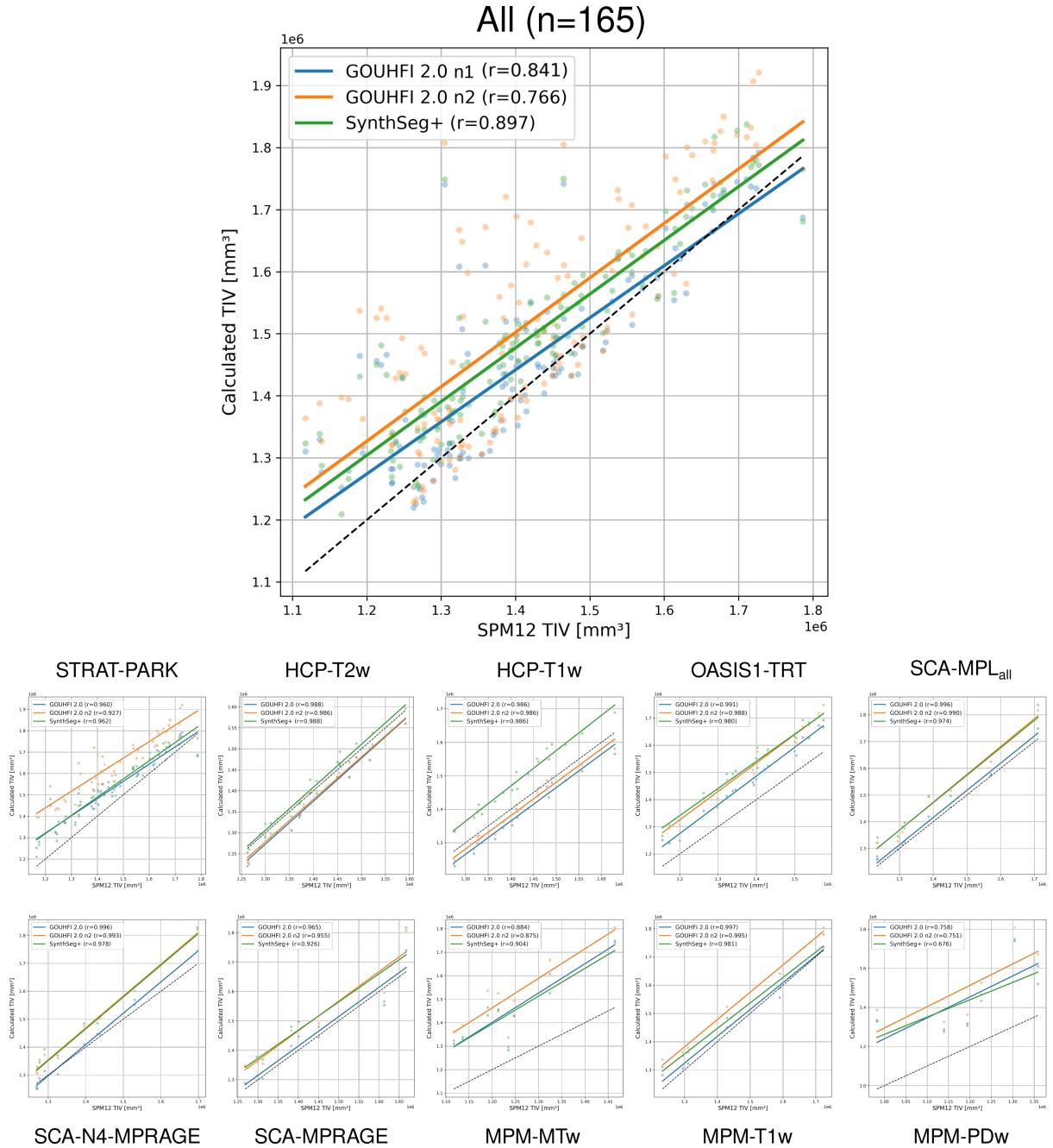

Figure 7: Scatter plots of the TIV values computed by GOUHFI 2.0-n1 (blue), GOUHFI 2.0-n2 (orange) and *SynthSeg*<sup>+</sup> (green) versus SPM12. The black dashed line corresponds to the identity line whereas solid lines correspond to the linear regression of all cases for each technique. The Pearson's correlation coefficient ( $r$ ) is shown in the legend. On top, all datasets are combined into one plot with the scatter plots for all individual datasets below.

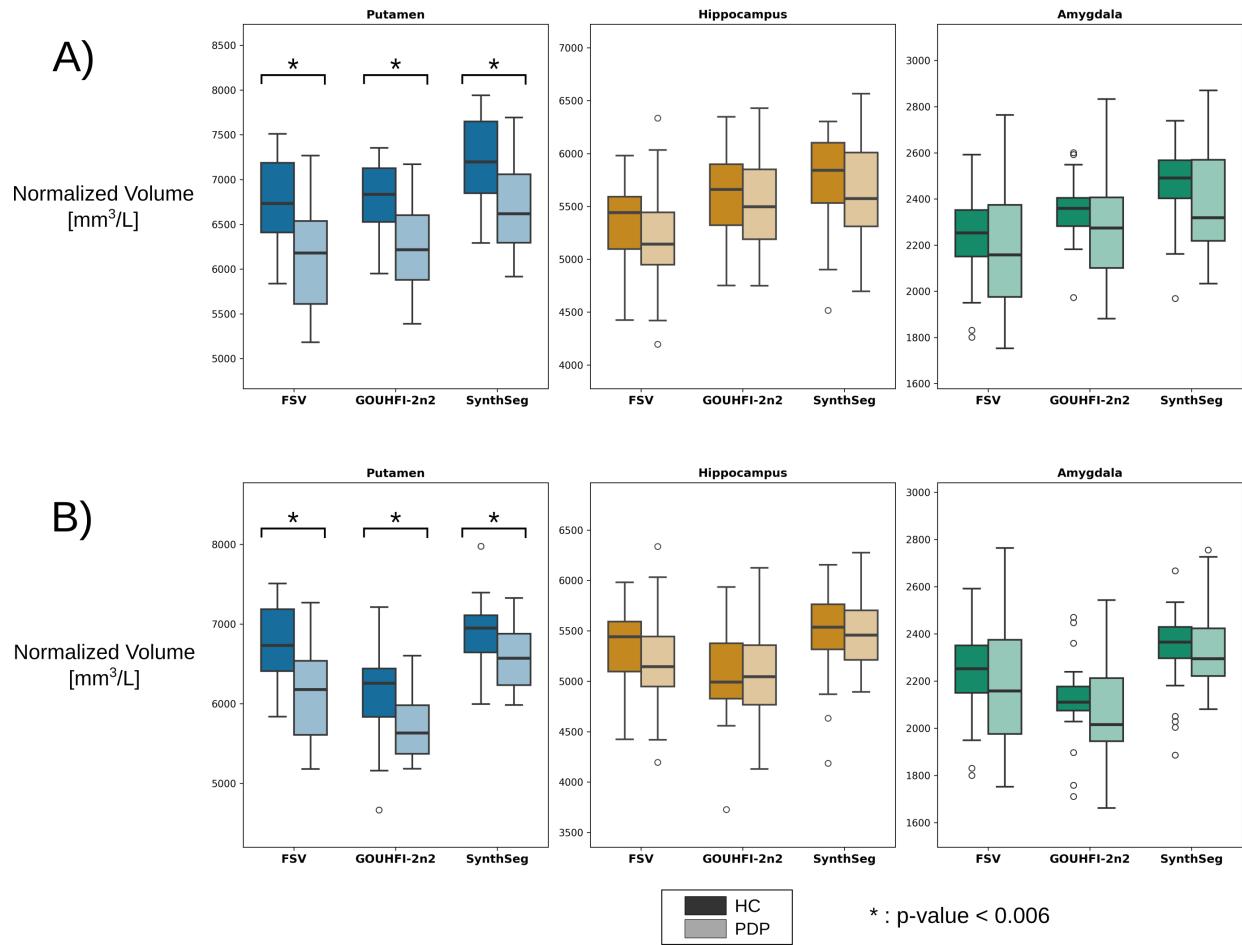

Figure 8: Box plots showing the normalized volumes computed by *FastSurferV1NN* (left), GOUHFI 2.0-n2 (middle) and *SynthSeg*<sup>+</sup> (right) for healthy controls (HC) and Parkinson's disease patients (PDP) for the putamen, hippocampus and amygdala. In A), SPM12 was used for estimating the TIV for normalizing the volumes. In B), the same results are shown but GOUHFI 2.0-n2 and *SynthSeg*<sup>+</sup> were used to estimate the TIV for each respectively (SPM12 was used for *FastSurferV1NN*). For putamen, the three techniques had a statistically significant difference in volume between HC and PDP after Bonferroni correction for both A) and B).

Table 3: P-values computed for the putamen, hippocampus and amygdala for the different segmentation methods and TIV calculation approaches tested in this work. The Bonferroni-correct significance threshold p-value was set at  $< 0.006$ . P-values with \* are statistically significant.

TIV: SPM12	FastSurferVNN	GOUHFI	GOUHFI 2.0-n2	SynthSeg <sup>+</sup>
Putamen	0.002*	0.004*	0.001*	0.0004*
Hippocampus	0.22	1.0	0.50	0.31
Amygdala	0.36	0.06	0.09	0.27
TIV: Independent	FastSurferVNN	GOUHFI	GOUHFI 2.0-n2	SynthSeg <sup>+</sup>
Putamen	-	-	0.004*	0.003*
Hippocampus	-	-	0.92	0.83
Amygdala	-	-	0.29	0.64

ASD values while being 6 DSC points higher than *SynthSeg<sup>+</sup>* and ANTsPyNet.

Table 4: Median DSC and ASD values (with IQR) of the cortex labels segmented by *FastSurferVNN*, GOUHFI 2.0, *SynthSeg<sup>+</sup>* and ANTsPyNet compared to the manual delineations from the MindBoggle101 dataset (n=20). 52 (out of 62) labels were included in the calculations since *SynthSeg<sup>+</sup>* follows a different labeling convention than the three others. The cortex labels produced by GOUHFI 2.0-n2 were selected as inputs to the cortex parcellation model. The highest DSC (and lowest ASD) values among the three methods are shown in bold.

	FastSurferVNN	GOUHFI 2.0	SynthSeg <sup>+</sup>	ANTsPyNet
DSC	<b>0.86 [0.81, 0.88]</b>	0.79 [0.75, 0.83]	0.73 [0.66, 0.78]	0.73 [0.68, 0.75]
ASD [mm]	<b>0.32 [0.22, 0.54]</b>	0.50 [0.38, 0.71]	0.70 [0.51, 1.12]	0.64 [0.54, 0.86]

Furthermore, the cortex parcellations from GOUHFI 2.0 for the HCP-T1w dataset were compared to *SynthSeg<sup>+</sup>* and ANTsPyNet, using *FastSurferVNN* as the reference this time. The median DSC and ASD values are listed in Table 5. GOUHFI 2.0 outperformed *SynthSeg<sup>+</sup>* and ANTsPyNet by 11 and 16 DSC points, respectively, across all test subjects.

## 4 Discussion

In this study, we are proposing GOUHFI 2.0, a segmentation toolbox capable of segmenting the brain and cortex into 35 and 62 labels, respectively, from MR images regardless of their contrast, resolution or field strength. GOUHFI 2.0 maintained highly comparable performance to its predecessor for brain segmentation and volumetry, while extending its functionality through cortical parcellation where it outperformed *SynthSeg<sup>+</sup>* and ANTsPyNet. Notably, it also demonstrated improved robustness in non-

Table 5: Median DSC and ASD values (with IQR) for all cortex labels segmented by GOUHFI 2.0, *SynthSeg*<sup>+</sup> and ANTsPyNet compared to the cortex parcellation produced by *FastSurferVINN* from the HCP-YA test dataset (n=20). 52 (out of 62) labels were included in the calculations since *SynthSeg*<sup>+</sup> follows a different labeling convention than the three others. The highest DSC (and lowest ASD) values among the three methods are shown in bold.

	GOUHFI 2.0	<i>SynthSeg</i> <sup>+</sup>	ANTsPyNet
DSC	<b>0.88 [0.85, 0.90]</b>	0.77 [0.72, 0.81]	0.72 [0.68, 0.75]
ASD [mm]	<b>0.29 [0.25, 0.35]</b>	0.56 [0.45, 0.85]	0.66 [0.55, 0.80]

healthy anatomies with enlarged ventricles, something that the original method showed limitations for. For SCA subjects, GOUHFI 2.0 demonstrated certain shortcomings for the cerebellum segmentation, though both *FastSurferVINN* and *SynthSeg*<sup>+</sup> also revealed notable weaknesses.

## 4.1 GOUHFI 2.0: Addressing challenges in older and clinical cohorts

While testing the original GOUHFI (Fortin, Kristoffersen, et al., 2025), incidental observations of the limitations highlighted in Figure 4 prompted the idea of enhancing the diversity of the training dataset. One known limitation of the original training dataset was the absence of aged and/or non-healthy brain anatomies. The original GOUHFI exhibited limitations not observed for *FastSurferVINN* or *SynthSeg*<sup>+</sup>, likely due to the absence of non-healthy anatomies in its training dataset, which were included in the latter two. In order to address this issue, 32 aged and demented subjects were incorporated based on an ad hoc visual assessment of subjects from the OASIS1 dataset and only selecting subjects exhibiting substantially enlarged ventricles. Ultimately, segmentation errors like the ones observed in the original GOUHFI were completely resolved when qualitatively assessing GOUHFI 2.0's output segmentations for the same test subjects, while also being absent in all other test subjects assessed.

Additionally, this limited capacity to delineate enlarged ventricles also highlighted a limitation of the generative model, which is its incapacity to generate synthetic images with anatomical features observed in non-healthy brains. Until further developments on the DR approach for brain segmentation are proposed, using an anatomically-varied training label maps is highly recommended. As outlined in Hoffmann, 2025, recent developments in diffusion and flow-based DL models show high potential for improving the image synthesis models, hopefully contributing to a more robust and varied synthesizing process.

## 4.2 SCAIFIELD: Comparing GOUHFI's variants in healthy controls at 7T

Figure 5 presented the unexpected weakness of GOUHFI 2.0-n1 struggling with proper identification of inferior cerebellar cortex, exclusively observed for that model. Surprisingly, this suboptimal cerebellar cortex segmentation for GOUHFI 2.0-n1 did not seem to arise from typical inhomogeneities observed at UHF, since this was mostly observed in homogeneous N4-corrected pTx images (as in Figure 5) while not being observed in inhomogeneous 1 Tx 7T images. Ultimately, one possible explanation for this unexpected behavior for GOUHFI 2.0-n1 could be the randomness involvement in (1) the generation of synthetic images and (2) the initial seeding of the DL training process as shown in Åkesson et al., 2024.

The superior identification of cerebellar WM branches by GOUHFI 2.0-n2 as shown for both subjects in Figure 5 makes it a tool of choice for researchers working with the cerebellum, outperforming *FastSurferVINN* and *SynthSeg<sup>+</sup>*. Improvements are also evident when comparing the original GOUHFI to the latest two variants of GOUHFI 2.0. As discussed in Fortin, Kristoffersen, et al., 2025, even though *SynthSeg<sup>+</sup>* also uses a DR approach, the difference in training resolutions ( $1.0 \text{ mm}^3$  vs  $(0.7 \text{ mm})^3$ ) seems especially important for detecting small regions such as thin cerebellar WM branches.

## 4.3 SCAIFIELD-NPC: Assessment of segmentation methods in SCA subjects

Overall, no segmentation technique demonstrated a clear superiority over the others. It is important to mention that this section was focused on the cerebellum only. First, *FastSurferVINN* performed relatively well considering that these test cases were outside its optimized domain (i.e.,  $(0.6 \text{ mm})^3$  7T images). It was the highest performing technique to properly delineate regions with substantial cortex atrophy. This superior delineation in atrophied cortical regions was most pronounced in the superior part of the cerebellum where both *SynthSeg<sup>+</sup>* and GOUHFI 2.0-n2 failed at accurately identifying the CSF-cortex border (cf. results for subject 1). For subjects 2 and 3 with less atrophy, this was less pronounced. This result can be surprising considering that both DR approaches were trained using perfectly aligned training image and label maps from the synthetic images produced by the generative model from the label maps. In other words, one could have expected a better identification of the CSF-GM border by *SynthSeg<sup>+</sup>*/GOUHFI 2.0 since the two regions have high contrast between each other. In the end, this circles back to the previous section discussing that a variation of anatomies inside the training corpus is still important, even when using synthetic training images. However, for subject 3, GOUHFI 2.0-n2 demonstrated a great capacity at accurately identifying the CSF-cortex border, except for the superior region.

On the other hand, *FastSurferVINN* considerably underestimated the inferior extent of the cerebellar

WM in two of the three test subjects while also systematically failing at properly delineating the inferior cerebellar cortex, possibly due to the reduced signal due to inhomogeneities. Both issues can be problematic in volumetric studies where under-estimations of both WM and cortex volumes due to segmentation errors can bias the results. For *SynthSeg*<sup>+</sup>, the users should be aware of the opposite trend: over-estimation of WM and cortex volumes. As discussed in the last paragraph, *SynthSeg*<sup>+</sup> wrongly segmented a substantial amount of cortex and CSF as cerebellum WM. For the cortex, *SynthSeg*<sup>+</sup> performed the worst at identifying small atrophy regions, resulting in the cortex label to be segmented as a oversimplified continuous shape instead of following the "branchy" nature of the atrophied cerebellum cortex for SCA subjects. For GOUHFI2.0-n2, the marginal WM overestimation and improved cortex–CSF border identification, compared to *SynthSeg*<sup>+</sup>, indicate that it is a better alternative for high-resolution UHF images.

In the end, assessing which technique is the most accurate is quite challenging and should be done on a task and dataset basis. Thus, we recommend researchers to test, if possible, more than one technique and do a visual assessment of the results before selecting the segmentation technique to be used for their analyses.

#### 4.4 TIV estimation

One interesting result from the TIV estimations was that the only cases where the GOUHFI 2.0 variants under-estimated the TIV, compared to SPM12, are the two HCP contrasts. In contrast, *SynthSeg*<sup>+</sup> exhibited a systematic overestimation of the TIV for the HCP dataset and, more broadly, across all ten test datasets. One difference compared to all other test datasets was that the brain extraction step was not performed as part of this work, since it was already performed as part of the HCP preprocessed data. In both cases, the brain extraction process was very accurate, with no inclusion of extra tissue. For STRAT-PARK, only brain-extracted images were provided, with Nighres (Huntenburg et al., 2018) used for the brain extraction step. For most subjects in that dataset, a substantial amount of extra-cerebral tissue was still present in the brain-extracted images as shown in Figure 4. For the remaining datasets, the brain extraction step was performed with the ANTsPyNet brain extraction tool implemented as part of the GOUHFI toolbox. The results were visually assessed, and cases with minor extra-cerebral tissue were still retained (negligible compared to START-PARK), as this had no impact on brain segmentation aside from the CSF label. Indeed, for GOUHFI2.0-n2, visual inspection revealed that the CSF label often incorporated extra-cerebral tissue when brain extraction quality was low. On the other hand, GOUHFI 2.0-n1 was not as affected by extra-cerebral tissue, resulting in less TIV overestimation. While the GOUHFI 2.0-n1 variant resulted in higher-quality TIV estimates than GOUHFI 2.0-n2, the latter was still

selected as the superior variant due to the reasons stated in section 4.2.

Conclusively, if optimal TIV estimates from GOUHFI 2.0-n2 are of relevance for your work, high-quality brain extraction of the input images is recommended to mitigate the observed overestimation of TIV values.

## 4.5 7T Parkinson's Disease volumetry: Impact of an expanded training dataset

Even with improved delineation of the hippocampus with GOUHFI 2.0-n2, the volumetry analysis conclusions remained unchanged from the original GOUHFI. The original volumetry results are shown in Appendix 6.2. This is particularly relevant for the volumetry analysis conducted without using SPM12 for TIV values (Figure 8 B)). While the normalized volumes are smaller than the ones computed with SPM12, this is not surprising considering the known over-estimation of the TIV, as discussed in the previous section. Ultimately, avoiding the use of SPM12 considerably simplifies and streamlines the volumetric analysis from a technical standpoint.

While *FastSurferVINN* was not considered the reference for earlier brain segmentation quantitative comparison in this study, it was selected as the reference for the volumetry analysis. Based on extensive visual inspection of the segmentation results, *FastSurferVINN* was deemed as the technique with the most accurate delineation of the hippocampus-ventricle laterally. However, in subjects with strong signal inhomogeneities, medial portions of both the hippocampus and amygdala may be excluded, causing lower estimated volumes and possibly explains of the lower estimates for in Figure 8 A) compared to GOUHFI 2.0-n2 and *SynthSeg*<sup>+</sup>.

## 4.6 GOUHFI 2.0: Cortex parcellation performance

GOUHFI 2.0 outperformed *SynthSeg*<sup>+</sup> and ANTsPyNet for both comparisons against manual delineations for OASIS1, and against *FastSurferVINN* for HCP-T1w, as presented with Tables 4 and 5. Interestingly, GOUHFI 2.0 was the only technique without subjects from the OASIS1 dataset as part of its training dataset. For the HCP-T1w, only ANTsPyNet did not include HCP subjects inside its training dataset.

It is important to reiterate that the cortex parcellation task as part of GOUHFI 2.0 is executed by a different U-Net than the brain segmentation, using solely the cortex label as input. This comes with the advantage that any cortex segmentation can be used as the input for the cortex parcellation task,

no matter its origin. By default, GOUHFI 2.0 will extract and use the cortex label segmented by the brain segmentation task done by GOUHFI 2.0-n2 as input. Conversely, the parcellation quality may be compromised when the input cortex segmentation is suboptimal. Overall, these initial findings position GOUHFI 2.0 as a quite attractive and versatile solution for cortex parcellation, particularly at UHF.

## 4.7 Limitations

The main limitation of the GOUHFI 2.0 toolbox is the brain extraction requirement. As already discussed in the original publication of GOUHFI, most segmentation techniques do not share this requirement and is partly explained by lack of robust whole-head segmentation techniques for UHF images (Fortin, Kristoffersen, et al., 2025). Future advances in whole-head segmentation algorithms for UHF images with low signal outside the head, or the use of generative diffusion models to generate synthetic head labels, could help address this issue.

Moreover, in line with the previous limitation, the precision of the brain extraction procedure can have a direct effect on TIV estimates generated by GOUHFI 2.0. Users should be aware of possible TIV overestimations from GOUHFI 2.0-n2 when non-negligible extra-cerebral tissue remains in the images. Future developments on GOUHFI 2.0 should focus on enabling a more accurate TIV computation pipeline.

## 5 Conclusions

In summary, we propose GOUHFI 2.0, a new and improved implementation of the original GOUHFI segmentation toolbox. While preserving the contrast- and resolution-agnostic properties and robustness to UHF signal inhomogeneities of the original implementation, GOUHFI 2.0 introduces additional features, including cortical parcellation and a volumetry pipeline for extracting both regional volume and TIV values. More precisely, GOUHFI 2.0 has now two independently trained segmentation tasks using state-of-the-art 3D U-Nets. The first U-Net enables the segmentation of brain images of any contrast, resolution or field strength into 35 labels, with improved performance on aged and non-healthy clinical cohorts compared to the original GOUHFI. The second U-Net allows for the parcellation of the cortex into 62 labels, being the first DL method enabling robust cortex parcellation at UHF. Ultimately, future work will aim to overcome the brain extraction limitation of GOUHFI 2.0, thereby enhancing both its usability and TIV estimation accuracy.

## Data and Code Availability

The source code for GOUHFI 2.0 is available on GitHub at <https://github.com/mafortin/GOUHFI>.

All MRI datasets used in this article are open source repositories freely available through the links provided in footnotes of section 2 except for the two SCAIFIELD and STRAT-PARK datasets. They are not publicly available due to data protection regulations.

## Author Contributions

**MAF:** Conceptualization, Data Curation, Methodology, Formal analysis, Investigation, Software, Validation, Writing-original draft, Writing-review & editing, Visualization. **ALK:** Writing-review & editing, Data Curation, Validation, Formal analysis. **PEG:** Supervision, Resources, Project administration, Writing-review & editing, Funding acquisition.

## Funding

This project and SCAIFIELD data acquisition were supported through the following funding organizations under the aegis of JPND: Belgium, The Fund for Scientific Research (F.R.S.-FNRS; funding code PINT-MULTI/BEJR.8006.20); Germany, Federal Ministry of Education and Research (BMBF; funding codes 01ED2109A/B); and Norway, The Research Council of Norway (RCN; funding code 322980).

## Declaration of Competing Interests

The authors do not declare any competing interests.

## Acknowledgments

First, we would like to thank the SCAIFIELD consortium (Principal Investigator: Tony Stöcker, Data acquisition SCAIFIELD-NPC dataset: Nicolas Kunath) and the STRAT-PARK study (Study directors: Charalampos Tzoulis & Mandar Jog) for supporting the data acquisition and funding related to each

dataset used in this article. Moreover, we would like to thank Michael Staff Larsen for the constructive feedback and discussions about GOUHFI 2.0.

We would also like to thank all the publicly available datasets used in this work. First, data provided as part as the Human Connectome Project, WU-Minn Consortium (Principal Investigators: David Van Essen and Kamil Ugurbil; 1U54MH091657) funded by the 16 NIH Institutes and Centers that support the NIH Blueprint for Neuroscience Research; and by the McDonnell Center for Systems Neuroscience at Washington University were used in this publication. Moreover, data provided in part by the OASIS-2: Longitudinal: Principal Investigators: D. Marcus, R. Buckner, J. Csernansky, J. Morris; P50 AG05681, P01 AG03991, P01 AG026276, R01 AG021910, P20 MH071616, U24 RR021382 was also used.

Finally, we would also like to thank individually all these following projects/initiatives for sharing their dataset and making this article possible: (1) the UltraCortex: Submillimeter Ultra-High Field 9.4 T1 Brain MR Image Collection and Manual Cortical Segmentations dataset (DOI:<https://doi.org/10.18112/openneuro.ds005216.v1.1.0>), (2) Autism Brain Imaging Data Exchange II (ABIDE-II) initiative (DOI: <https://dx.doi.org/10.21227/y3v9-b041>) and (3) MindBoggle101 (DOI:<https://doi.org/10.3389/fnins.2012.00171>).

## References

Åkesson, J., Töger, J., & Heiberg, E. (2024). Random effects during training: Implications for deep learning-based medical image segmentation. *Computers in Biology and Medicine*, 180, 108944.

Ashburner, J. (2012). SPM: A history. *Neuroimage*, 62(2), 791–800.

Avants, B. B., Tustison, N., Song, G., et al. (2009). Advanced normalization tools (ants). *Insight j*, 2(365), 1–35.

Billot, B., Greve, D. N., Puonti, O., Thielscher, A., Van Leemput, K., Fischl, B., Dalca, A. V., Iglesias, J. E., et al. (2023). Synthseg: Segmentation of brain mri scans of any contrast and resolution without retraining. *Medical image analysis*, 86, 102789.

Billot, B., Magdamo, C., Cheng, Y., Arnold, S. E., Das, S., & Iglesias, J. E. (2023). Robust machine learning segmentation for large-scale analysis of heterogeneous clinical brain mri datasets. *Proceedings of the National Academy of Sciences*, 120(9), e2216399120.

Bloch, L., & Friedrich, C. M. (2021). Comparison of Automated Volume Extraction with FreeSurfer and FastSurfer for Early Alzheimer's Disease Detection with Machine Learning. *2021 IEEE 34th International Symposium on Computer-Based Medical Systems (CBMS)*, 113–118. <https://doi.org/10.1109/CBMS52027.2021.00096>

Bonferroni, C. (1936). Teoria statistica delle classi e calcolo delle probabilità. *Pubblicazioni del R Istituto Superiore di Scienze Economiche e Commerciali di Firenze*, 8, 3–62.

Chiu, S.-C., & Fang, Y.-H. (2024). Evaluation of deep learning models for brain parcellation in neuroimaging of alzheimer's disease.

Dice, L. R. (1945). Measures of the amount of ecologic association between species. *Ecology*, 26(3), 297–302.

Drozdzal, M., Vorontsov, E., Chartrand, G., Kadoury, S., & Pal, C. (2016). The importance of skip connections in biomedical image segmentation. *International workshop on deep learning in medical image analysis, international workshop on large-scale annotation of biomedical data and expert label synthesis*, 179–187.

Fischl, B., Salat, D. H., Busa, E., Albert, M., Dieterich, M., Haselgrove, C., Van Der Kouwe, A., Killiany, R., Kennedy, D., Klaveness, S., et al. (2002). Whole brain segmentation: Automated labeling of neuroanatomical structures in the human brain. *Neuron*, 33(3), 341–355.

Fortin, M.-A., Kristoffersen, A. L., Larsen, M. S., Lamalle, L., Stirnberg, R., & Goa, P. E. (2025). Gouhfi: A novel contrast-and resolution-agnostic segmentation tool for ultra-high field mri. *arXiv preprint arXiv:2505.11445*.

Fortin, M.-A., Stirnberg, R., Völzke, Y., Lamalle, L., Pracht, E., Löwen, D., Stöcker, T., & Goa, P. E. (2025). Mpragelike: A novel approach to generate t1w images from multi-contrast gradient echo images for brain segmentation. *Magnetic Resonance in Medicine*. <https://doi.org/10.1002/mrm.30453>

Geng, D.-y., Li, Y.-X., & Zee, C.-S. (2006). Magnetic resonance imaging-based volumetric analysis of basal ganglia nuclei and substantia nigra in patients with parkinson's disease. *Neurosurgery*, 58(2), 256–262.

Gibson, E., Ramirez, J., Woods, L. A., Ottoy, J., Berberian, S., Scott, C. J., Yhap, V., Gao, F., Coello, R. D., Valdes Hernandez, M., et al. (2024). *Segcsvdwmh: A convolutional neural network-based tool for quantifying white matter hyperintensities in heterogeneous patient cohorts* (tech. rep.). Wiley Online Library.

Gras, V., Vignaud, A., Amadon, A., Le Bihan, D., & Boulant, N. (2017). Universal pulses: A new concept for calibration-free parallel transmission. *Magnetic Resonance in Medicine*, 77(2), 635–643. <https://doi.org/10.1002/mrm.26148>

Henschel, L., Conjeti, S., Estrada, S., Diers, K., Fischl, B., & Reuter, M. (2020). FastSurfer - A fast and accurate deep learning based neuroimaging pipeline. *NeuroImage*, 219, 117012. <https://doi.org/10.1016/j.neuroimage.2020.117012>

Henschel, L., Kügler, D., & Reuter, M. (2022). FastSurferVINN: Building resolution-independence into deep learning segmentation methods—A solution for HighRes brain MRI [Publisher: Elsevier]. *NeuroImage*, 251, 118933.

Hoffmann, M. (2025). Domain-randomized deep learning for neuroimage analysis. *arXiv preprint arXiv:2507.13458*.

Huntenburg, J. M., Steele, C. J., & Bazin, P.-L. (2018). Nighres: Processing tools for high-resolution neuroimaging. *GigaScience*, 7(7), giy082.

Isensee, F., Jaeger, P. F., Kohl, S. A., Petersen, J., & Maier-Hein, K. H. (2021). Nnu-net: A self-configuring method for deep learning-based biomedical image segmentation. *Nature methods*, 18(2), 203–211.

Isensee, F., Wald, T., Ulrich, C., Baumgartner, M., Roy, S., Maier-Hein, K., & Jaeger, P. F. (2024). Nnu-net revisited: A call for rigorous validation in 3d medical image segmentation. *International Conference on Medical Image Computing and Computer-Assisted Intervention*, 488–498.

Junqué, C., Ramírez-Ruiz, B., Tolosa, E., Summerfield, C., Martí, M.-J., Pastor, P., Gómez-Ansón, B., & Mercader, J. M. (2005). Amygdalar and hippocampal mri volumetric reductions in parkinson's disease with dementia. *Movement disorders: official journal of the Movement Disorder Society*, 20(5), 540–544.

Khadhraoui, E., Müller, S. J., Hansen, N., Riedel, C. H., Langer, P., Timäeus, C., Wiltfang, J., Bouter, C., Lange, C., & Ernst, M. (2022). Manual and automated analysis of atrophy patterns in dementia with lewy bodies on mri. *BMC neurology*, 22(1), 114.

Klein, A., & Tourville, J. (2012). 101 labeled brain images and a consistent human cortical labeling protocol. *Frontiers in neuroscience*, 6, 171.

Loshchilov, I. (2017). Decoupled weight decay regularization. *arXiv preprint arXiv:1711.05101*.

Maas, A. L., Hannun, A. Y., Ng, A. Y., et al. (2013). Rectifier nonlinearities improve neural network acoustic models. *Proc. icml*, 30(1), 3.

Malone, I. B., Leung, K. K., Clegg, S., Barnes, J., Whitwell, J. L., Ashburner, J., Fox, N. C., & Ridgway, G. R. (2015). Accurate automatic estimation of total intracranial volume: A nuisance variable with less nuisance. *Neuroimage*, 104, 366–372.

Mann, H. B., & Whitney, D. R. (1947). On a test of whether one of two random variables is stochastically larger than the other. *The annals of mathematical statistics*, 50–60.

Marcus, D. S., Wang, T. H., Parker, J., Csernansky, J. G., Morris, J. C., & Buckner, R. L. (2007). Open access series of imaging studies (oasis): Cross-sectional mri data in young, middle aged, nondemented, and demented older adults. *Journal of cognitive neuroscience*, 19(9), 1498–1507.

Pieperhoff, P., Südmeyer, M., Dinkelbach, L., Hartmann, C. J., Ferrea, S., Moldovan, A. S., Minnerop, M., Diaz-Pier, S., Schnitzler, A., & Amunts, K. (2022). Regional changes of brain structure during progression of idiopathic parkinson's disease—a longitudinal study using deformation based morphometry. *Cortex*, 151, 188–210.

Reinke, A., Tizabi, M. D., Baumgartner, M., Eisenmann, M., Heckmann-Nötzel, D., Kavur, A. E., Rädsch, T., Sudre, C. H., Acion, L., Antonelli, M., et al. (2024). Understanding metric-related pitfalls in image analysis validation. *Nature methods*, 21(2), 182–194.

Ronneberger, O., Fischer, P., & Brox, T. (2015). U-net: Convolutional networks for biomedical image segmentation. *Medical image computing and computer-assisted intervention–MICCAI 2015: 18th international conference, Munich, Germany, October 5–9, 2015, proceedings, part III* 18, 234–241.

Sørensen, T. (1948). A method of establishing groups of equal amplitude in plant sociology based on similarity of species content and its application to analyses of the vegetation on danish commons. *Biologiske skrifter*, 5, 1–34.

Stige, K. E., Kverneng, S. U., Sharma, S., Skeie, G.-O., Sheard, E., Søgnen, M., Geijerstam, S. A., Vetås, T., Wahlvåg, A. G., Berven, H., et al. (2024). The strat-park cohort: A personalized initiative to stratify parkinson's disease. *Progress in Neurobiology*, 102603.

Svanera, M., Benini, S., Bontempi, D., & Muckli, L. (2021). CEREBRUM-7T: Fast and Fully Volumetric Brain Segmentation of 7 Tesla MR Volumes. *Human Brain Mapping*, 42(17), 5563–5580. <https://doi.org/10.1002/hbm.25636>

Trattnig, S., Springer, E., Bogner, W., Hangel, G., Strasser, B., Dymerska, B., Cardoso, P. L., & Robinson, S. D. (2018). Key clinical benefits of neuroimaging at 7 T. *NeuroImage*, 168, 477–489. <https://doi.org/10.1016/j.neuroimage.2016.11.031>

Tustison, N. J., Cook, P. A., Holbrook, A. J., Johnson, H. J., Muschelli, J., Devenyi, G. A., Duda, J. T., Das, S. R., Cullen, N. C., Gillen, D. L., et al. (2021). The antsx ecosystem for quantitative biological and medical imaging. *Scientific reports*, 11(1), 9068.

Valabregue, R., Girka, F., Pron, A., Rousseau, F., & Auzias, G. (2024). Comprehensive analysis of synthetic learning applied to neonatal brain mri segmentation. *Human Brain Mapping*, 45(6), e26674.

Van Essen, D. C., Ugurbil, K., Auerbach, E., Barch, D., Behrens, T. E., Bucholz, R., Chang, A., Chen, L., Corbetta, M., Curtiss, S. W., et al. (2012). The human connectome project: A data acquisition perspective. *NeuroImage*, 62(4), 2222–2231.

Zaretskaya, N., Fischl, B., Reuter, M., Renvall, V., & Polimeni, J. R. (2018). Advantages of cortical surface reconstruction using submillimeter 7 t memprage. *NeuroImage*, 165, 11–26.

Zughayyar, I., Bauer, M., Gütler, C., de Almeida Marcelino, A. L., Kühne, F., Buss, C., Heim, C., Aigner, A., Tietze, A., & Dell'Orco, A. (2025). A fastsurfer database for age-specific brain volumes in healthy children: A tool for quantifying localized and global brain volume alterations in pediatric patients. *Brain and Behavior*, 15(7), e70689.

## 6 Appendix

### 6.1 DSC and ASD tables for MPM-MTw, MPM-PDw and MPM-T1w images for the SCAIFIELD dataset.

Table 6: Median DSC and ASD values (with IQR) computed for the MPM-MTw contrast in the SCAIFIELD dataset (n=10) using GOUHFI 2.0-n1, GOUHFI 2.0-n2 and *SynthSeg*<sup>+</sup>. The ground truth is the segmentation created by GOUHFI. The highest DSC (and lowest ASD) values among the three methods for each structure are shown in bold.

DSC	MPM-MTw		
	GOUHFI 2.0-n1	GOUHFI 2.0-n2	<i>SynthSeg</i> <sup>+</sup>
WM	<b>0.97 [0.97, 0.98]</b>	<b>0.97 [0.97, 0.98]</b>	0.92 [0.92, 0.93]
Cortex	<b>0.94 [0.93, 0.94]</b>	<b>0.94 [0.94, 0.94]</b>	0.87 [0.87, 0.88]
Putamen	<b>0.97 [0.97, 0.97]</b>	<b>0.97 [0.97, 0.97]</b>	0.91 [0.91, 0.92]
Thalamus	<b>0.96 [0.96, 0.96]</b>	<b>0.96 [0.94, 0.96]</b>	0.93 [0.92, 0.93]
Pallidum	0.93 [0.92, 0.94]	<b>0.94 [0.93, 0.94]</b>	0.85 [0.81, 0.86]
Cerebellum WM	0.94 [0.94, 0.95]	<b>0.95 [0.95, 0.95]</b>	0.89 [0.89, 0.90]
Cerebellum Cortex	0.95 [0.93, 0.95]	<b>0.96 [0.95, 0.96]</b>	0.93 [0.93, 0.93]
<b>Average (27 labels)</b>	<b>0.94 [0.92, 0.96]</b>	<b>0.94 [0.92, 0.96]</b>	0.89 [0.85, 0.92]

ASD [mm]	MPM-MTw		
	GOUHFI 2.0-n1	GOUHFI 2.0-n2	<i>SynthSeg</i> <sup>+</sup>
WM	<b>0.12 [0.11, 0.12]</b>	0.13 [0.13, 0.14]	0.33 [0.33, 0.34]
Cortex	<b>0.22 [0.21, 0.24]</b>	0.24 [0.23, 0.26]	0.42 [0.41, 0.43]
Putamen	<b>0.16 [0.16, 0.17]</b>	0.17 [0.16, 0.18]	0.51 [0.48, 0.52]
Thalamus	<b>0.28 [0.27, 0.31]</b>	0.30 [0.27, 0.36]	0.49 [0.47, 0.54]
Pallidum	0.31 [0.28, 0.33]	<b>0.28 [0.26, 0.31]</b>	0.59 [0.55, 0.73]
Cerebellum WM	<b>0.20 [0.18, 0.21]</b>	<b>0.20 [0.18, 0.23]</b>	0.42 [0.40, 0.45]
Cerebellum Cortex	0.39 [0.37, 0.47]	<b>0.34 [0.31, 0.42]</b>	0.51 [0.49, 0.55]
<b>Average (27 labels)</b>	0.27 [0.18, 0.37]	<b>0.26 [0.19, 0.34]</b>	0.48 [0.41, 0.58]

Table 7: Median DSC and ASD values (with IQR) computed for the MPM-PDw contrast in the SCAIFIELD dataset (n=10) using GOUHFI 2.0-n1, GOUHFI 2.0-n2 and *SynthSeg*<sup>+</sup>. The ground truth is the segmentation created by GOUHFI. The highest DSC (and lowest ASD) values among the three methods for each structure are shown in bold.

DSC	MPM-PDw		
	GOUHFI 2.0-n1	GOUHFI 2.0-n2	<i>SynthSeg</i> <sup>+</sup>
WM	0.95 [0.95, 0.96]	<b>0.96 [0.95, 0.96]</b>	0.90 [0.89, 0.91]
Cortex	<b>0.92 [0.91, 0.92]</b>	<b>0.92 [0.91, 0.92]</b>	0.85 [0.84, 0.86]
Putamen	0.94 [0.93, 0.95]	<b>0.95 [0.93, 0.96]</b>	0.87 [0.85, 0.89]
Thalamus	<b>0.94 [0.93, 0.94]</b>	0.93 [0.92, 0.94]	0.92 [0.90, 0.92]
Pallidum	0.90 [0.89, 0.92]	<b>0.91 [0.90, 0.92]</b>	0.78 [0.74, 0.83]
Cerebellum WM	0.93 [0.93, 0.94]	<b>0.95 [0.94, 0.95]</b>	0.90 [0.89, 0.90]
Cerebellum Cortex	0.94 [0.93, 0.94]	<b>0.95 [0.95, 0.96]</b>	0.93 [0.93, 0.93]
<b>Average (27 labels)</b>	<b>0.91 [0.85, 0.94]</b>	<b>0.91 [0.86, 0.94]</b>	0.86 [0.80, 0.90]

ASD [mm]	MPM-PDw		
	GOUHFI 2.0-n1	GOUHFI 2.0-n2	<i>SynthSeg</i> <sup>+</sup>
WM	<b>0.20 [0.19, 0.22]</b>	0.23 [0.21, 0.24]	0.41 [0.39, 0.43]
Cortex	<b>0.33 [0.32, 0.36]</b>	0.37 [0.36, 0.42]	0.54 [0.53, 0.55]
Putamen	0.31 [0.28, 0.33]	<b>0.28 [0.25, 0.36]</b>	0.74 [0.62, 0.86]
Thalamus	0.46 [0.45, 0.49]	<b>0.44 [0.38, 0.51]</b>	0.57 [0.54, 0.61]
Pallidum	<b>0.41 [0.37, 0.50]</b>	0.43 [0.37, 0.48]	0.85 [0.69, 1.02]
Cerebellum WM	0.27 [0.24, 0.31]	<b>0.24 [0.21, 0.31]</b>	0.35 [0.34, 0.39]
Cerebellum Cortex	0.47 [0.45, 0.52]	<b>0.45 [0.41, 0.50]</b>	0.52 [0.50, 0.53]
<b>Average (27 labels)</b>	0.43 [0.33, 0.58]	<b>0.42 [0.32, 0.56]</b>	0.61 [0.52, 0.88]

Table 8: Median DSC and ASD values (with IQR) computed for the MPM-T1w contrast in the SCAIFIELD dataset (n=10) using GOUHFI 2.0-n1, GOUHFI 2.0-n2 and *SynthSeg*<sup>+</sup>. The ground truth is the segmentation created by GOUHFI. The highest DSC (and lowest ASD) values among the three methods for each structure are shown in bold.

DSC	MPM-T1w		
	GOUHFI 2.0-n1	GOUHFI 2.0-n2	<i>SynthSeg</i> <sup>+</sup>
WM	<b>0.97 [0.96, 0.97]</b>	<b>0.97 [0.97, 0.97]</b>	0.90 [0.90, 0.91]
Cortex	<b>0.95 [0.94, 0.95]</b>	<b>0.95 [0.95, 0.95]</b>	0.87 [0.85, 0.88]
Putamen	0.93 [0.93, 0.95]	<b>0.94 [0.94, 0.95]</b>	0.88 [0.87, 0.89]
Thalamus	<b>0.96 [0.95, 0.96]</b>	<b>0.96 [0.95, 0.96]</b>	0.93 [0.92, 0.94]
Pallidum	0.87 [0.84, 0.89]	<b>0.88 [0.85, 0.91]</b>	0.80 [0.79, 0.82]
Cerebellum WM	<b>0.92 [0.90, 0.92]</b>	<b>0.92 [0.91, 0.93]</b>	0.82 [0.81, 0.84]
Cerebellum Cortex	0.95 [0.94, 0.95]	<b>0.96 [0.96, 0.96]</b>	0.92 [0.91, 0.92]
<b>Average (27 labels)</b>	0.93 [0.91, 0.95]	<b>0.94 [0.90, 0.96]</b>	0.87 [0.82, 0.90]

ASD [mm]	MPM-T1w		
	GOUHFI 2.0-n1	GOUHFI 2.0-n2	<i>SynthSeg</i> <sup>+</sup>
WM	<b>0.17 [0.16, 0.18]</b>	<b>0.17 [0.16, 0.19]</b>	0.42 [0.41, 0.47]
Cortex	<b>0.18 [0.17, 0.19]</b>	<b>0.18 [0.17, 0.20]</b>	0.40 [0.39, 0.41]
Putamen	0.34 [0.27, 0.38]	<b>0.31 [0.28, 0.34]</b>	0.68 [0.62, 0.72]
Thalamus	<b>0.30 [0.29, 0.34]</b>	0.32 [0.29, 0.35]	0.46 [0.43, 0.51]
Pallidum	0.56 [0.48, 0.67]	<b>0.50 [0.39, 0.62]</b>	0.81 [0.63, 0.91]
Cerebellum WM	<b>0.40 [0.33, 0.45]</b>	0.43 [0.35, 0.48]	1.03 [0.93, 1.31]
Cerebellum Cortex	0.37 [0.36, 0.39]	<b>0.34 [0.31, 0.37]</b>	0.62 [0.58, 0.70]
<b>Average (27 labels)</b>	0.32 [0.21, 0.41]	<b>0.31 [0.21, 0.41]</b>	0.58 [0.44, 0.74]

6.2 Comparison of the volumetry results between the original GOUHFI, GOUHFI 2.0-n2 and GOUHFI 2.0-n2 without SPM1212

## 6.2 Comparison of the volumetry results between the original GOUHFI, GOUHFI 2.0-n2 and GOUHFI 2.0-n2 without SPM1212

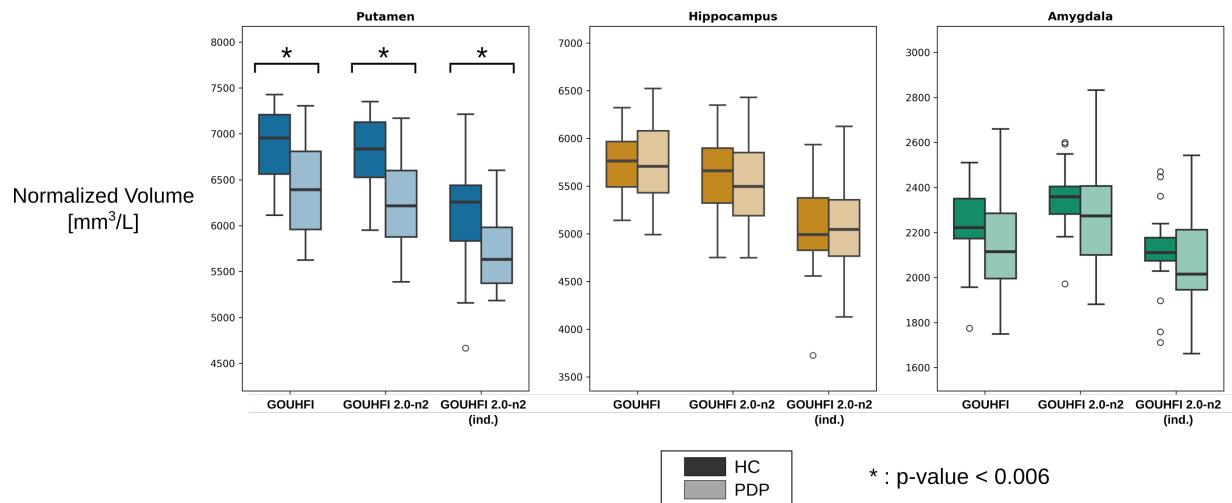

Figure 9: Box plots showing the normalized volumes measured by the original GOUHFI (left), GOUHFI 2.0-n2 with SPM12 (middle) and GOUHFI 2.0-n2 with independent TIV estimations (right) for healthy controls (HC) and Parkinson's disease patients (PDP) for the putamen, hippocampus and amygdala.