

Automated Interpretable 2D Video Extraction from 3D Echocardiography

Milos Vukadinovic^{1,2,3} Hirotaka Ieki^{2,4} Yuki Sahashi^{2,3} David Ouyang^{2,3*} Bryan He^{2,3,4*}

¹University of California, Los Angeles ²Kaiser Permanente Division of Research

³Cedars-Sinai Medical Center ⁴Stanford University

milosvuk@ucla.edu, bryanhe@cs.stanford.edu

Abstract

Although the heart has complex three-dimensional (3D) anatomy, conventional medical imaging with cardiac ultrasound relies on a series of 2D videos showing individual cardiac structures. 3D echocardiography is a developing modality that now offers adequate image quality for clinical use, with potential to streamline acquisition and improve assessment of off-axis features. We propose an automated method to select standard 2D views from 3D cardiac ultrasound volumes, allowing physicians to interpret the data in their usual format while benefiting from the speed and usability of 3D scanning. Applying a deep learning view classifier and downstream heuristics based on anatomical landmarks together with heuristics provided by cardiologists, we reconstruct standard echocardiography views. This approach was validated by three cardiologists in blinded evaluation (96% accuracy in 1,600 videos from 2 hospitals). The downstream 2D videos were also validated in their ability to detect cardiac abnormalities using AI echocardiography models (EchoPrime and PanEcho) as well as ability to generate clinical-grade measurements of cardiac anatomy (EchoNet-Measurement). We demonstrated that the extracted 2D videos preserve spatial calibration and diagnostic features, allowing clinicians to obtain accurate real-world interpretations from 3D volumes. We release the code and a dataset of 29 3D echocardiography videos <https://github.com/echonet/3d-echo>.

1. Introduction

The heart is a complex parallel pump system of two independent circulations providing deoxygenated blood to the lungs and oxygenated blood to the body. Complex anatomic structure, particularly of the right ventricle, requires holistic evaluation from multiple views. Echocardiography, or cardiac ultrasound, is the most widespread cardiac imaging modality because it provides high-temporal resolution,

no-radiation, and portable assessment of cardiac form and function [22].

Early echocardiography technology was adapted from sonar and industrial flaw-detection devices, and was able to capture only 1D images (M-mode), recording the motion of cardiac structures along a single ultrasound line over time [10]. Rapid progress in ultrasound transducer technology has enabled high-resolution 2D imaging, which has become the standard of care in clinical echocardiography [12]. Today, a typical full transthoracic echocardiography study requires a sonographer to move the probe across the patient’s chest to acquire 50-100 2D videos that focus on different heart chambers and valves from different angles, a process that can take up to an hour [27].

Three-dimensional echocardiography became available in the early 2000s with further improvements in ultrasound transducer technology and image processing [11]. 3D volumetric datasets better capture the heart’s complex anatomy, and carry the potential to improve the speed of imaging studies, as the entire heart can be acquired as a 3D volume from a single apical chest position [36]. However, unlike the transition from 1D to 2D, the shift from 2D to 3D has been more challenging, and widespread clinical adoption of 3D echocardiography has remained limited. A major barrier is the laborious reconstruction of 3D volumes into standard, clinically recognizable 2D videos for cardiologist interpretation. Currently, 2D planes are selected manually [13], which is time-consuming, prone to error, and requires additional clinician training. Addressing this bottleneck would significantly increase the clinical value of 3D echocardiography, and could promote its broader adoption.

In this paper, we present a method for automated interpretable 2D view extraction from 3D echocardiography scans with comparable diagnostic quality to conventionally acquired imaging (Fig. 1). We describe an end-to-end approach of decoding 3D volume data, a package for slicing a 3D volume and rendering 2D images along slicing planes, and an automated method using deep learning for selecting 2D planes corresponding to standard echocardiographic views. The pipeline demonstrates high-quality 2D videos

*Equal contribution.

upon manual inspection by cardiologists, accurate measurement of anatomic structures, and strong performance in disease detection using previously established AI models.

2. Related Work

2.1. AI in Echocardiography

Artificial Intelligence (AI) has been used to automate various parts of echocardiography workflow [23]. Previous efforts address challenges such as probe guidance [16, 24, 39], image analysis [25, 30], disease prediction [8, 33] and structure segmentation [6, 39]. Several efforts have been made to build foundation models for echocardiography [2, 4, 17], such as EchoPrime [34], and multi-task systems such as PanEcho [14]. This great progress of AI in echocardiography is fueled by large 2D echocardiography datasets including publicly available datasets such as EchoNet-Dynamic [25], CAMUS [19], and MIMIC-IV-ECHO [18].

On the other hand, there are fewer applications of AI in 3D echocardiography because of 3D video dataset scarcity. To date, no publicly available 3D video echocardiography datasets exist. The most notable effort is MITEA[40], which provides 3D echocardiographic volumes as static images captured at systole and diastole. Nonetheless, a few research groups have assembled internal 3D video echocardiography datasets and applied machine learning to them. Duffy et al. [9] utilized 3D volumes to generate 2D data and test the robustness of AI model’s LVEF estimation. Pasdeloup et al. also use 3D volumes to generate 2D data but for the purposes of training a probe guidance model [26]. Shen et al. [31] developed implicit neural representation network to reconstruct a 3D cardiac volume from sequential multi-view 2DE images.

2.2. Slice Selection from Medical Imaging Volumes

Human eyes cannot directly perceive 3D volumetric data, which is why selecting optimal 2D slices for visualization from a 3D volume is a well-known problem in computer vision [20, 32, 37, 38]. In practice, slice selection is the most widely used in medical imaging to visualize internal structures. In CT and MRI workflows, radiologists acquire volumetric scans and then use specialized software to manually select planes of interest for viewing. However, the process of manually selecting slices is laborious, and there have been efforts to automate the slice selection process. For example, Alansary et al. [1] proposed using reinforcement learning agents to mimic experienced operators for slice selection from brain and cardiac MRI. Blansit et al. [3] and Wei et al. [35] developed MRI slice navigation approaches based on landmarks derived by deep learning. Similar concepts have been applied to abdominal ultrasound, where automatic view selection is typically approached in two ways:

(i) reinforcement learning agents [15], and (ii) landmark detection models to navigate to correct views [21, 29].

The attempts for automated extraction of standard views from cardiac ultrasound, echocardiography, are very limited. Early work primarily focused on apical views using traditional machine learning methods. In 2014, Chykeyuk et al. [5] applied a random forest regressor to volume’s voxels, using a voting scheme to predict parameters of apical planes. In the same year, Domingos et al. [7] combined landmark detection based on deformable models with a view classifier based on Haar features to select candidate slices and identify the best views.

The limited research activity in this direction comes from the fact that the manual probe manipulation was both faster and yielded higher-quality images than slice selection from 3D volumes. However, advancements in transducer technology have improved the quality of 3D acquisitions. In 2022, Henry et al. [13] showed that 2D images reconstructed from 3D echocardiography can achieve quality comparable to conventional 2D echocardiography. This finding, coupled with the rise of AI models for echocardiography, makes automated standard view selection from 3D cardiac ultrasound increasingly feasible.

3. Methods

3.1. Decoding 3D Echocardiograms

A 3D echocardiography video consists of data sampled over a spherical pyramid-shaped volume (Fig. 1).

3.1.1. Coordinate System

A 3D echo video is given as a grid of points (ρ, ϕ, θ, t) in a spherical coordinate system with non-standard angle definitions. Namely, ρ is the distance of the point from the origin, ϕ is the azimuthal angle in the x-z plane measured from the x axis, θ is an elevation angle from the x-z plane, and t is the frame number. Throughout this text we continue calling it the spherical coordinate system. Formulas for conversion to cartesian coordinates are:

$$\begin{aligned} x &= \rho \cos(\phi) \cos(\theta) \\ y &= \rho \sin(\theta) \\ z &= \rho \sin(\phi) \cos(\theta) \end{aligned} \tag{1}$$

3.1.2. Decoding Volumes from Patient Records

First, we obtain the shape of the 3D volume (ρ, ϕ, θ) from the DICOM metadata. The actual voxel intensity values are then stored in the metadata as a raw byte stream, as illustrated in Fig. 5 (Supplementary). Then, to interpret the volume in physical space, we extract the ranges over which ρ , ϕ , and θ are defined, namely: $(\phi_{\min}, \phi_{\max})$, $(\rho_{\min}, \rho_{\max})$, $(\theta_{\min}, \theta_{\max})$.

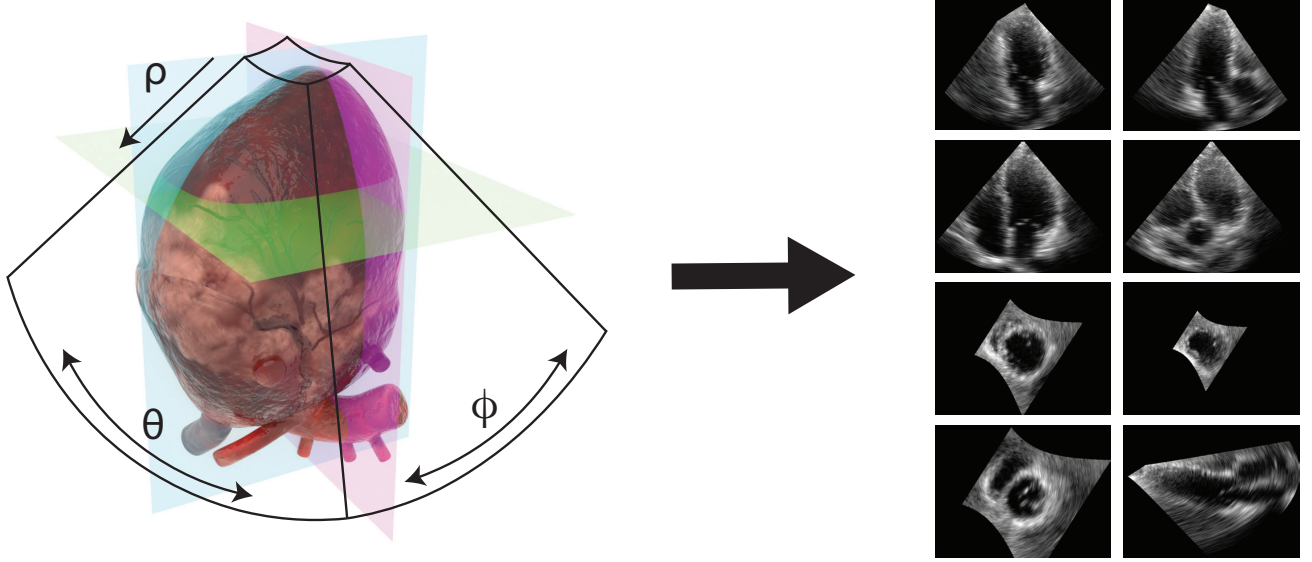

Figure 1. **Task Overview: Decomposing 3D cardiac ultrasound volumes into standard 2D images.** Left: 3D scan is acquired as a spherical pyramid. Right: Eight standard views can be extracted from the 3D scan.

3.1.3. Point Cloud Representation

After decoding, we have a grid of voxel intensities $V \in \mathbb{R}^{I \times J \times K \times T}$ and we have bounds on which the volume is defined.

$$B = \begin{bmatrix} \rho_{min} & \rho_{max} \\ \phi_{min} & \phi_{max} \\ \theta_{min} & \theta_{max} \end{bmatrix} \quad (2)$$

To get the Cartesian coordinates of each grid entry (i, j, k, t) , we perform linear sampling within the given bounds for each axis. $C \in \mathbb{R}^{I \times J \times K \times 3}$

$$\begin{aligned} C[i, j, k, 0] &= \rho_{min} + i \frac{(\rho_{max} - \rho_{min})}{I - 1} \\ C[i, j, k, 1] &= \phi_{min} + j \frac{(\phi_{max} - \phi_{min})}{J - 1} \\ C[i, j, k, 2] &= \theta_{min} + k \frac{(\theta_{max} - \theta_{min})}{K - 1} \end{aligned} \quad (3)$$

This way we achieve a point-cloud representation, because for a given index $idx \in I \times J \times K$ at time $t \in T$ we can obtain its coordinates from $C[idx]$ and its voxel intensity from $V[idx, t]$.

3.1.4. Reproducibility and Dataset Release

All 3D echocardiograms in our dataset were acquired with a Philips EPIQ CVx system. Because the 3D data is stored in private DICOM fields, we describe a decoding process, and publish the code on github. To support reproducibility, we also release the dataset of 29 3D echocardiography videos acquired from four consenting volunteers from our research team. We hope that these efforts will promote transparency

and accelerate the development of machine learning methods for 3D echocardiography.

3.2. Obtaining a 2D slice from a volume

3.2.1. Parametrizing 2D slices

To obtain a 2D slice from a 3D video, we begin by defining the plane that determines where pixel values are sampled. The same plane is applied across all time frames, making the temporal dimension independent of the slicing operation. We define three parametrizations of the plane and switch between them depending on convenience.

Parametrization 1 (Point-Normal Form) is used to derive planes that pass through segmentation landmarks. Parametrization 2 (Angle-Distance Form) is used for plane search, because it has the fewest degrees of freedom and corresponds to adjustments of the probe in standard 2D echocardiography. Parametrization 3 (Parametric Form) is used to sample the 2D image corresponding to a plane, as it allows straightforward generation of uniformly distributed points on the plane.

Parametrization 1: Point-Normal Form

$$\mathcal{P}_1 : P = (p_x, p_y, p_z) \in \mathbb{R}^3, \quad n = (n_x, n_y, n_z) \in \mathbb{R}^3 \quad (4)$$

The plane is specified by a point P lying on it and a normal vector n . A point $Q \in \mathbb{R}^3$ lies in the plane if

$$n \cdot (Q - P) = 0 \quad (5)$$

Parametrization 2: Angle-Distance Form

$$\mathcal{P}_2 : (d, \phi_n, \theta_n) \quad (6)$$

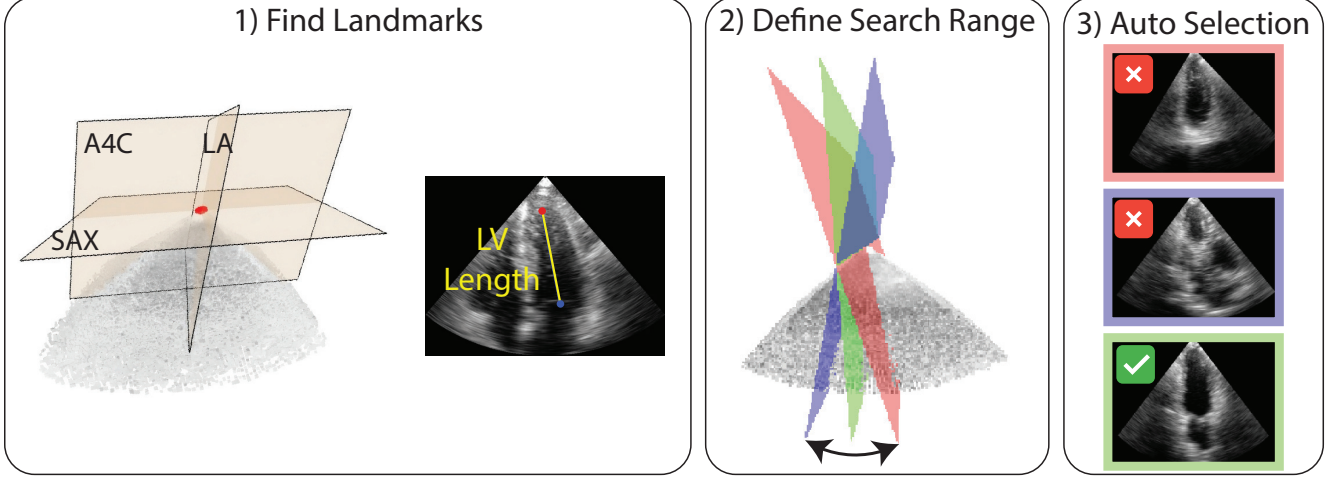

Figure 2. **Overview of the proposed view extraction method:** 1) A segmentation model localizes key landmarks (A4C, LA, SAX, and LV length). 2) A plane search range is defined using cardiologist-provided heuristics and the detected landmarks. 3) A view classifier performs the search and automatically selects the best views.

where ϕ is the azimuthal angle of the normal vector, θ is the elevation angle, and d is the signed distance from the origin to the plane along its normal. To obtain angle-distance form from point-normal form we can use these equations:

$$d = \frac{np}{\|n\|} \quad (7)$$

$$\phi_n = \text{atan2}(n_z, n_x) \quad (8)$$

$$\theta_n = \text{asin}(n_y) \quad (9)$$

after which the angles are converted to degrees.

Parametrization 3: Parametric Form

$$Q(s, t) = P + su + tv, \quad s, t \in \mathbb{R} \quad (10)$$

where u and v are two orthogonal vectors lying in the plane, defined as:

$$u = \begin{cases} n \times [1, 0, 0] & \text{if } n \neq [1, 0, 0] \\ n \times [0, 1, 0], & \text{otherwise} \end{cases} \quad (11)$$

$$v = n \times u$$

3.2.2. Defining the Sampling Grid

The sampling grid is defined by the intersection of the cutting plane with the 3D volume. Using the plane's parametric form (parametrization 3), we determine the bounded region by projecting the volume's point cloud onto the plane's basis vectors u and v and computing the minimum and maximum values of s and t .

$$s_{\min} = \min((\hat{C} - P)u) \quad s_{\max} = \max((\hat{C} - P)u) \quad (12)$$

$$t_{\min} = \min((\hat{C} - P)v) \quad t_{\max} = \max((\hat{C} - P)v) \quad (13)$$

Here, C denotes the coordinate matrix in spherical space (ρ, ϕ, θ) , and $\hat{C}$ denotes the corresponding Cartesian coordinates obtained by applying the spherical-to-Cartesian transformation.

We then uniformly sample values from $[s_{\min}, s_{\max}]$ and values from $[t_{\min}, t_{\max}]$ to construct the sampling grid.

$$\hat{G}(i, j) = P + s_i u + t_j v \quad (14)$$

Each entry $\hat{G}(i, j)$ corresponds to the pixel location (i, j) in the 2D slice and stores the Cartesian coordinates (x, y, z) of the corresponding 3D point in the volume from which the intensity value will be sampled.

3.2.3. Interpolating pixel intensities

We have defined a sampling grid, but because we are working with a point cloud, we need to interpolate pixel intensities. We perform the interpolation in the spherical coordinate system. First, we convert a sampling matrix $\hat{G}$ into the spherical coordinate system and obtain G . Then we perform trilinear interpolation to sample points specified by G from a 3D rectilinear grid defined by the matrix of bounds B and matrix of values V . The output is a $(h_{\text{pix}} \times w_{\text{pix}})$ array representing the 2D slice image.

Finally, once a slice is rendered as an image, we must ensure the correct viewpoint and spatial resolution (centimeters per pixel). This introduces extra hyperparameters: centimeters per pixel, horizontal flip, vertical flip, and in-plane rotation. These are view-specific constants rather than learned parameters, so we defer their detailed description to the Supplementary Material and provide their values in the released code.

Parameter	d	ϕ	θ
A2C	d_{LA}	ϕ_{LA}	$(\theta_{LA}, \theta_{LA} + 30)$
A3C	d_{LA}	ϕ_{LA}	$(\theta_{A2C} - 60, \theta_{A2C} - 15)$
A4C	d_{A4C}	ϕ_{A4C}	θ_{A4C}
A5C	d_{A4C}	ϕ_{A4C}	$(\theta_{A4C} + 10, \theta_{A4C} + 35)$
SAX apex	$(d_{SAX} + 0.10 \cdot l_{LV}, d_{SAX} + 0.20 \cdot l_{LV})$	ϕ_{SAX}	θ_{SAX}
SAX PAP	$(d_{SAX} + 0.40 \cdot l_{LV}, d_{SAX} + 0.50 \cdot l_{LV})$	ϕ_{SAX}	θ_{SAX}
SAX MV	$(d_{SAX} + 0.75 \cdot l_{LV}, d_{SAX} + 0.80 \cdot l_{LV})$	ϕ_{SAX}	θ_{SAX}
PLAX	d_{LA}	ϕ_{A3C}	θ_{A3C}

Table 1. Plane search ranges for all standard echocardiography views.

3.3. Finding Standard Views

Now that we are able to cut the 3D volume across arbitrary planes and render the slices as images, we want to find what planes correspond to standard echocardiographic views. Eight standard echocardiographic views are: Apical 2 Chamber (A2C), Apical 3 Chamber (A3C), Apical 4 Chamber (A4C), Apical 5 Chamber (A5C), Parasternal Long AXis (PLAX), parasternal Short AXis level of apex (SAX apex), parasternal Short AXis level of PAPillary muscles (SAX PAP) and parasternal Short AXis level of Mitral Valve (SAX MV). The overview of the proposed standard view extraction method is illustrated in Fig. 2.

3.3.1. Landmark Localization

We start from a 3D volume represented as a point cloud and first localize anatomical landmarks. We aim to identify four landmarks:

- $\mathcal{P}_{A4C} : (d_{A4C}, \phi_{A4C}, \theta_{A4C})$ A4C plane at the apex point in angle-distance form (parametrization 2)
- l_{LV} : left ventricle length
- $\mathcal{P}_{SAX} : (d_{SAX}, \phi_{SAX}, \theta_{SAX})$ short axis plane at the apex point
- $\mathcal{P}_{LA} : (d_{LA}, \phi_{LA}, \theta_{LA})$ long axis plane at the apex point

Since the 3D scan is acquired from the apical position, A4C plane at the apex point is easy to specify. It corresponds to looking straight down the probe axis, with angle-distance form $(d_{A4C}, \phi_{A4C}, \theta_{A4C}) = (0, 0, 90)$. Next, we render the image in the A4C plane and use EchoNet-Dynamic segmentation model [25] to find apex-to-base line to obtain l_{LV} . This segmentation also provides the apex co-ordinates P_{apex} and the apex-to-base vector v_{apex} . With these, we define the short-axis plane $\mathcal{P}_{SAX}$ in point-normal form $(P = P_{apex}, n = v_{apex})$, and subsequently convert it to angle-distance form. Finally, $\mathcal{P}_{LA}$ can be defined in point-normal form using the apex point and a vector orthogonal to the normal vectors of $\mathcal{P}_{SAX}$ and $\mathcal{P}_{A4C}$. As before, we convert from point-normal to angle-distance form to facilitate defining search ranges with minimal degrees of freedom.

3.3.2. Defining Search Ranges

In routine transthoracic echocardiography (TTE), sonographers follow general guidelines for transitioning between views. These are not strict rules, as cardiac anatomy varies between individuals, but rather suggested search ranges. Sonographers move the probe within these search ranges and pick the best view by visually confirming that the target view’s characteristic anatomical structures are visible. Assuming we can localize the A4C, SAX, and LA planes as well as LV length (corresponding to our landmarks), the transition rules sonographers follow can be summarized as

- A2C: Rotate the transducer 0–30° clockwise from the long-axis plane.
- A3C: From A2C, rotate the transducer 15–60° counter-clockwise.
- A5C: From A4C, tilt the probe anteriorly by 10–35°.
- SAX Apex: Defined within the SAX plane at 10–20% of LV length.
- SAX Papillary: Defined within the SAX plane at 40–50% of LV length.
- SAX Mitral Valve: Defined within the SAX plane at 75–80% of LV length.
- PLAX: Same as A3C, but with the viewpoint rotated by approximately 70° (in-plane rotation).

Motivated by this practice, we define analogous search ranges for each view based on our landmarks, as summarized in Tab. 1.

3.3.3. Auto Selection

We used the echocardiography view classifier (from [34]) to identify the best candidate plane within each search range. Each plane is parameterized by (d, ϕ, θ) , where the corresponding search ranges are defined as intervals, e.g., $(d_{\min}, d_{\max}), (\phi_{\min}, \phi_{\max}), (\theta_{\min}, \theta_{\max})$. Within each range, we exhaustively sampled candidate planes by incrementing each parameter in steps of 1 unit. Candidate slices were rendered as images using a frame at end-diastole. The view classifier then assigned probabilities for the target view, and the slice with the highest probability was selected as the final choice.

4. Experiments

4.1. Experimental Setup

Our experiments aim to evaluate whether views automatically extracted from 3D volumes are comparable to standard echocardiographic views acquired by moving the ultrasound probe across the patient’s chest, both in appearance and informational content. For all experiments we utilize 3D Echocardiography volumes from two different medical institutions. The first dataset is from Cedars-Sinai Medical Center (CSMC) containing 1606 3D volumes, and the second dataset is from Stanford Healthcare (SHC) containing 120 3D volumes, where each volume comes from a different echocardiography study. The proposed method is applied to extract 8 standard echocardiography views from each volume. We evaluate the quality of the extracted views using three experiments: manual assessment by cardiologists, AI-enabled disease detection and tracing of structural measurements.

4.2. Cardiologists Assessment

Three expert cardiologists collectively reviewed 1600 extracted videos from 200 3D volumes (8 videos per volume, 100 volumes from CSMC and 100 volumes from SHC). Cardiologists first assessed the quality of each video, noting cases with unrecognizable views, significant noise, or marked artifacts. Then after the quality check, cardiologists assigned the best matching view, blinded to the labels assigned by our method.

Agreement between cardiologist-assigned views and our method’s outputs is reported as per-view accuracies (Tab. 2) and a confusion matrix (Fig. 3). Overall, 96.5% of the videos in CSMC and 95.5% in SHC were labeled as good quality. On CSMC dataset cardiologist assessed 84.8% of the views as both good quality and correct view and on SHC 83.6%. The highest per-view accuracy was for A4C (99.0%). This is expected because all volumes in our dataset are acquired from the apical position, making it easier to find A4C cutting plane. The lowest per-view accuracy was for SAX PAP (44.0%). However, as shown in the confusion matrix, cardiologists consistently recognized SAX PAP as a short-axis (SAX) view, with disagreement arising only in distinguishing the specific level (apical, papillary, or mitral valve). In particular, 98% of SAX PAP views were labeled as high-quality short-axis views.

4.3. AI-enabled echocardiography interpretation

In the next experiment, we evaluated whether the extracted views could be used for accurate interpretation of echocardiography exams. We employed EchoPrime [34] and PanEcho [14], previously developed models for various echocardiography tasks, and inferred them on videos extracted from 3D volumes using our method. We averaged predic-

Table 2. **Per-view accuracies:** The proportion of videos in which cardiologists confirmed the extracted view was correct.

View	Accuracy (%)
A2C	94.0
A3C	90.5
A4C	99.0
A5C	81.0
PLAX	86.0
SAX apex	95.5
SAX PAP	44.0
SAX MV	83.5

Extracted views evaluated by cardiologists

View extracted by our method \ View assigned by cardiologist	A2C	A3C	A4C	A5C	PLAX	SAX apex	SAX PAP	SAX MV	Poor Quality
A2C	188	6	2	0	0	0	0	0	4
A3C	15	181	0	0	0	0	0	0	4
A4C	0	0	198	2	0	0	0	0	0
A5C	0	0	12	162	0	0	0	0	26
PLAX	3	0	13	0	172	0	0	0	12
SAX apex	0	0	0	0	0	191	3	0	6
SAX PAP	0	0	0	0	0	67	88	41	4
SAX MV	0	0	0	0	3	18	3	167	9

Figure 3. **Results from Cardiologists Assessment.** Cardiologists were asked to assess quality and view-correctness of 1600 extracted videos (8 views $\times$ 100 videos per view $\times$ 2 institutions).

tions across all views in the study to get study-level predictions and compared it with the ground-truth labels from clinical databases on 10 key echocardiographic tasks.

For regression tasks we report the coefficient of determination (R^2) and mean absolute error (MAE), while for binary tasks we report area under the receiver operating characteristic curve (AUC). For all binary tasks, the ground truth label is positive if the severity of condition is moderate or greater. Results presented are based on 1606 studies from CSMC. 120 studies from SHC were not included due to insufficient ground-truth labels in the clinical databases for reliable statistical evaluation.

We compared our approach against the unguided slice selection method, Random Cuts. This baseline evaluates performance without guided slice selection by choosing

EchoPrime			
Metric	3D		2D
	Random Cuts	Our Method	Benchmark
Ejection Fraction R2	0.42 (0.36–0.48)	0.74 (0.71–0.77)	0.83 (0.81–0.85)
Ejection Fraction MAE	7.56 (7.19–7.94)	5.34 (5.10–5.57)	4.28 (4.09–4.47)
RV Systolic Dysfunction AUC	0.81 (0.75–0.85)	0.88 (0.84–0.92)	0.95 (0.93–0.97)
LV Dilation AUC	0.83 (0.77–0.88)	0.87 (0.82–0.92)	0.93 (0.90–0.95)
LA Dilation AUC	0.76 (0.69–0.82)	0.86 (0.80–0.91)	0.93 (0.89–0.96)
RV Dilation AUC	0.77 (0.69–0.84)	0.79 (0.71–0.86)	0.92 (0.85–0.97)
RA Dilation AUC	0.83 (0.73–0.91)	0.90 (0.83–0.96)	0.98 (0.97–0.99)
Mitral Regurgitation AUC	0.75 (0.70–0.79)	0.85 (0.82–0.88)	0.92 (0.90–0.94)
Mitral Stenosis AUC	0.55 (0.49–0.68)	0.92 (0.78–0.98)	0.97 (0.96–0.99)
Aortic Regurgitation AUC	0.53 (0.45–0.60)	0.77 (0.72–0.83)	0.93 (0.90–0.96)
Aortic Stenosis AUC	0.61 (0.54–0.68)	0.93 (0.88–0.97)	0.98 (0.95–0.99)

PanEcho			
Metric	3D		2D
	Random Cuts	Our Method	Benchmark
Ejection Fraction R2	-0.13 (-0.22–0.04)	0.63 (0.59–0.67)	0.56 (0.51–0.61)
Ejection Fraction MAE	11.52 (11.06–11.98)	6.18 (5.89–6.47)	6.62 (6.30–6.94)
RV Systolic Dysfunction AUC	0.63 (0.52–0.73)	0.85 (0.77–0.92)	0.90 (0.84–0.95)
LV Dilation AUC	0.64 (0.58–0.70)	0.89 (0.85–0.93)	0.90 (0.86–0.93)
LA Dilation AUC	0.53 (0.45–0.61)	0.80 (0.75–0.85)	0.82 (0.78–0.85)
RV Dilation AUC	0.56 (0.46–0.66)	0.81 (0.73–0.87)	0.86 (0.79–0.91)
RA Dilation AUC	0.70 (0.60–0.80)	0.92 (0.85–0.97)	0.94 (0.90–0.97)
Mitral Regurgitation AUC	0.60 (0.55–0.65)	0.84 (0.81–0.87)	0.85 (0.82–0.88)
Mitral Stenosis AUC	0.76 (0.61–0.90)	0.95 (0.92–0.99)	0.92 (0.84–0.99)
Aortic Regurgitation AUC	0.54 (0.47–0.62)	0.66 (0.59–0.73)	0.73 (0.66–0.80)
Aortic Stenosis AUC	0.55 (0.47–0.63)	0.76 (0.70–0.82)	0.92 (0.87–0.95)

Table 3. **Performance of AI echocardiography models on automatically extracted views.** *Random Cuts* column reports metrics on randomly selected slices from 3D volumes without guided slice selection. *Our Method* column shows metrics on videos extracted from 3D volumes using our approach. *Benchmark* column reports metrics on original 2D videos acquired by sonographers and serves as the upper bound.

eight random cutting planes per volume. For reference, we also report Benchmark metrics, which use the original 2D videos acquired directly by sonographers through probe manipulation rather than views extracted from 3D volumes.

The results are shown in Tab. 3. For left ventricular ejection fraction, EchoPrime achieved 5.34 MAE on views extracted using our method versus 7.56 MAE on views extracted using random cuts. On binary metrics, EchoPrime had an average 0.86 AUC with our method, versus 0.72 AUC with random cuts. Because EchoPrime was also trained on dataset from CSMC, raising the possibility of inflated performance if our test set overlapped with EchoPrime’s train set, we additionally evaluate PanEcho, trained on a dataset from Yale New Haven Health System. On estimating the ejection fraction task, PanEcho achieves

6.18 MAE on views extracted using our method versus 11.52 MAE on views extracted using random cuts. On binary metrics, PanEcho had an average 0.83 AUC with our method, versus 0.61 AUC with random cuts.

An important observation is that PanEcho’s performance on 3D extracted views using our method consistently falls within the confidence intervals of its performance on sonographer-acquired 2D videos (Benchmark). This finding supports our hypothesis that 2D views automatically extracted from 3D volumes can be as good as sonographer acquired 2D views for the purposes of echocardiography interpretation. In practice, this would allow for keeping the same accuracy as standard 2D workflow while benefiting the speed of 3D acquisition.

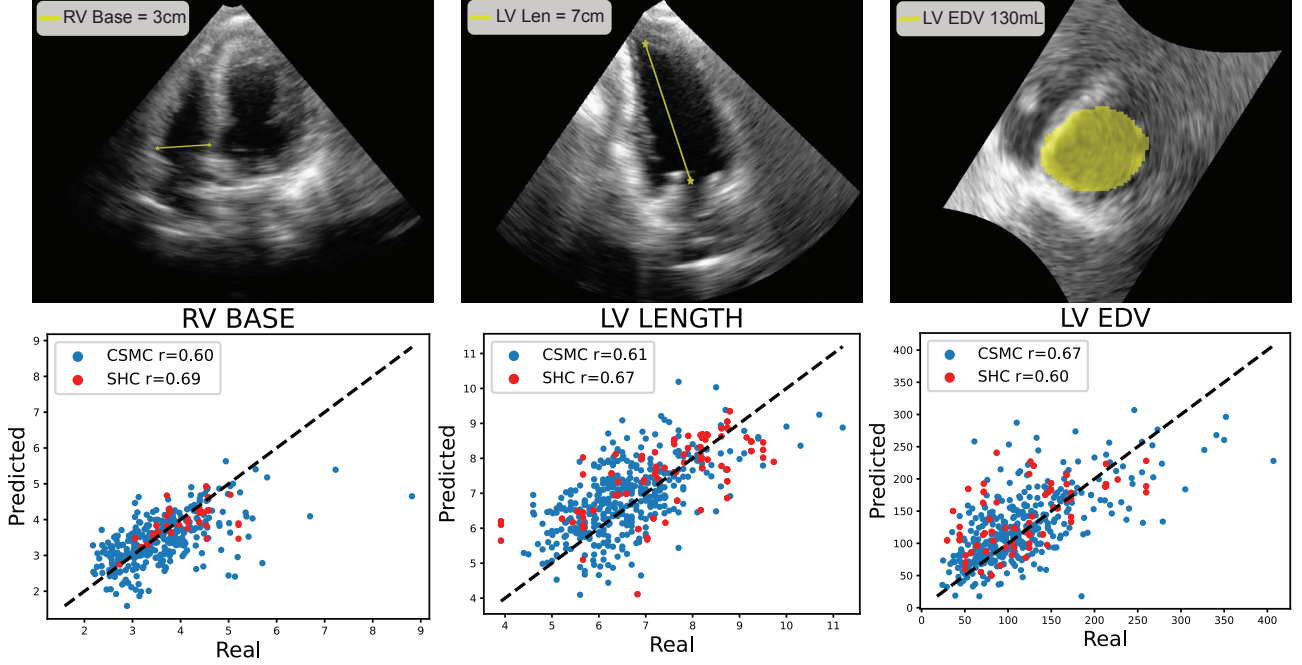

Figure 4. **Measurement Tracing on Extracted Views.** Left: Visualization of the traced measurements. Right: Scatterplots with correlation coefficients against ground truth across two datasets.

4.4. Structural Measurement Tracing

When analyzing echocardiography studies, clinicians often measure lengths and volumes directly from the videos, because obtaining these values in centimeters provides critical information for diagnosis. That is why we designed an experiment to assess how accurately we can trace measurements from the extracted videos, i.e. we test if extracted views preserve the spatial calibration.

We focused on three measurements: RV-Base (right ventricle base length), LV-Length (left ventricular apex-to-base length) and EDV (left ventricular end-diastolic volume) (Fig. 4 Left). We utilized three different previously published AI models for measurement calculation from echocardiography videos. EchoNet-Measurements [30] was used to calculate RV-Base and EchoNet-Dynamic [25] was used to calculate LV-Length. EchoNet-Pediatric [28] was used to get left ventricular areas from short axis views which can then, together with left ventricle length provided by EchoNet-Dynamic, be used to estimate EDV using the formula $(\sum_{i=1}^N \frac{LVLength}{N} Area[i])$. Measurements predicted by these models are then compared to the ground truth values from the clinical databases. Pearson correlation coefficient r is reported.

Scatterplots and correlation coefficients for all three measurements across two datasets are shown in Fig. 4. The correlation between ground-truth measurements (real) and

AI predicted measurements (predicted) was $r = 0.60$ on 330 RV Base samples from CSMC and $r = 0.69$ on 67 RV Base samples from SHC. For LV Length, the correlation was $r = 0.61$ on 409 CSMC samples and $r = 0.67$ on 196 SHC samples. For LV EDV, $r = 0.67$ on 367 CSMC samples, and for LV EDV on SHC, $r = 0.60$ on 69 samples. Although some variance in predictions is expected due to our reliance on automated AI-based tracing rather than manual human tracing, these results are strong and demonstrate that the extracted views preserve spatial calibration.

5. Conclusion

In this paper, we propose an approach for automated extraction of interpretable 2D videos from 3D echocardiography scans. We introduced a mathematical framework for slicing arbitrary planes within the volume and rendering them as images, together with an algorithm for selecting standard echocardiographic views guided by the view classifier and anatomical landmarks. Extensive experiments confirmed the quality of the extracted views: cardiologists rated them as high-quality and clinically informative, and using AI models for echocardiography we demonstrated that they can effectively be used for cardiac disease detection. Our method aims to streamline the traditionally lengthy and skill-dependent process of maneuvering an ultrasound probe to acquire standard echocardiographic views. Instead,

a single 3D scan acquired from the apical position can be computationally converted to standard 2D views. This allows physicians to interpret the data in their usual format while leveraging the speed and ease of 3D scan acquisition.

References

- [1] Amir Alansary, Loic Le Folgoc, Ghislain Vaillant, Ozan Oktay, Yuanwei Li, Wenjia Bai, Jonathan Passerat-Palmbach, Ricardo Guerrero, Konstantinos Kamnitsas, Benjamin Hou, Steven McDonagh, Ben Glocker, Bernhard Kainz, and Daniel Rueckert. Automatic view planning with multi-scale deep reinforcement learning agents. In *Medical Image Computing and Computer Assisted Intervention – MICCAI 2018*, pages 277–285. Springer International Publishing. Series Title: Lecture Notes in Computer Science. 2
- [2] Abdoul Aziz Amadou, Yue Zhang, Sebastien Piat, Paul Klein, Ingo Schmuecking, Tiziano Passerini, and Puneet Sharma. EchoApex: A general-purpose vision foundation model for echocardiography. 2
- [3] Kevin Blansit, Tara Retson, Evan Masutani, Naeim Bahrami, and Albert Hsiao. Deep learning–based prescription of cardiac MRI planes. *Radiology: Artificial Intelligence*, 1(6): e180069. Publisher: Radiological Society of North America. 2
- [4] Matthew Christensen, Milos Vukadinovic, Neal Yuan, and David Ouyang. Vision–language foundation model for echocardiogram interpretation. 30(5):1481–1488. Publisher: Nature Publishing Group. 2
- [5] Kiryl Chykyuk, Mohammad Yaqub, and J. Alison Noble. Class-specific regression random forest for accurate extraction of standard planes from 3d echocardiography. In *Medical Computer Vision. Large Data in Medical Imaging*, pages 53–62. Springer International Publishing. 2
- [6] Xiaolong Deng, Huisi Wu, Runhao Zeng, and Jing Qin. Memsam: Taming segment anything model for echocardiography video segmentation. In *Proceedings of the IEEE/CVF Conference on Computer Vision and Pattern Recognition (CVPR)*, pages 9622–9631, 2024. 2
- [7] João S. Domingos, Eduardo Lima, Paul Leeson, and J. Alison Noble. Local phase-based fast ray features for automatic left ventricle apical view detection in 3d echocardiography. In *Medical Computer Vision. Large Data in Medical Imaging*, pages 119–129. Springer International Publishing. 2
- [8] Grant Duffy, Paul P. Cheng, Neal Yuan, Bryan He, Alan C. Kwan, Matthew J. Shun-Shin, Kevin M. Alexander, Joseph Ebinger, Matthew P. Lungren, Florian Rader, David H. Liang, Ingela Schnittger, Euan A. Ashley, James Y. Zou, Jignesh Patel, Ronald Witteles, Susan Cheng, and David Ouyang. High-throughput precision phenotyping of left ventricular hypertrophy with cardiovascular deep learning. 7(4): 386–395, . 2
- [9] Grant Duffy, Kai Christensen, and David Ouyang. Leveraging 3d echocardiograms to evaluate AI model performance in predicting cardiac function on out-of-distribution data. In *Biocomputing 2024*, pages 39–52. WORLD SCIENTIFIC, . 2
- [10] Inge Edler and Kjell Lindström. The history of echocardiography. *Ultrasound in Medicine & Biology*, 30(12):1565–1644. 1
- [11] Harvey Feigenbaum. Evolution of echocardiography. *Circulation*, 93(7):1321–1327. 1
- [12] Alan G Fraser, Mark J Monaghan, Antonius F W van der Steen, and George R Sutherland. A concise history of echocardiography: timeline, pioneers, and landmark publications. *European Heart Journal Cardiovascular Imaging*, 23(9):1130–1143. 1
- [13] Michael P. Henry, Juan I. Cotella, Jeremy A. Slivnick, Megan Yamat, Kyle Hipke, Roydell Johnson, Victor Mor-Avi, and Roberto M. Lang. Three-dimensional echocardiographic deconstruction: Feasibility of clinical evaluation from two-dimensional views derived from a three-dimensional data set. 35(10):1009–1017.e2. Publisher: Elsevier. 1, 2
- [14] Gregory Holste, Evangelos K. Oikonomou, Márton Tokodi, Attila Kovács, Zhangyang Wang, and Rohan Khera. Complete AI-enabled echocardiography interpretation with multitask deep learning. 334(4):306–318. 2, 6
- [15] Baichuan Jiang, Keshuai Xu, Russell H. Taylor, Ernest Graham, Mathias Unberath, and Emad M. Boctor. Standard plane extraction from 3d ultrasound with 6-dof deep reinforcement learning agent. In *2020 IEEE International Ultrasonics Symposium (IUS)*, pages 1–4, 2020. 2
- [16] Haojun Jiang, Zhenguo Sun, Ning Jia, Meng Li, Yu Sun, Shiqi Luo, Shiji Song, and Gao Huang. Cardiac Copilot: Automatic Probe Guidance for Echocardiography with World Model . In *proceedings of Medical Image Computing and Computer Assisted Intervention – MICCAI 2024*. Springer Nature Switzerland, 2024. 2
- [17] Jing Jiao, Jin Zhou, Xiaokang Li, Menghua Xia, Yi Huang, Lihong Huang, Na Wang, Xiaofan Zhang, Shichong Zhou, Yuanyuan Wang, and Yi Guo. USFM: A universal ultrasound foundation model generalized to tasks and organs towards label efficient image analysis. *Medical Image Analysis*, 96: 103202. 2
- [18] Alistair Johnson, Lucas Bulgarelli, Tom Pollard, Steven Horng, Leo Anthony Celi, and Roger Mark. MIMIC-IV. 2
- [19] Sarah Leclerc, Erik Smistad, João Pedrosa, Andreas Østvik, Frederic Cervenansky, Florian Espinosa, Torvald Espeland, Erik Andreas Rye Berg, Pierre-Marc Jodoin, Thomas Grenier, Carole Lartizien, Jan D’hooge, Lasse Lovstakken, and Olivier Bernard. Deep learning for segmentation using an open large-scale dataset in 2d echocardiography. *IEEE Transactions on Medical Imaging*, 38(9):2198–2210, 2019. 2
- [20] M. Levoy. Display of surfaces from volume data. *IEEE Computer Graphics and Applications*, 8(3):29–37, 1988. 2
- [21] C. Lorenz, T. Brosch, C. Ciofolo-Veit, T. Klinder, T. Lefevre, A. Cavallaro, I. Salim, A. T. Papageorgiou, C. Raynaud, D. Roundhill, L. Rouet, N. Schadowaldt, and A. Schmidt-Richberg. Automated abdominal plane and circumference estimation in 3d US for fetal screening. page 105740I. ADS Bibcode: 2018SPIE10574E..0IL. 2
- [22] Carol C. Mitchell, Peter S. Rahko, Lori A. Blauwet, Barry Canaday, Joshua A. Finstuen, Michael C. Foster, Kenneth

- Horton, Kofo O. Ogunyankin, Richard A. Palma, and Eric J. Velazquez. Guidelines for Performing a Comprehensive Transthoracic Echocardiographic Examination in Adults: Recommendations from the American Society of Echocardiography. *Journal of the American Society of Echocardiography*, 32(1):1–64, 2019. 1
- [23] Peder L. Myhre, Bjørnar Grenne, Federico M. Asch, Victoria Delgado, Rohan Khera, Stéphane Lafitte, Roberto M. Lang, Patricia A. Pellikka, Partho P. Sengupta, Sreekanth Vemulapalli, and Carolyn S. P. Lam. Artificial intelligence-enhanced echocardiography in cardiovascular disease management. *Nature Reviews Cardiology*, pages 1–19. Publisher: Nature Publishing Group. 2
- [24] Akhil Narang, Richard Bae, Ha Hong, Yngvil Thomas, Samuel Surette, Charles Cadieu, Ali Chaudhry, Randolph P. Martin, Patrick M. McCarthy, David S. Rubenson, Steven Goldstein, Stephen H. Little, Roberto M. Lang, Neil J. Weissman, and James D. Thomas. Utility of a deep-learning algorithm to guide novices to acquire echocardiograms for limited diagnostic use. *JAMA Cardiology*, 6(6):624–632. 2
- [25] David Ouyang, Bryan He, Amirata Ghorbani, Neal Yuan, Joseph Ebinger, Curtis P. Langlotz, Paul A. Heidenreich, Robert A. Harrington, David H. Liang, Euan A. Ashley, and James Y. Zou. Video-based AI for beat-to-beat assessment of cardiac function. *Nature*, 580(7802):252–256. 2, 5, 8
- [26] David Padeloup, Sindre H. Olaisen, Andreas Østvik, Sigbjørn Sabo, Håkon N. Pettersen, Espen Holte, Bjørnar Grenne, Stian B. Stølen, Erik Smistad, Svein Arne Aase, Håvard Dalen, and Lasse Løvestakken. Real-time echocardiography guidance for optimized apical standard views. 49(1):333–346. Publisher: Elsevier. 2
- [27] M. H. Picard, Patricia A. Pellikka, Priscilla J. Peters, Raymond F. Stainback, G. Monet Strachan, and William A. Zoghbi. American Society of Echocardiography Recommendations for Quality Echocardiography Laboratory Operations. *Journal of the American Society of Echocardiography*, 24(1):1–10, 2011. 1
- [28] Charitha D. Reddy, Leo Lopez, David Ouyang, James Y. Zou, and Bryan He. Video-based deep learning for automated assessment of left ventricular ejection fraction in pediatric patients. *Journal of the American Society of Echocardiography*, 36(5):482–489. 8
- [29] Hosuk Ryou, Mohammad Yaqub, Angelo Cavallaro, Fenella Roseman, Aris Papageorgiou, and J. Alison Noble. Automated 3d ultrasound biometry planes extraction for first trimester fetal assessment. In *Machine Learning in Medical Imaging*, pages 196–204. Springer International Publishing. 2
- [30] Yuki Sahashi, Hirotaka Ieki, Victoria Yuan, Matthew Christensen, Milos Vukadinovic, Christina Binder-Rodriguez, Justin Rhee, James Y. Zou, Bryan He, Paul Cheng, and David Ouyang. Artificial intelligence automation of echocardiographic measurements. 2, 8
- [31] Chengkang Shen, Hao Zhu, You Zhou, Yu Liu, Si Yi, Lili Dong, Weipeng Zhao, David J Brady, Xun Cao, Zhan Ma, and Yi Lin. CardiacField: computational echocardiography for automated heart function estimation using two-dimensional echocardiography probes. 6(1):137–146. 2
- [32] Hang Su, Subhransu Maji, Evangelos Kalogerakis, and Erik Learned-Miller. Multi-view convolutional neural networks for 3d shape recognition. In *2015 IEEE International Conference on Computer Vision (ICCV)*, pages 945–953, 2015. 2
- [33] Amey Vrudhula, Grant Duffy, Milos Vukadinovic, David Liang, Susan Cheng, and David Ouyang. High-throughput deep learning detection of mitral regurgitation. 150(12):923–933. Publisher: American Heart Association. 2
- [34] Milos Vukadinovic, Xiu Tang, Neal Yuan, Paul Cheng, Debiao Li, Susan Cheng, Bryan He, and David Ouyang. EchoPrime: A multi-video view-informed vision-language model for comprehensive echocardiography interpretation. 2, 5, 6
- [35] Dong Wei, Yawen Huang, Donghuan Lu, Yuexiang Li, and Yefeng Zheng. Automatic view plane prescription for cardiac magnetic resonance imaging via supervision by spatial relationship between views. 51(3):1832–1846. eprint: <https://aapm.onlinelibrary.wiley.com/doi/pdf/10.1002/mp.16692>. 2
- [36] Victor Chien-Chia Wu and Masaaki Takeuchi. Three-dimensional echocardiography: Current status and real-life applications. *Acta Cardiologica Sinica*, 33(2):107–118, 2017. 1
- [37] Zhao Xiangwen, Yang Yi-Jun, Zeng Wei, Yang Liquan, and Wang Yao. Slice-sampling based 3d object classification. In *Proceedings of The 13th Asian Conference on Machine Learning*, pages 689–704. PMLR, 2021. 2
- [38] Anqi Yang, Feng Pan, Vishwanath Saragadam, Duy Dao, Zhuo Hui, Jen-Hao Rick Chang, and Aswin C. Sankaranarayanan. Slicenets — a scalable approach for object detection in 3d ct scans. In *2021 IEEE Winter Conference on Applications of Computer Vision (WACV)*, pages 335–344, 2021. 2
- [39] Yang Yue, Yulin Wang, Haojun Jiang, Pan Liu, Shiji Song, and Gao Huang. Echoworld: Learning motion-aware world models for echocardiography probe guidance. In *Proceedings of the Computer Vision and Pattern Recognition Conference (CVPR)*, pages 25993–26003, 2025. 2
- [40] Debbie Zhao, Edward Ferdian, Gonzalo D. Maso Talou, Gina M. Quill, Kathleen Gilbert, Vicky Y. Wang, Thiranjia P. Babarenda Gamage, João Pedrosa, Jan D’hooge, Timothy M. Sutton, Boris S. Lowe, Malcolm E. Legget, Peter N. Ruygrok, Robert N. Doughty, Oscar Camara, Alistair A. Young, and Martyn P. Nash. MITEA: A dataset for machine learning segmentation of the left ventricle in 3d echocardiography using subject-specific labels from cardiac magnetic resonance imaging. *Frontiers in Cardiovascular Medicine*, 9. Publisher: Frontiers. 2

Automated Interpretable 2D Video Extraction from 3D Echocardiography

Supplementary Material

6. View Specific Hyperparameters for correct Spatial Orientation

After selecting the slice containing an interpretable 2D video from a 3D echocardiography volume, we still need to adjust spatial parameters so that the resulting videos resemble those typically interpreted by physicians.

6.1. Spatial Resolution

Given a sampling grid, as defined in Sec. 3.2.2 the physical dimensions of the slice (in centimeters) are given by

$$w = \|(s_{max} - s_{min})u\|$$

$$h = \|(t_{max} - t_{min})v\|$$

A desired spatial resolution (in cm/pixel) is then specified to determine how many pixels to sample along the width and height.

$$w_{pix} \times h_{pix} = \frac{w}{cm/pix} \times \frac{h}{cm/pix}$$

We set the resolution parameter (cm/pix) to the most common value observed in the dataset for each view.

6.2. Horizontal Flip

A horizontal flip reverses the readout direction of the sampling grid along the vector u . I.e. it replaces u with $-u$.

6.3. Vertical Flip

A vertical flip reverses the readout direction of the sampling grid along the vector v . I.e. it replaces u with $-u$.

6.4. Rotation Angle

The rotation angle is applied directly to the rendered image, rotating it in the image plane by the specified angle.

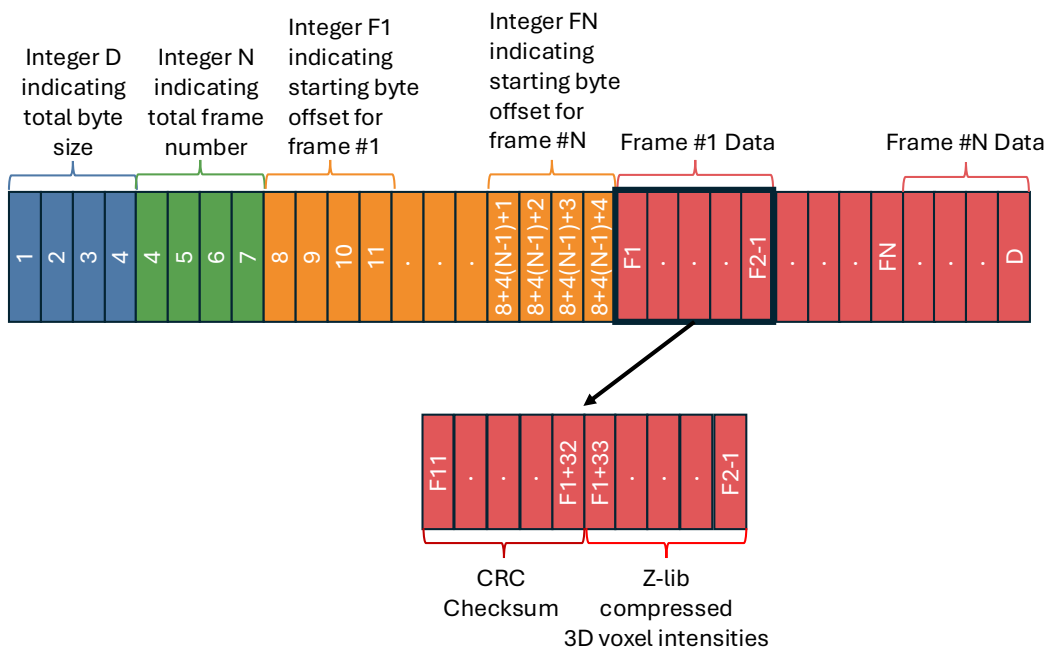

Figure 5. **Decoding Bytes to Voxel Intensities.** The first 4 bytes represent an integer indicating the total data size in bytes, followed by 4 bytes specifying the total number of frames. Next, a series of 4-byte integers (one for each frame) provide the starting byte offset of each frame within the stream. For each frame, the first 32 bytes are a CRC checksum, and the remaining bytes are a zlib-compressed 3D volume voxel intensities.