

# Ultra-high resolution multimodal MRI dense labelled holistic brain atlas

**José V. Manjón<sup>1,\*</sup>, Sergio Morell-Ortega<sup>1</sup>, Marina Ruiz-Perez<sup>1</sup>, Boris Mansencal<sup>2</sup>, Edern Le Bot<sup>2</sup>, Marien Gadea<sup>3</sup>, Enrique Lanuza<sup>4</sup>, Gwenaelle Catheline<sup>5</sup>, Thomas Tourdias<sup>6</sup>, Vincent Planche<sup>7</sup>, Remi Giraud<sup>8</sup>, Denis Rivière<sup>9</sup>, Jean-Francois Mangin<sup>9</sup>, Nicole Labra-Avila<sup>9</sup>, Roberto Vivo-Hernando<sup>10</sup>, Gregorio Rubio<sup>11</sup>, Fernando Aparici<sup>12</sup>, Maria de la Iglesia-Vaya<sup>13,14</sup>, and Pierrick Coupe<sup>2</sup>**

<sup>1</sup>Instituto de Aplicaciones de las Tecnologías de la Información y de las Comunicaciones Avanzadas (ITACA), Universitat Politècnica de València, Camino de Vera s/n, 46022, Valencia, Spain

<sup>2</sup>CNRS, Univ. Bordeaux, Bordeaux INP, LABRI, UMR5800, in2brain, F-33400 Talence, France

<sup>3</sup>Department of Psychobiology, Faculty of Psychology, Universitat de València, València, Spain

<sup>4</sup>University Valencia, Department of Cell Biology, Burjassot, 46100, Valencia, Spain

<sup>5</sup>University Bordeaux, CNRS, EPHE, PSL, INCIA, UMR 5283, F-33000, Bordeaux, France

<sup>6</sup>Service de Neuroimagerie diagnostique et thérapeutique, CHU de Bordeaux, F-33000 Bordeaux, France

<sup>7</sup>Institut des Maladies Neurodégénératives, Univ. Bordeaux, CNRS, UMR 5293, F-33000 Bordeaux, France

<sup>8</sup>Univ. Bordeaux, CNRS, Bordeaux INP, IMS, UMR 5218, F-33400 Talence, France

<sup>9</sup>NeuroSpin, BAOBAB lab, CEA Saclay, Gif-sur-Yvette, France

<sup>10</sup>Instituto de Automática e Informática Industrial, Universitat Politècnica de València, Camino de Vera s/n, 46022, Valencia, Spain

<sup>11</sup>Departamento de matemática aplicada, Universitat Politècnica de València, Camino de Vera s/n, 46022 Valencia, Spain

<sup>12</sup>Área de Imagen Médica. Hospital Universitario y Politécnico La Fe. Valencia, Spain

<sup>13</sup>Unidad Mixta de Imagen Biomédica FISABIO-CIPF. Fundación para el Fomento de la Investigación Sanitario y Biomédica de la Comunidad Valenciana - Valencia, Spain.

<sup>14</sup>CIBERSAM, ISC III. Av. Blasco Ibáñez 15, 46010 - València, Spain

\*corresponding author: José V. Manjón (jmanjon@fis.upv.es)

## ABSTRACT

In this paper, we introduce **holiAtlas**, a holistic, multimodal and high-resolution human brain atlas. This atlas covers different levels of details of the human brain anatomy, from the organ to the substructure level, using a new dense labelled protocol generated from the fusion of multiple local protocols at different scales. This atlas has been constructed averaging images and segmentations of 75 healthy subjects from the Human Connectome Project database. Specifically, MR images of T1, T2 and WMn (White Matter nulled) contrasts at  $0.125 \text{ mm}^3$  resolution that were nonlinearly registered and averaged using symmetric group-wise normalisation to construct the atlas. At the finest level, the **holiAtlas** protocol has 350 different labels derived from 10 different delineation protocols. These labels were grouped at different scales to provide a holistic view of the brain at different levels in a coherent and consistent manner. This multiscale and multimodal atlas can be used for the development of new ultra-high resolution segmentation methods that can potentially leverage the early detection of neurological disorders.

## Background & Summary

The field of neuroscientific research has been revolutionized by the development of advanced imaging techniques, with Magnetic Resonance Imaging (MRI) standing at the forefront. MRI provides a non-invasive and high-resolution approach to investigate the details of the human brain anatomy. In particular, the development and utilization of MRI-based brain atlases have emerged as invaluable tools that play an important role to standardize image resolutions, orientations and label definitions, and to provide a common ground for brain research worldwide which has definitely help in understanding the complex architecture of the

brain.

A brain atlas serves as a reference framework that maps and delineates various anatomical and functional regions within the brain. It provides a standardized coordinate system, allowing researchers to precisely locate at the individual level and also compare regions of interest across different individuals or populations. The importance of MRI-based brain atlases lies in their multifaceted utility across diverse domains of neuroscientific investigation.

MRI-based brain atlases enable detailed structural mapping of the brain, allowing researchers to visualize and study the morphology of different regions. This aids in the identification of anatomical landmarks and exploring the spatial relationships between different brain structures. In the clinical realm, MRI-based brain atlases are indispensable tools for accurate diagnosis and treatment planning. Neurosurgeons rely on these atlases to navigate through the brain during surgical procedures, ensuring precision in targeting specific areas while minimizing damage to surrounding healthy tissue. Brain atlases also serve as a common reference for population-based studies<sup>1</sup>, allowing researchers to compare and contrast brain structures across diverse demographic groups to better understand the natural history of neurological diseases<sup>2-5</sup>. They facilitate the integration of data from multiple studies, fostering collaborative efforts and meta-analyses to derive more robust conclusions.

Therefore, MRI-based brain atlases have become indispensable tools in modern neuroscientific research. Their versatility, ranging from structural mapping to functional localization and clinical applications, underscores their significance in advancing our understanding of the intricate workings of the human brain. As technology continues to evolve, these atlases will undoubtedly play an important role in unlocking new frontiers in neuroscience, contributing to both basic research and clinical applications.

Several brain atlases have been developed over the years, each serving distinct purposes in neuroscientific research, clinical applications, and medical practice. The Talairach and Tournoux Atlas<sup>6</sup>, originally developed for stereotactic neurosurgery, with its three-dimensional grid system based on anatomical post-mortem landmarks, was an early milestone for spatial normalization. However, modern neuroimaging demands more sophisticated and standardized approaches. The Montreal Neurological Institute (MNI) Atlas (MNI305)<sup>1</sup> addressed this need by offering a standardized coordinate system, facilitating meta-analyses and crossstudy comparisons (in 2001 an improved version of this atlas named MNI152<sup>7-9</sup>) was proposed and is currently one of the most used ones). Later, with a large number of structures (90), the AAL (Automated Anatomical Labeling) Atlas<sup>10-12</sup> was proposed and has been widely used in many functional neuroimaging studies, providing automated labeling of brain regions for voxel-based analyses. More recently, the Brainnetome Atlas<sup>13</sup>, was designed to help in the analysis of brain networks and connectivity, providing insights into functional and structural connections between different brain regions. From a more structural perspective, the Desikan-Killiany Atlas<sup>14</sup> and the MINDboggle Atlas<sup>15</sup> have been also commonly used in structural MRI studies, these atlases provide parcellation of the cerebral cortex and other brain structures.

There are also brain atlases derived from histology that have an exceptional detail. The Allen Human Brain Atlas<sup>16</sup> (<https://atlas.brain-map.org/>) is focused on gene expression patterns in the human brain. The Allen Atlas is crucial for understanding the molecular organization of different brain regions and includes detailed maps of gene expression across the entire human brain, allowing researchers to explore the genetic basis of brain function. BigBrain<sup>17</sup> is a model of a human brain at nearly cellular resolution of 20 micrometers, based on the reconstruction of 7404 histological sections of a single brain. An updated probabilistic version, named JulichBrain<sup>18</sup> was recently proposed. However, these atlases are not MRI based and their use with clinical quality MRI data can be challenging.

All these atlases, among others, serve as essential tools in neuroscientific research, providing a standardized framework for the interpretation and comparison of brain imaging data. Their diverse features meet different research needs, from structural and functional mapping to gene expression patterns and connectivity analysis.

Currently, the resolution of the MRI based atlases are at most  $1\text{ mm}^3$  and typically use T1w image modality due to its high anatomical contrast. However, higher image resolutions are starting to be available thanks to either the use of new ultra-fast MR acquisitions (many of them powered by the use of artificial intelligence<sup>19</sup> or by the use of post-acquisition super-resolution techniques<sup>20,21</sup>. Initiatives to produce higher resolution atlases are currently in development<sup>22,23</sup>.

In this paper, we propose a new structural holistic MRI-based ultra-high resolution multimodal densely labeled atlas. This atlas is based on ultra-high resolution *in vivo* MRI and has been labelled using the fusion of currently available tools for brain parcellation. The improved resolution of the atlas ( $0.125\text{ mm}^3$  vs typical  $1\text{ mm}^3$ ), its multimodal nature and its dense and holistic labelling will facilitate the measurement of more subtle anatomical patterns and hopefully will contribute to earlier diagnostics and analyses. In the next sections, the atlas construction details and the resulting atlas are described.

## Methods

To construct the structural above-mentioned atlas, we used images from a public dataset and a private dataset, and segmentations from different existing tools as a starting point. In this section, the details of this process are summarized.

### Dataset description

We used MR images from 2 different datasets to construct the atlas.

In one hand, we used T1w and T2w images from 75 healthy subjects of the Human Connectome project (HCP), specifically, the [HCP1200 dataset<sup>24</sup>](#). Those images were taken in a 3T MR scanner from healthy subjects (41 females and 34 males) with ages between 22 and 35 years. High resolution T1w and T2w images had a matrix size of 260x311x260 voxels and a voxel size of 0.7x0.7x0.7 mm<sup>3</sup>.

On the other hand, we used also 55 subjects from a private dataset acquired in a 3T scanner (Vantage Galan 3T/ZGO; Canon Medical Systems) in Bordeaux Hospital as a part of the DeepMultiBrain research project. In this dataset, each subject had T1w, T2w and WMn (White Matter nulled) images. In this dataset, T1w and T2w images had a matrix size of 256x376x368 voxels and a voxel size of 0.6x0.6x0.6 mm<sup>3</sup>. WMn images had a matrix size of 448x548x400 voxels and a voxel size of 0.4x0.4x0.4 mm<sup>3</sup>. WMn images have an excellent contrast for deep gray matter structures, especially useful for Thalamic nuclei segmentation.

### Image preprocessing

All the selected T1w and T2w images from HCP1200 dataset underwent a preprocessing stage to place them in a standard intensity and geometric space. This phase consists of several steps. First, both images were denoised using the Spatially Adaptive Non-local means (SANLM) filter<sup>25</sup> and later inhomogeneity corrected using the N4 bias correction method<sup>26</sup>. The filtered images were then affine registered to the MNI152 space at 0.125 mm<sup>3</sup> resolution (voxel size of 0.5x0.5x0.5 mm<sup>3</sup>) using ANTs software<sup>27</sup>. The resulting images have a standard matrix size of 362x434x362 voxels. Finally, the images were intensity normalized using the TMS method<sup>28</sup>.

For the DeepMultiBrain Bordeaux dataset, the same preprocessing was applied with the exception that rigid transformation from native T2w and WMn images to the native T1w was first estimated to later concatenate it with the affine transform of T1w image to map all the images to the same MNI152 space (HCP T1w and T2w images were already registered).

As we wanted to use public data in the creation of the atlas, we decided to synthetize the WMn images using HCP1200 data instead of using the DeepMultiBrain Bordeaux dataset. Currently, there are modern image synthesis techniques that make it possible to synthesize non-acquired modalities from others<sup>29,30</sup>. To generate WMn-like images in the HCP1200 dataset, a multimodal variant of a full volume synthesis method<sup>30</sup> was used. We trained this variant using the DeepMultiBrain Bordeaux dataset where the input images (T1w and T2w) were used to generate a WMn image. Once the network was trained, it was applied to the HCP dataset to generate the WMn images. Since this network works at 1 mm<sup>3</sup> resolution, it was applied 8 times to a volume-to-channel decomposition that transforms the input volume of 362x548x362 voxels into 8 volumes of 181x217x181 voxels using striding with step 2 at each dimension as done in method DeepICE<sup>31</sup>. After synthetizing the 8 WMn volumes the process is reversed to obtain the final 362x548x362 voxel WMn volume. Figure 1 shows an example of the T1w, T2w and synthetized WMn images.



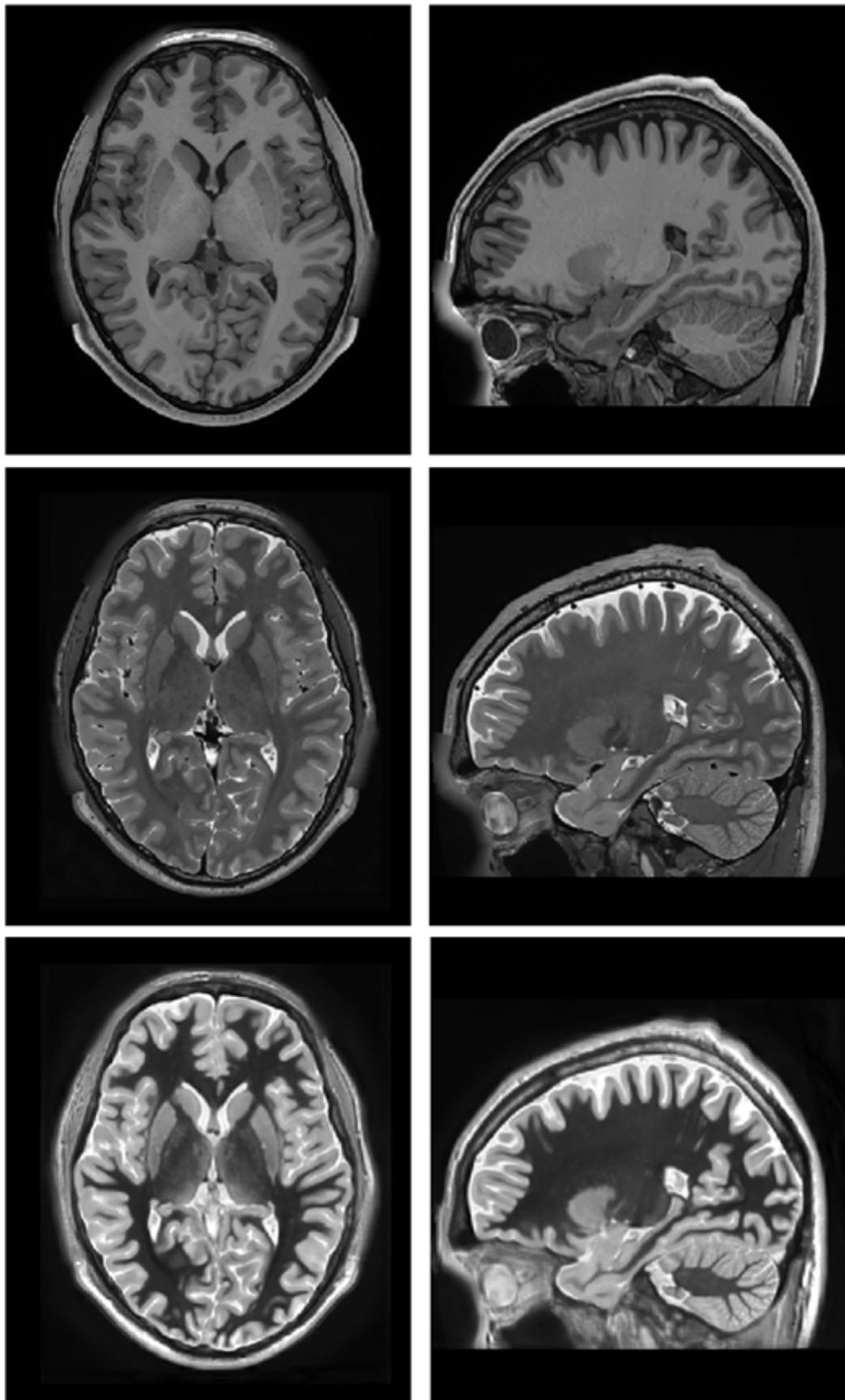

**Figure 1.** Example of a preprocessed T1w, T2w and the synthetic WMn images at  $0.125 \text{ mm}^3$  resolution MNI152 space.

## Software packages

To generate a densely labelled atlas, we decided to merge several available protocols from different software packages (8 different ones). These software packages were used to automatically segment the 75 HCP subjects used to build the atlas. Those automatic segmentation were later semi-automatically corrected and fused (and also manually corrected when needed). The eight software packages used are the following:

1. **vol2Brain**<sup>32</sup>: This software is able to segment the brain into 135 different regions. It is based on non-local multi-atlas label fusion and is available as an online tool at <https://volbrain.net>.
2. **hypothalamus\_seg**<sup>33</sup>: This method is able to segment the hypothalamus into different parts using a convolutional neural network. The code is available at GitHub ([https://github.com/BBillot/hypothalamus\\_seg](https://github.com/BBillot/hypothalamus_seg)).
3. **BrainVISA**<sup>34</sup>: BrainVISA is a software for brain segmentation and sulcal morphometry and was used to segment the brain sulci. The software is available at <https://brainvisa.info>. This software had several updates in the last years<sup>35,36</sup>.
4. **Freesurfer**<sup>37</sup>: Freesurfer is a well-known software package to segment the brain and analyze cortical thickness. The software can be downloaded here: <https://surfer.nmr.mgh.harvard.edu>. In the construction of the atlas, we used several subregion segmentation tools integrated in Freesurfer 7.3. Specifically, we used the tools for Brainstem<sup>38</sup> and amygdala/hippocampus<sup>39</sup> segmentation.
5. **pBrain**<sup>40</sup>: This software is able to segment the 3 deep grey matter structures related to parkinsonism (substantia nigra, red nucleus and subthalamic nucleus). It is based on non-local multi-atlas label fusion and is available as an online tool at <https://volbrain.net>.
6. **HIPS**<sup>41</sup>: This software is able to segment the hippocampus subfields with 2 different delineation protocols (with 3 and 5 labels each). It is also based on non-local multi-atlas label fusion and is available as an online tool at <https://volbrain.net>.
7. **Thomas**<sup>42</sup>: Thomas is a package for thalamic nuclei segmentation. It can be downloaded at [https://github.com/thalamicseg/thomas\\_new](https://github.com/thalamicseg/thomas_new).
8. **CERES**<sup>43</sup>: CERES is an online automated software to segment the cerebellum lobules. It represents the current state of the art on cerebellum segmentation and is available as an online tool at <https://volbrain.net>.

## Protocol integration

To fully label each subject, we ran the described software and adapted the results to incrementally label them. The first applied pipeline was the vol2Brain software. This software segments a T1w image into 135 cortical and subcortical labels<sup>32</sup>. Because this method works at 1 mm<sup>3</sup> resolution and not at 0.125 mm<sup>3</sup> resolution, we decomposed the high-resolution T1w volume of size 362x434x362 voxels into 8 volumes of 181x217x181 voxels using a stride decomposition (step=2 in each dimension, as done in<sup>31</sup>). The eight volumes were segmented using vol2Brain and the resulting segmentations were composed back to the high-resolution space by inverting the striding operation over the label maps. This resulted into a single volume of size 362x434x362 fully labeled with 135 labels (we used this approach because it gave much better results than labeling at 1 mm<sup>3</sup> and later interpolate to 0.125 mm<sup>3</sup> resolution).

## Tissue error correction

After this automatic segmentation, some systematic errors were present. Mainly, dura and vessels were misclassified as grey matter and sulcal CSF was underestimated. As these errors were found at tissue level, the structure segmentation was automatically relabeled from 135 labels to 7 tissues (CSF, cortical GM, cerebral WM, deep GM, cerebellum GM, cerebellum WM and brainstem). To enforce the regularity of the different tissues their probability maps were filtered using a non-local means filter using as reference the T1w and T2w intensities to estimate the voxel similarities (this largely improved CSF under estimation). To correct the GM misclassification, we trained a UNET-like deep convolutional network<sup>44</sup> using 12 cases manually corrected (this manual correction was performed using ITK-SNAP<sup>45</sup>). The trained network was used to correct the remaining 63 subjects. Finally, the 75 cases were visually checked and the remaining errors were manually corrected. Once the

tissues were corrected, we used these maps to automatically correct the original structure segmentation. To do so, a spatial diffusion process was used. In this process, all those voxels that did not change their tissue class were preserved but the remaining ones were relabeled. To perform this relabeling we used the spatial and intensity proximity to assign the new labels. Specifically, the probability map of each structure was smoothed using a 3D Gaussian kernel (to compute a spatial a priori probability map) and this information jointly with the voxel intensity was used to assign the new label. Basically, we used an iterative Bayesian Maximum A Posteriori (MAP) approach where the a priori probability was in form of a spatial probability map and the likelihood of the intensities was calculated as the value of a Gaussian distribution at a given intensity with respect to the mean of the neighbor structures normalized by the variance of the structure intensities. An example result can be seen in Figure 2. The responsible to supervise this process were JVM and PC.



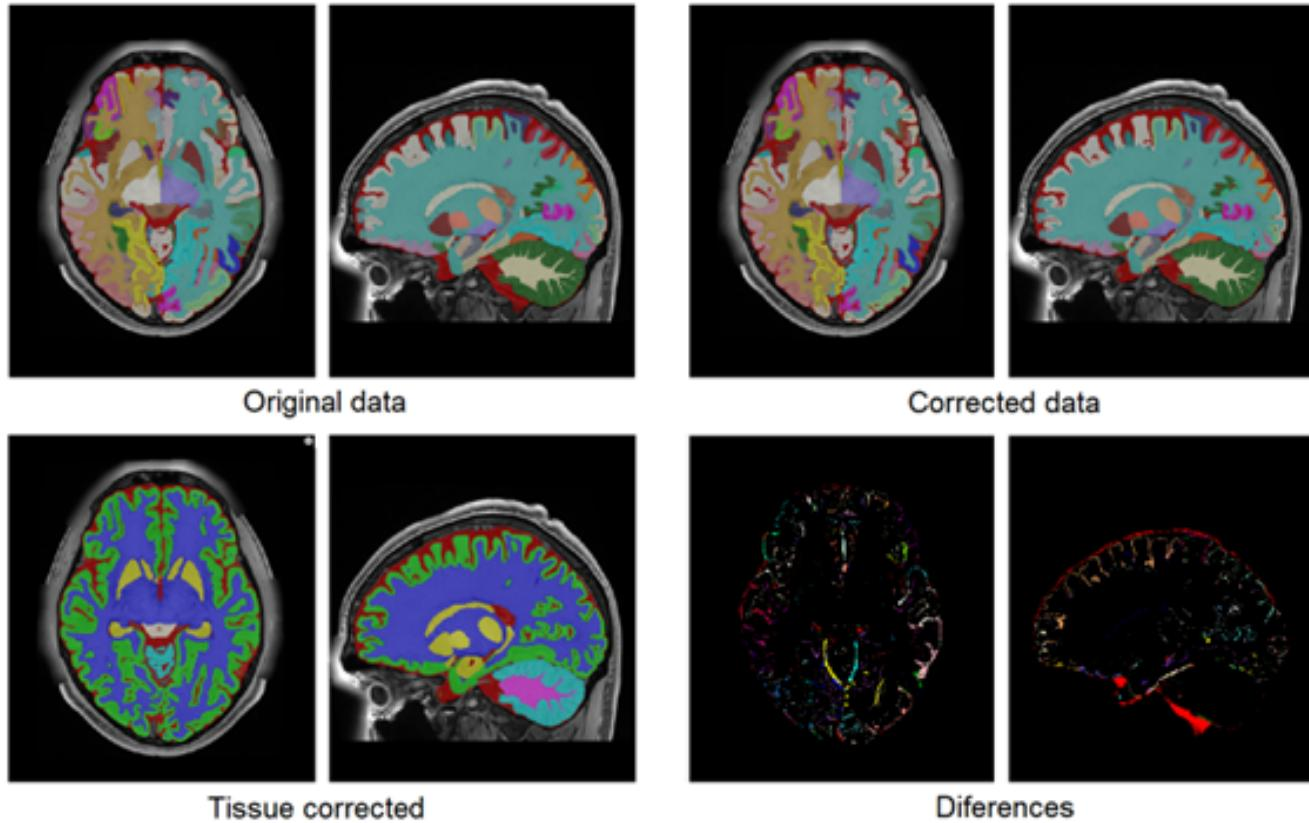

**Figure 2.** Top-Left: Original segmentation before correction. Bottom-Left: Corrected tissue segmentation. Top-Right: Corrected segmentation using the corrected tissue maps. Bottom-Right: Difference between the original and corrected segmentation.

#### ***Hypothalamus integration***

The second protocol to integrate was the hypothalamus one. Hypothalamus\_seg software segments the hypothalamus into 10 substructures. These labels were mapped on top of left and right white matter and partial volume voxels misclassified as WM in the border of hypothalamus/CSF were reclassified using the described spatial/intensity diffusion process. The added labels of the hypothalamus were: Right Anterior Inferior Hypothalamus, Left Anterior Inferior Hypothalamus, Right Anterior Superior Hypothalamus, Left Anterior Superior Hypothalamus, Right Posterior Hypothalamus, Left Posterior Hypothalamus, Right Tubular Inferior Hypothalamus, Left Tubular Inferior Hypothalamus, Right Tubular Superior Hypothalamus and Left Tubular Superior Hypothalamus. The responsible to supervise this process were JVM and PC.

### **Sulci integration**

The cortical sulci were obtained from the T1w images via the following steps embedded into the Morphologist pipeline of BrainVISA<sup>34</sup> [<http://brainvisa.info>]. First, the brain mask was obtained with an automated skull stripping procedure including bias correction, histogram scale-space analysis and mathematical morphology. Second, the brain mask was split into hemispheres and segmented into grey matter, white matter and cerebrospinal fluid. Third, a negative cast of the cortical folds was segmented and labelled into sulci. The fold segmentation results from a 3D crevasse detector reconstructing each fold geometry as the medial surface from the two opposing gyral banks using a watershed procedure. A Bayesian pattern recognition approach relying on Statistical Probabilistic Anatomy Maps and multiscale spatial normalization was used to label the folds using a nomenclature of 124 sulci<sup>35</sup>. To integrate this sulci information, the 3D external CSF volume (label 8) was relabeled into their closest sulci using the automatic sulci segmentation (see Figure 3). After mapping the sulcal labels into the label 8, the CSF not labeled in proximity of sulcal labels was relabeled using the spatial-intensity diffusion process. The remaining external CSF was left unchanged (label 8) (mainly cerebellar and brainstem CSF and areas of the top of the brain far from the sulci). After the automatic segmentation a visual QC (Qualiy Control) was performed and small remaining errors were manually corrected using ITK-SNAP (mainly CSF voxels close to the cerebellum and brainstem). The responsible to supervise the whole sulci integration were EL, JFM and DR. At Figure 3 an example case of the labelling is shown.

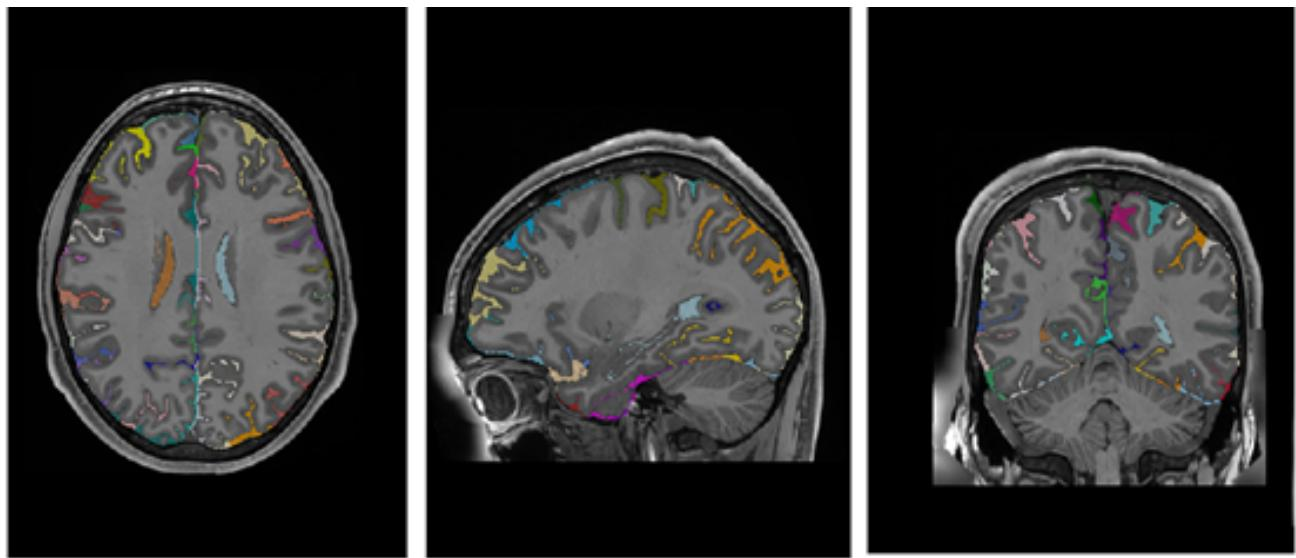

**Figure 3.** Example of 3D sulci segmentation based on 2D mesh BrainVISA sulci labeling.

### **Brainstem and amygdala integration**

The next two structures to integrate were obtained using Freesurfer: brainstem and amygdala. Again, new labels for brainstem and amygdala were transferred to the new protocol and old labels for brainstem and amygdala were reclassified based on the bilateral spatial and intensity probabilities using the described MAP based approach.

The Brainstem was divided into 4 regions: Midbrain, Pons, Medulla and Superior Cerebellar Peduncle. The new definition of the brainstem was slightly bigger than vol2brain definition and overwrote some WM areas. Partial volume voxels were reclassified as brainstem or CSF again according to their intensity and location. Each amygdala was divided into 8 different regions: Lateral Nucleus, Basal Nucleus, Central Nucleus, Medial Nucleus, Cortical Nucleus, Accessorial Nucleus, Cortico Amygdaline Transition and Paralaminar Nucleus. The new amygdala was also bigger than vol2brain previous definition. Anterior Nucleus was not included in its definition as it was really small and occupied part of the entorhinal area. The amygdala segmentation had some systematic errors overestimating the frontal and inferior part. In the Brainstem, the superior cerebellar peduncle was commonly overestimated and the medulla underestimated in its inferior part. Manual corrections were performed when needed to correct these errors using ITK-SNAP. The responsible to supervise the brainstem and amygdala integration were MG and EL. Figure 4 shows an example of the relabeling process for the brainstem.



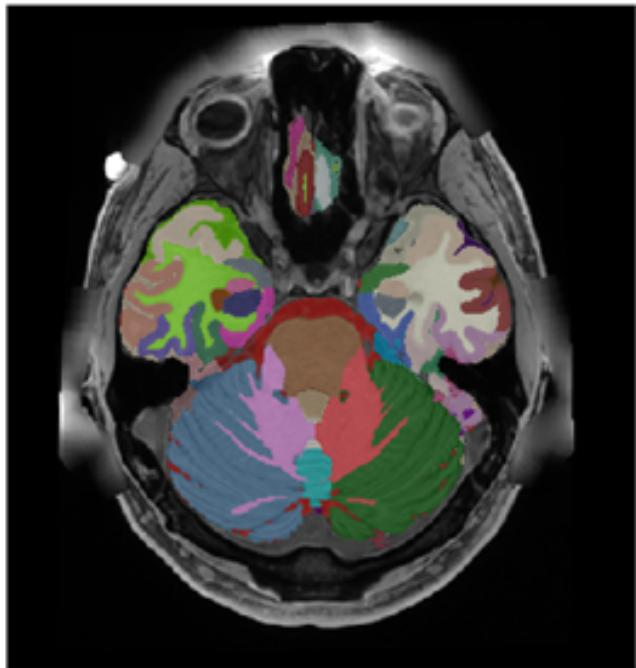

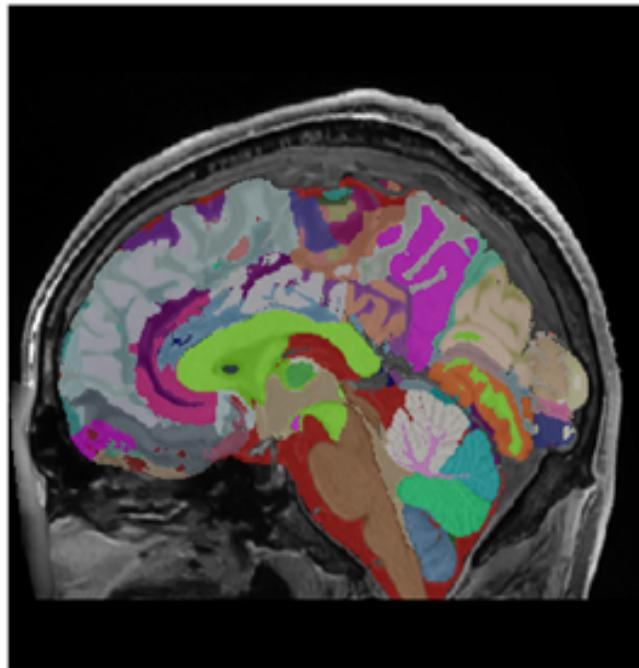

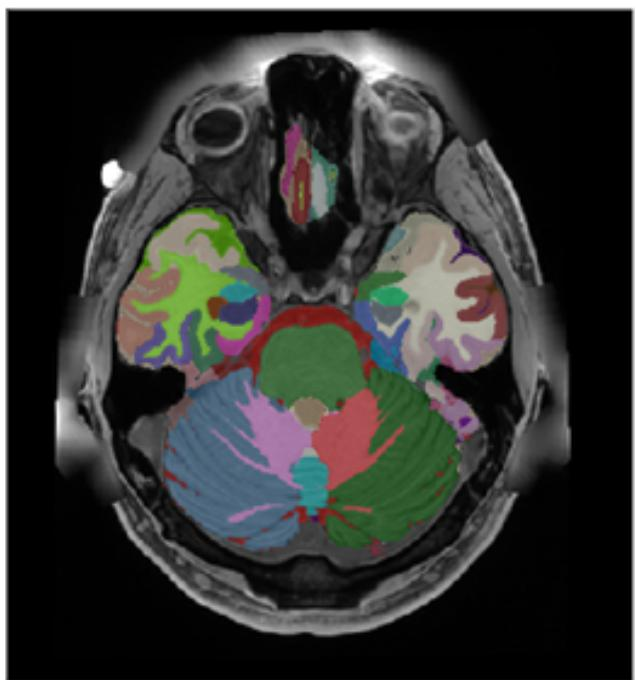

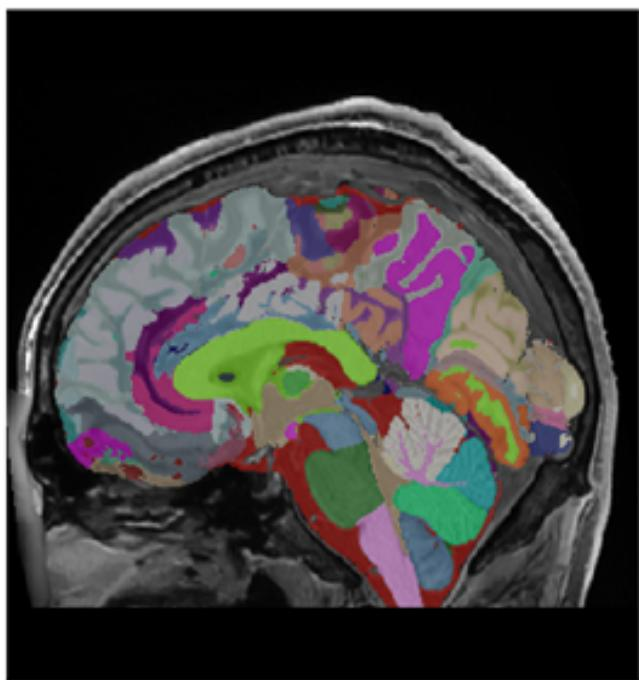

**Figure 4.** Top row: original labels. Bottom row: integrated new labels. Note that the brainstem is now divided in its constitutive parts.

### **pBrain structures integration**

The pBrain pipeline provides segmentation of 3 structures of deep grey matter per hemisphere (red nucleus, substantia nigra and subthalamic nucleus) using a HR T2w image. As in the case of hypothalamus segmentation, labels were simply transferred over the corresponding white matter and midbrain region. The main problem of this integration was the fact that these structures partially occupied part of the midbrain (see Figure 5). Although these structures could be artificially divided to consider this fact we decided for simplicity to define a partial midbrain as a result of this integration process which was directed by JVM and EL.

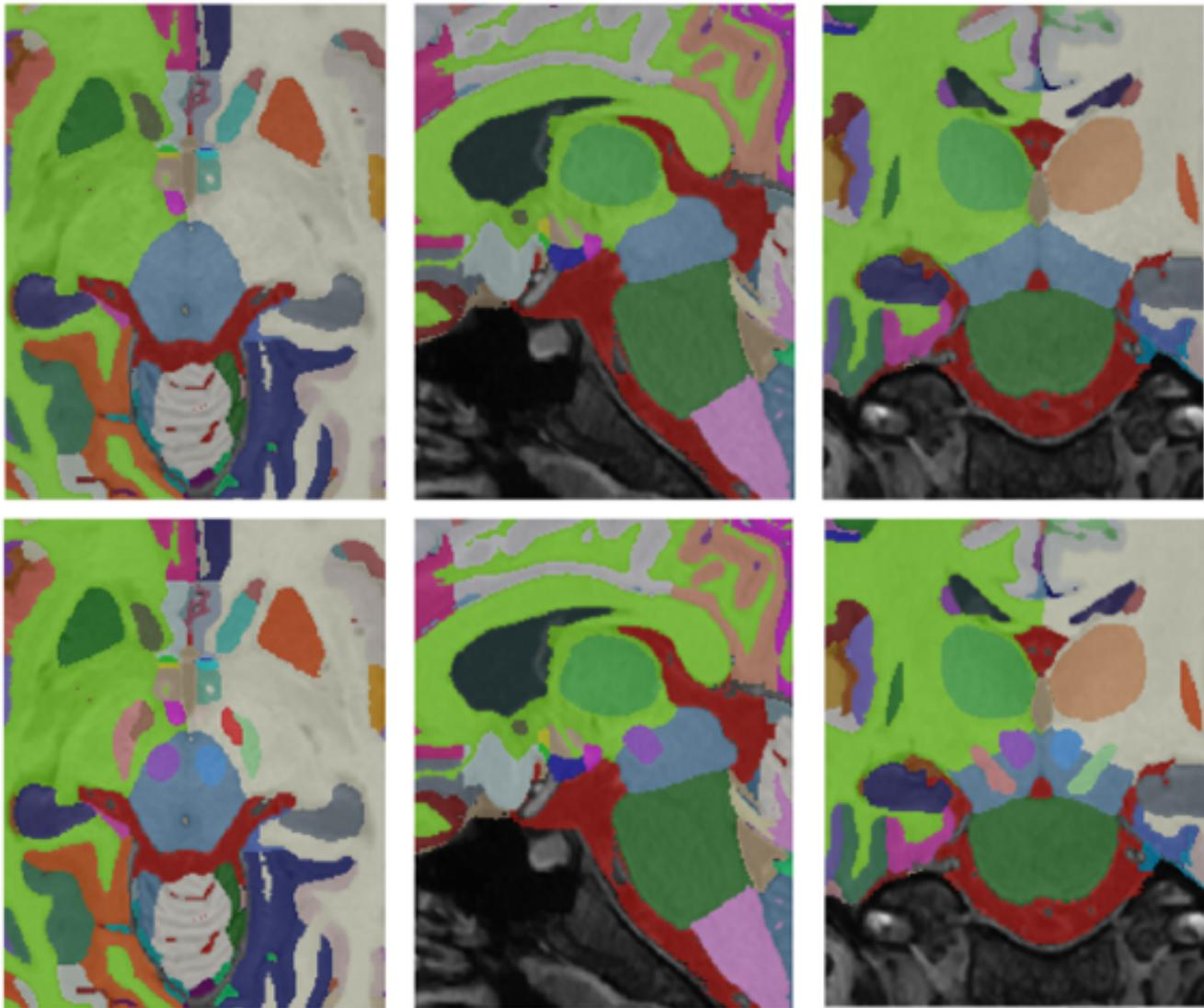

**Figure 5.** Top row: original labels. Bottom row: integrated new subthalamic nuclei labels. Note that new labels modify the brainstem labels.

### **Hippocampus subfield integration**

To label the hippocampus subfields we used the software HIPS<sup>41</sup>. HIPS segmented the hippocampus into 5 subfields (CA1, CA2/3, CA4/DG, SR/SL/SM and Subiculum) using the Winterburn protocol<sup>46</sup>. However, we added two new structures, the Fimbria and the Hippocampal-Amygdalar Transition Area (HATA) to connect the hippocampus head with the amygdala. We obtained these labels from Freesurfer segmentation and fused with HIPS outputs. CSF pockets were classified as CSF. To map the new hippocampus definition over the vol2Brain defined hippocampal area, first the vol2Brain hippocampus label was reclassified as WM and later the new definition was transferred only in the destination voxel has the WM label (to avoid

amygdala label modifications). A throughout QC was done using ITK-SNAP and manual corrections were applied when necessary. The responsible to supervise the hippocampus integration were VP and EL. Figure 6 shows an example of the extended hippocampal protocol.



**Figure 6.** Example of the old and new hippocampus subfield definition on top of a reference T1w MRI.

#### ***Thalamus subfield integration***

To obtain the thalamus nuclei we used THOMAS software on the synthetic WMn images. Thomas provides segmentation of 12 nuclei of the thalamus (Anterior Ventral Nucleus, Ventral Anterior Nucleus, Ventral Lateral Anterior Nucleus, Ventral Lateral Posterior Nucleus, Ventral Posterior Lateral Nucleus, Pulvinar Nucleus, Lateral Geniculate Nucleus, Medial Geniculate Nucleus, Centromedian Nucleus, Mediodorsal Nucleus, Habenular Nucleus and Mammillothalamic Tract). To label the entire thalamus as a whole we added a new label named intermediate space, defined as the WM region connecting all the nuclei, resulting in 13 total labels per thalamus (see Figure 7). Details can be found at<sup>47</sup>. In this case, the new thalamus definition was a bit smaller than the vol2Brain definition. The responsible to supervise the thalamus integration were MR, MG and TT. Again, the QC was performed using ITK-SNAP and manual correction was applied when needed.



**Figure 7.** Top row: original labels. Bottom row: integrated new thalamic nuclei labels.

#### ***Cerebellum lobules integration***

To segment the cerebellum, we used the CERES method<sup>43</sup>. A multi-atlas path-based label fusion technique. CERES provides segmentation of 12 lobules of the cerebellum (Lobule I-II, Lobule III, Lobule IV, Lobule V, Lobule VI, Lobule Crus I, Lobule Crus II, Lobule VIIIB, Lobule VIIIA, Lobule VIIIB, Lobule IX and Lobule X) plus the cerebellar white matter (see figure 9). CERES works at  $1\text{ mm}^3$  resolution. Therefore, to generate the segmentation at  $0.125\text{ mm}^3$  resolution, we used the same striding-based approach we used previously. The new cerebellum definition is slightly smaller than the previous vol2Brain one, mainly due to WM label. We decided to increase the WM label combining both. The non-overlapping area was reclassified based on spatial and intensity information. Finally, the increased resolution of the images allowed to properly segment the intra-lobular white matter (not visible at  $1\text{ mm}^3$  resolution due to partial volume effects). This was done by SM as described in DeepCERES method<sup>48</sup>. Figure 8 shows an example of this integration process.



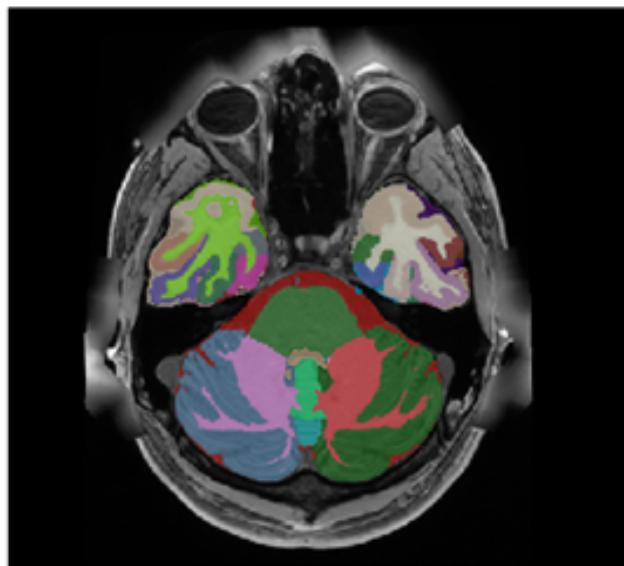

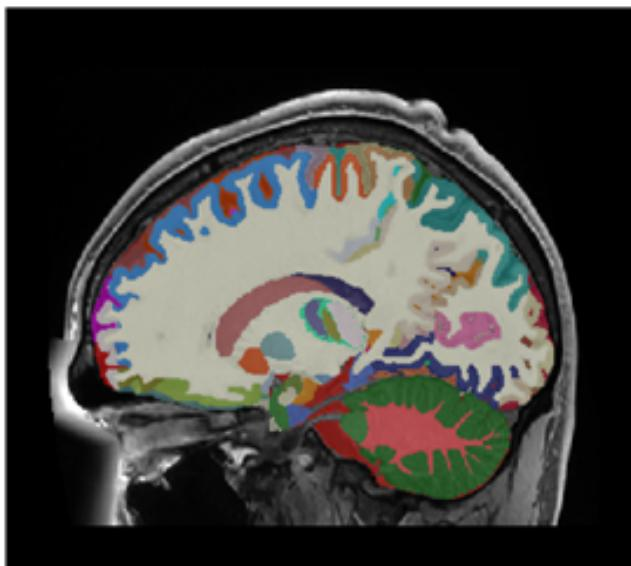

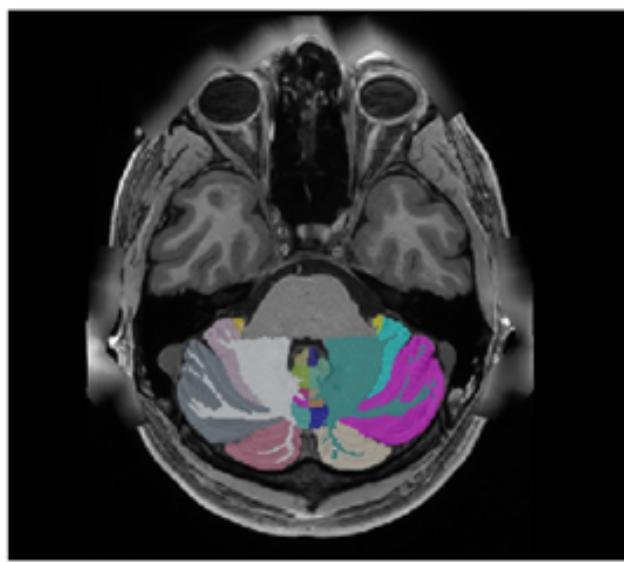

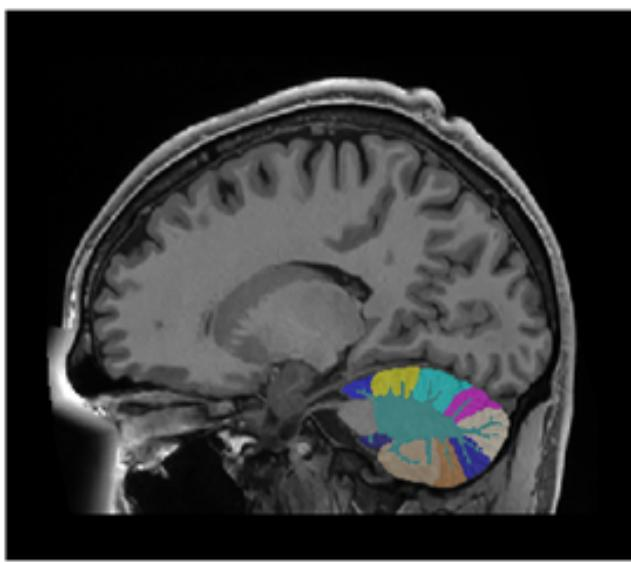

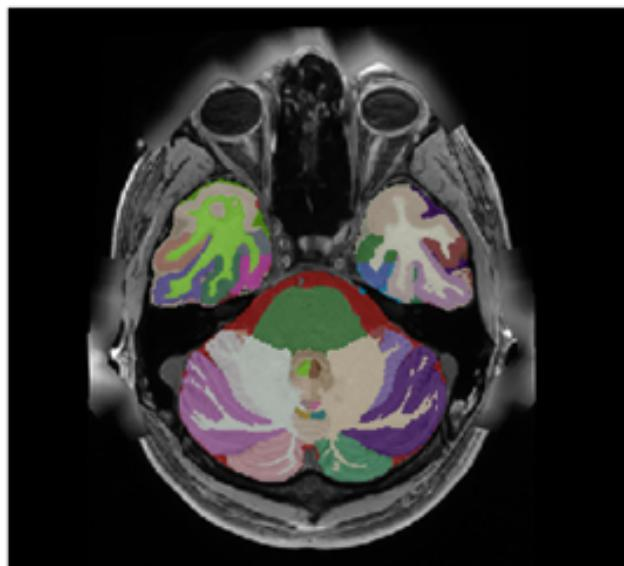

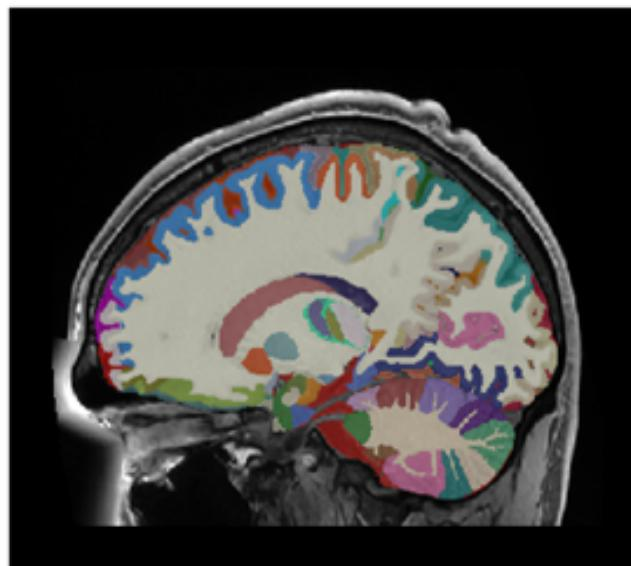

**Figure 8.** Top row: original labels. Middle row: CERES segmentation. Bottom row: integrated new cerebellum labels.

### **Pallidum integration**

Finally, we decided to manually segment one structure for deep grey matter completeness. We divided the globus pallidum into its internal and external parts manually. This was done using ITK-SNAP from the entire pallidum segmentation obtained with vol2Brain pipeline. Figure 9 shows an example of the pallidum parcellation. This was done by JVM under the supervision of FA and MG.



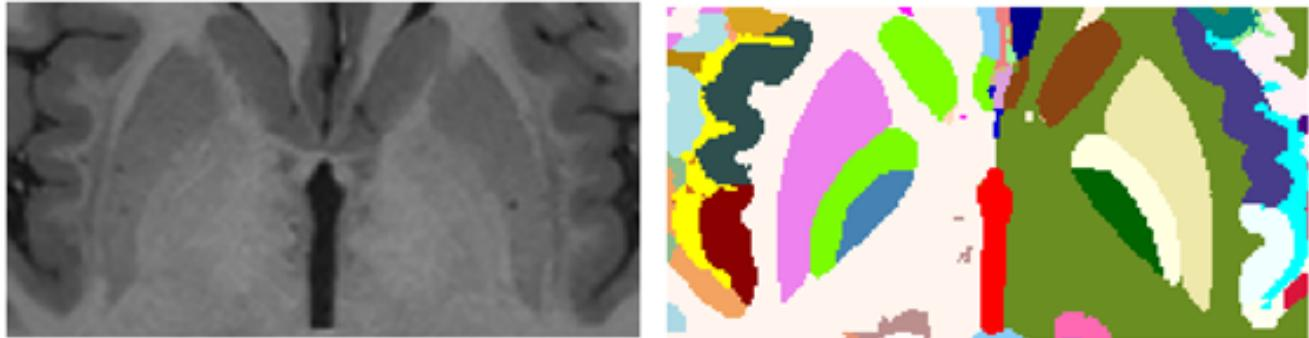

**Figure 9.** Left: T1w image. Right: Pallidum segmentation of their internal and external parts.

### **Vessels and connective tissue**

After the whole integration process, we automatically performed a 3D hole filling operation over the binary mask formed by the sum of all the defined structures (i.e. the foreground) to get a solid intracranial cavity volume (no holes). We named the label corresponding to the filled regions as “vessels+ connective tissue” as this label is mainly related to these tissues. Figure 10 shows an example of this label. This label allows to have a more compact brain anatomy and to fully define all the structures with the intracranial volume (ICV).



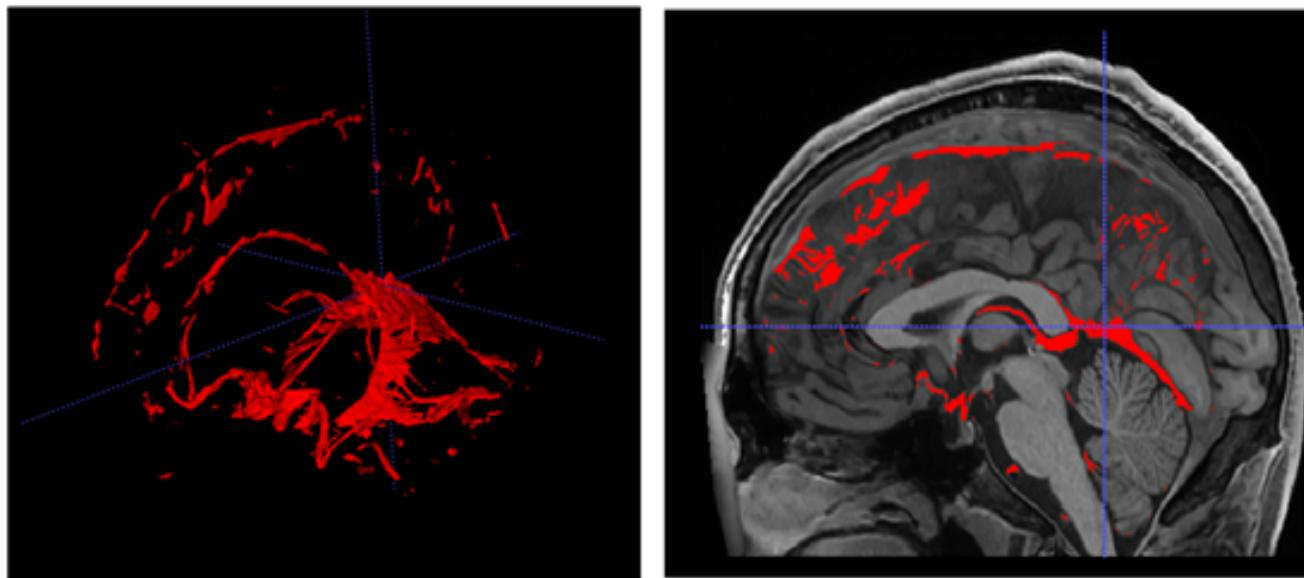

**Figure 10.** Right: Example of Vessels and connective tissue. Left: 3D representation of this label.

### ***Multiscale label generation***

After the whole integration process, we generate the corresponding label maps at multiple scales combining the corresponding labels (from substructure to structure, then to tissue and finally to organ (ICV). Figure 11 shows an example of the new holiBrain protocol. The substructure scale has 350 labels, the structure scale has 54 labels, the tissue scale has 9 labels and finally ICV has 1 label.



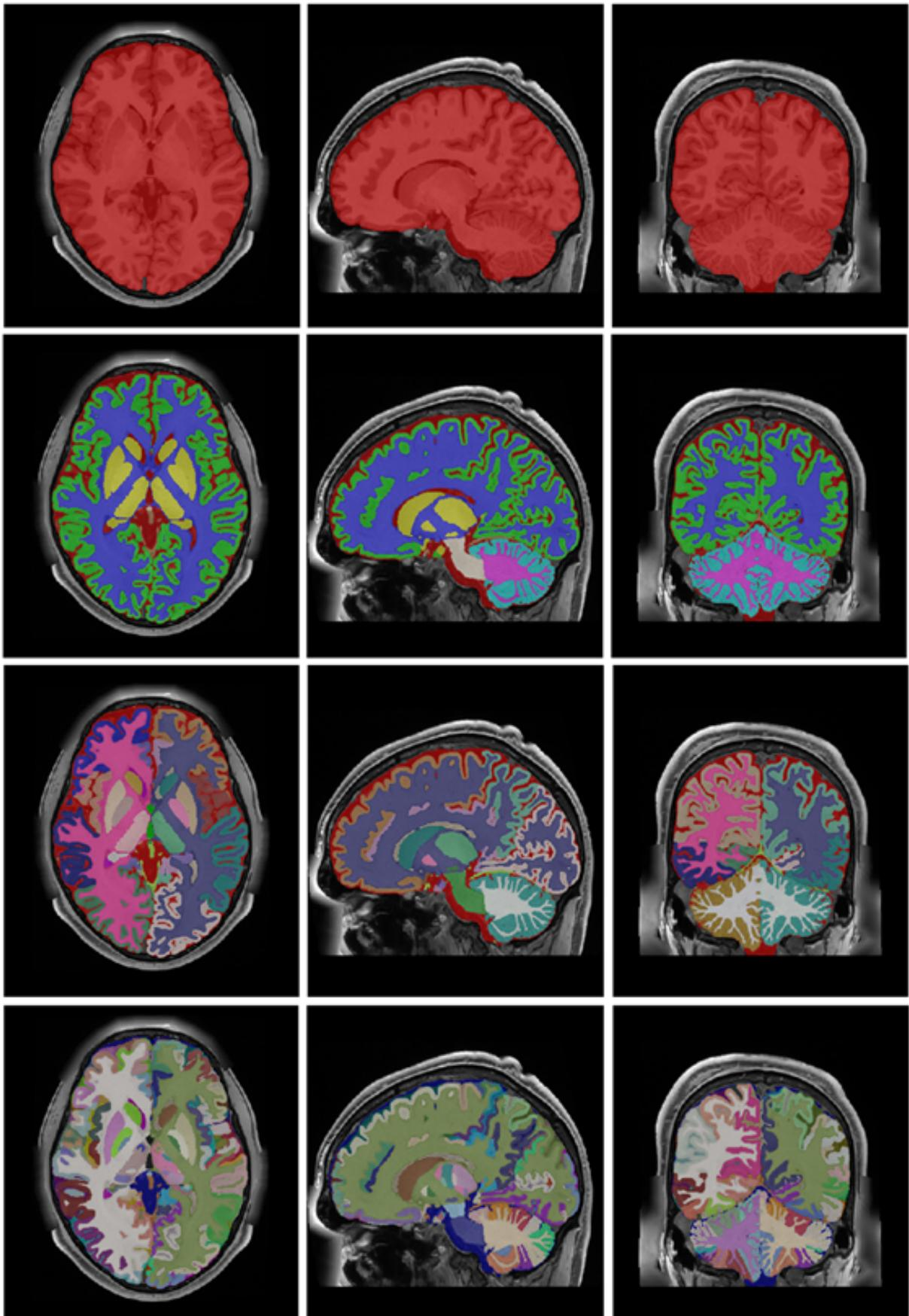

**Figure 11.** From Top to bottom: ICV (1 label), tissues (9 labels), structures (54 labels) and substructures (350 labels).

## Atlas construction

To build the atlas, the 75 T1w, T2w and WMn MRI at  $0.125 \text{ mm}^3$  resolution MNI152 space and their corresponding labels were used.

The initial reference image used for the template generation was the ICBM 2009b Nonlinear Asymmetric template. To create the T1w/T2w/WMn MRI templates, an iterative approach was employed. At each iteration, the T1w MRI underwent non-linear registration to the reference using the ANTS SyN algorithm<sup>27</sup> to estimate an invertible non-linear deformation field. To refine the reference image, the registered images were averaged, generating a new reference image at each step.

A total of 60 Iterations were performed for the template generation process. During the first 50 iterations, to reduce the computational complexity, the non-linear deformation fields were only generated at down-sampled scale levels (with a decimation factor of 16, 8, 4 and 2), by progressively increasing the resolution. In the last 10 iterations, the deformation fields were generated at both downsampled levels and full-scale. The template generation scripts used in this process are publicly available in the ANTS repository (<https://github.com/ANTsX/ANTS>).

The deformation fields obtained from the T1w MRI template construction were subsequently employed for the generation of the average T2w and WMn MRI templates, as well as for the creation of the atlas labels. A majority voting scheme was applied to all the registered label images to estimate the atlas labels at the different scales.

## Data Records

After the whole integration process, we generate the last version at multiple scales (substructure/structure/tissue/organ). Figure 12 shows the **holiAtlas** templates for T1w, T2w and WMn MRI and the corresponding labels. Label definitions and relations among different scales can be inspected in the appendix section. The generated holistic atlas jointly with the multiscale label definitions is publicly available through the following link: [https://volbrain.net/public/data/holiatlas\\_v1.0.zip](https://volbrain.net/public/data/holiatlas_v1.0.zip). The package contains several NIfTI files (.nii) with the volumes and their corresponding segmentations at different scales, and an Excel file describing each label and their relationship among scales.

Specifically, there are three files corresponding to the averaged anatomy for each modality (T1, T2 and WMn). Besides, there are 4 segmentation files including labels at different scales (intracranial cavity mask, tissue, structure and substructure). All the volumes are located at MNI152 space<sup>9</sup> ( $0.125 \text{ mm}^3$ ).



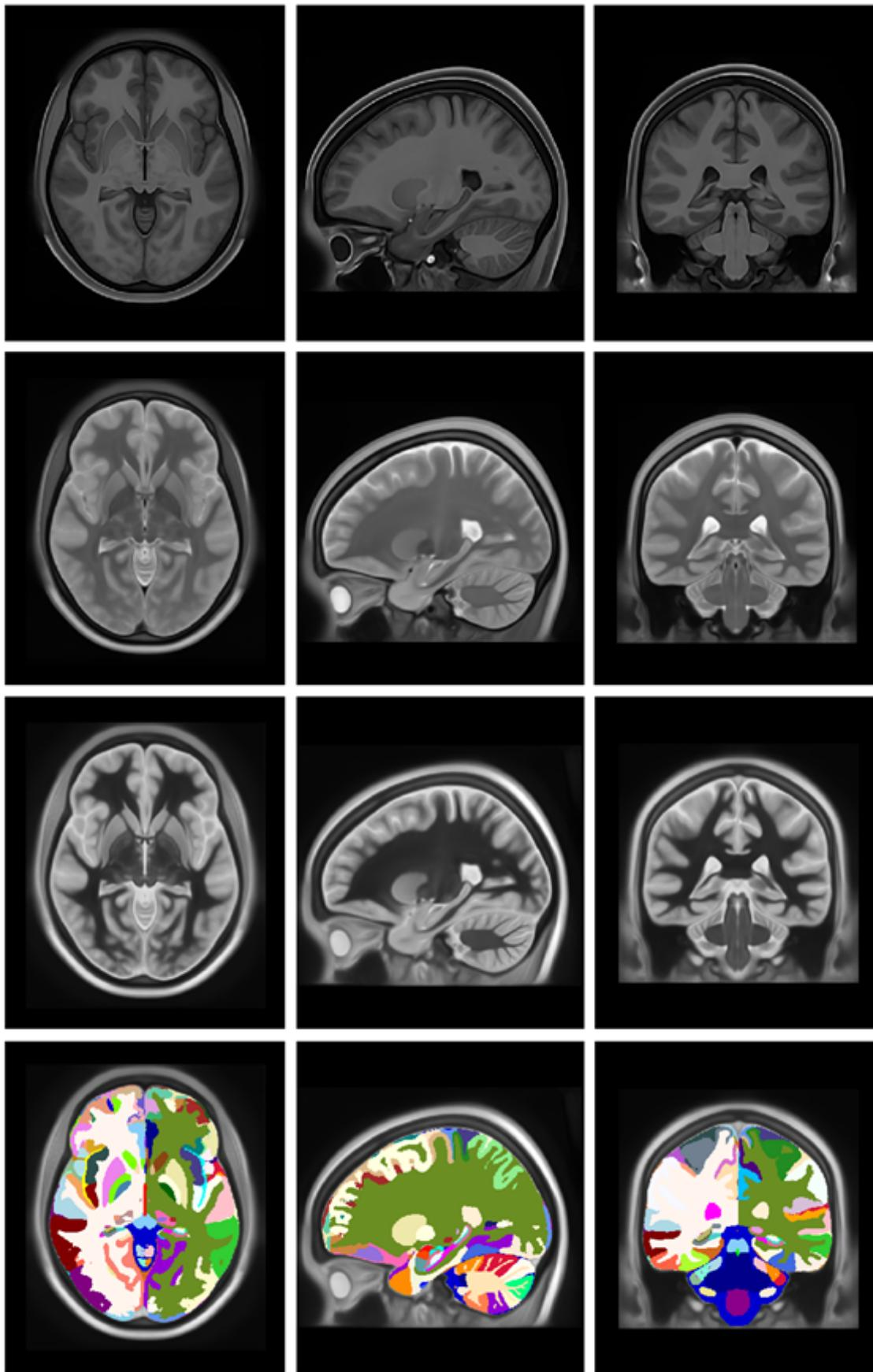

**Figure 12.** From Top to bottom: Average T1w MRI template, average T2w MRI template, average WMN MRI template and majority voting atlas labels at substructure resolution.

**holiAtlas** represents a comprehensive, multimodal, and ultra-high-resolution MRI-based atlas of the human brain anatomy. This atlas was constructed by fusing data from various local protocols with corresponding scales, resulting in a densely labeled protocol. The creation involved averaging images and segmentations from 75 healthy subjects, employing T1w, T2w, and WMn MRI contrasts at a  $0.125\text{ mm}^3$  resolution. This atlas offers a holistic view of the brain's anatomy at different levels and scales, providing a valuable resource for segmentation methods, research, and educational purposes.

The proposed atlas surpasses, most of the existing MRI-based brain atlases in resolution, providing detailed anatomical information. The conventional atlases, like the MNI152 Atlas, offers resolutions up to  $1\text{ mm}^3$ <sup>37</sup>, while **holiAtlas** achieves a significant leap to  $0.125\text{ mm}^3$ . This finer resolution enhances the precision of structural mapping and allows for a more specific exploration of brain architecture.

**holiAtlas**'s unique contribution lies in the integration of diverse delineation protocols from eight different software packages. This integration process includes correction steps, such as tissue error correction, to refine and enhance the accuracy of the labels. This approach not only synthesizes information from different sources but also rectifies systematic errors, providing a more reliable atlas.

The multimodal nature of the atlas, encompassing T1w, T2w, and WMn MRI contrasts, broadens its descriptive power as it offers a multiple view of the same organ. The **holiAtlas**'s multiscale label generation facilitates versatile usage, accommodating different research needs – from substructure to overall organ analysis. This versatility is critical for addressing various questions across neuroscience research.

Incorporating synthetic image synthesis techniques, such as generating WMn-like images using data from HCP1200, showcases the paper's innovative approach to overcoming data limitations. This technique expands the usability of the atlas by providing a complete set of contrasts even when not all contrasts are available in the original datasets. In the future we will add other synthetic modalities such as FLAIR or contrast enhanced T1.

During the creation of the atlas, which lasted nearly 3 years and employed the expertise of many people, we emphasize the importance of manual correction and quality control in the integration process. While automated methods are powerful, the inclusion of human expertise ensures the accuracy and reliability of the final atlas. The main issue was to fuse partial (e.g., focused on specific areas or defined at a specific scale) and incompatible (e.g., a given voxel can be assigned to different structures according to the used methods) protocols into a consistent and coherent protocol across scales to obtain the final holiBrain protocol. This iterative correction process enhances the atlas's validity for a broad range of applications.

Differently from other atlases, the proposed atlas is based on what you can actually see and measure in real in-vivo MR images instead of using histological images that although have an impressive resolution do not provide a direct match to the acquired MR images.

We believe that the increased resolution and label density of the proposed atlas will clearly boost the early detection of neurological diseases by focusing on substructure atrophies rather than structure atrophies which are more difficult to detect. For instance, the characteristic atrophy of the amygdala and the hippocampus in Alzheimer's disease<sup>49,50</sup> is due mainly to the volume reduction of the lateral and cortical amygdaloid nuclei<sup>51</sup>, and to neurodegeneration in the CA1 subfield<sup>52,53</sup>, and therefore the analysis at the substructure level is necessary. A similar situation in present Parkinson's disease, where a volume reduction is present in the hippocampus and putamen<sup>54</sup> or in the different clinical variants of frontotemporal dementia<sup>3</sup>. In summary, the high resolution and increased label density of the present atlas will facilitate the analysis of particular cases at the substructure level.

We acknowledge limitations of the proposed atlas. The fact that it is based on the fusion of automatic segmentations may raise doubts about its accuracy (despite our exhaustive QC process). However, manual segmentations have also their limitations. Systematic and random errors can be present in each case. However, modern medical image analysis software has a variability close to the inter-rater variability which somehow justifies the use of this approach<sup>41,55</sup>. Even in the case of systematic errors, if these errors systematically over or underestimate the volume of interest for healthy and diseased brains in the same manner the effect size induced by the disease can be effectively captured<sup>56</sup>.

## Technical Validation

The process of creation of the proposed atlas has been explained in detail in the methods section. To assess the quality of each step manual correction was performed using ITK-SNAP<sup>45</sup> by a trained expert. Each structure had its own responsible/s who ensured the quality and completion of the given structure.

## Usage Notes

The proposed atlas is publicly available at [https://volbrain.net/public/data/holiatlas\\_v1.0.zip](https://volbrain.net/public/data/holiatlas_v1.0.zip). The atlas can be freely used under the condition of a CC BY-NC-SA 4.0.

## Code Availability

All software used for pre-processing are based on publicly available tools. Specifically, the denoising, inhomogeneity correction and registration tools come from the public available ANTs<sup>27</sup> package. Moreover, the label fusion scripts based on MATLAB can be shared upon reasonable request.

## Acknowledgments

This work has been developed thanks to the project PID2020-118608RB-I00 (AEI/10.13039/501100011033) of the Ministerio de Ciencia e Innovacion de España. This work also benefited from the support of the projects DeepvolBrain, HoliBrain and FOLDDICO of the French National Research Agency (ANR-18-CE45-0013, ANR-23-CE45-0020-01 and ANR-20-CHIA-0027-01). Finally, this study received financial support from the French government in the framework of the University of Bordeaux's France 2030 program / RRI "IMPACT, the PEP'R StratifyAging and the IHU VBHI. Moreover, this project is supported by the Precision and global vascular brain health institute funded by the France 2030 investment plan as part of the IHU3 initiative (ANR-23-IAHU-0001).

## Author contributions statement

All the authors contributed to the creation of the proposed atlas as specified through the paper. The initial draft was written by JVM and the rest of the authors reviewed and edited the manuscript.

## Competing interests

The authors declare no competing interests.

## References

1. A. C. Evans, D. L. Collins, S. R. Mills, E. D. Brown, R. L. Kelly, and T. M. Peters. 3d statistical neuroanatomical models from 305 mri volumes. pages 1813–1817. Publ by IEEE, 1994.
2. Pierrick Coupé, Vincent Planche, Boris Mansencal, Reda A. Kamroui, Ismail Koubiyr, José V. Manjón, and Thomas Tournias. Lifespan neurodegeneration of the human brain in multiple sclerosis. *Human Brain Mapping*, 44:5602–5611, 12 2023.
3. Manjon JV Planche V, Mansencal B et al. Frontotemporal lobar degeneration neuroimaging initiative and the national alzheimer's coordinating center cohort. anatomical mri staging of frontotemporal dementia variants. *Alzheimer's Dement*, 19:3283–3294, 2023.

4. Vincent Planche, Boris Mansencal, José V. Manjon, Thomas Tourdias, Gwenaëlle Catheline, and Pierrick Coupé. Anatomical mri staging of frontotemporal dementia variants. *Alzheimer's & Dementia*, 19:3283–3294, 8 2023.
5. Vincent Planche, Boris Mansencal, Jose V. Manjon, Wassilios G. Meissner, Thomas Tourdias, and Pierrick Coupé. Staging of progressive supranuclear palsy-richardson syndrome using mri brain charts for the human lifespan. *Brain Communications*, 6, 3 2024.
6. J. (Jean) Talairach and Pierre. Tournoux. *Co-planar stereotaxic atlas of the human brain : 3-dimensional proportional system : an approach to cerebral imaging*. G. Thieme, 1988.
7. J. Mazziotta, A. Toga, A. Evans, P. Fox, J. Lancaster, K. Zilles, R. Woods, T. Paus, G. Simpson, B. Pike, C. Holmes, L. Collins, P. Thompson, D. MacDonald, M. Iacoboni, T. Schormann, K. Amunts, N. Palomero-Gallagher, S. Geyer, L. Parsons, K. Narr, N. Kabani, G. Le Goualher, D. Boomsma, T. Cannon, R. Kawashima, and B. Mazoyer. A probabilistic atlas and reference system for the human brain: International consortium for brain mapping (icbm). *Philosophical Transactions of the Royal Society of London. Series B*, 356:1293, 8 2001.
8. VS Fonov, AC Evans, RC McKinstry, CR Almlí, and DL Collins. Unbiased nonlinear average age-appropriate brain templates from birth to adulthood. *NeuroImage*, 47:S102, 7 2009.
9. Vladimir Fonov, Alan C. Evans, Kelly Botteron, C. Robert Almlí, Robert C. McKinstry, and D. Louis Collins. Unbiased average age-appropriate atlases for pediatric studies. *NeuroImage*, 54:313, 1 2011.
10. N. Tzourio-Mazoyer, B. Landeau, D. Papathanassiou, F. Crivello, O. Etard, N. Delcroix, B. Mazoyer, and M. Joliot. Automated anatomical labeling of activations in spm using a macroscopic anatomical parcellation of the mni mri single-subject brain. *NeuroImage*, 15:273–289, 2002.
11. Edmund T. Rolls, Marc Joliot, and Nathalie Tzourio-Mazoyer. Implementation of a new parcellation of the orbitofrontal cortex in the automated anatomical labeling atlas. *NeuroImage*, 122:1–5, 11 2015.
12. Edmund T. Rolls, Chu Chung Huang, Ching Po Lin, Jianfeng Feng, and Marc Joliot. Automated anatomical labelling atlas 3. *NeuroImage*, 206, 2 2020.
13. Lingzhong Fan, Hai Li, Junjie Zhuo, Yu Zhang, Jiaojian Wang, Liangfu Chen, Zhengyi Yang, Congying Chu, Sangma Xie, Angela R. Laird, Peter T. Fox, Simon B. Eickhoff, Chunshui Yu, and Tianzi Jiang. The human brainnetome atlas: A new brain atlas based on connectional architecture. *Cerebral cortex (New York, N.Y. : 1991)*, 26:3508–3526, 8 2016.
14. Rahul S. Desikan, Florent Ségonne, Bruce Fischl, Brian T. Quinn, Bradford C. Dickerson, Deborah Blacker, Randy L. Buckner, Anders M. Dale, R. Paul Maguire, Bradley T. Hyman, Marilyn S. Albert, and Ronald J. Killiany. An automated labeling system for subdividing the human cerebral cortex on mri scans into gyral based regions of interest. *NeuroImage*, 31:968–980, 7 2006.
15. Arno Klein, Satrajit S. Ghosh, Forrest S. Bao, Joachim Giard, Yrjö Häme, Eliezer Stavsky, Noah Lee, Brian Rossa, Martin Reuter, Elias Chaibub Neto, and Anisha Keshavan. Mindboggling morphometry of human brains. *PLOS Computational Biology*, 13:e1005350, 2 2017.
16. Michael J. Hawrylycz, Ed S. Lein, Angela L. Guillozet-Bongaarts, Elaine H. Shen, Lydia Ng, Jeremy A. Miller, Louie N. Van De Lagemaat, Kimberly A. Smith, Amanda Ebbert, Zackery L. Riley, Chris Abajian, Christian F. Beckmann, Amy Bernard, Darren Bertagnolli, Andrew F. Boe, Preston M. Cartagena, M. Mallar Chakravarty, Mike Chapin, Jimmy Chong, Rachel A. Dalley, Barry David Daly, Chinh Dang, Suvro Datta, Nick Dee, Tim A. Dolbeare, Vance Faber, David Feng, David R. Fowler, Jeff Goldy, Benjamin W. Gregor, Zeb Haradon, David R. Haynor, John G. Hohmann, Steve Horvath, Robert E. Howard, Andreas Jeromin, Jayson M. Jochim, Marty Kinnunen, Christopher Lau, Evan T. Lazarz, Changkyu Lee, Tracy A. Lemon, Ling Li, Yang Li, John A. Morris, Caroline C. Overly, Patrick D. Parker, Sheana E. Parry, Melissa Reding, Joshua J. Royall, Jay Schulkin, Pedro Adolfo Sequeira, Clifford R. Slaughterbeck, Simon C. Smith, Andy J. Sodt, Susan M. Sunkin, Beryl E. Swanson, Marquis P. Vawter, Derric Williams, Paul Wohnoutka, H. Ronald Zielke, Daniel H. Geschwind, Patrick R. Hof, Stephen M. Smith, Christof Koch, Seth G.N. Grant, and Allan R. Jones. An anatomically comprehensive atlas of the adult human brain transcriptome. *Nature* 2012 489:7416, 489:391–399, 9 2012.
17. Katrin Amunts, Claude Lepage, Louis Borgeat, Hartmut Mohlberg, Timo Dickscheid, Marc Étienne Rousseau, Sebastian Bludau, Pierre Louis Bazin, Lindsay B. Lewis, Ana Maria Oros-Peusquens, Nadim J. Shah, Thomas Lippert, Karl Zilles, and Alan C. Evans. Bigbrain: An ultrahigh-resolution 3d human brain model. *Science*, 340:1472–1475, 6 2013.
18. Katrin Amunts, Hartmut Mohlberg, Sebastian Bludau, and Karl Zilles. Jülich-brain: A 3d probabilistic atlas of the human brain's cytoarchitecture. *Science*, 369:988–992, 8 2020.

19. Dilbag Singh, Anmol Monga, Hector L. de Moura, Xiaoxia Zhang, Marcelo V.W. Zibetti, and Ravinder R. Regatte. Emerging trends in fast mri using deep-learning reconstruction on undersampled k-space data: A systematic review. *Bioengineering (Basel, Switzerland)*, 10, 9 2023.
20. James Grover, Paul Liu, Bin Dong, Shanshan Shan, Brendan Whelan, Paul Keall, and David E. J. Waddington. Super-resolution neural networks improve the spatiotemporal resolution of adaptive mri-guided radiation therapy. *Communications Medicine* 2024 4:1, 4:1–12, 4 2024.
21. Zhanxiong Wu, Xuanheng Chen, Sangma Xie, Jian Shen, and Yu Zeng. Super-resolution of brain mri images based on denoising diffusion probabilistic model. *Biomedical Signal Processing and Control*, 85:104901, 8 2023.
22. Mark M. Schira, Zoey J. Isherwood, Mustafa S. Kassem, Markus Barth, Thomas B. Shaw, Michelle M. Roberts, and George Paxinos. Humanbrainatlas: an in vivo mri dataset for detailed segmentations. *Brain structure & function*, 228:1849–1863, 11 2023.
23. Adrià Casamitjana, Matteo Mancini, Eleanor Robinson, Loïc Peter, Roberto Annunziata, Juri Althonayan, Shauna Crampsie, Emily Blackburn, Benjamin Billot, Alessia Atzeni, Oula Puonti, Yaël Balbastre, Peter Schmidt, James Hughes, Jean C Augustinack, Brian L Edlow, Lilla Zöllei, David L Thomas, Dorit Kliemann, Martina Bocchetta, Catherine Strand, Janice L Holton, Zane Jaunmuktane, and Juan Eugenio Iglesias. A next-generation, histological atlas of the human brain 2 and its application to automated brain mri segmentation 3 4.
24. 1200 subjects data release - connectome.
25. José V. Manjón, Pierrick Coupé, Luis Martí-Bonmatí, D. Louis Collins, and Montserrat Robles. Adaptive non-local means denoising of mr images with spatially varying noise levels. *Journal of Magnetic Resonance Imaging*, 31:192–203, 1 2010.
26. Nicholas J. Tustison, Brian B. Avants, Philip A. Cook, Yuanjie Zheng, Alexander Egan, Paul A. Yushkevich, and James C. Gee. N4itk: improved n3 bias correction. *IEEE transactions on medical imaging*, 29:1310–1320, 6 2010.
27. B. B. Avants, C. L. Epstein, M. Grossman, and J. C. Gee. Symmetric diffeomorphic image registration with cross-correlation: Evaluating automated labeling of elderly and neurodegenerative brain. *Medical Image Analysis*, 12:26–41, 2 2008.
28. J.V. Manjón, J. Tohka, G. García-Martí, et al. Robust mri brain tissue parameter estimation by multistage outlier rejection. *Magnetic Resonance in Medicine*, 59(4):866–873, 2008.
29. Salman U.H. Dar, Mahmut Yurt, Levent Karacan, Aykut Erdem, Erkut Erdem, and Tolga Cukur. Image synthesis in multi-contrast mri with conditional generative adversarial networks. *IEEE Transactions on Medical Imaging*, 38:2375–2388, 10 2019.
30. José V. Manjón, José E. Romero, and Pierrick Coupe. Deep learning based mri contrast synthesis using full volume prediction using full volume prediction. *Biomedical physics & engineering express*, 8, 1 2021.
31. José V. Manjón, Jose E. Romero, Roberto Vivo-Hernando, Gregorio Rubio-Navarro, María De la Iglesia-Vaya, Fernando Aparici-Robles, and Pierrick Coupé. Deep ice: A deep learning approach for mri intracranial cavity extraction. 1 2020.
32. José V. Manjón, José E. Romero, Roberto Vivo-Hernando, Gregorio Rubio, Fernando Aparici, Mariam de la Iglesia-Vaya, and Pierrick Coupé. vol2brain: A new online pipeline for whole brain mri analysis. *Frontiers in Neuroinformatics*, 16:862805, 5 2022.
33. Benjamin Billot, Martina Bocchetta, Emily Todd, Adrian V. Dalca, Jonathan D. Rohrer, and Juan Eugenio Iglesias. Automated segmentation of the hypothalamus and associated subunits in brain mri. *NeuroImage*, 223:117287, 12 2020.
34. J. F. Mangin, D. Rivièvre, A. Cachia, E. Duchesnay, Y. Cointepas, D. Papadopoulos-Orfanos, P. Scifo, T. Ochiai, F. Brunelle, and J. Régis. A framework to study the cortical folding patterns. *NeuroImage*, 23:S129–S138, 1 2004.
35. Matthieu Perrot, Denis Rivièvre, and Jean François Mangin. Cortical sulci recognition and spatial normalization. *Medical Image Analysis*, 15:529–550, 8 2011.
36. Denis Rivièvre, Yann Leprince, Nicole Labra, Nabil Vindas, Ophélie Foubet, Bastien Cagna, Kep Kee Loh, William Hopkins, Antoine Balzeau, Martial Mancip, Jessica Leenberg, Yann Cointepas, Olivier Coulon, and Jean François Mangin. Browsing multiple subjects when the atlas adaptation cannot be achieved via a warping strategy. *Frontiers in Neuroinformatics*, 16:803934, 3 2022.
37. Bruce Fischl and Anders M. Dale. Measuring the thickness of the human cerebral cortex from magnetic resonance images. *Proceedings of the National Academy of Sciences of the United States of America*, 97:11050–11055, 9 2000.

38. Juan Eugenio Iglesias, Koen Van Leemput, Priyanka Bhatt, Christen Casillas, Shubir Dutt, Norbert Schuff, Diana Truran-Sacrey, Adam Boxer, and Bruce Fischl. Bayesian segmentation of brainstem structures in mri. *NeuroImage*, 113:184–195, 6 2015.

39. Juan Eugenio Iglesias, Jean C. Augustinack, Khoa Nguyen, Christopher M. Player, Allison Player, Michelle Wright, Nicole Roy, Matthew P. Frosch, Ann C. McKee, Lawrence L. Wald, Bruce Fischl, and Koen Van Leemput. A computational atlas of the hippocampal formation using ex vivo, ultra-high resolution mri: Application to adaptive segmentation of in vivo mri. *NeuroImage*, 115:117–137, 7 2015.

40. José V. Manjón, Alexa Bertó, José E. Romero, Enrique Lanuza, Roberto Vivo-Hernando, Fernando Aparici-Robles, and Pierrick Coupe. pbrain: A novel pipeline for parkinson related brain structure segmentation. *NeuroImage. Clinical*, 25, 1 2020.

41. José E. Romero, Pierrick Coupé, and José V. Manjón. Hips: A new hippocampus subfield segmentation method. *NeuroImage*, 163:286–295, 12 2017.

42. Jason H. Su, Francis T. Thomas, Willard S. Kasoff, Thomas Tournias, Eun Young Choi, Brian K. Rutt, and Manojkumar Saranathan. Thalamus optimized multi atlas segmentation (thomas): fast, fully automated segmentation of thalamic nuclei from structural mri. *NeuroImage*, 194:272–282, 7 2019.

43. Jose E. Romero, Pierrick Coupé, Rémi Giraud, Vinh Thong Ta, Vladimir Fonov, Min Tae M. Park, M. Mallar Chakravarty, Aristotle N. Voineskos, and Jose V. Manjón. Ceres: A new cerebellum lobule segmentation method. *NeuroImage*, 147:916–924, 2 2017.

44. Olaf Ronneberger, Philipp Fischer, and Thomas Brox. U-net: Convolutional networks for biomedical image segmentation. *Lecture Notes in Computer Science (including subseries Lecture Notes in Artificial Intelligence and Lecture Notes in Bioinformatics)*, 9351:234–241, 2015.

45. Paul A. Yushkevich, Joseph Piven, Heather Cody Hazlett, Rachel Gimpel Smith, Sean Ho, James C. Gee, and Guido Gerig. User-guided 3d active contour segmentation of anatomical structures: Significantly improved efficiency and reliability. *NeuroImage*, 31:1116–1128, 7 2006.

46. Julie L. Winterburn, Jens C. Pruessner, Sofia Chavez, Mark M. Schira, Nancy J. Lobaugh, Aristotle N. Voineskos, and M. Mallar Chakravarty. A novel in vivo atlas of human hippocampal subfields using high-resolution 3 t magnetic resonance imaging. *NeuroImage*, 74:254–265, 7 2013.

47. Marina Ruiz-Perez, Sergio Morell-Ortega, Marien Gadea, Roberto Vivo-Hernando, Gregorio Rubio, Fernando Aparici, Mariam de la Iglesia-Vaya, Thomas Tournias, Pierrick Coupé, José V Manjón, and Marina Ruiz. Deepthalamus: A novel deep learning method for automatic segmentation of brain thalamic nuclei from multimodal ultra-high resolution mri. 1 2024.

48. Sergio Morell-Ortega, Marina Ruiz-Perez, Marien Gadea, Roberto Vivo-Hernando, Gregorio Rubio, Fernando Aparici, Maria de la Iglesia-Vaya, Gwenaelle Catheline, Pierrick Coupé, and José V. Manjón. Deepceres: A deep learning method for cerebellar lobule segmentation using ultra-high resolution multimodal mri. 1 2024.

49. Pierrick Coupé, José Vicente Manjón, Enrique Lanuza, and Gwenaelle Catheline. Lifespan changes of the human brain in alzheimer's disease. *Scientific Reports* 2019 9:1, 9:1–12, 3 2019.

50. Vincent Planche, Jose V. Manjon, Boris Mansencal, Enrique Lanuza, Thomas Tournias, Gwenaelle Catheline, and Pierrick Coupe. Structural progression of alzheimer's disease over decades: the mri staging scheme. *Brain Communications*, 4, 5 2022.

51. Melania Gonzalez-Rodriguez, Sandra Villar-Conde, Veronica Astillero-Lopez, Patricia Villanueva-Anguita, Isabel Ubeda-Banon, Alicia Flores-Cuadrado, Alino Martinez-Marcos, and Daniel Saiz-Sanchez. Human amygdala involvement in alzheimer's disease revealed by stereological and dia-pasef analysis. *Brain Pathology*, 33:e13180, 9 2023.

52. M. J. West, C. H. Kawas, L. J. Martin, and J. C. Troncoso. The ca1 region of the human hippocampus is a hot spot in alzheimer's disease. *Annals of the New York Academy of Sciences*, 908:255–259, 2000.

53. Jillian J. Kril, John Hodges, and Glenda Halliday. Relationship between hippocampal volume and ca1 neuron loss in brains of humans with and without alzheimer's disease. *Neuroscience Letters*, 361:9–12, 5 2004.

54. Jared J. Tanner, Nikolaus R. McFarland, and Catherine C. Price. Striatal and hippocampal atrophy in idiopathic parkinson's disease patients without dementia: A morphometric analysis. *Frontiers in neurology*, 8, 4 2017.

55. Pierrick Coupé, Boris Mansencal, Michaël Clément, Rémi Giraud, Baudouin Denis de Senneville, Vinh Thong Ta, Vincent Lepetit, and José V. Manjón. Assembynet: A large ensemble of cnns for 3d whole brain mri segmentation. *NeuroImage*, 219:117026, 10 2020.

56. Nicholas J. Tustison, Philip A. Cook, Arno Klein, Gang Song, Sandhitsu R. Das, Jeffrey T. Duda, Benjamin M. Kandel, Niels van Strien, James R. Stone, James C. Gee, and Brian B. Avants. Large-scale evaluation of ants and freesurfer cortical thickness measurements. *NeuroImage*, 99:166–179, 10 2014.