

Improving Radiology Report Conciseness and Structure via Local Large Language Models

Iryna Hartsock¹, Cyrillo Araujo², Les Folio³, and Ghulam Rasool¹

¹Department of Machine Learning, H. Lee Moffitt Cancer Center & Research Institute, Tampa, FL, USA

²Department of Diagnostic Imaging & Interventional Radiology, H. Lee Moffitt Cancer Center & Research Institute, Tampa, FL, USA

³Department of Radiology, James A. Haley VA Hospital, Tampa, FL, USA

Abstract

Radiology reports are often lengthy and unstructured, posing challenges for referring physicians to quickly identify critical imaging findings while increasing risk of missed information. This retrospective study aimed to enhance radiology reports by making them concise and well-structured, with findings organized by relevant organs. To achieve this, we utilized private large language models (LLMs) deployed locally within our institution's firewall, ensuring data security and minimizing computational costs. Using a dataset of 814 radiology reports from seven board-certified body radiologists at Moffitt Cancer Center, we tested five prompting strategies within the LangChain framework. After evaluating several models, the Mixtral LLM demonstrated superior adherence to formatting requirements compared to alternatives like Llama. The optimal strategy involved condensing reports first and then applying structured formatting based on specific instructions, reducing verbosity while improving clarity. Across all radiologists and reports, the Mixtral LLM reduced redundant word counts by more than 53%. These findings highlight the potential of locally deployed, open-source LLMs to streamline radiology reporting. By generating concise, well-structured reports, these models enhance information retrieval and better meet the needs of referring physicians, ultimately improving clinical workflows.

Keywords: radiology reports, large language models, conciseness, structure

Introduction

A significant challenge in radiology reporting is that reports tend to be overly verbose and poorly structured, making it difficult for referring physicians to discern crucial findings and potentially overlooking important information [1, 2]. Implementing structured (templated) reporting methods provides a viable solution, enabling physicians to access relevant information efficiently [3–5]. Imaging findings can be structured in various ways, such as organizing them from head-to-toe, prioritizing from the most critical to the least important, and/or itemizing them by specific organs [6, 7]. Removing redundancies, unnecessary words, and phrases from a radiology report without compromising its meaning further enhances interpretation efficiency [8, 9]. Ultimately, well-structured and concise radiology reporting is not just about documentation; it is crucial for delivering high-quality healthcare [2, 3, 10].

In recent years, numerous studies have explored using large language models (LLMs) to improve the readability of radiology reports [11–14]. LLMs are powerful artificial intelligence (AI) models capable of analyzing and generating human-like natural language [15–19]. For instance, Adams et al. employed Generative Pre-trained Transformer 4 (GPT-4) to transform 170 free-text CT and MRI reports into structured formats by selecting the best templates from a predefined list, achieving successful conversions for all reports [11]. Jeblick et al.

used ChatGPT to simplify radiology reports suitable for a child's understanding [12]. While 15 radiologists generally found the simplified reports to be factually accurate and not harmful, some noted errors and overlooked details. Additionally, Mallio et al. demonstrated the efficacy of ChatGPT-3.5 Turbo and GPT-4 models in reducing the verbosity of radiology reports [13]. However, a key limitation of these three studies is the use of application programming interfaces (APIs) or LLMs provided as a service on the Internet, which often involves sharing data with third parties or using synthetically-generated radiology reports [11–13]. Using external LLMs raises concerns regarding data privacy, security, adherence to regulations such as the Health Insurance Portability and Accountability Act (HIPAA), and growing usage costs [20, 21].

In our IRB-approved study, we run state-of-the-art LLMs such as Mixtral [15], Mistral [16], and Llama 3 [18] locally on a Windows Desktop computer equipped with an ordinary graphical processing unit (GPU), i.e., RTX 3060 with 12 Gig VRAM. This approach ensures that patient data remains within our healthcare institution’s secure infrastructure, minimizing the risk of unauthorized access and eliminating reliance on costly cloud-based LLM services. Our findings demonstrate that locally deployed LLMs can significantly enhance radiology reports by making them concise and well-structured, all while maintaining data privacy and incurring minimal computational costs.

Materials and Methods

Radiology Reports

In this retrospective quality improvement study, the IRB waived the requirement for informed consent from the participating radiologists and patients. We analyzed 814 radiology reports dictated by seven board-certified body radiologists at our Cancer Center between 2023 and 2024. These reports were based on CT exams of the chest, abdomen, and pelvis in patients with various cancers. Each report comprised two standard sections: “Findings,” which detailed medical observations, and “Impressions,” which summarized key findings. Report lengths ranged from 182 to 981 words, with a mean of 372 words and a median of 344 words. Although most reports were organized by organs, variations in radiologists’ writing styles resulted in inconsistent formatting and significant variations in the structure. To ensure patient confidentiality, all reports were fully de-identified before analysis.

Large Language Models (LLMs)

The study employed the Mixtral 8x7B LLM, which utilizes a sparse mixture-of-experts (SMoE) architecture with a total of 56 billion parameters (i.e., eight experts, each with approximately 7B parameters) [15]. For efficiency, we used pre-existing 6Q quantized weights of Mixtral. In the Mixtral architecture, each layer incorporates eight distinct feedforward expert blocks. During inference, based on the specific characteristics of each token, two out of these eight experts are selected to process the input, and thus, only 14B parameters are active during inference. Mixtral benefits from a substantially large context window of 32,768 tokens and was pre-trained on multilingual data extracted from the open web [15]. Mixtral was selected over other LLMs, including Mistral 7B [16] and Llama 3 8B [18], due to its superior adherence to a specific output formatting requirement compared to other LLMs. All LLMs were run locally behind a secure firewall using the Ollama framework to ensure data security and privacy [22]. The temperature of the LLMs was set to zero to reduce randomness and ensure more consistent outputs. The LLMs were downloaded from the Ollama store and were not fine-tuned or updated in any manner.

Prompt Engineering

We utilized the LangChain library to prompt LLMs programmatically [23]. Each radiology report underwent one or two calls to the LLM, depending on the prompting strategy, to ensure both structure and conciseness. The order of these steps varied across the strategies. The prompts were developed iteratively in collaboration with board-certified radiologists to align closely with clinical workflows. They included instructions to remove redundant and non-meaningful words and phrases, such as “there is,” “of the,” “within the,” “visualized,” “measures,” “approximately,” “the patient,” and “at this time,” among others. A standardized template (depicted in Fig. 1) was used across all strategies, designed with input from a radiologist to ensure uniformity and clinical relevance.

The five prompting strategies described below, were refined to balance conciseness and clarity while adhering to the standardized structure:

1. **Structure [S]**: This approach used a single prompt to organize the radiology report into the predefined template (see Supplementary Fig. 1).
2. **Structure » Conciseness [S » C]**: Reports were first structured using the predefined format via one prompt. A second prompt was then used to refine the structured output, enhancing conciseness while preserving the structure (Supplementary Fig. 2).
3. **Conciseness » Structure [C » S]**: In this strategy, the LLM first condensed the report and then organized the concise content into a predefined structure. This required two calls to the LLM (Supplementary Fig. 3).
4. **Structure + Conciseness [S + C]**: This method combined structure and conciseness in a single prompt, instructing the LLM to address both aspects simultaneously (Supplementary Fig. 4).
5. **Structure + Conciseness (F, I) [S + C (F, I)]**: This strategy involved separate prompts for the “Findings” and “Impressions” sections. Each prompt focused on structuring and condensing its respective section (Supplementary Fig. 5).

Occasionally, LLMs failed to adhere to the required format, causing the Python program to terminate unexpectedly. To mitigate this, we incorporated an 'OutputFixingParser,' which allowed the LLM a second attempt to correct formatting errors. The parser resubmitted the output alongside the original instructions, ensuring better adherence to the desired structure. The source code is available in our GitHub repository: <https://github.com/lab-rasool/Radiology-reporting-with-LLMs>.

Evaluation Using Word Count and Conciseness Score

The word count of radiology reports may serve as a fundamental metric for evaluating their verbosity and efficiency. A high word count may indicate excessive use of redundant or unnecessary language, potentially hindering readability and delaying the identification of key findings. Conversely, a very low word count might suggest the omission of essential clinical details, which could compromise diagnostic accuracy. By examining word count, we gain insight into the overall length of reports, allowing for comparisons between original and processed versions.

To complement word count analysis, we calculate a *conciseness score*, which quantifies the percentage reduction in word count after processing by LLMs. This score reflects the LLM’s ability to streamline reports while maintaining their informational integrity. The conciseness score is computed using the following formula:

$$\text{Conciseness score} = \frac{\text{Word count in LLM generated report}}{\text{Word count in original report}} \times 100\%.$$

A conciseness score near 100% indicates minimal modification to the original report, with few or no words removed. A lower conciseness score suggests a significant reduction in verbosity, implying that the original report was less concise and required substantial editing by the LLM. Conversely, a score above 100% occurs when the LLM introduces additional words, resulting in a lengthened report rather than a condensed one.

Together, word count and conciseness score provide complementary insights. Word count alone captures the absolute length of reports, while the conciseness score highlights the efficiency of the LLM in reducing unnecessary content. However, it is important to note that neither metric fully addresses the clinical relevance of the content. Essential details may increase word count but are crucial for ensuring diagnostic utility. Additionally, variations in prompts or LLMs may result in different word counts and conciseness scores for the same report, reflecting differences in processing strategies and adherence to formatting instructions. We acknowledge that conciseness and word count may not be the only useful metrics; the comprehensibility of the radiology report on the part of referring providers and/or patients is also important.

Results

LLMs Formatting and Processing Errors

Two types of formatting errors were observed during the processing of radiology reports by the LLMs: (1) *Failure to structure reports* - the LLM did not organize reports into the predefined format (Fig. 1) after two attempts, and (2) *Impression list generation errors* - The LLM generated impressions as a sequence of individual letters followed by new lines instead of complete impressions in bullet points or paragraphs. This led to excessively long reports with a word count of more than the original report. Reports with such errors were excluded from further analysis. Formatting issues were often specific to particular prompting methods, allowing selective exclusion of affected cases.

As shown in Table 1, the [S + C (F, I)] strategy demonstrated the best performance, with only 23 reports (2.8%) having formatting errors. By using separate prompts for the “Findings” and “Impressions” sections, this strategy minimized errors. Conversely, the [S » C] strategy had the highest error rate, with 181 reports (22.3%) affected. This is likely due to the compounding of errors from its chained prompts, where each prompt enforces the LLM to follow formatting instructions. Other prompting strategies encountered formatting errors in 58 to 88 reports (7-11%).

Among the LLMs tested, Mixtral exhibited the lowest rate of formatting errors. For example, in the [C » S] strategy, Mixtral produced errors in 88 reports (10.8%), compared to 107 reports (13.1%) for Mistral 7B and 726 reports (89.2%) for Llama 3 8B. These results underscore Mixtral’s robustness in adhering to formatting instructions.

As summarized in Table 2, reports with conciseness scores exceeding 100% (indicating longer LLM-generated reports) were relatively rare. The [S + C (F, I)] strategy had the highest occurrence of such cases, with 36 reports (4.4%). The [C » S] strategy had no reports exceeding 100%, indicating strong adherence to instructions. Reports with scores above 100% often resulted from the LLM over-listing findings, particularly in the “Impressions” section (Fig. 5B–D).

Performance of the [C » S] Prompting Strategy

To evaluate the effectiveness of the Mixtral LLM in improving radiology reports, we used the [C » S] prompting strategy as a representative example, as it well adhered to formatting instructions. This strategy focuses on condensing reports first, followed by organizing the concise content into a predefined structure. Fig. 2 highlights the performance of the [C » S] strategy by comparing word counts of the original and LLM-processed reports across multiple radiologists. The first subplot presents the overall average word count, with error bars representing one standard deviation. Subsequent subplots showcase word count comparisons for 15 randomly selected reports per radiologist, emphasizing the variability in length reduction achieved. The results show that the [C » S] strategy consistently reduced word counts across all radiologists. Before LLM processing, the average word count ranged from 225.92 to 509.91, reflecting significant variability in initial verbosity across radiologists. After LLM processing, the average word count was significantly reduced, ranging from 136.75 to 178.45, demonstrating the strategy’s ability to condense reports effectively. Standard deviations also decreased after processing, indicating improved consistency in report length. For instance, for radiologist 1, the standard deviation reduced from 161.08 (before) to 62.85 (after) and for radiologist 3, the standard deviation reduced from 110.46 (before) to 53.87 (after).

These reductions highlight the robustness of the [C » S] strategy in standardizing reports and managing diverse writing styles. Although minor variations in word count reductions were observed among radiologists, these differences align with their original reporting styles and verbosity. However, it should be noted that the reduction in word count does not necessarily imply retention of critical clinical information.

Comparison of Prompting Strategies for Enhancing Report Conciseness

We evaluated the performance of five prompting strategies, [S], [S » C], [C » S], [S + C], and [S + C (F, I)], to assess their effectiveness in improving radiology report conciseness. Each strategy was designed to balance reducing verbosity with adhering to a standardized structure. Outputs with conciseness scores over 100% were excluded from this analysis. Fig. 3 illustrates the distribution of conciseness scores (%) for LLM-processed reports across radiologists for the five strategies. Each box plot represents the median, interquartile range,

and variability of scores for a specific strategy grouped by radiologists. This visualization highlights how both the prompting strategy and individual reporting styles influence the LLM's performance. The figure reveals consistent trends in concise report writing among radiologists, with radiologist 1 producing the least concise reports and radiologist 7 the most concise, regardless of the prompting method.

Similarly, Fig. 4 provides box plots for each radiologist, showing the distribution of conciseness scores (%) across the strategies. The effect of prompt strategies on the conciseness scores was radiologist-dependent, as reflected in their median values. Across the seven radiologists, the choice of prompt strategy had a notable impact on conciseness scores. For all radiologists, the [S » C] strategy resulted in the lowest median conciseness scores. The [S » C] strategy also generally exhibited lower variability in scores, as measured by the interquartile range (IQR), compared to the other strategies, indicating more stable performance across radiologists.

The non-parametric Kruskal-Wallis test for each radiologist yielded p-values < 0.001 , indicating significant differences in conciseness scores across strategies. To further analyze these differences, we conducted Dunn's test with a Bonferroni correction of 70 for pairwise comparisons, highlighting results below the 0.05 significance threshold in Fig. 4. It confirmed that the [S » C] approach demonstrated statistically significantly lower conciseness scores compared to the other strategies, while the remaining strategies exhibited no significant differences in overall performance. However, while the lower conciseness scores of the [S » C] approach are desirable, they come with a higher likelihood of omitting critical clinical information.

Streamlining an Unstructured Radiology Report: A Representative Case Study

To evaluate the Mixtral LLM's ability to structure and condense unstructured radiology reports, we applied it to an example case (Fig. 5A). Using five distinct prompting strategies, the LLM generated structured and concise reports (Fig. 5B–F), reducing the word count from 388 to between 190 and 242 words depending on the strategy. Among these, the [S] prompting approach, which focused solely on formatting, produced the least condensed report. In contrast, the [C » S] and [S + C (F, I)] approaches generated the most concise outputs.

Significant variations were observed in how Mixtral handled the “Impressions” section. The [C » S] and [S + C (F, I)] strategies adhered to instructions by directly condensing content from the “Impressions” section. However, other strategies relied more heavily on the “Findings” section to generate “Impressions,” deviating from the intended focus.

While Mixtral generally processed the “Findings” section consistently, discrepancies were noted. For example, when instructed to classify findings as “Unremarkable” for normal and “None” for absent, Mixtral occasionally misclassified findings. As shown in Fig. 5B, E–F, the model incorrectly reported no findings for the hepatobiliary system and adrenals, likely due to oversight or misclassification. Additionally, Mixtral sometimes attributed the same clinical findings to multiple organs. For instance, “general osteopenia with moderate degenerative changes in the thoracic and lumbar spine” was incorrectly listed under abdominal, pelvic, and soft tissue findings (Fig. 3E). Other misplacements included findings relevant to the mediastinum being categorized as general chest findings.

Discussion

This study demonstrates the potential of locally deployed LLMs to enhance the conciseness and structure of radiology reports. Using a standard Windows desktop with a GeForce RTX 3060 GPU (12 GB VRAM), we evaluated state-of-the-art open-source LLMs, including Mixtral, Mistral, and Llama. Among these, the Mixtral LLM emerged as the most reliable due to its lower rate of formatting errors and superior adherence to prompt instructions. To our knowledge, this is one of the first studies exploring the use of LLMs in private, resource-constrained environments for radiology reporting, emphasizing their feasibility for improving clinical workflows while ensuring data security.

Our definition of “structured reports” refers to reports organized into templated formats by organ systems, differing from the ACR RADS definition that includes detailed management recommendations and category-specific modules. The Mixtral LLM was evaluated across five prompting strategies. The [S » C] approach

produced the most concise report but resulted in the highest number of formatting errors. While the [C » S] strategy generally produced less concise reports than the [S » C] approach, it proved to be more effective overall due to its better adherence to formatting instructions and zero 'Impression' generation errors. The [C » S] method first condensed the reports, reducing verbosity, and then applied a structured format, minimizing the risk of omitting critical clinical details. The [S + C (F, I)] approach, which focused on separately structuring the “Findings” and “Impressions” sections, also performed well in reducing formatting errors. These findings highlight that tailoring prompt strategies can significantly improve the accuracy and reliability of LLM-generated outputs.

We used two primary metrics to evaluate LLM performance: (1) the word count, which assessed verbosity by comparing the report lengths before and after processing, and (2) the conciseness score, which quantified the percentage reduction in word count while preserving essential information. These metrics provided valuable insights into the efficiency of LLMs in reducing redundancy and structuring information. However, they also underscored the importance of balancing brevity with clinical relevance. Certain phrases or details, while increasing word count, are essential for diagnostic clarity. Overemphasis on conciseness might compromise the report’s utility. Therefore, these metrics should be supplemented with qualitative assessments of clinical accuracy.

This study builds upon prior research that has explored the use of LLMs for radiology reporting. For instance, Adams et al. demonstrated the feasibility of using GPT-4 to transform free-text reports into structured formats, while Jeblick et al. utilized ChatGPT to simplify reports for lay audiences [11, 12]. Unlike these studies, which relied on API-based LLMs, our approach emphasized local deployment, ensuring patient data security and cost-effectiveness. By using real clinical data instead of synthetic datasets, our study addresses a critical gap in the practical application of LLMs in healthcare settings.

The findings have significant implications for radiology workflows. Locally deployed LLMs, such as Mixtral, offer a cost-effective and secure alternative to cloud-based models, addressing data privacy concerns and compliance with HIPAA. By producing concise, well-structured reports, these models can improve communication between radiologists and referring physicians, enabling faster identification of critical findings and enhancing patient care. Additionally, the conciseness and structure provided by these models can serve as training tools for radiology residents, fostering clarity and precision in reporting.

While the results are promising, several limitations warrant consideration. First, despite Mixtral's robust performance, formatting errors were observed in 23 to 181 reports across prompting strategies. These errors were more frequent in multi-step strategies like [S » C], which compounded minor deviations across prompts. The LLM occasionally marked findings for specific organs, such as the hepatobiliary system and adrenals, as “None,” particularly in unremarkable cases. These issues, though less common with [C » S], highlight areas for improvement in classification accuracy. In 61 instances, LLM-processed reports exceeded the original length, contrary to the goal of conciseness. These cases often involved overlisting findings, particularly in the “Impressions” section. The study was limited to radiology reports for CT scans of the chest, abdomen, and pelvis, and the findings may not generalize to other medical domains or report types. While prompt engineering was sufficient for this study, the lack of fine-tuning limited the model's ability to adapt to specific clinical nuances.

To address the limitations and expand upon these findings, future efforts could focus on fine-tuning LLMs using domain-specific datasets to enhance their ability to handle complex clinical findings and reduce misclassifications. Expanding the dataset to include reports from other imaging modalities, such as MRI and ultrasound, as well as reports from other clinical domains, would further improve generalizability. Iterative feedback from radiologists could be leveraged to refine prompts and outputs, thereby enhancing accuracy and usability. Additionally, deploying LLMs in larger healthcare systems and diverse workflows would provide valuable insights into their scalability and broader applicability. Finally, a direct comparison between locally deployed LLMs and API-based alternatives could help elucidate trade-offs in performance, cost, and privacy, guiding informed decisions for clinical adoption.

Conclusion

This study demonstrates the potential of locally deployed LLMs, particularly the Mixtral model, to streamline radiology reporting by generating concise and well-structured outputs. Among the prompting strategies evaluated, the [C » S] approach emerged as the most effective, achieving significant reductions in verbosity while maintaining clinical accuracy and structural adherence. These findings highlight the feasibility of using LLMs in resource-constrained and privacy-sensitive environments, providing a secure, cost-effective alternative to cloud-based models. The application of LLMs to radiology reporting addresses key challenges in clinical workflows, including inconsistent formatting and overly verbose reports, which can hinder the quick identification of critical findings by referring physicians. By improving clarity and consistency, these models have the potential to enhance communication, expedite patient care, and support training for radiology residents. Despite its strengths, this study also identified limitations, such as occasional formatting errors, misclassifications, and the need for further generalizability across other clinical domains.

<p>FINDINGS:</p> <p><i>Lines/tubes/devices:</i></p> <p>CHEST:</p> <p><i>Lower neck/Thyroid:</i></p> <p><i>Mediastinum:</i></p> <p><i>Lungs/Pleural spaces:</i></p> <p><i>Other:</i></p> <p>ABDOMEN AND PELVIS:</p> <p><i>Hepatobiliary system:</i></p> <p><i>Spleen:</i></p> <p><i>Pancreas:</i></p> <p><i>Adrenals:</i></p> <p><i>Kidneys/Ureters:</i></p> <p><i>GI tract:</i></p> <p><i>Peritoneum/Mesentery, Retroperitoneum, Vasculature, and nodes:</i></p> <p><i>Reproductive organs:</i></p> <p><i>Bladder:</i></p> <p><i>Other:</i></p> <p>BONES AND SOFT TISSUES:</p> <p>IMPRESSIONS:</p> <p>1.</p> <p>2.</p> <p>...</p>

Figure 1: The structure of a radiology report, with organs and sub-organs ordered from head to toe, makes it intuitive and predictable for readers to locate the necessary information quickly. All five prompts proposed in this study use this structure as a template for the LLMs to follow when processing radiology reports. Thus, regardless of which radiologist writes the initial report, the LLM should generate a radiology report that adheres to this structured format.

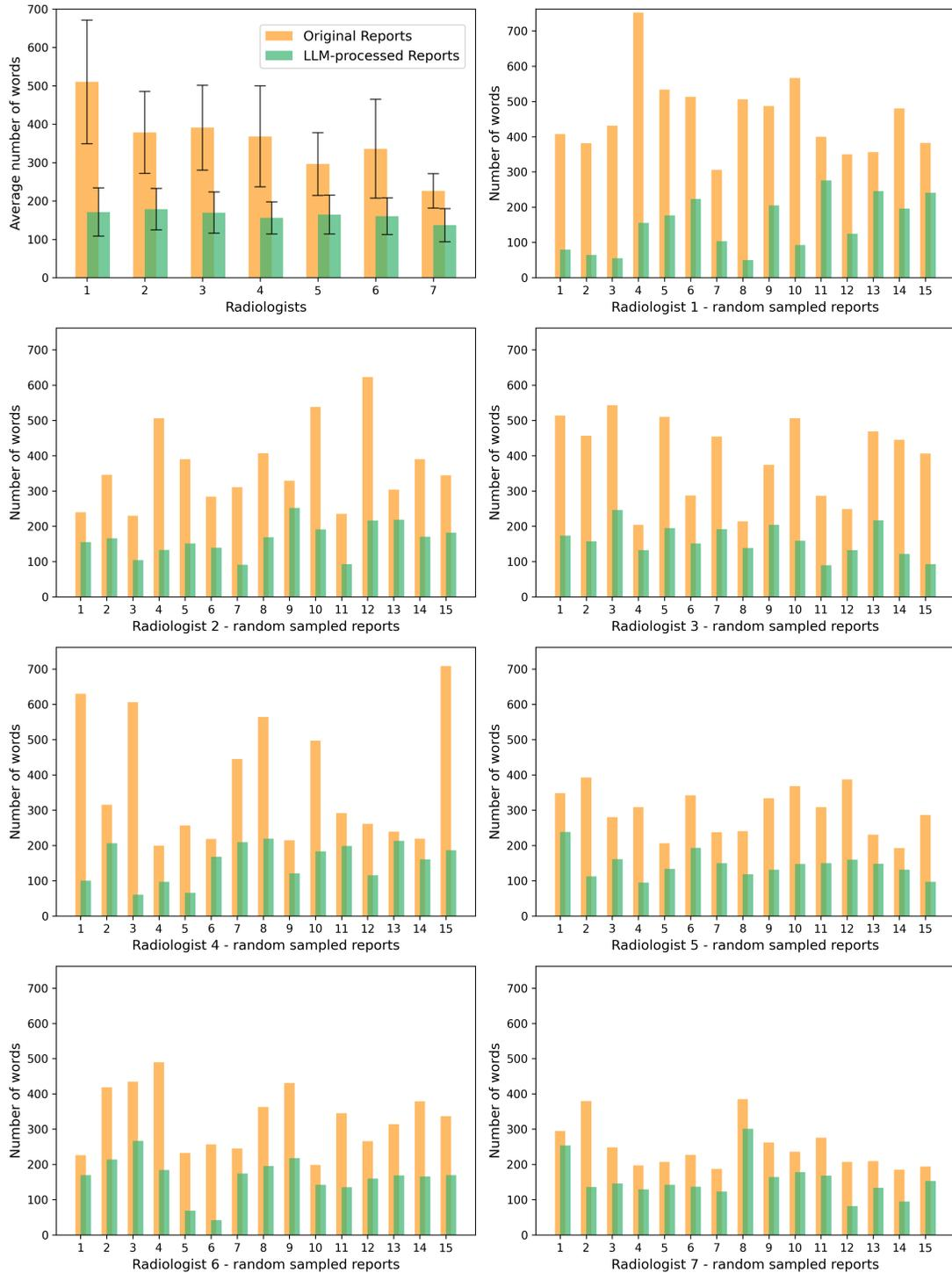

Figure 2: Comparison of word counts between original radiology reports and LLM-processed reports using the Conciseness » Structure prompt strategy. The first subplot (top-left) displays the average word counts for original reports (orange) and LLM-processed reports (green) across all radiologists, with error bars representing one standard deviation. Each subsequent subplot represents a specific radiologist, showing the word counts for 15 randomly sampled reports, highlighting the variability and reduction in report length achieved by the LLM-processed reports. Radiologists are denoted by their respective indices, and the x-axis indicates the sampled reports.

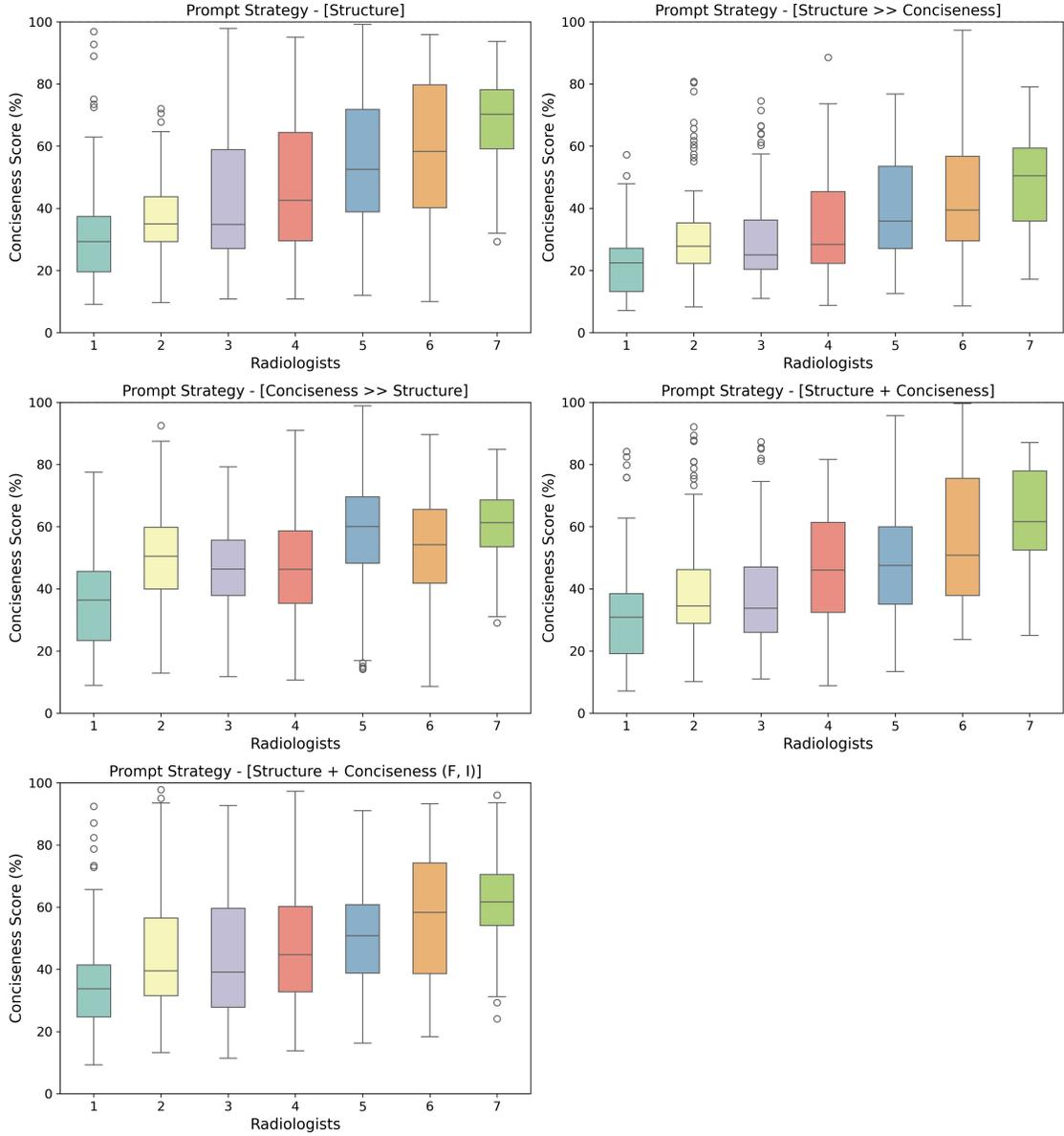

Figure 3: Box plots showing the conciseness scores (%) of LLM-processed radiology reports for five prompting strategies: [Structure], [Structure » Conciseness], [Conciseness » Structure], [Structure + Conciseness], and [Structure + Conciseness (F, I)]. Each subplot represents the performance of a specific prompting strategy across reports generated by seven radiologists. Variability in median scores and interquartile ranges highlights the influence of prompting strategy and radiologist-specific factors on LLM performance.

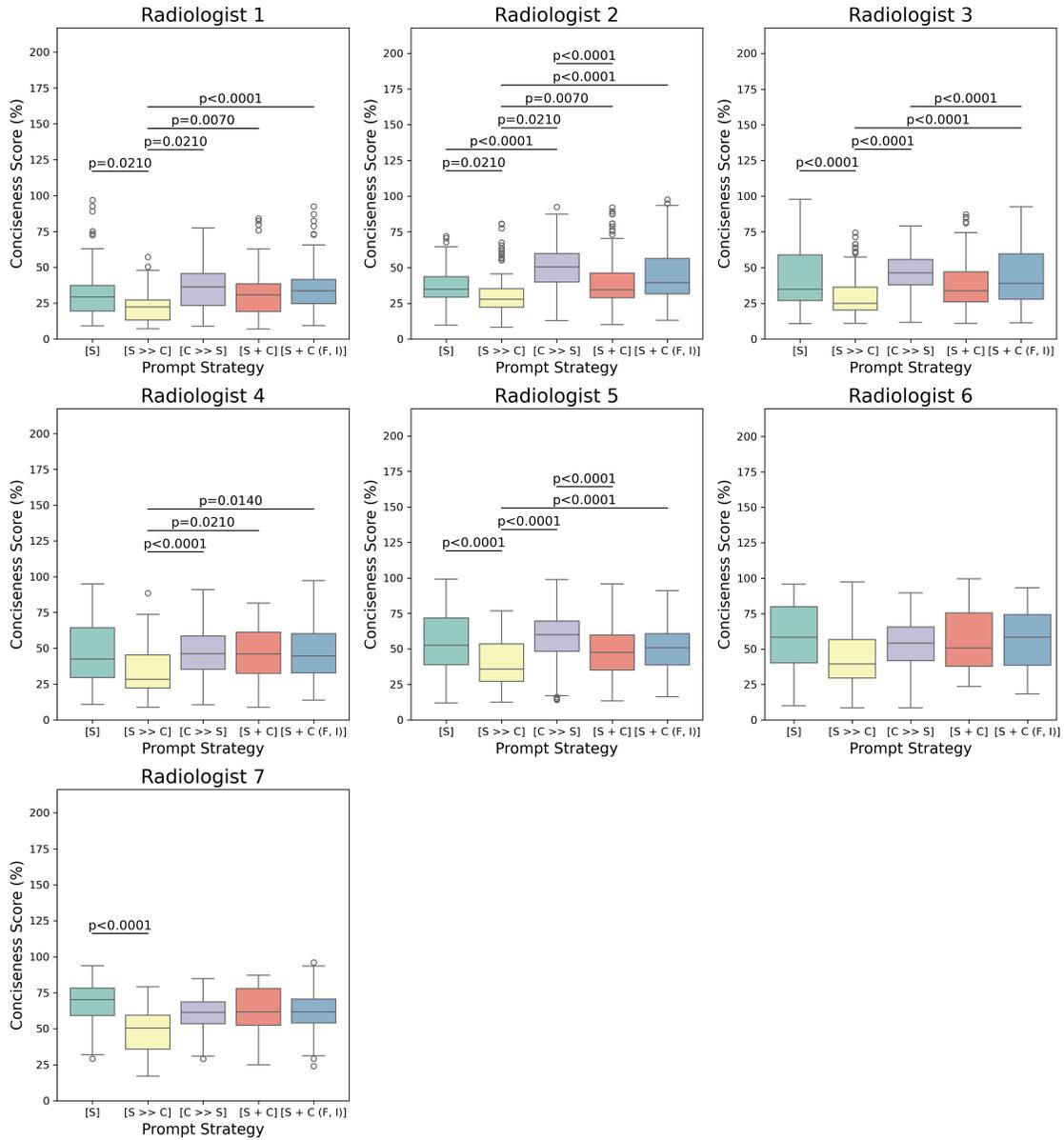

Figure 4: Fig. 4. Box plots comparing the conciseness scores (%) of LLM-processed radiology reports for five prompting strategies across seven individual radiologists. Each subplot corresponds to a specific radiologist, with results displayed for the five strategies: [Structure], [Structure » Conciseness], [Conciseness » Structure], [Structure + Conciseness], and [Structure + Conciseness (F, I)]. The results highlight the variability in LLM performance for different strategies and radiologists, demonstrating the interplay between strategy effectiveness and radiologist-specific writing styles. Pairs of prompting strategies that are statistically significantly different are marked with horizontal bars, and their Bonferroni-corrected p-values are shown.

A Original Report (388 words)	B LLM-processed report, [Structure] (242 words) Conciseness score = 62.4%	C LLM-processed report, [Structure + Conciseness] (219 words) Conciseness score = 56.4%
<p>FINDINGS:</p> <p>Scanning through the chest again demonstrates a large heterogeneously enhancing mass in the left lobe of the thyroid. This is unchanged since the previous examination. The mass causes slight compression of the trachea at the thoracic inlet and deviated slightly to the right.</p> <p>Again noted on this examination are slightly prominent mediastinal lymph nodes. These are slightly smaller than on the previous examination and likely are related to the cardiomegaly and chronic congestive heart failure rather than metastatic disease.</p> <p>The heart is enlarged with scattered coronary artery calcifications. A central line is present with its tip in the right atrium.</p> <p>A small pericardial effusion is present and is smaller than it was on previous study.</p> <p>No pleural effusions are seen.</p> <p>On lung windows, no parenchymal masses or acute infiltrates are seen. The groundglass density, probably due to pulmonary edema, seen on the previous examination has resolved.</p> <p>Scanning through the abdomen demonstrates no free fluid. No masses are seen in the liver. No adrenal masses are seen.</p> <p>The pancreas and spleen are normal.</p> <p>No renal masses are seen. The right kidney is slightly atrophic compared to the left. No hydronephrosis is seen.</p> <p>No periaortic or mesenteric adenopathy is seen. Again noted on this examination is mild soft tissue thickening around loops of distal small bowel in the right lower abdomen. This is stable since prior studies and likely not clinically significant.</p> <p>Scanning through the pelvis demonstrates the uterus to be absent. The ovaries are visualized.</p> <p>Perirectal fat stranding is again noted and unchanged since previous study. The rectal wall thickening is less than it was on previous examination. There is no evidence of bowel obstruction.</p> <p>A small perirectal lymph node remains 0.3 cm in diameter which is unchanged since previous examination.</p> <p>The bladder is nondistended. No bladder masses are seen.</p> <p>On bone windows, the bones are generally osteopenic. There are moderate degenerative changes throughout the thoracic and lumbar spine.</p> <p>IMPRESSIONS:</p> <ol style="list-style-type: none"> 1. Improved congestive heart failure and pulmonary edema since prior study from 9/16/2023. The groundglass density in the lungs has resolved and the mediastinal lymph nodes have decreased in size. The pericardial effusion is also slightly smaller in the interval. The heart remains enlarged. 2. No evidence of tumor recurrence in the rectum. 3. Small perirectal lymph node remains stable. 4. No new abnormalities are seen. 	<p>FINDINGS:</p> <p><i>Lines/tubes/devices:</i> Central line present with its tip in the right atrium</p> <p>CHEST:</p> <p><i>Lower neck/Thyroid:</i> Large heterogeneously enhancing mass in the left lobe of the thyroid causing slight compression of the trachea</p> <p><i>Mediastinum:</i> Enlarged heart with scattered coronary artery calcifications and slightly prominent mediastinal lymph nodes</p> <p><i>Lungs/Pleural spaces:</i> No parenchymal masses or acute infiltrates, groundglass density probably due to pulmonary edema has resolved</p> <p><i>Other:</i> Small pericardial effusion</p> <p>ABDOMEN AND PELVIS:</p> <p><i>Hepatobiliary system:</i> None</p> <p><i>Spleen:</i> Unremarkable</p> <p><i>Pancreas:</i> Unremarkable</p> <p><i>Adrenals:</i> None</p> <p><i>Kidneys/Ureters:</i> Right kidney slightly atrophic compared to the left, no hydronephrosis</p> <p><i>GI tract:</i> Mild soft tissue thickening around loops of distal small bowel in the right lower abdomen, rectal wall thickening less than previous examination</p> <p><i>Peritoneum/Mesentery, Retroperitoneum, Vasculature, and nodes:</i> No free fluid, no periaortic or mesenteric adenopathy</p> <p><i>Reproductive organs:</i> Uterus absent, ovaries visualized</p> <p><i>Bladder:</i> Nondistended, no bladder masses</p> <p><i>Other:</i> Perirectal fat stranding, small perirectal lymph node</p> <p>BONES AND SOFT TISSUES: Osteopenic bones with moderate degenerative changes throughout the thoracic and lumbar spine</p> <p>IMPRESSIONS:</p> <ol style="list-style-type: none"> 1. Large left thyroid lobe mass with tracheal deviation 2. Enlarged heart with coronary artery calcifications 3. Resolution of groundglass opacity in lungs, likely due to resolved pulmonary edema 4. Small pericardial effusion 5. Mild small bowel wall thickening in right lower quadrant 6. Absent uterus and visualized ovaries 7. Perirectal fat stranding with a small perirectal lymph node 8. Osteopenic bones with moderate degenerative changes throughout the thoracic and lumbar spine 	<p>FINDINGS:</p> <p><i>Lines/tubes/devices:</i> Central line in right atrium</p> <p>CHEST:</p> <p><i>Lower neck/Thyroid:</i> Large heterogeneously enhancing mass in left lobe of thyroid with mild compression and deviation of trachea</p> <p><i>Mediastinum:</i> Enlarged heart with scattered coronary artery calcifications, slightly prominent mediastinal lymph nodes likely related to cardiomegaly and chronic congestive heart failure</p> <p><i>Lungs/Pleural spaces:</i> Improved congestive heart failure and pulmonary edema since prior study. No parenchymal masses or acute infiltrates.</p> <p><i>Other:</i> Unremarkable</p> <p>ABDOMEN AND PELVIS:</p> <p><i>Hepatobiliary system:</i> Unremarkable</p> <p><i>Spleen:</i> Unremarkable</p> <p><i>Pancreas:</i> Unremarkable</p> <p><i>Adrenals:</i> Unremarkable</p> <p><i>Kidneys/Ureters:</i> Right kidney slightly atrophic compared to left. No hydronephrosis.</p> <p><i>GI tract:</i> Mild soft tissue thickening around loops of distal small bowel in right lower abdomen, less rectal wall thickening than previous examination</p> <p><i>Peritoneum/Mesentery, Retroperitoneum, Vasculature, and nodes:</i> No free fluid, no masses, no periaortic or mesenteric lymphadenopathy</p> <p><i>Reproductive organs:</i> Absent uterus</p> <p><i>Bladder:</i> Unremarkable</p> <p><i>Other:</i> Unremarkable</p> <p>BONES AND SOFT TISSUES: Unremarkable</p> <p>IMPRESSIONS:</p> <ol style="list-style-type: none"> 1. Improvement in congestive heart failure and pulmonary edema compared to prior study 2. Large heterogeneously enhancing mass in left lobe of thyroid with mild compression and deviation of trachea 3. Enlarged heart with scattered coronary artery calcifications, likely related to chronic congestive heart failure 4. Slightly prominent mediastinal lymph nodes likely related to cardiomegaly and chronic congestive heart failure 5. Right kidney slightly atrophic compared to left, no hydronephrosis
<p>LLM-processed report, [Structure » Conciseness] (222 words) Conciseness score = 57.2%</p> <p>FINDINGS:</p> <p><i>Lines/tubes/devices:</i> Central line present with its tip in the right atrium</p> <p>CHEST:</p> <p><i>Lower neck/Thyroid:</i> Large heterogeneously enhancing mass in left lobe causing tracheal compression and deviation to the right</p> <p><i>Mediastinum:</i> Slightly prominent mediastinal lymph nodes, enlarged heart with scattered coronary artery calcifications, small pericardial effusion</p> <p><i>Lungs/Pleural spaces:</i> Unremarkable</p> <p><i>Other:</i> Unremarkable</p> <p>ABDOMEN AND PELVIS:</p> <p><i>Hepatobiliary system:</i> Unremarkable</p> <p><i>Spleen:</i> Unremarkable</p> <p><i>Pancreas:</i> Unremarkable</p> <p><i>Adrenals:</i> Unremarkable</p> <p><i>Kidneys/Ureters:</i> Right kidney slightly atrophic compared to the left</p> <p><i>GI tract:</i> Mild soft tissue thickening around loops of distal small bowel in right lower abdomen, rectal wall thickening less than previous examination</p> <p><i>Peritoneum/Mesentery, Retroperitoneum, Vasculature, and nodes:</i> No free fluid, no periaortic or mesenteric adenopathy.</p> <p><i>Reproductive organs:</i> Uterus absent. Ovaries visualized.</p> <p><i>Bladder:</i> Nondistended. No bladder masses seen.</p> <p><i>Other:</i> Perirectal fat stranding and a small perirectal lymph node unchanged since previous examination</p> <p>BONES AND SOFT TISSUES: Generally osteopenic with degenerative changes. No acute bone lesions.</p> <p>IMPRESSIONS:</p> <ol style="list-style-type: none"> 1. Large heterogeneously enhancing mass in left lobe of thyroid causing tracheal compression and deviation to the right 2. Small pericardial effusion 3. Right kidney slightly atrophic compared to the left 4. Mild soft tissue thickening around loops of distal small bowel in right lower abdomen, rectal wall thickening less than previous examination 5. Perirectal fat stranding and a small perirectal lymph node unchanged since previous examination 	<p>LLM-processed report, [Conciseness » Structure] (190 words) Conciseness score = 50.0%</p> <p>FINDINGS:</p> <p><i>Lines/tubes/devices:</i> Central line tip in the right atrium</p> <p>CHEST:</p> <p><i>Lower neck/Thyroid:</i> Large heterogeneously enhancing mass in the left lobe of the thyroid, slight trachea compression and deviation to the right</p> <p><i>Mediastinum:</i> Enlarged heart with scattered coronary artery calcifications, small pericardial effusion</p> <p><i>Lungs/Pleural spaces:</i> Unremarkable</p> <p><i>Other:</i> Slightly prominent mediastinal lymph nodes likely related to heart failure</p> <p>ABDOMEN AND PELVIS:</p> <p><i>Hepatobiliary system:</i> None</p> <p><i>Spleen:</i> Unremarkable</p> <p><i>Pancreas:</i> Unremarkable</p> <p><i>Adrenals:</i> None</p> <p><i>Kidneys/Ureters:</i> Right kidney slightly atrophic compared to the left, no hydronephrosis</p> <p><i>GI tract:</i> Mild soft tissue thickening around distal small bowel loops in the right lower abdomen</p> <p><i>Peritoneum/Mesentery, Retroperitoneum, Vasculature, and nodes:</i> None</p> <p><i>Reproductive organs:</i> Absent uterus, visualized ovaries</p> <p><i>Bladder:</i> Nondistended bladder with no masses</p> <p><i>Other:</i> Perirectal fat stranding, a 0.3 cm stable perirectal lymph node, general osteopenia with moderate degenerative changes in the thoracic and lumbar spine</p> <p>BONES AND SOFT TISSUES: General osteopenia with moderate degenerative changes in the thoracic and lumbar spine</p> <p>IMPRESSIONS:</p> <ol style="list-style-type: none"> 1. Improved congestive heart failure and pulmonary edema since 9/16/2023 exam 2. No tumor recurrence in rectum 3. Stable small perirectal lymph node 4. No new abnormalities detected 	<p>LLM-processed report, [Structure + Conciseness (F, I)] (193 words) Conciseness score = 49.7%</p> <p>FINDINGS:</p> <p><i>Lines/tubes/devices:</i> Central line in right atrium</p> <p>CHEST:</p> <p><i>Lower neck/Thyroid:</i> Large heterogeneously enhancing mass in left lobe, slight compression of trachea and deviation to the right</p> <p><i>Mediastinum:</i> Enlarged heart with scattered coronary artery calcifications, slightly prominent mediastinal lymph nodes likely related to cardiomegaly and chronic congestive heart failure</p> <p><i>Lungs/Pleural spaces:</i> Resolved groundglass density, no parenchymal masses or acute infiltrates</p> <p><i>Other:</i> Small pericardial effusion</p> <p>ABDOMEN AND PELVIS:</p> <p><i>Hepatobiliary system:</i> None</p> <p><i>Spleen:</i> Unremarkable</p> <p><i>Pancreas:</i> Unremarkable</p> <p><i>Adrenals:</i> None</p> <p><i>Kidneys/Ureters:</i> Right kidney slightly atrophic, no hydronephrosis</p> <p><i>GI tract:</i> Mild soft tissue thickening around loops of distal small bowel in right lower abdomen, less rectal wall thickening than previous examination, perirectal fat stranding and lymph node unchanged</p> <p><i>Peritoneum/Mesentery, Retroperitoneum, Vasculature, and nodes:</i> No free fluid or masses, no periaortic or mesenteric adenopathy</p> <p><i>Reproductive organs:</i> Absent uterus, visualized ovaries</p> <p><i>Bladder:</i> Nondistended, no bladder masses</p> <p><i>Other:</i> None</p> <p>BONES AND SOFT TISSUES: Generally osteopenic with moderate degenerative changes throughout the thoracolumbar spine</p> <p>IMPRESSIONS:</p> <ol style="list-style-type: none"> 1. Improved congestive heart failure and pulmonary edema since prior study from 9/16/2023 2. No evidence of tumor recurrence in the rectum 3. Small perirectal lymph node remains stable

Figure 5: The performance of the Mixtral LLM on making the unstructured radiology report concise and well-structured under various prompting strategies. A Unstructured radiology report alongside its corresponding LLM-processed versions using the following prompting approaches: B [Structure], C [Structure + Conciseness], D [Structure » Conciseness], E [Conciseness » Structure], and F [Structure + Conciseness (F, I)]. The word count for each report is provided in parentheses. The conciseness scores of all LLM-processed reports are also indicated, with reports E and F having the lowest conciseness scores, making them the most concise.

Table 1: The total number of radiology reports processed without formatting errors by the Mixtral LLM across five prompting approaches and seven body radiologists. The last row displays the total number of radiology reports without formatting errors for each approach and its percentage of the overall reports. The [Structure + Conciseness (F,I)] prompting strategy had the fewest formatting errors.

Radiologist	# Re-ports	[S]	[S \gg C]	[C \gg S]	[S + C]	[S + C (F,I)]
Radiologist 1	111	103	85	82	99	104
Radiologist 2	151	148	122	138	140	148
Radiologist 3	126	118	102	119	114	123
Radiologist 4	96	83	73	88	92	93
Radiologist 5	192	183	143	191	175	186
Radiologist 6	80	71	59	55	67	80
Radiologist 7	58	50	49	53	52	57
Total	814	756	633	726	739	791
		(92.9%)	(77.8%)	(89.2%)	(90.8%)	(97.2%)

Table 2: The total number of radiology reports processed by the Mixtral LLM with a conciseness score greater than 100%, indicating that the LLM-processed report is longer than the original report, is summarized across five prompting approaches and seven body radiologists. The last row displays the total number of radiology reports with a conciseness score greater than 100% for each approach and its percentage of the overall reports. Only a small number of radiology reports have a conciseness score over 100%, with no such cases in the [Conciseness \gg Structure] prompting strategy.

Radiologist	# Re-ports	[S]	[S \gg C]	[C \gg S]	[S + C]	[S + C (F,I)]
Radiologist 1	111	1	0	0	0	2
Radiologist 2	151	0	0	0	0	1
Radiologist 3	126	3	0	0	0	10
Radiologist 4	96	1	0	0	0	11
Radiologist 5	192	7	0	0	2	5
Radiologist 6	80	3	2	0	4	6
Radiologist 7	58	1	0	0	1	1
Total	814	16	2	0	7	36
		(2.0%)	(0.2%)	(0.0%)	(0.9%)	(4.4%)

References

1. Wallis A, McCoubrie P (2011) The radiology report — Are we getting the message across? *Clin Radiol* 66:1015–1022. <https://doi.org/10.1016/j.crad.2011.05.013>
2. Franconeri A, Fang J, Carney B, et al (2018) Structured vs narrative reporting of pelvic MRI for fibroids: clarity and impact on treatment planning. *Eur Radiol* 28:3009–3017. <https://doi.org/10.1007/s00330-017-5161-9>
3. Jorg T, Heckmann JC, Mildenerger P, et al (2021) Structured reporting of CT scans of patients with trauma leads to faster, more detailed diagnoses: An experimental study. *Eur J Radiol* 144:109954. <https://doi.org/10.1016/j.ejrad.2021.109954>
4. Kim SH, Sobez LM, Spiro JE, et al (2020) Structured reporting has the potential to reduce reporting times of dual-energy x-ray absorptiometry exams. *BMC Musculoskelet Disord* 21:248. <https://doi.org/10.1186/s12891-020-03200-w>
5. Schwartz LH, Panicek DM, Berk AR, et al (2011) Improving Communication of Diagnostic Radiology Findings through Structured Reporting. *Radiology* 260:174–181. <https://doi.org/10.1148/radiol.11101913>
6. Nobel JM, Kok EM, Robben SGF (2020) Redefining the structure of structured reporting in radiology. *Insights Imaging* 11:10. <https://doi.org/10.1186/s13244-019-0831-6>
7. Siström CL, Langlotz CP (2005) A framework for improving radiology reporting. *Journal of the American College of Radiology* 2:159–167. <https://doi.org/10.1016/j.jacr.2004.06.015>
8. Hartung MP, Bickle IC, Gaillard F, Kanne JP (2020) How to Create a Great Radiology Report. *RadioGraphics* 40:1658–1670. <https://doi.org/10.1148/rg.2020200020>
9. Webster Riggs (2015) Making a case for concise narrative radiology reports. *Appl Radiol* 44:4–6
10. Schoeppe F, Sommer WH, Nörenberg D, et al (2018) Structured reporting adds clinical value in primary CT staging of diffuse large B-cell lymphoma. *Eur Radiol* 28:3702–3709. <https://doi.org/10.1007/s00330-018-5340-3>
11. Adams LC, Truhn D, Busch F, et al (2023) Leveraging GPT-4 for Post Hoc Transformation of Free-text Radiology Reports into Structured Reporting: A Multilingual Feasibility Study. *Radiology* 307:. <https://doi.org/10.1148/radiol.230725>
12. Jeblick K, Schachtner B, Dextl J, et al (2023) ChatGPT makes medicine easy to swallow: an exploratory case study on simplified radiology reports. *Eur Radiol* 34:2817–2825. <https://doi.org/10.1007/s00330-023-10213-1>
13. Mallio CA, Bernetti C, Sertorio AC, Zobel BB (2024) ChatGPT in radiology structured reporting: analysis of ChatGPT-3.5 Turbo and GPT-4 in reducing word count and recalling findings. *Quant Imaging Med Surg* 14:2096–2102. <https://doi.org/10.21037/qims-23-1300>
14. Butler JJ, Puleo J, Harrington MC, et al (2024) From technical to understandable: Artificial Intelligence Large Language Models improve the readability of knee radiology reports. *Knee Surgery, Sports Traumatology, Arthroscopy* 32:1077–1086. <https://doi.org/10.1002/ksa.12133>
15. Jiang AQ, Sablayrolles A, Roux A, et al (2024) Mixtral of Experts
16. Jiang AQ, Sablayrolles A, Mensch A, et al (2023) Mistral 7B
17. Touvron H, Martin L, Stone K, et al (2023) Llama 2: Open Foundation and Fine-Tuned Chat Models
18. Dubey A, Jauhri A, Pandey A, et al (2024) The Llama 3 Herd of Models
19. OpenAI, Achiam J, Adler S, et al (2023) GPT-4 Technical Report
20. Rosenbloom ST, Smith JRL, Bowen R, et al (2019) Updating HIPAA for the electronic medical record era. *Journal of the American Medical Informatics Association* 26:1115–1119. <https://doi.org/10.1093/jamia/ocz090>

21. Hjerpe K, Ruohonen J, Leppanen V (2019) The General Data Protection Regulation: Requirements, Architectures, and Constraints. In: 2019 IEEE 27th International Requirements Engineering Conference (RE). IEEE, pp 265–275
22. Ollama. <https://ollama.com>. Accessed 13 Oct 2024
23. LangChain. <https://www.langchain.com>. Accessed 13 Oct 2024

Supplementary Material

Prompt

prompt = """ Given a radiology report, your task is to extract findings corresponding to organs and areas listed below from FINDINGS section, and radiologist's impressions from IMPRESSIONS section.

Report: {original_report}

{format_instructions}

Format Instructions

Devices = ResponseSchema(name = "Devices", description = "Medical lines, tubes, or devices present in a patient's body. If no lines, tubes, or devices are mentioned, write None.")

Thyroid = ResponseSchema(name = "Thyroid", description = "Findings of the lower neck, thoracic inlet, and thyroid. If findings are normal, write Unremarkable. If no findings are mentioned, write None.")

Mediastinum = ResponseSchema(name = "Mediastinum", description = "Findings of the mediastinum (heart, heart vessels, esophagus, and large airways). If findings are normal, write Unremarkable. If no findings are mentioned, write None.")

Lungs = ResponseSchema(name = "Lungs", description = "Findings of the lungs and pleural spaces. If findings are normal, write Unremarkable. If no findings are mentioned, write None.")

Other_chest_findings = ResponseSchema(name = "Other_chest_findings", description = "Findings of other organs and areas in the chest (e.g., axilla, breast, chest wall, diaphragm, retroareola). If findings are normal, write Unremarkable. If no findings are mentioned, write None.")

Hepatobiliary = ResponseSchema(name = "Hepatobiliary", description = "Findings of the hepatobiliary system (liver, biliary system, and gallbladder). If findings are normal, write Unremarkable. If no findings are mentioned, write None.")

Spleen = ResponseSchema(name = "Spleen", description = "Findings of the spleen. If findings are normal, write Unremarkable. If no findings are mentioned, write None.")

Pancreas = ResponseSchema(name = "Pancreas", description = "Findings of the pancreas. If findings are normal, write Unremarkable. If no findings are mentioned, write None.")

Adrenals = ResponseSchema(name = "Adrenals", description = "Findings of the adrenals. If findings are normal, write Unremarkable. If no findings are mentioned, write None.")

Kidneys = ResponseSchema(name = "Kidneys", description = "Findings of the kidneys and ureters. If findings are normal, write Unremarkable. If no findings are mentioned, write None.")

GI_tract = ResponseSchema(name = "GI_tract", description = "Findings of the GI tract (stomach, bowel, rectum, colon). If findings are normal, write Unremarkable. If no findings are mentioned, write None.")

Peritoneum_mesentery_retroperitoneum_vasculature = ResponseSchema(name = "Peritoneum_mesentery_retroperitoneum_vasculature", description = "Findings of the peritoneum, mesentery, retroperitoneum, vasculature, and pelvic lymph nodes. If findings are normal, write Unremarkable. If no findings are mentioned, write None.")

Reproductive_organ = ResponseSchema(name = "Reproductive_organ", description = "Findings of the reproductive organs (e.g., uterus, ovaries, vagina, prostate, testicles, penis). If findings are normal, write Unremarkable. If no findings are mentioned, write None.")

Bladder = ResponseSchema(name = "Bladder", description = "Findings of the bladder. If findings are normal, write Unremarkable. If no findings are mentioned, write None.")

Other_pelvis_and_abdomen_findings = ResponseSchema(name = "Other_pelvis_and_abdomen_findings", description = "Findings of other organs and areas in the pelvis and abdomen (e.g., Bartholin's gland, groin, inguinal region, pelvic floor, proximal thigh, spermatic cord, vulva). If findings are normal, write Unremarkable. If no findings are mentioned, write None.")

Bones = ResponseSchema(name = "Bones", description = "Findings of the bones and soft tissues. If findings are normal, write Unremarkable. If no findings are mentioned, write None.")

IMPRESSIONS = ResponseSchema(name = "IMPRESSIONS", description = "Radiologist's impressions from IMPRESSIONS section organized in a list. Do not create any new impressions and do not include clinically insignificant impressions.")

Figure 1: The prompt and formatting instructions used in the [Structure] prompting approach. The LLM is only prompted to structure the given radiology report according to specific formatting guidelines, as shown in Fig. 1.

Prompts

prompt1 = "" Extract findings corresponding to organs and areas listed below from FINDINGS section and the radiologist's impressions from IMPRESSIONS section.

Report: {original_report}

{format_instructions}

prompt2 = "Make {structured_report} concise by eliminating redundancies and unnecessary phrases such as 'no findings', 'no significant findings', 'none mentioned', 'there is', 'there are', 'at this time', 'at the present time', 'evaluated by', 'normal limits', etc. Eliminate phrases about abnormalities that are not found in the organs, for example, 'no suspicious liver mass'. Keep the format {format_instructions}."

Format Instructions

Devices = ResponseSchema(name = "Devices", description = "Medical lines, tubes, or devices present in a patient's body. If no lines, tubes, or devices are mentioned, write None.")

Thyroid = ResponseSchema(name = "Thyroid", description = "Findings of the lower neck, thoracic inlet, and thyroid. If findings are normal, write Unremarkable. If no findings are mentioned, write None.")

Mediastinum = ResponseSchema(name = "Mediastinum", description = "Findings of the mediastinum (heart, heart vessels, esophagus, and large airways). If findings are normal, write Unremarkable. If no findings are mentioned, write None.")

Lungs = ResponseSchema(name = "Lungs", description = "Findings of the lungs and pleural spaces. If findings are normal, write Unremarkable. If no findings are mentioned, write None.")

Other_chest_findings = ResponseSchema(name = "Other_chest_findings", description = "Findings of other organs and areas in the chest (e.g., axilla, breast, chest wall, diaphragm, retroareola). If findings are normal, write Unremarkable. If no findings are mentioned, write None.")

Hepatobiliary = ResponseSchema(name = "Hepatobiliary", description = "Findings of the hepatobiliary system (liver, biliary system, and gallbladder). If findings are normal, write Unremarkable. If no findings are mentioned, write None.")

Spleen = ResponseSchema(name = "Spleen", description = "Findings of the spleen. If findings are normal, write Unremarkable. If no findings are mentioned, write None.")

Pancreas = ResponseSchema(name = "Pancreas", description = "Findings of the pancreas. If findings are normal, write Unremarkable. If no findings are mentioned, write None.")

Adrenals = ResponseSchema(name = "Adrenals", description = "Findings of the adrenals. If findings are normal, write Unremarkable. If no findings are mentioned, write None.")

Kidneys = ResponseSchema(name = "Kidneys", description = "Findings of the kidneys and ureters. If findings are normal, write Unremarkable. If no findings are mentioned, write None.")

GI_tract = ResponseSchema(name = "GI_tract", description = "Findings of the GI tract (stomach, bowel, rectum, colon). If findings are normal, write Unremarkable. If no findings are mentioned, write None.")

Peritoneum_mesentery_retroperitoneum_vasculature = ResponseSchema(name = "Peritoneum_mesentery_retroperitoneum_vasculature", description = "Findings of the peritoneum, mesentery, retroperitoneum, vasculature, and pelvic lymph nodes. If findings are normal, write Unremarkable. If no findings are mentioned, write None.")

Reproductive_organs = ResponseSchema(name = "Reproductive_organs", description = "Findings of the reproductive organs (e.g., uterus, ovaries, vagina, prostate, testicles, penis). If findings are normal, write Unremarkable. If no findings are mentioned, write None.")

Bladder = ResponseSchema(name = "Bladder", description = "Findings of the bladder. If findings are normal, write Unremarkable. If no findings are mentioned, write None.")

Other_pelvis_and_abdomen_findings = ResponseSchema(name = "Other_pelvis_and_abdomen_findings", description = "Findings of other organs and areas in the pelvis and abdomen (e.g., Bartholin's gland, groin, inguinal region, pelvic floor, proximal thigh, spermatic cord, vulva). If findings are normal, write Unremarkable. If no findings are mentioned, write None.")

Bones = ResponseSchema(name = "Bones", description = "Findings of the bones and soft tissues. If findings are normal, write Unremarkable. If no findings are mentioned, write None.")

IMPRESSIONS = ResponseSchema(name = "IMPRESSIONS", description = "Radiologist's impressions from IMPRESSIONS section organized in a list. Do not create any new impressions and do not include clinically insignificant impressions.")

Figure 2: The prompts and formatting instructions used in the [Structure » Conciseness] prompting approach involve two steps to process the given radiology report. In the first step (prompt 1), the LLM is instructed to structure the radiology report according to specific formatting guidelines, as shown in Fig. 1. In the second step (prompt 2), the LLM receives further instructions to make the structured radiology report more concise while maintaining the structure. This two-step approach attempts to ensure that the output report is both concise and well-structured.

Prompts

prompt1 = "Make {original_report} concise by eliminating redundancies and unnecessary phrases such as 'no findings', 'no significant findings', 'none mentioned', 'there is', 'there are', 'at this time', 'at the present time', 'evaluated by', 'normal limits', etc. Eliminate phrases about abnormalities that are not found in the organs, for example, 'no suspicious liver mass'."

prompt2 = "" Extract findings corresponding to organs and areas listed below from FINDINGS section and the radiologist's impressions from IMPRESSIONS section.

Report: {concise_report}

{format_instructions}

Format Instructions

Devices = ResponseSchema(name = "Devices", description = "Medical lines, tubes, or devices present in a patient's body. If no lines, tubes, or devices are mentioned, write None.")

Thyroid = ResponseSchema(name = "Thyroid", description = "Findings of the lower neck, thoracic inlet, and thyroid. If findings are normal, write Unremarkable. If no findings are mentioned, write None.")

Mediastinum = ResponseSchema(name = "Mediastinum", description = "Findings of the mediastinum (heart, heart vessels, esophagus, and large airways). If findings are normal, write Unremarkable. If no findings are mentioned, write None.")

Lungs = ResponseSchema(name = "Lungs", description = "Findings of the lungs and pleural spaces. If findings are normal, write Unremarkable. If no findings are mentioned, write None.")

Other_chest_findings = ResponseSchema(name = "Other_chest_findings", description = "Findings of other organs and areas in the chest (e.g., axilla, breast, chest wall, diaphragm, retroareola). If findings are normal, write Unremarkable. If no findings are mentioned, write None.")

Hepatobiliary = ResponseSchema(name = "Hepatobiliary", description = "Findings of the hepatobiliary system (liver, biliary system, and gallbladder). If findings are normal, write Unremarkable. If no findings are mentioned, write None.")

Spleen = ResponseSchema(name = "Spleen", description = "Findings of the spleen. If findings are normal, write Unremarkable. If no findings are mentioned, write None.")

Pancreas = ResponseSchema(name = "Pancreas", description = "Findings of the pancreas. If findings are normal, write Unremarkable. If no findings are mentioned, write None.")

Adrenals = ResponseSchema(name = "Adrenals", description = "Findings of the adrenals. If findings are normal, write Unremarkable. If no findings are mentioned, write None.")

Kidneys = ResponseSchema(name = "Kidneys", description = "Findings of the kidneys and ureters. If findings are normal, write Unremarkable. If no findings are mentioned, write None.")

GI_tract = ResponseSchema(name = "GI_tract", description = "Findings of the GI tract (stomach, bowel, rectum, colon). If findings are normal, write Unremarkable. If no findings are mentioned, write None.")

Peritoneum_mesentery_retroperitoneum_vasculature = ResponseSchema(name = "Peritoneum_mesentery_retroperitoneum_vasculature", description = "Findings of the peritoneum, mesentery, retroperitoneum, vasculature, and pelvic lymph nodes. If findings are normal, write Unremarkable. If no findings are mentioned, write None.")

Reproductive_organs = ResponseSchema(name = "Reproductive_organs", description = "Findings of the reproductive organs (e.g., uterus, ovaries, vagina, prostate, testicles, penis). If findings are normal, write Unremarkable. If no findings are mentioned, write None.")

Bladder = ResponseSchema(name = "Bladder", description = "Findings of the bladder. If findings are normal, write Unremarkable. If no findings are mentioned, write None.")

Other_pelvis_and_abdomen_findings = ResponseSchema(name = "Other_pelvis_and_abdomen_findings", description = "Findings of other organs and areas in the pelvis and abdomen (e.g., Bartholin's gland, groin, inguinal region, pelvic floor, proximal thigh, spermatic cord, vulva). If findings are normal, write Unremarkable. If no findings are mentioned, write None.")

Bones = ResponseSchema(name = "Bones", description = "Findings of the bones and soft tissues. If findings are normal, write Unremarkable. If no findings are mentioned, write None.")

IMPRESSIONS = ResponseSchema(name = "IMPRESSIONS", description = "Radiologist's impressions from IMPRESSIONS section organized in a list. Do not create any new impressions and do not include clinically insignificant impressions.")

Figure 3: The prompts and formatting instructions used in the [Conciseness » Structure] prompting approach involve two steps to process the given radiology report. In the first step (prompt 1), the LLM is instructed to make the input radiology report more concise. In the second step (prompt 2), the LLM receives further instructions to structure the concise report according to specific formatting guidelines, as shown in Fig. 1. This two-step approach attempts to ensure that the output report is both concise and well-structured.

Prompt

prompt = "" Given a radiology report, your task is to streamline the report by doing the following:

- Extract findings corresponding to organs and areas listed below from FINDINGS section, and radiologist's impressions from IMPRESSIONS section.
- Avoid redundancies and unnecessary phrases such as "no findings", "no significant findings", "none mentioned", "there is", "there are", "at this time", "at the present time", "evaluated by", "normal limits" etc. Avoid phrases about abnormalities that are not found in the organs, for example, "no suspicious liver mass".

Report: {original_report}

{format_instructions}

Format Instructions

Devices = ResponseSchema(name = "Devices", description = "Medical lines, tubes, or devices present in a patient's body. If no lines, tubes, or devices are mentioned, write None.")

Thyroid = ResponseSchema(name = "Thyroid", description = "Findings of the lower neck, thoracic inlet, and thyroid. If findings are normal, write Unremarkable. If no findings are mentioned, write None.")

Mediastinum = ResponseSchema(name = "Mediastinum", description = "Findings of the mediastinum (heart, heart vessels, esophagus, and large airways). If findings are normal, write Unremarkable. If no findings are mentioned, write None.")

Lungs = ResponseSchema(name = "Lungs", description = "Findings of the lungs and pleural spaces. If findings are normal, write Unremarkable. If no findings are mentioned, write None.")

Other_chest_findings = ResponseSchema(name = "Other_chest_findings", description = "Findings of other organs and areas in the chest (e.g., axilla, breast, chest wall, diaphragm, retroareola). If findings are normal, write Unremarkable. If no findings are mentioned, write None.")

Hepatobiliary = ResponseSchema(name = "Hepatobiliary", description = "Findings of the hepatobiliary system (liver, biliary system, and gallbladder). If findings are normal, write Unremarkable. If no findings are mentioned, write None.")

Spleen = ResponseSchema(name = "Spleen", description = "Findings of the spleen. If findings are normal, write Unremarkable. If no findings are mentioned, write None.")

Pancreas = ResponseSchema(name = "Pancreas", description = "Findings of the pancreas. If findings are normal, write Unremarkable. If no findings are mentioned, write None.")

Adrenals = ResponseSchema(name = "Adrenals", description = "Findings of the adrenals. If findings are normal, write Unremarkable. If no findings are mentioned, write None.")

Kidneys = ResponseSchema(name = "Kidneys", description = "Findings of the kidneys and ureters. If findings are normal, write Unremarkable. If no findings are mentioned, write None.")

GI_tract = ResponseSchema(name = "GI_tract", description = "Findings of the GI tract (stomach, bowel, rectum, colon). If findings are normal, write Unremarkable. If no findings are mentioned, write None.")

Peritoneum_mesentery_retroperitoneum_vasculature = ResponseSchema(name = "Peritoneum_mesentery_retroperitoneum_vasculature", description = "Findings of the peritoneum, mesentery, retroperitoneum, vasculature, and pelvic lymph nodes. If findings are normal, write Unremarkable. If no findings are mentioned, write None.")

Reproductive_organs = ResponseSchema(name = "Reproductive_organ", description = "Findings of the reproductive organs (e.g., uterus, ovaries, vagina, prostate, testicles, penis). If findings are normal, write Unremarkable. If no findings are mentioned, write None.")

Bladder = ResponseSchema(name = "Bladder", description = "Findings of the bladder. If findings are normal, write Unremarkable. If no findings are mentioned, write None.")

Other_pelvis_and_abdomen_findings = ResponseSchema(name = "Other_pelvis_and_abdomen_findings", description = "Findings of other organs and areas in the pelvis and abdomen (e.g., Bartholin's gland, groin, inguinal region, pelvic floor, proximal thigh, spermatic cord, vulva). If findings are normal, write Unremarkable. If no findings are mentioned, write None.")

Bones = ResponseSchema(name = "Bones", description = "Findings of the bones and soft tissues. If findings are normal, write Unremarkable. If no findings are mentioned, write None.")

IMPRESSIONS = ResponseSchema(name = "IMPRESSIONS", description = "Radiologist's impressions from IMPRESSIONS section organized in a list. Do not create any new impressions and do not include clinically insignificant impressions.")

Figure 4: The prompt and formatting instructions used in the [Structure + Conciseness] prompting approach. The LLM is prompted to structure the given radiology report according to specific formatting guidelines, as shown in Fig. 1, while also emphasizing the need for conciseness.

Prompt for “Findings” section

prompt = "" Extract findings corresponding to organs and areas listed below from FINDINGS section but avoid redundancies and unnecessary phrases such as "no findings", "no significant findings", "none mentioned", "there is", "there are", "at this time", "at the present time", "evaluated by", "normal limits" etc. Also, avoid phrases about abnormalities that are not found in the organs, for example, "no suspicious liver mass".

Report: {original_report}

{format_instructions}

Format Instructions

Devices = ResponseSchema(name = "Devices", description = "Medical lines, tubes, or devices present in a patient's body. If no lines, tubes, or devices are mentioned, write None.")

Thyroid = ResponseSchema(name = "Thyroid", description = "Findings of the lower neck, thoracic inlet, and thyroid. If findings are normal, write Unremarkable. If no findings are mentioned, write None.")

Mediastinum = ResponseSchema(name = "Mediastinum", description = "Findings of the mediastinum (heart, heart vessels, esophagus, and large airways). If findings are normal, write Unremarkable. If no findings are mentioned, write None.")

Lungs = ResponseSchema(name = "Lungs", description = "Findings of the lungs and pleural spaces. If findings are normal, write Unremarkable. If no findings are mentioned, write None.")

Other_chest_findings = ResponseSchema(name = "Other_chest_findings", description = "Findings of other organs and areas in the chest (e.g., axilla, breast, chest wall, diaphragm, retroareola). If findings are normal, write Unremarkable. If no findings are mentioned, write None.")

Hepatobiliary = ResponseSchema(name = "Hepatobiliary", description = "Findings of the hepatobiliary system (liver, biliary system, and gallbladder). If findings are normal, write Unremarkable. If no findings are mentioned, write None.")

Spleen = ResponseSchema(name = "Spleen", description = "Findings of the spleen. If findings are normal, write Unremarkable. If no findings are mentioned, write None.")

Pancreas = ResponseSchema(name = "Pancreas", description = "Findings of the pancreas. If findings are normal, write Unremarkable. If no findings are mentioned, write None.")

Adrenals = ResponseSchema(name = "Adrenals", description = "Findings of the adrenals. If findings are normal, write Unremarkable. If no findings are mentioned, write None.")

Kidneys = ResponseSchema(name = "Kidneys", description = "Findings of the kidneys and ureters. If findings are normal, write Unremarkable. If no findings are mentioned, write None.")

GI_tract = ResponseSchema(name = "GI_tract", description = "Findings of the GI tract (stomach, bowel, rectum, colon). If findings are normal, write Unremarkable. If no findings are mentioned, write None.")

Peritoneum_mesentery_retroperitoneum_vasculature = ResponseSchema(name = "Peritoneum_mesentery_retroperitoneum_vasculature", description = "Findings of the peritoneum, mesentery, retroperitoneum, vasculature, and pelvic lymph nodes. If findings are normal, write Unremarkable. If no findings are mentioned, write None.")

Reproductive_organs = ResponseSchema(name = "Reproductive_organs", description = "Findings of the reproductive organs (e.g., uterus, ovaries, vagina, prostate, testicles, penis). If findings are normal, write Unremarkable. If no findings are mentioned, write None.")

Bladder = ResponseSchema(name = "Bladder", description = "Findings of the bladder. If findings are normal, write Unremarkable. If no findings are mentioned, write None.")

Other_pelvis_and_abdomen_findings = ResponseSchema(name = "Other_pelvis_and_abdomen_findings", description = "Findings of other organs and areas in the pelvis and abdomen (e.g., Bartholin's gland, groin, inguinal region, pelvic floor, proximal thigh, spermatic cord, vulva). If findings are normal, write Unremarkable. If no findings are mentioned, write None.")

Bones = ResponseSchema(name = "Bones", description = "Findings of the bones and soft tissues. If findings are normal, write Unremarkable. If no findings are mentioned, write None.")

Prompt for “Impressions” section

prompt = "" Extract impressions from IMPRESSIONS section but avoid redundancies and unnecessary phrases such as "no findings", "no significant findings", "none mentioned", "there is", "there are", "at this time", "at the present time", "evaluated by", "normal limits" etc.

Report: {original_report}

{format_instructions}

Format Instructions

IMPRESSIONS = ResponseSchema(name = "IMPRESSIONS", description = "Radiologist's impressions from IMPRESSIONS section organized in a list. Do not create any new impressions and do not include clinically insignificant impressions.")

Figure 5: The prompts and formatting instructions in the [Structure + Conciseness (F, I)] approach involved giving the LLM two prompts, each with the entire radiology report as input. One prompt instructed the LLM to structure and make concise only the "Findings" section, while the other focused solely on the "Impressions" section. As a result, the LLM-processed report is expected to have the structure shown in Fig. 1.