Zero-Shot Whole Slide Image Retrieval in Histopathology Using Embeddings of Foundation Models

Saghir Alfasly¹, Peyman Nejat¹, Ghazal Alabtah¹, Sobhan Hemati¹, Krishna Rani Kalari², H.R. Tizhoosh¹

¹ Kimia Lab, Dept. of Artificial Intelligence & Informatics Mayo Clinic, Rochester, MN, USA

² Division of Computational Biology, Dept. of Quantitative Health Sciences Mayo Clinic, Rochester, MN, USA

Abstract

We have tested recently published foundation models for histopathology for image retrieval. We report macro average of F1 score for top-1 retrieval, majority of top-3 retrievals, and majority of top-5 retrievals. We perform zero-shot retrievals, i.e., we do not alter embeddings and we do not train any classifier. As test data, we used diagnostic slides of TCGA, The Cancer Genome Atlas, consisting of 23 organs and 117 cancer subtypes. As a search platform we used Yottixel that enabled us to perform WSI search using patches. Achieved F1 scores show low performance, e.g., for top-5 retrievals, 27% ± 13% (Yottixel-DenseNet), 42% ± 14% (Yottixel-UNI), 40%±13% (Yottixel-Virchow), and 41%±13% (Yottixel-GigaPath). The results for GigaPath WSI will be delayed due to the significant computational resources required for processing

Introduction

The emergence of digital pathology and artificial intelligence (AI) seems to bring about an eminent revolution in the field of histopathology, with anticipated efficiency and accuracy at unprecedented levels for diagnostic and treatment planning of many diseases. Digital pathology offers high-resolution tissue images that can be processed and analyzed by advanced computer algorithms. This shift could enable pathologists to leverage the power of deep learning models to identify tissue patterns, classify diseases, and predict patient outcomes with greater precision. In this context, image retrieval may also play a critical role in enhancing diagnostic workflows, provided we can finally close the semantic gap after three decades of research.

Image search and retrieval in histopathology is particularly significant as it allows pathologists to search databases - small or large - of digital slides to find visually, i.e., anatomically, similar cases. This capability is invaluable for comparative diagnosis, where finding similar cases can aid in confirming or refining a diagnosis. However, the effectiveness of image retrieval depends, among others, on the quality of embeddings produced by deep neural networks. High-quality embeddings ensure that similar images are clustered closely together in the feature space,

leading to more accurate retrieval results. Conversely, poor-quality embeddings can result in misclassification and retrieval of irrelevant cases, potentially compromising diagnostic accuracy.

The advent of foundation models, large-scale AI models pre-trained on vast amounts of data, holds great promise in addressing the long-standing semantic gap problem in image search and retrieval for histopathology [Bommasani2021]. The <u>semantic gap</u> refers to the disparity between the high-level concepts understood by human experts and the low-level features captured by machines. Foundation models, with their expected ability to generalize across diverse tasks and domains, could bridge this gap by learning more robust and semantically meaningful representations of medical images. This development offers hope that AI-driven image retrieval will become more accurate and reliable, ultimately leading to better patient outcomes and more efficient healthcare systems.

Results

Table 1 shows the overall results for all WSI retrievals. Total average and standard deviation, and 95% confidence intervals of F1 scores across all organs and subtypes for WSI retrievals for all Yottixel variations and GigaPath are reported.

Table 1. The macro average and 95% confidence internal of F1 scores for tested WSI retrievals. Yottixel, in its default configuration using pre-trained DenseNet, serves as the testbed and benchmark. DenseNet was replaced by UNI, Virchow and GigaPath to provide Yottixel with patch embeddings. WSI retrievals were performed using Yottixel's median-of-minimums scheme. GigaPath WSI (last row) is the only results independent from Yottixel as GigaPath can provide one embedding for WSI. [The results for GigaPath WSI will be delayed due to the significant computational resources required for processing.]

	Top-1	Majority @ Top-3	Majority @ Top-5
Yottixel	28% ± 13%	28% ± 13%	27% ± 13%
	[23% 33%]	[17% 32%]	[22% 32%]
Yottixel-UNI	44% ± 15%	44% ± 14%	42% ± 14%
	[38% 50%]	[38% 50%]	[36% 48%]
Yottixel-Virchow	41% ± 15%	41% ± 14%	40% ± 13%
	[35% 47%]	[35% 47%]	[36% 45%]
Yottixel-GigaPath	43% ± 15%	43% ± 15%	41% ± 13%
	[37% 49%]	[37% 49%]	[35% 47%]
GigaPath WSI			

Table 2, Table 3 and Table 4 show the detailed results for top-1, majority of top-3 and majority of top-5 accuracy, respectively. All models improve the results compared to DenseNet (default configuration of Yottixel). As DenseNet is a much smaller network trained with ImageNet natural images, these improvements are expected. However, with the exception of kidney, all values are quite low.

Table 2. Macr	o average oj	f F1 score for to	op-1 WSI retrievals	s. Best results highlighte	ed for each organ. [<mark>The re</mark>	sults for GigaPath
WSI will be de	elayed due to	the significan	t computational re	esources required for pr	ocessing.]	
		V				

organ	Yottixel	Yottixel+UNI	Yottixel+Virchow	Yottixel+GigaPath	GigaPath-WSI
Adrenal glands	0.24	0.42	0.37	0.40	
Bladder	0.53	0.66	0.65	0.63	
Brain	0.26	0.39	0.44	0.42	
Breast	0.17	0.27	0.25	0.26	
Cervix	0.15	0.27	0.27	0.31	
Colon	0.54	0.61	0.58	0.60	
Esophagus	0.41	0.63	0.61	0.78	
Eye	0.20	0.41	0.37	0.42	
Head and neck	0.23	0.44	0.37	0.46	
Kidneys	0.50	0.82	0.78	0.71	
Lining	0.37	0.35	0.32	0.31	
Liver	0.33	0.33	0.33	0.33	
Lungs	0.12	0.21	0.21	0.21	
Pancreas	0.26	0.50	0.47	0.50	
Prostate	0.50	0.50	0.50	0.50	
Rectum	0.26	0.66	0.55	0.63	
Skin	0.20	0.30	0.22	0.26	
Soft tissues	0.18	0.43	0.37	0.42	
Stomach	0.14	0.30	0.29	0.30	
Testicles	0.23	0.35	0.36	0.35	
Thymus	0.11	0.29	0.25	0.26	
Thyroid gland	0.32	0.47	0.41	0.42	
Uterus	0.26	0.52	0.45	0.49	

 Table 3. Macro average of F1 score for majority of top-3 WSI retrievals. Best results highlighted for each organ. [The results for

 GigaPath WSI will be delayed due to the significant computational resources required for processing.]

organ	Yottixel	Yottixel+UNI	Yottixel+Virchow	Yottixel+GigaPath	GigaPath-WSI
Adrenal glands	0.25	0.43	0.38	0.41	
Bladder	0.50	0.68	0.66	0.66	
Brain	0.28	0.43	0.44	0.42	
Breast	0.16	0.30	0.23	0.25	
Cervix	0.12	0.30	0.30	0.35	
Colon	0.50	0.58	0.57	0.58	
Esophagus	0.37	0.61	0.60	0.76	
Eye	0.20	0.37	0.39	0.43	
Head and neck	0.23	0.43	0.30	0.43	
Kidneys	0.50	0.78	0.77	0.70	
Lining	0.38	0.35	0.32	0.37	
Liver	0.33	0.33	0.33	0.33	
Lungs	0.11	0.22	0.23	0.22	
Pancreas	0.22	0.47	0.50	0.50	
Prostate	0.50	0.5	0.50	0.50	
Rectum	0.28	0.57	0.52	0.53	
Skin	0.21	0.30	0.23	0.24	
Soft tissues	0.18	0.45	0.38	0.42	
Stomach	0.15	0.35	0.32	0.30	
Testicles	0.26	0.38	0.37	0.34	
Thymus	0.11	0.32	0.29	0.28	
Thyroid gland	0.32	0.47	0.42	0.43	
Uterus	0.26	0.52	0.44	0.52	

Table 4. Macro average of F1 score for majority of top-5 WSI retrievals. Best results highlighted for each organ. [The results for GigaPath WSI will be delayed due to the significant computational resources required for processing.]

organ	Yottixel	Yottixel+UNI	Yottixel+Virchow	Yottixel+GigaPath	GigaPath-WSI
Adrenal glands	0.25	0.36	0.35	0.34	
Bladder	0.48	0.70	0.63	0.69	
Brain	0.29	0.44	0.43	0.45	
Breast	0.15	0.31	0.24	0.26	
Cervix	0.11	0.23	0.29	0.28	
Colon	0.46	0.56	0.54	0.55	
Esophagus	0.42	0.61	0.59	0.61	
Eye	0.27	0.36	0.36	0.35	
Head and neck	0.23	0.28	0.29	0.39	
Kidneys	0.52	0.76	0.68	0.67	
Lining	0.27	0.38	0.37	0.37	
Liver	0.33	0.33	0.33	0.33	
Lungs	0.11	0.20	0.21	0.18	
Pancreas	0.23	0.47	0.45	0.45	
Prostate	0.50	0.50	0.50	0.50	
Rectum	0.26	0.56	0.37	0.53	
Skin	0.19	0.23	0.23	0.24	
Soft tissues	0.19	0.46	0.37	0.40	
Stomach	0.14	0.35	0.29	0.30	
Testicles	0.25	0.41	0.39	0.36	
Thymus	0.10	0.36	0.32	0.29	
Thyroid gland	0.33	0.44	0.44	0.43	
Uterus	0.21	0.46	0.43	0.45	

Methods

Evaluation – We used macro average of F1-score for top-1, majority of top-3, and majority of top-5 WSI retrievals. As the data is imbalanced, using macro average is a rigorous evaluation.

Search Engine - To evaluate the embeddings of models in a zero-shot manner, we needed to choose a dependable search platform that met several essential criteria. First, the platform should allow the integration of a new model into its structure without disrupting its overall design and requiring minimal additional ablation studies. Second, it should have an unsupervised patching algorithm. Third, the platform should be capable of performing patch searches. Fourth, it should support whole-slide image (WSI) searches by utilizing all selected patches. Lastly, the platform should have a proven track record of storage efficiency and search speed, and overall higher accuracy compared to other search engines. After considering these factors, we selected Yottixel for our testing [Kalra2020a, Tizhoosh2024, Lahr2024]. As Figure 1 illustrates, Yottixel topology can easily integrate any deep model.

Data – We used The Cancer Genome Atlas diagnostic slides consisting of 11,444 WSIs of 9,339 patients covering 23 organs and 117 cancer subtypes. Tables TA1 to TA23 in the Appendix provide details of all subtypes for each organ, number of patients and whole slide images. TCGA Projects (e.g., lung adenocarcinoma, LUAD, and lung squamous cell carcinoma, LUSC) are very generic terms, using large buckets for classification. For example, in lung Adenocarcinoma and

Squamous Cell Carcinoma cover about 98% of cases; however, the subtypes are incredibly helpful to understand biology and prognosis—and ultimately treatment. For instance, bronchioalveolar adenocarcinoma (now called *lepidic*) is typically treated successfully with surgery alone. Adenocarcinoma with mixed subtypes is more likely to be larger, present with metastases, and show worsened clinical outcomes. Most studies have rather used the generic tumor types and not detailed subtyping for retrieval (e.g., see [Kalra2020b]).

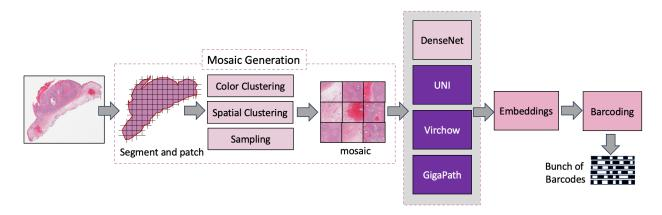

Figure 1. Yottixel indexing and search allows easy integration of any deep model. The "mosaic" generation provides a small set of representative patches that can be fed into any deep model (DenseNet in original Yottixel configuration). Foundation models such as UNI, Virchow and GigaPath can simply be integrated with Yottixel structure without inferring with its overall design. Barcoding of patch embeddings will deliver "bunch of barcodes" as the index of WSI. Through "medium-of-minimum" Hamming distance calculation, WSIs can be compared.

Patching WSIs – We used the Yottixel patching method, which consists of two unsupervised stages. In the first stage, we segment the whole slide image (WSI) into different regions based on color composition using k-means clustering. We do this to capture the pattern variability within the WSI from a computer vision perspective, separating regions like blood stains, muscle tissue, fat, etc. Based on my visual inspection of different WSIs, we typically set the number of color clusters to 9 [Kalra2020a]. In the second stage, we select a small percentage of representative patches from each color-segmented region while preserving spatial diversity. We accomplish this using k-means clustering again, but this time we group patches based on their location within each color region. Unlike the default settings in the Yottixel paper that uses 1024x1024 patches, we output patches in 224x224 pixel dimensions to accommodate the foundation models, and we use 2% of the representative patches instead of 5%. The result is a "mosaic" of patches that represent the entire WSI in a compact manner. This mosaic dramatically reduces the computational burden compared to processing the entire gigapixel WSI, while still capturing the key visual patterns and structures present in the slide.

Models for Search Engine

UNI is a self-supervised vision encoder based on a large Vision Transformer (ViT-L) architecture [Chen2024]. It was pretrained on the Mass-100K dataset, which comprises over 100 million tissue patches extracted from 100,426 H&E whole-slide images (WSIs) spanning 20 major tissue types. The pretraining process utilized the DINOv2 self-

supervised learning approach, which employs student-teacher knowledge distillation and masked image modeling. UNI's training involved two main loss objectives: self-distillation loss and masked image modeling loss. The model was developed using a total of 100,130,900 images at various resolutions, including 75,832,905 images at 256x256 pixels and 24,297,995 images at 512x512 pixels, all at 20x magnification.

Virchow is a large-scale self-supervised vision model for computational pathology [Vorontsov2024]. It is based on a Vision Transformer (ViT) architecture, specifically using the ViT-H/14 (ViT-Huge) configuration with 632 million parameters. Virchow was pretrained on a dataset of approximately 1.5 million H&E stained whole-slide images (WSIs) from about 100,000 patients, spanning 17 high-level tissue types. The pretraining data includes both cancerous and benign tissues, collected via biopsy (63%) and resection (37%). Similar to UNI, the model was trained using the DINO v.2 self-supervised learning framework. Virchow processes 224x224 pixel tissue tiles extracted from WSIs at 20x magnification (0.5 microns per pixel). The training involved approximately 2 billion tiles sampled from a pool of about 13 billion available tissue tiles.

GigaPath is a vision transformer architecture for pretraining large pathology foundation models on gigapixel whole-slide images (WSIs) [Xu2024]. It is pretrained on an extensive dataset comprising 1.3 billion 256x256 image tiles extracted from 171,189 pathology slides sourced from over 30,000 patients across 28 cancer centers in the Providence health network. This dataset encompasses 31 major tissue types, significantly surpassing the scale of previous datasets like TCGA. GigaPath employs a two-stage pretraining approach, beginning with image-level self-supervised learning using DINOv2 and progressing to whole-slide-level self-supervised learning through a masked autoencoder combined with the LongNet architecture. This adaptation allows for effective ultra-large-context modeling, capturing both local and global patterns across the entire slide. GigaPath's architecture enables it to process tens of thousands of image tiles, resulting in state-ofthe-art performance across various digital pathology tasks.

Size GPU Time Embed Size Storage (BoB) DensNet 6,953,856 30 minutes 1024 1500MB UNI 303,350,784 552 minutes 1024 1500MB Virchow 631,229,184 1,247 minutes 1280 1983MB GigaPath 1.134,953,984 1.589 minutes 1536 2382MB					
UNI 303,350,784 552 minutes 1024 1500MB Virchow 631,229,184 1,247 minutes 1280 1983MB	I	Size	GPU Time	Embed Size	Storage (BoB)
Virchow 631,229,184 1,247 minutes 1280 1983MB	DensNet	6,953,856	30 minutes	1024	1500MB
	UNI	303,350,784	552 minutes	1024	1500MB
GigaPath 1,134,953,984 1,589 minutes 1536 2382MB	Virchow	631,229,184	1,247 minutes	1280	1983MB
	GigaPath	1,134,953,984	1,589 minutes	1536	2382MB
GigaPath-WSI 1,221,284,864 - 786 1.65MB	GigaPath-WSI	1,221,284,864	-	786	1.65MB

Table 5. Details of models used by Yottixel to acquire patch embedding. GigaPath-WSI (the last row) is independent from Yottixel as it can generate a single embedding for WSI.

Discussions

Accurately subtyping cancerous tissue remains a significant challenge in diagnostic pathology. The potential of image retrieval techniques as tools for aiding diagnosis, through similarity matching with evidently diagnosed past cases, has garnered attention in recent years. Foundation models trained on vast collections of whole slide images (WSIs), expected to deliver expressive and semantically correct embeddings, have generated optimism about the feasibility of clinical-grade image retrieval systems. However, findings from this validation study reveal that there is still considerable progress to be made before these models can be effectively utilized in clinical settings. The study reported an average F1 score of approximately 44% for zero-shot WSI retrieval tasks, indicating that the current performance of these models is not yet adequate for clinical application.

It is important to contextualize these findings by considering the design and intended use of the foundation models, such as UNI, Virchow, and patch-based backbone of GigaPath, which were primarily developed for patch-level analysis and representation learning, not for WSI-level retrieval tasks. As such, their performance in this study should be seen as an exploration of their potential in a new context rather than a definitive assessment of their value to the field. The WSI-to-WSI matching methodology employed by the Yottixel search engine, which patches WSIs and applies a median-of-minimum strategy, may influence the observed performance. However, literature does not provide any other patch-based scheme for WSI-to-WSI comparison.

The challenge of representing an entire WSI with a single vector remains unresolved in computational pathology. The aggregation technique used in the GigaPath-WSI model shows some improvements, but we were not able to analyze all results. The results for GigaPath WSI will be delayed due to the significant computational resources required for processing.

Hardware constraints currently necessitate the use of patch-based approaches and aggregation methods for WSI analysis. As technology advances and AI models grow in their capability to process larger inputs, it may become feasible to process entire WSIs in a single pass, potentially enabling more holistic representation learning approaches.

While the performance of foundation models in zero-shot WSI retrieval does not yet meet clinical standards, these models may indeed represent significant advancements in patch-level representation learning for histopathology. The challenges identified in this study present opportunities for future research, particularly in WSI-level representation learning, novel aggregation techniques, and retrieval methodologies optimized for histopathology. Significant refinements and alternative strategies are still needed to achieve reliable and accurate cancer tissue subtyping through image search and retrieval.

References

[Bommasani2021] Bommasani, Rishi, Drew A. Hudson, Ehsan Adeli, Russ Altman, Simran Arora, Sydney von Arx, Michael S. Bernstein et al. "On the opportunities and risks of foundation models." arXiv preprint arXiv:2108.07258 (2021).

[Lahr2024] Lahr I, Alfasly S, Nejat P, Khan J, Kottom L, Kumbhar V, Alsaafin A, Shafique A, Hemati S, Alabtah G, Comfere N, Murphree D, Mangold A, Yasir S, Meroueh C, Boardman L, Shah VH, Garcia JJ, Tizhoosh HR. Analysis and Validation of Image Search Engines in Histopathology. IEEE Rev Biomed Eng. 2024 Jul 12;PP. doi: 10.1109/RBME.2024.3425769. Epub ahead of print. PMID: 38995713.

[Kalra2020a] Kalra, S., Tizhoosh, H. R., Choi, C., Shah, S., Diamandis, P., Campbell, C. J., & Pantanowitz, L. (2020). Yottixel–an image search engine for large archives of histopathology whole slide images. Medical Image Analysis, 65, 101757.

[Tizhoosh2024] Tizhoosh, H. R., & Pantanowitz, L. (2024). On image search in histopathology. Journal of Pathology Informatics, 100375.

[Kalra 2020b] Kalra, S., Tizhoosh, H. R., Shah, S., Choi, C., Damaskinos, S., Safarpoor, A., ... & Pantanowitz, L. (2020). Pan-cancer diagnostic consensus through searching archival histopathology images using artificial intelligence. NPJ digital medicine, 3(1), 31., Chicago

[Chen2024] Chen, R. J., Ding, T., Lu, M. Y., Williamson, D. F., Jaume, G., Song, A. H., ... & Mahmood, F. (2024). Towards a general-purpose foundation model for computational pathology. Nature Medicine, 30(3), 850-862.

[Vorontsov2024] Vorontsov, E., Bozkurt, A., Casson, A., Shaikovski, G., Zelechowski, M., Severson, K., ... & Fuchs, T. J. (2024). A foundation model for clinical-grade computational pathology and rare cancers detection. Nature Medicine, 1-12.

[Xu2024] Xu, H., Usuyama, N., Bagga, J., Zhang, S., Rao, R., Naumann, T., ... & Poon, H. (2024). A wholeslide foundation model for digital pathology from real-world data. Nature, 1-8.

Appendix

Table A1. Soft Tissues

Primary Diagnosis	Patients	WSIs
Dedifferentiated liposarcoma	57	87
Fibromyxosarcoma	24	141
Leiomyosarcoma, NOS	97	152
Malignant fibrous histiocytoma	12	54
Malignant peripheral nerve sheath tumor	9	27
Synovial sarcoma, spindle cell	6	12
Undifferentiated sarcoma	34	107

Table A2. Rectum

Adenocarcinoma, NOS	133	134
Adenocarcinoma in tubulovillous adenoma	8	8
Mucinous adenocarcinoma	15	15
Tubular adenocarcinoma	5	5

Table A3. Lining of the chest or abdomen

Epithelioid mesothelioma, malignant	51	62
Mesothelioma, biphasic, malignant	18	19
Mesothelioma, malignant	5	5

Table A4. Thymus

Thymic carcinoma, NOS	11	11
Thymoma, type A, malignant	14	25
Thymoma, type AB, NOS	7	7
Thymoma, type AB, malignant	31	39
Thymoma, type B1, malignant	12	35
Thymoma, type B2, NOS	5	5
Thymoma, type B2, malignant	25	43
Thymoma, type B3, malignant	13	13

Table A5. Pancreas

Adenocarcinoma, NOS	18	18
Infiltrating duct carcinoma, NOS	150	176
Mucinous adenocarcinoma	5	5
Neuroendocrine carcinoma, NOS	8	8

Table A6. Thyroid gland

Nonencapsulated sclerosing carcinoma	4	5
Papillary adenocarcinoma, NOS	355	365
Papillary carcinoma, columnar cell	38	38
Papillary carcinoma, follicular variant	105	107

Table A7. Cervix

Adenocarcinoma, NOS	7	7
Adenocarcinoma, endocervical type	18	18
Adenosquamous carcinoma	5	6
Mucinous adenocarcinoma, endocervical type	17	17
Squamous cell carcinoma, NOS	157	163
Squamous cell carcinoma, keratinizing, NOS	24	27
Squamous cell carcinoma, large cell, nonkeratinizing, NOS	36	36

Table A8. Prostate

Adenocarcinoma, NOS	399	445
Infiltrating duct carcinoma, NOS	4	4

Table A9. Eye

Epithelioid cell melanoma	12	12
Mixed epithelioid and spindle cell melanoma	39	39
Spindle cell melanoma, NOS	19	19
Spindle cell melanoma, type B	9	9

Table A10. Colon

Adenocarcinoma, NOS	382	389	
---------------------	-----	-----	--

Mucinous adenocarcinoma	62	63
-------------------------	----	----

Table A11. Testicles

None	16	43
Embryonal carcinoma, NOS	26	42
Mixed germ cell tumor	27	50
Seminoma, NOS	66	94
Teratoma, benign	5	13
Yolk sac tumor	4	6

Table A12. Uterus

Carcinosarcoma, NOS	11	19
Endometrioid adenocarcinoma, NOS	376	416
Mullerian mixed tumor	45	71
Papillary serous cystadenocarcinoma	4	4
Serous cystadenocarcinoma, NOS	118	134

Table A13. Esophagus

Adenocarcinoma, NOS	65	65
Squamous cell carcinoma, NOS	84	86
Squamous cell carcinoma, keratinizing, NOS	5	5

Table A14. Bladder

Papillary transitional cell carcinoma	66	66
Transitional cell carcinoma	317	388

Table A15. Adrenal gland

Adrenal cortical carcinoma	56	227
Extra-adrenal paraganglioma, NOS	17	18
Extra-adrenal paraganglioma, malignant	6	6
Paraganglioma, NOS	4	4
Pheochromocytoma, NOS	110	117
Pheochromocytoma, malignant	37	47

Table A16. Liver

Combined hepatocellular carcinoma and cholangiocarcinoma	6	6
Hepatocellular carcinoma, NOS	350	364
Hepatocellular carcinoma, clear cell type	4	4

Table A17. Skin

Amelanotic melanoma	7	7
Epithelioid cell melanoma	7	7
Malignant melanoma, NOS	384	424
Nodular melanoma	21	22
Superficial spreading melanoma	5	5

Table A18. Lungs

Acinar cell carcinoma	19	19
Adenocarcinoma, NOS	293	334
Adenocarcinoma with mixed subtypes	98	104
Basaloid squamous cell carcinoma	13	13
Bronchio-alveolar carcinoma, mucinous	5	5
Bronchiolo-alveolar carcinoma, non-mucinous	16	16
Mucinous adenocarcinoma	12	16
Papillary adenocarcinoma, NOS	20	29
Papillary squamous cell carcinoma	4	4
Solid carcinoma, NOS	6	6
Squamous cell carcinoma, NOS	445	479
Squamous cell carcinoma, keratinizing, NOS	13	13

Table A19. Stomach

Adenocarcinoma, NOS	150	153
Adenocarcinoma, intestinal type	82	84
Carcinoma, diffuse type	65	72
Mucinous adenocarcinoma	22	23

Papillary adenocarcinoma, NOS	8	9
Signet ring cell carcinoma	14	14
Tubular adenocarcinoma	73	85

Table A20. Head and Neck

Basaloid squamous cell carcinoma	9	9
Squamous cell carcinoma, NOS	383	400
Squamous cell carcinoma, keratinizing, NOS	52	56
Squamous cell carcinoma, large cell, nonkeratinizing, NOS	5	6

Table A21. Breast

Infiltrating duct and lobular carcinoma	26	27
Infiltrating duct carcinoma, NOS	757	805
Infiltrating duct mixed with other types of carcinoma	19	20
Infiltrating lobular mixed with other types of carcinoma	7	7
Intraductal papillary adenocarcinoma with invasion	6	7
Lobular carcinoma, NOS	191	204
Medullary carcinoma, NOS	6	7
Metaplastic carcinoma, NOS	13	13
Mucinous adenocarcinoma	16	20

Table A22. Brain

Astrocytoma, NOS	59	104
Astrocytoma, anaplastic	122	164
Glioblastoma	389	860
Mixed glioma	130	216
Oligodendroglioma, NOS	107	204
Oligodendroglioma, anaplastic	72	155

Table A23. Kidneys

Clear cell adenocarcinoma, NOS	500	506
Papillary adenocarcinoma, NOS	276	300

Renal cell carcinoma, NOS	13	13
Renal cell carcinoma, chromophobe type	109	121