

# Brain Tumor Segmentation (BraTS) Challenge 2024: Meningioma Radiotherapy Planning Automated Segmentation

Dominic LaBella <sup>1</sup> Katherine Schumacher <sup>2</sup> Michael Mix <sup>2</sup> Kevin Leu <sup>3</sup> Shan McBurney-Lin <sup>3</sup> Pierre Nedelec <sup>3</sup> Javier Villanueva-Meyer <sup>3</sup> Jonathan Shapey <sup>4</sup> Tom Vercauteren <sup>5</sup> Kazumi Chia <sup>6</sup> Omar Al-Salihi <sup>6</sup> Justin Leu <sup>7</sup> Lia Halasz <sup>7</sup> Yury Velichko <sup>8</sup> Chunhao Wang <sup>1</sup> John Kirkpatrick <sup>1</sup> Scott Floyd <sup>1</sup> Zachary J. Reitman <sup>1</sup> Trey Mullikin <sup>1</sup> Ulas Bagci <sup>9</sup> Sean Sachdev <sup>8</sup> Jona A. Hattangadi-Gluth <sup>10</sup> Tyler M. Seibert <sup>10,11,12</sup> Nikdokht Farid <sup>11</sup> Connor Puett <sup>10</sup> Matthew W. Pease <sup>13</sup> Kevin Shiue <sup>14</sup> Syed Muhammad Anwar <sup>15,16</sup> Shahriar Faghani <sup>17</sup> Peter Taylor <sup>2</sup> Muhammad Ammar Haider <sup>18</sup> Pranav Warman <sup>19</sup> Jake Albrecht <sup>20</sup> András Jakab <sup>21</sup> Mana Moassefi <sup>22</sup> Verena Chung <sup>20</sup> Alejandro Aristizabal <sup>23,24</sup> Alexandros Karargyris <sup>23</sup> Hasan Kassem <sup>23</sup> Sarthak Pati <sup>25,26,27</sup> Micah Sheller <sup>28,23</sup> Aaron Coley <sup>29</sup> Christina Huang <sup>1</sup> Siddharth Ghanta <sup>29</sup> Alex Schneider <sup>29</sup> Conrad Sharp <sup>29</sup> Rachit Saluja <sup>30</sup> Florian Kofler <sup>31,32,33,34</sup> Philipp Lohmann <sup>35,36</sup> Phillipp Vollmuth <sup>37,38</sup> Louis Gagnon <sup>39</sup> Maruf Adewole <sup>40</sup> Hongwei Bran Li <sup>41,42,43</sup> Anahita Fathi Kazerooni <sup>44,45</sup> Nourel Hoda Tahon <sup>46</sup> Udunna Anazodo <sup>47</sup> Ahmed W. Moawad <sup>48</sup> Bjoern Menze <sup>49,42</sup> Marius George Linguraru <sup>15,16</sup> Mariam Aboian <sup>44</sup> Benedikt Wiestler <sup>42</sup> Ujjwal Baid <sup>26,50</sup> Gian-Marco Conte <sup>51</sup> Andreas M. Rauschecker <sup>3</sup> Ayman Nada <sup>46</sup> Aly H. Abayazeed <sup>52</sup> Raymond Huang <sup>53</sup> Maria Correia de Verdier <sup>54,55</sup> Jeffrey D. Rudie <sup>55,3</sup> Spyridon Bakas <sup>26,56,13,57</sup> Evan Calabrese <sup>58,3</sup>

<sup>1</sup> Department of Radiation Oncology, Duke University Medical Center, Durham, NC, USA

<sup>2</sup> Department of Radiation Oncology, SUNY Upstate Medical University, Syracuse, NY, USA

<sup>3</sup> Center for Intelligent Imaging (ci2), Department of Radiology and Biomedical Imaging, University of California San Francisco (UCSF), San Francisco, CA, USA

<sup>4</sup> Department of Neurosurgery, King's College Hospital, London, United Kingdom

<sup>5</sup> School of Biomedical Engineering and Imaging Sciences, King's College London, London, United Kingdom

<sup>6</sup> Guy's and St Thomas' NHS Foundation Trust

<sup>7</sup> Department of Radiation Oncology, University of Washington, Seattle, WA, USA

<sup>8</sup> Department of Radiology, Northwestern University, Evanston, IL, USA

<sup>9</sup> Department of Radiation Oncology, Northwestern University, Evanston, IL, USA

<sup>10</sup> Department of Radiation Medicine and Applied Sciences, University of California San Diego, La Jolla, CA, USA

<sup>11</sup> Department of Radiology, University of California San Diego, La Jolla, CA, USA

<sup>12</sup> Department of Bioengineering, University of California San Diego, La Jolla, CA, USA

<sup>13</sup> Department of Neurological Surgery, Indiana University School of Medicine, Indianapolis, IN, USA

<sup>14</sup> Department of Radiation Oncology, Indiana University, Indianapolis, IN, USA

<sup>15</sup> Children's National Hospital, Washington DC, USA

<sup>16</sup> George Washington University, Washington DC, USA

<sup>17</sup> Mayo Clinic, Rochester, MN, USA

<sup>18</sup> CMH Lahore Medical College, Lahore, Pakistan

<sup>19</sup> Duke University Medical Center, School of Medicine, Durham, NC, USA

<sup>20</sup> Sage Bionetworks, USA

<sup>21</sup> University of Zürich, Zürich, Switzerland

<sup>22</sup> Artificial Intelligence Lab, Department of Radiology, Mayo Clinic, Rochester, MN, USA

<sup>23</sup> MLCommons

<sup>24</sup> Factored AI

<sup>25</sup> Center For Federated Learning in Medicine, Indiana University, Indianapolis, IN, USA

<sup>26</sup> Division of Computational Pathology, Department of Pathology and Laboratory Medicine, Indiana University School of Medicine, Indianapolis, IN, USA

<sup>27</sup> Medical Working Group, MLCommons, San Francisco, CA, USA

<sup>28</sup> Intel

<sup>29</sup> Duke University, Durham, NC, USA

<sup>30</sup> Cornell University, Ithaca, NY, USA

<sup>31</sup> Helmholtz AI, Helmholtz Munich, Germany

<sup>32</sup> Department of Informatics, Technical University Munich, Germany

<sup>33</sup> TranslaTUM - Central Institute for Translational Cancer Research, Technical University of Munich, Germany

- 34 Department of Diagnostic and Interventional Neuroradiology, School of Medicine, Klinikum rechts der Isar, Technical University of Munich, Germany
- 35 Institute of Neuroscience and Medicine (INM-4), Research Center Juelich, Juelich, Germany
- 36 Department of Nuclear Medicine, University Hospital RWTH Aachen, Aachen, Germany
- 37 Department of Medical Image Computing, German Cancer Research Center (DKFZ), Heidelberg, Germany
- 38 Department of Neuroradiology, University Hospital Bonn, Bonn Germany
- 39 Department of Radiology and Nuclear Medicine, Université Laval, Québec, Québec, Canada
- 40 Medical Artificial Intelligence (MAI) Lab, Crestview Radiology, Lagos, Nigeria
- 41 Athinoula A Martinos Center for Biomedical Imaging, Massachusetts General Hospital, Boston, MA, USA
- 42 Department of Neuroradiology, Technical University of Munich, Munich, Germany
- 43 University of Zurich, Switzerland
- 44 Children's Hospital of Philadelphia, University of Pennsylvania, Philadelphia, PA, USA
- 45 Center for AI and Data Science for Integrated Diagnostics (AI2D) and Center for Biomedical Image Computing and Analytics (CBICA), University of Pennsylvania, Philadelphia, PA, USA
- 46 University of Missouri, Columbia, MO, USA
- 47 Montreal Neurological Institute (MNI), McGill University, Montreal, QC, Canada
- 48 Mercy Catholic Medical Center, Darby, PA, USA
- 49 Biomedical Image Analysis and Machine Learning, Department of Quantitative Biomedicine, University of Zurich, Switzerland
- 50 Center for Federated Learning in Medicine, Indiana University, Indianapolis, IN, USA
- 51 Department of Radiology, Mayo Clinic, Rochester, MN, USA
- 52 Neosoma Inc. Stanford Medicine, Stanford, CA, USA
- 53 Department of Radiology, Brigham and Women's Hospital, Boston, MA, USA
- 54 Department of Surgical Sciences, Section of Neuroradiology, Uppsala University, Uppsala, Sweden
- 55 Department of Radiology, University of California San Diego, CA, USA.
- 56 Department of Radiology and Imaging Sciences, Indiana University School of Medicine, Indianapolis, IN, USA
- 57 Department of Biostatistics and Health Data Science, Indiana University School of Medicine, Indianapolis, IN, USA
- 58 Duke University Medical Center, Department of Radiology, Durham, NC, USA

## Abstract

The 2024 Brain Tumor Segmentation Meningioma Radiotherapy (BraTS-MEN-RT) challenge aims to advance automated segmentation algorithms using the largest known multi-institutional dataset of radiotherapy planning brain MRIs with expert-annotated target labels for patients with intact or post-operative meningioma that underwent either conventional external beam radiotherapy or stereotactic radiosurgery. Each case includes a defaced 3D post-contrast T1-weighted radiotherapy planning MRI in its native acquisition space, accompanied by a single-label "target volume" representing the gross tumor volume (GTV) and any at-risk post-operative site. Target volume annotations adhere to established radiotherapy planning protocols, ensuring consistency across cases and institutions. For pre-operative meningiomas, the target volume encompasses the entire GTV and associated nodular dural tail, while for post-operative cases, it includes at-risk resection cavity margins as determined by the treating institution. Case annotations were reviewed and approved by expert neuroradiologists and radiation oncologists. Participating teams will develop, containerize, and evaluate automated segmentation models using this comprehensive dataset. Model performance will be assessed using the lesion-wise Dice Similarity Coefficient and the 95% Hausdorff distance. The top-performing teams will be recognized at the Medical Image Computing and Computer Assisted Intervention Conference in October 2024. BraTS-MEN-RT is expected to significantly advance automated radiotherapy planning by enabling precise tumor segmentation and facilitating tailored treatment, ultimately improving patient outcomes.

## Keywords

Meningioma, BraTS, Machine Learning, Segmentation, BraTS-Meningioma, Image Analysis Challenge, Artificial Intelligence, AI, Radiation Oncology, Radiotherapy, Stereotactic Radiosurgery, Gamma Knife

©2024 LaBella and Calabrese. License: CC-BY 4.0

## 1. Introduction and Related Works

**M**eningioma is the most common primary intracranial tumor and comprises 40.8% of all CNS tumors and 55.4% of all non-malignant CNS tumors [1, 2, 3]. The vast majority, 99.1%, are non-malignant and can be followed with serial magnetic resonance imaging (MRI) if asymptomatic [3, 4, 5]. WHO grade I comprise 80% of meningioma and standard of care for tumors requiring treatment is maximal surgical resection if surgically accessible. Higher grade meningiomas (World Health Organization [WHO] grades II and III), if left untreated, are associated with higher morbidity and mortality rates and often recur despite optimal management [6, 7, 8, 9]. For WHO grade I meningioma, if gross tumor resection is achieved, then surveillance imaging alone is often appropriate. In cases of subtotal resection or non-resectable tumors, observation or radiotherapy with external beam radiotherapy (EBRT) or stereotactic radiosurgery (SRS) can be considered [10, 11, 12, 13, 14]. The Simpson grading system for meningioma resection classifies resection from a grade of 0 – 5 and helps guide indication for adjuvant radiotherapy [7, 15]. Essentially all grade III and many grade II meningiomas will be treated with radiotherapy, either as a primary treatment modality, as an adjunct in the immediate post-operative setting, and/or in the setting of meningioma recurrence [16, 17, 18]. For WHO grade II and III meningioma, radiotherapy has shown improvement in progression free survival and overall survival [10, 19].

Accurate segmentation of the pre-operative meningioma gross tumor volume (GTV) and clinical target volume (CTV) is essential for radiotherapy planning. The phase II EORTC 22042-026042 study on adjuvant postoperative high-dose radiotherapy for atypical and malignant meningioma defines the GTV as visible tumor which is the region of enhancement on post-operative brain MRI [14]. They define the clinical target volume CTV1 as the GTV and/or sub clinical microscopic tumor (may include the pre-operative tumor bed, peritumoral edema, hyperostotic changes if any, and dural enhancement or thickening as seen in the CT/MRI at diagnosis) plus a 3D 10 mm margin [14]. The CTV2 was defined as the GTV and/or sub clinical microscopic tumor plus a 3D 5 mm margin [14]. The phase II RTOG 0539 study of observation for low-risk meningioma and radiotherapy for intermediate and high-risk meningioma defines GTV as the tumor bed and residual enhancement, including nodular dural tail enhancement, but not small linear dural tail enhancement [12, 13].

Unfortunately, GTV and CTV segmentation is complex, time-consuming, and requires considerable expertise. Automated tumor segmentation on brain MRI has matured into a clinically viable tool that can provide objective assessments of tumor volume and can assist in surgical plan-

ning, radiotherapy, and treatment response assessment. To date, published data on reliable automated methods for meningioma GTV segmentation is limited. Most tumor segmentation studies, including all prior BraTS challenges, have focused exclusively on pre-operative tumors after pre-processing to a  $1\text{mm}^3$  isotropic resampled image space, which limits clinical utility [20, 21, 22, 23, 24, 25, 26]. Segmenting post-operative tumors is a considerably more complex challenge but is also considerably more clinically relevant. Recent studies have reported on post-operative automated segmentation models for glioma, but none known to date have focused on post-operative meningioma segmentation [27, 28]. The BraTS 2023 Meningioma (2023 BraTS-MEN) challenge focused on pre-operative meningioma cases and utilized multi-sequence co-registered brain MRI studies to segment regions of interest including the whole tumor (WT), tumor core (TC), and enhancing tumor (ET) [20]. The TC consisted of all enhancing and non-enhancing tumor. The WT consisted of the TC and all surrounding non-enhancing T2/FLAIR hyperintensity (SNFH). However, in radiotherapy, the SNFH does not play a common role in the delineation of target volumes for meningioma.

Furthermore, previous BraTS challenges utilized skull-stripping, whereas the 2024 Brain Tumor Segmentation Meningioma Radiotherapy (BraTS-MEN-RT) challenge will preserve extracranial structures and instead use automated defacing algorithms to preserve patient anonymity [29]. By including extracranial tissue, using a more generous defacing anonymization algorithm, the automated segmentation models will be more relevant and deployable into clinical workflows. Finally, target labels will consist of a single tumor region (the GTV) in the native acquisition space. To reduce barriers to participation, we will provide software to automatically convert challenge data to a canonical reference space like previous BraTS challenges, as well as to convert resulting labels back to patient native space for subsequent evaluation.

The purpose of the BraTS-MEN-RT challenge is to create a community benchmark for automated segmentation of meningioma GTV based on pre-radiotherapy planning brain MRI exams. This task, if successful, will provide an important tool for the objective delineation of meningioma GTV, which will be the first BraTS challenge that is immediately relevant for radiotherapy planning. Participating teams' automated segmentation models will be open-source, providing both industry partners and clinical researchers the opportunity to utilize and build upon the radiotherapy planning automated segmentation models for meningioma.

## 2. Methods

## 2.1 Data Description

Each case within the BraTS-MEN-RT challenge consists exclusively of radiotherapy planning brain MRI scans in either the pre-operative or post-operative setting. All brain MRI studies included tumors in the field of view that were radiographically or pathologically consistent with meningioma. Brain MRI studies consisted of a single series (3D postcontrast T1-weighted imaging, most commonly spoiled gradient echo or similar (T1c)) in native acquisition space, which mimics the data available for most radiotherapy planning scenarios. This has evolved from the 4 multi-sequence MRI scans that were co-registered to a canonical atlas space, SRI24, with  $1\text{mm}^3$  isotropic resampling that were utilized in each of the BraTS 2023 automated segmentation challenges [20, 26, 24, 25, 30].

## 2.2 Defining Meningioma Target Volume

For the purposes of the BraTS-MEN-RT challenge, there will be a single target volume label. The target volume annotation protocol will differ depending on whether the radiotherapy planning scan was obtained in the pre-operative or post-operative setting.

If the meningioma radiotherapy course was planned in the pre-operative setting, then the target volume label will comprise of the portion of the tumor visible on the T1c brain MRI (Figure 1).

If the meningioma radiotherapy course was planned in the post-operative setting, then the target will comprise of the post-op resection bed and any residual ET on the T1c brain MRI (Figures 2 and 3).

These label definitions are clinically useful in radiotherapy planning and were agreed upon by a coalition of BraTS organizers consisting of board-certified radiation oncologists and board-certified fellowship trained neuroradiologists. The target volume labels were agreed upon after review of the EORTC 22042-026042 and RTOG 0589 annotation protocols [12, 13, 14].

All visible intracranial meningiomas are included in the GTV label, even if they were not treated in the real world clinical scenario (Figure 4). The rationale for labeling all meningioma is to allow the treating radiation oncology team the opportunity to utilize automated segmentations for any and all meningioma within the patient's respective brain MRI. This approach also ensures that automated segmentation algorithm training will not be adversely affected by non-segmented non-target meningiomas.

## 2.3 Participating Sites

Approximately 700 radiotherapy planning T1c brain MRI scans were contributed from 6 academic medical centers across the United States (Table 1) at the time of release

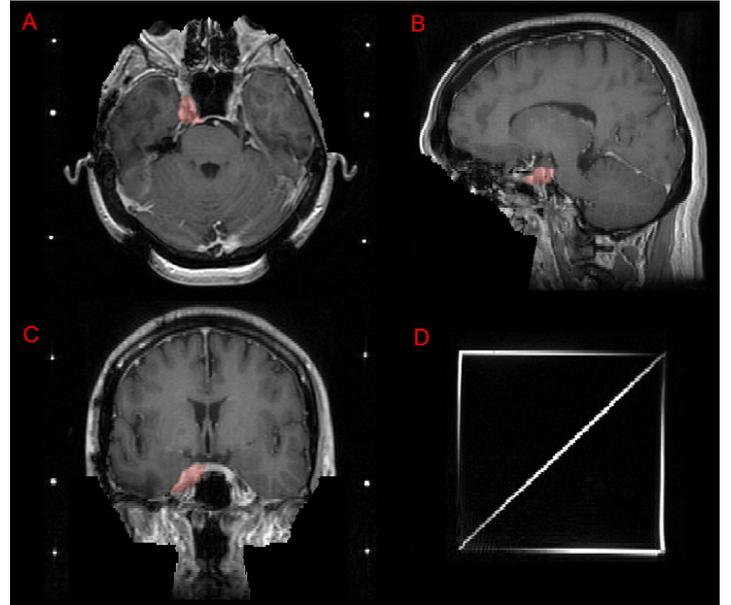

Figure 1: Image panels depicting a case that utilizes a radiation planning Gamma Knife headframe. Panels A, B, and C depict an intact meningioma (red) in Meckel's cave on T1c radiation planning axial, sagittal, and coronal images, respectively. Note that this challenge's defacing technique preserves this meningioma as compared to the BraTS 2023 Meningioma Segmentation challenge's skull-stripping pre-processing technique which would have excluded this case. Panel D shows the SRS localizer box fiducials attached to a standard Gamma Knife headframe.

of the training set in late May 2024. Additional academic centers have the opportunity to contribute additional data prior to the release of validation set images in June-July 2024 and internal evaluation of test set cases in August 2024. Cases were identified based on any pre-operative or post-operative meningioma that had undergone radiotherapy with any radiotherapy technique. Radiotherapy techniques could vary between EBRT or SRS, and utilized either photon, Cobalt-60, or protons as the radiation source. For patients that underwent SRS with GKRS, the stereotactic localizer fiducials are visible within the brain MRI as seen in Figures 1 and 2. The stereotactic localizer fiducials correspond to the real-world Gamma Knife headframe like the unmodified figure depicted by Wiant et al as shown in Figure 5 [31, 32].

Case collection methods were chosen by each participating site independently to promote contribution to the challenge dataset and data contributors were not required to disclose data collection methods or MRI protocol information. Like prior BraTS challenges, imaging parameters including field strength, echo/repetition time, and image resolution, varied considerably between and within institu-

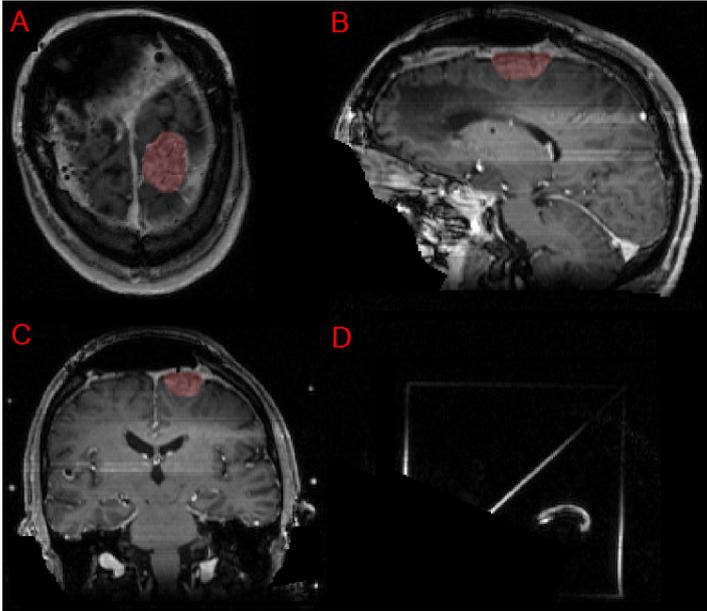

Figure 2: Panels A, B, and C depict an extra-axial meningioma overlying the left frontal lobe in T1c radiotherapy planning axial, sagittal, and coronal views respectively. Note that these images contain “zipper” artifact as demonstrated by the streaking horizontal white lines seen in panels B and C, which may be caused by any combination of radiofrequency interference, inadequate shielding, or hardware issues. Panel D shows the SRS localizer box fiducials attached to a standard Gamma Knife headframe.

tions [20]. Participating sites had the option of submitting their own GTV labels for review for potential inclusion in the BraTS-MEN-RT challenge. However, all site-submitted GTV labels underwent rigorous evaluation by the BraTS expert annotators to ensure consistency with the challenge annotation protocol. If the site-submitted GTV labels did not conform to the challenge annotation protocol, then they underwent manual revision until conformity was met as described in section 2.6.

#### 2.4 Image Data Preprocessing

All radiotherapy planning images underwent pre-processing. This included conversion from DICOM and DICOM-RT to Neuroimaging Informatics Technology Initiative (NIfTI) image file format using `dcmrtstruct2nii` followed by automated defacing using the Analysis of Functional Neuroimages toolbox (AFNI) as seen in Figure 6 [33, 34, 35].

This decision was made due to the superior performance of increased inclusion of meningioma tumors within the respective pre-processed brain MRI using the AFNI defacing method compared to other defacing algorithms [33, 34, 36].

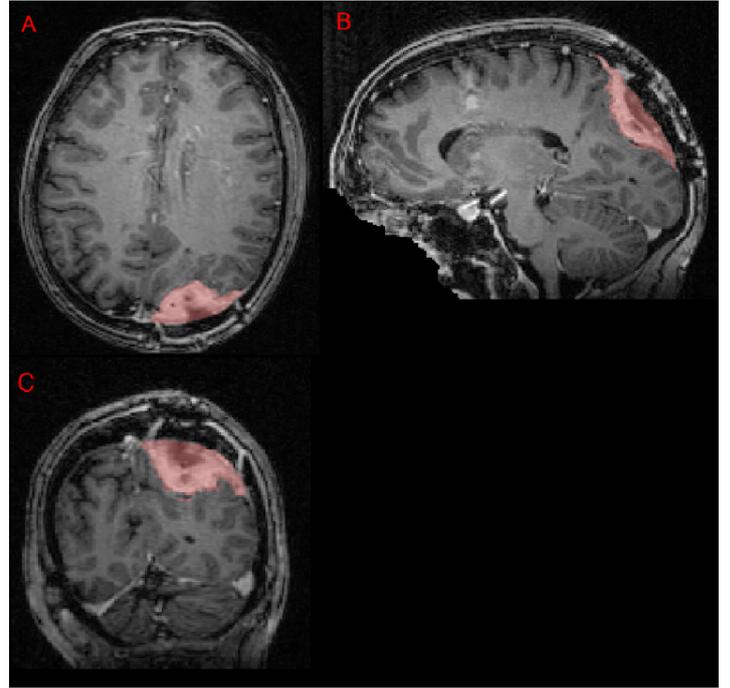

Figure 3: Panels A, B, and C showing a postoperative left parietal meningioma target volume (red) in the axial, sagittal, and coronal planes, respectively, as delineated by the treating institution.

Table 1: This table presents the total number of cases provided by each institution at the time of training data release in late May 2024. Note that the training data was released with ground truth labels. The included institutions are University of California San Francisco (UCSF), State University of New York Upstate Medical University (SUNY), University of Washington (UW), University of Missouri (MISS), Duke University (Duke), and University of San Diego (UCSD).

	Total Count
<b>Overall</b>	800
UCSF	240
SUNY	220
UW	150
MISS	90
DUKE	60
UCSD	30

All radiotherapy structures provided within the DICOM-RT structure sets were evaluated, and only the treating institutions’ GTV structure for each respective case was included in the dataset. The institutions’ GTV structure was set as the starting target label before manual revision.

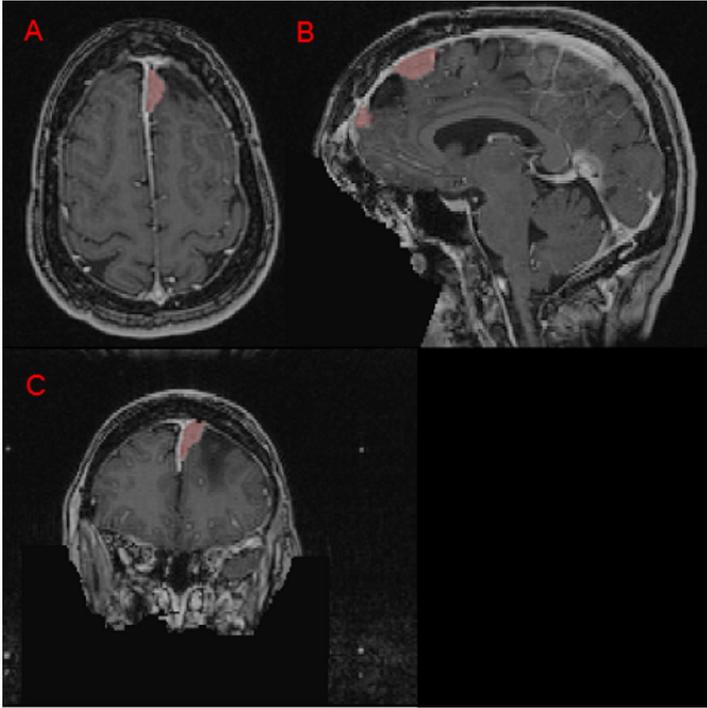

Figure 4: Panels A, B, and C depict an anterior left falx meningioma (red) on axial, sagittal, and coronal images respectively. Panel B demonstrates an area of hypointense edema between two separate anterior falx meningiomas. Note that the hypointense edema region is not labeled since this is not typically treated in meningioma radiotherapy. Panel C shows a coronal slice demonstrating the distinct intensity difference between the zero T1c intensity, true black, defaced region (blue arrow) compared to the low T1c intensity, gray, region outside the patient's head (green arrow).

Manual quality control was performed on all pre-processed images to ensure adequate image preparation without total exclusion of meningioma. If there was only partial inclusion of meningioma within the face anonymized brain MRI as seen in Figure 7, then that respective case was still included within the dataset after manual revision of the face anonymized brain MRI mask to ensure total meningioma volume inclusion. If the AFNI defacing algorithm removed meningioma from the field-of-view in its entirety, then the case was removed from the challenge dataset. All manual quality control was performed using ITKSnap, a free open-source, multi-platform interactive software application used to navigate and manually segment structures in 3D and 4D biomedical images [37].



Figure 5: A Leksell Model G GK headframe fixed to a skull phantom. This figure shows the CT fiducial box that is used to orient the image reference frame in LGP.

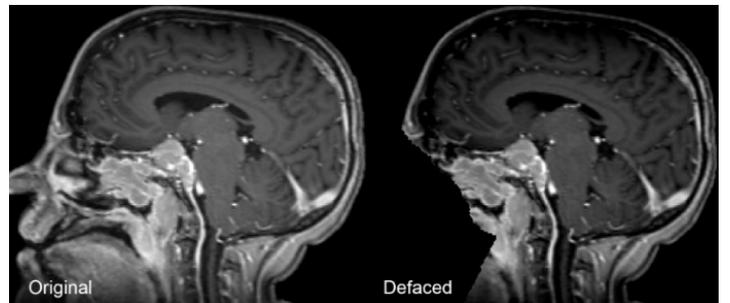

Figure 6: Example of a brain MRI before and after automated defacing.

## 2.5 Automated Pre-segmentation

For cases that did not have a GTV provided by the treating institution, a pre-segmentation algorithm was performed on the respective brain MRI. A deep convolutional neural network-based automated segmentation model, nnUnet, was used for automated GTV pre-segmentation [38]. The initial model was trained on the 1424 brain MRI from the BraTS 2023 Intracranial Meningioma Segmentation Challenge (2023 BraTS-MEN) [20, 21]. However, the cases in the 2023 BraTS-MEN challenge consisted of treatment naive skull-stripped multi-sequence images that were co-registered to the SRI24 atlas with isotropic  $1mm^3$  resam-

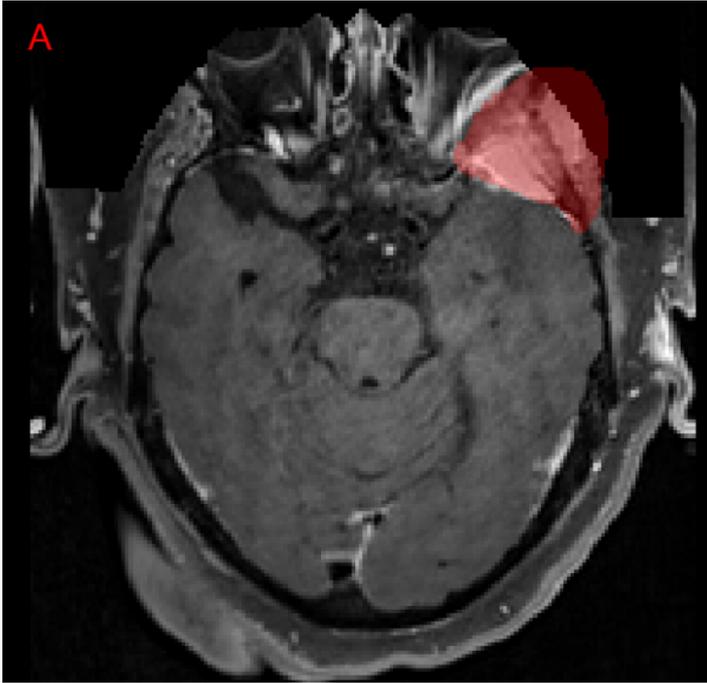

Figure 7: Example of an axial MRI image-label pair slice where the treating institution’s meningioma GTV extended outside of the defaced image.

pling, which limits generalization to post-operative and post-treatment tumors in native acquisition space and with face removal [39]. The multi-sequence images included T1-weighted (T1), T2-weighted (T2), T2-FLAIR (FLAIR), and T1c. The 2023 BraTS-MEN cases had multi-compartment labels consisting of an ET, TC, and surrounding non-enhancing T2/FLAIR hyperintensity. Therefore, in order to most accurately reflect the image and labels used in the BraTS-MEN-RT challenge, only the TC region of interest and the T1c skull-stripped image were used for training of the pre-segmentation algorithm. The TC region of interest consisted of the addition of the ET label (blue) and non-enhancing TC label (red) as shown in Figure 8, which is an unmodified figure from LaBella et al [20, 21]. The pre-segmentation model was applied to all of the cases without institution GTV labels, which comprised only about 10% of the overall case data. The automated pre-segmentation algorithm was retrained on an iterative basis as additional BraTS-MEN-RT cases were reviewed. The purpose of retraining the model on an iterative basis was to improve its ability to recognize meningioma within the brain MRI.

## 2.6 Manual Corrections

For each meningioma case, after either automated pre-segmentation or processing of the provided institution’s image-label pair, manual review and correction by a se-

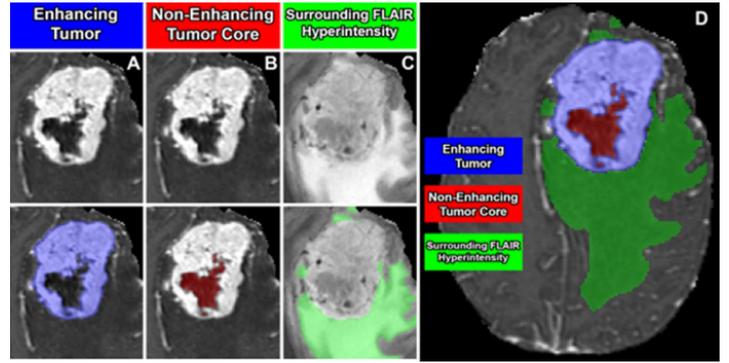

Figure 8: Meningioma sub-compartments considered in the BraTS Pre-operative Meningioma Dataset. Image panels A-C denote the different tumor sub-compartments included in manual annotations; (A) ET (blue) visible on a T1-weighted post-contrast image; (B) the non-enhancing TC (red) visible on a T1-weighted post-contrast image; (C) the surrounding FLAIR hyperintensity (green) visible on a T2/FLAIR-weighted image; (D) combined segmentations generating the final tumor sub-compartment labels provided in the BraTS Pre-operative Meningioma Dataset.

nior radiation oncology resident (D.L.) was performed per the annotation protocol outlined in section 2.2. Common corrective changes included segmenting additional meningioma targets within the image range, smoothing out label edges on adjacent axial slices to most accurately reflect the meningiomas, and correcting for any misregistration between the image-label pair. These common errors are demonstrated in Figure 9. After initial manual review and correction, each case was further reviewed by a fellowship trained neuroradiologist “approver” (E.C.) before inclusion in the challenge dataset. Manual review and corrections were performed using ITKSnap [37].

## 3. Discussion

### 3.1 Potential Benefits of the Challenge

The BraTS 2024 Meningioma challenge leverages a unique and extensive dataset, offering significant advancements in the automated segmentation of meningiomas on radiotherapy planning brain MRI. By focusing on a single T1c MRI sequence in its native resolution, BraTS-MEN-RT addresses the need for clinically practical and easily deployable models. This approach contrasts with previous BraTS challenges that often required multiple MRI sequences and pre-processing steps including co-registration to an atlas space with isotropic resampling and extensive skull-stripping [20, 22, 23, 25, 24, 26]. After completion of the challenge,

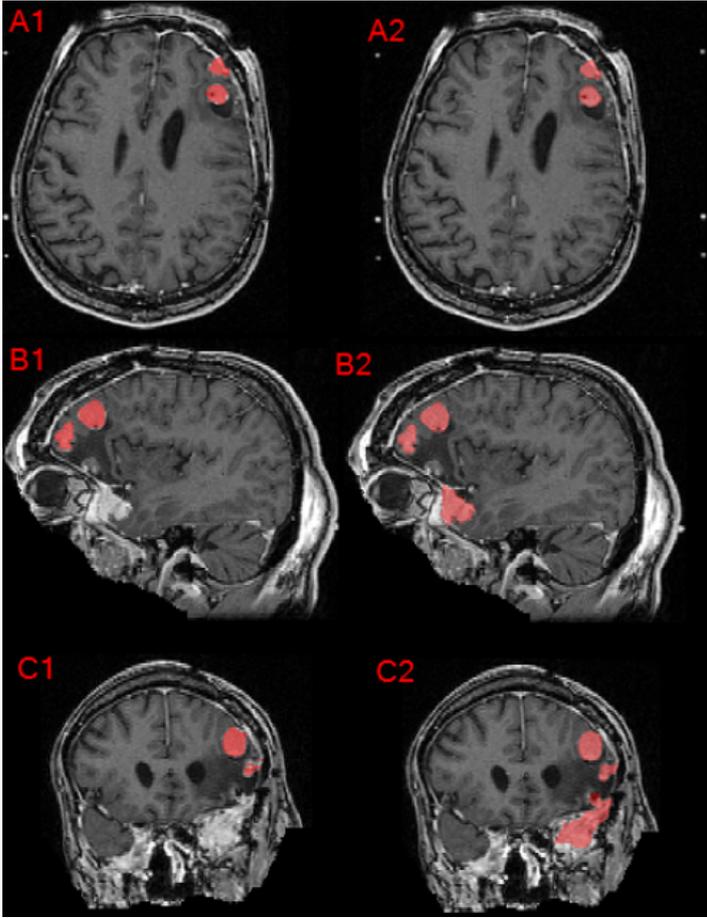

Figure 9: Axial, sagittal, and coronal brain MRI of a patient with multiple meningioma demonstrating the difference between the provided institution's GTV as seen in panels A1, B1, and C1 compared to the manually revised target label as seen in panels A2, B2, and C2. Note that corrections were made regarding inclusion of additional meningioma, correction of label edges, and inter-axial slice label smoothing.

participating teams' automated segmentation models will be open source, providing both industry partners and clinical researchers the opportunity to utilize and build upon the radiotherapy planning automated segmentation models for meningioma.

### 3.2 Clinical Relevance

In radiation oncology, automated segmentation models of meningioma GTV can immediately accelerate the generation of radiotherapy treatment plans. Automated segmentation models provide consistent and objective tumor volume delineations, which are essential for developing precise and effective radiotherapy plans. By reducing the variability and potential errors associated with manual segmentation, au-

tomated segmentation tools can enhance the overall quality and reproducibility of radiotherapy treatments.

Automated segmentation lays the groundwork for developing predictive models that can non-invasively identify meningioma grade, subtype, and aggressiveness. These models have the potential to serve as tools for assessing tumor progression and response to therapies, thereby facilitating personalized treatment plans. The 2023 BraTS-MEN challenge utilized multi-sequence multi-compartment labels which provide even more diagnostic radiographic data regarding the meningioma cases. Future research can build on these models to develop tools that predict the risk of recurrence and guide follow-up care.

### 3.3 Recommendation to Challenge Participants

Participants in the BraTS-MEN-RT challenge are encouraged to use additional public meningioma image datasets, such as the 1424 pre-operative intact meningioma cases from the 2023 BraTS-MEN challenge [20, 21]. In order to best match the case data in the BraTS-MEN-RT challenge, only the T1c sequence and a single target label should be included. The 2023 BraTS-MEN challenge's TC region of interest best represents the BraTS-MEN-RT target label. The TC region of interest comprises the enhancing tumor (blue) and the non-enhancing tumor core (red) as seen in Figure 8 [20, 21]. Note that the 2023 BraTS-MEN cases underwent pre-processing including skull-stripping and  $1mm^3$  isotropic resampling to the SRI24 atlas space, which may introduce model development difficulties due to the different image spaces between challenges' images [39]. For participants intending to use this data, it is recommended to perform pre-processing and post-processing of the BraTS-MEN-RT data similar to the  $1mm^3$  isotropic resampling in the SRI24 atlas space using the FeTS toolkit and then back to native resolution may assist with model development [39]. Participants must properly cite all additional datasets used in their challenge submissions to ensure proper acknowledgment and reproducibility and to be eligible for awards at the challenge conclusion.

### 3.4 Limitations of the Challenge

Despite the significant advancements, BraTS-MEN-RT faces several limitations that must be acknowledged:

#### 3.4.1 Single Modality Focus

The reliance on a single T1c imaging modality may not capture the full heterogeneity of meningiomas and the surrounding tissue. Multimodal imaging approaches, which integrate data from different MRI sequences or other imaging techniques such as CT or PET, could provide more comprehensive insights into tumor characteristics and help with

target volume delineation [40]. CT imaging best demonstrates bony changes associated with meningioma including hyperostosis, osteolysis, and pneumosinus dilatans [40]. PET labeled with somatostatin receptor II ligands showed an increased sensitivity for detection and delineation of meningioma when compared to T1c brain MRI, especially near the skull base, falx area, orbit, and sagittal and cavernous sinus due to transosseous growth [40].

The 2023 BraTS-MEN challenge had a focus on diagnostics and interval changes in tumor region of interest volumes and therefore utilized a multi-sequence brain MRI and multi-label dataset. Incorporating multiple imaging modalities introduces additional complexity in data processing and model training, and the RTOG and EORTC only require T1c image sequences for radiotherapy planning, and therefore we only utilized T1c images [12, 13, 14].

#### 3.4.2 Variability in MRI Acquisition

Differences in MRI acquisition protocols across participating institutions can affect the consistency and generalizability of the automated segmentation models. Variations in scanner types, imaging parameters, and patient head immobilization may introduce biases that are difficult to account for, even with rigorous data pre-processing and standardization efforts. Ensuring model robustness across different imaging conditions remains a significant challenge. However, by including patients that undergo EBRT and SRS, we offer a more heterogeneous dataset that can help create more generalizable automated tumor segmentation models.

#### 3.4.3 Clinical Utility

While automated segmentation models hold great promise, translating these tools into clinical practice involves several hurdles. Clinicians may require additional training to use these tools effectively, and the models must be thoroughly validated in diverse clinical settings to ensure their reliability and accuracy. Additionally, integration with existing clinical workflows and electronic health record systems needs careful consideration to maximize their utility. Many existing commercial radiotherapy planning applications already use automated contouring for a variety of normal organ at risk structures and a limited number of tumor target volume structures. We anticipate that the open-source release of the BraTS-MEN-RT automated segmentation models developed by each of the participating teams will provide both academic researchers and industry partners the opportunity to create robust and generalizable models for their radiotherapy planning applications.

### 3.5 Goals for Future Challenges

As we look beyond the BraTS-MEN-RT challenge, several exciting opportunities for future research and challenges emerge. These future challenges should aim to encompass a broader range of tumor types for radiotherapy planning and to incorporate more comprehensive data, including different imaging modalities like CT simulation imaging and PET. Incorporating additional imaging modalities such as CT and PET can provide more detailed information about tumor characteristics and surrounding anatomy. CT imaging can help in identifying bony changes and delineating tumors near bony structures, while Gallium-68 labeled somatostatin analogs used in PET imaging can enhance the detection and delineation of tumors with high metabolic activity or expression of SSTR ligands [40]. This multimodal approach can lead to more accurate and robust segmentation models.

Examples of other brain tumor types that commonly undergo radiotherapy include gliomas, acoustic neuromas, vestibular schwannoma, and pediatric tumors [41, 42, 43, 44]. Future studies should focus on building large multi-institutional expert annotated radiotherapy planning image datasets for each brain tumor type to facilitate the development of robust automated segmentation models.

Future challenges should ensure that both GTVs and CTVs are included and labeled according to radiation therapy annotation protocol consensus guidelines for the respective tumor types. This comprehensive automated segmentation will allow for the development of models that are more clinically relevant and useful in real world radiotherapy planning.

## 4. Conclusion

The BraTS-MEN-RT challenge provides the largest known dataset of expert annotated meningioma radiotherapy planning brain MRIs and aims to push the boundaries of automated segmentation of meningioma for radiotherapy planning.

This challenge emphasizes the clinical application and relevance of automated segmentation algorithms by utilizing a single T1c brain MRI sequence at its native resolution with one target label. This deliberate choice aims to simplify the integration of participants' models into clinical workflows, enhancing their accessibility and practicality for real-world application.

The potential clinical impact of the BraTS-MEN-RT challenge is substantial. Automated segmentation tools have the capacity to significantly reduce the time and expertise required for manual contouring, which is a critical and time-consuming step in radiotherapy planning [45]. By providing consistent and objective tumor delineations, these tools can enhance the quality and reproducibility of treat-

ment plans, leading to more precise and effective patient care.

## Acknowledgments

Research reported in this publication was partly supported by the National Institutes of Health (NIH) under award numbers: NCI/ITCR U24CA279629, and NCI/ITCR U01CA242871. The content of this publication is solely the responsibility of the authors and does not represent the official views of the NIH.

## Ethical Standards

The work follows appropriate ethical standards in conducting research and writing the manuscript, following all applicable laws and regulations regarding treatment of animals and human subjects. All participating sites had institutional review board (IRB) approval. A waiver for informed consent was provided by each institution's respective IRB.

## Conflicts of Interest

TMS reports honoraria from Varian Medical Systems, WebMD, GE Healthcare, and Janssen; he has an equity interest in CorTechs Labs, Inc. and serves on its Scientific Advisory Board; he receives research funding from GE Healthcare through the University of California San Diego.

## Data availability

The BraTS-MEN-RT data will be publicly available on Synapse as the challenge commences in late May 2024 – October 2024 [46].

## References

- [1] Christian Ogasawara, Brandon D Philbrick, and D Cory Adamson. Meningioma: a review of epidemiology, pathology, diagnosis, treatment, and future directions. *Biomedicines*, 9(3):319, 2021.
- [2] Kristin Huntoon, Angus Martin Shaw Toland, and Sonika Dahiya. Meningioma: a review of clinicopathological and molecular aspects. *Frontiers in Oncology*, 10:579599, 2020.
- [3] Quinn T Ostrom, Mackenzie Price, Corey Neff, Gino Cioffi, Kristin A Waite, Carol Kruchko, and Jill S Barnholtz-Sloan. Cbtrus statistical report: primary brain and other central nervous system tumors diagnosed in the united states in 2016—2020. *Neuro-oncology*, 25(Supplement\_4):iv1–iv99, 2023.
- [4] Roland Goldbrunner, Pantelis Stavrinou, Michael D Jenkinson, Felix Sahm, Christian Mawrin, Damien C Weber, Matthias Preusser, Giuseppe Minniti, Morten Lund-Johansen, Florence Lefranc, et al. Eano guideline on the diagnosis and management of meningiomas. *Neuro-oncology*, 23(11):1821–1834, 2021.
- [5] Shigetoshi Yano and Jun-ichi Kuratsu. Indications for surgery in patients with asymptomatic meningiomas based on an extensive experience. *Journal of neurosurgery*, 105(4):538–543, 2006.
- [6] Lianhua Zhao, Wei Zhao, Yanwei Hou, Cuixia Wen, Jing Wang, Pei Wu, and Zaiyu Guo. An overview of managements in meningiomas. *Frontiers in oncology*, 10:1523, 2020.
- [7] Donald Simpson. The recurrence of intracranial meningiomas after surgical treatment. *Journal of neurology, neurosurgery, and psychiatry*, 20(1):22, 1957.
- [8] David N Louis, Arie Perry, Pieter Wesseling, Daniel J Brat, Ian A Cree, Dominique Figarella-Branger, Cynthia Hawkins, HK Ng, Stefan M Pfister, Guido Reifenberger, et al. The 2021 who classification of tumors of the central nervous system: a summary. *Neuro-oncology*, 23(8):1231–1251, 2021.
- [9] Santosh Saraf, Bridget J McCarthy, and J Lee Villano. Update on meningiomas. *The oncologist*, 16(11):1604–1613, 2011.
- [10] Collin L Kent, Yvonne M Mowery, Olayode Babatunde, Ato O Wright, Ian Barak, Frances McSherry, James E Herndon II, Allan H Friedman, Ali Zomorodi, Katherine Peters, et al. Long-term outcomes for patients with atypical or malignant meningiomas treated with or without radiation therapy: A 25-year retrospective analysis of a single-institution experience. *Advances in Radiation Oncology*, 7(3):100878, 2022.
- [11] Valentina Pinzi, Marcello Marchetti, Anna Viola, Irene Tramacere, Irene Cane, Cecilia Iezzoni, and Laura Fariselli. Hypofractionated radiosurgery for large or in critical-site intracranial meningioma: results of a phase 2 prospective study. *International Journal of Radiation Oncology\* Biology\* Physics*, 115(1):153–163, 2023.
- [12] Leland Rogers, Peixin Zhang, Michael A Vogelbaum, Arie Perry, Lynn S Ashby, Jignesh M Modi, Anthony M Alleman, James Galvin, David Brachman, Joseph M Jenrette, et al. Intermediate-risk meningioma: initial outcomes from nrg oncology rtog 0539. *Journal of neurosurgery*, 129(1):35–47, 2017.

- [13] C Leland Rogers, Minhee Won, Michael A Vogelbaum, Arie Perry, Lynn S Ashby, Jignesh M Modi, Anthony M Alleman, James Galvin, Shannon E Fogh, Emad Youssef, et al. High-risk meningioma: initial outcomes from nrg oncology/rtog 0539. *International Journal of Radiation Oncology\* Biology\* Physics*, 106(4):790–799, 2020.
- [14] Damien C Weber, Carmen Ares, Salvador Villa, Saskia M Peerdeman, Laurette Renard, Brigitta G Baumert, Anna Lucas, Theo Veninga, Alessia Pica, Sarah Jefferies, et al. Adjuvant postoperative high-dose radiotherapy for atypical and malignant meningioma: a phase-ii parallel non-randomized and observation study (eortc 22042-26042). *Radiotherapy and oncology*, 128(2):260–265, 2018.
- [15] Matthias Simon and Konstantinos Gousias. Grading meningioma resections: the simpson classification and beyond. *Acta Neurochirurgica*, 166(1):28, 2024.
- [16] Manish K Aghi, Bob S Carter, Garth R Cosgrove, Robert G Ojemann, Sepideh Amin-Hanjani, Robert L Martuza, William T Curry Jr, Fred G Barker, et al. Long-term recurrence rates of atypical meningiomas after gross total resection with or without postoperative adjuvant radiation. *Neurosurgery*, 64(1):56–60, 2009.
- [17] Eugen B Hug, Alexander DeVries, Allan F Thornton, John E Munzenrider, Francisco S Pardo, E Tessa Hedley-Whyte, Marc R Bussiere, and Robert Ojemann. Management of atypical and malignant meningiomas: role of high-dose, 3d-conformal radiation therapy. *Journal of neuro-oncology*, 48:151–160, 2000.
- [18] Christos Boskos, Loic Feuvret, Georges Noel, Jean-Louis Habrand, Pascal Pommier, Claire Alapetite, Hamid Mammar, Regis Ferrand, Gilbert Boisserie, and Jean-Jacques Mazon. Combined proton and photon conformal radiotherapy for intracranial atypical and malignant meningioma. *International Journal of Radiation Oncology\* Biology\* Physics*, 75(2):399–406, 2009.
- [19] Kerstin A Kessel, Josefine Hesse, Christoph Straube, Claus Zimmer, Friederike Schmidt-Graf, Jürgen Schlegel, Bernhard Meyer, and Stephanie E Combs. Modification and optimization of an established prognostic score after re-irradiation of recurrent glioma. *PLoS One*, 12(7):e0180457, 2017.
- [20] Dominic LaBella, Maruf Adewole, Michelle Alonso-Basanta, Talissa Altes, Syed Muhammad Anwar, Ujjwal Baid, Timothy Bergquist, Radhika Bhalerao, Sully Chen, Verena Chung, et al. The asnr-miccai brain tumor segmentation (brats) challenge 2023: Intracranial meningioma. *arXiv preprint arXiv:2305.07642*, 2023.
- [21] Dominic LaBella, Omaditya Khanna, Shan McBurney-Lin, Ryan Mclean, Pierre Nedelec, Arif S. Rashid, Nourel hoda Tahon, Talissa Altes, Ujjwal Baid, Radhika Bhalerao, Yaseen Dhemesh, Scott Floyd, Devon Godfrey, Fathi Hilal, Anastasia Janas, Anahita Kazerooni, Collin Kent, John Kirkpatrick, Florian Kofler, Kevin Leu, Nazanin Maleki, Bjoern Menze, Maxence Pajot, Zachary J. Reitman, Jeffrey D. Rudie, Rachit Saluja, Yury Velichko, Chunhao Wang, Pranav I. Warman, Nico Sollmann, David Diffley, Khanak K. Nandolia, Daniel I Warren, Ali Hussain, John Pascal Fehringer, Yulia Bronstein, Lisa Deptula, Evan G. Stein, Mahsa Taherzadeh, Eduardo Portela de Oliveira, Aoife Haughey, Marinos Kontzialis, Luca Saba, Benjamin Turner, Melanie M. T. Brübeler, Shehbaz Ansari, Athanasios Gkampenis, David Maximilian Weiss, Aya Mansour, Islam H. Shawali, Nikolay Yordanov, Joel M. Stein, Roula Hourani, Mohammed Yahya Moshebah, Ahmed Magdy Abouelatta, Tanvir Rizvi, Klara Willms, Dann C. Martin, Abdullah Okar, Gennaro D’Anna, Ahmed Taha, Yasaman Sharifi, Shahriar Faghani, Dominic Kite, Marco Pinho, Muhammad Ammar Haider, Michelle Alonso-Basanta, Javier Villanueva-Meyer, Andreas M. Rauschecker, Ayman Nada, Mariam Aboian, Adam Flanders, Spyridon Bakas, and Evan Calabrese. A multi-institutional meningioma mri dataset for automated multi-sequence image segmentation. *Scientific Data*, 11:496, 2024. . URL <https://doi.org/10.1038/s41597-024-03350-9>.
- [22] Spyridon Bakas, Hamed Akbari, Aristeidis Sotiras, Michel Bilello, Martin Rozycki, Justin S Kirby, John B Freymann, Keyvan Farahani, and Christos Davatzikos. Advancing the cancer genome atlas glioma mri collections with expert segmentation labels and radiomic features. *Scientific data*, 4(1):1–13, 2017.
- [23] Bjoern H Menze, Andras Jakab, Stefan Bauer, Jayashree Kalpathy-Cramer, Keyvan Farahani, Justin Kirby, Yuliya Burren, Nicole Porz, Johannes Slotboom, Roland Wiest, et al. The multimodal brain tumor image segmentation benchmark (brats). *IEEE transactions on medical imaging*, 34(10):1993–2024, 2014.
- [24] Anahita Fathi Kazerooni, Nastaran Khalili, Xinyang Liu, Debanjan Haldar, Zhifan Jiang, Syed Muhammed Anwar, Jake Albrecht, Maruf Adewole, Udunna Anzodo, Hannah Anderson, et al. The brain tumor segmentation (brats) challenge 2023: Focus on pediatrics

- (cbtnc-connect-dipgr-asnr-miccai brats-peds). *ArXiv*, 2023.
- [25] Ahmed W Moawad, Anastasia Janas, Ujjwal Baid, Divya Ramakrishnan, Leon Jekel, Kiril Krantchev, Harrison Moy, Rachit Saluja, Klara Osenberg, Klara Wilms, et al. The brain tumor segmentation (brats-mets) challenge 2023: Brain metastasis segmentation on pre-treatment mri. *ArXiv*, 2023.
- [26] Maruf Adewole, Jeffrey D Rudie, Anu Gbdamosi, Oluyemisi Toyobo, Confidence Raymond, Dong Zhang, Olubukola Omidiji, Rachel Akinola, Mohammad Abba Suwaid, Adaobi Emegoakor, et al. The brain tumor segmentation (brats) challenge 2023: Glioma segmentation in sub-saharan africa patient population (brats-africa). *ArXiv*, 2023.
- [27] Ekin Ermiş, Alain Jungo, Robert Poel, Marcela Blatti-Moreno, Raphael Meier, Urspeter Knecht, Daniel M Aebbersold, Michael K Fix, Peter Manser, Mauricio Reyes, et al. Fully automated brain resection cavity delineation for radiation target volume definition in glioblastoma patients using deep learning. *Radiation oncology*, 15:1–10, 2020.
- [28] Andrea Bianconi, Luca Francesco Rossi, Marta Bonada, Pietro Zeppa, Elsa Nico, Raffaele De Marco, Paola Lacroce, Fabio Cofano, Francesco Bruno, Giovanni Morana, et al. Deep learning-based algorithm for post-operative glioblastoma mri segmentation: a promising new tool for tumor burden assessment. *Brain Informatics*, 10(1):26, 2023.
- [29] Amanda Bischoff-Grethe, I Burak Ozyurt, Evelina Busa, Brian T Quinn, Christine Fennema-Notestine, Camellia P Clark, Shaunna Morris, Mark W Bondi, Terry L Jernigan, Anders M Dale, et al. A technique for the deidentification of structural brain mr images. *Human brain mapping*, 28(9):892–903, 2007.
- [30] Torsten Rohlfing, Natalie M Zahr, Edith V Sullivan, and Adolf Pfefferbaum. The sri24 multichannel atlas of normal adult human brain structure. *Human brain mapping*, 31(5):798–819, 2010.
- [31] D Wiant and JD Bourland. Simulated gamma knife™ head frame placement for radiosurgical pre-planning. *Technology in cancer research & treatment*, 8(4):265–270, 2009.
- [32] Thomas A Gallagher, Alexander J Nemeth, and Lotfi Hacin-Bey. An introduction to the fourier transform: relationship to mri. *American journal of roentgenology*, 190(5):1396–1405, 2008.
- [33] Robert W Cox. Afni: software for analysis and visualization of functional magnetic resonance neuroimages. *Computers and Biomedical research*, 29(3):162–173, 1996.
- [34] Robert W Cox and James S Hyde. Software tools for analysis and visualization of fmri data. *NMR in Biomedicine: An International Journal Devoted to the Development and Application of Magnetic Resonance In Vivo*, 10(4-5):171–178, 1997.
- [35] Thomas Phil, Thomas Albrecht, Skylar Gay, and Mathis Ersted Rasmussen. Sikerdebaard/dcmrtstruct2nii: dcmrtstruct2nii v5 (version v5), 2023. URL <https://doi.org/10.5281/zenodo.4037864>.
- [36] Athena E Theyers, Mojdeh Zamyadi, Mark O'Reilly, Robert Bartha, Sean Symons, Glenda M MacQueen, Stefanie Hassel, Jason P Lerch, Evdokia Anagnostou, Raymond W Lam, et al. Multisite comparison of mri defacing software across multiple cohorts. *Frontiers in psychiatry*, 12:617997, 2021.
- [37] Paul A Yushkevich, Joseph Piven, Heather Cody Hazlett, Rachel Gimpel Smith, Sean Ho, James C Gee, and Guido Gerig. User-guided 3d active contour segmentation of anatomical structures: significantly improved efficiency and reliability. *Neuroimage*, 31(3):1116–1128, 2006.
- [38] Fabian Isensee, Paul F Jaeger, Simon AA Kohl, Jens Petersen, and Klaus H Maier-Hein. nnu-net: a self-configuring method for deep learning-based biomedical image segmentation. *Nature methods*, 18(2):203–211, 2021.
- [39] Sarthak Pati, Ujjwal Baid, Brandon Edwards, Micah J Sheller, Patrick Foley, G Anthony Reina, Siddhesh Thakur, Chiharu Sako, Michel Bilello, Christos Davatzikos, et al. The federated tumor segmentation (fets) tool: an open-source solution to further solid tumor research. *Physics in Medicine & Biology*, 67(20):204002, 2022.
- [40] Raymond Y Huang, Wenya Linda Bi, Brent Griffith, Timothy J Kaufmann, Christian la Fougère, Nils Ole Schmidt, Jörg C Tonn, Michael A Vogelbaum, Patrick Y Wen, Kenneth Aldape, et al. Imaging and diagnostic advances for intracranial meningiomas. *Neuro-oncology*, 21(Supplement\_1):i44–i61, 2019.
- [41] Roger Stupp, Warren P Mason, Martin J Van Den Bent, Michael Weller, Barbara Fisher, Martin JB Taphoorn, Karl Belanger, Alba A Brandes, Christine

- Marosi, Ulrich Bogdahn, et al. Radiotherapy plus concomitant and adjuvant temozolomide for glioblastoma. *New England journal of medicine*, 352(10):987–996, 2005.
- [42] Jason P Sheehan, Robert M Starke, David Mathieu, Byron Young, Penny K Sneed, Veronica L Chiang, John YK Lee, Hideyuki Kano, Kyung-Jae Park, Ajay Niranjana, et al. Gamma knife radiosurgery for the management of nonfunctioning pituitary adenomas: a multicenter study. *Journal of neurosurgery*, 119(2): 446–456, 2013.
- [43] Darren Hargrave, Ute Bartels, and Eric Bouffet. Diffuse brainstem glioma in children: critical review of clinical trials. *The lancet oncology*, 7(3):241–248, 2006.
- [44] Huai-che Yang, Hideyuki Kano, Nasir Raza Awan, L Dade Lunsford, Ajay Niranjana, John C Flickinger, Josef Novotny, Jagdish P Bhatnagar, and Douglas Kondziolka. Gamma knife radiosurgery for larger-volume vestibular schwannomas. *Journal of neurosurgery*, 114(3):801–807, 2011.
- [45] Xianghua Ye, Dazhou Guo, Jia Ge, Senxiang Yan, Yi Xin, Yuchen Song, Yongheng Yan, Bing-shen Huang, Tsung-Min Hung, Zhuotun Zhu, et al. Comprehensive and clinically accurate head and neck cancer organs-at-risk delineation on a multi-institutional study. *Nature communications*, 13(1):6137, 2022.
- [46] Dominic LaBella, Evan Calabrese, et al. Brats-men-rt challenge. <https://www.synapse.org/#!/Synapse:syn53708249/wiki/627503>, 2024. Accessed: 2024-05-24.