

Exploring Kinetic Curves Features for the Classification of Benign and Malignant Breast Lesions in DCE-MRI

Zixian Li

School of Biomedical Engineering
Shenzhen University
Shenzhen, China

Yuming Zhong

School of Biomedical Engineering
Shenzhen University
Shenzhen, China

Yi Wang*

School of Biomedical Engineering
Shenzhen University
Shenzhen, China

Abstract—Breast cancer is the most common malignant tumor among women and the second cause of cancer-related death. Early diagnosis in clinical practice is crucial for timely treatment and prognosis. Dynamic contrast-enhanced magnetic resonance imaging (DCE-MRI) has revealed great usability in the preoperative diagnosis and assessing therapy effects thanks to its capability to reflect the morphology and dynamic characteristics of breast lesions. However, most existing computer-assisted diagnosis algorithms only consider conventional radiomic features when classifying benign and malignant lesions in DCE-MRI. In this study, we propose to fully leverage the dynamic characteristics from the kinetic curves as well as the radiomic features to boost the classification accuracy of benign and malignant breast lesions. The proposed method is a fully automated solution by directly analyzing the 3D features from the DCE-MRI. The proposed method is evaluated on an in-house dataset including 200 DCE-MRI scans with 298 breast tumors (172 benign and 126 malignant tumors), achieving favorable classification accuracy with an area under curve (AUC) of 0.94. By simultaneously considering the dynamic and radiomic features, it is beneficial to effectively distinguish between benign and malignant breast lesions.

Index Terms—Breast cancer, DCE-MRI, Kinetic curves, Computer assisted diagnosis

I. INTRODUCTION

Breast cancer has become the most common malignant tumor in women worldwide [1], posing a great threat to female's health. The importance of early diagnosis and treatment for breast cancer patients should be emphasized since a large proportion of patients with early breast cancer can be cured completely. The recently widespread screening method for breast cancer is mammography, which has good resolving ability for soft tissue structure in the breast. However, it is not adequate for most Chinese women because of their high-density breasts which reduce the sensitivity of screening [2]. As an effective supplement to mammography without radiation risk, breast ultrasound (US) provides good imaging information for understanding the location, size, cystic firmness, etc. However, the demand for experienced sonographers limits the sensitivity and specificity of screening [3], [4].

Magnetic resonance imaging (MRI) and especially the emerging methodology of dynamic contrast-enhanced (DCE)-MRI has illustrated great potential in the preoperative diag-

nosis and assessing therapy effects thanks to its ability to reflect the morphology, structure and dynamic characteristics of breast lesions and visualize three-dimensional (3D) high-resolution dynamic functional information, not accessible with mammography or US. Thus DCE-MRI constitutes an important diagnostic tool for the screening of breast lesions and the identification of benign and malignant [5]–[9].

Several studies have made full use of various features in DCE-MRI scans to differentiate between benign and malignant breast tumors. Yao *et al.* [10] adopted support vector machine (SVM) classifier based on texture analysis and wavelet transform on the manually selected 2D region-of-interest (ROI). Agner *et al.* [11] evaluated the ability of SVM in conjunction with 2D morphological, textural, and kinetic features, yielding an accuracy of 83% on the dataset of 41 cases. Debbi *et al.* [12] employed a random forest (RF) classifier in combination with radiomic features, and achieved an accuracy of 85%. With the progress of convolutional neural networks (CNNs), recent studies have shifted their attention to the automatic feature-learning approach. Rasti *et al.* [13] proposed a computer-assisted diagnosis system based on a mixture ensemble of 2D CNNs (ME-CNN) to distinguish between benign and malignant breast lesions, which attained an accuracy of 96% on 112 DCE-MRI scans. Hizukuri *et al.* [14] leveraged a CNN model with Bayesian optimization to analyze 2D ROI for classification and achieved an accuracy of 92% on 56 DCE-MRI examinations. Gravina *et al.* [15] introduced a 2D deforming autoencoder (DAE)-CNN to learn how to separate contrast agent effects from all the other image components when classifying breast lesions, achieving an area under curve (AUC) of 0.91 on 32 breast DCE-MRI cases. In clinical diagnosis, radiologists usually diagnose by considering 3D information on DCE-MRI scans. However, most studies mentioned above extracted features from 2D ROIs obtained by manual/semi-automated methods, which failed to fully utilize the rich 3D information of DCE-MRI and may even result in the absence of key details. Therefore, more attention should be paid to the development of 3D automated algorithms for breast tumor diagnosis.

In this study, we design an automated 3D classification

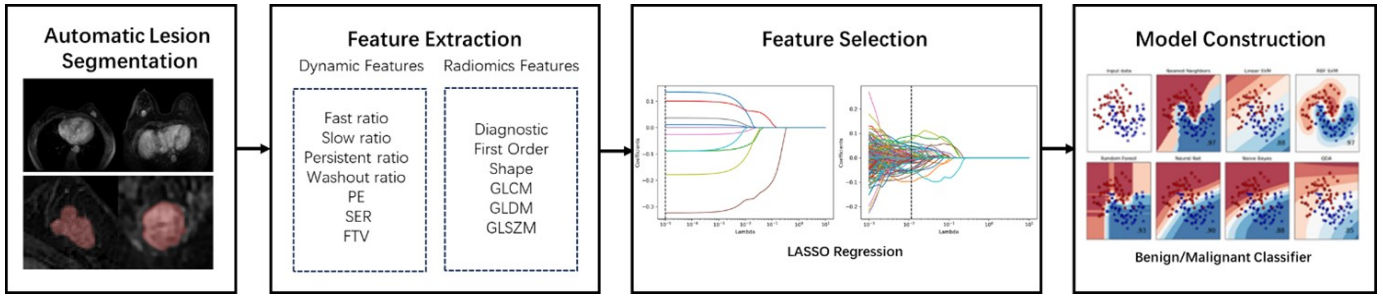

Fig. 1. The proposed 3D framework for the classification of benign and malignant breast tumors in DCE-MRI.

framework for the identification of benign and malignant breast tumors in DCE-MRI. We leverage an automated tumor segmentation algorithm to generate the 3D ROI from the breast DCE-MRI scans. Based on the generated tumor ROIs, we extract and analyze the 3D features representing the dynamic and radiomic characteristics to distinguish between benign and malignant tumors. The efficacy of the proposed method is evaluated on an in-house dataset including 200 DCE-MRI scans with 298 breast tumors (172 benign and 126 malignant tumors). Experimental results demonstrate the favorable classification accuracy by considering both 3D dynamic and radiomic features.

II. METHOD

Fig. 1 shows the proposed automated method for the classification of benign and malignant breast tumors in DCE-MRI. Firstly, the tumor ROIs are extracted using an automated segmentation algorithm. Then both dynamic and radiomic features are calculated and selected for the construction of the classification model. Finally, the constructed model can be applied for classifying benign and malignant breast tumors.

A. Automated Tumor Segmentation

To conduct the 3D tumor segmentation from DCE-MRI scans, we employ our previously developed joint-phase attention (JPA) network [16]. The JPA network is trained using a large-scale multi-center breast DCE-MRI dataset thus is with favorable segmentation accuracy and generalization performance. By using the JPA network, we can obtain the segmentation results of the whole breast and the tumor region.

B. Feature Extraction

Several studies [17]–[19] on 2D images have proved that the dynamic features based on kinetic curves and the radiomic features based on shape and texture have strong correlation with the benign and malignant diagnosis. We therefore consider a feature set including 3D dynamic features and radiomic features to analyze the benign and malignant breast tumors.

1) *Dynamic Features*: Dynamic features are based on the study of the permeability of diseased blood vessels by analyzing the intensity changes of lesions in T1-weighted images before and after contrast agent injection. In the case of better

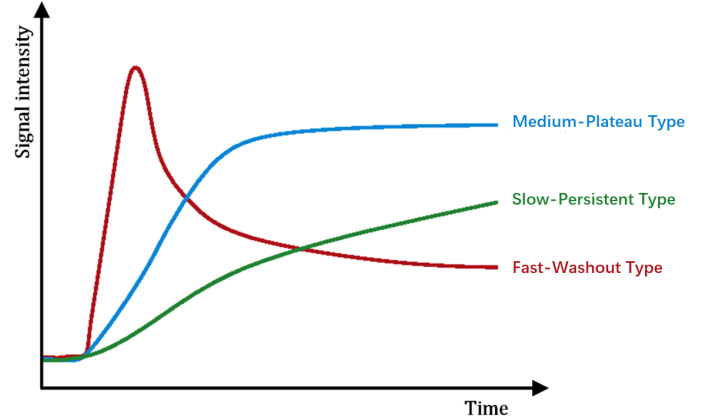

Fig. 2. Different types of the kinetic curves.

vascular permeability of the lesion, contrast agent will penetrate out of the lesion, which shows decrease of the peak signal intensity in the lesion area. Conversely, the signal intensity of the lesion area continues to increase, which will be reflected in the shape of the kinetic curve of the DCE-MRI. The kinetic curve is the basis of DCE-MRI dynamics, which reflects the blood perfusion rate and outflow rate of breast cancer lesions. It is divided into the initial enhancement period (with three categories based on inflow rate: slow, medium, and fast) and the delayed enhancement period (with three categories based on the outflow rate: persistent, plateau, and washout) according to the intensity reaching the peak or the time reaching 120s, as shown in Fig. 2. Most benign lesions have a continuously rising shape, while malignant lesions usually have a declining shape during the delayed enhancement phase.

Conventionally, the kinetic curve in DCE-MRI is calculated on a minimal ROI (equivalent to one dimension) which is most enhanced in the lesion. It is generally manually selected by experienced radiologists based on the MRI signal strength. In this study, we calculate the dynamic enhancement types of all voxels in the entire 3D tumor ROI. Then, by analyzing the heterogeneity of the enhancement types in the lesion, each enhancement type ratio in the lesion is optimized as a dynamic feature to realize the function of benign and malignant tumor identification. In addition, conventional dynamic features such as: the peak and average of initial peak percent enhancement

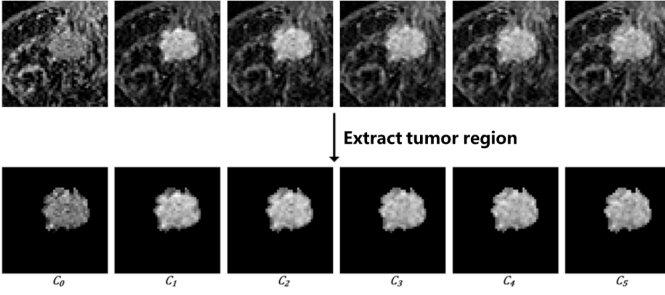

Fig. 3. DCE-MRI sequences and the segmented tumor regions.

(peak PE, average PE), the peak and average of signal enhancement ratio (peak SER, average SER), and functional tumor volume (FTV) are extracted as well.

Before extracting dynamic features, it is necessary to preprocess DCE-MRI data. Firstly, tumor ROIs in DCE-MRI sequences are extracted according to the segmentation, denoted as C_0, C_1, \dots, C_5 , as shown in Fig. 3. Among them, C_0 is the image before contrast enhancement, C_1 to C_5 are the images from the first to the fifth phase after contrast enhancement, and the acquisition interval is 90s. Then, the open source library Ants [20] is adopted for C_0, C_1, \dots, C_5 to perform fast rigid registration to correct for image misalignment due to patient movement. According to the signal strength of C_1 and C_2 , the larger one is selected as the peak enhancement period, which is recorded as C_{peak} .

The following is the process of calculating the heterogeneity of enhancement types in the lesion, including 3 types of initial enhancement (slow ratio, medium ratio and fast ratio) and 3 types of delay enhancement (persistent ratio, plateau ratio and washout ratio), with a total of 6 categories. The ratio of the 3 types of initial enhancement is calculated as follows. Firstly, the initial enhancement rate map (IERM) is calculated according to the pre-enhancement image and the peak enhancement image of the lesion, which is the voxel-to-voxel calculation:

$$IERM = \frac{C_{peak} - C_0}{C_0} \times 100\%. \quad (1)$$

Then according to the definition of slow, medium and fast types of initial enhancement, 3 types of masks (binary graph) are calculated:

$$slow\ mask = IERM < 50\%, \quad (2)$$

$$medium\ mask = 50\% \leq IERM \leq 100\%, \quad (3)$$

$$fast\ mask = IERM > 100\%. \quad (4)$$

Finally, the respective ratios can be calculated:

$$slow\ ratio = \frac{\sum slow\ mask}{\sum tumor\ mask} \times 100\%, \quad (5)$$

$$medium\ ratio = \frac{\sum medium\ mask}{\sum tumor\ mask} \times 100\%, \quad (6)$$

$$fast\ ratio = \frac{\sum fast\ mask}{\sum tumor\ mask} \times 100\%. \quad (7)$$

Regarding the calculation of delay enhancement ratios, the delayed enhancement rate map (DERM) is firstly calculated according to the images at the post enhancement period and the peak enhancement period:

$$DERM = \frac{C_5 - C_{peak}}{C_{peak}} \times 100\%. \quad (8)$$

According to the definition of persistent, plateau and washout types of delayed enhancement, 3 types of masks are calculated:

$$persistent\ mask = DERM > 10\%, \quad (9)$$

$$plateau\ mask = -10\% \leq DERM \leq 10\%, \quad (10)$$

$$washout\ mask = DERM < -10\%. \quad (11)$$

Then the respective ratios can be calculated:

$$persistent\ ratio = \frac{\sum persistent\ mask}{\sum tumor\ mask} \times 100\%, \quad (12)$$

$$plateau\ ratio = \frac{\sum plateau\ mask}{\sum tumor\ mask} \times 100\%, \quad (13)$$

$$washout\ ratio = \frac{\sum washout\ mask}{\sum tumor\ mask} \times 100\%. \quad (14)$$

The calculation methods of the conventional dynamic features including peak PE, average PE, peak SER, average SER, and FTV are consistent with previous studies [21], [22]. Finally, a total of 11 digital variables including slow ratio, medium ratio, fast ratio, persistent ratio, plateau ratio, washout ratio, average PE, peak PE, average SER, peak SER and FTV are used as dynamic features to identify benign and malignant breast tumors.

2) *Radiomic Features*: We extract 800 radiomic features composing of six categories: diagnostic features, first-order features, shape features, gray-level co-occurrence matrix (GLCM) features, gray-level size zone matrix (GLSZM) features and gray-level dependence matrix (GLDM) features [23].

In addition to extracting the radiomic features from the original image, features are extracted from the derived images after filtering and transforming. Filters used in this study include wavelet and Laplacian of Gaussian (LoG) filters. The wavelet filter generates eight decomposes of the original image (all combinations of high-pass (H) or low-pass (L) filters are applied in each of the three dimensions, i.e. LLL, LLH, LHL, HLL, LHH, HLH, HHL, HHH). LoG filtering is an edge-enhanced filter that highlights areas of grayscale change. Apart from the shape features extracted only on the original image, the rest of the radiomic features are extracted on the original image and the filtered derived images.

C. Feature Selection

After extracting dynamic features and radiomic features from DCE-MRI scans, feature selection is indispensable, which enormously reduces the dimension of the feature space, screens out irrelevant features, and diminishes the training time of the classifier. In order to achieve this goal, we optimize embedded method which combines the process of feature selection with classifier training, realizing the feature

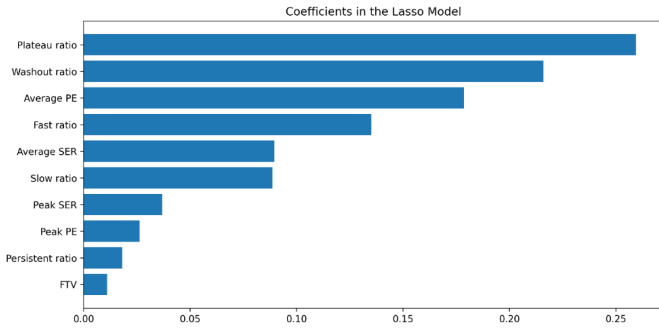

Fig. 4. The selected dynamic features and their corresponding coefficients on the LASSO model.

selection together with the classifier training. Specifically, the least absolute shrinkage and selection operator (LASSO) is employed to select dynamic features and radiomic features respectively. At the same time, features corresponding to zero components are screened out. A total of 68 features composing of 10 dynamic features and 58 radiomic features are utilized to train a machine learning classifier.

D. Classification

We train the linear discriminant analysis (LDA) classifier on the combination of dynamic features and radiomic features. LDA is a classical linear learning method, which maps samples onto the same line, making the projections of similar samples on the line as close as possible, and the projections of heterogeneous samples on the line as far as possible [24]. For a given test sample, LDA maps it on the line, and finally a category prediction is made according to the position of the projection point.

III. EXPERIMENTS

A. Materials

The proposed method was evaluated using an in-house breast DCE-MRI dataset collected from the Cancer Center of Sun Yat-Sen University. The whole dataset included 200 DCE-MRI scans with 298 biopsy-proven breast tumors (172 benign tumors and 126 malignant tumors). Five-fold cross validation was conducted to investigate the classification performance.

All the breast DCE-MRI examinations were performed with a 1.5T Achieva magnetic resonance instrument (Philips) with a dedicated breast coil. Gadolinium-based contrast agent was injected intravenously at a rate of 2ml/s at a dose of 0.2ml/kg, followed by 20ml normal saline. DCE-MRI sequences were scanned using lipid-pressure T1-weighted gradient echo sequences (TR/TE=5.03ms/2.22ms, inversion angle=15°). The dimension of DCE-MRI volumes was $(336 - 432) \times (336 - 432) \times 300$, and the spatial resolution was $(0.926 - 0.949) \times (0.926 - 0.949) \times 0.500mm^3$.

B. Evaluation Metrics

Metrics used to quantify the classification performance included recall, precision, accuracy, F1 score, and AUC value

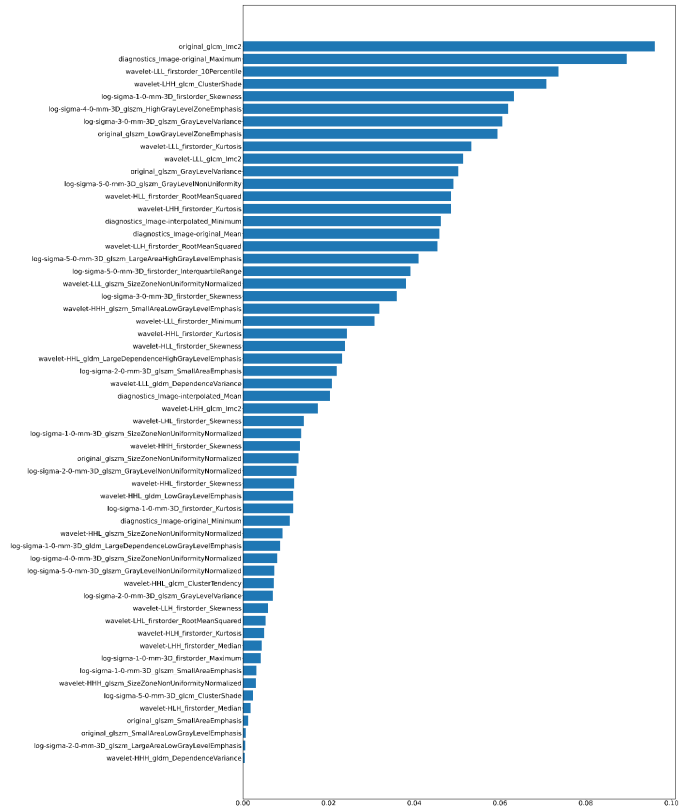

Fig. 5. The selected radiomic features and their corresponding coefficients on the LASSO model.

of the area under the receiver operating characteristic (ROC) curve. Better classification shall have larger values of these metrics.

C. Feature Selection Results

Fig. 4 and Fig. 5 show the features filtered by the LASSO model and their corresponding weight coefficients. Fig. 6 and Fig. 7 separately show the correlation between the selected dynamic features and radiomic features, with darker colors indicating higher correlations.

A total of 10 dynamic features and 58 radiomic features were selected. All dynamic features were selected except the medium ratio feature. The selected radiomic features were mainly first-order features, GLCM features and GLSZM features extracted from derived images based on LoG and wavelet filtering.

D. Classification Results

Table I shows the classification performance of different features on LDA classifier, and Fig. 8 illustrates the ROC curves. For the dynamic feature-based classifier, only 10 dynamic features were used, and the accuracy of 0.7471, recall of 0.7583, precision of 0.7109, F1 score of 0.7339 and AUC of 0.8253 were obtained. In contrast, a better classification performance was achieved with 0.8352 accuracy, 0.8917 recall, 0.7810 precision, 0.8327 F1 score and 0.9080 AUC by using

TABLE I
CLASSIFICATION PERFORMANCE OF DIFFERENT FEATURES ON LDA CLASSIFIER.

Features Used	Accuracy	Recall	Precision	F1 score	AUC
Dynamic Features	0.7471	0.7583	0.7109	0.7339	0.8253
Radiomic Features	0.8352	0.8917	0.7810	0.8327	0.9080
Combined Features	0.8889	0.9417	0.8370	0.8863	0.9476

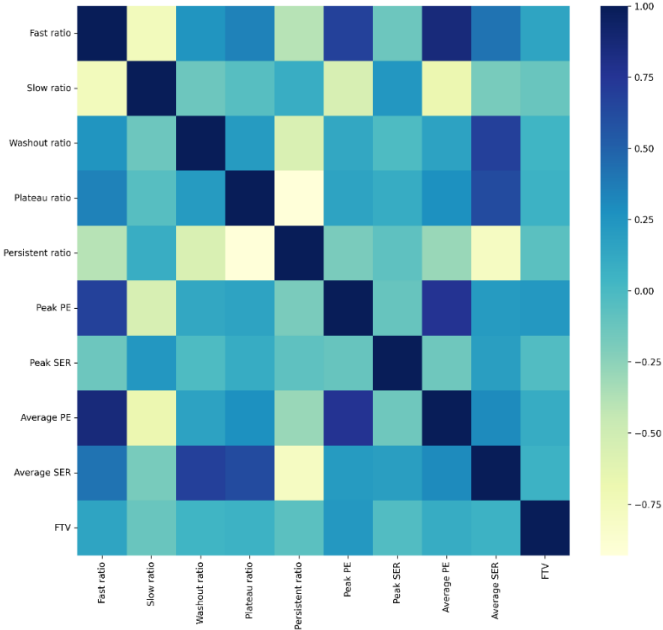

Fig. 6. Correlation between selected dynamic features.

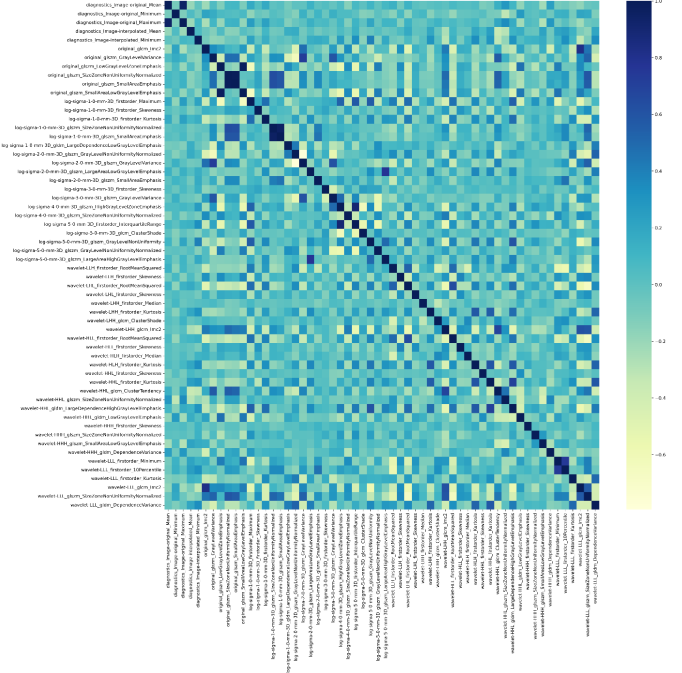

Fig. 7. Correlation between selected radiomic features.

radiomic features alone. Finally, by combining dynamic and radiomic features, the classification performance was improved to a perceptible extent compared with only using dynamic feature or radiomic feature, yielding the best classification results with 0.8889 accuracy, 0.9417 recall, 0.8370 precision, 0.8863 F1 score and 0.9476 AUC, which demonstrates the combined features have strong correlation with the identification of benign and malignant breast tumors.

IV. CONCLUSION

In this study, we explore the practicality of dynamic features and radiomic features to distinguish between benign and malignant breast lesions in DCE-MRI. To this end, we design a fully automated solution to analyze the 3D dynamic and radiomic features, and use them to construct the classification model. The experimental results on an in-house DCE-MRI dataset show the efficacy of the proposed method. By simultaneously considering the dynamic and radiomic features, it is beneficial to effectively distinguish between benign and malignant breast lesions.

REFERENCES

[1] R.L. Siegel, K.D. Miller, N.S. Wagle, and A. Jemal, "Cancer statistics, 2023," *CA: A Cancer Journal for Clinicians*, 2021, 71(1): 7-33.

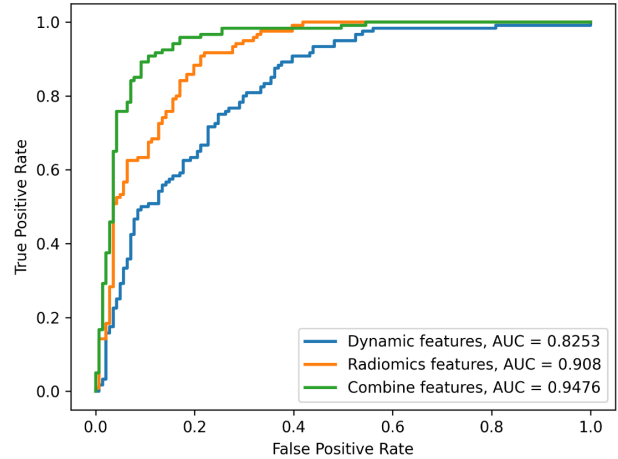

Fig. 8. The ROC curves of classifiers with different features.

[2] S. Shen, Y. Zhou, Y. Xu, and et al., "A multi-centre randomised trial comparing ultrasound vs mammography for screening breast cancer in high-risk Chinese women," *British Journal of Cancer*, 2015, 112(6): 998-1004.

[3] Y. Wang, N. Wang, M. Xu, and et al., "Deeply-supervised networks with threshold loss for cancer detection in automated breast ultrasound," *IEEE*

Transactions on Medical Imaging, 2019, 39(4): 866-876.

- [4] Y. Wang, C. Qin, C. Lin, and et al., "3D inception U-net with asymmetric loss for cancer detection in automated breast ultrasound," *Medical Physics*, 2020, 47(11): 5582-5591.
- [5] Y. Jiang, A.V. Edwards, G.M. Newstead, "Artificial intelligence applied to breast MRI for improved diagnosis," *Radiology*, 2021, 298(1): 38-46.
- [6] X. Zeng, R. Huang, Y. Zhong, and et al., "Reciprocal learning for semi-supervised segmentation," *International Conference on Medical Image Computing and Computer Assisted Intervention*, 2021: 352-361.
- [7] H. Wu, Y. Huo, Y. Pan, and et al., "Learning pre-and post-contrast representation for breast cancer segmentation in DCE-MRI," *IEEE International Symposium on Computer-Based Medical Systems*, 2022: 355-359.
- [8] X. Zeng, R. Huang, Y. Zhong, and et al., "A reciprocal learning strategy for semisupervised medical image segmentation," *Medical Physics*, 2023, 50(1): 163-177.
- [9] Y. Zhong, Y. Wang, "SimPLe: Similarity-aware propagation learning for weakly-supervised breast cancer segmentation in DCE-MRI," *International Conference on Medical Image Computing and Computer Assisted Intervention*, 2023: 567-577.
- [10] J. Yao, J. Chen and C. Chow, "Breast tumor analysis in dynamic contrast enhanced MRI using texture features and wavelet transform," *IEEE Journal of Selected Topics in Signal Processing*, 2009, 3(1): 94-100.
- [11] S.C. Agner, J. Xu, H. Fatakdawala, and et al., "Segmentation and classification of triple negative breast cancers using DCE-MRI," *IEEE International Symposium on Biomedical Imaging*, 2009: 1227-1230.
- [12] K. Debbi, P. Habert, A. Grob, and et al., "Radiomics model to classify mammary masses using breast DCE-MRI compared to the BI-RADS classification performance," *Insights into Imaging*, 2023, 14(1): 64.
- [13] R. Rasti, M. Teshnehlab, S.L. Phung, "Breast cancer diagnosis in DCE-MRI using mixture ensemble of convolutional neural networks," *Pattern Recognition*, 2017, 72: 381-390.
- [14] A. Hizukuri, R. Nakayama, M. Nara, and et al., "Computer-aided diagnosis scheme for distinguishing between benign and malignant masses on breast DCE-MRI images using deep convolutional neural network with Bayesian optimization," *Journal of Digital Imaging*, 2021, 34: 116-123.
- [15] M. Gravina, S. Marrone, M. Sansone, C. Sansone, "DAE-CNN: Exploiting and disentangling contrast agent effects for breast lesions classification in DCE-MRI," *Pattern Recognition Letters*, 2021, 145: 67-73.
- [16] R. Huang, Z. Xu, Y. Xie, and et al., "Joint-phase attention network for breast cancer segmentation in DCE-MRI," *Expert Systems with Applications*, 2023, 224: 119962.
- [17] M. Fan, G. Wu, H. Cheng, and et al., "Radiomic analysis of DCE-MRI for prediction of response to neoadjuvant chemotherapy in breast cancer patients," *European Journal of Radiology*, 2017, 94: 140-147.
- [18] W. Lu, Z. Li, J. Chu, "A novel computer-aided diagnosis system for breast MRI based on feature selection and ensemble learning," *Computers in Biology and Medicine*, 2017, 83: 157-165.
- [19] M. Banaie, H. Soltanian-Zadeh, H.R. Saligheh-Rad, and et al., "Spatiotemporal features of DCE-MRI for breast cancer diagnosis," *Computer Methods and Programs in Biomedicine*, 2018, 155: 153-164.
- [20] B.B. Avants, N.J. Tustison, G. Song, and et al., "A reproducible evaluation of ANTs similarity metric performance in brain image registration," *NeuroImage*, 2011, 54(3): 2033-2044.
- [21] J. Xiao, H. Rahbar, D.S. Hippe, and et al., "Dynamic contrast-enhanced breast MRI features correlate with invasive breast cancer angiogenesis," *NPJ breast cancer*, 2021, 7(1): 42.
- [22] N.M. Hylton, C.A. Gatzonis, M.A. Rosen, and et al., "Neoadjuvant chemotherapy for breast cancer: functional tumor volume by MR imaging predicts recurrence-free survival—results from the ACRIN 6657/CALGB 150007 I-SPY 1 TRIAL," *Radiology*, 2016, 279(1): 44-55.
- [23] M.E. Mayerhoefer, A. Materka, G. Langs, and et al., "Introduction to radiomics," *Journal of Nuclear Medicine*, 2020, 61(4): 488-495.
- [24] R.A. Fisher, "The use of multiple measurements in taxonomic problems," *Annals of Eugenics*, 1936, 7(2): 179-188.