

# Automatic Segmentation of the Spinal Cord Nerve Rootlets

## AUTHORS:

Jan Valošek<sup>1,2,3,4</sup>, Theo Mathieu<sup>1</sup>, Raphaëlle Schlienger<sup>5</sup>, Olivia S. Kowalczyk<sup>6,7</sup>, Julien Cohen-Adad<sup>1,2,8,9</sup>

## AFFILIATIONS:

1. NeuroPoly Lab, Institute of Biomedical Engineering, Polytechnique Montreal, Montreal, QC, Canada
2. Mila - Quebec AI Institute, Montreal, QC, Canada
3. Department of Neurosurgery, Faculty of Medicine and Dentistry, Palacký University Olomouc, Olomouc, Czechia
4. Department of Neurology, Faculty of Medicine and Dentistry, Palacký University Olomouc, Olomouc, Czechia
5. Center of Research in Psychology and Neuroscience (CRPN, UMR 7077), CNRS – Aix Marseille Université, Marseille, France
6. Department of Neuroimaging, Institute of Psychiatry, Psychology & Neuroscience, King's College London, London, United Kingdom
7. Wellcome Centre for Human Neuroimaging, University College London, London, United Kingdom
8. Functional Neuroimaging Unit, CRIUGM, Université de Montréal, Montreal, QC, Canada
9. Centre de Recherche du CHU Sainte-Justine, Université de Montréal, Montreal, QC, Canada

**Corresponding Author:** Jan Valošek (jan.valosek@polymtl.ca)

## ORCID:

Jan Valošek - 0000-0002-7398-4990  
Theo Mathieu - 0009-0005-7319-5288  
Raphaëlle Schlienger - 0009-0004-8687-3669  
Olivia Kowalczyk - 0000-0002-6543-290X  
Julien Cohen-Adad - 0000-0003-3662-9532

## ABSTRACT

Precise identification of spinal nerve rootlets is relevant to delineate spinal levels for the study of functional activity in the spinal cord. The goal of this study was to develop an automatic method for the semantic segmentation of spinal nerve rootlets from T2-weighted magnetic resonance imaging (MRI) scans. Images from two open-access MRI datasets were used to train a 3D multi-class convolutional neural network using an active learning approach to segment C2-C8 dorsal nerve rootlets. Each output class corresponds to a spinal level. The method was tested on 3T T2-weighted images from datasets unseen during training to assess inter-site, inter-session, and inter-resolution variability. The test Dice score was  $0.67 \pm 0.16$  (mean  $\pm$  standard deviation across rootlets levels), suggesting a good performance. The method also demonstrated low inter-vendor and inter-site variability (coefficient of variation  $\leq 1.41\%$ ), as well as low inter-session variability (coefficient of variation  $\leq 1.30\%$ ) indicating stable predictions across different MRI vendors, sites, and sessions. The proposed methodology is open-source and readily available in the Spinal Cord Toolbox (SCT) v6.2 and higher.

# 1. INTRODUCTION

The spinal cord is a critical component of the central nervous system, containing essential motor and sensory networks and transmitting information back and forth from the brain to the peripheral nervous system. The rostrocaudal organization of the spinal cord is characterized by spinal levels (also called spinal cord segments), defined by the nerve rootlets' entry points. In contrast, the spine is described according to vertebral levels, defined by the vertebral bodies (Diaz & Morales, 2016; Frostell et al., 2016; Kinany, Pirondini, Micera, et al., 2022). Currently, most spinal cord functional magnetic resonance imaging (MRI) studies use vertebral levels for spatial normalization to the standard space and to perform group-level analysis (Kinany, Pirondini, Micera, et al., 2022; Powers et al., 2018). To automate processing, several methods have been developed for intervertebral disc and/or vertebral level identification (Azad et al., 2021; Bozorgpour et al., 2023; Gros et al., 2018; Jamaludin et al., 2017; Mbarki et al., 2020; Rouhier et al., 2020; Ullmann et al., 2014; Vania & Lee, 2021) and spinal levels estimation using functional MRI (Kinany et al., 2020, 2024; Weber et al., 2020). However, the correspondence between vertebral and spinal levels, while described in neuroanatomy books (Standring, 2020), varies across individuals (Cadotte et al., 2015; Diaz & Morales, 2016; Mendez et al., 2021), making predictions of spinal levels based on the vertebral bodies unreliable (Cadotte et al., 2015). Previous work attempted to identify nerve rootlets based on diffusion MRI tractography (Dauleac et al., 2022; Gasparotti et al., 2013), however, these methods require the acquisition of high-resolution diffusion-weighted scans, which is not often done in clinical routine. To the best of our knowledge, no automatic tool exists for the semantic segmentation of nerve rootlets from structural (T2-weighted) MRI scans. Due to the absence of such automatic tools, researchers either have to perform manual, time-consuming and error-prone landmark identification or rely on the vertebral levels, introducing potential bias.

In this work, we introduce a method for the automatic semantic segmentation of cervical spinal cord nerve rootlets from T2-weighted MRI scans. Here the term *semantic segmentation* refers to the encoding of the spinal level as a specific class in the output segmentation. To facilitate the creation of manual ground truth, the segmentation algorithm was trained using an active learning approach (Budd et al., 2021) on images from two open-access spinal cord MRI datasets. The proposed methodology was applied to images from multiple sources to assess the inter-rater, inter-site, inter-session, and inter-resolution variability. The segmentation method is implemented in the `sct_deepseg` function as part of the Spinal Cord Toolbox (SCT) (De Leener et al., 2017) v6.2 and higher.

## 2. MATERIALS AND METHODS

### 2.1. Data and participants

Two open-access datasets were used for model training: *OpenNeuro ds004507* (<https://openneuro.org/datasets/ds004507/versions/1.0.1>, n=10) and *spine-generic multi-subject* dataset (<https://github.com/spine-generic/data-multi-subject/tree/r20230223>, n=267). Both datasets contain T2-weighted images acquired with parameters inspired by the *Spine Generic* protocol (Cohen-Adad et al., 2021a). These images exhibit good contrast between the nerve rootlets and cerebrospinal fluid. More details about each dataset follow.

The *ds004507* dataset consists of 10 healthy participants, each scanned 3 times with different neck positions: flexion, neutral, and extension (Bédard et al., 2023). The dataset contains 0.6 mm isotropic (n=9) and 0.7 mm isotropic (n=1) T2-weighted scans. In the context of this study, we used neutral (*ses-headNormal*) and extension (*ses-headUp*) neck positions. We did not include images from the flexion neck position session (*ses-headDown*) due to poor rootlets visibility caused by neck flexion in these images.

The *spine-generic multi-subject* dataset consists of 267 participants scanned across 43 sites and contains 0.8 mm isotropic T2-weighted images (Cohen-Adad et al., 2021b). Participants were positioned so that the cervical spinal cord was as straight as possible to minimize partial volume effects with the surrounding cerebrospinal fluid (Cohen-Adad et al., 2021a). A subset of T2-weighted images (n=24) was used in the context of this study, as detailed in the following section.

### 2.2. Deep Learning Training Protocol

The rootlets segmentation model was trained using nnUNetv2 (Isensee et al., 2021), a popular self-configuring deep learning-based framework. All images were reoriented to the left-posterior-inferior (LPI) orientation and intensity-normalized using z-score normalization before training. Default data augmentation methods by nnUNetv2 were used (namely, random rotation, scaling, mirroring, cropping, Gaussian noise addition, Gaussian blurring, adjusting image brightness and contrast, simulation of low resolution, and Gamma transformation). The model was trained with a batch size of 2 using the stochastic gradient descent optimizer with a polynomial learning rate scheduler. The loss function was the sum of cross-entropy loss and Dice loss. To facilitate the creation of manual ground truth, the

segmentation model was iteratively trained using an active learning approach (Budd et al., 2021), as described below. **Figure 1** shows an overview of the training pipeline.

First, we manually segmented spinal cord dorsal nerve rootlets using FSLeyes image viewer (<https://fsl.fmrib.ox.ac.uk/fsl/fslwiki/FSLeyes>) on 12 images (6 subjects, 2 sessions per subject) from the *ds004507* dataset. We only segmented the dorsal nerve rootlets as they are thicker relative to the ventral rootlets (Galley et al., 2021; Mendez et al., 2021) and thus easier to label. These segmentations were binary (i.e., 0: background, 1: rootlets) and used to train an initial nnUNetv2 3D model (*Model 1*, 50 epochs).

*Model 1* was used to segment the nerve rootlets on all 20 T2-weighted images from neutral and extension neck position sessions (10 subjects, 2 sessions per subject) from the *ds004507* dataset. The segmentations were visually inspected and manually corrected, if necessary. Three images were excluded due to insufficient contrast between the nerve rootlets and cerebrospinal fluid. This second set of ground truth labels was used to train a second nnUNetv2 3D model (*Model 2*, 250 epochs).

*Model 2* was utilized to segment the nerve rootlets on T2-weighted images from the *spine-generic multi-subject* dataset. Due to the time-consuming nature of the manual correction process and the low contrast between the nerve rootlets and cerebrospinal fluid for some subjects, 24 T2-weighted images from this dataset were manually corrected. These 24 visually inspected and manually corrected segmentations from the *spine-generic multi-subject* dataset were combined with 17 segmentations from the *ds004507* dataset.

The binary ground truths were modified to encode spinal level information, one “encoder” per class (i.e., 2: C2 rootlets, 3: C3 rootlets, etc.). During this process, 5 images were excluded due to difficulties in distinguishing individual levels associated with rootlets due to their overlap.

The final dataset consisting of 36 images with associated 8-class ground truth rootlets segmentations was used to train the multi-class (i.e., level-specific) nnUNetv2 3D model to segment C2-C8 dorsal spinal cord nerve rootlets. We did not include the C1 dorsal rootlets as their presence varies across individuals (Diaz & Morales, 2016; Tubbs et al., 2007). The model was trained using five-fold cross-validation across 2,000 epochs per fold. To assess model performance, 31 images were used for training/validation (80/20% split) and 5 images for testing (3 from *spine-generic*, 2 from *ds004507*). The final “production” model used all 31

images for training a “fold\_all” model (100/0% training/validation split), and the same 5 images as earlier for testing.



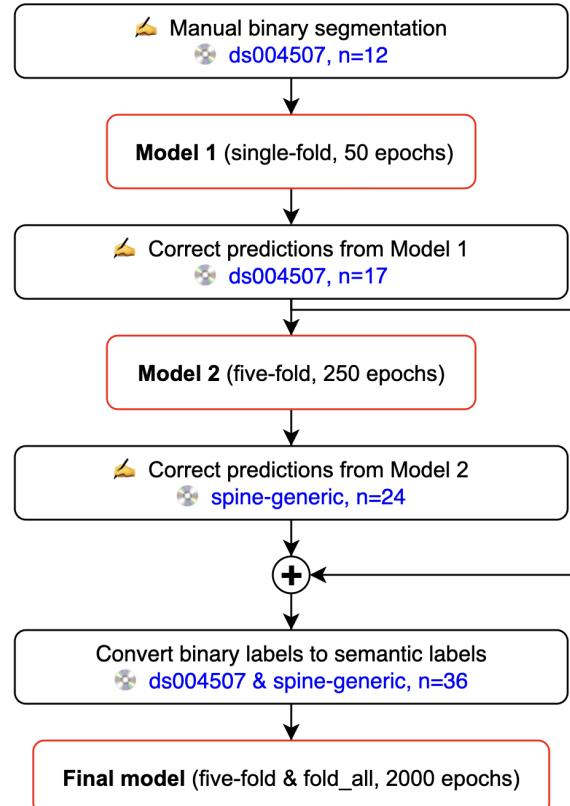

**Figure 1: Active Learning Flowchart.** The initial model (Model 1) was trained on manual binary segmentations from the *ds004507* dataset. Model 1 was used to segment additional images from the *ds004507* dataset in order to train Model 2. Then, Model 2 was utilized to segment images from the *spine-generic multi-subject* dataset. Binary segmentations from both datasets were manually redefined into level-specific semantic segmentations (i.e., 2: C2 rootlet, 3: C3 rootlet, etc.) to train the Final model.

### 2.3. Inter-rater variability in nerve rootlets segmentation

To assess the inter-rater variability in manual nerve rootlets segmentation and to obtain ground truth segmentations for model testing, four raters (J.V., T.M., R.S., O.K.) from three different sites manually segmented nerve rootlets in five images (sub-007\_ses-headNormal\_T2w and sub-010\_ses-headUp\_T2w from the *ds004507* dataset and sub-amu02\_T2w, sub-barcelona01\_T2w, and sub-brnoUhb03\_T2w from the *spine-generic multi-subject* dataset). Each rater manually segmented C2 to C8 dorsal nerve rootlets (i.e., with respective voxel values 2 to 8) using FSLeyes image viewer.

A consensus reference segmentation mask for each image was produced using the *STAPLE* algorithm (Warfield et al., 2004). These consensus segmentations were considered as ground truth masks for computing the Dice coefficient at test time. Note that none of these five images were used during the training or validation phases.

**Figure 2** illustrates the procedure to obtain spinal levels from the nerve rootlets segmentation. The dorsal root entry zone was identified as the intersection of the nerve rootlets segmentation and the spinal cord segmentation (*sct\_deepseg\_sc* (Gros et al., 2019) dilated by 3 voxels. Then, for each rootlets level, the rostral and the caudal intersection slices were projected on the spinal cord segmentation mask to generate a semantic (i.e. “one-hot encoded”) spinal level segmentation.



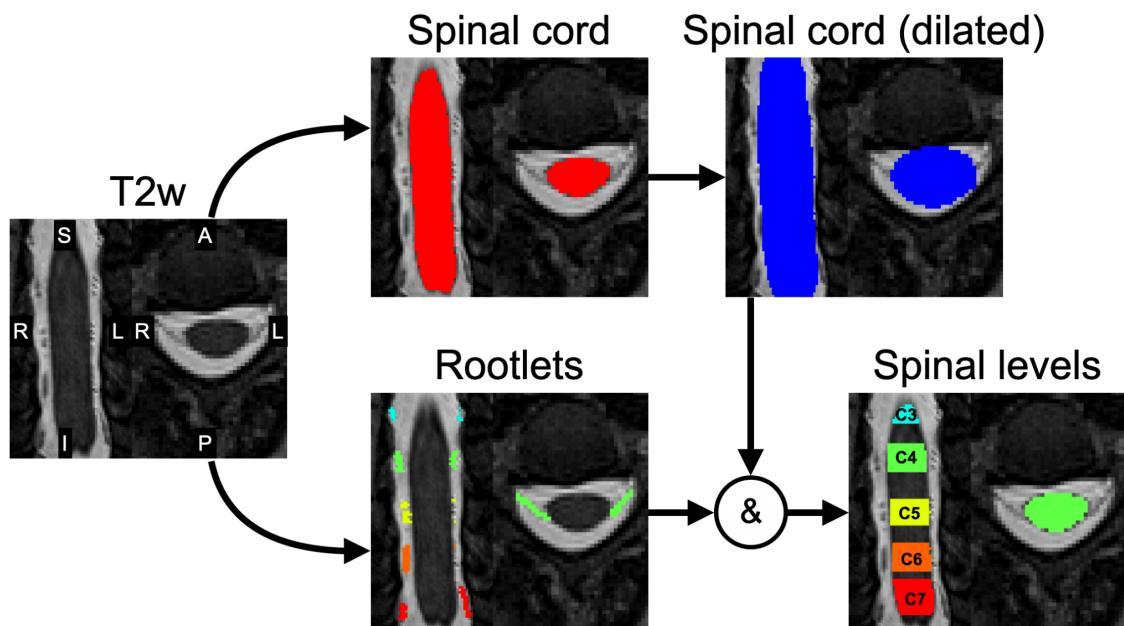

**Figure 2: Obtaining spinal levels from the nerve rootlets.** Spinal levels were identified as an intersection of dilated spinal cord segmentation and nerve rootlets segmentation.

The pontomedullary junction (PMJ) was identified using *sct\_detect\_pmj* (Gros et al., 2018) and visually inspected with SCT’s quality report (*sct\_qc*). The distance between the PMJ and the rostral, middle, and caudal slices of each spinal level was computed along the spinal cord centerline to take into account the spinal cord curvature (Bédard et al., 2023; Bédard & Cohen-Adad, 2022). The rostro-caudal length of each spinal level (i.e., the rostro-caudal rootlets distance) was calculated as a mean across five testing images.

The inter-rater coefficient of variation (COV) was computed for each spinal level and each image from a distance between the PMJ and the middle of each spinal level. Then, the mean coefficient of variation was computed across images.

## 2.4. Testing Protocol

The performance of the model was tested against other datasets than that used for training the model.

The first testing dataset (test-set-1) is the *spine-generic single-subject* dataset (<https://github.com/spine-generic/data-single-subject>), consisting of a single healthy subject (male, 38 y.o.) scanned across nineteen sites on 3T scanners from three vendors (GE, Philips, Siemens) (Cohen-Adad et al., 2021b). This dataset contains T2-weighted images at 0.8 mm isotropic (n=16) and 0.8×0.5×0.8 mm (n=3) resolution.

The second testing dataset (test-set-2) is the *Courtois-NeuroMod* dataset (<https://github.com/courtois-neuromod/anat>), an open-access dataset of healthy subjects scanned at regular intervals at the same 3T scanner (Siemens Prisma Fit) (Boudreau et al., 2023). In the context of this study, we used T2-weighted images (0.8 mm isotropic) of a single subject (sub-01, male, 46 y.o.) scanned ten times at regular intervals over three years.

The third testing dataset (test-set-3) is a private dataset of healthy subjects (CRPN, Aix Marseille Université, Marseille, France), each with two sessions, scanned on a 3T scanner (Siemens Prisma). This dataset contains T2-weighted images (0.8 mm isotropic) of four subjects.

To assess model performance across different spatial resolutions, we used a single image (sub-010\_ses-headUp) from the *ds004507* dataset (<https://openneuro.org/datasets/ds004507/versions/1.0.1>). The original T2-weighted isotropic 0.6 mm scan was linearly resampled to 0.8 mm, 1.0 mm, 1.2 mm, 1.4 mm, and 1.6 mm isotropic resolutions. The mean absolute error across spinal levels was computed for each resolution using 0.6 mm as a reference.

## 2.5. Labeling nerve rootlets on the PAM50 template

The developed segmentation model was applied to the PAM50 T2-weighted spinal cord template image (De Leener et al., 2018) to obtain dorsal nerve rootlets in the PAM50 template space, as it could be useful for researchers. The segmented rootlets were used to estimate spinal levels, which were compared to recently updated spinal levels in the PAM50 template (Frostell et al., 2016).

### 3. RESULTS

#### 3.1. Rootlets segmentation model

The level-specific nnUNetv2 3D model trained for 2,000 epochs on 31/5 training/testing T2-weighted images achieved the best performance for *fold\_all* (i.e., using all 31 images for training and no image for validation). The *fold\_all* achieved a test Dice score of  $0.67 \pm 0.16$  (mean  $\pm$  standard deviation [SD] across 5 test images and all rootlets levels). The comparison of the individual folds across all rootlets levels is available in Supplementary Table 1. All further results in this paper are reported for *fold\_all*. **Figure 3** shows a level-specific rootlets segmentation for a test image (`sub-barcelona01_T2w`).



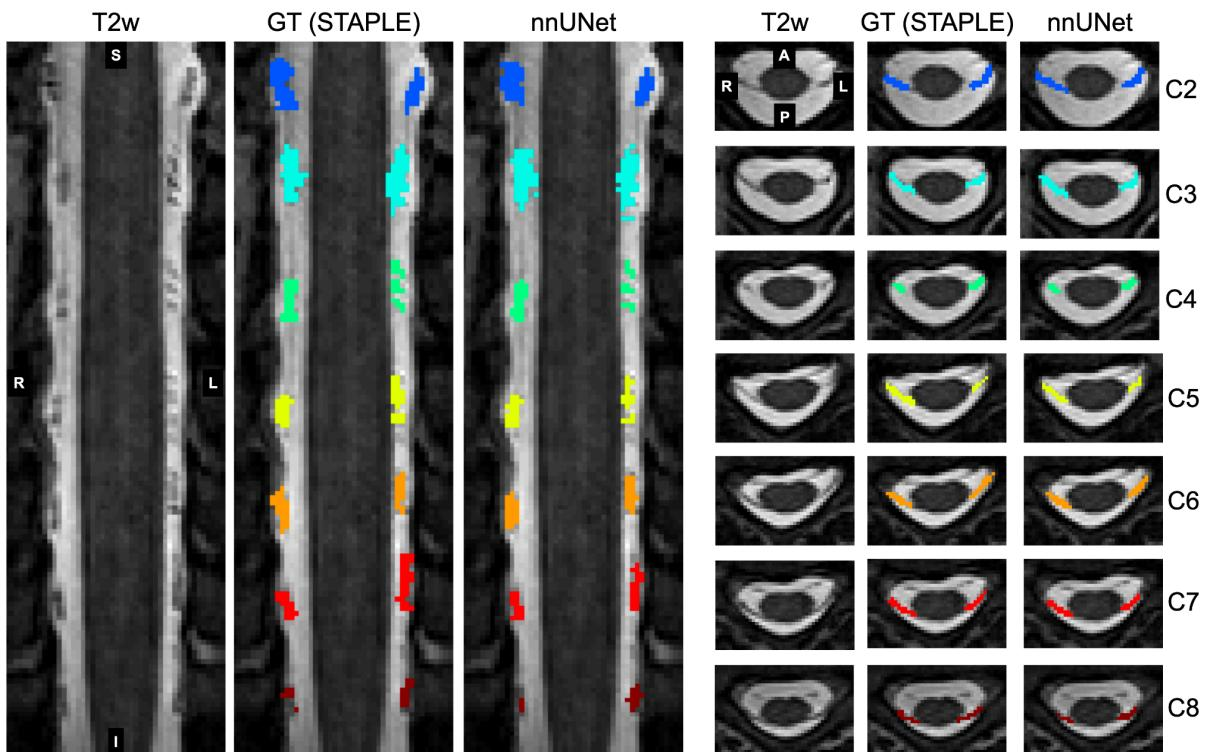

**Figure 3: Example of the semantic rootlets segmentation.** Coronal and axial views of the T2-weighted scan of a single healthy subject (`sub-barcelona01_T2w`) are overlaid with the ground truth (GT) STAPLE segmentation and the segmentation obtained using the developed segmentation model (nnUNet). Note that the coronal views were straightened using `sct_straighten_spinalcord` to show all spinal levels.

The highest test Dice score of  $0.77 \pm 0.08$  (mean  $\pm$  SD across 5 testing images) was observed for rootlets level C2, and the lowest test Dice score of  $0.57 \pm 0.28$  was observed for rootlets level C5 (**Figure 4A**). The low Dice score for level C5 is mostly caused by an incomplete segmentation for this level for `sub-007_ses-headNormal` image due to a

narrowed spinal canal (**Figure 4B**). Although some pixels were segmented for this level, they do not overlap with the ground truth STAPLE segmentation resulting in a low Dice score (**Figure 4B**). Despite the low Dice score (i.e., very little voxel overlap), the corresponding spinal level was estimated correctly (**Figure 5**). Generally, rostral rootlets (i.e., C2, C3) demonstrated higher Dice score than their caudal counterparts (i.e., C7, C8), see [Discussion](#) section for details.



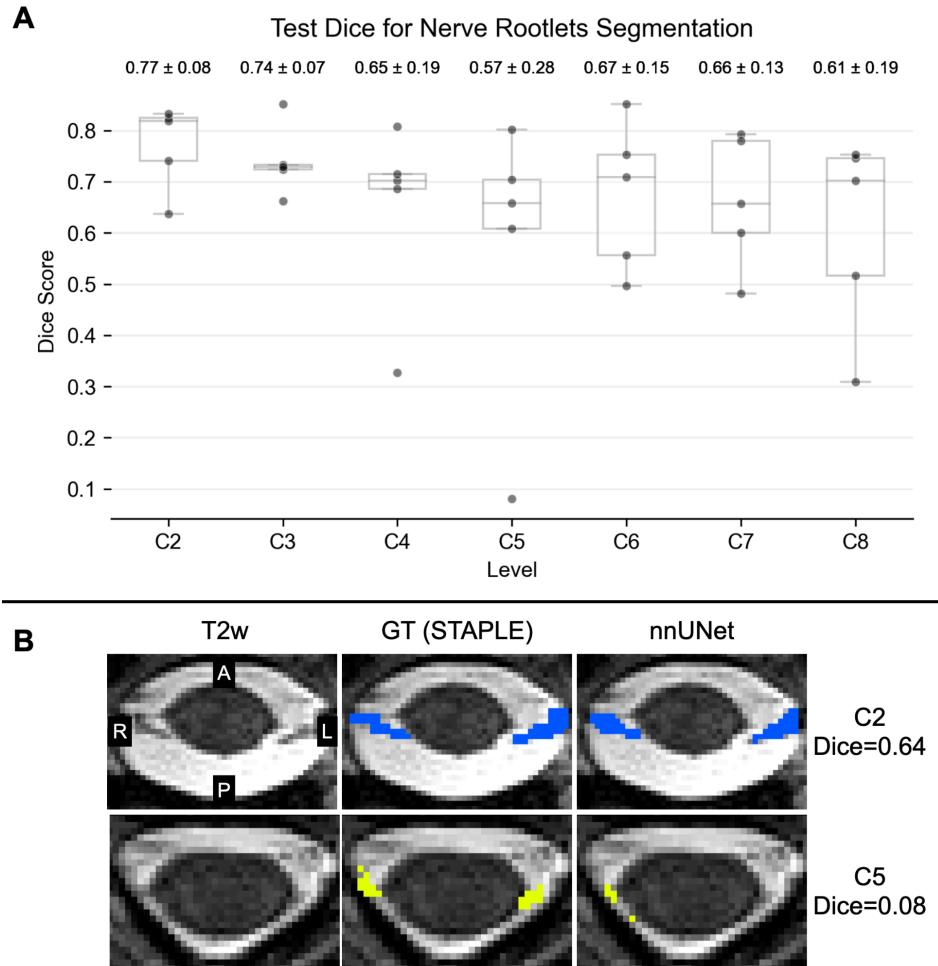

**Figure 4: Test Dice score for nerve rootlets segmentation.** **A)** Dice score was computed between the ground truth (GT) STAPLE segmentation and the segmentation obtained using the developed segmentation model (nnUNet). The shown values represent mean  $\pm$  standard deviation across five testing images. **B)** Example axial slices (sub-007\_ses-headNormal) for C2 rootlets with high Dice score (i.e., good agreement between the GT) and C5 rootlets with low Dice score (i.e., under-segmentation relative to the GT).

### 3.2. Inter-rater variability

**Figure 5** and Supplementary Table 2 show the distance from the PMJ to each spinal level for the five test images. The spinal levels were obtained as an intersection of the rootlets and dilated spinal cord segmentation (**Figure 2**) and are shown for four manual raters, the ground truth STAPLE segmentation (light gray), and the segmentation obtained using the developed segmentation model (dark gray). The distance between the PMJ and each spinal level was computed along the spinal cord centerline to take into account the spinal cord curvature. Manual raters demonstrated excellent mutual agreement (mean COV across raters and spinal levels  $\leq 1.45\%$ , Supplementary Table 2) and also good correspondence with the spinal levels obtained from the nerve rootlets segmented using the developed segmentation model (**Figure 5** in dark gray).



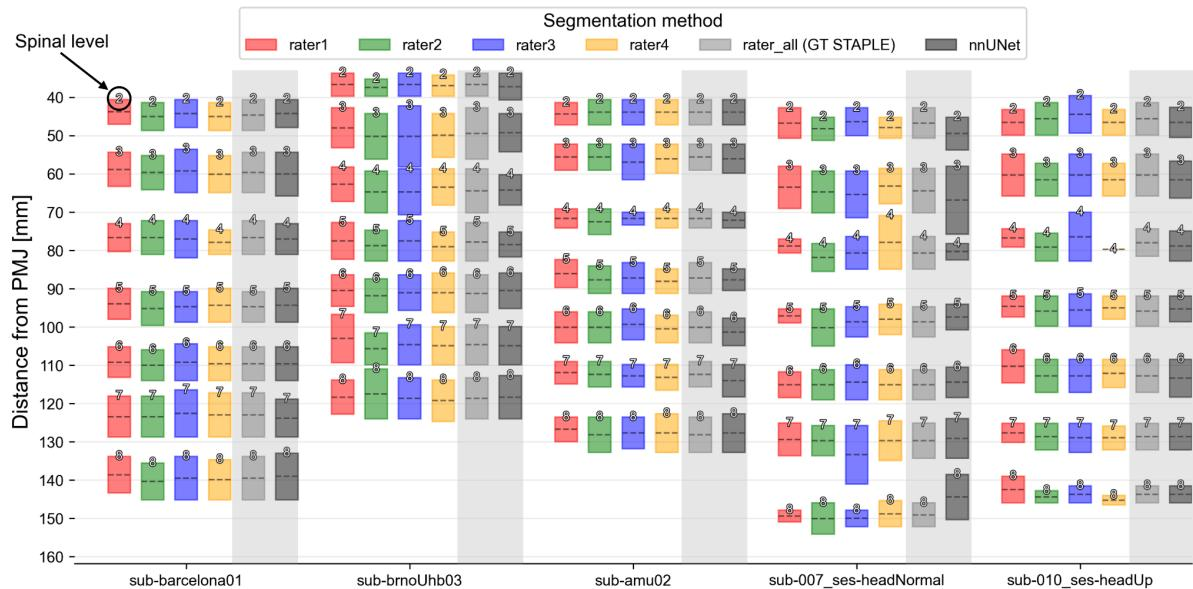

**Figure 5: Quantification of inter-rater variability and model performance for estimating spinal levels.** Nerve rootlets were manually segmented in T2-weighted images of five healthy subjects by four raters. Spinal levels obtained as an intersection of the rootlets and dilated spinal cord segmentation are shown for four manual raters, the ground truth (GT) STAPLE segmentation, and segmentation obtained using the developed segmentation model (nnUNet).

### 3.3. Spinal level length

The rostro-caudal length of spinal levels (i.e., the rostro-caudal rootlets distance) obtained using the developed model was (mean  $\pm$  SD across five testing images): C2:  $7.49 \pm 0.68$  mm; C3:  $11.30 \pm 3.44$  mm; C4:  $6.48 \pm 1.84$  mm; C5:  $6.89 \pm 1.05$  mm; C6:  $8.64 \pm 0.96$  mm; C7:  $9.10 \pm 1.29$  mm; and C8:  $9.95 \pm 2.86$  mm.

### 3.4. Inter-site and Inter-session variability

This section shows the results of the model on T2-weighted images from three different datasets not used during training. For all datasets, the nerve rootlets segmentation was used to infer the spinal levels, as illustrated in **Figure 2**.

**Figure 6** shows the results of the model applied to test-set-1 (a single subject scanned across 19 sites). The obtained spinal levels correspond well across sites with an exception for C7 and C8 spinal levels for images from the `tokyoSignal1` and `tokyoSignal2` sites due to low contrast between cerebrospinal fluid and rootlets. When excluding these two sites (red crosses in **Figure 6**), the mean  $\pm$  SD COV across levels and sites was  $1.18 \pm 0.62\%$  for GE,  $1.35 \pm 0.95\%$  for Philips, and  $1.37 \pm 0.52\%$  for Siemens. The mean  $\pm$  SD COV across all sites (regardless of the vendors) was  $1.41 \pm 0.78\%$ .



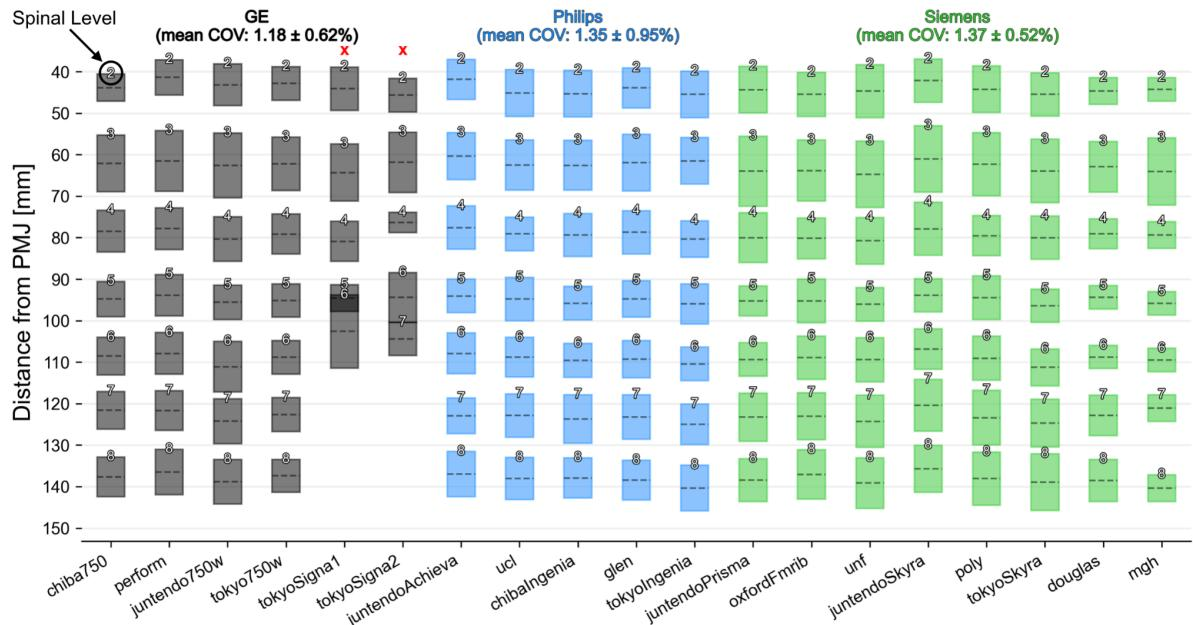

**Figure 6: Spinal level prediction on a single subject scanned across multiple sites (test-set-1).** Each box plot shows the mean (dashed line) and extent of the nerve rootlets segmentation intersecting with the dilated spinal cord. The identified spinal level is indicated at the top of each box. The plot is divided across MRI vendors (GE, Philips, Siemens), due to slight differences in acquisition parameters across vendors. The `tokyoSignal1` and `tokyoSignal2` sites were excluded from statistics (red crosses) due to low contrast between cerebrospinal fluid and rootlets at C7 and C8 spinal levels.

**Figure 7** shows the results of the model applied to test-set-2 (a single subject scanned ten times over three years on the same scanner). The obtained spinal levels show good

agreement across all ten sessions with a  $COV$  of  $1.30 \pm 0.50\%$  (mean  $\pm$  SD across ten sessions and all levels). The highest inter-session  $COV$  of 2.29 % was observed for rootlets level C2, and the lowest inter-session  $COV$  of 0.77 % was observed for rootlets level C6.



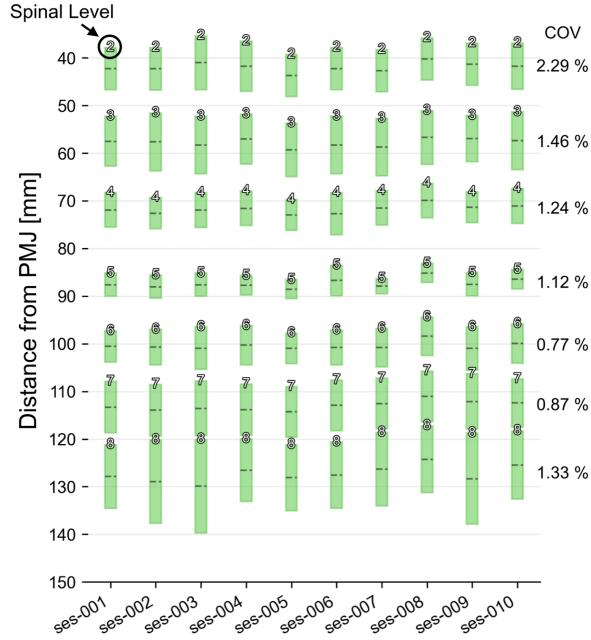

**Figure 7: Spinal level prediction on a single subject scanned over three years at the same site (test-set-2).** Each box plot shows the mean (dashed line) and extent of the nerve rootlets segmentation intersecting with the dilated spinal cord. The identified spinal level is indicated at the top of each box. Inter-session coefficient of variation ( $COV$ ) for each spinal level is shown on the right.

**Figure 8** shows the results of the model applied to test-set-3 (four healthy subjects, each scanned two times on the same 3T scanner). The spinal levels exhibited excellent correspondence between sessions.



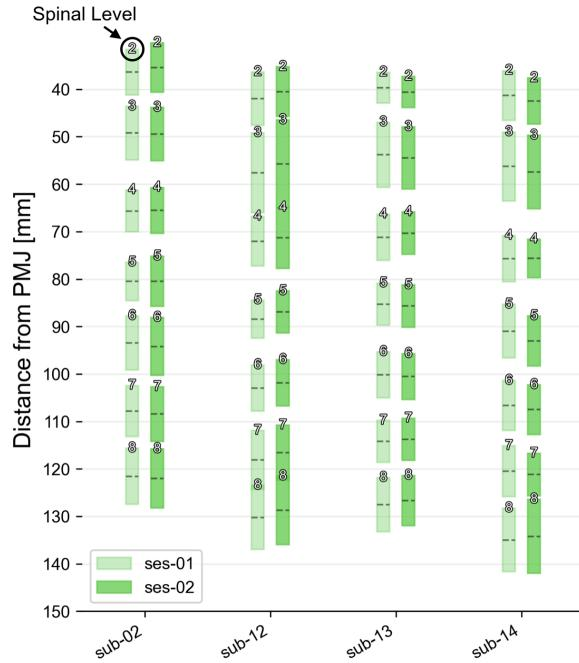

**Figure 8: Spinal level prediction on four subjects with scan/rescan experiments at the same site (test-set-3).** Each box plot shows the mean (dashed line) and extent of the nerve rootlets segmentation intersecting with the dilated spinal cord. The identified spinal level is indicated at the top of each box.

### 3.5. Inter-resolution variability

**Figure 9** illustrates the testing of the developed model on a T2-weighted image at various isotropic resolutions: 0.6 mm (original), 0.8 mm, 1.0 mm, 1.2 mm, 1.4 mm, and 1.6 mm. The mean absolute error across spinal levels for each resolution using 0.6 mm as a reference was: 5.60 mm, 3.54 mm, 3.77 mm, 4.44 mm and 0.58 mm for the resampled images at 0.8 mm, 1.0 mm, 1.2 mm, 1.4 mm, and 1.6 mm, respectively.



**Figure 9: Model performance across spatial resolutions.** Each box plot at the top panel shows the mean (dashed line) and extent of the nerve rootlets segmentation intersecting with the dilated spinal cord. The identified spinal level is indicated at the top of each box. The bottom panel shows an example slice from the C3 level across resolutions.

### 3.6. Labeling nerve rootlets on the PAM50 template

**Figure 10** illustrates nerve rootlets segmented by the developed model on the PAM50 T2-weighted template image together with estimated spinal levels and spinal levels based on (Frostell et al., 2016).



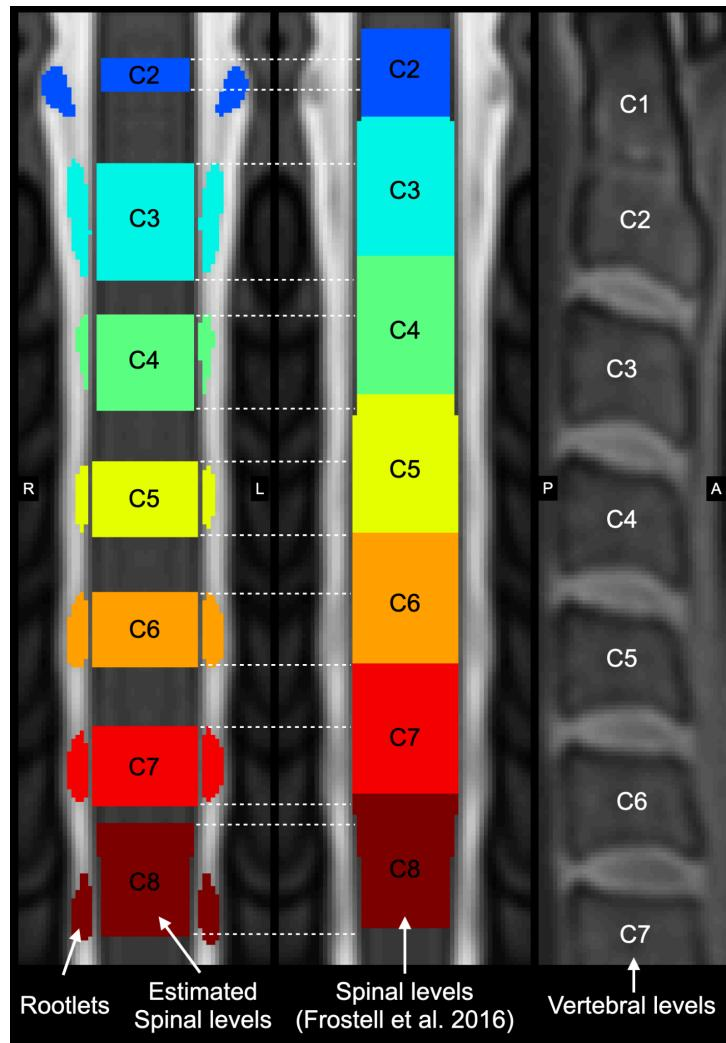

**Figure 10: Nerve rootlets and spinal levels on the PAM50 template space.** The developed model was applied to the PAM50 T2-weighted template image to segment dorsal cervical rootlets and estimate spinal levels (left panel). The middle panel shows spinal levels based on (Frostell et al., 2016) and their correspondence with the estimated levels (dashed white lines). The right panel shows vertebral levels of the PAM50 T1-weighted image.

## 4. DISCUSSION

This study introduced a deep learning-based model for the automatic segmentation of spinal cord nerve rootlets from T2-weighted MRI scans and a method for identifying the corresponding spinal levels based on the rootlets segmentation. The proposed methodology showed low variability across different MRI vendors, sites, and sessions indicating robust segmentation performance.

### 4.1. Nerve rootlets segmentation

The segmentation of spinal cord nerve rootlets is challenging due to their submillimeter size and varying anatomy across levels. In any single slice (axial, coronal, or sagittal) of a volumetric MRI image, the rootlets only appear as a few connected voxels emerging from the spinal cord and going through the spinal canal to exit via the intervertebral foramen grouped as spinal nerves. Therefore, a 3D acquisition protocol, ideally with isotropic resolution, is desirable to capture the rootlets' spatial arrangement and minimize the partial volume effect (Diaz & Morales, 2016). Interestingly, the impact of lower spatial resolution on model performance might be less than anticipated, as observed in **Figure 9** where lower image resolution (up to 1.6 mm iso) did not hamper the model performance, as further discussed in the section [\*MRI contrast to visualize nerve rootlets\*](#).

As the spinal cord is shorter than the spine and the C2 rootlets project quasi-orthogonally onto the spinal cord, the more caudal the rootlets are located, the more oblique their angle relative to the spinal cord to reach the corresponding foramina (Mendez et al., 2021). When the angle is important (typically starting from the thoracic levels downwards), rootlets from more than one level can overlap, making the disentanglement of each nerve rootlet extremely difficult, even at very high resolution. This is the reason why, in the present study, we only considered the cervical levels for training the segmentation model.

Despite these challenges, the segmentation model achieved a good performance, with an average test Dice score of  $0.67 \pm 0.16$  across cervical levels. A consequence of the angulation of the rootlets mentioned earlier is that the model performed better on rostral rootlets (C2, C3) than the more caudal ones (C7, C8). Other causes of lower performance in the more caudal levels include a higher spinal cord curvature, reduced spinal canal space, and a higher prevalence of signal dropout possibly caused by flow effects (Cohen-Adad et al., 2021a).

The model also demonstrated good generalizability on three external test datasets, featuring notably low inter-vendor and inter-site variability ( $COV \leq 1.41\%$ , **Figure 6**), as well as low inter-session variability ( $COV \leq 1.30\%$ , **Figure 7**).

## 4.2. Identification of spinal levels from the nerve rootlets segmentation

The level-specific spinal nerve rootlets segmentation can be used for the identification of the spinal levels, which serve as an alternative coordinate system to the commonly used vertebral levels defined based on the vertebral bodies (Diaz & Morales, 2016; Frostell et al., 2016; Kinany, Pirondini, Micera, et al., 2022). Spinal levels are particularly relevant for functional MRI studies, which would benefit from spinal levels for spatial normalization to the spinal cord standard space for group-level analysis (Kinany et al., 2024; Kinany, Pirondini, Mattera, et al., 2022; Kinany, Pirondini, Micera, et al., 2022; Seifert et al., 2023; Weber et al., 2016, 2020). In this study, we proposed a method for spinal level identification based on the intersection of rootlets segmentation and dilated spinal cord segmentation. To reliably identify intersections between these two segmentations, we dilated the spinal cord mask by 3 voxels. While this method provides an approximate spinal level estimation, it relies on the quality of the spinal cord mask and would benefit from further validation and improvements (see section [Limitations and future directions](#)). Previous studies, involving manual measurements of spinal level lengths from high-resolution MRI scans ( $0.4 \times 0.4 \times 0.3$  mm) or cadavers, reported that cervical levels have similar lengths (Cadotte et al., 2015; Mendez et al., 2021). Cadotte's MRI study measured cervical rootlets group lengths from  $9.4 \pm 1.4$  mm to  $10.5 \pm 2.2$  mm (Cadotte et al., 2015), while Mendez's cadaveric study obtained lengths ranging from  $9.4 \pm 1.9$  mm to  $12.4 \pm 2.0$  mm (Mendez et al., 2021). In our study, the level lengths varied from  $6.48 \pm 1.84$  mm to  $11.30 \pm 3.44$  mm, which is a slightly larger range than what was previously reported. This variation could be attributed to differences in image resolutions, and, more likely, the accuracy of our proposed automatic method to estimate spinal levels, as further discussed in section [Limitations and future directions](#).

## 4.3. Labeling nerve rootlets on the PAM50 template

Nerve rootlets visible in the PAM50 template were fairly well segmented (despite a slight under-segmentation), and the estimated spinal levels align reasonably well—although not perfectly—with those from (Frostell et al., 2016) (**Figure 10**). The slight misalignment could be caused by the imperfect segmentation of the nerve rootlets, which itself could be caused by the relatively high angulation of rootlets below the C4 spinal level, making it more difficult to distinguish them from the spinal cord. Another likely cause for the imperfect segmentation is that the PAM50 template was created by averaging images from 50 adult subjects with

different morphometry (De Leener et al., 2018). Even though the template creation pipeline involved co-registering all these images, it is possible that the nerve rootlets were not perfectly aligned across all subjects, causing some blurriness in the nerve rootlets and hence sub-optimal segmentation performance.

#### 4.4. MRI contrast to visualize nerve rootlets

We chose heavily weighted turbo spin-echo T2-weighted scans for their high contrast between rootlets and cerebrospinal fluid, and for their robustness to motion compared to T1-weighted gradient-echo sequences (Branco et al., 2023; Cohen-Adad et al., 2021a). Given that rootlets are subtle structures covering only a few voxels, the robustness to the motion artifacts is a crucial consideration. Additionally, in the available open-access spinal cord databases that follow the *Spine Generic* protocol (Cohen-Adad et al., 2021a), T2-weighted images have higher spatial resolution than T1-weighted scans (0.8 mm versus 1 mm). Other sequences exist that showed good results in visualizing nerve rootlets, for example, dual-echo steady-state (Galley et al., 2021) or multi-echo gradient-echo scans (Cohen-Adad et al., 2022).

Testing of the segmentation algorithm across T2-weighted images resampled to different isotropic resolutions showed stable model performance across simulated resolutions (**Figure 9**). This could be explained by the random downsampling used during training data augmentation. Despite the higher spatial resolution of images from the *ds004507* dataset (0.6 mm isotropic) compared to images from other datasets (0.8 mm isotropic), segmentation of caudal rootlets (especially C7 and C8) was better in the latter (compare the length of C7 and C8 spinal levels between **Figure 7** and **Figure 9**). This may be due to a lower signal-to-noise ratio in images with smaller voxel sizes, as the signal-to-noise ratio is proportional to voxel volume.

#### 4.5. Limitations and future directions

The present model only segments the cervical spinal nerve rootlets, mostly for the reasons mentioned earlier (difficulty isolating rootlets in the thoraco-lumbar spinal cord due to their higher angulation, and less spinal canal space). The higher resolution and signal-to-noise ratio offered by ultra-high field systems (7T and above) open the door to identifying nerve rootlets across a larger rostro-caudal coverage (Zhao et al., 2014).

Another limitation of the study is that the model only segments the dorsal rootlets. While there is a good spatial agreement between the ventral and the dorsal rootlets (in terms of

rostro-caudal location), differences exist, and in some experimental setups (e.g., paradigms looking at motor vs. sensory responses) researchers might want to be able to isolate ventral from dorsal rootlets. The decision to focus only on the dorsal rootlets was practical: they are thicker relative to the ventral rootlets (Galley et al., 2021; Mendez et al., 2021) and thus easier to label. Also, we did not include the C1 dorsal rootlets due to the variability in their presence across individuals (Diaz & Morales, 2016; Tubbs et al., 2007). Future studies can enrich the present model by adding these missing labels. The method introduced to estimate the spinal level can also be further improved. Taking the intersection between the nerve rootlets segmentation and the dilated spinal cord mask is problematic in that while it works reasonably well for the rostral rootlets that project quasi-orthogonally to the cord (e.g. C2), for more angulated caudal rootlets, the intersection with the dilated mask likely shifts caudally the estimated spinal levels with respect to its *true* location. The decision for a 3 mm dilation was also purely arbitrary and was based on preliminary results comparing various kernel sizes, producing either no intersection (kernel too small) or too much caudal shift of the estimated spinal level (kernel too large). Future studies could focus on estimating the spinal level by taking advantage of the existing PAM50 template and its now available nerve rootlets segmentation. For example, we could imagine a method where the nerve rootlets of a subject would be registered to that of the PAM50. That registration can take multiple forms, for example, a straightening of the cord, followed by a rootlet-wise alignment based using a translation along the rostro-caudal axis, potentially aided by a regularization penalty term across all rootlet-based registration.

Future research could also focus on increasing the training dataset size, assessing the model performance across different neck positions since rootlets' angulation changes across neck flexion/extension, and applying it to pathologies and the pediatric population.

## 5. CONCLUSION

This study introduced an automatic method for the semantic segmentation of spinal cord nerve rootlets on MRI scans and a method to estimate spinal level based on the nerve rootlets segmentation. The developed method demonstrated low variability across different MRI vendors, sites, and sessions indicating robust segmentation performance. The segmentation model is open-source, available in SCT v6.2 and higher and can be used to inform functional MRI studies and other studies where spinal level information is relevant.

## REFERENCES

Azad, R., Rouhier, L., & Cohen-Adad, J. (2021). Stacked Hourglass Network with a Multi-level Attention Mechanism: Where to Look for Intervertebral Disc Labeling. *Lecture Notes in Computer Science*, 12966 LNCS, 406–415.

Bédard, S., Bouthillier, M., & Cohen-Adad, J. (2023). Pontomedullary junction as a reference for spinal cord cross-sectional area: validation across neck positions. *Scientific Reports*, 13(1), 13527.

Bédard, S., & Cohen-Adad, J. (2022). Automatic measure and normalization of spinal cord cross-sectional area using the pontomedullary junction. *Frontiers in Neuroimaging*, 1, 43.

Boudreau, M., Karakuzu, A., Boré, A., Pinsard, B., Zelenkovski, K., Alonso-Ortiz, E., Boyle, J., Bellec, P., & Cohen-Adad, J. (2023). Longitudinal stability of brain and spinal cord quantitative MRI measures. *NeuroLibre Reproducible Preprints*, 18.

Bozorgpour, A., Azad, B., Azad, R., Velichko, Y., Bagci, U., & Merhof, D. (2023). HCA-Net: Hierarchical Context Attention Network for Intervertebral Disc Semantic Labeling. In *arXiv [cs.CV]*. arXiv. <http://arxiv.org/abs/2311.12486>

Branco, L. de M. T., Rezende, T. J. R., Reis, F., & França, M. C., Jr. (2023). Advanced Structural Magnetic Resonance Imaging of the Spinal Cord: Technical Aspects and Clinical Use. *Seminars in Ultrasound, CT, and MR*, 44(5), 464–468.

Budd, S., Robinson, E. C., & Kainz, B. (2021). A survey on active learning and human-in-the-loop deep learning for medical image analysis. *Medical Image Analysis*, 71, 102062.

Cadotte, D. W., Cadotte, A., Cohen-Adad, J., Fleet, D., Livne, M., Wilson, J. R., Mikulis, D., Nugaeva, N., & Fehlings, M. G. (2015). Characterizing the location of spinal and vertebral levels in the human cervical spinal cord. *AJNR. American Journal of Neuroradiology*, 36(4), 803–810.

Cohen-Adad, J., Alonso-Ortiz, E., Abramovic, M., Arneitz, C., Atcheson, N., Barlow, L., Barry,

R. L., Barth, M., Battiston, M., Büchel, C., Budde, M., Callot, V., Combes, A. J. E., De Leener, B., Descoteaux, M., de Sousa, P. L., Dostál, M., Doyon, J., Dvorak, A., ... Xu, J. (2021a). Generic acquisition protocol for quantitative MRI of the spinal cord. *Nature Protocols*, 16(10), 4611–4632.

Cohen-Adad, J., Alonso-Ortiz, E., Abramovic, M., Arneitz, C., Atcheson, N., Barlow, L., Barry, R. L., Barth, M., Battiston, M., Büchel, C., Budde, M., Callot, V., Combes, A. J. E., De Leener, B., Descoteaux, M., de Sousa, P. L., Dostál, M., Doyon, J., Dvorak, A., ... Xu, J. (2021b). Open-access quantitative MRI data of the spinal cord and reproducibility across participants, sites and manufacturers. *Scientific Data*, 8(1), 219.

Cohen-Adad, J., Alonso-Ortiz, E., Alley, S., Lagana, M. M., Baglio, F., Vannesjo, S. J., Karbasforoushan, H., Seif, M., Seifert, A. C., Xu, J., Kim, J.-W., Labounek, R., Vojtíšek, L., Dostál, M., Valošek, J., Samson, R. S., Grussu, F., Battiston, M., Gandini Wheeler-Kingshott, C. A. M., ... Prados, F. (2022). Comparison of multicenter MRI protocols for visualizing the spinal cord gray matter. *Magnetic Resonance in Medicine: Official Journal of the Society of Magnetic Resonance in Medicine / Society of Magnetic Resonance in Medicine*, 88(2), 849–859.

Dauleac, C., Frindel, C., Pélissou-Guyotat, I., Nicolas, C., Yeh, F.-C., Fernandez-Miranda, J., Cotton, F., & Jacquesson, T. (2022). Full cervical cord tractography: A new method for clinical use. *Frontiers in Neuroanatomy*, 16, 993464.

De Leener, B., Fonov, V. S., Collins, D. L., Callot, V., Stikov, N., & Cohen-Adad, J. (2018). PAM50: Unbiased multimodal template of the brainstem and spinal cord aligned with the ICBM152 space. *NeuroImage*, 165, 170–179.

De Leener, B., Lévy, S., Dupont, S. M., Fonov, V. S., Stikov, N., Louis Collins, D., Callot, V., & Cohen-Adad, J. (2017). SCT: Spinal Cord Toolbox, an open-source software for processing spinal cord MRI data. *NeuroImage*, 145, 24–43.

Diaz, E., & Morales, H. (2016). Spinal Cord Anatomy and Clinical Syndromes. *Seminars in Ultrasound, CT, and MR*, 37(5), 360–371.

Frostell, A., Hakim, R., Thelin, E. P., Mattsson, P., & Svensson, M. (2016). A Review of the

Segmental Diameter of the Healthy Human Spinal Cord. *Frontiers in Neurology*, 7, 238.

Galley, J., Sutter, R., Germann, C., Wanivenhaus, F., & Nanz, D. (2021). High-resolution in vivo MR imaging of intraspinal cervical nerve rootlets at 3 and 7 Tesla. *European Radiology*, 31(7), 4625–4633.

Gasparotti, R., Lodoli, G., Meoded, A., Carletti, F., Garozzo, D., & Ferraresi, S. (2013). Feasibility of diffusion tensor tractography of brachial plexus injuries at 1.5 T. *Investigative Radiology*, 48(2), 104–112.

Gros, C., De Leener, B., Badji, A., Maranzano, J., Eden, D., Dupont, S. M., Talbott, J., Zhuoquiong, R., Liu, Y., Granberg, T., Ouellette, R., Tachibana, Y., Hori, M., Kamiya, K., Chougar, L., Stawiarz, L., Hillert, J., Bannier, E., Kerbrat, A., ... Cohen-Adad, J. (2019). Automatic segmentation of the spinal cord and intramedullary multiple sclerosis lesions with convolutional neural networks. *NeuroImage*, 184, 901–915.

Gros, C., Leener, B. D., Dupont, S. M., Martin, A. R., Fehlings, M. G., Bakshi, R., Tummala, S., Auclair, V., McLaren, D. G., Callot, V., Cohen-Adad, J., & Sdika, M. (2018). Automatic spinal cord localization, robust to MRI contrasts using global curve optimization. *Medical Image Analysis*, 44, -.

Isensee, F., Jaeger, P. F., Kohl, S. A. A., Petersen, J., & Maier-Hein, K. H. (2021). nnU-Net: a self-configuring method for deep learning-based biomedical image segmentation. *Nature Methods*, 18(2), 203–211.

Jamaludin, A., Kadir, T., & Zisserman, A. (2017). SpineNet: Automated classification and evidence visualization in spinal MRIs. *Medical Image Analysis*, 41, 63–73.

Kinany, N., Landelle, C., De Leener, B., Lungu, O., Doyon, J., & Van De Ville, D. (2024). In vivo parcellation of the human spinal cord functional architecture. *Imaging Neuroscience*, 2, 1–17.

Kinany, N., Pirondini, E., Mattera, L., Martuzzi, R., Micera, S., & Ville, D. V. D. (2022). Towards reliable spinal cord fMRI: assessment of common imaging protocols. *NeuroImage*, 118964.

Kinany, N., Pirondini, E., Micera, S., & Van De Ville, D. (2020). Dynamic Functional

Connectivity of Resting-State Spinal Cord fMRI Reveals Fine-Grained Intrinsic Architecture. *Neuron*, 108(3), 424–435.e4.

Kinany, N., Pirondini, E., Micera, S., & Van De Ville, D. (2022). Spinal Cord fMRI: A New Window into the Central Nervous System. *The Neuroscientist: A Review Journal Bringing Neurobiology, Neurology and Psychiatry*, 10738584221101827.

Mbarki, W., Bouchouicha, M., Frizzi, S., Tshibasu, F., Farhat, L. B., & Sayadi, M. (2020). Lumbar spine discs classification based on deep convolutional neural networks using axial view MRI. *Interdisciplinary Neurosurgery*, 22, 100837.

Mendez, A., Islam, R., Latypov, T., Basa, P., Joseph, O. J., Knudsen, B., Siddiqui, A. M., Summer, P., Staehnke, L. J., Grahn, P. J., Lachman, N., Windebank, A. J., & Lavrov, I. A. (2021). Segment-Specific Orientation of the Dorsal and Ventral Roots for Precise Therapeutic Targeting of Human Spinal Cord. *Mayo Clinic Proceedings. Mayo Clinic*, 96(6), 1426–1437.

Powers, J., Ioachim, G., & Stroman, P. (2018). Ten Key Insights into the Use of Spinal Cord fMRI. *Brain Sciences*, 8(9), 173.

Rouhier, L., Romero, F. P., Cohen, J. P., & Cohen-Adad, J. (2020). Spine intervertebral disc labeling using a fully convolutional redundant counting model. In *arXiv [eess.IV]*. arXiv. <http://arxiv.org/abs/2003.04387>

Seifert, A. C., Xu, J., Kong, Y., Eippert, F., Miller, K. L., Tracey, I., & Vannesjo, S. J. (2023). Thermal Stimulus Task fMRI in the Cervical Spinal Cord at 7 Tesla. *bioRxiv : The Preprint Server for Biology*. <https://doi.org/10.1101/2023.01.31.526451>

Standring, S. (2020). *Gray's Anatomy* (S. Standring (ed.); 42nd ed., p. 1606). Elsevier.

Tubbs, R. S., Loukas, M., Slapley, J. B., Shoja, M. M., Oakes, W. J., & Salter, E. G. (2007). Clinical anatomy of the C1 dorsal root, ganglion, and ramus: a review and anatomical study. *Clinical Anatomy*, 20(6), 624–627.

Ullmann, E., Pelletier Paquette, J. F., Thong, W. E., & Cohen-Adad, J. (2014). Automatic Labeling of Vertebral Levels Using a Robust Template-Based Approach. *International Journal of Biomedical Imaging*, 2014, 719520.

Vania, M., & Lee, D. (2021). Intervertebral disc instance segmentation using a multistage optimization mask-RCNN (MOM-RCNN). *Finite Elements in Analysis and Design: The International Journal of Applied Finite Elements and Computer Aided Engineering*, 8(4), 1023–1036.

Warfield, S. K., Zou, K. H., & Wells, W. M. (2004). Simultaneous truth and performance level estimation (STAPLE): an algorithm for the validation of image segmentation. *IEEE Transactions on Medical Imaging*, 23(7), 903–921.

Weber, K. A., 2nd, Chen, Y., Paliwal, M., Law, C. S., Hopkins, B. S., Mackey, S., Dhaher, Y., Parrish, T. B., & Smith, Z. A. (2020). Assessing the spatial distribution of cervical spinal cord activity during tactile stimulation of the upper extremity in humans with functional magnetic resonance imaging. *NeuroImage*, 217, 116905.

Weber, K. A., 2nd, Chen, Y., Wang, X., Kahnt, T., & Parrish, T. B. (2016). Functional magnetic resonance imaging of the cervical spinal cord during thermal stimulation across consecutive runs. *NeuroImage*, 143, 267–279.

Zhao, W., Cohen-Adad, J., Polimeni, J. R., Keil, B., Guerin, B., Setsompop, K., Serano, P., Mareyam, A., Hoecht, P., & Wald, L. L. (2014). Nineteen-channel receive array and four-channel transmit array coil for cervical spinal cord imaging at 7T. *Magnetic Resonance in Medicine: Official Journal of the Society of Magnetic Resonance in Medicine / Society of Magnetic Resonance in Medicine*, 72(1), 291–300.

## ETHICS

All datasets used in this study complied with all relevant ethical regulations.

## DATA AND CODE AVAILABILITY

The data used for the segmentation model development come from open-access datasets and can accessed at <https://openneuro.org/datasets/ds004507/versions/1.0.1> and <https://github.com/spine-generic/data-multi-subject/tree/r20230223>.

The processing scripts used in this study are available at: <https://github.com/ivadomed/model-spinal-rootlets/tree/r20240129>. The packaged and ready-to-use segmentation model can be applied to custom data via the `sct_deepseg` function using the newly added flag `-task seg_spinal_rootlets_t2w` as part of the Spinal Cord Toolbox (SCT) v6.2 and higher: <https://github.com/spinalcordtoolbox/spinalcordtoolbox/tree/6.2>. The nerve rootlets segmentation in the PAM50 space is available in SCT v6.2 and higher.

## AUTHOR CONTRIBUTIONS

J.V.: Data Curation, Formal Analysis, Funding acquisition, Investigation, Methodology, Visulasion, and Writing (original draft, review & editing). T.M.: Data Curation, Formal Analysis, Investigation, Methodology, Visulasion, and Writing (original draft, review & editing). R.S., O.K.: Data Curation, Investigation, Methodology, and Writing (review & editing). J.C.A.: Conceptualization; Data Curation, Formal Analysis, Funding acquisition, Investigation, Methodology, Supervision, Visulasion, and Writing (review & editing).

## DECLARATION OF COMPETING INTERESTS

The authors declared no potential conflicts of interest with respect to the research, authorship, and/or publication of this article.

## ACKNOWLEDGEMENTS

We thank Naga Karthik Enamundram and Sandrine Bédard for valuable feedback, fruitful discussions, and review of the manuscript. We also thank to Nick Guenther and Mathieu Guay-Paquet for their assistance with the management of the datasets, and Joshua Newton and Mathieu Guay-Paquet for their contributions in helping us implement the algorithm to SCT.

## FUNDING

Funded by the Canada Research Chair in Quantitative Magnetic Resonance Imaging [CRC-2020-00179], the Canadian Institute of Health Research [PJT-190258], the Canada Foundation for Innovation [32454, 34824], the Fonds de Recherche du Québec - Santé [322736, 324636], the Natural Sciences and Engineering Research Council of Canada [RGPIN-2019-07244], the Canada First Research Excellence Fund (IVADO and TransMedTech), the Courtois NeuroMod project, the Quebec BioImaging Network [5886, 35450], INSPIRED (Spinal Research, UK; Wings for Life, Austria; Craig H. Neilsen Foundation, USA), Mila - Tech Transfer Funding Program. This project has received funding from the European Union's Horizon Europe research and innovation programme under the Marie Skłodowska-Curie grant agreement No 101107932.