

A human brain atlas of χ -separation for normative iron and myelin distributions

Kyeongseon Min¹, Beomseok Sohn², Woo Jung Kim^{3,4}, Chae Jung Park⁵, Soohwa Song⁶, Dong Hoon Shin⁶, Kyung Won Chang⁷, Na-Young Shin⁸, Minjun Kim¹, Hyeong-Geol Shin^{9,10}, Phil Hyu Lee¹¹, Jongho Lee^{1,*}

¹Department of Electrical and Computer Engineering, Seoul National University, Seoul, Republic of Korea

²Department of Radiology, Samsung Medical Center, Sungkyunkwan University School of Medicine, Seoul, Republic of Korea

³Institute of Behavioral Sciences in Medicine, Yonsei University College of Medicine, Seoul, Republic of Korea.

⁴Department of Psychiatry, Yongin Severance Hospital, Yonsei University College of Medicine, Yongin, Republic of Korea.

⁵Department of Radiology, Yongin Severance Hospital, Yonsei University College of Medicine, Yongin, Republic of Korea

⁶Heuron Co., Ltd, Republic of Korea

⁷Department of Neurosurgery, Severance Hospital, Yonsei University College of Medicine, Seoul, Republic of Korea

⁸Department of Radiology, Severance Hospital, Yonsei University College of Medicine, Seoul, Republic of Korea

⁹Department of Radiology, Johns Hopkins University School of Medicine, Baltimore, MD, USA

¹⁰F.M. Kirby Research Center for Functional Brain Imaging, Kennedy Krieger Institute, Baltimore, MD, USA

¹¹Department of Neurology, Severance Hospital, Yonsei University College of Medicine, Seoul, Republic of Korea

*Correspondence: jonghoyi@snu.ac.kr

Abstract

Purpose: Iron and myelin are primary susceptibility sources in the human brain. These substances are essential for healthy brain, and their abnormalities are often related to various neurological disorders. An advanced susceptibility mapping technique, which is referred to as χ -separation, has been recently proposed, successfully disentangling paramagnetic iron from diamagnetic myelin. This technique offers a new potential for generating iron map and myelin map of the brain. Utilizing this technique, this study constructs a normative χ -separation atlas from 106 healthy human brains.

Methods: A total of 106 healthy volunteers (age range: 27 to 85 with mean 60.8 ± 15.8 years old, 34 males and 72 females) were recruited. The χ -separation maps were obtained by processing data acquired with a 3 T MRI with a 3D multi-echo gradient-echo sequence. The resulting χ -separation atlas was compared to well-known brain structures associated with iron and myelin distribution. Regions of interest (ROI) were defined using subcortical nuclei, thalamic nuclei, and white matter fiber tracts parcellation labels. Regional para- and diamagnetic susceptibility values were extracted.

Results: The atlas reflects detailed anatomical structures associated with the distributions of iron and myelin, clearly delineating subcortical nuclei, thalamic nuclei, and white matter fiber bundles. Paramagnetic and diamagnetic susceptibility values exhibited strong linear relationships with histochemical iron content ($R^2 = 0.99$) and myelin water fraction ($R^2 = 0.63$) from literatures, respectively.

Conclusion: The atlas provides normative distributions of para- and diamagnetic susceptibility in the brain.

Keywords: susceptibility source separation, *chi*-separation atlas, χ -separation atlas, quantitative susceptibility mapping, iron imaging, myelin imaging

Acknowledgements

The ICBM-DTI-81 atlas was obtained as a courtesy of Dr. Mori (www.mristudio.org) in Johns Hopkins University. We thank for the kind permission to reproduce figures from other publications. The iron staining images in Fig. 4 were published in Naidich *et al.*, Imaging of the Brain, pp. 174-204, Copyright Elsevier (2013). The myelin staining images in Fig. 4 were published in Schaltenbrand & Wahren, Atlas for Stereotaxy of the Human Brain, Plates 51-55, Copyright Thieme (1977).

1. Introduction

In the human brain, iron and myelin are essential components for normal brain functions [1]. Alterations in iron deposition or demyelination are often observed in neurodegenerative diseases such as multiple sclerosis, Parkinson's disease, and Alzheimer's disease [1], making iron and myelin as potential biomarkers for these diseases. Therefore, *in-vivo* imaging techniques capable of mapping iron and myelin distributions may have significant clinical value.

Magnetic resonance imaging (MRI) has been shown to be a potential tool that reveals iron and myelin distributions *in vivo*. For example, iron has been imaged using techniques such as relaxometry (R_2 , [2]; R_2^* and R_2' [3]), susceptibility-weighted imaging (SWI) [4], and quantitative susceptibility map (QSM) [5]. Similarly, myelin has been visualized using magnetization transfer [6], R_1 maps [7], myelin water imaging (MWI) [8], and QSM. Among these techniques, QSM is shown to be sensitive to both iron and myelin and provides quantitative measurements [9-12].

Because QSM maps reflect the superposition of magnetic susceptibility, however, QSM encounters a limitation in distinguishing the contribution of iron and myelin. In particular, when iron and myelin are co-localized in a voxel, they result in the cancellation of paramagnetic iron and diamagnetic myelin contribution. To overcome this limitation, a susceptibility source separation method, which is referred to as χ -separation, was recently proposed [13]. This method jointly utilizes phase and R_2' (or R_2^*) to provide paramagnetic susceptibility (χ_{para}) and diamagnetic susceptibility (χ_{dia}) maps. Studies have demonstrated strong correlations between χ_{para} and iron, and between χ_{dia} and myelin, suggesting potential use as surrogate biomarkers for iron and myelin [14, 15]. Furthermore, this approach has been suggested to provide potentially meaningful information when evaluating neurological disorders such as multiple sclerosis and neuromyelitis optica spectrum disorder [13, 16-18]. In addition, alternative methodologies and technical developments have been proposed, potentially expanding future applications of the susceptibility source separation field [19-21].

In neuroimaging, a brain atlas serves as a common reference, facilitating comprehensive analysis of brain images acquired from diverse population and modalities, and has been widely utilized for investigating stereotactic anatomical features, conducting longitudinal studies, enabling automatic parcellation, and identifying neuropathological alterations [22]. With a novel MR image contrast, a corresponding atlas has been created to support and promote its utilization in research. Specifically, for iron and myelin imaging, QSM atlases [23-25], and MWI atlases [26, 27] have been developed and utilized in various applications [24, 27].

In this study, our objective is to establish a normative χ -separation atlas of the healthy human brain. The atlas may visualize detailed anatomical structures related to iron and myelin distributions, and provide normal values of paramagnetic and diamagnetic susceptibility in anatomical regions. It may be useful in clinical applications for deep brain stimulation (DBS) or high-intensity focused ultrasound (HIFU) by localizing subcortical nuclei. Additionally, the atlas may help us to identify susceptibility alterations associated with neurodegenerative diseases. The χ -separation atlas, along with regions of interest (ROI) labels, regional susceptibility values, and demographic data are made publicly available (<https://github.com/SNU-LIST/chi-separation-atlas>).

2. Methods

2.1. Subjects

A total of 116 healthy human volunteers (age range: 27 to 85 with mean of 62.1 ± 15.8 , 37 males and 79 females) were recruited from two centers (Yonsei Severance Hospital (YSSH) and Yongin Severance Hospital (YGSH)). The inclusion criteria are detailed in Supplementary Information. All subjects provided written informed consent. The study was reviewed and approved by the Institutional Review Board. After reviewing datasets, nine subjects were excluded due to severe calcification in globus pallidus, and one subject was excluded due to motion artifacts. Consequently, the study population was reduced to 106 volunteers (age range: 27 to 85 with mean 60.8 ± 15.8 years old, 34 males and 72 females).

2.2. MRI acquisition

The volunteers were scanned using one of two 3 T MRI scanners (Ingenia CX in YSSH or Ingenia Elition X in YGSH, Philips Healthcare) with a 32-channel receiver head coil. T_1 -weighted and multi-echo GRE images were acquired for atlas construction. For the T_1 -weighted images, a 3D magnetization-prepared rapid gradient echo (MPRAGE) sequence was utilized with acquisition parameters summarized in Supplementary Information. For the 3D multi-echo GRE, images were acquired using a monopolar gradient readout with the following scan parameters: TR = 33 ms, TE = 5.25, 11.08, 16.91, 22.74, and 28.57 ms, flip angle = 15°, resolution = $1 \times 1 \times 1 \text{ mm}^3$, and FOV = $256 \times 256 \times 144 \text{ mm}^3$. The imaging orientations of both sequences were aligned with the anterior commissure-posterior commissure line.

2.3. χ -separation atlas construction

The workflow for the χ -separation atlas is depicted in Fig. 1. First, the T_1 -weighted image underwent B_1 bias field correction using a nonparametric nonuniform normalization algorithm [28] (*N4BiasFieldCorrection*, ANTs, <https://github.com/ANTsX/ANTs>). Subsequently, a brain mask was obtained by applying a template-based brain extraction algorithm (*antsBrainExtraction.sh*, ANTs) to the bias field-corrected T_1 -weighted image.

The magnitude images of all echoes in the multi-echo GRE data were averaged and corrected for a B_1 bias field (*N4BiasFieldCorrection*), generating a combined GRE image. Then, the T_1 -weighted image was registered to this image using an affine transformation with six degrees of freedom (*antsRegistration*, ANTs). The brain mask from the T_1 -weighted image was also transformed to the multi-echo GRE space using the affine transformation.

To generate a χ -separation map, a processing pipeline established in the χ -separation toolbox (<https://github.com/SNU-LIST/chi-separation>) was employed. The χ -separation model and its implementation were reported previously [13, 29]. Briefly, it is based on a biophysical model that describes the contributions of paramagnetic susceptibility (χ_{para}) and diamagnetic susceptibility (χ_{dia}) to the magnetic field perturbation (Δf) and the reversible transverse relaxation rate ($R_2' = R_2^* - R_2$). The relationship can be expressed as follows [13]:

$$\Delta f = D_f * (\chi_{para} + \chi_{dia}) \quad (1)$$

$$R_2' = D_{r,para} |\chi_{para}| + D_{r,dia} |\chi_{dia}| \quad (2)$$

where D_f is the dipole kernel, and $D_{r,para}$ and $D_{r,dia}$ are the relaxometric constants relating R_2' to the paramagnetic and diamagnetic susceptibility, respectively. In our study, a neural network implementation of χ -separation which is called χ -sepnet- R_2^* was employed [29] (<https://github.com/SNU-LIST/chi-separation>). This neural network was trained using multi-head orientation data as labels to provide streaking artifact-free χ_{para} and χ_{dia} maps [30]. Additionally, the network was trained to use R_2^* instead of R_2' as the input data, allowing the creation of χ_{para} and χ_{dia} without R_2 at the cost of slight degradation in accuracy [29].

The inputs for χ -sepnet- R_2^* , which were a tissue field map (Δf) and an R_2^* map, were obtained from the multi-echo GRE data via the following steps. First, the phase maps from the multi-echo GRE data were unwrapped using the Laplacian-based unwrapping algorithm [31] (*MRPhaseUnwrap*, STI Suite, <https://people.eecs.berkeley.edu/~chunlei.liu/software.html>). The unwrapped phase maps were averaged using SNR-weighted mean [32] to produce a combined phase map. Then, the brain mask was applied. The result was processed to remove background field by applying V-SHARP [33] (STI Suite), generating a tissue field map (Δf). An R_2^* map was generated by fitting a mono-exponential decay function to the multi-echo magnitude signals using a nonlinear least square solver (*lsqnonlin*, MATLAB 2016b). Finally, Δf and R_2^* maps were applied to χ -sepnet- R_2^* [29] (*chi_sepnet_general*, *chi-separation* toolbox), creating χ_{para} and χ_{dia} maps. These two maps were summed to produce a QSM map.

This QSM map was linearly combined with the T_1 -weighted image, creating a hybrid image in order to achieve accurate registration of subcortical structures [24, 34, 35]. Before the combination, the histogram of a T_1 -weighted image was normalized by a piecewise linear transformation that maps the deciles of the image to the averaged deciles of all T_1 -weighted images [36]. The intensity-normalized T_1 -weighted image was scaled to the range of 0–255. Then the hybrid image was calculated as follows [35]:

$$[\text{Hybrid image}] = [\text{Corrected } T_1\text{-weighted image}] - 0.8 \text{ (ppb}^{-1}) \times [\text{QSM map (in ppb)}]. \quad (3)$$

This hybrid image was registered to the hybrid image atlas in the MNI space from MuSus-100 [35], using a symmetric diffeomorphic image normalization algorithm [37] (*antsRegistration*). Subsequently, the χ_{para} and χ_{dia} maps were transformed to the MNI space using the same deformation field. The χ_{para} and χ_{dia} maps in the MNI space from the 106 subjects were averaged, creating χ_{para} and χ_{dia} atlases. Similarly, QSM, hybrid, and T_1 -weighted image atlases were created by averaging these images in the MNI space. To evaluate the subject-dependent variability of the atlases, a voxel-wise relative standard deviation (rSD) was calculated, creating the rSD maps of χ_{para} and χ_{dia} .

$$[rSD \text{ of a voxel}] (\%) = [\text{Standard deviation of all subjects}] / |[\text{Mean of all subjects}]| \times 100. \quad (4)$$

2.4. Atlas analysis

To explore the characteristics of the χ -separation atlas, regions of interest (ROI) were selected in both subcortical nuclei, thalamic nuclei, and white matter fiber bundles. For the subcortical and thalamic nuclei, parcellation labels from MuSus-100 atlas were employed. Thalamic nuclei ROIs in MuSus-100 were manually refined and combined into three ROIs (medial thalamic nuclei, lateral thalamic nuclei, and pulvinar). For white matter, the T_1 -weighted image atlas with white matter labels from ICBM-DTI-81 [38] was registered to our T_1 -weighted image atlas. Superficial white matter ROIs were excluded due to their high individual structural variability [39]. Consequently, eight subcortical nuclei, three thalamic nuclei, and twenty-eight white matter ROIs were employed (Fig. S1). Additionally, a whole white matter ROI generated from the hybrid images via tissue segmentation [40] was included. Prior to the ROI analysis, the intersection of the subcortical nuclei, thalamic nuclei, and white matter ROIs was excluded to ensure that they were mutually exclusive. Then, median χ_{para} , χ_{dia} , and QSM values were extracted from the ROIs. Median was used instead of mean to enhance statistical robustness against outlier voxels such as vessels and calcification within the ROIs. The median values were averaged across subjects to report the population means and standard deviations.

The population-averaged χ_{para} values in the five subcortical nucleus ROIs were linearly regressed with respect to the non-heme iron content from literature [41] to demonstrate the well-known linear relationship [9, 42]. The R^2 value, regression line and its 95% confidence interval were calculated and the significance of the regression coefficients was assessed using t -tests.

To examine the relationship of χ_{dia} and myelin content, a myelin water fraction (MWF) atlas [26] was employed as a surrogate marker for myelin content. Before the analysis, the T_1 -weighted image atlas (ICBM-152) accompanied with the MWF atlas were registered to our T_1 -weighted image atlas, and then the MWF atlas was transformed using the same deformation field. The χ_{dia} values in the white matter ROIs were linearly regressed with respect to the MWF values in the same ROIs. Due to the limited coverage of MWF atlas, ROIs in cerebellum (cerebellar peduncle and pontine crossing tract) and brainstem (corticospinal tract, medial lemniscus, and cerebral peduncle), and three ROIs in the inferior parts of cerebrum (uncinate fasciculus, inferior fronto-occipital fasciculus, and fornix/stria terminalis) were excluded. Finally, R^2 value, regression line, and its 95% confidence interval were calculated and the significance of the regression coefficients was assessed. To account for the errors in both χ_{dia} and MWF values, Deming regression was performed to fit the observations to a regression line. For the χ_{para} values, iron content was set as the independent variable, and a simple linear regression was performed.

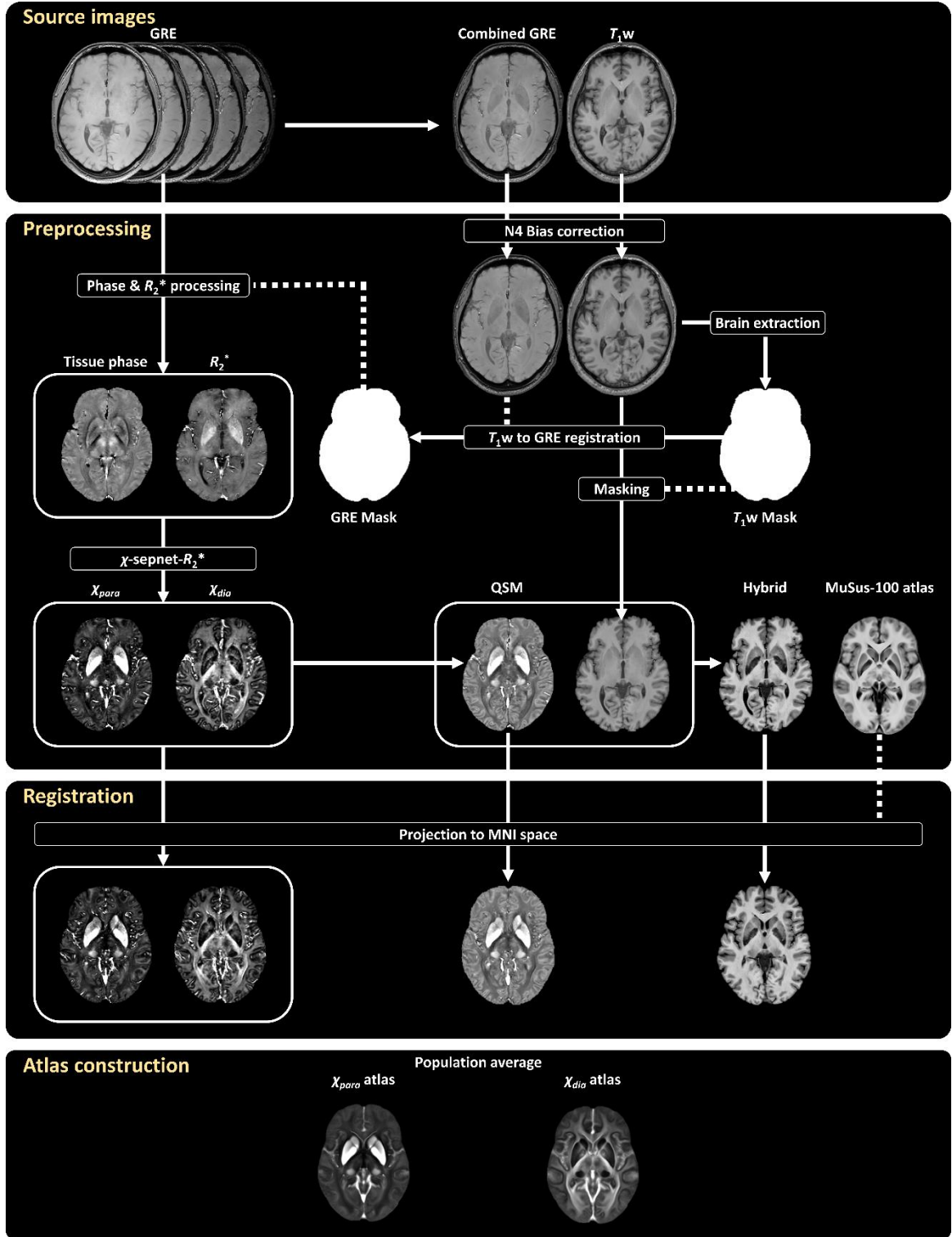

Fig. 1. Schematic flowchart illustrating the processing pipeline for generating the χ_{para} and χ_{dia} atlases. The hybrid images were created by a linear combination of the QSM and T_1 -weighted images.

3. Results

3.1. χ_{para} and χ_{dia} atlases

Fig. 2 shows representative slices in the axial, coronal and sagittal planes of the population-averaged χ_{para} and χ_{dia} atlases and corresponding rSD maps. The χ_{para} atlas highlights regions rich in iron, such as caudate

nucleus, putamen, globus pallidus, pulvinar, subthalamic nucleus, red nucleus, substantia nigra, and ventral pallidum, which exhibit high χ_{para} values. On the other hands, white matter structures reveal high $|\chi_{dia}|$ values in corpus callosum, external capsule, internal capsule, optic radiation, optic tract, cingulum, fornix, and cerebellar peduncle. It should be noted that artifacts, mostly from large vessels, exist in both atlases (see Discussion and Fig. S2). The rSD maps have high values in regions with low susceptibility and/or regions close to large vessels and ventricles.

In Fig. 3, ten axial slices of the χ_{para} and χ_{dia} atlases that contain distinctive susceptibility distributions are displayed. Regions not covered in Fig. 2, such as the dentate nucleus (DN, $z = -38$ mm), corticospinal tract (CST, $z = -30$ mm), pontine crossing tract (PCT, $z = -30$ mm), and hand knob of primary motor cortex (M1, $z = +55$ mm), are visible in the axial slices. Overall, the χ_{para} and χ_{dia} atlases provide detailed anatomical information that reflects well-known distributions of iron and myelin in the brain.

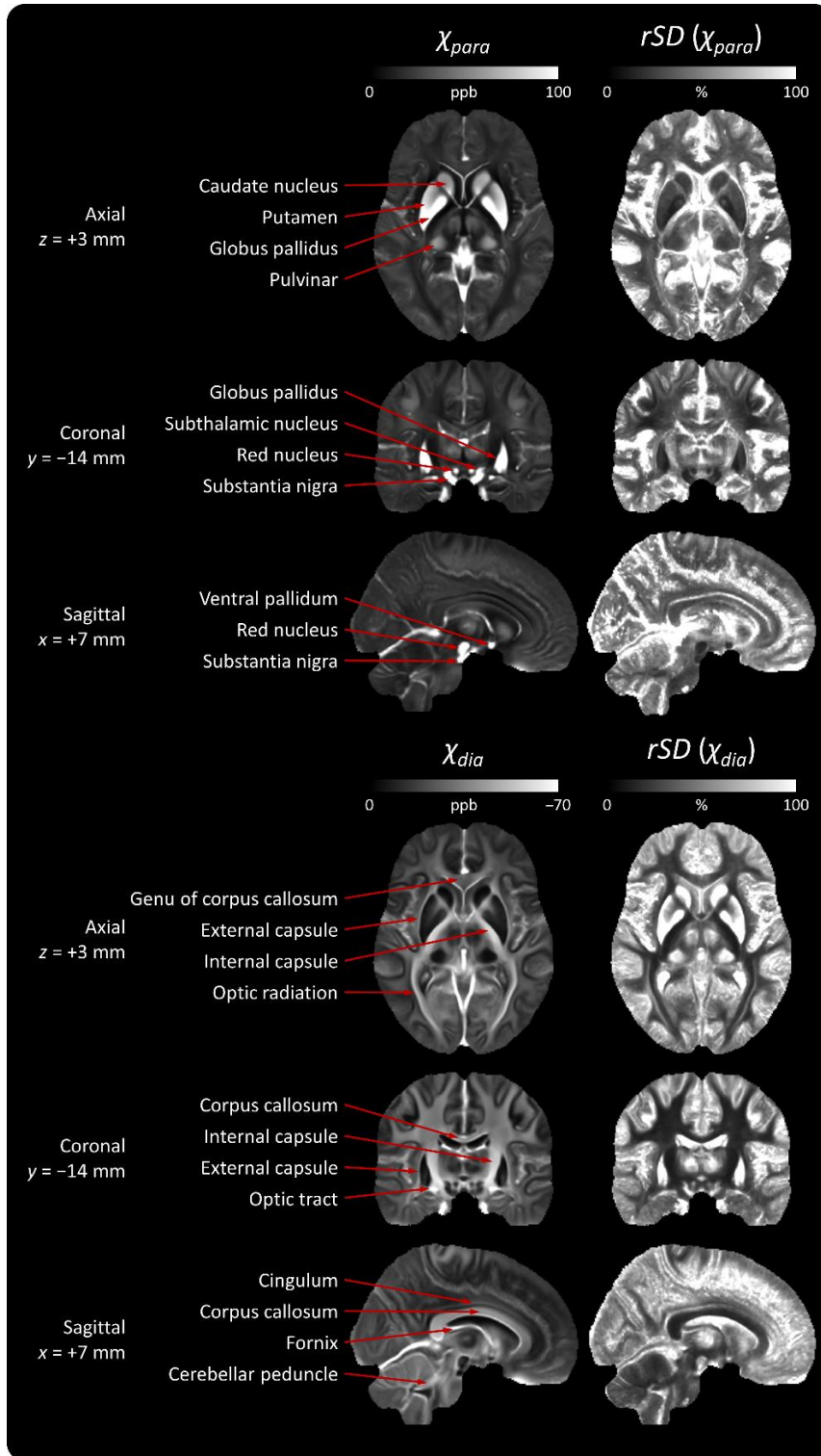

Fig. 2. Representative axial, coronal, and sagittal slices of the χ_{para} and χ_{dia} atlases and rSD maps.

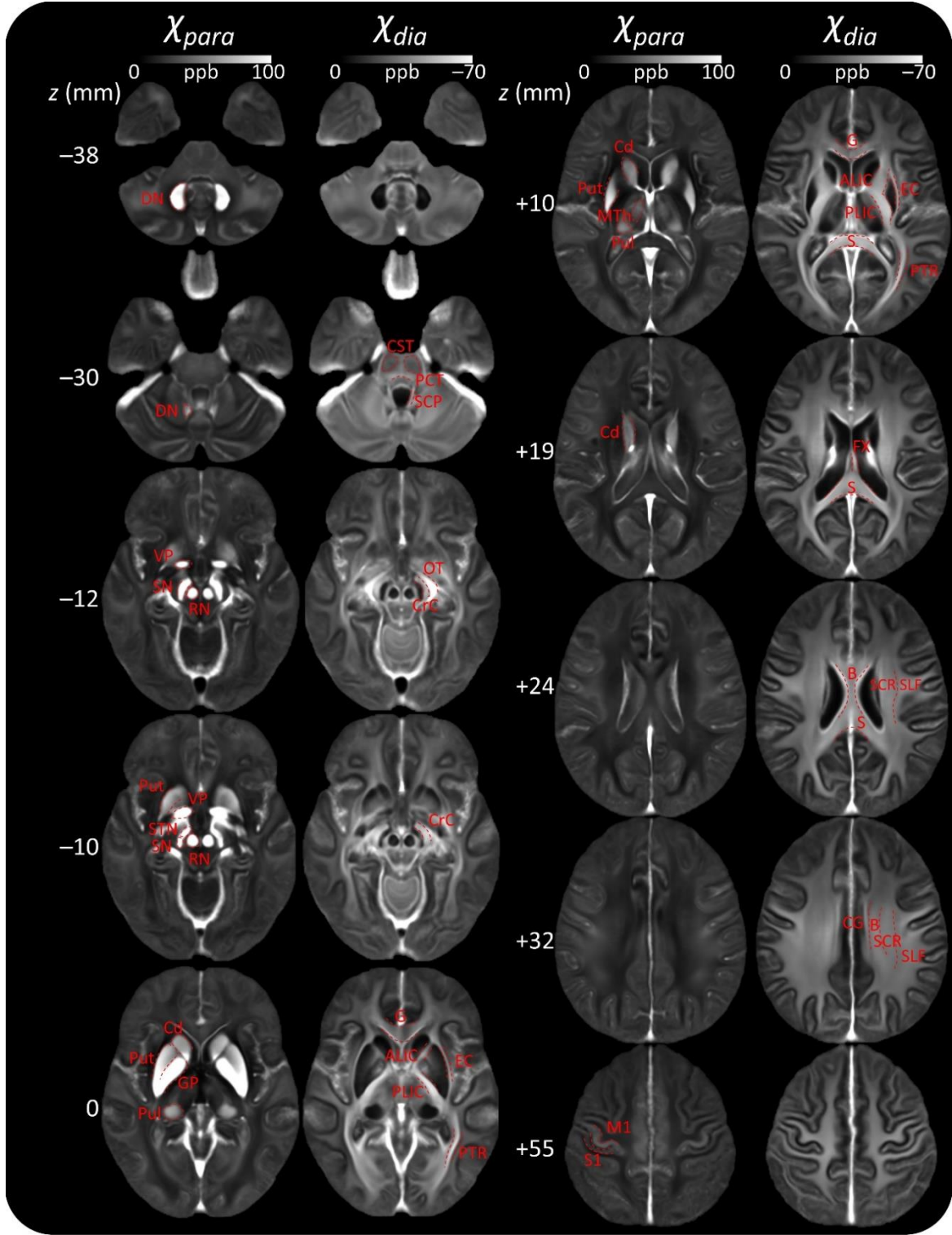

Fig. 3. Ten axial slices of the χ_{para} and χ_{dia} atlases. Anatomical structures are marked with red dotted lines. [DN: dentate nucleus, SN: substantia nucleus, VP: ventral pallidum, RN: red nucleus, Put: Putamen, STN: subthalamic nucleus, Cd: caudate nucleus; GP: globus pallidus, Pul: pulvinar, MTh: medial thalamic nuclei group, PCT: pontine crossing tract, CST: corticospinal tract, SCP: superior cerebellar peduncle, OT: optic tract, CrC: crus cerebri, ALIC: anterior limb of internal capsule, PLIC: posterior limb of internal capsule, EC: external capsule, PTR: posterior thalamic radiation, G: genu of corpus callosum, B: body of corpus callosum, S: splenium of corpus callosum, FX: fornix, CG: cingulum, SCR: superior corona radiata, SLF: superior longitudinal fasciculus, M1: primary motor cortex, S1: primary somatosensory cortex]

3.2. Details of anatomical structures

When basal ganglia and midbrain areas are meticulously examined, they reveal exquisite details of anatomy (Fig. 4). The zoomed-in images of the yellow rectangles are presented next to histology images from the literatures (Perls' stain images from [43]; Heidenhain-Woelcke's stain images from [44]). The iron distribution in the stained images, which are stained in cyan (darker color means more iron), is qualitatively well-delineated in the χ_{para} maps, revealing fine structures like claustrum (Cl, upper row), anterior (A)/medial (M)/lateral (L) thalamic nuclei groups (middle row), and external (GPe) and internal (GPi) globus pallidus (bottom row). Some of these structures may not be easily identified in other MRI images. The χ_{dia} maps reflect myelin distribution in the myelin stained images (darker color means more myelin). For example, external capsule (EC, upper row), posterior limb of internal capsule (PLIC, middle row) and anterior limb of internal capsule (ALIC, lower row) demonstrate high concentrations of myelin while Cl, Put (all rows) and Cd (bottom row) are lacking myelin. In particular, lateral thalamic nucleus (L) possesses moderate concentrations of iron and myelin, which are correctly-depicted in the χ -separation maps, supporting successful separation of the para- and diamagnetic susceptibility sources (middle row). In contrast, the other thalamic nuclei (A, M, and Pul) show high concentrations of iron with no or little sign of myelin while PLIC suggests the opposite characteristics. All of these observations are well-matched to the χ -separation results (middle row). Furthermore, lateral medullary laminae (LML), which separates the putamen (Put) and external globus pallidus, and medial medullary laminae (MML), which separates the external and internal globus pallidus, are also observed (bottom row).

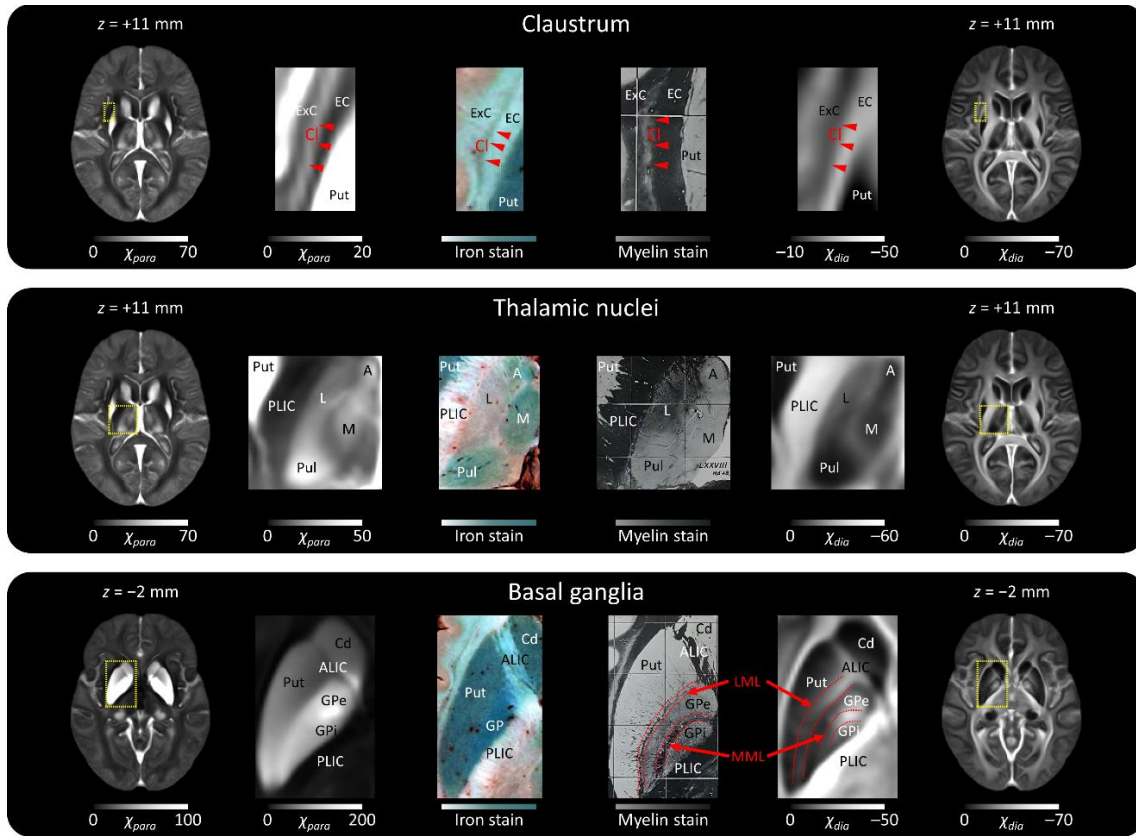

Fig. 4. Structures in the χ_{para} and χ_{dia} atlases presented along with the corresponding iron and myelin staining images. The zoomed-in images correspond to the regions indicated with yellow rectangles in the axial slices. The iron staining images are adapted and resized from [43]. The myelin staining images are adapted and resized from [44]. The claustrum (Cl), lateral (LML) and medial (MML) medullary lamina are marked with red arrows. [ExC: extreme capsule, EC: external capsule, Cl: claustrum, Put: Putamen, A: anterior thalamic nuclei group, M: medial thalamic nuclei group, L: lateral thalamic nuclei group, Pul: pulvinar, ALIC: anterior limb of internal capsule, PLIC: posterior limb of internal capsule, LML: lateral medullary lamina, MML: medial medullary lamina, Cd: caudate nucleus, GP: globus pallidus, GPe: external globus pallidus, GPi: internal globus pallidus]

3.3. ROI analysis

The means and standard deviations of χ_{para} , χ_{dia} , and QSM in the ROIs are plotted in Fig. 5. The ventral pallidum ROI exhibits the highest χ_{para} value of 144.3 ± 27.0 ppb, followed by globus pallidus (131.9 ± 10.4 ppb), substantia nigra (115.7 ± 14.4 ppb), subthalamic nucleus (112.1 ± 12.1 ppb), red nucleus (112.0 ± 14.8 ppb), putamen (77.1 ± 20.6 ppb), and pulvinar (52.1 ± 11.6 ppb). In contrast, the posterior limb of internal capsule has the lowest χ_{dia} value of -50.0 ± 2.9 ppb (or the highest negative susceptibility). The second lowest χ_{dia} value is observed in the cerebral peduncle (-41.1 ± 3.5 ppb) followed by splenium of corpus callosum (-40.8 ± 2.9 ppb), anterior limb of internal capsule (-39.7 ± 3.5 ppb), superior fronto-occipital fasciculus (-39.5 ± 4.7 ppb), and posterior thalamic radiation (-38.3 ± 3.6 ppb). The χ_{para} , χ_{dia} , and QSM values of all ROIs are summarized in Table S1.

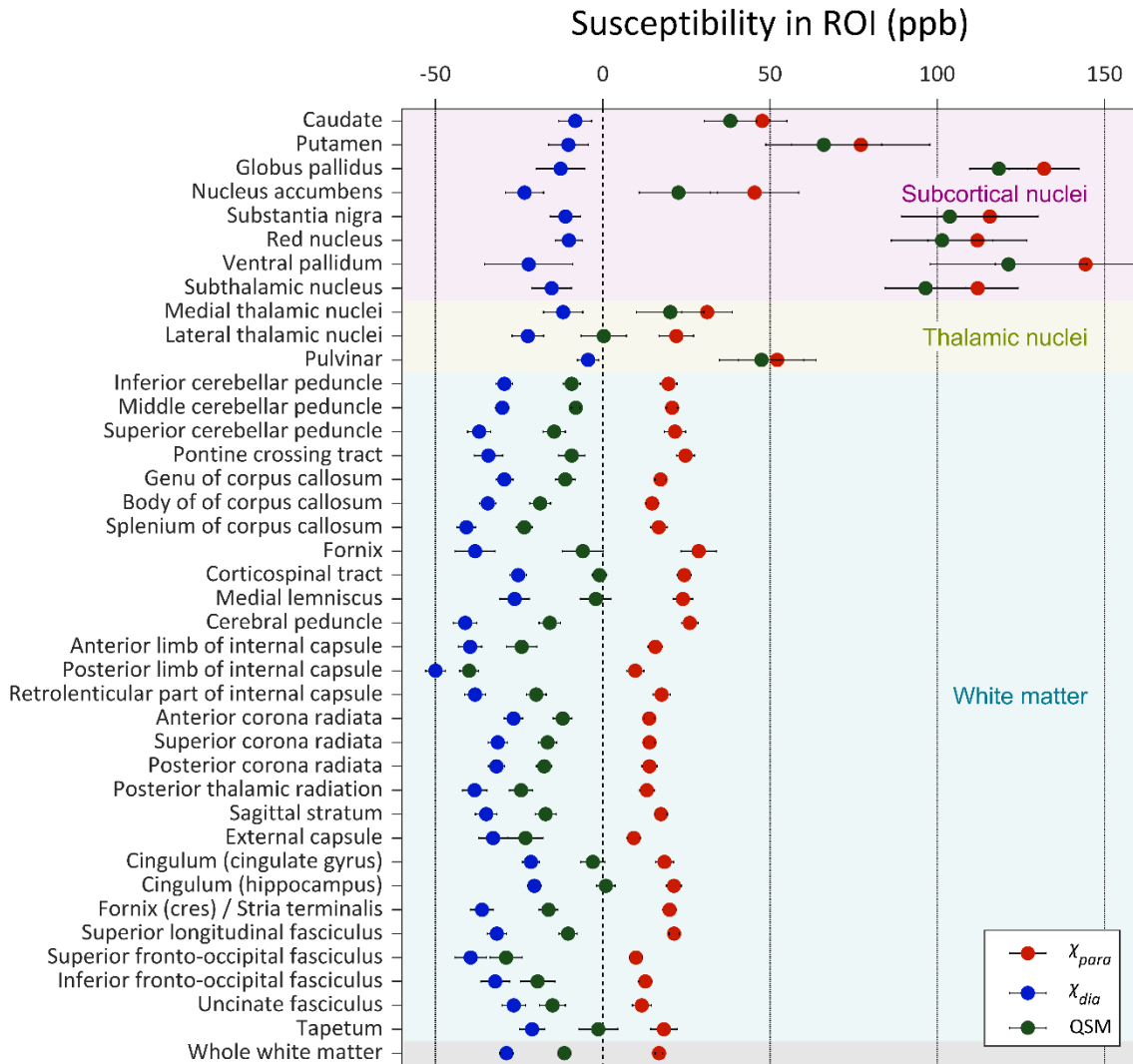

Fig. 5. The population averages of χ_{para} , χ_{dia} , and QSM medians extracted from 40 ROIs (number of subjects = 106). Red, blue, and green circles represent the χ_{para} , χ_{dia} , and QSM averages, respectively. The black line attached to the triangle indicates the standard deviation value of each ROI.

When the χ_{para} ROI values are further inspected by plotting them against the postmortem iron content measurements [41], they report a clear linear trend ($R^2 = 0.99$, Fig. 6). The linear regression line is:

$$\chi_{para} \text{ (ppb)} = 6.8 \times \text{iron content (mg/100 g)} - 15. \quad (5)$$

While the linear coefficient is statistically significant ($p < 0.001$), the intercept is not ($p = 0.15$).

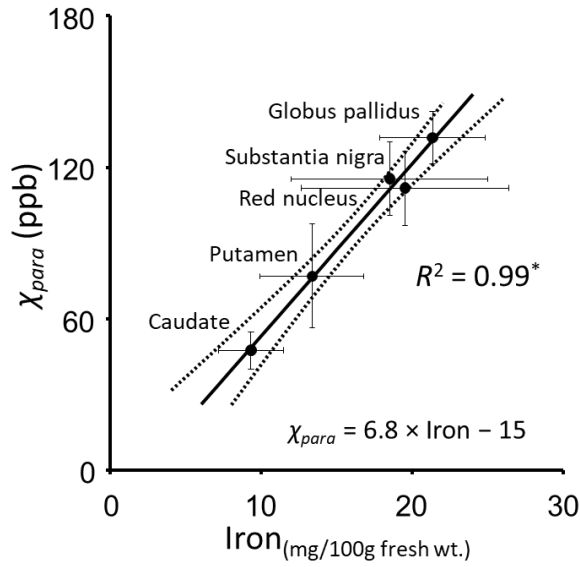

Fig. 6. Linear regression analysis between χ_{para} and iron content from the literature [41]. The regression line is drawn with a solid line along with dotted lines representing 95% confidence intervals. The significance of the linear coefficient is marked with an asterisk (*, $p < 0.001$).

The χ_{dia} atlas and MWF atlas are visually compared in Fig 7A. Overall, the χ_{dia} and MWF atlases show high values in myelin-rich structures such as posterior limb of internal capsule, posterior thalamic radiation, and splenium of corpus callosum, demonstrating a notable correspondence between the two atlases. Some areas (e.g. corona radiata), however, reveal differences potentially due to biases of the methods (e.g. fiber orientation effects). Fig. 7B shows the results of linear regression analysis between the white matter ROI values of our χ_{dia} atlas and MWF atlas. The analysis shows a significant positive correlation ($R^2 = 0.63$). The linear regression line is:

$$|\chi_{dia}| \text{ (ppb)} = 3.2 \times \text{MWF (\%)} + 4.0. \quad (6)$$

The linear coefficient is statistically significant ($p < 0.005$), but the intercept is not ($p = 0.35$).

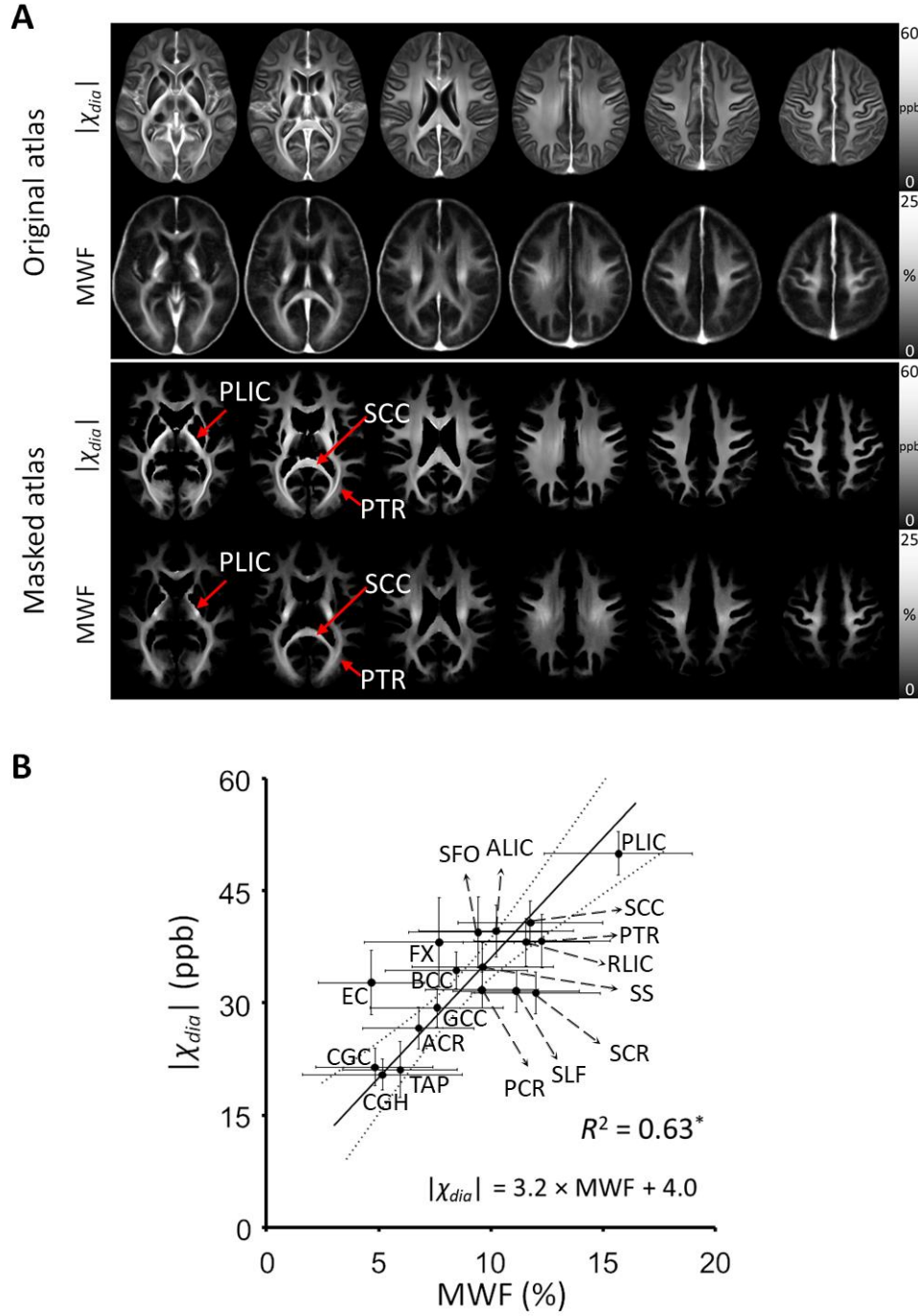

Fig. 7. The comparison between our χ_{dia} atlas and a MWF atlas from the literature [26]. **(A)** A visual comparison of a few representative slices of the χ_{dia} atlas and MWF atlas. The atlases are masked with the whole white matter ROI in the lower rows. Posterior limb of internal capsule (PLIC), posterior thalamic radiation (PTR), and splenium of corpus callosum (S) are marked with red arrows. **(B)** Linear regression analysis of the white matter ROIs values. The regression line is drawn with a solid line along with dotted lines representing 95% confidence intervals. The significance of the linear coefficient is marked with an asterisk (*, $p < 0.005$). [GCC: genu of corpus callosum, BCC: body of corpus callosum, SCC: splenium of corpus callosum, FX: fornix, ALIC: anterior limb of internal capsule, PLIC: posterior limb of internal capsule, RLIC: retrolenticular part of internal capsule, ACR: anterior corona radiata, SCR: superior corona radiata, PCR: posterior corona radiata, PTR: posterior thalamic radiation, SS: sagittal striatum, EC: external capsule, CGC: cingulum cingulate gyrus, CGH: cingulum hippocampus, SLF: superior longitudinal fasciculus, SFO: superior fronto-occipital fasciculus, TAP: tapetum]

4. Discussion

In this study, we developed a χ -separation atlas for healthy population. Our atlas provides distributions of χ_{para} and χ_{dia} in the brain, successfully revealing details of subcortical nuclei (e.g., caudate, putamen, globus pallidus, substantia nigra, red nucleus, ventral pallidum, and subthalamic nucleus), thalamic nuclei (e.g. medial, lateral thalamic nuclei, and pulvinar), and white matter fiber bundles (e.g., corticospinal tract, corpus callosum, internal capsule, corona radiata, and superior longitudinal fasciculus).

The atlas may contain errors that have been identified in the previous χ -separation studies [13, 21]. The most notable source of errors is vessels in the brain (Fig. S2). Flow artifacts can hinder the accurate evaluation of tissue phase and R_2^* maps, leading to erroneous χ_{para} and χ_{dia} values. Additionally, vessels show large variability among subjects, creating unreliable regions with high rSD . Another source of errors is anisotropy in the microstructure and susceptibility of myelin that may introduce fiber-orientation dependent variations in χ [45, 46] and R_2^* [47, 48]. This may introduce potentially higher $|\chi_{dia}|$ in perpendicular fibers than those in parallel fibers. The assumption of a constant D_r ($D_{r,para}$ and $D_{r,dia}$) across brain regions and among subjects may also introduce errors in the estimated susceptibility results, which will be a topic of continuing research [21, 49].

In a few subjects, large calcification was observed particularly in globus pallidus, reporting high $|\chi_{dia}|$ and χ_{para} potentially due to mineral deposition of diamagnetic calcium and paramagnetic iron [50]. To avoid complications in the atlas, we excluded nine subjects with large calcification. Nevertheless, there were more subjects with small calcification that were not excluded, potentially introducing bias into the atlas. To mitigate this effect in the analysis, the median value was utilized in the ROI analysis.

The age distribution of our study spread over the range of 27–85 but the mean age of the population was 60.8 ± 15.8 years because the atlas is targeted toward population of neurodegenerative diseases. Therefore, caution should be exercised when applying our atlas to a young population (e.g., 20–30 years old). Considering the age-dependence nature of iron accumulation [41] and myelination [51], another atlas is expected for the range of 0–30 years old that covers different characteristics of iron and myelin changes.

For the white matter ROIs, we utilized ICBM-DTI-81 atlas [38], which is based on diffusion tensor imaging (DTI). However, we noticed that the χ_{dia} values exhibited pronounced heterogeneity within ROIs, suggesting that new ROIs need to be defined through the incorporation of DTI and myelin contents.

Beyond its application in research, our atlas may be utilized in intervention treatments, specifically in DBS and HIFU. Our atlas helps accurate localization of commonly stimulated targets in DBS, such as the internal globus pallidus and subthalamic nucleus [52]. Similarly, for HIFU application, our atlas could facilitate the precise targeting of deep brain structures in the thalamus and basal ganglia [53], potentially improving the outcome of ablation.

5. Conclusion

In conclusion, our study successfully created a χ -separation atlas for healthy population, providing normative distributions of χ_{para} and χ_{dia} in the brain. The atlas offers insights into the spatial distributions of iron and myelin and allows us to delineate fine structures relevant to the susceptibility distributions. We expect that future research built upon our atlas will help to understand the spatial distributions of iron and myelin in the healthy human brain and their alterations in neurological disorders.

Data availability

The data and materials that support the findings and the conclusion of this study are made publicly available (<https://github.com/SNU-LIST/chi-separation-atlas>).

References

1. Möller, H.E., et al., *Iron, myelin, and the brain: Neuroimaging meets neurobiology*. Trends in Neurosciences, 2019. **42**: p. 384-401.
2. Drayer, B., et al., *Magnetic resonance imaging of brain iron*. American Journal of Neuroradiology, 1986. **7**: p. 373-380.
3. Ordidge, R.J., et al., *Assessment of relative brain iron concentrations using T_2 -weighted and T_2^* -weighted MRI at 3 tesla*. Magnetic Resonance in Medicine, 1994. **32**: p. 335-341.
4. Reichenbach, J.R., et al., *Small vessels in the human brain: MR venography with deoxyhemoglobin as an intrinsic contrast agent*. Radiology, 1997. **204**: p. 272-277.
5. de Rochefort, L., et al., *Quantitative MR susceptibility mapping using piece-wise constant regularized inversion of the magnetic field*. Magnetic Resonance in Medicine, 2008. **60**: p. 1003-1009.
6. Wolff, S.D. and R.S. Balaban, *Magnetization transfer contrast (MTC) and tissue water proton relaxation in vivo*. Magnetic Resonance in Medicine, 1989. **10**: p. 135-144.
7. Koenig, S.H., et al., *Relaxometry of brain: Why white matter appears bright in MRI*. Magnetic Resonance in Medicine, 1990. **14**: p. 482-495.
8. Mackay, A., et al., *In vivo visualization of myelin water in brain by magnetic resonance*. Magnetic Resonance in Medicine, 1994. **31**: p. 673-677.
9. Schweser, F., et al., *Quantitative imaging of intrinsic magnetic tissue properties using MRI signal phase: An approach to in vivo brain iron metabolism?* NeuroImage, 2011. **54**: p. 2789-2807.
10. Fukunaga, M., et al., *Layer-specific variation of iron content in cerebral cortex as a source of MRI contrast*. Proceedings of the National Academy of Sciences of the United States of America, 2010. **107**: p. 3834-3839.
11. Liu, C., et al., *High-field (9.4 T) MRI of brain dysmyelination by quantitative mapping of magnetic susceptibility*. NeuroImage, 2011. **56**: p. 930-938.
12. Lee, J., et al., *The contribution of myelin to magnetic susceptibility-weighted contrasts in high-field MRI of the brain*. NeuroImage, 2012. **59**: p. 3967-3975.
13. Shin, H.-G., et al., *χ -separation: Magnetic susceptibility source separation toward iron and myelin mapping in the brain*. NeuroImage, 2021. **240**: p. 118371.
14. Zhang, Z., et al., *Blip up-down acquisition for spin- and gradient-echo imaging (BUDA-SAGE) with self-supervised denoising enables efficient T_2 , T_2^* , para- and dia-magnetic susceptibility mapping*. Magnetic Resonance in Medicine, 2022. **88**: p. 633-650.
15. Lee, S., et al., *Depth-wise profiles of iron and myelin in the cortex and white matter using χ -separation: A preliminary study*. NeuroImage, 2023. **273**: p. 120058.
16. Emmerich, J., et al., *On the separation of susceptibility sources in quantitative susceptibility mapping: Theory and phantom validation with an in vivo application to multiple sclerosis lesions of different age*. Journal of Magnetic Resonance, 2021. **330**: p. 107033.
17. Kim, W., et al., *χ -separation imaging for diagnosis of multiple sclerosis versus neuromyelitis optica spectrum disorder*. Radiology, 2023. **307**: p. e220941.
18. Straub, S., et al., *Quantitative magnetic resonance imaging biomarkers for cortical pathology in multiple sclerosis at 7 T*. NMR in Biomedicine, 2023. **36**(3): p. e4847.
19. Chen, J., et al., *Decompose quantitative susceptibility mapping (QSM) to sub-voxel diamagnetic and paramagnetic components based on gradient-echo MRI data*. NeuroImage, 2021. **242**: p. 118477.
20. Dimov, A.V., et al., *Susceptibility source separation from gradient echo data using magnitude decay modeling*. Journal of Neuroimaging, 2022. **32**: p. 852-859.
21. Li, Z., et al., *APART-QSM: An improved sub-voxel quantitative susceptibility mapping for susceptibility source separation using an iterative data fitting method*. NeuroImage, 2023. **274**: p. 120148.
22. Evans, A.C., et al., *Brain templates and atlases*. NeuroImage, 2012. **62**: p. 911-922.
23. Lim, I.A.L., et al., *Human brain atlas for automated region of interest selection in quantitative susceptibility mapping: Application to determine iron content in deep gray matter structures*. NeuroImage, 2013. **82**: p. 449-469.
24. Zhang, Y., et al., *Longitudinal atlas for normative human brain development and aging over the lifespan using quantitative susceptibility mapping*. NeuroImage, 2018. **171**: p. 176-189.
25. Li, X., et al., *Multi-atlas tool for automated segmentation of brain gray matter nuclei and quantification of their magnetic susceptibility*. NeuroImage, 2019. **191**: p. 337-349.
26. Liu, H., et al., *Myelin water atlas: A template for myelin distribution in the brain*. Journal of Neuroimaging, 2019. **29**(6): p. 699-706.
27. Dvorak, A.V., et al., *An atlas for human brain myelin content throughout the adult life span*. Scientific Reports, 2021. **11**: p. 269.

28. Tustison, N.J., et al., *N4ITK: Improved N3 bias correction*. IEEE Transactions on Medical Imaging, 2010. **29**(6): p. 1310-1320.
29. Kim, M., et al., *Chi-sepnet: Susceptibility source separation using deep neural network*. Proceedings of International Society of Magnetic Resonance in Medicine, 2022. **30**: p. 2464.
30. Shin, H.-G., et al., *Chi-separation using multi-orientation data in invivo and exvivo brains: Visualization of histology up to the resolution of 350 μ m*. Proceedings of International Society of Magnetic Resonance in Medicine, 2022. **30**: p. 0771.
31. Schofield, M.A. and Y. Zhu, *Fast phase unwrapping algorithm for interferometric applications*. Optics Letters, 2003. **28**(14): p. 1194-1196.
32. Wu, B., et al., *Fast and tissue-optimized mapping of magnetic susceptibility and T2* with multi-echo and multi-shot spirals*. NeuroImage, 2012. **59**: p. 297-305.
33. Wu, B., et al., *Whole brain susceptibility mapping using compressed sensing*. Magnetic Resonance in Medicine, 2012. **67**: p. 137-147.
34. Hanspach, J., et al., *Methods for the computation of templates from quantitative magnetic susceptibility maps (QSM): Toward improved atlas- and voxel-based analyses (VBA)*. Journal of Magnetic Resonance Imaging, 2017. **46**: p. 1474-1484.
35. He, C., et al., *Quantitative susceptibility atlas construction in Montreal Neurological Institute space: Towards histological-consistent iron-rich deep brain nucleus subregion identification*. Brain Structure and Function, 2023. **228**: p. 1045-1067.
36. Nyúl, L.G., J.K. Udupa, and X. Zhang, *New variants of a method of MRI scale standardization*. IEEE Transactions on Medical Imaging, 2000. **19**(2): p. 143-150.
37. Avants, B.B., et al., *Symmetric diffeomorphic image registration with cross-correlation: Evaluating automated labeling of elderly and neurodegenerative brain*. Medical Image Analysis, 2008. **12**: p. 26-41.
38. Oishi, K., et al., *Human brain white matter atlas: Identification and assignment of common anatomical structures in superficial white matter*. NeuroImage, 2008. **43**: p. 447-457.
39. Oishi, K., et al., *Atlas-based whole brain white matter analysis using large deformation diffeomorphic metric mapping: Application to normal elderly and Alzheimer's disease participants*. NeuroImage, 2009. **46**: p. 486-499.
40. Avants, B.B., et al., *An open source multivariate framework for n-tissue segmentation with evaluation on public data*. Neuroinformatics, 2011. **9**: p. 381-400.
41. Hallgren, B. and P. Sourander, *The effect of age on the non-haemin iron in the human brain*. Journal of Neurochemistry, 1958. **3**: p. 41-51.
42. Langkammer, C., et al., *Quantitative susceptibility mapping (QSM) as a means to measure brain iron? A post mortem validation study*. NeuroImage, 2012. **62**: p. 1593-1599.
43. Naidich, T.P., et al., *Imaging of the Brain*. 1st ed. 2013: Saunders.
44. Schaltenbrand, G. and W. Wahren, *Atlas for Stereotaxy of the Human Brain*. 2nd ed. 1977: Thieme.
45. Lee, J., et al., *Sensitivity of MRI resonance frequency to the orientation of brain tissue microstructure*. Proceedings of the National Academy of Sciences of the United States of America, 2010. **107**: p. 5130-5135.
46. Wharton, S. and R. Bowtell, *Effects of white matter microstructure on phase and susceptibility maps*. Magnetic Resonance in Medicine, 2015. **73**: p. 1258-1269.
47. Lee, J., et al., *T₂*-based fiber orientation mapping*. NeuroImage, 2011. **57**: p. 225-234.
48. Lee, J., et al., *An R₂* model of white matter for fiber orientation and myelin concentration*. NeuroImage, 2017. **162**: p. 269-275.
49. Grosso, E., et al., *Subject-specific χ -separation method: The effect of introducing a personalised relaxometric constant D_r*. Proceedings of International Society of Magnetic Resonance in Medicine, 2022. **30**: p. 4172.
50. Jang, J., et al., *Paradoxical paramagnetic calcifications in the globus pallidus: An ex vivo MR investigation and histological validation study*. NMR in Biomedicine, 2021. **34**: p. e4571.
51. Lebel, C. and C. Beaulieu, *Longitudinal development of human brain wiring continues from childhood into adulthood*. Journal of Neuroscience, 2011. **31**(30): p. 10937-10947.
52. Lozano, A.M., et al., *Deep brain stimulation: Current challenges and future directions*. Nature Reviews Neurology, 2019. **15**: p. 146-160.
53. Chang, K.W., H.H. Jung, and J.W. Chang, *Magnetic resonance-guided focused ultrasound surgery for obsessive-compulsive disorders: Potential for use as a novel ablative surgical technique*. Frontiers in Psychiatry, 2021. **12**: p. 640832.

Statements and Declarations

Funding

This research was supported by the National Research Foundation of Korea (2021R1A2B5B03002783, 2021M3E5D2A01024795, 2021R1I1A1A01040374, and 2019M3C7A1031994), INMC and IOER at Seoul National University and Heuron Co., Ltd.

Competing Interests

The authors have no relevant financial or non-financial interests to disclose.

Author Contributions

K.M. and J.L. conceived and designed the study. B.S., W.J.K., C.J.P., S.S., D.H.S., K.W.C., N.-Y.S., P.H.L. and J.L. collected and managed the research data. K.M., M.K., and H.-G.S. developed the methodology. K.M. and J.L. performed the analysis and interpretation of data. J.L. supervised the research. K.M. and J.L. prepared the initial draft. All authors reviewed the manuscript.

Ethics approval

The study was reviewed and approved by the Institutional Review Board.

Consent to participate

Informed consent was obtained from all individual participants included in the study.

Supplementary information for

A human brain atlas of χ -separation for normative iron and myelin distributions

Kyeongseon Min, Beomseok Sohn, Woo Jung Kim, Chae Jung Park, Soohwa Song, Dong Hoon Shin, Kyung Won Chang, Na-Young Shin, Minjun Kim, Hyeong-Geol Shin, Phil Hyu Lee, Jongho Lee*

Table of contents

Supplementary methods

- Recruitment criteria for healthy volunteers
- Magnetization-prepared rapid gradient echo (MPRAGE) scan parameters

Supplementary figures

- Figures S1–S2

Supplementary table

- Table S1

Supplementary methods

Recruitment criteria for healthy volunteers

80 healthy volunteers from Yonsei Severance Hospital (YSSH) and 12 from Yongin Severance Hospital (YGSH) were recruited based on the following criteria: individuals with no history of major neurological disorders or mental disorders, no family history of movement disorders, a cross-cultural smell identification test score of 8 or higher, and a mini-mental state examination score of 27 or higher. Additionally, 24 healthy volunteers were recruited from YGSH with the following criteria: individuals with no history of major neurological disorders or mental disorders, no evidence of severe or unstable physical conditions, no history of substance use disorders within the last 3 years, individuals determined to be normal in an activities of daily living evaluation, individuals determined to be normal in a subjective cognitive decline survey, and individuals who showed normal performance in all cognitive areas in a neuropsychological test.

Magnetization-prepared rapid gradient echo (MPRAGE) scan parameters

T_1 -weighted images were acquired from 116 subjects using 3D MPRAGE sequences. Scan parameters varied as follows: TR = 9.8 ms, TE = 4.6 ms, flip angle = 8° for 80 subjects from YSSH; TR = 7.2 ms, TE = 3.3 ms, flip angle = 9° for 12 subjects from YGSH; and TR = 4.6 ms, TE = 2.0 ms, flip angle = 8° for 24 subjects from YGSH. All had a resolution of $1 \times 1 \times 1 \text{ mm}^3$ and an FOV of $240 \times 190 \times 240 \text{ mm}^3$. The FOV was adjusted to reduce scan time.

Supplementary figures

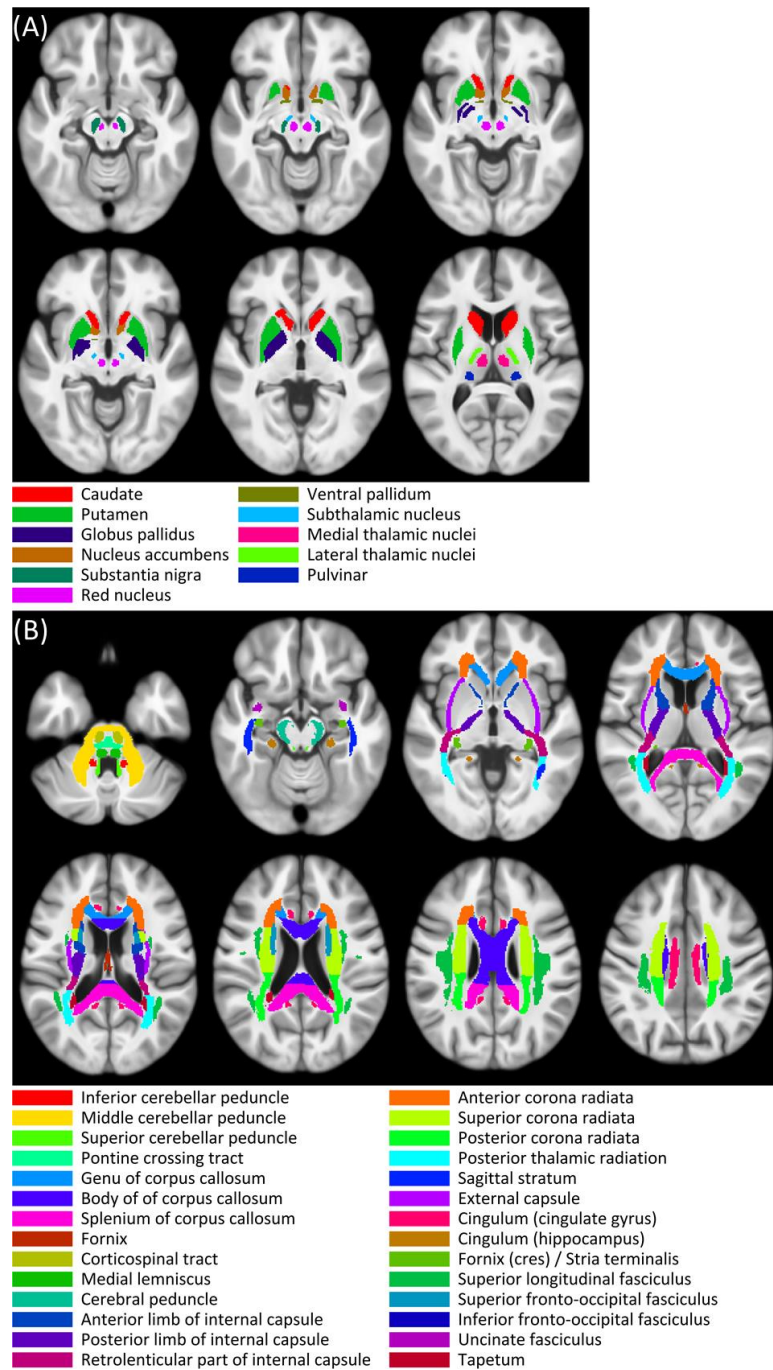

Fig. S1. The regions of interests (ROI) used for the analysis are overlaid on T_1 -weighted axial slices. (A) Subcortical nuclei and thalamic nuclei ROIs, (B) White matter ROIs. The corresponding color codes are presented below. The ROI labels are publicly available (<https://github.com/SNU-LIST/chi-separation-atlas>).

Artifacts in χ -separation atlas

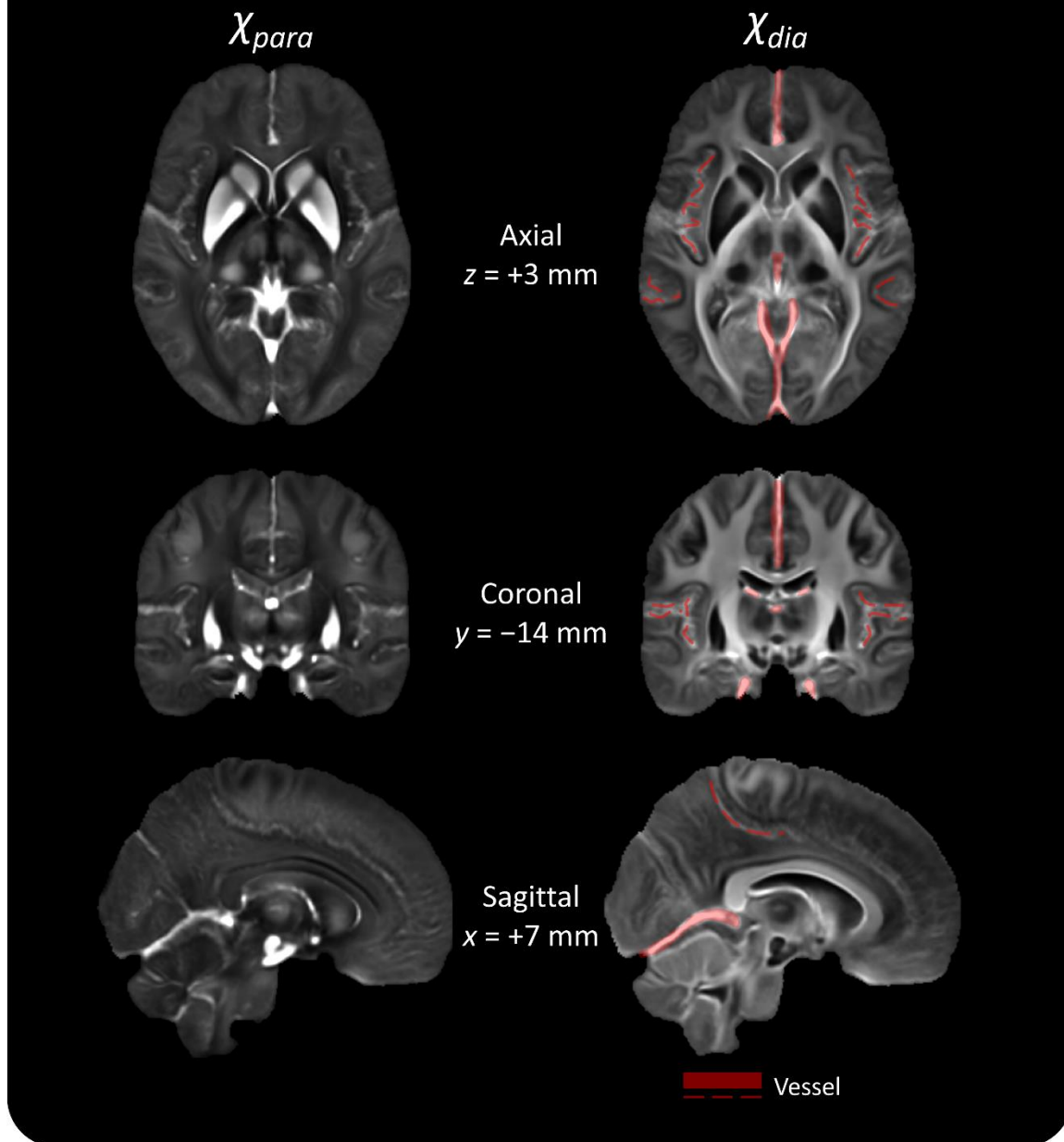

Fig. S2. Artifacts in χ -separation atlas. Vessel artifacts in the χ_{dia} atlas are marked with red overlay.

Supplementary tables

Table S1. Population means and standard deviations of χ_{para} and χ_{dia} values in subcortical nuclei, thalamic nuclei, and white matter ROIs.

	ROI name	χ_{para} (ppb)	χ_{dia} (ppb)
Subcortical nuclei	Caudate	47.7 ± 7.4	-8.2 ± 4.9
	Putamen	77.1 ± 20.6	-10.3 ± 5.9
	Globus pallidus	131.9 ± 10.4	-12.6 ± 7.3
	Nucleus accumbens	45.4 ± 13.2	-23.4 ± 5.6
	Substantia nigra	115.7 ± 14.4	-11.1 ± 4.5
	Red nucleus	112.0 ± 14.8	-10.1 ± 4.1
	Ventral pallidum	144.3 ± 27.0	-22.1 ± 13.1
	Subthalamic nucleus	112.1 ± 12.1	-15.3 ± 5.9
Thalamus	Medial thalamic nuclei	31.2 ± 7.6	-11.8 ± 5.9
	Lateral thalamic nuclei	22.0 ± 5.2	-22.4 ± 4.7
	Pulvinar	52.1 ± 11.6	-4.4 ± 3.2
White matter	Inferior cerebellar peduncle	19.6 ± 2.5	-29.4 ± 2.5
	Middle cerebellar peduncle	20.7 ± 1.7	-30.0 ± 2.0
	Superior cerebellar peduncle	21.6 ± 3.2	-36.9 ± 3.4
	Pontine crossing tract	24.7 ± 2.7	-34.2 ± 4.3
	Genu of corpus callosum	17.3 ± 1.6	-29.4 ± 2.6
	Body of corpus callosum	14.7 ± 1.8	-34.4 ± 2.5
	Splenium of corpus callosum	16.7 ± 2.5	-40.8 ± 2.9
	Fornix	28.7 ± 5.3	-38.1 ± 6.0
	Corticospinal tract	24.4 ± 2.1	-25.3 ± 2.5
	Medial lemniscus	23.9 ± 2.9	-26.4 ± 4.4
	Cerebral peduncle	26.0 ± 2.5	-41.1 ± 3.5
	Anterior limb of internal capsule	15.7 ± 2.1	-39.7 ± 3.5
	Posterior limb of internal capsule	9.7 ± 2.5	-50.0 ± 2.9
	Retrolenticular part of internal capsule	17.6 ± 2.6	-38.2 ± 3.2
	Anterior corona radiata	13.9 ± 1.6	-26.7 ± 2.8
	Superior corona radiata	14.0 ± 1.6	-31.4 ± 2.8
	Posterior corona radiata	13.9 ± 2.2	-31.8 ± 2.4
	Posterior thalamic radiation	13.2 ± 2.2	-38.3 ± 3.6
	Sagittal stratum	17.4 ± 1.9	-34.9 ± 3.2
	External capsule	9.3 ± 2.0	-32.8 ± 4.3
	Cingulum (cingulate gyrus)	18.4 ± 2.7	-21.5 ± 2.5
	Cingulum (hippocampus)	21.3 ± 2.2	-20.5 ± 2.1
	Fornix (cres) / Stria terminalis	20.0 ± 2.0	-36.1 ± 3.5
	Superior longitudinal fasciculus	21.3 ± 1.5	-31.7 ± 2.8

Superior fronto-occipital fasciculus	9.9 ± 2.0	-39.5 ± 4.7
Inferior fronto-occipital fasciculus	12.7 ± 2.0	-32.2 ± 4.3
Uncinate fasciculus	11.7 ± 2.8	-26.6 ± 3.5
Tapetum	18.3 ± 3.9	-21.1 ± 3.8
Whole white matter	16.8 ± 1.1	-28.8 ± 1.9

