

Augmenting Chest X-ray Datasets with Non-Expert Annotations

Cathrine Damgaard*, Trine Naja Eriksen*, Dovile Juodelyte, Veronika Cheplygina, Amelia Jiménez-Sánchez
IT University of Copenhagen

{doju, vech, amji}@itu.dk

Abstract

The advancement of machine learning algorithms in medical image analysis requires the expansion of training datasets. A popular and cost-effective approach is automated annotation extraction from free-text medical reports, primarily due to the high costs associated with expert clinicians annotating chest X-ray images. However, it has been shown that the resulting datasets are susceptible to biases and shortcuts. Another strategy to increase the size of a dataset is crowdsourcing, a widely adopted practice in general computer vision with some success in medical image analysis. In a similar vein to crowdsourcing, we enhance two publicly available chest X-ray datasets by incorporating non-expert annotations. However, instead of using diagnostic labels, we annotate shortcuts in the form of tubes. We collect 3.5k chest drain annotations for NIH-CXR14, and 1k annotations for 4 different tube types in PadChest. We train a chest drain detector with the non-expert annotations that generalizes well to expert labels. Moreover, we compare our annotations to those provided by experts and show “moderate” to “almost perfect” agreement. Finally, we present a pathology agreement study to raise awareness about ground truth annotations.

1. Introduction

The use of machine learning (ML) algorithms is nowadays standard for medical image analysis, yet there are still issues with the size and representativeness of the datasets used to train the algorithms. While it is clear that we need large and high-quality datasets for the *validation* of the algorithms, there have been various efforts to reduce the number of expert labels needed during *training*. These efforts include methods development (*e.g.* semi-supervised [4] or active learning [2]) or alternative labeling strategies, such as label extraction via natural language processing or crowdsourcing, which we focus on in this paper.

One popular strategy consists of creating larger datasets

based on the automatic extraction of labels. For example, CheXpert [11] and NIH-CXR14 [29] extracted pathology labels from the free text clinical reports, and PadChest [3] combined expert diagnostic labels with ML-extracted annotations. However, CheXpert and NIH-CXR14 datasets have been shown to suffer from bias [8, 15, 26] or shortcuts [13, 21].

In general computer vision tasks, crowdsourcing of non-expert labels has been a popular solution [14], with some successes reported in medical imaging as well [24]. For chest X-ray, Filice *et al.* [7] collected crowdsourced annotations from six board-certified radiologists for the “pneumothorax” class in NIH-CXR14. In chest CT scans, non-experts have assessed the similarity of lung tissue [23], and also annotated pathological patterns, [22], nodules [1] and airways [5].

While the previous work on chest X-rays focused on re-labeling pathologies, we extend annotation types by labeling “shortcuts” in two datasets. We refer to shortcuts as spurious correlations between artifacts in images and diagnostic labels. Our method is close in spirit to crowdsourcing, but rather than extending the dataset size in terms of diagnostic labels, we annotate possible shortcuts, increasing the richness of label information. Our contributions are:

- We enrich 2 publicly available chest X-ray datasets providing non-expert alternative annotations. We collect 3.5k drain annotations for NIH-CXR14, and 1k annotations for four different tube types in PadChest.
- We present a pathology agreement study for NIH-CXR14 to raise awareness about potential limitations of the available ground truth annotations.
- We train a chest drain detector with our non-expert annotations and validate the performance showing that it generalizes well to expert annotations for NIH-CXR14.
- We train a tube classifier on PadChest and show that the non-expert annotations achieve similar, or better, performance than the extracted by ML.
- We make available our annotations and code for the experiments in this paper ¹.

*Equal contribution.

¹<https://anonymous.4open.science/r/>

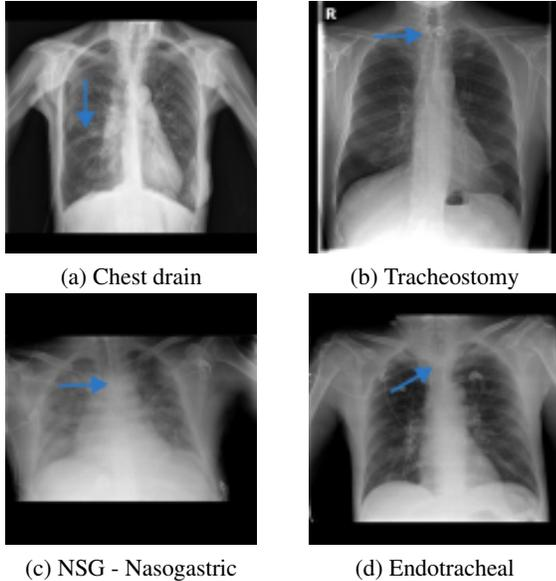

Figure 1: Tube examples in PadChest dataset.

2. Methods

2.1. Datasets

We enrich the annotations in two publicly available chest X-ray datasets: NIH-CXR14 [29] and PadChest [3].

NIH-CXR14 originally has 112,120 images from 30,805 patients associated with 14 classes corresponding to different pathologies. We extracted 5,302 images labeled as pneumothorax cases. The annotations provided were text-mined from reports and may not always reflect the visual contents of the images [20].

For NIH-CXR14 multiple additional label sets exist, we investigate the following four sets: BBox dataset [29] released alongside NIH-CXR14; two GCS datasets [19, 18] collected as part of two independent studies; and the RSNA set [27] released to explore performance on pneumonia.

In addition, we received annotations about the presence/absence of chest drains in 1,592 images, created by a board-certified radiologist [21]. We filter the pneumothorax subset by excluding these expert-annotated images, as well as any images of the same patients, leaving a subset of 3,709 chest X-ray images.

PadChest dataset consists of 160,868 chest X-ray images from 67,000 patients, labeled with pathologies but also other findings such as tubes, based on reports associated with the images. Of these reports, 27% were manually annotated by physicians, and the remaining set was labeled using a supervised Recurrent Neural Network (RNN). We extract a subset of 1,011 images labeled with one of the four

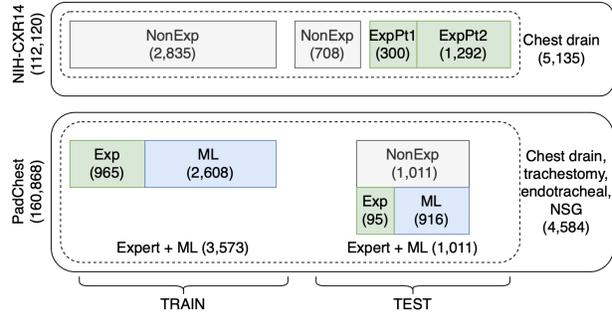

Figure 2: Train and test subsets for NIH-CXR14 (top) and PadChest (bottom). $ExpPt1$, $ExpPt2$ refer to the annotations provided by an external expert at the beginning and end of our study, respectively. Exp are the original PadChest labels from clinicians looking at the reports.

tubes shown in Fig. 1: (a) chest drain, (b) tracheostomy, (c) nasogastric (NSG) and (d) endotracheal tubes.

2.2. Annotation

Two authors of this paper (CD and TNE) without a medical background provided annotations for 3,709 images from NIH-CXR14 and 1,011 images from PadChest, after studying annotator guidelines [12, 17, 16].

Each annotator first independently labeled the presence or absence of a tube (chest drain for NIH-CXR14, four types of tubes for PadChest). We used the following labels: $\{0, 0.25, 0.5, 0.75, 1, INVALID\}$, with 0 and 1 indicating absolute certainty about the absence (0) or presence (1). We also include the label ‘INVALID’ due to, for instance, the image not being a frontal chest X-ray. We then combined the raw annotations where both annotators were certain, which was the most prevalent case. We annotate 3,543 images for NIH-CXR14 and 1,011 images for PadChest (see Fig. 2).

2.3. Experimental setup

We investigate the added value of additional label sets in two main ways. Firstly, we use Cohen’s kappa to evaluate the agreement between different annotators. Secondly, we train and evaluate ML models for tube classification tasks using different subsets. We then evaluate the Area Under the Receiver Operating Characteristic Curve (AUC). We always use disjoint subsets for training and evaluation of the models.

For the models, we used four different architectures, all with pretrained ImageNet weights: ResNet50 [9], InceptionV3 [28], DenseNet121 [10], and ours, which is a modified DenseNet121 with an additional pooling, a dense and a dropout layer between the backbone architecture and the flatten layer.

We performed a grid search to find the best hyperparameters for each setup. For the chest drain classification task

	CXR-BBox (880)	CXR-GCS16L (810)	BBox-GCS16L (97)	
Effusion	0.55	0.34	0.32	
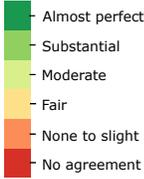

Mass	0.73	0.36	0.26	
Pneumonia	0.95	0.00	0.00	
Atelectasis	0.66	0.18	0.22	
Nodule or mass	0.73	0.41	0.53	
Cardiomegaly	0.86	0.34	0.84	
Pneumothorax	0.71	0.54	0.75	
Infiltration	0.46	0.07	-0.10	
Nodule	0.61	0.30	0.51	

Figure 3: Cohen’s Kappa scores of labels from different datasets, all on NIH-CXR14 images. Labels from NIH-CXR14 (‘CXR’) are from report parsing, the other label sets are from expert image reviews. We include the number of shared images in the parenthesis below the dataset names.

with NIH-CXR14, we use a batch size of 32, a learning rate of 0.0001, and 200 epochs. For the tube classification with PadChest, we use a batch size of 32, a learning rate of 0.00001 fine-tuned for 250 epochs. All models use Adam as optimizer and binary cross-entropy as the loss function. Our implementations are based on the Keras library [6].

3. Results

3.1. Low to moderate agreement on pathology in NIH-CXR14

We compare different label sets for pathologies available for NIH-CXR14 using the Cohen’s Kappa scores in Fig. 3. Note, that not all combinations of label sets are shown since some did share a few categories and others did not share any images.

Overall, we observe almost perfect or substantial agreement for NIH-CXR14 and BBox set, which were released together. Agreements between NIH-CXR14 and three other pathology label sets are at best moderate. Agreement between the other sets varies across pathologies, however, the sample sizes are lower in these cases. The pneumonia class has none to slight agreement, which could be due to the fact that it is a differential diagnosis and requires clinical information beyond X-ray images [3]. We also find none to slight agreement for emphysema, edema, pleural thickening, consolidation, and fibrosis categories.

3.2. Detector trained with non-expert chest drain annotations generalizes well to expert labels

We train models for the chest drain detection task on NonExpert labels, and evaluate on three scenarios:

- **NonExp**: test set of images annotated by two authors of this paper (CD and TNE).

Model	NonExp	ExpPt1	ExpPt2
ResNet	59.7 ± 11.8	62.4 ± 11.5	62.2 ± 14.1
Inception	86.1 ± 0.3	85.2 ± 0.4	86.2 ± 0.1
DenseNet	90.9 ± 0.3	90.8 ± 0.1	89.3 ± 0.1
Ours	92.1 ± 1.3	92.6 ± 0.2	89.6 ± 0.6

Table 1: Chest drain detection (AUC average ± standard deviation). All models are fine-tuned on NIH-CXR14 training data, and evaluated on disjoint NIH-CXR14 test subsets: our annotations (NonExp), expert annotations part 1 (ExpPt1) and part 2 (ExpPt2). Bold = highest average AUC per column.

- **ExpPt1** (part 1): 20% of the expert annotations, provided at the beginning of this study.
- **ExpPt2** (part 2): hold-out test set of the expert annotations, provided towards the end of this study.

Table 1 shows the mean AUC and standard deviation over three model runs for the backbone models and our proposed detection model (Ours). We observe very similar results across the evaluation scenarios for all the models when considering each model’s performance individually. The general good performance on ExpPt2 scenario indicates that the models generalize well overall to the hold-out test set with expert annotations.

3.3. Higher agreement and good generalization with tube annotations in PadChest

We consider the annotations of four tube types in this dataset: chest drain, tracheostomy, NSG, and endotracheal tube. Figure 4 shows that our annotations compared to PadChest present almost perfect agreement ($\kappa = 0.91$) on the tracheostomy tube annotations and substantial agreement ($\kappa = 0.72$) on the chest drains, and moderate agreement on the remaining two tube types.

We now use our modified DenseNet121 architecture for the tube classification task. We train the model on PadChest dataset and evaluate on four different sets of annotations:

- **NonExp**: test set annotated by two authors of this paper (CD and TNE).
- **Exp+ML**: test set in PadChest with a tube label.
- **ML**: test subset of images automatically extracted with a RNN (90.4% of the annotated tube set).
- **Exp**: test subset of images where physicians annotated from the reports (9.6% of the annotated tube set).

Table 2 shows the average AUC and standard deviation over three model runs for the tube classification task in PadChest dataset. Our model evaluated on the NonExpert set



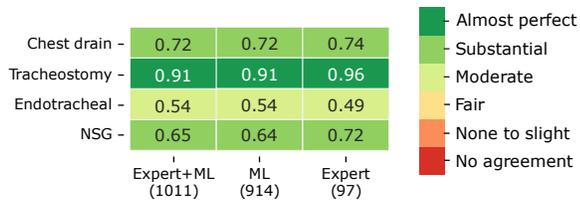

Figure 4: Cohen’s Kappa scores between the NonExpert and PadChest annotations (Expert+ML, ML, Expert). We include the number of shared images in the parenthesis below.

shows higher AUC for chest drain and tracheostomy tube. These two tubes showed a Cohen’s kappa that corresponded with almost perfect agreement with PadChest original annotations. Moreover, our results suggest that a small number of expert annotations could be better than mixing with automatically extracted annotations.

4. Discussion and Conclusions

It is worth considering the potential issues with any available annotations for a specific dataset. Even for ground truth annotations, the agreement scores for pathologies might be lower than one would expect, for instance, because the labels are automatically extracted from reports, and/or because some diseases require differential diagnosis. Our agreement scores for the tube annotations are higher, which suggests it might be an easier task, but could still have additional value.

We believe our alternative annotations could be valuable for training pathology detection models. One possibility is to use the annotations in a multi-task learning setup, as the additional information about the tubes could act as a regularizer for learning better pathology representations. Another option is to avoid shortcut learning in an adversarial [30] setup, where the model optimizes the learning towards features that are discriminative for the pathology while minimizing the effect of the shortcut. Another formulation is based on contrastive learning [25], where positive and negative samples guide the model toward capturing the discriminative predictive features.

A limitation of our study is that the authors who labeled the images spent considerable effort in understanding the annotation task given their lack of prior medical knowledge. Our results might not generalize to other non-expert annotators such as on crowdsourcing platforms, where annotators might be involved in a variety of annotation tasks, but spend less time on each specific task.

We want to emphasize that such alternative annotations could be useful in the *training* stage, but that there are no shortcuts for *validation*. For realistic validation scenarios and reliable ground truth, we would always need larger

Tube	NonExp	Exp+ML	ML	Exp
Drain	83.7 ± 4.5	77.8 ± 3.5	77.9 ± 3.5	79.0 ± 4.5
Trach	87.6 ± 2.0	86.4 ± 2.5	83.3 ± 3.3	86.6 ± 2.5
Endo.	74.9 ± 0.4	75.7 ± 0.1	75.7 ± 0.1	77.1 ± 2.2
NSG	68.4 ± 1.1	74.8 ± 1.3	73.5 ± 1.7	81.1 ± 1.8

Table 2: Tube classification AUC ± standard deviation). We fine-tune on PadChest training data and evaluate on PadChest test set with our annotations (NonExp), PadChest original annotations (Exp+ML) and the two subsets thereof (Exp and ML). Bold = highest average AUC per tube.

datasets created with expert involvement.

References

- [1] Saeed Boorboor, Saad Nadeem, Ji Hwan Park, Kevin Baker, and Arie Kaufman. Crowdsourcing lung nodules detection and annotation. In *Medical Imaging 2018: Imaging Informatics for Healthcare, Research, and Applications*, volume 10579, page 105791D. International Society for Optics and Photonics, 2018.
- [2] Samuel Budd, Emma C. Robinson, and Bernhard Kainz. A survey on active learning and human-in-the-loop deep learning for medical image analysis. *Medical Image Analysis*, 71:102062, 2021.
- [3] Aurelia Bustos, Antonio Pertusa, Jose-Maria Salinas, and Maria de la Iglesia-Vaya. Padchest: A large chest x-ray image dataset with multi-label annotated reports. *Medical Image Analysis*, 66:101797, 2020.
- [4] Veronika Cheplygina, Marleen de Bruijne, and Josien PW Pluim. Not-so-supervised: a survey of semi-supervised, multi-instance, and transfer learning in medical image analysis. *Medical image analysis*, 54:280–296, 2019.
- [5] Veronika Cheplygina, Adria Perez-Rovira, Wiewing Kuo, Harm AWM Tiddens, and Marleen de Bruijne. Crowdsourcing airway annotations in chest computed tomography images. *Plos one*, 16(4):e0249580, 2021.
- [6] Francois Chollet et al. Keras: Deep Learning for humans, 2015.
- [7] Ross W Filice, Anouk Stein, Carol C Wu, Veronica A Arteaga, Stephen Borstelmann, Ramya Gaddikeri, Maya Galperin-Aizenberg, Ritu R Gill, Myrna C Godoy, Stephen B Hobbs, et al. Crowdsourcing pneumothorax annotations using machine learning annotations on the nih chest x-ray dataset. *Journal of digital imaging*, 33:490–496, 2020.
- [8] Judy Wawira Gichoya, Imon Banerjee, Ananth Reddy Bhimireddy, John L Burns, Leo Anthony Celi, Li-Ching Chen, Ramon Correa, Natalie Dullerud, Marzyeh Ghassemi, Shih-Cheng Huang, et al. Ai recognition of patient race in medical imaging: a modelling study. *The Lancet Digital Health*, 4(6):e406–e414, 2022.
- [9] Kaiming He, Xiangyu Zhang, Shaoqing Ren, and Jian Sun. Deep residual learning for image recognition. In *Proceedings of the IEEE Conference on Computer Vision and Pattern Recognition*, pages 770–778, 2016.

- [10] Gao Huang, Zhuang Liu, Laurens Van Der Maaten, and Kilian Q Weinberger. Densely connected convolutional networks. In *Proceedings of the IEEE Conference on Computer Vision and Pattern Recognition*, pages 4700–4708, 2017.
- [11] Jeremy Irvin, Pranav Rajpurkar, Michael Ko, Yifan Yu, Silvana Ciurea-Ilcus, Chris Chute, Henrik Marklund, Behzad Haghighi, Robyn Ball, Katie Shpanskaya, et al. Chexpert: A large chest radiograph dataset with uncertainty labels and expert comparison. In *Proceedings of the AAAI Conference on Artificial Intelligence*, volume 33, pages 590–597, 2019.
- [12] Sanjay Jain. A pictorial essay: Radiology of lines and tubes in the intensive care unit. *The Indian journal of radiology & imaging*, 21:182–90, 07 2011.
- [13] Amelia Jiménez-Sánchez, Dovile Juodelyte, Bethany Chamberlain, and Veronika Cheplygina. Detecting shortcuts in medical images - a case study in chest X-rays. In *2023 IEEE 20th International Symposium on Biomedical Imaging (ISBI)*, pages 1–5, 2023.
- [14] Adriana Kovashka, Olga Russakovsky, Li Fei-Fei, and Kristen Grauman. Crowdsourcing in computer vision. *Foundations and Trends in Computer Graphics and Vision*, 10(3):177–243, 2016.
- [15] Agostina J Larrazabal, Nicolás Nieto, Victoria Peterson, Diego H Milone, and Enzo Ferrante. Gender imbalance in medical imaging datasets produces biased classifiers for computer-aided diagnosis. *Proceedings of the National Academy of Sciences*, 117(23):12592–12594, 2020.
- [16] Dr Graham Lloyd-Jones. Chest X-ray - tubes. https://www.radiologymasterclass.co.uk/tutorials/chest/chest_tubes/chest_xray_tubes_start, 2019. Accessed: 2023-03-03.
- [17] Andrew MacDuff, Anthony Arnold, and John Harvey. Management of spontaneous pneumothorax: British Thoracic Society pleural disease guideline 2010. *Thorax*, 65(Suppl 2):ii18–ii31, 2010.
- [18] Anna Majkowska, Sid Mittal, David F. Steiner, Joshua J. Reicher, Scott Mayer McKinney, Gavin E. Duggan, Krish Eswaran, Po-Hsuan Cameron Chen, Yun Liu, Sreenivasa Raju Kalidindi, Alexander Ding, Greg S. Corrado, Daniel Tse, and Shravya Shetty. Chest radiograph interpretation with deep learning models: Assessment with radiologist-adjudicated reference standards and population-adjusted evaluation. *Radiology*, 294(2):421–431, 2020. PMID: 31793848.
- [19] Zaid Nabulsi, Andrew Sellergren, Shahar Jamshy, Charles Lau, Edward Santos, Atilla P. Kiraly, Wenxing Ye, Jie Yang, Rory Pilgrim, Sahar Kazemzadeh, Jin Yu, Sreenivasa Raju Kalidindi, Mozziyar Etemadi, Florencia Garcia-Vicente, David Melnick, Greg S. Corrado, Lily Peng, Krish Eswaran, Daniel Tse, Neeral Beladia, Yun Liu, Po-Hsuan Cameron Chen, and Shravya Shetty. Deep learning for distinguishing normal versus abnormal chest radiographs and generalization to two unseen diseases tuberculosis and COVID-19. *Scientific Reports*, 11(1), sep 2021.
- [20] Lauren Oakden-Rayner. Exploring large-scale public medical image datasets. *Academic Radiology*, 27(1):106–112, 2020.
- [21] Lauren Oakden-Rayner, Jared Dunnmon, Gustavo Carneiro, and Christopher Ré. Hidden stratification causes clinically meaningful failures in machine learning for medical imaging. In *ACM Conference on Health, Inference, and Learning*, pages 151–159, 2020.
- [22] Alison Q O’Neil, John T Murchison, Edwin JR van Beek, and Keith A Goatman. Crowdsourcing labels for pathological patterns in ct lung scans: Can non-experts contribute expert-quality ground truth? In *Intravascular Imaging and Computer Assisted Stenting, and Large-Scale Annotation of Biomedical Data and Expert Label Synthesis (MICCAI LABELS)*, pages 96–105. Springer, 2017.
- [23] Silas Nyboe Ørting, Veronika Cheplygina, Jens Petersen, Laura H Thomsen, Mathilde M W Wille, and Marleen de Bruijne. Crowdsourced emphysema assessment. In *Intravascular Imaging and Computer Assisted Stenting, and Large-Scale Annotation of Biomedical Data and Expert Label Synthesis (MICCAI LABELS)*, pages 126–135. Springer, 2017.
- [24] Silas Nyboe Ørting, Andrew Doyle, Arno van Hilten, Matthias Hirth, Oana Inel, Christopher R Madan, Panagiotis Mavridis, Helen Spiers, and Veronika Cheplygina. A survey of crowdsourcing in medical image analysis. *Human Computation*, 7:1–26, 2020.
- [25] Joshua Robinson, Li Sun, Ke Yu, Kayhan Batmanghelich, Stefanie Jegelka, and Suvrit Sra. Can contrastive learning avoid shortcut solutions? *Advances in Neural Information Processing Systems*, 34:4974–4986, 2021.
- [26] Laleh Seyyed-Kalantari, Guanxiong Liu, Matthew McDermott, Irene Y Chen, and Marzyeh Ghassemi. Chexclusion: Fairness gaps in deep chest x-ray classifiers. In *Pacific Symposium on Biocomputing*, pages 232–243. World Scientific, 2020.
- [27] George Shih, Carol wu, Safwan Halabi, Marc Kohli, Luciano Prevedello, Tessa Cook, Arjun Sharma, Judith Amorosa, Veronica Arteaga, Maya Galperin-Aizenberg, Ritu Gill, Myrna Godoy, Stephen Hobbs, Jean Jeudy, Archana Laroia, Palmi Shah, Dharshan Vummidi, Kavitha Yaddanapudi, and Anouk Stein. Augmenting the national institutes of health chest radiograph dataset with expert annotations of possible pneumonia. *Radiology: Artificial Intelligence*, 1:e180041, 01 2019.
- [28] Christian Szegedy, Vincent Vanhoucke, Sergey Ioffe, Jon Shlens, and Zbigniew Wojna. Rethinking the inception architecture for computer vision. In *Proceedings of the IEEE Conference on Computer Vision and Pattern Recognition*, pages 2818–2826, 2016.
- [29] Xiaosong Wang, Yifan Peng, Le Lu, Zhiyong Lu, Mohammadhadi Bagheri, and Ronald M. Summers. ChestX-Ray8: Hospital-Scale Chest X-Ray Database and Benchmarks on Weakly-Supervised Classification and Localization of Common Thorax Diseases. In *Proceedings of the IEEE Conference on Computer Vision and Pattern Recognition (CVPR)*. IEEE, jul 2017.
- [30] Brian Hu Zhang, Blake Lemoine, and Margaret Mitchell. Mitigating unwanted biases with adversarial learning. In *Proceedings of the 2018 AAAI/ACM Conference on AI, Ethics, and Society*, pages 335–340, 2018.