

Segmenting thalamic nuclei from manifold projections of multi-contrast MRI

Chang Yan^a, Muhan Shao^b, Zhangxing Bian^b, Anqi Feng^c, Yuan Xue^b,
Jiachen Zhuo^d, Rao P. Gullapalli^d, Aaron Carass^b, and Jerry L. Prince^b

^aDepartment of Information Technology and Electrical Engineering,
Swiss Federal Institute of Technology (ETH) Zürich, Zürich 8092, Switzerland

^bDepartment of Electrical and Computer Engineering,
Johns Hopkins University, Baltimore, MD 21218, USA

^cDepartment of Biomedical Engineering,
Johns Hopkins School of Medicine, Baltimore, MD 21205, USA

^dDepartment of Diagnostic Radiology and Nuclear Medicine,
University of Maryland School of Medicine, Baltimore, MD 21201, USA

ABSTRACT

The thalamus is a subcortical gray matter structure that plays a key role in relaying sensory and motor signals within the brain. Its nuclei can atrophy or otherwise be affected by neurological disease and injuries including mild traumatic brain injury. Segmenting both the thalamus and its nuclei is challenging because of the relatively low contrast within and around the thalamus in conventional magnetic resonance (MR) images. This paper explores imaging features to determine key tissue signatures that naturally cluster, from which we can parcellate thalamic nuclei. Tissue contrasts include T1-weighted and T2-weighted images, MR diffusion measurements including FA, mean diffusivity, Knutsson coefficients that represent fiber orientation, and synthetic multi-TI images derived from FGATIR and T1-weighted images. After registration of these contrasts and isolation of the thalamus, we use the uniform manifold approximation and projection (UMAP) method for dimensionality reduction to produce a low-dimensional representation of the data within the thalamus. Manual labeling of the thalamus provides labels for our UMAP embedding from which k nearest neighbors can be used to label new unseen voxels in that same UMAP embedding. N -fold cross-validation of the method reveals comparable performance to state-of-the-art methods for thalamic parcellation.

Keywords: thalamus, magnetic resonance imaging, dimensionality reduction, UMAP

1. INTRODUCTION

The thalamus acts as a neuro-architectonic relay station which passes sensory and motor signals between various structures of the human brain.¹ It is a bilateral gray matter structure located in the forebrain, with its medial surface adjacent to the superior portion of the third ventricle. The thalamus can be divided into several clusters known as nuclei; numerous diseases are associated with these nuclei including Parkinson's disease,² multiple sclerosis,³ epilepsy,⁴ and mild traumatic brain injury (mTBI).⁵ As such it is useful to identify these thalamic nuclei. Existing methods fail to take advantage of the diverse sources of imaging data that are available.

Magnetic resonance (MR) images (MRIs) provide a variety of tissue contrasts, each offering unique insights into the structure and nature of the human brain. The magnetization prepared rapid gradient echo (MPRAGE) image is a T₁-weighted (T₁-w) sequence offering excellent gray matter to white matter (WM) contrast. The fast gray matter acquisition T1 inversion recovery (FGATIR)⁶ image is a sequence that suppresses signal from

Further author information: (Send correspondence to Jerry L. Prince <prince@jhu.edu>)

WM. MPRAGE and FGATIR images scanned contemporaneously can be used to estimate synthetic multi-TI images, i.e., T1-weightings with different inversion times (TIs). Diffusion tensor imaging (DTI) is an MR modality that non-invasively acquires the bulk motion of water in the brain, representing white matter (WM) tracts by depicting the anisotropy of the underlying microstructure. The MPRAGE and DTI images allow identification of the thalamus boundaries, while the nuclei highlighting the ability of the multi-TI data allows for the identification of several individual thalamic nuclei.

Previous MR work on the thalamus has begun with extracting the thalamus^{7,8} which itself is a difficult task. This is followed by parcellation of the thalamus using various methods and MR modalities. These include diffusion tensor tracking of DTI,⁹ multi-vector random forest analysis,^{10,11} probabilistic tractography,¹² and others.^{13–19} These prior works have two key limitations. First, they are limited in the number of nuclei they examine. Most of these methods use six labels per hemisphere, Lambert et al.¹² use nine per hemisphere. Iglesias et al.¹³ discuss using 12 labels per hemisphere; however, they only report global metrics for their analysis. Second these methods do not use the full range of available MR contrasts.

We use a state-of-the-art dimensionality reduction method to create a latent space (also called an embedding) that captures the intrinsic tissue parameters of the nuclei. We build high-dimensional vectors at each voxel location from the available MR data to create this latent space. We also have some manual labels that identify certain thalamic nuclei. To label a new image, we map the MRI data of a new image into our latent space and then label the voxels based on their neighbors in our latent space.

2. METHOD

Multi-contrast MRI Data Forty-four subjects were imaged for a study of mTBI. Acquired images include MPRAGE, 3D T2-weighted, DTI, FGATIR, related multi-TI synthetic images, and a T1 map. The DTI data is processed to generate fractional anisotropy (FA), mean diffusivity (MD), radial diffusivity (RD), axial diffusivity (AD), mode, trace (Tr), Westin Indices, eigenvectors, and eigenvalues. The latter two are used to generate a 5D Knutsson vector and edge map.²⁰ All images are registered to the MPRAGE which has been resampled to be isotropic. Our MRI data is extracted at each voxel location which results in a 19D feature vector, including MPRAGE, T2-weighted, FGATIR, T1-map (2D), FA, MD, RD, AD, Tr, Westin Indices (3D), Knutsson vector (5D), and Knutsson edgemap; we refer to this 19D vector as our Base vector. The MPRAGE and FGATIR images combined with multi-TI synthetic equations generate 41 unique images—TI images with different TI values—which we use as a 41D vector and refer to as the Multi-TI vector. Probabilistic tractography on the DTI gives us connectivity maps from thalamic voxels to the cortical mantle. These combined with a SLANT²¹ segmentation of the cortical surfaces give us two connectivity maps: 1) a 6D vector called Conn6 corresponding to the SLANT lobe labels; 2) a 98D vector called Conn98 corresponding to the connectivity map for all SLANT labels. We also have the 3D coordinates of a voxel as an additional feature vector, using the center of the thalamus bounding box of each subject as the origin. We use combinations of these feature vectors in an ablation study to determine the most informative for thalamic parcellation.

Thalamic Nuclei Delineation Protocol Thirty six subjects were semi-manually labeled as follows. The Morel atlas²² (which has 19 labels per hemisphere) was registered to the MPRAGE. We reduce the 19 labels to 13 per hemisphere, by merging some smaller labels (see Table 2 for the list of 13 labels). We correct the labels to remove registration errors; however, we still allow multiple labels to occupy a single voxel—which we relabel as a “Conflicted” label. Note that the label here does not affect the uniform manifold approximation and projection (UMAP)²³ embedding as UMAP only “sees” the features to determine the manifold the data naturally lives on; UMAP does not “see” the labels.

Preprocessing Six of our subjects have incomplete MR data, leaving us with 30 viable subjects, which we separated evenly into five folds. We performed a five-fold cross-validation with a 4:1 training to testing split. The features were normalized in the range $[0, 1]$ for non-directional features, while directional features were normalized in the range $[-1, 1]$. For our normalization, we used a robust approach to reduce the effects of noise and outliers. To do this, we computed the 2.5% and 97.5% percentage values for each feature, and value of the data points between 2.5% and 97.5% range are linearly scaled to the range $[0.025, 0.975]$. Points outside that range are linearly scaled between $[0, 0.025]$ for values below 2.5% and scaled between $(0.975, 1]$ for values over 97.5%. Due to the varying thalamus sizes, we had 30–40k vectors per fold.

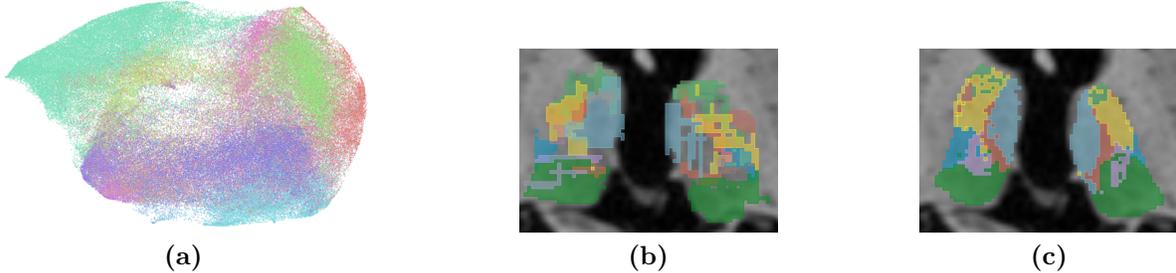

Figure 1. In (a) we see the visualization of our 2D embedding by UMAP from one fold of our five-fold cross-validation. The clustering comes from UMAP and colors correspond to thalamic labels. In (b) we show the manual delineation and in (c) we show an example result from our parcellation in the same test case.

Dimensionality Reduction The uniform manifold approximation and projection (UMAP)²³ approach is a manifold learning technique which has been demonstrated to be a state-of-the-art²³ dimensionality reduction method. UMAP is based on a Riemannian geometry and algebraic topology framework that scales linearly with the input size. Unlike t-distributed stochastic neighbor embedding (t-SNE), UMAP produces consistent results on the same data and is generally insensitive to initialization and hyperparameter changes. Additionally, UMAP takes less than 10 minutes to train on 50k data point in contrast to 8 hours for t-SNE.

Training of the UMAP model The most important parameter of UMAP is `n_neighbours`; it is an initial guess of the size of each cluster that UMAP is trying to embed. Too small and we get more clusters than we should; while too large can cause all points to be condensed into one cluster. We have done extensive testing of multiple values and found a value of 2,000 for `n_neighbours` offers the best performance (for our data). UMAP has a target dimension that is somewhat arbitrary, though theoretically the best separation of labels is achieved if the target dimension is close to the actual dimension of the underlying manifold. In Tables 2, 3, and 4, we include results for 2D, 3D, and 4D latent spaces and corresponding visualizations, respectively. We see diminishing returns for using embeddings with higher dimensions than 4D as the time for embedding will increase moderately, yet the classification accuracy hardly increases. During training, the UMAP model runs completely unsupervised; in particular, the model does not see any of the held-out testing data (5th-fold) or semi-manual labels in our cross-validation experiment. We note that we have not used a validation dataset to determine an early stopping criteria, and we use 1,000 epochs for all the data in the UMAP embedding. Thus our UMAP embedding is data-driven and determined by the manifold that the input data is exhibiting. An example of the 2D UMAP embedded space from one of our data is shown in Fig. 1(a).

k Nearest Neighbor Completion We use k nearest neighbors (k -NN) in the UMAP latent space to label new unseen data. Thus, at test time, a vector (pixel) is labeled based on its neighbors in our UMAP latent space. We use l_2 distance and a k of 100 in the 2D latent space, k of 75 in the 3D latent space, and k of 50 in the 4D latent space. In our semi-manual labels, it is possible for one voxel to have multiple labels as each nucleus has been labeled separately in separate files. Thus, we write a special version of the k -NN algorithm to work with multiple labels, and multiple labels in one voxel are evenly weighted in the final voting.

3. EXPERIMENTS AND RESULTS

We first conducted an ablation study on the feature vectors by using various combinations of the groups of feature vectors across our five-fold cross-validation. The results reported in Table 1 are a volume-wise weighted mean and standard deviation for the thirteen thalamic nuclei across our five-folds. This ablation study uses a 2D UMAP embedding, and a similar result is found in both 3D and 4D UMAP embeddings. The best thalamic nuclei parcellation is achieved with a 63D feature vector that does not include any cortical surface connectivity information; which is counter to the prevailing ideas about how thalamus parcellation should be approached. However, we note that our semi-manual labels were created by observing multiple image contrasts within the thalamus without any knowledge of connectivity, which could be a potential explanation. In our study, adding connectivity information does not improve mean accuracy, but results in a slight decrease in mean accuracy which is not statistically significant as the standard deviation also increases. This result suggests another possible

Table 1. An ablation study of the features used in our 2D UMAP embedding experiments, and the corresponding mean and standard deviation of the Dice score. We observed similar results for the 3D and 4D UMAP embedding experiments. **Key:** Dim. - Dimension of the combined feature vector; Base - 19D MR derived features; Coord - 3D (x, y, z) -coordinates; Multi-TI - 41D multi-parametric TI features; Conn6 - 6D fiber connectivity; Conn98 - 98D fiber connectivity.

Dim.	Base	Coord	Multi-TI	Conn6	Conn98	Mean \pm Std. Dev.
19	✓					0.632 \pm 0.011
22	✓	✓				0.632 \pm 0.011
60	✓		✓			0.590 \pm 0.021
63	✓	✓	✓			0.644 \pm 0.017
69	✓	✓	✓	✓		0.640 \pm 0.023
161	✓	✓	✓		✓	0.642 \pm 0.025
104				✓	✓	0.392 \pm 0.037

Table 2. We present the classification Dice scores in our cross-validation experiment for our 2D UMAP embedding. The “Overall” label is a volume-weighted combination of the other thirteen Dice scores. **Key:** AN - Anterior Nucleus; CL - Central Lateral Nucleus; CM - Center Median Nucleus; LD - Lateral Dorsal Nucleus; LP - Lateral Posterior Nucleus; MD - Mediodorsal; PuA - Anterior Pulvinar; PuI - Inferior Pulvinar - VA - Ventral Anterior Nucleus; VLA - Ventral lateral Anterior Nucleus; VLP - Ventral Lateral Posterior Nucleus; VPL - Ventral Posterior Lateral Nucleus; VPM - Ventral Posterior Medial Nucleus.

Label	Overall	AN	CL	CM	LD	LP	MD	PuA	PuI	VA	VLP	VLa	VPL	VPM
Fold 1	0.66	0.18	0.44	0.31	0.22	0.57	0.81	0.20	0.92	0.73	0.81	0.43	0.49	0.50
Fold 2	0.66	0.21	0.44	0.20	0.28	0.62	0.78	0.20	0.90	0.76	0.77	0.43	0.52	0.49
Fold 3	0.62	0.28	0.38	0.31	0.21	0.53	0.83	0.18	0.77	0.81	0.74	0.42	0.34	0.49
Fold 4	0.64	0.35	0.48	0.36	0.18	0.57	0.89	0.10	0.84	0.58	0.74	0.43	0.40	0.45
Fold 5	0.64	0.27	0.57	0.23	0.35	0.59	0.73	0.26	0.87	0.58	0.81	0.54	0.53	0.37

explanation that the additional information added by connectivity is not significant and it might be compromised by the “curse of dimension” as higher dimension data makes it harder to be embedded into a proper latent space that preserves useful information. We found both the spatial information and Multi-TI information useful as removing them significantly reduces performance; again, this may be a consequence of our manual delineation using the Multi-TI images. We also tested the performance using connectivity information only, and the performance was even worse than using only the 19D base vectors. In conclusion, we found connectivity information not useful in our parcellation approach, possibly due to the fact that they are not seen by the manual delineators.

We next report on the best-performing feature vector in our ablation experiment (i.e., the 63D feature vector made up of Base + Coord + Multi-TI) across the five-folds of our cross-validation and on all thirteen labels. The mean Dice scores across our labels are shown in Table 2, as well as an “Overall” label. The presented result in this table is for our 2D UMAP embedding. Then, in Table 3 and Table 4, we report the results of both the 3D and 4D latent space embeddings. We observe a clear improvement in the overall Dice score when the dimension of the latent space is increased from 2D to 3D, and 3D to 4D in all 5 folds. The Dice score for individual thalamic nucleus also increases. The improvement is most significant for those small nuclei with an initially low Dice score, and for larger nuclei which can be easily segmented out (such as MD and PuI nuclei in our data) the improvement is relatively small. As we mentioned in the Sec. 2, theoretically we could use higher dimensions for our latent spaces to achieve better result, but we only achieve a slight improvement of accuracy at the cost of much longer embedding time; a 2D latent space takes about 10 minutes to train, while 3D takes about 30 minutes, 4D takes about 2 hours, and 5D takes over 10 hours. Thus, a 4D latent space achieves a reasonable balance between time cost and performance.

We also present visualizations of the final thalamus parcellation results in Fig. 2, and compare the manual labels with our 2D and 4D UMAP latent space embeddings for two subjects showing three different anatomical views (coronal, axial, & sagittal). Note that in order to calculate the Dice score, we only predict voxels that have

Table 3. We present the classification Dice score in our cross-validation experiment for our 3D UMAP embedding. See Table 2 for the label key.

Label	Overall	AN	CL	CM	LD	LP	MD	PuA	PuI	VA	VLP	VLa	VPL	VPM
Fold 1	0.68	0.26	0.45	0.39	0.23	0.63	0.81	0.24	0.93	0.76	0.82	0.42	0.49	0.50
Fold 2	0.68	0.27	0.46	0.29	0.31	0.70	0.79	0.28	0.91	0.73	0.81	0.49	0.53	0.51
Fold 3	0.64	0.35	0.40	0.39	0.21	0.59	0.80	0.26	0.77	0.83	0.75	0.41	0.37	0.55
Fold 4	0.66	0.37	0.52	0.50	0.21	0.58	0.89	0.22	0.86	0.59	0.71	0.43	0.38	0.52
Fold 5	0.67	0.29	0.60	0.36	0.35	0.65	0.70	0.36	0.88	0.65	0.82	0.55	0.54	0.44

Table 4. We present the classification Dice score in our cross-validation experiment for our 4D UMAP embedding. See Table 2 for the label key.

Label	Overall	AN	CL	CM	LD	LP	MD	PuA	PuI	VA	VLP	VLa	VPL	VPM
Fold 1	0.71	0.31	0.48	0.49	0.29	0.64	0.83	0.28	0.93	0.78	0.84	0.45	0.58	0.51
Fold 2	0.70	0.28	0.49	0.37	0.41	0.73	0.82	0.31	0.91	0.80	0.80	0.51	0.58	0.51
Fold 3	0.65	0.35	0.44	0.44	0.30	0.62	0.81	0.27	0.77	0.87	0.76	0.43	0.40	0.50
Fold 4	0.68	0.40	0.53	0.60	0.27	0.60	0.92	0.24	0.86	0.63	0.74	0.45	0.43	0.56
Fold 5	0.69	0.33	0.61	0.47	0.37	0.67	0.77	0.37	0.88	0.69	0.82	0.57	0.56	0.48

a manual label to compare with, but in principle, our approach can predict any voxel given the feature vector of that voxel. Subject 1 is a case with a relatively lower Dice score and Subject 2 is a case with a higher Dice score. The central thalamic slices are used for each of the views. We observe that visually the result from our 4D UMAP is closer to the manual labels than that from our 2D UMAP, but the difference is only moderate. Thus using our 2D UMAP latent space is already sufficient to place all labels at the correct spatial positions, and increasing to 4D only refines some boundaries. As our approach largely depends on the natural clustering of feature vectors, with only weak spatial information, our result is evidence that feature vectors from different thalamic nuclei are naturally separated in that high-dimensional space, and we can project that manifold to a latent space as low as 2D and separate them without using supervised training and deep learning methods.

Lastly, we show that our approach can also be used to label other thalamic voxels not labeled by human labelers or an entirely new thalamus. In Fig. 3 we used our parcellation approach to label all voxels inside the thalamus region, and compare them with manual labels which have many overlappings and holes. We use a pre-generated thalamus mask to define the thalamus region, and label all voxels inside that region.

4. CONCLUSION

We have used a high-dimensional feature vector and an unsupervised dimensionality reduction technique to parcellate the thalamus. Our ablation study suggests that connectivity does not help in parcellating the thalamus; however, further research may support a more subtle relationship between intensities that indicate microstructure and connectivity to distal regions. We found evidence that feature vectors from multi-contrast MRI scans can be used to naturally separate different thalamus nuclei using unsupervised approaches, and the high dimensional feature space (maximum 161D in our experiment) can be reduced using unsupervised UMAP to as low as a 2D latent space, and is still able to classify new voxels using methods as simple as a k -NN with an accuracy comparable to state-of-the-art results. Our performance on several nuclei is higher than other works: see the MD performance of Stough et al.,¹⁰ the PuI, VA, and VLP performance of Su et al.,¹⁶ for examples. A higher accuracy can be achieved using a higher order latent space, but the embedding time will increase.

ACKNOWLEDGMENTS

This work was supported in part by the National Institutes of Health through the National Institute of Neurological Disorders and Stroke under grant R01-NS105503 (PI: R.P. Gullapalli) and grant R01-NS082347 (PI: P.A. Calabresi).

Figure 2. We show a comparison of results using our 2D and 4D latent spaces for UMAP embedding from 3 different views (coronal, axial, & sagittal) for two subjects from our test cases. In (a) we show the manual delineation, in (b) we show example results using our 2D latent space and in (c) we show example results using our 4D latent space.

REFERENCES

- [1] Sherman, S. M. and Guillery, R., [*Exploring the Thalamus*], Academic Press (2001).
- [2] Halliday, G. H., “Thalamic changes in Parkinson’s disease,” *Parkinsonism & related disorders* **15**, S152–S155 (2009).
- [3] Glaister, J., Carass, A., NessAiver, T., Stough, J. V., Calabresi, S. S. P. A., and Prince, J. L., “Thalamus Segmentation using Multi-Modal Feature Classification: Validation and Pilot Study of an Age-Matched Cohort,” *NeuroImage* **158**, 430–440 (2017).
- [4] Bertram, E. H., Mangan, P. S., Zhang, D., Scott, C., and Williamson, J. M., “The midline thalamus: alterations and a potential role in limbic epilepsy,” *Epilepsia* **42**(8), 967–978 (2001).
- [5] Grossman, E. J. and Inglese, M., “The role of thalamic damage in mild traumatic brain injury,” *Journal of Neurotrauma* **33**(2), 163–167 (2016).
- [6] Sudhyadhom, A., Haq, I. U., Foote, K. D., Okun, M. S., and Bova, F. J., “A high resolution and high contrast MRI for differentiation of subcortical structures for DBS targeting: The Fast Gray Matter Acquisition T1 Inversion Recovery (FGATIR),” *NeuroImage* **47**, T44–T52 (2009).

Figure 3. We show visualizations of our whole thalamus parcellation result from three different views (coronal, axial, & sagittal) for one subject from our test cases. In (a) we show the manual delineation and in (b) we show the results from our whole thalamus parcellation. We ask the model to predict all thalamus voxels even if they are not labeled by manual delineation, so the automated labels cover the entire thalamus region while the manual labels have multiple empty regions in-between labels and overlaps.

- [7] Liu, L., Glaister, J., Sun, X., Carass, A., Tran, T. D., and Prince, J. L., “Segmentation of Thalamus from MR images via Task-Driven Dictionary Learning,” in [*Proceedings of SPIE Medical Imaging (SPIE-MI 2016)*, San Diego, CA, February 27-March 3, 2016], **9784**, 97843H–97843H–7 (2016).
- [8] Shao, M., Zuo, L., Carass, A., Zhuo, J., Gullapalli, R. P., and Prince, J. L., “Evaluating the impact of MR image harmonization on thalamus deep network segmentation,” in [*Proceedings of SPIE Medical Imaging (SPIE-MI 2022)*, San Diego, CA, February 20 – 24, 2022], **12032**, 115–121 (2022).
- [9] Wiegell, M. R., Tuch, D. S., Larsson, H. B., and Wedeen, V. J., “Automatic segmentation of thalamic nuclei from diffusion tensor magnetic resonance imaging,” *NeuroImage* **19**(2), 391–401 (2003).
- [10] Stough, J. V., Glaister, J., Ye, C., Ying, S. H., Prince, J. L., and Carass, A., “Automatic method for thalamus parcellation using multi-modal feature classification,” in [*17th International Conference on Medical Image Computing and Computer Assisted Intervention (MICCAI 2014)*], *Lecture Notes in Computer Science* **8675**, 169–176, Springer Berlin Heidelberg (2014).
- [11] Glaister, J., Carass, A., Stough, J. V., Calabresi, P. A., and Prince, J. L., “Thalamus parcellation using multi-modal feature classification and thalamic nuclei priors,” in [*Proceedings of SPIE Medical Imaging (SPIE-MI 2016)*, San Diego, CA, February 27-March 3, 2016], **9784**, 97843J–97843J–6 (2016).
- [12] Lambert, C., Simon, H., Colman, J., and Barrick, T. R., “Defining thalamic nuclei and topographic connectivity gradients in vivo,” *NeuroImage* **158**, 466–479 (2017).
- [13] Iglesias, J. E., Van Leemput, K., Golland, P., and Yendiki, A., “Joint inference on structural and diffusion MRI for sequence-adaptive Bayesian segmentation of thalamic nuclei with probabilistic atlases,” in [*26th Inf. Proc. in Med. Imaging (IPMI 2019)*], *Lecture Notes in Computer Science* **11492**, 767–779 (2019).
- [14] Jonasson, L., Hagmann, P., Pollo, C., Bresson, X., Wilson, C. R., Meuli, R., and Thiran, J.-P., “A level set method for segmentation of the thalamus and its nuclei in DT-MRI,” *Signal Processing* **87**(2), 309–321 (2007).
- [15] Stough, J. V., Ye, C., Ying, S. H., and Prince, J. L., “Thalamic Parcellation from Multi-Modal Data using Random Forest Learning,” in [*10th International Symposium on Biomedical Imaging (ISBI 2013)*], 852–855 (2013).
- [16] Su, J. H., Thomas, F. T., Kasoff, W. S., Tourdias, T., Choi, E. Y., K.Rutt, B., and Saranathan, M., “Thalamus Optimized Multi Atlas Segmentation (THOMAS): fast, fully automated segmentation of thalamic nuclei from structural MRI,” *NeuroImage* **194**, 272–282 (2019).

- [17] Wang, S. L., Han, S., Carass, A., Zhuo, J., Roys, S., Gullapalli, R. P., Jiang, L., and Prince, J. L., “Thalamus segmentation using convolutional neural networks,” in [*Proceedings of SPIE Medical Imaging (SPIE-MI 2021)*, San Diego, CA, February 14 – 18, 2021], **11596**, 1159634 (2021).
- [18] Ziyang, U., Tuch, D., and Westin, C. F., “Segmentation of Thalamic Nuclei from DTI Using Spectral Clustering,” in [*9th International Conference on Medical Image Computing and Computer Assisted Intervention (MICCAI 2006)*], **4191**, 807–814 (2006).
- [19] Ziyang, U., Tuch, D., and Westin, C. F., “Joint Segmentation of Thalamic Nuclei from a Population of Diffusion Tensor MR Images,” in [*11th International Conference on Medical Image Computing and Computer Assisted Intervention (MICCAI 2008)*], **5241**, 279–286 (2008).
- [20] Knutsson, H., “Producing a Continuous and Distance Preserving 5-D Vector Representation of 3-D Orientation,” in [*IEEE Computer Society Workshop on Computer Architecture for Pattern Analysis and Image Database Management*], 175–182 (1985).
- [21] Huo, Y., Xu, Z., Xiong, Y., Aboud, K., Parvathaneni, P., Bao, S., Bermudez, C., Resnick, S. M., Cutting, L. E., and Landman, B. A., “3D whole brain segmentation using spatially localized atlas network tiles,” *NeuroImage* **194**, 105–119 (2019).
- [22] Morel, A., Magnin, M., and Jeanmonod, D., “Multiarchitectonic and Stereotactic Atlas of the Human Thalamus,” *J. Comp. Neurol.* **387**(4), 588–630 (1997).
- [23] McInnes, L., Healy, J., and Melville, J., “UMAP: Uniform Manifold Approximation and Projection for Dimension Reduction,” *arXiv preprint arXiv:1802.03426* **1802** (2018).