Phase Recognition in Contrast-Enhanced CT Scans based on Deep Learning and Random Sampling

Binh T. Dao^{1,†}, Thang V. Nguyen^{1,†}, Hieu H. Pham^{1,2,3}, and Ha Q. Nguyen^{1,2} ¹ Smart Health Center, VinBigData JSC, Hanoi, Vietnam

² College of Engineering & Computer Science, VinUniversity, Hanoi, Vietnam ³ VinUni-Illinois Smart Health Center, Hanoi, Vietnam

[†] These authors contributed equally to this work Corresponding author: hieu.ph@vinuni.edu.vn (Hieu H. Pham)

Abstract

Purpose: A fully automated system for interpreting abdominal computed tomography (CT) scans with multiple phases of contrast enhancement requires an accurate classification of the phases. Current approaches to classify the CT phases are commonly based on 3D convolutional neural network (CNN) approaches with high computational complexity and high latency. This work aims at developing and validating a precise, fast multi-phase classifier to recognize three main types of contrast phases in abdominal CT scans.

Methods: We propose in this study a novel method that uses a random sampling mechanism on top of deep CNNs for the phase recognition of abdominal CT scans of four different phases: non-contrast, arterial, venous, and others. The CNNs work as a slice-wise phase prediction, while the random sampling selects input slices for the CNN models. Afterward, majority voting synthesizes the slice-wise results of the CNNs, to provide the final prediction at scan level.

Results: Our classifier was trained on 271,426 slices from 830 phase-annotated CT scans, and when combined with majority voting on 30% of slices randomly chosen from each scan, achieved a mean F1-score of 92.09% on our internal test set of 358 scans. The proposed method was also evaluated on 2 external test sets: CTPAC-CCRCC (N = 242) and LiTS (N = 131), which were annotated by our experts. Although a drop in performance has been observed, the model performance remained at a high level of accuracy with a mean F1-score of 76.79% and 86.94% on CTPAC-CCRCC and LiTS datasets, respectively. Our experimental results also showed that the proposed method significantly outperformed the state-of-the-art 3D approaches while requiring less computation time for inference.

Conclusions: In comparison to state-of-the-art classification methods, the proposed approach shows better accuracy with significantly reduced latency. Our study demonstrates the potential of a precise, fast multi-phase classifier based on a 2D deep learning approach combined with a random sampling method for contrast phase recognition, providing a valuable tool for extracting multi-phase abdomen studies from low veracity, real-world data.

Contents

| ١. | Introduction | 1 |
|-----|---|----|
| ١١. | Proposed Approach | 3 |
| | II.A. Overview of approach | 3 |
| | II.B. Data collection and annotation | 3 |
| | II.C. Model development | 5 |
| | II.C.1. Network architecture | 5 |
| | II.C.2. Training methodology | 6 |
| . | Experiments and Results | 6 |
| | III.A. Experimental setup | 6 |
| | III.B. Evaluation metrics | 7 |
| | III.C. Experimental results | 7 |
| | III.C.1. Model performance on internal test set | 7 |
| | III.C.2. Comparison to state-of-the-art | 9 |
| | III.C.3. Model performance on external test set | 9 |
| IV. | Discussion | 9 |
| | IV.A. Key findings | 9 |
| | IV.B. Future works | 10 |
| v. | Conclusion | 11 |
| VI. | Acknowledgements | 11 |
| VI | Conflict of Interest | 12 |
| | References | 12 |
| VI | Supplementary Materials | 16 |
| | VIII.ÆfficientNet architecture | 16 |

I. Introduction

Contrast enhancement in computed tomography (CT) scans, especially of the abdomen, is crucial for successful lesion diagnosis^{1,2}. Certain types of lesions can only be observed on the CT scans taken after the injection of contrast agents into the blood veins. The contrast enhancement process generally consists of three main phases³ as follows.

- Non-Contrast: the CT scan is acquired without injection of any contrast agents;
- Arterial: the CT scan is acquired 35-40 seconds after the bolus injection, which can help with identifying the hepatocellular carcinoma (HCC), the focal nodular hyperplasia (FNH), and the adenoma in the liver;
- Venous: the CT scan is acquired 70-80 seconds after the bolus injection, in which the liver parenchyma is enhanced through the blood supply by the portal vein, highlighting hypovascular liver lesions.

Machine learning algorithms over the last decades have achieved a great success in the interpretation and diagnosis of medical imaging data⁴, including the automatic detection of liver lesions in contrast-enhanced CT images^{5,6,7,8}. For instance, a multi-phase analysis of abdominal CT scans⁹ was performed to detect cirrhosis and HCC liver. To obtain a robust performance, however, such an algorithm often requires training from a large-scale dataset of patient's preoperative multi-phase CT scans and clinical features⁸. Hence, a reliable method is needed for the collection and annotation of imaging data of abdominal structures¹⁰. The data mining process usually starts with accessing and collecting retrospective medical imaging data through the Picture Archiving and Communication Systems (PACS). Unfortunately, the current generation of PACS systems does not support the curation of large-scale, multiphase contrast-enhanced CT datasets. The key obstacle is that DICOM tags related to series description (e.g., non-contrast, arterial, or venous) are manually input, non-standardized, and often incomplete¹¹. These limitation leads to the impossibility to automatically categorize medical image data based solely on their DICOM metatags, as around 15% of all studies were mislabeled due to human factor¹². As a result, these datasets often rely on physicians for manual re-annotation of CT scans, typically expensive and time-consuming.

In addition, a typical machine learning-based computer-aided diagnosis (CAD) system for interpreting abdominal CT scans is often trained images from a specific phase, or stacks of images from different phases in some fixed order¹³. Consequently, in the deployment scenario, it is essential that the system knows precisely which phase each CT scan (series) belongs to, so that the right phase scans can be fed to models. This leads to a dire need for a phase identification module for abdominal CT series.

Several approaches^{14,15} have been proposed to identify multiple phases from CT scans. For instance, Zhou *et al.*¹⁴ focuses on volumetric characteristics of the scan, resizes the entire scan to a 3D block of size $32 \times 128 \times 128$ by interpolation, then feeds them through a 3D CNN. In the original paper, the proposed model is trained with 43,000 scans, which is a significant amount of data to be acquired, and this sparks the question of whether this method would perform well on our smaller dataset. Another work by Tang *et al.*¹⁵ suggests using a generative adversarial network on each slice instead of the whole 3D scan. The authors state that CD-GAN is trained for a period of approximately 36 hours on an NVIDIA 2080Ti GPU with 11G memory, showing that this method is too computationally expensive.

Different from the previous approaches^{14,15}, we aim to develop a fast, highly accurate deep learning system for recognizing phases from CT scans. Specifically, we propose an efficient strategy solely based on a 2D representation of the slices. The proposed system consists of two main stages: (1) **Random sampling** that randomly picks R% of slices from the input CT scan and inputs to the deep learning model. Here, R% denotes the percentage of slices selected from the input scan; and (2) **Slice-level prediction** that identifies phases of each chosen slice then uses majority voting to conclude the phase of the given scan. Our experimental results on internal and external (*i.e.*, CTPAC-CCRCC¹⁶, LiTS¹⁷) datasets showed that the proposed method significantly outperforms the state-of-the-art 3D approaches while requiring less computation time for inference.

To summarize, the main contributions of this work are the following:

• We develop and evaluate a novel deep learning system for the recognition of multiphase in contrast-enhanced CT scans. The proposed system exploits a random sampler to reduce the reduce computational time of the input examples. Majority voting is used to boost the final prediction of the system. Our extensive experiments show that the proposed approach surpasses previous state-of-the-art 3D approaches in terms of both accuracy and inference time. The proposed deep learning system can be easily reused or finetuned, therefore potential benefits for several applications in clinical settings.

• The imaging dataset used in this study will be shared on our project website at https://vindr.ai/datasets/abdomen-phases, while the codes will be published at https://github.com/vinbigdata-medical/abdomen-phases. To the best of our knowledge, this is the biggest annotated dataset for the recognition of multi-phase in contrastenhanced CT scans.

II. Proposed Approach

II.A. Overview of approach

Our main goal in this study is to develop and evaluate a fast, accurate deep learning system for the recognition of multi-phase in contrast-enhanced CT scans. To this end, we first randomly sample R% of the slices from the whole original scan. Each of these chosen slices is then passed through a CNN model, which was trained to output the phase classification at the slice level. Finally, the scan-level prediction is predicted by a majority voting of the results obtained in the previous step. The proposed scheme for the phase recognition of abdominal CT scans is illustrated in Figure 2.

II.B. Data collection and annotation

To develop deep learning algorithms for contrast phase recognition, we built an internal dataset of abdominal CT scans. The construction of this dataset was divided into three main steps: (1) data collection, (2) data de-identification, and (3) data annotation.

Data collection: A total 265 abdominal studies comprising 1,188 CT scans in the Digital Imaging and Communications in Medicine (DICOM) format were retrospectively randomly selected from the PACS databases of the Hospital 108 and the Hanoi Medical University

Hospital – two major hospitals in Vietnam – within the period from 2015 until 2020. The ethical clearance of this study was approved by the Institutional Review Board (IRB) of each hospital before any data processing steps. The need for obtaining patient consent was waived because these studies did not impact clinical care.

Data characteristics, including patient demographics and the prevalence of each contrast-phase class, are summarized in Table 1. A general statistics of the slice and scan distribution for each class is featured in Figure 3. The distribution of the CT scanner models and their manufacturers are shown in Figure 4. There are 6 different levels of slice thickness in the entire dataset, whose distribution is captured in Table 2. Additionally, the number of slices per scan ranges from 30 to 2,350 with a mean of 281. The distribution of the number of slices per scan is illustrated in Figure 5.

Data de-identification: To protect patient's privacy, all personally identifiable information associated with the DICOM images has been removed. Specifically, a Python script was written to remove all DICOM tags of protected health information (PHI) such as patient's name, patient's date of birth, patient ID, etc. We only retained a limited number of DI-COM attributes that are necessary for processing raw images. The full list of these DICOM attributes is provided in Supplement ??, Table 9.

Data annotation: The dataset was labeled for a total of 4 contrast-phase classes: (1) Non-contrast, (2) Venous, (3) Arterial, and (4) Others. Here the Others category refers to all scans that cannot be correctly classified as either of 3 phases Non-contrast, Venous, and Arterial. They may include scans of the delay phase or scans that belong to a transitional state between 2 phases. To annotate the imaging data, we designed and built a web-based labeling framework called VinDr Lab (https://vindr.ai/vindr-lab)¹⁸. Two radiologists were hired to remotely annotate the data. Once the labeling has been completed, the labels were exported in Comma-Separated Values (CSV) format and will be used for training deep learning algorithms.

In total, 265 studies have been annotated. The whole dataset was then divided into training and validation set by a ratio of 70%/30% accordingly. Since each study usually contains multiple scans of the same patient, the train-test split was stratified by the study level to avoid data leakage. As a result, our training set consists of 271,426 slices from 830 scans

(186 studies), while our validation set contains 121,134 slices from 358 scans (79 studies).

Data Records: To encourage new advances in this research direction, we will make the dataset freely accessible via our project website at https://vindr.ai/datasets/abdomen-phases. Specifically, all imaging data and the corresponding ground truth labels for the training and validation set will be provided. The images are organized into two folders, one for training and the other one for validation in which each image has a unique, anonymous identifier.

II.C. Model development

This section describes in detail our model development method. We exploit state-of-the-art, high-performing deep CNN architectures for the task of recognizing multi-phase in contrastenhanced CT scans. We describe our network architecture choice and training methodology as the following.

II.C.1. Network architecture

A set of state-of-the-art deep CNN models has been deployed and evaluated on the collected dataset, including ResNet-18¹⁹, ResNet-34¹⁹, SEResNet-18, ResNext-50²⁰, EfficientNet-B0²¹, EfficientNet-B2²¹, GhostNet²², and CD-GAN²³. These deep networks are well-known to be effective for image recognition tasks. Each network accepts a CT scan as input and predicts the corresponding contrast phase label. For implementation, we followed the same instructions and recommendations from the original papers^{19,20,21,22,23}. We considered EfficientNet²¹ model as our main network architecture choice due to the high-level of accuracy and efficiency of this architecture compared to previous deep CNNs. Details of the Efficient-Net²¹ architecture is provided in Supplement VIII.A.

II.C.2. Training methodology

In the training stage, all images were fed into the networks with a size of 224×224 pixels. Input images extracted from raw DICOM files were, first, converted to standard Hounsfield units (HU), using Rescale Slope and Rescale Intercept from DICOM headers. Afterward, we applied HU window with the window center of 50 and the window width of 400 to the image. During the training process, we used Adam optimizer²⁴ with an initial learning rate of 10^{-2} and cosine annealing scheduler²⁵ with linear warm up²⁶. Each network was trained end-to-end for 15 epochs. To this end, we minimized the binary cross-entropy loss function between the ground-truth labels and the predicted label by the network over the training samples. The proposed deep network was implemented in Python using Pytorch version 1.7.1 (https://pytorch.org/). All experiments were conducted on a Ubuntu 18.04 machine with a single NVIDIA Geforce RTX 2080 Ti with 11GB memory.

III. Experiments and Results

III.A. Experimental setup

Internal validation: Extensive experiments were conducted to evaluate the performance of the proposed method. Specifically, we first evaluated the slice-wise classification performance of trained CNN models (i.e., ResNet-18¹⁹, ResNet-34¹⁹, SEResNet-18, ResNext-50²⁰, EfficientNet-B0²¹, EfficientNet-B2²¹, GhostNet²², and CD-GAN²³) on the validation set of 121,134 slices. Next, we reported the classification performance of the best performing network at the scan-wise level by applying the majority voting on R% of the slices selected from each scan. We experimented with R ranging from 1 to 20 at an interval of 5, then 20 to 100 at an interval of 10. Finally, to compare the proposed 2D approach with previous 3D state-of-the-art approaches, we re-implemented two-phase recognition approaches on CT scans including $3DSE^{14}$ and CD-GAN²³. These approaches were trained on the training dataset using the same hyperparameters setting as described in the original papers^{14,23}. We also measured the average inference time (second) per scan for each approach and compared it with our proposed 2D method.

External validation: To verify the generalization ability of the proposed deep learning

model, we evaluated it on two external datasets, including LiTS¹⁷ and CPTAC-CCRCC¹⁶. The LiTS¹⁷ dataset contains 131 CT scans in the training set and 70 CT scans in the test set. It was original developed for the development of liver segmentation methods. The CPTAC-CCRCC¹⁶ was introduced by the National Cancer Institute's Clinical Proteomic Tumor Analysis Consortium (CPTAC) and developed for investigating the clear cell renal cell carcinoma (CCRCC). We utilized the imaging data for CCRCC tumors, containing 242 CT scans for our external testing. However, the original aim of these datasets did not match the purpose of this study. As a result, there were no target labels for this dataset. Our radiologist team, therefore, classified scans from these datasets into 4 phase categories. As a result, the LiTS¹⁷ dataset has 8 scans of the Arterial phase, and 123 scans of the Venous phase. Meanwhile, the CPTAC-CCRCC¹⁶ contains 57, 69, 53, and 63 scans from 4 categories Non-Contrast, Venous, Arterial, and Others, respectively.

III.B. Evaluation metrics

We report the classification performance using mean accuracy, macro-average precision precision, macro-average precision recall, macro-average precision and macro-average F1-score. These performance indicators are defined as follows.

$$Accuracy = \frac{TP + TN}{TP + FP + TN + FN},$$

$$Precision = \frac{TP}{TP + FP},$$

$$Recall = \frac{TP}{TP + FN},$$

$$F1 = 2 \times \frac{Precision \times Recall}{Precision + Recall}.$$

Here, TP, FP and FN are the number of True Positive, False Positive and False Negative samples accordingly.

III.C. Experimental results

III.C.1. Model performance on internal test set

Table 3 summarizes quantitative results for several state-of-the-art CNN classification models on the internal test set of 121,134 slices. Note that, while training and benchmarking those models, we chose to fix the input image size to be 128×128 for the sake of saving computations. It can be seen that EfficientNet-B2 achieved the best performance with a macroaveraged recall of 85.92%, a macro-averaged precision of 84.70%, and a macro-averaged F1-score of 85.26%. This architecture was then selected to conduct all the remaining experiments.

We further investigated the impact of different image input sizes on the performance of the picked model, *i.e.* EfficientNet-B2, as shown in Table 4. We observed that using the input images with a size of 224×224 for training gave us the best result: a macro-averaged accuracy of 93.51%; a macro-averaged recall of 85.46%; a macro-averaged precision of 87.45%and a macro-averaged F1-score of 86.43%. In addition, training the model with the 224×224 images only took 10 minutes for each epoch instead of 60 minutes when using the input images of size 512×512 .

The classification performance of EfficientNet-B2 on our test set is shown in Table 5. We computed the precision, recall, and F1-score for both the slice and scan levels along with their 95% confidence interval (CI) using bootstrapping over 5,000 resamples of the test set. Our proposed model achieved a mean F1-score of 0.8643 (95% CI 0.8602, 0.8664) for the slice-level prediction and a mean F1-score of 0.9209 (95% CI 0.9033, 0.9374) for the scan-level prediction with majority voting on 30% of the total slices. We observed that the reported performance remained consistent between our three main classes: Non-Contrast, Venous, and Arterial, while there was a visible gap between Others and the rest. Additionally, the ROC (Receiver Operating Characteristic) curves of the proposed model for the four classes are plotted in Figure 6 along with their corresponding AUC (Area Under the ROC Curve) scores on the slice-level test set. Unlike F1-score, AUC is a threshold-independent metric. Nevertheless, it can be seen that the AUC scores reported in Figure 6 are strongly correlated with the slice-wise F1-scores given in Table 5.

The effect of using different values of R when performing random sampling with the majority voting for scan-level prediction is illustrated in Figure 7. It can be clearly seen that the macro-average F1-score increased as R (the percentage of slices in each scan to be selected randomly for inference) approaches 20%, and leveled off as R increased. By applying R = 30, we observed a 5.66% increase in macro-averaged F1-score compared to the slice-wise

performance.

III.C.2. Comparison to state-of-the-art

To demonstrate the effectiveness of the proposed 2D approach, we compared our result with recent state-of-the-art methods^{14,23} for the recognition of multi-phase in contrast-enhanced CT scans. To this end, we reproduced the 3DSE by Zhou *et al.*¹⁴ and the CD-GAN²³ by Tang *et al.* and reported their performance of these approaches using F1-score on the test set. For a fair comparison, we applied the same training methodologies and hyper-parameter settings as reported in the original papers^{14,23}. In particular, the input image size to the model was fixed to 128×128 while comparing to CD-GAN. The experimental results are provided in Table 6. We found that the proposed 2D approach significantly surpassed the previous state-of-the-art approaches (an improvement of 6.09% compared to the 3DSE¹⁴ and 3.07% compared to CD-GAN²³), while required less time for inference.

III.C.3. Model performance on external test set

We reported in Table 7 the experimental results on two external test sets LiTS and CPTAC-CCRCC. The averaged F1-scored on the LiTS was 86.94%, while the averaged F1-score on the CPTAC-CCRCC was 76.79%. We found that the proposed method suffered from covariate shift, however, it still remains at a high level of F1-score.

IV. Discussion

IV.A. Key findings

The phase recognition is important for medical imaging data collection and the deployment of machine learning models in practice. From the clinical perspective, a method for fast and precise recognition of CT phases can effectively aid in diagnosis of abdominal pathologies²⁷. By training a set of strong deep CNN models on a large-scale, annotated dataset, we built an

automated system that is able to accurately recognize contrast multi-phases from CT scans. In particular, we empirically showed that a major improvement has been achieved, in terms of F1-score and inference time by applying the proposed random sampling and majority voting. Compared to previous state-of-the-art 3D approaches, our model showed 30 times improved in inference time and nearly 6% improvement on F1-score on our dataset.

Although a highly accurate performance has been achieved across three classes: Non-Contrast, Arterial and Venous, we acknowledge that the proposed method reveals some limitations. To make a correct classification of contrast phases, experts often rely on the multiple slices containing arteries, veins, and parenchyma. However, in our method, slices from each scan are predicted independently, without incorporating information from other regions. In addition, since contrast materials are absorbed differently for each individual, slices of the same regions from 2 different phases, such as the Arterial and Venous phases, could have similar brightness in the arteries. An example is demonstrated in Figure 8: there is a clear brightness difference between the 2 images in the Arterial phase and the top left Arterial image resembles slices from the Venous phase. For this reason, our slice-level predictions are prone to errors. Another challenge has related to the nature of our dataset. Our samples vary in scan range, some abdominal CT scans can include neck or thighs where contrast material does not pass through, making these slices indifferentiable across our 4 classes. Therefore, our model is likely to produce a false prediction on these slices, which contributes negatively to the performance of the scan level prediction.

The low generalizability of deep learning-based diagnostic systems^{28,29,30,31} to datasets and scanners beyond the ones they have been trained with, has been limiting the use of such methods in real-world clinical settings. We showed that the proposed deep learning method was successfully generalized to two different datasets from other hospital sites, for which each with a different CT scanner.

IV.B. Future works

There are several possible mechanisms to improve our current method. The most promising direction is to eliminate non-affected contrast-enhanced regions of a scan, such as pelvis areas. This would improve slice-level prediction since the model is forced to learn and predict images with clearer features. In addition, due to the performance drop in "Others", future work includes applying techniques for reducing the impact of imbalanced data. For example, weighted BCE losses³², which directly penalized the probabilistic false positives, can be used. We also plan to experiment with training and testing the proposed method on the coronal and sagittal projections of the CT scans, so that each input image could contain all necessary components: arteries, veins, and parenchyma, which are used to identify the correct contrast phases. Moreover, we would conduct additional experiments, incorporating training procedure refinements³³ such as data augmentation methods to further improve the generalization of our method. Lastly, it is worth investigating more sophisticated methods for sampling and synthesizing the slice-level predictions, such as the multi-instance learning paradigm³⁴, rather than the straightforward random sampling and majority voting strategies discussed in the paper.

V. Conclusion

In this study, we developed a 2D deep learning-based approach for the recognition of contrast phases in abdominal CT scans. We adopted a random sampling strategy to improve the classification performance and to reduce inference time. The introduction of a random sampling mechanism helps avoid training and inferring on 3D data, which are usually much more costly, while still attaining impressive performances. Extensive experimental results on both the internal and external datasets have demonstrated that the proposed approach significantly outperformed previous state-of-the-art 3D approaches.

VI. Acknowledgements

This work was supported by VinBigData JSC. We are especially thankful to all of our collaborators, including radiologists, physicians, and technicians, who participated in the data collection and labeling process.

VII. Conflict of Interest

The authors have no conflict of interest to disclose.

References

- ¹ G. Brancatelli, M. P. Federle, L. Grazioli, A. Blachar, M. S. Peterson, and L. Thaete, Focal nodular hyperplasia: CT findings with emphasis on multiphasic helical CT in 78 patients, Radiology **219**, 61–68 (2001).
- ² Y. L. Bronstein, E. M. Loyer, H. Kaur, H. Choi, C. David, R. A. DuBrow, L. D. Broemeling, K. R. Cleary, and C. Charnsangavej, Detection of small pancreatic tumors with multiphasic helical CT, American Journal of Roentgenology **182**, 619–623 (2004).
- ³ R. Smithuis, CT contrast injection and protocols, https://radiologyassistant.nl/more/ct-protocols/ct-contrast-injection-and-protocols, 2014.
- ⁴ G. Litjens, T. Kooi, B. E. Bejnordi, A. A. A. Setio, F. Ciompi, M. Ghafoorian, J. A. Van Der Laak, B. Van Ginneken, and C. I. Sánchez, A survey on deep learning in medical image analysis, Medical Image Analysis **42**, 60–88 (2017).
- ⁵ K. Yasaka, H. Akai, O. Abe, and S. Kiryu, Deep learning with convolutional neural network for differentiation of liver masses at dynamic contrast-enhanced CT: a preliminary study, Radiology 286, 887–896 (2018).
- ⁶ W. Wang, Y. Iwamoto, X. Han, Y.-W. Chen, Q. Chen, D. Liang, L. Lin, H. Hu, and Q. Zhang, Classification of focal liver lesions using deep learning with fine-tuning, in *Proceedings of the International Conference on Digital Medicine and Image Processing*, pages 56–60, 2018.
- ⁷ Y. Yoshinobu, Y. Iwamoto, H. Xianhua, L. Lanfen, H. Hongjie, Q. Zhang, and C. Yen-Wei, Deep learning method for content-based retrieval of focal liver lesions using multiphase contrast-enhanced computer tomography images, in *IEEE International Conference on Consumer Electronics (ICCE)*, pages 1–4, 2020.

- ⁸ R. Gao et al., Deep learning for differential diagnosis of malignant hepatic tumors based on multi-phase contrast-enhanced CT and clinical data, Journal of hematology & oncology 14, 1–7 (2021).
- ⁹ A. Nayak, E. B. Kayal, M. Arya, J. Culli, S. Krishan, S. Agarwal, and A. Mehndiratta, Computer-aided diagnosis of cirrhosis and hepatocellular carcinoma using multi-phase abdomen CT, International journal of computer assisted radiology and surgery 14, 1341–1352 (2019).
- ¹⁰ S. Park et al., Annotated normal CT data of the abdomen for deep learning: Challenges and strategies for implementation, Diagnostic and interventional imaging **101**, 35–44 (2020).
- ¹¹ H. Harvey and B. Glocker, A standardised approach for preparing imaging data for machine learning tasks in radiology, in *Artificial Intelligence in Medical Imaging*, pages 61–72, 2019.
- ¹² M. O. Gueld, M. Kohnen, D. Keysers, H. Schubert, B. B. Wein, J. Bredno, and T. M. Lehmann, Quality of DICOM header information for image categorization, in *Medical Imaging 2002: PACS and integrated medical information systems: design and evaluation*, volume 4685, pages 280–287, 2002.
- ¹³ C. Sun, S. Guo, H. Zhang, J. Li, M. Chen, S. Ma, L. Jin, X. Liu, X. Li, and X. Qian, Automatic segmentation of liver tumors from multiphase contrast-enhanced CT images based on FCNs, Artificial Intelligence in Medicine 83, 58–66 (2017).
- ¹⁴ B. Zhou, A. P. Harrison, J. Yao, C.-T. Cheng, J. Xiao, C.-H. Liao, and L. Lu, CT data curation for liver patients: phase recognition in dynamic contrast-enhanced CT, arXiv:1911.06395 [eess.IV], 2019.
- ¹⁵ Y. Tang et al., Contrast phase classification with a generative adversarial network, in Medical Imaging 2020: Image Processing, volume 11313, page 1131310, 2020.
- ¹⁶ S. Kalayci, F. Petralia, P. Wang, and Z. H. Gümüş, ProNetView-ccRCC: A web-based portal to interactively explore clear cell renal cell carcinoma proteogenomics networks, Proteomics **20**, 2000043 (2020).

- ¹⁷ P. Bilic et al., The liver tumor segmentation benchmark (LITS), arXiv preprint arXiv:1901.04056 (2019).
- ¹⁸ N. T. Nguyen, P. T. Truong, V. T. Ho, T. V. Nguyen, H. T. Pham, M. T. Nguyen, L. T. Dam, and H. Q. Nguyen, VinDr Lab: A Data Platform for Medical AI, https://github.com/vinbigdata-medical/vindr-lab, 2021.
- ¹⁹ K. He, X. Zhang, S. Ren, and J. Sun, Deep residual learning for image recognition, in *Proceedings of the IEEE Conference on Computer Vision and Pattern Recognition*, pages 770–778, 2016.
- ²⁰ S. Xie, R. Girshick, P. Dollár, Z. Tu, and K. He, Aggregated residual transformations for deep neural networks, in *Proceedings of the IEEE Conference on Computer Vision* and Pattern Recognition, pages 1492–1500, 2017.
- ²¹ M. Tan and Q. V. Le, EfficientNet: Rethinking model scaling for convolutional neural networks, in *The 36th International Conference on Machine Learning*, pages 6105–6114, 2019.
- ²² K. Han, Y. Wang, Q. Tian, J. Guo, C. Xu, and C. Xu, Ghostnet: More features from cheap operations, in *Proceedings of the IEEE/CVF Conference on Computer Vision and Pattern Recognition*, pages 1580–1589, 2020.
- ²³ Y. Tang, H. H. Lee, Y. Xu, O. Tang, Y. Chen, D. Gao, S. Han, R. Gao, C. Bermudez, M. R. Savona, R. G. Abramson, Y. Huo, and B. A. Landman, Contrast Phase Classification with a Generative Adversarial Network, arXiv:1911.06395 [eess.IV], 2019.
- ²⁴ D. P. Kingma and J. Ba, Adam: A method for stochastic optimization, arXiv preprint arXiv:1412.6980 (2014).
- ²⁵ I. Loshchilov and F. Hutter, SGDR: Stochastic gradient descent with warm restarts, arXiv preprint arXiv:1608.03983 (2016).
- ²⁶ J. Ma and D. Yarats, On the adequacy of untuned warmup for adaptive optimization, arXiv preprint arXiv:1910.04209 7 (2019).

- ²⁷ K. Guite, L. Hinshaw, and F. Lee, Computed tomography in abdominal imaging: how to gain maximum diagnostic information at the lowest radiation dose, in *Selected Topics* on Computed Tomography, IntechOpen, 2013.
- ²⁸ R. Therrien and S. Doyle, Role of training data variability on classifier performance and generalizability, in *Medical Imaging 2018: Digital Pathology*, volume 10581, page 1058109, 2018.
- ²⁹ X. Liang, D. Nguyen, and S. B. Jiang, Generalizability issues with deep learning models in medicine and their potential solutions: illustrated with cone-beam computed tomography (CBCT) to computed tomography (CT) image conversion, Machine Learning: Science and Technology 2, 015007 (2020).
- ³⁰ M. J. Willemink, W. A. Koszek, C. Hardell, J. Wu, D. Fleischmann, H. Harvey, L. R. Folio, R. M. Summers, D. L. Rubin, and M. P. Lungren, Preparing medical imaging data for machine learning, Radiology **295**, 4–15 (2020).
- ³¹ S. A. Nadeem, A. P. Comellas, E. A. Hoffman, and P. K. Saha, Generalizability of a deep learning airway segmentation algorithm to a blinded low-dose CT dataset, in *Medical Imaging 2021: Image Processing*, volume 11596, page 115963I, 2021.
- ³² Y. Ho and S. Wookey, The real-world-weight cross-entropy loss function: Modeling the costs of mislabeling, IEEE Access 8, 4806–4813 (2019).
- ³³ T. He, Z. Zhang, H. Zhang, Z. Zhang, J. Xie, and M. Li, Bag of tricks for image classification with convolutional neural networks, in *Proceedings of the IEEE/CVF Conference* on Computer Vision and Pattern Recognition, pages 558–567, 2019.
- ³⁴ Z. Yan, Y. Zhan, Z. Peng, S. Liao, Y. Shinagawa, S. Zhang, D. N. Metaxas, and X. S. Zhou, Multi-Instance Deep Learning: Discover Discriminative Local Anatomies for Bodypart Recognition, IEEE Transactions on Medical Imaging **35**, 1332–1343 (2016).
- ³⁵ J. Deng, W. Dong, R. Socher, L.-J. Li, K. Li, and L. Fei-Fei, Imagenet: A large-scale hierarchical image database, in *IEEE Conference on Computer Vision and Pattern Recognition*, pages 248–255, 2009.

VIII. Supplementary Materials

VIII.A. EfficientNet architecture

This section provides a detailed description of EfficientNet²¹, which is our main network architecture choice in this work. In 2019, Mingxing Tan *et al.* proposed EfficientNet²¹ that achieve state-of-the-art performance on top-1 accuracy on ImageNet³⁵ dataset by the time their model architecture was first released. In addition to the improvement of accuracy, the author also claimed to have significantly improved the model efficiency. One of the main contribution of Mingxing Tan $et \ al.^{21}$ was the compound scaling method demonstrated in Figure 9. Width simply means how wide the network is, in terms of the number of channels in a Conv layer. Wider networks can capture more fine-grained features, keeping the model small. However, the networks will saturate quickly with larger width as in-depth scaling. **Depth** means how many layers are stacked into the network. Scaling by depth dimension enables the model to capture richer and more complex features. Yet, as the network gets deeper, the performance will be affected by gradient vanishing. **Resolution** means the resolution of the input image to the network. The higher the resolution, the more features are captured during training. Nevertheless, this does not scale linearly, and quickly diminish with the larger image size. The proposed compound scaling is introduced to solve these problems. The method is further illustrated in the formula below.

> depth: $d = \alpha^{\phi}$ width: $w = \beta^{\phi}$ resolution: $r = \gamma^{\phi}$ s.t. $\alpha \cdot \beta^2 \cdot \gamma^2 \approx 2$ $\alpha \ge 1, \beta \ge 2, \gamma \ge 1$

where α , β , and γ are factors that can be determined using grid search. Here ϕ controls how many more resources are available for model scaling, whereas α , β , and γ specify how to distribute these extra resources to the network width, depth, and resolution. In addition to the novel scaling method, the authors introduced a baseline EfficientNet-B0, by doing a Neural Architecture Search that optimized both accuracy and floating-point operations per second (FLOPS). The architecture of the baseline is depicted in Table 8. The main building block of the network is the mobile inverted bottleneck MBConv added with squeeze-andexcitation optimization. By fixing α , β , γ and experiment with different values of ϕ , we get EfficientNet B1-B7.

This figure "Discussion.png" is available in "png" format from:

This figure "Evaluation.png" is available in "png" format from:

This figure "Pipeline.png" is available in "png" format from:

This figure "ROC.png" is available in "png" format from:

This figure "Random_sampling_CI.png" is available in "png" format from:

This figure "Slice_distribution_per_scan.png" is available in "png" format from:

This figure "confusion_matrix_img_level.jpg" is available in "jpg" format from:

This figure "data_stats.png" is available in "png" format from:

This figure "efficientNet.png" is available in "png" format from:

This figure "efficientNetFormula.png" is available in "png" format from:

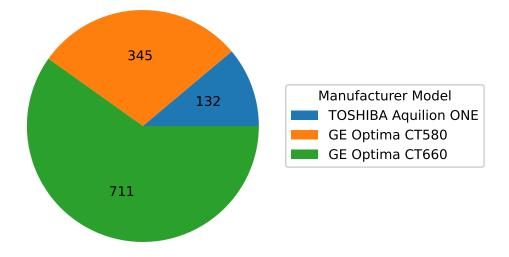

This figure "phases_visualization.png" is available in "png" format from:

This figure "scan_distribution_per_class.png" is available in "png" format from:

This figure "slice_distribution_per_class.png" is available in "png" format from: