

SEVERITY CLASSIFICATION IN CASES OF COLLAGEN VI-RELATED MYOPATHY WITH CONVOLUTIONAL NEURAL NETWORKS AND HANDCRAFTED TEXTURE FEATURES

Rafael Rodrigues¹ Susana Quijano-Roy² Robert-Yves Carlier² Antonio M. G. Pinheiro¹

¹ Instituto de Telecomunicações and Universidade da Beira Interior, Covilhã, Portugal

² APHP - Raymond Poincaré University Hospital, Garches, France

ABSTRACT

Magnetic Resonance Imaging (MRI) is a non-invasive tool for the clinical assessment of low-prevalence neuromuscular disorders. Automated diagnosis methods might reduce the need for biopsies and provide valuable information on disease follow-up. In this paper, three methods are proposed to classify target muscles in Collagen VI-related myopathy cases, based on their degree of involvement, notably a Convolutional Neural Network, a Fully Connected Network to classify texture features, and a hybrid method combining the two feature sets. The proposed methods were evaluated on axial T1-weighted Turbo Spin-Echo MRI from 26 subjects, including Ullrich Congenital Muscular Dystrophy or Bethlem Myopathy patients at different evolution stages. The best results were obtained with the hybrid model, resulting in a global accuracy of 93.8%, and F-scores of 0.99, 0.82, and 0.95, for healthy, mild and moderate/severe cases, respectively.

Index Terms— Collagen VI-related myopathy, MRI, Computer-aided diagnosis, Texture analysis, Convolutional Neural Networks

1. INTRODUCTION

Neuromuscular diseases (NMD) comprise a wide range of individually rare disorders, with several different causes and phenotypes [1, 2]. Ullrich Congenital Muscular Dystrophy (UCMD) is an inherited early-onset disorder, caused by mutations in the Collagen VI (COL6) genes, and is recognized as the most severe form of COL6-related myopathy. Bethlem Myopathy corresponds to a milder form, which typically has a later onset [3]. The observed symptoms include generalized muscle weakness and hypotonia, joint contractures, distal joint hyperlaxity and scoliosis. Motor development is often delayed, and walking ability might be lost or never acquired, in the most severe forms. Also in more severe cases, patients may end up developing spinal deformities and life-threatening respiratory insufficiency [4, 5].

Research funded by FCT/MCTES, under the project UIDB/EEA/50008/2020 and the project CENTRO-01-0145-FEDER-000019 - C4 Cloud Computing Competence Centre. Author R. Rodrigues would also like to thank Fundação para a Ciência e a Tecnologia (FCT/MCTES) for funding this research, under the doctoral grant SFRH/BD/130858/2017.

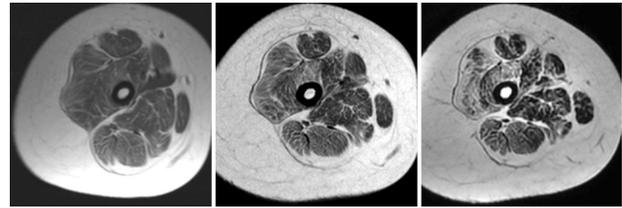

Fig. 1: Progression of COL6 myopathy in T1w MRI exams of an ambulatory young female affected with UCMD, at ages 5, 12 and 19 (from left to right).

The muscle involvement pattern is similar across the COL6 myopathy spectrum, albeit with varying degrees of severity [1], [3]. The appearance of a striped pattern, with alternating bands of hypointensity (i.e., preserved muscle) and hyperintensity (i.e., fat/connective tissue), is common in T1-weighted (T1w) Magnetic Resonance Imaging (MRI) [4]. In the thigh, muscle involvement is typically diffuse, with some common patterns in T1w MRI, such as an hyperintensity rim appearing in the *Vastus lateralis* and central hyperintensity (“target”) in the *Rectus femoris* [3].

MRI provides a reliable and non-invasive clinical outcome measure for the diagnosis and monitoring of NMD [3, 2]. In specialized centers, it may be possible to assess the course of the myopathy using muscle MRI (Fig. 1), helped by standardized scoring forms of signal and volume changes [2]. Texture analysis of MRI scans has shown a great potential in the development of computer-aided diagnosis (CAD) methods for NMD that might ultimately help reducing the need for biopsies, which are currently widely used in diagnosis and clinical follow-up of patients. However, developing CAD methods for these diseases is still a very challenging field, particularly due to their individual rareness [6, 2]. In this paper, we propose the use of Convolutional Neural Networks (CNN) to classify different stages of muscle involvement, on T1w Turbo Spin-Echo (TSE) MRI scans of UCMD and Bethlem Myopathy patients. Moreover, we also test this classification with a set of handcrafted texture features, classified using a Fully Connected Network (FCN), and a hybrid model combining both approaches.

2. RELATED WORK

Texture features such as intensity histogram statistics, the Gray-Level Co-occurrence Matrix (GLCM), the Run Length Matrix (RLM), Local Binary Patterns, and Wavelet-based features have been used in a few studies [7, 8, 9, 10, 11] towards the development of CAD methods for muscle diseases using MRI, particularly the Duchenne Muscle Dystrophy (DMD) and Golden Retriever Muscle Dystrophy (GRMD), which is considered to be highly similar to DMD [6].

More recently, Cai *et al.* [12] used different CNN architectures (ResNet and VGG) to automatically assess the progression of DMD and Congenital Muscular Dystrophy on Chemical Shift-Based Water-Fat Separation MRI. The authors also introduced an improved class activation mapping (ICAM), which increased the mean accuracy of the best performing CNN (ResNet18) up to 91.7%. Yang *et al.* [13] adopted a ResNet-50 model to diagnose dystrophinopathies on thigh muscle MRI, with an accuracy of 91%. The authors also tested other CNN architectures, such as VGG-19, Inception-V3 and two DenseNet models, with a lowest reported accuracy of 87% (VGG-19).

Very few research has been published so far, regarding CAD methods for COL6-related myopathy. Bazaga *et al.* [5] proposed the first CAD method, which relies on a CNN to classify image patches, extracted from confocal microscopy images of fibroblast cultures. A majority voting algorithm is applied to obtain a global decision on a given input image. The method achieved an accuracy of 95%. Recently, the authors of this paper assessed the effectiveness of several texture features in describing the level of muscle involvement on T1w Turbo Spin-Echo MRI [14]. Feature selection was performed using SVM Recursive Feature Elimination (SVM-RFE) [15]. The proposed method yielded accuracy values above 90% for 3 of the 4 studied muscles.

3. METHODS

3.1. MRI data and patch extraction

A group of 26 subjects, with ages ranging from 5 to 36 years old were examined using a 1.5T MRI scanner (Philips Medical Systems, Eindhoven, The Netherlands), at the Medical Imaging Department of the Raymond-Poincaré University Hospital (Garches, France). UCMD or Bethlem Myopathy was diagnosed on 17 subjects, while the remaining 9 showed no perceivable signs of myopathy in the MR scans.

In this research, we selected slices of whole body muscle MRI performed in the same center with the same magnet system and technical protocol [4]. We used axial images of both thighs from T1w Turbo Spin-Echo (TSE) MRI scans, with TR/TE = 631/16ms and slice thickness = 6mm. A different amount of slices was selected from each subject (6 to 12), to maximize the cross-sectional area of target muscles.

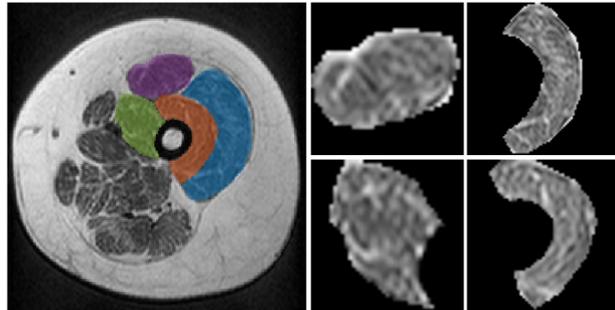

Fig. 2: Left: Segmentation of *Quadriceps femoris* muscles in MRI of the thigh. Right: extracted patches containing the segmented muscles.

The *Quadriceps femoris* muscles, i.e., *Vastus lateralis*, *Vastus medialis*, *Vastus intermedius* and *Rectus femoris*, were manually segmented in all selected images (Fig. 2). The data was annotated at muscle level by experts, according to a 4-level scale proposed in [16, 3] (healthy or without symptoms, mild, moderate and severe). In the context of this work, these were grouped into a 3-level scale - healthy, mild, and moderate/severe.

The original T1w TSE dataset includes 196 images. Considering the two thighs, 392 regions of interest (ROI) were defined for each target muscle, yielding a total of 1568 ROI. These were extracted as image patches, by cropping the grayscale MRI using the respective segmentation bounding boxes. (Fig. 2), and the pixels outside the segmented muscle were set to 0. In terms of size of the original patches, it ranged from 11x11 to 105x105. However, the vast majority of the patches were above 30x30. They were resized to 96x96, which was chosen as input size of the *ConvNet* model described in the next section. This input size was set to promote a balance between avoiding texture distortions from resizing as much as possible, as well as to allow a reasonable depth for feature extraction in the *ConvNet*.

3.2. CNN model architecture

For the classification of the disease severity in each segmented muscle, we implemented a *ConvNet* encoder, consisting of sequential blocks with a 2D Convolutional layer and a 2x2 Max Pooling layer. The size of the spatial kernels is progressively smaller (7x7, 5x5 and 3x3). To further reduce the length of the encoded feature vector, a layer of 1x1 convolutions was added at the end. All convolutional layers used *padding*, so that the height and width of their output matched those of the input tensor ('same' *padding*). The classification part consisted of a FCN, with two layers of 512 nodes, both with 20% dropout to prevent *overfitting*, and a 3-node output layer. The ReLU activation function was used in every convolutional and dense layer, with the exception of the output layer, which used a *softmax* activation function.

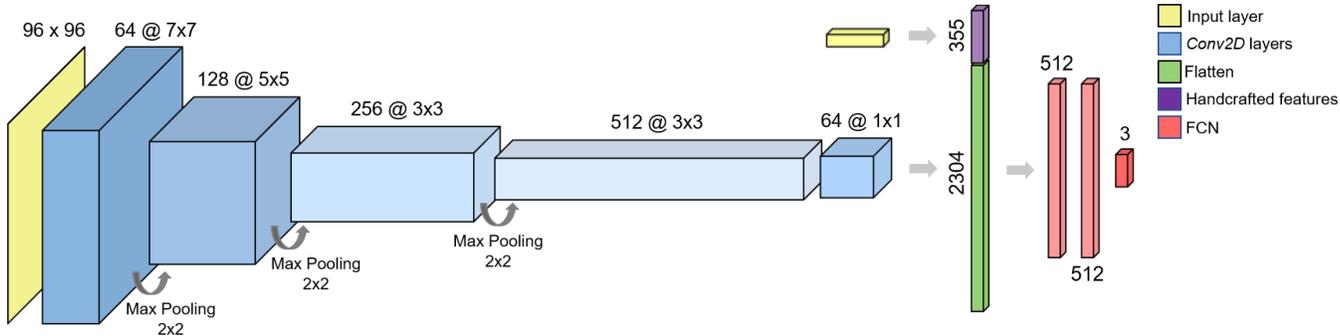

Fig. 3: Architecture of the hybrid classification model. For the *ConvNet* model, the architecture is similar, except for the concatenation of the 355 texture features (top-right).

Table 1: Performance results of the tested models. Precision, recall, and F-score is reported with respect to each class, whereas the reported accuracy refers to the overall classification accuracy.

Model	Healthy			Mild			Moderate/Severe			Accuracy
	Precision	Recall	F-score	Precision	Recall	F-score	Precision	Recall	F-score	
<i>ConvNet</i>	0.96	0.95	0.96	0.73	0.80	0.76	0.95	0.93	0.94	91.3%
Texture features	0.98	0.98	0.98	0.73	0.75	0.74	0.93	0.92	0.92	90.8%
Hybrid model	0.98	0.99	0.99	0.82	0.82	0.82	0.95	0.94	0.95	93.8%

3.3. Handcrafted texture features

As a follow-up to the study presented in [14], we tested the classification of 355 ROI-based handcrafted texture features, obtained from the original images (i.e., without image resizing), using a FCN classifier. These include statistic measures based on the intensity and gradient histograms [17], GLCM and RLM-based features [11], features from the image autoregressive (AR) model [17], energy Wavelet transform [10], and statistics from the Gabor response magnitude images [18].

These texture features were computed using the *MaZda* software [17], with the exception of Gabor-based features, which were extracted using MATLAB R2020b. The FCN classifier included two densely connected layers of 256 nodes, using ReLU activation, and a similar 3-node output layer with *softmax* activation.

3.4. Hybrid model

Finally, a hybrid classifier was also tested, that combines the handcrafted texture features and the flattened output of the *ConvNet* into a single tensor. In this case, the FCN architecture was the same as in the *ConvNet* experiment. The parameters for the convolutional encoding part, which had been trained beforehand in each fold were stored, and loaded for the corresponding test subset. The *ConvNet* encoded features of the hybrid model were computed without further training, whereas the parameters of the FCN classifier were fully trained in this experiment. Fig. 3 shows the full architecture diagram of this hybrid model.

3.5. Model training and evaluation

A leave-one-out cross-validation was set at subject level for model training and evaluation, in order to maximize the number of samples in the training subset. Given the label imbalance within the dataset, class weights were computed in each fold, using the *compute_class_weights* function of the *scikit-learn Python* library, with the weight for each label (w_l) defined as $w_l = N / (L \times n_l)$, where N is the total number of samples, L is the total number of labels, and n_l is the number of samples belonging to label l . The weights were passed as an argument to the fitting algorithm model, thus assigning a higher importance to samples of the least represented classes.

To address the issue of poor network generalization that might arise from a relatively small dataset, we implemented a data augmentation scheme. At each iteration the images were transformed through the random application of horizontal flipping, horizontal translation within a range of [-10%, 10%] of the image width, rotation within a range of [-0.2, 0.2] $\times 2\pi$, and contrast adjustment with a contrast factor (c_f) within a range of [0.8, 1.2]. The pixel values x are adjusted according to $c_f(x - \bar{x}) + \bar{x}$, where \bar{x} represents the mean of the pixel values. The grayscale input images were also normalized to the [0, 1] range.

The proposed models were implemented using the Keras API, with a Tensorflow backend, and optimized using the Adam algorithm for 100 epochs, with a batch size of 25. The learning rate was initially set at 10^{-3} , with a step-wise decay of 0.1 at every 20 epochs. We also implemented L2 weight

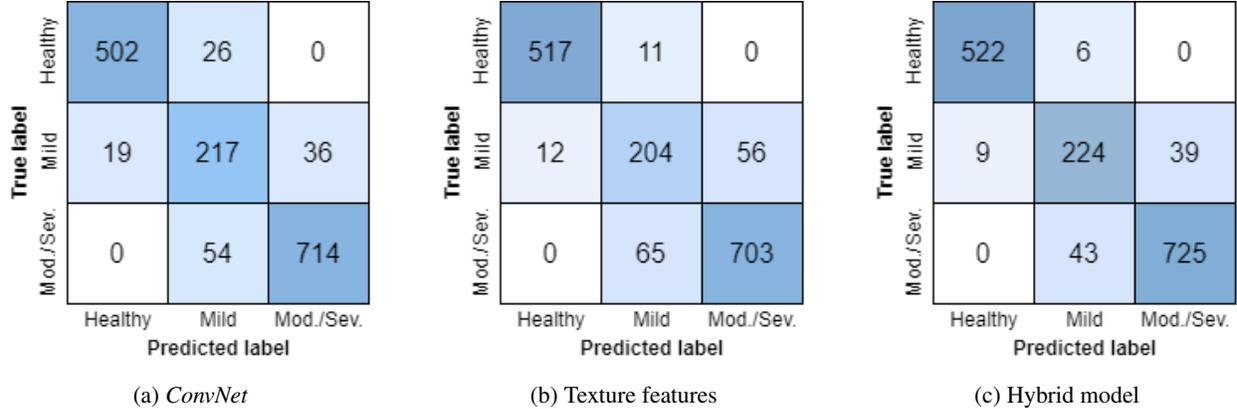

Fig. 4: Confusion matrices summarizing the results of leave-one-out cross-validation with the tested models.

Table 2: Performance results for individual muscles: overall accuracy and average F-score considering the three classes.

Model	<i>Vastus lateralis</i>		<i>Vastus intermedius</i>		<i>Vastus medialis</i>		<i>Rectus femoris</i>	
	Accuracy	F-score	Accuracy	F-score	Accuracy	F-score	Accuracy	F-score
<i>ConvNet</i>	94.6%	0.92	93.4%	0.89	83.9%	0.80	93.6%	0.93
Texture features	89.3%	0.84	96.4%	0.94	85.0%	0.82	94.1%	0.93
Hybrid model	94.4%	0.91	97.0%	0.94	87.5%	0.85	96.4%	0.96

regularization with $\alpha = 0.01$, to help reducing the probability of *overfitting*.

4. RESULTS AND DISCUSSION

Table 1 shows performance measures of the three tested models (i.e., precision, recall, and F-score) considering each severity grade, as well as the global accuracy. The hybrid model achieves better results, with a higher global classification accuracy of 93.8%, mainly due to the better classification of mild cases. A comparison between the *ConvNet* and the texture features classifier shows that the first performed better with the mild and moderate/severe cases (Fig. 4a), while the second improved the correct identification of healthy cases (Fig. 4b). All models performed well in separating healthy from affected cases, even between healthy and mild, which shows good potential for the early detection of myopathy without biopsy. From the confusion matrices in Fig. 4, we may conclude that misclassifications occurred only between adjacent classes, i.e., healthy/mild or mild/moderate-severe. This suggests the potential of using the proposed approaches in follow-up studies, e.g., in monitoring treatment outcome with reduced invasiveness.

Considering only results for each muscle, which are summarized in Table 2, the *Vastus medialis* led to the worst overall results, and particularly in mild cases with 32 misclassifications (*ConvNet*), 31 (texture features), and 26 (hybrid model), out of 80 samples. Most errors were mild samples classified as moderate/severe, but a few cases of mild classi-

fied as healthy also occurred (7 with *ConvNet* and 1 with the other two methods). These results are in line with those obtained in [14], where the *Vastus medialis* also led to the the worst results (recall = 0.77 / precision = 0.72) considering the three classes. Fewer misclassifications of mild cases occurred in other muscles, with either model (maximum of 15 with the texture features for the *Rectus femoris*). However, the smaller number of samples, when compared with the healthy and moderate/severe classes, accentuates the weight of these errors in the performance measures.

This study differs from [14], as samples from all muscles were combined in model training, with the intention of working towards a more generalized and automated solution. Nonetheless, likewise many others deep learning-based solutions, the lack of training data is very likely to be a relevant constraint to the improvement of these results.

5. CONCLUSIONS AND FUTURE WORK

The proposed models have shown potential to assist radiologists in performing non-invasive diagnosis and follow-up of patients with COL6-related myopathies, as well as other NMD. Because these diseases are fortunately rare, it is even more important to find solutions that provide an accurate classification with reduced amounts of data.

In future research efforts, it will be essential to test this approach with an increased number of different muscles, towards enabling fully automated whole body myopathy screenings, combined with a muscle segmentation method.

6. REFERENCES

- [1] L Ten Dam, Anneke Jelly van der Kooi, C Verhamme, MP Wattjes, and M de Visser, “Muscle imaging in inherited and acquired muscle diseases,” *Eur. J. Neurol.*, vol. 23, no. 4, pp. 688–703, 2016.
- [2] Susana Quijano-Roy and Robert Yves Carlier, “Neuroimaging in non-dystrophic myopathies,” in *Clinical Neuroradiology: The ESNR Textbook*, Frederik Barkhof, Hans Rolf Jäger, Majda M. Thurnher, and Àlex Rovira, Eds., pp. 2145–2183. Springer International Publishing, 2019.
- [3] Eugenio Mercuri, Anne Lampe, Joanna Allsop, Ravi Knight, Marika Pane, Maria Kinali, Carsten Bonnemann, Kevin Flanigan, Ilaria Lapini, Kate Bushby, et al., “Muscle MRI in Ullrich congenital muscular dystrophy and Bethlem myopathy,” *Neuromuscular Disorders*, vol. 15, no. 4, pp. 303–310, 2005.
- [4] Susana Quijano-Roy, Daniela Avila-Smirnow, Robert Y Carlier, and WB-MRI Muscle Study Group, “Whole body muscle MRI protocol: pattern recognition in early onset NM disorders,” *Neuromuscul. Disord.*, vol. 22, pp. S68–S84, 2012.
- [5] Adrian Bazaga, Mònica Roldán, Carmen Badosa, Cecilia Jiménez-Mallebrera, and Josep M Porta, “A Convolutional Neural Network for the automatic diagnosis of collagen VI-related muscular dystrophies,” *Appl. Soft Comput.*, vol. 85, pp. 105772, 2019.
- [6] Jacques D De Certaines et al., “Application of texture analysis to muscle MRI: 1-What kind of information should be expected from texture analysis?,” *EPJ Non-linear Biomed. Phys.*, vol. 3, no. 1, pp. 1–14, 2015.
- [7] S Herlidou, Y Rolland, JY Bansard, E Le Rumeur, and JD De Certaines, “Comparison of automated and visual texture analysis in MRI: characterization of normal and diseased skeletal muscle,” *Magn Reson Imaging*, vol. 17, no. 9, pp. 1393–1397, 1999.
- [8] Zheng Fan et al., “Characteristics of magnetic resonance imaging biomarkers in a natural history study of Golden Retriever Muscular Dystrophy,” *Neuromuscul. Disord.*, vol. 24, no. 2, pp. 178–191, 2014.
- [9] Dorota Duda, Marek Kretowski, Noura Azzabou, and D Jacques, “MRI texture analysis for differentiation between healthy and golden retriever muscular dystrophy dogs at different phases of disease evolution,” in *IFIP Int. Conf. Comput. Inf. Syst. Ind. Manage.* Springer, 2015, pp. 255–266.
- [10] Ming-Huan Zhang, Jun-Shan Ma, Ying Shen, and Ying Chen, “Optimal classification for the diagnosis of Duchenne Muscular Dystrophy images using Support Vector Machines,” *Int. J. Comput. Assist. Radiol. Surg.*, vol. 11, no. 9, pp. 1755–1763, 2016.
- [11] Aydin Eresen, Lejla Alic, Sharla M Birch, Wade Friedeck, John F Griffin IV, Joe N Kornegay, and Jim X Ji, “Texture as an imaging biomarker for disease severity in Golden Retriever Muscular Dystrophy,” *Muscle & Nerve*, vol. 59, no. 3, pp. 380–386, 2019.
- [12] Jinzheng Cai, Fuyong Xing, Abhinandan Batra, Fuyun Liu, Glenn A Walter, Krista Vandendorpe, and Lin Yang, “Texture analysis for muscular dystrophy classification in MRI with improved class activation mapping,” *Pattern Recognit.*, vol. 86, pp. 368–375, 2019.
- [13] Mei Yang, Yiming Zheng, Zhiying Xie, Zhaoxia Wang, Jiangxi Xiao, Jue Zhang, and Yun Yuan, “A deep learning model for diagnosing dystrophinopathies on thigh muscle MRI images,” *BMC Neurology*, vol. 21, no. 1, pp. 1–9, 2021.
- [14] Rafael Rodrigues, Marta Gómez-García de la Banda, Mickael Tordjman, David Gómez-Andrés, Susana Quijano-Roy, Robert-Yves Carlier, and Antonio MG Pinheiro, “Texture Analysis Of T1-weighted Turbo Spin-Echo MRI for the diagnosis and follow-up of Collagen VI-related Myopathy,” in *2021 IEEE 18th International Symposium on Biomedical Imaging (ISBI)*. IEEE, 2021, pp. 1274–1278.
- [15] Isabelle Guyon, Jason Weston, Stephen Barnhill, and Vladimir Vapnik, “Gene selection for cancer classification using Support Vector Machines,” *Machine Learning*, vol. 46, pp. 389–422, 2002.
- [16] Antti E Lamminen, “Magnetic resonance imaging of primary skeletal muscle diseases: patterns of distribution and severity of involvement,” *The British Journal of Radiology*, vol. 63, no. 756, pp. 946–950, 1990.
- [17] Piotr M Szczypiński, Michał Strzelecki, Andrzej Materka, and Artur Klepaczko, “MaZda — a software package for image texture analysis,” *Comput. Methods Programs Biomed.*, vol. 94, no. 1, pp. 66–76, 2009.
- [18] Yakun Zhang, Weijun Li, Liping Zhang, Xin Ning, Linjun Sun, and Yaxuan Lu, “Adaptive learning Gabor filter for finger-vein recognition,” *IEEE Access*, vol. 7, pp. 159821–159830, 2019.