Deep Learning Based HPV Status Prediction for Oropharyngeal Cancer Patients

D.M. Lang^{1, 2, 3}, J.C. Peeken^{1, 2, 4}, S.E. Combs^{1, 2, 4}, J.J. Wilkens^{2, 3}, and S. Bartzsch^{1, 2}

¹Institute of Radiation Medicine, Helmholtz Zentrum München, Munich, Germany ²Department of Radiation Oncology, School of Medicine and Klinikum rechts der

Isar, Technical University of Munich (TUM), Munich, Germany ³Physics Department, Technical University of Munich, Garching, Germany

⁴Deutsches Konsortium für Translationale Krebsforschung (DKTK), Partner Site Munich

{daniel.lang, jan.peeken, stephanie.combs, wilkens, stefan.bartzsch}@tum.de

Abstract

Infection with the human papillomavirus (HPV) has been identified as major risk factor for oropharyngeal cancer (OPC). HPV-related OPCs have been shown to be more radiosensitive and to have a reduced risk for cancer related death. Hence, histological determination of HPV status of cancer patients depicts an essential diagnostic factor.

We investigated the ability of deep learning models for imaging based HPV status detection. To overcome the problem of small medical datasets we used a transfer learning approach. A 3D convolutional network pretrained on sports video clips was fine tuned such that full 3D information in the CT images could be exploited.

The video pre-trained model was able to differentiate HPV-positive from HPV-negative cases with an area under the receiver operating characteristic curve (AUC) of 0.81 for an external test set. In comparison to a 3D convolutional neural network (CNN) trained from scratch and a 2D architecture pre-trained on ImageNet the video pre-trained model performed best.

Deep learning models are capable of CT image based HPV status determination. Video based pre-training has the ability to improve training for 3D medical data but further studies for verification are needed.

Keywords: HPV Status - Oropharyngeal Cancer - Deep Learning - Transfer Learning - Machine Learning

1 Introduction

Tumor response to radiation therapy depends on multiple factors, such as histology, tumor stage, or molecular aberrations. The increasing availability of diagnostic biological and imaging data in radiation oncology opens new perspectives to personalize treatment and thereby improve treatment outcome. Machine learning techniques in combination with high-dimensional personalized "-omics" datasets have been shown to be powerful tools for prognostic and predictive assessment of therapeutic efficacy [1]–[3]. Radiomics refers to the extraction of information from radiological images by applying hand-crafted filters on preselected regions of interest [4]. Segal *et al.* [5] demonstrated that features in radiological images can be used to reconstruct the majority of the tumor genetic profile. Radiomics data successfully predicted overall survival [6], [7], metastases development [8], [9] or histological properties [10], [11] and may be used as decision support system in clinical practice.

Although radiomics has proven its potential in medical image analysis, deep learning was shown to be clearly superior in most other computer vision tasks. Deep learning features an end-to-end training without the need to design handcrafted filters. However, training requires considerably larger patient numbers than typically available in clinical applications. Large 3D-data poses another challenge on the application of deep learning in medical image analysis.

In this work, we investigate deep learning on diagnostic CT-images as a tool to attribute oropharyngeal cancer (OPC) to a human papillomavirus virus (HPV) driven oncogenesis. HPV has been identified oncogenic for several cancer sites [12]. Chronic HPV infections may also lead to OPC development [13]. While smoking and alcohol consumption, two well established risk factors for OPC, have notably declined in North America and Northern Europe [14], infections with HPV have increased and lead to growing incidence rates of OPC [12]. Plummer *et al.* [15] estimated in 2016 that around 31 % of OPC cases globally are caused by HPV. However, OPC patients with a positive HPV status show a 74 % reduced risk of cancer related death [16] and HPV-positive tumors are more radiosensitive than HPV-negative tumors. Hence, determination of the HPV status has become an essential diagnostic factor and dose de-escalation studies, such as the ECOG 1308 trial [17], seek to reduce therapy induced side effects for HPV-positive OPC patients.

Different histological methods exist to determine the HPV status. Most frequently used is the detection of HPV induced overexpression of $p16^{INK4a}$ by immunohistochemistry with a reported sensitivity of >90% and a specificity of >80% [18], [19]. Non-invasive determination of the HPV status based on routinely acquired radiological imaging may simplify the diagnostic process and reduce costs.

Radiomics approaches to determine the HPV status achieved areas under the receiver operating characteristic curve (AUC) of about 70 % to 80 %, when tested on external data sets [20], [21]. Fujima *et al.* [22] trained a 2D convolutional neuronal network (CNN) on FDG-PET images to classify HPV status in OPC patients and achieved an AUC of 83 % using a transfer learning approach based on natural images from the ImageNet database [23]. But, they did not test their data on an external cohort and excluded images containing severe motion artifacts and tumors with diameter sizes below 1.5 cm. Our study was based on 4 different publicly available data sets of the TCIA archive [24]. Transfer learning facilitated deep learning on the relatively small data set size on a CNN derived from the C3D classification network [25], with weights pre-training on the Sports-1M data set [23]. Hussein *et al.* [26] used C3D to initialize a multi-task learning approach for lung nodule risk stratification. However, their network depended on additional information such as tumor sphericity and texture while we trained our network in a simple end-to-end fashion.

2 Material and Methods

2.1 Data

Head and neck cancer collections OPC-Radiomics [27], [28], HNSCC [29], [30], Head-Neck-PET-CT [31], [32] and Head-Neck-Radiomics-HN1 [33], [34] of the publicly accessible TCIA archive [24] were mined for appropriate cases. Inclusion criteria were: oropharyngeal subtype, existence of a pre-treatment CT image with respective segmentation of the gross tumor volume (GTV) and detected HPV status. Only the center point of the GTV was used to cut the images to smaller size, i.e. no exact delineation of the tumor was needed. In total this led to 850 individual oropharyngeal cancer patients (Table 1).

	training set		validation set	test set
	OPC	HNSCC	HN PET-CT	HN1
Patients	412	263	90	80
HPV: pos/neg	290/122	223/40	71/19	23/57
HPV status				
Age				
pos	58.81 (52.00-64.75)	57.87 (52.00-64.00)	62.32 (58.00-66.00)	57.52 (52.00-62.50)
neg	64.82 (58.00-72.75)	60.02(54.50-67.25)	59.11 (49.50-69.50)	60.91 (56.00-66.00)
Sex: Female/Male				
pos	47/243	32/191	14/56	5/18
neg	34/88	15/25	4/15	12/45
T-stage: T1/T2/T3/T4				
pos	46/93/94/57	60/93/41/29	10/37/15/9	4/8/9/8
neg	9/35/43/35	6/12/12/10	3/4/8/4	9/16/9/23
N-stage: N0/N1/N2/N3				
pos	33/22/215/20	19/30/170/4	11/10/47/3	6/2/15/0
neg	36/16/62/8	5/2/31/2	2/1/13/3	14/10/31/2
Tumor size $[cm^3]$				
pos	29.35 (10.52-37.78)	11.78(3.94-14.04)	34.63(14.91-41.77)	23.00 (10.83-34.29)
neg	36.99 (15.72-45.35)	23.57 (5.80-22.85)	35.09 (17.32-47.82)	40.19(11.77-54.42)
transversal voxel spacing [mm]	0.97 (0.98-0.98)	0.59(0.49 - 0.51)	1.06(0.98-1.17)	0.98(0.98-0.98)
longitudinal voxel spacing [mm]	2.00 (2.00-2.00)	1.53(1.00-2.50)	2.89(3.00-3.27)	2.99(3.00-3.00)
manufacturer				
GE Med. Sys.	272	238	45	0
Toshiba	138	3	0	0
Philips	2	12	45	0
CMS Inc.	0	0	0	43
Siemens	0	4	0	37
other	0	6	0	0

Table 1: Patient information for the different cohorts. Continuous variables are represented by mean values and ranges by $(q_{25} - q_{75})$, with q_{25} and q_{75} being the 25^{th} and 75^{th} percentiles, respectively.

To ensure generalizability to images from institutions and scanners not seen during training, testing on external data is inevitable in a medical setting [35]. Hence, for training, validation and testing independent data sets were employed. The OPC-Radiomics and HNSCC data sets were combined and used as a training set, since these two cohorts contained the most cases. Due to its variety in cases with data coming from 4 different institutions Head-Neck-PET-CT was employed for validation. The validation set is used for selection of the final model weights, a versatile validation set therefore supports selection of a model applicable to a broad kind of settings. The Head-Neck-Radiomics-HN1 data set was used as test set.

The OPC-Radiomics and Head-Neck-Radiomics-HN1 data sets provided the HPV status tested by immunohistochemical (IHC) based p16 staining. A combination of p16 IHC and/or HPV DNA in situ hybridization was used in the HNSCC data. For Head-Neck-PET-CT testing methods were not reported.

We resampled all CT images to an isotropic voxel size of $1mm^3$. Voxel values, given in Hounsfield units, were cropped at -250 HU and 250 HU and linearly rescaled to integer values ranging from 0 to 255.

2.2 Deep Neural Network

Transfer learning is commonly used to overcome the problem of small data set sizes. A widely applied approach uses the ImageNet data set [23], consisting of natural images, for pre-training. However, CT images are 3 dimensional and therefore pre-training should be performed on 3 dimensional data. We tested the capability of video data based pre-training defining the time axis as the 3^{rd} dimension.

To avoid long training times and obtain a reproducible starting point we used the already trained video classification network C3D [25], [36] as pre-trained base line model. C3D processes video input in a simple 3D convolutional manner, i.e. all three input dimensions are handled in the same way. Convolutional layers are followed by Max-Pooling layers ending with three densely connected layers and a softmax activation layer. C3D was trained to predict labels for video clips of the Sport-1M data set [37] which contains 1.1 million videos of sport activities belonging to one of 487 categories. For training, 16 image frames per video clip with a size of 112×112 were used, i.e. input dimension was given by $16 \times 112 \times 112 \times 3$.

All densely connected layers were removed from the network and weights of all convolutional layers were frozen during training. New, randomly initialized, densely connected layers were then added after the last convolutional layer, resulting in a single output neuron followed by a sigmoid activation layer. All dense layers were followed by a ReLU activation layer and a dropout layer. The best model consisted of two dense layers with size 1024 and 64, with a dropout rate of 0.35 and 0.25, respectively (Figure 1a).

Weighted binary cross entropy was chosen as loss function with the weights set such that both classes contributed equally. The Adam optimizer was used with a learning rate of 10^{-4} and the batch size was 16.

As input a single image of size $112 \times 112 \times 48$ was cut from each of the CT scans and then rearranged to fulfill the input requirements, i.e. 3 consecutive layers were fed to the color channels resulting in information about 16 of those combined layers in longitudinal direction. The data augmentation techniques applied included: flipping on the coronal and the sagittal plane, rotation by a multiple of 90° and shifting of the GTV center point by a value between 0 and 7 pixels in both directions of the transverse plane.

For comparison, we also trained a 3D convolutional network from scratch, i.e. with all weights randomly initialized, and a 2D network pre-trained on ImageNet.

The general architecture of the model trained from scratch followed that of C3D net. Only the size of the network was reduced to avoid overfitting. To do so, Max-Pooling was applied after every convolutional layer, except for the second but last one and also dropout was already applied in the last convolutional layer. The final model consisted of convolutional layers with feature map sizes of 16, 32, 32, 64, 128, 128 followed by densely connected layers of size 256 and 128 (Figure 1b). Dropout rate for the last convolutional layer and the two dense layers was 0.25. All convolutional kernels were chosen to be of size $3 \times 3 \times 3$. In order to not merge the signal in the time dimension too early the C3D model used a kernel and stride of size $2 \times 2 \times 1$ in the very first Max-Pooling layer. We followed this approach to account for the smaller input size in longitudinal dimension. All other Max-Pooling kernels were of size $2 \times 2 \times 2$ with a stride of the same shape. Input images were cut from the CT scans in exactly the same way as before except for the rearrangement of layers, i.e. input size was $112 \times 112 \times 48$. Data augmentation was applied as before and also the optimizer and learning rate stayed the same.

For the 2D model the VGG16 architecture of [38], pre-trained on ImageNet, was chosen. One image was cut from each CT scan in the exact same way as for the 3D model trained from scratch. For training, the images were split into 16 slices of size $112 \times 112 \times 3$ to fit the networks input dimensions, i.e. three consecutive slices were fed to the color channels of the network. During testing, the overall prediction score was constructed by calculation of the mean value for all of those 16 slices. All dense layers were removed from the model and replaced by randomly initialized layers. Dense layers were again followed by ReLU activations and dropout layers to finally end in one single output neuron with a sigmoid activation function. Weights of all convolutional layers were again kept fix. The best performing model had a size of 512 followed by 64, with a dropout rate of 0.5 and 0.25, respectively (Figure 1c). Data augmentation was performed as before.

3 Results

All models were trained for 200 epochs. Weights of the epoch with the best performing loss were chosen for the respective final model. Due to the relative small size of our test and validation sets, we chose to train each model with the

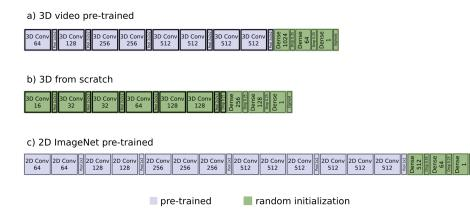

Figure 1: The convolutional neural networks. With a) the network pre-training on the video data of the 1M Sports data set. All convolutional layers (Conv) were kept fix while the fully connected layers (Dense) were replace by randomly initialized ones. b) shows the CNN trained with all layers randomly initialized. Network size was reduced in comparison to a), Max-Pooling (Pool) was applied earlier and dropout (Drop) was already used in the last convolutional layer. c) the 2D architecture, pre-trained on ImageNet. As base line model VGG16 was used, all convolutional layers were kept fix, dense layers were replaced and randomly initialized.

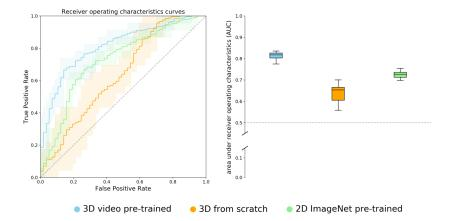

Figure 2: Combined receiver operating characteristics (ROC) plots and AUC score box plots of the test set for the three different models. The ROC plots represent the mean curve of the ten times that models were trained, the shad-owed area are represents the minimal and maximal curves. Boxes represent lower and upper quartiles, whiskers minimal and maximal values. Median (min, max) AUC score for the video pre-trained model was given by 0.82 (0.77, 0.84). The 3D network trained from scratch and the 3D ImageNet pre-trained model reached an AUC score of 0.65 (0.56, 0.70) and 0.73 (0.70, 0.75), respectively.

same hyper-parameter settings 10 times and report mean results.

The 3D video pre-trained model achieved the highest validation AUC with a mean (min, max) value of 0.73 (0.69, 0.77) and a corresponding training AUC of 0.95 (0.90, 0.98). The 3D network trained from scratch reached a slightly less validation AUC of 0.71 (0.67, 0.74), training AUC was given by 0.83 (0.66, 0.92). Results for the 2D network pre-trained on ImageNet were given by 0.62 (0.58, 0.64) for validation and 0.78 (0.76, 0.79) for training.

Receiver operating characteristics (ROC) results on the test set can be seen in Figure 2. The test AUC for the video based network was given by 0.81 (0.77, 0.84), for the 3D network trained from scratch and the pre-trained 2D network test AUCs were given by 0.64 (0.56, 0.70) and 0.73 (0.70, 0.75), respectively.

Sensitivity, specificity, positive and negative predicted values (PPV and NPV respectively) and the F_1 score, given by the harmonic mean of precision and recall, were computed for a threshold value of 0.50 in the output layer. Test set results are shown in Table 2.

	3D video pre-trained	3D from scratch	2D ImageNet pre-trained
AUC	0.81 (0.02)	0.64(0.05)	0.73(0.02)
sensitivity	0.75 (0.06)	0.67(0.12)	0.84(0.07)
specificity	0.72(0.09)	0.49(0.09)	0.40(0.13)
PPV	0.53(0.07)	0.35(0.03)	0.37(0.04)
NPV	0.88(0.02)	0.79(0.05)	0.87(0.03)
F_1 score	0.62(0.02)	0.45 (0.05)	0.51 (0.03)

Table 2: Test results for the three different models. Scores represent mean (std) values for the ten times each model was trained.

4 Discussion

From the three networks trained the video pre-trained C3D model performed best with a test AUC score showing clear superiority over the two other models.

We associate the success of pre-training with two factors. First of all, transfer learning is counteracting the problem of small data set sizes by injection of knowledge prior to the actual learning task. General benefit of natural imaging based pre-training for the medical domain has been challenged by Raghu *et al.* [39], accounting improvements only to application of over-parametrized models. However, our training data set involved just a few hundred cases, making even training of small networks difficult. We therefore accredit the model improvement, in our case, to actual transferred knowledge between the two domains. Second, transfer learning improves generalization. Different studies have shown that radiomic feature values are affected by CT scanners and scanning protocols [40]–[43]. Convolutional neural networks are sensitive to such domain shifts [44], [45]. Hendrycks *et al.* [46] showed that transfer learning can improve model robustness, which leads to better validation and testing results.

Additionally, we recognize improved performance of the 3D approach over the 2D approach. Our results suggest that the third dimension contains essential information for HPV classification.

When tested on an external data set radiomic models reached AUC scores ranging between 0.70 and 0.82 [20], [21]. A crucial difference between radiomics and deep learning lies within the input information. Radiomic methods apply filters on a predefined region of interest, typically the GTV, for feature generation. HPV-positive OPCs, however, are known to be associated with regions outside the tumor volume, e.g. cystic lymph nodes [47], [48]. Therefore, radiomic approaches usually ignore important parts of the image. Deep learning on the other hand does not require the delineation of the tumor volume, leading to an advantage in HPV prediction.

Our work has proven the capability of deep learning models to predict patients HPV status based on CT images from different institutions. For clinical application further studies are required. This involves the implementation of more diverse training data to investigate the impact on model generalizability. Furthermore, the effect of data quality has to be examined. Head and neck CT images are generally prone to artifacts, Leijenaar *et al.* [49] analyzed a subset of the OPC-Radiomics collection and found that 49% of all cases contained visible artifacts. They showed that involvement of artifacts plays a major role for HPV status prediction by training a radiomics model which achieved AUC scores ranging between 0.70 and 0.80 depending on the inclusion of cases with artifacts in the training and test cohorts [50].

The 8th edition of the American Joint Committee of Cancer (AJCC) staging manual defined HPV-positive OPCs as a independent entity and recommended testing by immunohistochemical staining of p16, a surrogate marker of HPV [51]. However, p16 overexpression is not exclusively linked to a ongoing carcinogenesis caused by a HPV infection, leading to a low specificity of p16 testing with up to 20% of OPC p16-positive cases being HPV-negative [52]. Tests with higher specificity exist but are technically challenging. The current gold standard test of E6/E7 mRNA detection by PCR remains labor-intensive and, hence, relatively expensive. [53], [54]. A imaging based tests on the other hand is easily applicable, non-invasive and also features time efficiency and low cost. In order to improve total sensitivity and specificity it can also be used in combination with other testing methods.

5 Conclusion

It was demonstrated that convolutional neural networks are able to classify the HPV status of oropharyngeal cancer patients based on CT images from different cohorts. The sports video clip based transfer learning approach performed best in comparison to two other CNN models. Video based pre-training has the potential to improve deep learning on 3D medical data, but further studies are needed for verification.

References

- [1] J. Coates, L. Souhami, and I. El Naqa, "Big data analytics for prostate radiotherapy," *Frontiers in oncology*, vol. 6, p. 149, 2016.
- [2] I. El Naqa, S. L. Kerns, J. Coates, Y. Luo, C. Speers, C. M. West, B. S. Rosenstein, and R. K. Ten Haken, "Radiogenomics and radiotherapy response modeling," *Physics in Medicine & Biology*, vol. 62, no. 16, R179, 2017.
- [3] V. Kumar, Y. Gu, S. Basu, A. Berglund, S. A. Eschrich, M. B. Schabath, K. Forster, H. J. Aerts, A. Dekker, D. Fenstermacher, *et al.*, "Radiomics: the process and the challenges," *Magnetic resonance imaging*, vol. 30, no. 9, pp. 1234–1248, 2012.
- [4] J. C. Peeken, B. Wiestler, and S. E. Combs, "Image-Guided Radiooncology: The Potential of Radiomics in Clinical Application," in *Molecular Imaging in Oncology*, Springer, 2020, pp. 773–794.
- [5] E. Segal, C. B. Sirlin, C. Ooi, A. S. Adler, J. Gollub, X. Chen, B. K. Chan, G. R. Matcuk, C. T. Barry, H. Y. Chang, *et al.*, "Decoding global gene expression programs in liver cancer by noninvasive imaging," *Nature biotechnology*, vol. 25, no. 6, pp. 675–680, 2007.
- [6] X. Fave, L. Zhang, J. Yang, D. Mackin, P. Balter, D. Gomez, D. Followill, A. K. Jones, F. Stingo, Z. Liao, *et al.*, "Delta-radiomics features for the prediction of patient outcomes in non-small cell lung cancer," *Scientific reports*, vol. 7, no. 1, pp. 1–11, 2017.
- [7] M. B. Spraker, L. S. Wootton, D. S. Hippe, K. C. Ball, J. C. Peeken, M. W. Macomber, T. R. Chapman, M. N. Hoff, E. Y. Kim, S. M. Pollack, *et al.*, "MRI radiomic features are independently associated with overall survival in soft tissue sarcoma," *Advances in radiation oncology*, vol. 4, no. 2, pp. 413–421, 2019.
- [8] E. Huynh, T. P. Coroller, V. Narayan, V. Agrawal, Y. Hou, J. Romano, I. Franco, R. H. Mak, and H. J. Aerts, "CT-based radiomic analysis of stereotactic body radiation therapy patients with lung cancer," *Radiotherapy and Oncology*, vol. 120, no. 2, pp. 258–266, 2016.
- [9] J. C. Peeken, M. Bernhofer, M. B. Spraker, D. Pfeiffer, M. Devecka, A. Thamer, M. A. Shouman, A. Ott, F. Nüsslin, N. A. Mayr, *et al.*, "CT-based radiomic features predict tumor grading and have prognostic value in patients with soft tissue sarcomas treated with neoadjuvant radiation therapy," *Radiotherapy and Oncology*, vol. 135, pp. 187–196, 2019.
- [10] J. C. Peeken, M. B. Spraker, C. Knebel, H. Dapper, D. Pfeiffer, M. Devecka, A. Thamer, M. A. Shouman, A. Ott, R. von Eisenhart-Rothe, *et al.*, "Tumor grading of soft tissue sarcomas using MRI-based radiomics," *EBioMedicine*, vol. 48, pp. 332–340, 2019.

- [11] J. C. Peeken, M. A. Shouman, M. Kroenke, I. Rauscher, T. Maurer, J. E. Gschwend, M. Eiber, and S. E. Combs, "A CT-based radiomics model to detect prostate cancer lymph node metastases in PSMA radioguided surgery patients," *European Journal of Nuclear Medicine and Molecular Imaging*, pp. 1–10, 2020.
- [12] W. IARC, "IARC monographs on the evaluation of carcinogenic risks to humans," WHO Press, vol. 90, p. 124, 2007.
- [13] J. Mork, A. K. Lie, E. Glattre, S. Clark, G. Hallmans, E. Jellum, P. Koskela, B. Møller, E. Pukkala, J. T. Schiller, et al., "Human papillomavirus infection as a risk factor for squamous-cell carcinoma of the head and neck," New England Journal of Medicine, vol. 344, no. 15, pp. 1125– 1131, 2001.
- [14] M. Ng, M. K. Freeman, T. D. Fleming, M. Robinson, L. Dwyer-Lindgren, B. Thomson, A. Wollum, E. Sanman, S. Wulf, A. D. Lopez, *et al.*, "Smoking prevalence and cigarette consumption in 187 countries, 1980-2012," *Jama*, vol. 311, no. 2, pp. 183–192, 2014.
- [15] M. Plummer, C. de Martel, J. Vignat, J. Ferlay, F. Bray, and S. Franceschi, "Global burden of cancers attributable to infections in 2012: a synthetic analysis," *The Lancet Global Health*, vol. 4, no. 9, e609–e616, 2016.
- [16] M. L. Gillison, W. M. Koch, R. B. Capone, M. Spafford, W. H. Westra, L. Wu, M. L. Zahurak, R. W. Daniel, M. Viglione, D. E. Symer, et al., "Evidence for a causal association between human papillomavirus and a subset of head and neck cancers," *Journal of the National Cancer Institute*, vol. 92, no. 9, pp. 709–720, 2000.
- [17] S. Marur, S. Li, A. J. Cmelak, M. L. Gillison, W. J. Zhao, R. L. Ferris, W. H. Westra, J. Gilbert, J. E. Bauman, L. I. Wagner, et al., "E1308: phase II trial of induction chemotherapy followed by reduced-dose radiation and weekly cetuximab in patients with HPV-associated resectable squamous cell carcinoma of the oropharynx—ECOG-ACRIN Cancer Research Group," Journal of Clinical Oncology, vol. 35, no. 5, p. 490, 2017.
- [18] A. G. Schache, T. Liloglou, J. M. Risk, A. Filia, T. M. Jones, J. Sheard, J. A. Woolgar, T. R. Helliwell, A. Triantafyllou, M. Robinson, *et al.*, "Evaluation of human papilloma virus diagnostic testing in oropharyngeal squamous cell carcinoma: sensitivity, specificity, and prognostic discrimination," *Clinical Cancer Research*, vol. 17, no. 19, pp. 6262–6271, 2011.
- [19] R. C. Jordan, M. W. Lingen, B. Perez-Ordonez, X. He, R. Pickard, M. Koluder, B. Jiang, P. Wakely, W. Xiao, and M. L. Gillison, "Validation of methods for oropharyngeal cancer HPV status determination in United States cooperative group trials," *The American journal of surgical pathology*, vol. 36, no. 7, p. 945, 2012.

- [20] M. Bogowicz, A. Jochems, T. M. Deist, S. Tanadini-Lang, S. H. Huang, B. Chan, J. N. Waldron, S. Bratman, B. O'Sullivan, O. Riesterer, et al., "Privacy-preserving distributed learning of radiomics to predict overall survival and HPV status in head and neck cancer," *Scientific reports*, vol. 10, no. 1, pp. 1–10, 2020.
- [21] C. Huang, M. Cintra, K. Brennan, M. Zhou, A. D. Colevas, N. Fischbein, S. Zhu, and O. Gevaert, "Development and validation of radiomic signatures of head and neck squamous cell carcinoma molecular features and subtypes," *EBioMedicine*, vol. 45, pp. 70–80, 2019.
- [22] N. Fujima, V. C. Andreu-Arasa, S. K. Meibom, G. A. Mercier, M. T. Truong, and O. Sakai, "Prediction of the human papillomavirus status in patients with oropharyngeal squamous cell carcinoma by FDG-PET imaging dataset using deep learning analysis: A hypothesis-generating study," *European Journal of Radiology*, p. 108 936, 2020.
- [23] O. Russakovsky, J. Deng, H. Su, J. Krause, S. Satheesh, S. Ma, Z. Huang, A. Karpathy, A. Khosla, M. Bernstein, A. C. Berg, and L. Fei-Fei, "ImageNet Large Scale Visual Recognition Challenge," *International Journal* of Computer Vision (IJCV), vol. 115, no. 3, pp. 211–252, 2015.
- [24] K. Clark, B. Vendt, K. Smith, J. Freymann, J. Kirby, P. Koppel, S. Moore, S. Phillips, D. Maffitt, M. Pringle, et al., "The Cancer Imaging Archive (TCIA): maintaining and operating a public information repository," *Journal of digital imaging*, vol. 26, no. 6, pp. 1045–1057, 2013.
- [25] D. Tran, L. Bourdev, R. Fergus, L. Torresani, and M. Paluri, "Learning Spatiotemporal Features With 3D Convolutional Networks," in *The IEEE International Conference on Computer Vision (ICCV)*, Dec. 2015.
- [26] S. Hussein, K. Cao, Q. Song, and U. Bagci, "Risk Stratification of Lung Nodules Using 3D CNN-Based Multi-task Learning," *Information Pro*cessing in Medical Imaging, pp. 249–260, 2017, ISSN: 1611-3349. [Online]. Available: http://dx.doi.org/10.1007/978-3-319-59050-9_20.
- [27] J. Kwan, J. Su, S. Huang, L. Ghoraie, W. Xu, B. Chan, K. Yip, M. Giuliani, A. Bayley, J. Kim, A. Hope, J. Ringash, J. Cho, A. McNiven, A. Hansen, D. Goldstein, J. de Almeida, H. Aerts, J. Waldron, B. Haibe-Kains, B. O'Sullivan, S. Bratman, and F. Liu. (2019). "Data from Radiomic Biomarkers to Refine Risk Models for Distant Metastasis in Oropharyngeal Carcinoma." The Cancer Imaging Archive, [Online]. Available: https://doi.org/10.7937/tcia.2019.8dho2gls.
- [28] J. Y. Y. Kwan, J. Su, S. H. Huang, L. S. Ghoraie, W. Xu, B. Chan, K. W. Yip, M. Giuliani, A. Bayley, J. Kim, et al., "Radiomic biomarkers to refine risk models for distant metastasis in HPV-related oropharyngeal carcinoma," *International Journal of Radiation Oncology* Biology* Physics*, vol. 102, no. 4, pp. 1107–1116, 2018.

- [29] H. Elhalawani, A. White, J. Zafereo, A. Wong, J. Berends, S. AboHashem, B. Williams, J. Aymard, A. Kanwar, S. Perni, S. Mulder, C. Rock, A. Grossberg, A. Mohamed, G. Gunn, S. Frank, D. Rosenthal, A. Garden, and F. CD. (20178). "Radiomics outcome prediction in Oropharyngeal cancer [Dataset]." The Cancer Imaging Archive, [Online]. Available: https: //doi.org/10.7937/tcia.2020.2vx6-fy46.
- [30] A. J. Grossberg, A. S. Mohamed, H. Elhalawani, W. C. Bennett, K. E. Smith, T. S. Nolan, B. Williams, S. Chamchod, J. Heukelom, M. E. Kantor, *et al.*, "Imaging and clinical data archive for head and neck squamous cell carcinoma patients treated with radiotherapy," *Scientific data*, vol. 5, p. 180 173, 2018.
- [31] V. Martin, K.-R. Emily, P. Léo Jean, L. Xavier, F. Christophe, K. Nader, N.-T. Phuc Félix, W. Chang-Shu, and K. Sultanem. (2017). "Data from Head-Neck-PET-CT." The Cancer Imaging Archive, [Online]. Available: https://doi.org/10.7937/K9/TCIA.2017.80je5q00.
- [32] M. Vallieres, E. Kay-Rivest, L. J. Perrin, X. Liem, C. Furstoss, H. J. Aerts, N. Khaouam, P. F. Nguyen-Tan, C.-S. Wang, K. Sultanem, et al., "Radiomics strategies for risk assessment of tumour failure in head-and-neck cancer," *Scientific reports*, vol. 7, no. 1, pp. 1–14, 2017.
- [33] L. Wee and A. Dekker. (2019). "Data from Head-Neck-Radiomics-HN1." The Cancer Imaging Archive, [Online]. Available: https://doi.org/10. 7937/tcia.2019.8kap372n.
- [34] H. J. Aerts, E. R. Velazquez, R. T. Leijenaar, C. Parmar, P. Grossmann, S. Carvalho, J. Bussink, R. Monshouwer, B. Haibe-Kains, D. Rietveld, et al., "Decoding tumour phenotype by noninvasive imaging using a quantitative radiomics approach," *Nature communications*, vol. 5, no. 1, pp. 1–9, 2014.
- [35] S. H. Park and K. Han, "Methodologic guide for evaluating clinical performance and effect of artificial intelligence technology for medical diagnosis and prediction," *Radiology*, vol. 286, no. 3, pp. 800–809, 2018.
- [36] D. Tran, L. Bourdev, R. Fergus, L. Torresani, and M. Paluri, C3D: Generic Features for Video Analysis. [Online]. Available: http://vlg.cs.dartmouth. edu/c3d/.
- [37] A. Karpathy, G. Toderici, S. Shetty, T. Leung, R. Sukthankar, and L. Fei-Fei, "Large-scale video classification with convolutional neural networks," in 2014 IEEE Conference on Computer Vision and Pattern Recognition, 2014, pp. 1725–1732.
- [38] K. Simonyan and A. Zisserman, Very Deep Convolutional Networks for Large-Scale Image Recognition, 2014.
- [39] M. Raghu, C. Zhang, J. Kleinberg, and S. Bengio, "Transfusion: Understanding transfer learning for medical imaging," in Advances in neural information processing systems, 2019, pp. 3347–3357.

- [40] L. Lu, R. C. Ehmke, L. H. Schwartz, and B. Zhao, "Assessing agreement between radiomic features computed for multiple CT imaging settings," *PloS one*, vol. 11, no. 12, e0166550, 2016.
- [41] B. Zhao, Y. Tan, W. Y. Tsai, L. H. Schwartz, and L. Lu, "Exploring variability in CT characterization of tumors: a preliminary phantom study," *Translational oncology*, vol. 7, no. 1, pp. 88–93, 2014.
- [42] R. T. Larue, J. E. van Timmeren, E. E. de Jong, G. Feliciani, R. T. Leijenaar, W. M. Schreurs, M. N. Sosef, F. H. Raat, F. H. van der Zande, M. Das, *et al.*, "Influence of gray level discretization on radiomic feature stability for different CT scanners, tube currents and slice thicknesses: a comprehensive phantom study," *Acta oncologica*, vol. 56, no. 11, pp. 1544–1553, 2017.
- [43] R. B. Ger, S. Zhou, P.-C. M. Chi, H. J. Lee, R. R. Layman, A. K. Jones, D. L. Goff, C. D. Fuller, R. M. Howell, H. Li, *et al.*, "Comprehensive investigation on controlling for CT imaging variabilities in radiomics studies," *Scientific reports*, vol. 8, no. 1, pp. 1–14, 2018.
- [44] D. Hendrycks and T. Dietterich, Benchmarking Neural Network Robustness to Common Corruptions and Perturbations, 2019.
- [45] A. Kurakin, I. Goodfellow, and S. Bengio, Adversarial examples in the physical world, 2016.
- [46] D. Hendrycks, K. Lee, and M. Mazeika, "Using Pre-Training Can Improve Model Robustness and Uncertainty," in *International Conference on Machine Learning*, 2019, pp. 2712–2721.
- [47] D. Goldenberg, S. Begum, W. H. Westra, Z. Khan, J. Sciubba, S. I. Pai, J. A. Califano, R. P. Tufano, and W. M. Koch, "Cystic lymph node metastasis in patients with head and neck cancer: an HPV-associated phenomenon," *Head & Neck: Journal for the Sciences and Specialties of the Head and Neck*, vol. 30, no. 7, pp. 898–903, 2008.
- [48] S. Begum, M. L. Gillison, M. A. Ansari-Lari, K. Shah, and W. H. Westra, "Detection of human papillomavirus in cervical lymph nodes: a highly effective strategy for localizing site of tumor origin," *Clinical Cancer Research*, vol. 9, no. 17, pp. 6469–6475, 2003.
- [49] R. T. Leijenaar, S. Carvalho, F. J. Hoebers, H. J. Aerts, W. J. Van Elmpt, S. H. Huang, B. Chan, J. N. Waldron, B. O'sullivan, and P. Lambin, "External validation of a prognostic CT-based radiomic signature in oropharyngeal squamous cell carcinoma," *Acta oncologica*, vol. 54, no. 9, pp. 1423–1429, 2015.
- [50] R. T. Leijenaar, M. Bogowicz, A. Jochems, F. J. Hoebers, F. W. Wesseling, S. H. Huang, B. Chan, J. N. Waldron, B. O'Sullivan, D. Rietveld, et al., "Development and validation of a radiomic signature to predict HPV (p16) status from standard CT imaging: a multicenter study," *The British* journal of radiology, vol. 91, no. 1086, p. 20170498, 2018.

- [51] W. M. Lydiatt, S. G. Patel, B. O'Sullivan, M. S. Brandwein, J. A. Ridge, J. C. Migliacci, A. M. Loomis, and J. P. Shah, "Head and neck cancers—major changes in the American Joint Committee on cancer eighth edition cancer staging manual," *CA: a cancer journal for clinicians*, vol. 67, no. 2, pp. 122–137, 2017.
- [52] B. Wasylyk, J. Abecassis, and A. C. Jung, "Identification of clinically relevant HPV-related HNSCC: in p16 should we trust?" Oral oncology, vol. 49, no. 10, e33–7, 2013.
- [53] W. H. Westra, "Detection of human papillomavirus (HPV) in clinical samples: evolving methods and strategies for the accurate determination of HPV status of head and neck carcinomas," *Oral oncology*, vol. 50, no. 9, pp. 771–779, 2014.
- [54] A. Qureishi, T. Mawby, L. Fraser, K. A. Shah, H. Møller, and S. Winter, "Current and future techniques for human papilloma virus (HPV) testing in oropharyngeal squamous cell carcinoma," *European Archives of Oto-Rhino-Laryngology*, vol. 274, no. 7, pp. 2675–2683, 2017.