# MOSMEDDATA: CHEST CT SCANS WITH COVID-19 RELATED FINDINGS DATASET

S.P. Morozov, A.E. Andreychenko, N.A. Pavlov, A.V. Vladzymyrskyy, N.V. Ledikhova, V.A. Gombolevskiy, I.A. Blokhin, P.B. Gelezhe, A.V. Gonchar, V.Yu. Chernina

Research and Practical Clinical Center of Diagnostics and Telemedicine Technologies, Department of Health Care of Moscow, Russian Federation<sup>1</sup>

## Abstract

This dataset contains anonymised human lung computed tomography (CT) scans with COVID-19 related findings, as well as without such findings. A small subset of studies has been annotated with binary pixel masks depicting regions of interests (ground-glass opacifications and consolidations). CT scans were obtained between 1st of March, 2020 and 25th of April, 2020, and provided by municipal hospitals in Moscow, Russia. Permanent link: https://mosmed.ai/datasets/covid19\_1110. This dataset is licensed under a Creative Commons Attribution-NonCommercial-NoDerivs 3.0 Unported (CC BY-NC-ND 3.0) License.

**Key words:** artificial intelligence, COVID-19, machine learning, dataset, CT, chest, imaging

#### Background

During the COVID-19 pandemic, most countries faced a tremendous increase in the healthcare burden. This situation calls for the most careful use of financial and human resources than ever before. Unfortunately, the preventive measures put in place in medical facilities are not always enough to avoid deaths of medical workers. The loss of trained specialists in emergency care, radiology, etc., is especially concerning. Computed tomography is considered a key tool to diagnose and evaluate the progression of COVID-19. The CT studies are performed in the outpatient setting and target patients with acute respiratory symptoms, and those with established diagnosis and mild disease progression who are able to recover in their homes (under supervision via telemedicine). Inpatient facilities use CT for initial and differential diagnostic assessment, evaluation of disease progression, and determining, whether the patient should be admitted to the intensive care unit or discharged [1,3,4].

The ever-increasing use of CT translates to an immense burden on the health system. For example, in Moscow, the chain of municipal outpatient CT centers perform about 90 studies per 1 CT scanner per day (the record holder scanner performed 163 studies during one day).

To standardize and streamline clinical decision-making the experts developed a classification model that grades the severity of lung tissue abnormalities observed on CT images along with other symptoms (see Table).

Increased burnout and high risk of occupational death among healthcare workers call for automation of the reading process, which will improve productivity and minimize errors [8]. Preliminary figures indicate the AI algorithms have sufficient accuracy for the diagnostic evaluation of COVID-19 (responsiveness – 90%, specificity – 96%, AUC – 0.96, overall accuracy 76.37-98.26) [6,9].

#### Dataset

Data were obtained between 1st of March, 2020 and 25th of April, 2020, and provided by municipal hospitals in Moscow, Russia. This dataset contains anonymised human lung computed tomography (CT) scans with COVID-19 related findings (CT1-CT4), as well as without such findings (CT0) (fig.).

<sup>&</sup>lt;sup>1</sup> Correspondence: <u>morozov@npcmr.ru</u>. Research and Practical Clinical Center of Diagnostics and Telemedicine Technologies, Department of Health Care of Moscow, 28-1, ul. Srednyaya Kalitnikovskaya, Moscow 109029, Russia. <u>http://www.mosmed.ai</u>.

There are 1110 studies in dataset. Population: 1110 persons, males – 42%, females – 56%, other/unknown – 2%; age from 18 to 97 years, median – 47 years. As a first step, all studies (n=1110) were distributed into 5 categories according to classification (table). Number of cases by category: CT-0 - 254 (22,8%), CT-1 - 254

684 (61,6%), CT-2 - 125 (11,3%), CT-3 - 45 (4,1%), CT-4 - 2 (0,2%). Secondly, every study has been saved in NifTI format and archived into Gzip archive. During this process only every 10-th image (Instance) was preserved in the final study file.

Table Classification	of the game with of laws	tigano almonaliti og mille	COVID-19 and routing rules
Table, Classification	OF THE SEVERITY OF THRE	' HISSIAE ADHOFMALLILES WILK	COVID-19 and routing rules
200101000000000000000000000000000000000			

Severity	СТ	<b>Clinical Data</b>	Decision
Zero	<b>CT-0</b> Not consistent with pneumonia (including COVID-19).	_	Inform the attending physician. Refer to a specialist.
Mild	<b>CT-1</b> Ground glass opacities. Pulmonary parenchymal involvement =<25% OR absence CT signs in typical clinical manifestations and relevant epidemiological history.	A. t <sup>0</sup> <38.0 <sup>0</sup> C B. RR <20/min C. SpO <sub>2</sub> >95%	Follow-up at home using telemedicine technologies (mandatory telemonitoring)
Moderate	<b>CT-2</b> Ground glass opacities. Pulmonary parenchymal involvement 25-50%.	A. t <sup>0</sup> >38.5 <sup>o</sup> C B. RR 20-30/min C. SpO <sub>2</sub> 95%	Follow-up at home by a primary care physician
Severe	<b>CT-3</b> Ground glass opacities. Pulmonary consolidation. Pulmonary parenchymal involvement 50-75%. Lung involvement increased in 24–48 hours by 50% in respiratory impairment per follow-up studies.	One or more signs on the background of fever: A. $t^0 > 38,5^0C$ B. RR $\ge 30/min$ C. SpO <sub>2</sub> $\le 95\%$ D. Partial pressure of oxygen (PaO <sub>2</sub> )/ Fraction of inspired oxygen (FiO <sub>2</sub> ) $\le 300$ mmHg (1 mmHg=0,133 kPa)	Immediate admission to a COVID- specialized hospital. In a hospital setting: immediate transfer to the intensive care and resuscitation unit. Emergency computed tomography (if not done before).
Critical	<b>CT-4</b> Diffuse ground glass opacities with consolidations and reticular changes. Hydrothorax (bilateral, more on the left). Pulmonary parenchymal involvement >=75%.	Signs of shock, multiple organ failure, respiratory failure.	Emergency medical care. Immediate admission to a specialized hospital for patients diagnosed with COVID-19. In a hospital setting: immediate transfer to the intensive care and resuscitation unit. Emergency computed tomography (if not done before and when patient status allows for it).

A small subset of studies (n=50) has been annotated by the experts of Research and Practical Clinical Center for Diagnostics and Telemedicine Technologies of the Moscow Health Care Department. During the annotation for every given image ground-glass opacifications and regions of consolidation

were selected as positive (white) pixels on the corresponding binary pixel mask. The resulting masks have been saved in NIfTI format and then transformed into Gzip archives. The MedSeg® web-based annotation software has been used for creating binary masks (© 2020 Artificial Intelligence AS).

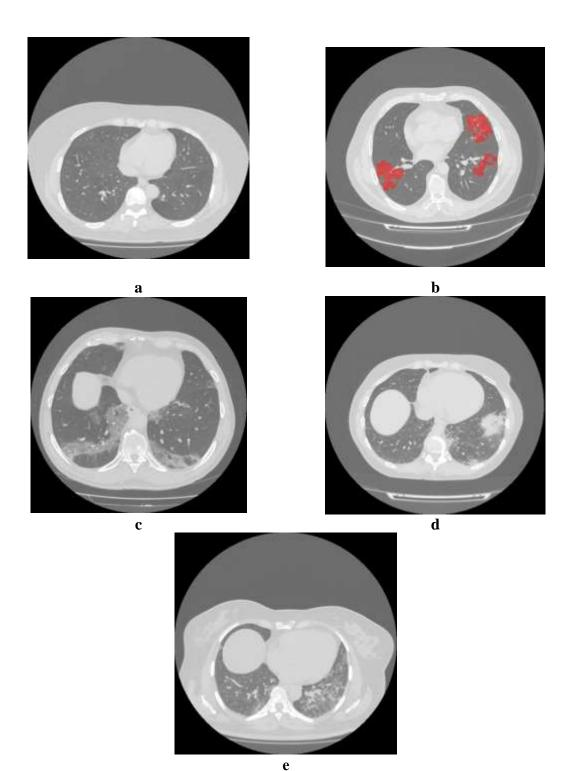

Fig. Examples of images: a - CT-0, b - CT-1 (overlay: binary mask), c - CT-2, d - CT-3, e - CT-4

### Value

The dataset is intended for education, calibration, and independent assessment of the AI (computer vision) algorithms [7].

To help combating COVID-19 the AI (computer vision) algorithms will allow:

1. Triaging patients in outpatient facilities to secure rapid and consistent routing (incl. based on the CT0-4 criteria)

2. Prioritizing studies that contain signs of COVID-19 in the worklist

3. Performing a rapid and high-quality assessment of abnormal changes by comparing several studies

4. Minimizing the risks of errors and missed abnormalities.

At the moment, there is a wide range of publicly available COVID-19 datasets [2,5]. However, this should not be viewed as an obstacle for the following reasons:

1. Development of algorithms requires large volumes of high-quality clinical data that is representative of real-world patient populations

2. The algorithms must be verified with new data, i.e. new datasets that were not used

during the learning and calibration phases. The more data are available in the open sources, the better for the developers

3. The available datasets are relatively small and rarely present additional information, such as tags and/or binary masks for the regions of interest (ROI).

Permanentlink:https://mosmed.ai/datasets/covid19\_1110.Thisdataset is licensed under a Creative CommonsAttribution-NonCommercial-NoDerivs3.0Unported (CC BY-NC-ND 3.0)License.

#### References

1. Ai T, Yang Z, Hou H, et al. Correlation of Chest CT and RT-PCR Testing in Coronavirus Disease 2019 (COVID-19) in China: A Report of 1014 Cases [published online ahead of print, 2020 Feb 26]. Radiology. 2020;200642. doi:10.1148/radiol.2020200642.

2. Cohen JP, Morrison P, Dao L. COVID-19 Image Data Collection. arXiv:2003.11597v1.

Handbook of COVID-19 Prevention and Treatment. Ed. by T. Liang. Zhejiang University School of Medicine. 2020.
68 p.

4. Huang Z, Zhao S, Li Z, et al. The Battle Against Coronavirus Disease 2019 (COVID-19): Emergency Management and Infection Control in a Radiology Department [published online ahead of print, 2020 Mar 24]. J Am Coll Radiol. 2020;S1546-1440(20)30285-4. doi:10.1016/j.jacr.2020.03.011.

5. Jun M, Cheng G, Yixin W et al. COVID-19 CT Lung and Infection Segmentation Dataset.2020.Verson 1.0.DOI: 10.5281/zenodo.3757476.

6. Li L, Qin L, Xu Z, et al. Artificial Intelligence Distinguishes COVID-19 from Community Acquired Pneumonia on Chest CT [published online ahead of print, 2020 Mar 19]. Radiology. 2020;200905. doi:10.1148/radiol.2020200905.

7. Morozov S.P., Vladzymyrskyy A.V., Klyashtornyy V.G., Andreychenko A.E., Kulberg N.S., Gombolevsky V.A., Sergunova K.A. Clinical acceptance of software based on artificial intelligence technologies (radiology). In: "Best practices in medical imaging". Moscow. 2019. Issue 57. 45 p.

8. Morozov S, Guseva E, Ledikhova N, Vladzymyrskyy A, Safronov D. Telemedicine-based system for quality management and peer review in radiology. Insights Imaging. 2018;9(3):337-341. doi:10.1007/s13244-018-0629-y.

9. Ucar F, Korkmaz D. COVIDiagnosis-Net: Deep Bayes-SqueezeNet based diagnosis of the coronavirus disease 2019 (COVID-19) from X-ray images [published online ahead of print, 2020 Apr 23]. Med Hypotheses. 2020;140:109761. doi:10.1016/j.mehy.2020.109761.