Analysis of Scoliosis From Spinal X-Ray Images

Abdullah-Al-Zubaer Imran^{1,2}, Chao Huang², Hui Tang², Wei Fan², Kenneth M.C. Cheung³, Michael To³,

Zhen Qian², and Demetri Terzopoulos^{1,4}

¹University of California, Los Angeles, California, USA ²Tencent Hippocrates Research Lab, Palo Alto, California, USA ³The University of Hong Kong, Hong Kong, China ⁴VoxelCloud, Inc., Los Angeles, California, USA

arXiv:2004.06887v1 [eess.IV] 15 Apr 2020

Abstract—Scoliosis is a congenital disease in which the spine is deformed from its normal shape. Measurement of scoliosis requires labeling and identification of vertebrae in the spine. Spine radiographs are the most cost-effective and accessible modality for imaging the spine. Reliable and accurate vertebrae segmentation in spine radiographs is crucial in image-guided spinal assessment, disease diagnosis, and treatment planning. Conventional assessments rely on tedious and time-consuming manual measurement, which is subject to inter-observer variability. A fully automatic method that can accurately identify and segment the associated vertebrae is unavailable in the literature. Leveraging a carefully-adjusted U-Net model with progressive side outputs, we propose an end-to-end segmentation model that provides a fully automatic and reliable segmentation of the vertebrae associated with scoliosis measurement. Our experimental results from a set of anterior-posterior spine X-Ray images indicate that our model, which achieves an average Dice score of 0.993, promises to be an effective tool in the identification and labeling of spinal vertebrae, eventually helping doctors in the reliable estimation of scoliosis. Moreover, estimation of Cobb angles from the segmented vertebrae further demonstrates the effectiveness of our model.

Index Terms—scoliosis, spine X-Ray, Cobb angle, vertebrae segmentation, progressive U-Net.

I. INTRODUCTION

Scoliosis is an abnormal condition defined by spinal curvature towards the left or right. Early detection is key and, when accurate, it can lead to better treatment planning [1]. Radiography (X-Ray) is the preferred imaging technique for clinical analysis and measurement of scoliosis as it is highly available, inexpensive, and yields quick results. Conventional spine image analysis tasks involve tedious manual labor with hand-crafted feature extraction for the measurement of scoliosis. Cobb angle, the standard quantification of scoliosis is estimated by calculating the angle between the two tangents of the upper and lower end plates of the upper and lower vertebrae. A person with a 10° or greater Cobb angle is usually considered for scoliosis diagnosis [2]. Fig. 1 illustrates the calculation of the Cobb angle and the labeling of relevant vertebrae in an X-Ray image.

Conventionally, measurement and assessment, which requires the identification and labeling of specific vertebral structures, is manually performed by clinicians. However, the manual measurement of scoliosis faces several difficulties. First, large anatomical variation between patients and low tissue contrast in spinal X-Ray images make it challenging to accurately and reliably assess the severity of scoliosis [3], and effects on the spine and body as a whole, as well as on individual vertebra, pose extra difficulty in the quantification of scoliosis [4]. Second, measurement error is prevalent in the routine clinical assessment of scoliosis due to instrumentation, vertebral rotation, and patient positioning [2], and $5^{\circ}-10^{\circ}$ intra- or greater inter-observer variation has commonly been reported in measuring the Cobb angle [5], [6].

Therefore, an automatic technique for the accurate measurement of scoliosis is desirable. Our specific contributions in this paper are the following:

- 1) A fully automatic and efficient pipeline for the measurement and analysis of scoliosis.
- A novel segmentation network for accurately segmenting vertebrae from spine X-Ray images.
- Fully automatic and accurate identification and labeling of individual vertebrae merely based on binary segmentation.
- Accurate diagnostic classification of the severity of scoliosis, which is crucial for treatment planning.

II. RELATED WORK

While several methods for vertebrae segmentation and scoliosis measurement are available, this approach is still under-explored in the literature. Existing vertebrae segmentation methods rely on manual interaction [7], hand-crafted feature engineering limited to customized parameters [8], [9], follow patch-based approaches that lose full spatial context [10], [11], are limited in scope and fail to consider all the required vertebrae at a time [12], etc. For Cobb angle estimation, a minimum bounding rectangle was used for the patch-wise segmented vertebrae [11], an approach that relies on preprocessing steps including spinal region isolation and vertebrae detection. Kusuma et al. [13] proposed a K-means and curvefitting approach for Cobb angle measurement that requires a set of pre-processing steps [13]. Other Cobb angle estimation methods have been proposed based on directly finding vertebrae corners as a form of regression task [3], [14]-[16]. Although promising, these supervised methods are less viable for clinical applications because of low accuracy, due to the loss of fine details in the process, and the lack of explainability.

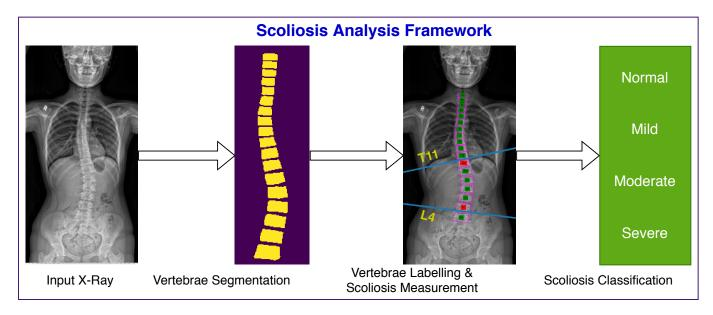

Fig. 1. Overview of our framework for calculating the Cobb angle in a spine X-Ray through segmentation, labeling, and identification of the relevant vertebrae. After determining the most tilted vertebrae above and below the apex, tangents are drawn by extending the upper edge of the upper vertebra and lower edge of the lower vertebra. From these tangents, the Cobb angles are calculated and the scoliosis can be classified.

As a departure from prior segmentation-based methods, our model is fully automatic, involving no manual intervention end-to-end, and eschews any kind of pre-processing or postprocessing steps.

III. METHODS

A. Vertebrae Segmentation and Labeling

We perform binary segmentation of the spine with a welldistinguishable number n of vertebrae relevant to scoliosis analysis. To formulate the problem, we assume an unknown data distribution p(X, Y) over images X and vertebrae segmentation labels Y. The model has access to the labeled training set $\mathcal{D}_{(x,y)}$ sampled i.i.d. from p(X,Y). As illustrated in Algorithm 1, the segmentation prediction network \mathcal{F}_{ϕ} is trained with a set of learnable parameters ϕ . We specify the objective as $\min_{\phi_{\mathcal{F}}} \mathcal{L}_{(y,\hat{y})}$, where y is the reference vertebrae mask and \hat{y} is the model prediction in each of the training iterations.

Following the progressive dense V-net model [17], [18], we propose a progressive U-Net with some careful adjustments in the U-Net [19]. As shown in Fig. 2, our model has an encoder and a decoder with skip connections. In each encoder layer, two 3×3 convolutions are followed by instance normalization, ReLU activation, and a 2×2 max-pooling. A dropout is applied in every encoder and decoder stage of the network. We generate side-outputs in every stage of the decoder. Progressively adding one side-output to the next, the segmentation performance is improved compared to collecting the final output from the final decoder stage in a U-Net. However, one key difference with [17] is that our model is trained without side-supervision. Only the side-outputs are generated and added progressively, yielding an improved segmentation at the final output. A convolution

Algorithm 1: Training for vertebrae segmentation from spine X-Ray images.

Input: X-Ray images and reference vertebra masks. **Output:** Predicted vertebra masks.

Require:

Training data $x, y \in D$ including spine X-Ray images xand reference vertebra segmentation masks yModel architecture \mathcal{F}_{ϕ} with learnable parameters ϕ

for each step over \mathcal{D} do

Sample minibatch $\mathcal{M}: x_{(i)} \sim p_{\mathcal{D}_{(x)}}$

Compute model outputs for the minibatch:

$$\hat{y}_{(i)} \leftarrow \mathcal{F}_{(\phi)}(x)$$

Calculate loss $\mathcal{L}_{(y,\hat{y})}$ for the model predictions

Update the model ${\mathcal F}$ along its gradient

$$\nabla_{\phi_{\mathcal{F}}} \frac{1}{|\mathcal{M}|} \sum_{i \in \mathcal{M}} \left[\mathcal{L}_{\mathcal{F}_{\left(y_{(i)}, \hat{y}_{(i)}\right)}} \right]$$

end for

operation is performed to generate the side-output from each decoder stage. The progressive side-outputs also ensure that micro-structure is not lost from any level of the decoder through the convolutional operations. We generate side outputs at x/8, x/4, and x/2 resolutions before the final output at x resolution. Therefore, the side output at resolution x/8 is added to the next decoder stage, and so on.

B. Measurement of Scoliosis

Our pipeline makes use of the vertebrae segmentation in estimating Cobb angles. Algorithm 2 automatically calculates

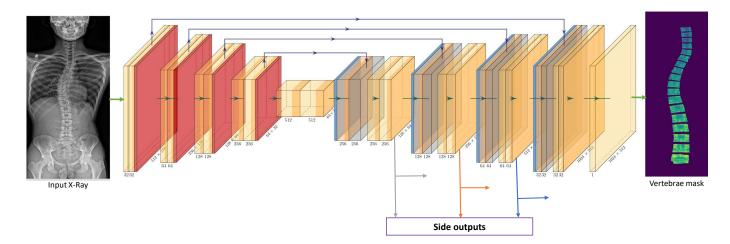

Fig. 2. Architecture of our segmentation network (Progressive U-Net): Side outputs at three different stages of the decoder are generated and progressively added to the next stage side-output. The output from the third side-output is added to the last stage before the final convolution to generate the final segmentation output.

Algorithm 2: Cobb angle calculation	
Input: Vertebra mask \hat{y} .	CLINIC A
Output: Cobb angle θ .	
From the predicted mask \hat{y} , get all the contours	
for each contour in contours do	Col
if Number of pixels $< a$ then	$\theta < 10^{\circ}$
//to remove any noisy patches	25°
Remove contour	45°
end if	
end for	
This will give n contours of well-separated vertebrae	classif
Extract four corner points for the contour Order the corners from bottom to top by comparing the coordinates of the extracted $4n$ corner points	severi typica stop tl Surger
Find the two vertebrae (upper and lower) with at least 2	for the

vertebrae gap between them

Calculate the Cobb angle, $\theta = \left| \tan^{-1} \left(\frac{m_u - m_l}{1 + m_u m_l} \right) \right|$, where m_u and m_l are the upper and lower vertebrae slopes.

the Cobb angle by analyzing the contours from the segmented mask. When well-separated from others, each of the contours represents a vertebra relevant to the measurement of scoliosis. To verify if a contour is actually associated to a relevant vertebra, we impose a minimum size on the number of contour pixels (a). After the extraction and ordering of 4n corners, the most tilted upper vertebra and the most tilted lower vertebra are determined from the n relevant vertebrae (Fig. 3). Then the Cobb angle is calculated from the slopes of the upper edge of the upper vertebra and the lower edge of the lower vertebra.

Moreover, the severity of scoliosis can be categorized and appropriate treatment planning is performed depending on the calculated Cobb angle from the spine X-Ray of a patient. In our pipeline, we therefore perform an automatic diagnostic

TABLE I CLINICALLY ACCEPTED CLASSIFICATION AND TREATMENT PLANNING FOR ADOLESCENT SCOLIOSIS BASED ON MEASURED COBB ANGLES

Cobb Angle θ (°)	Severity	Treatment Recommendation
$\begin{array}{l} \theta < 10^{\circ} \\ 10^{\circ} < \theta < 25^{\circ} \\ 25^{\circ} < \theta < 45^{\circ} \\ 45^{\circ} < \theta \end{array}$	normal mild moderate severe	— Check in every 2 years Wear a brace for 16–23 hours/day Revision surgery in 20–30 years

classification following the clinically recognized scoliosis severity classes, as shown in Table I. Active treatment is typically not needed when it is mild and rigid braces can stop the progression of scoliosis when it is in moderate stage. Surgery is the last resort for severe cases, but it can be delayed for the adolescent period [20].

IV. EXPERIMENTAL EVALUATION

A. Implementation Details

Data: We use a dataset of 100 high-resolution spine X-Ray images of children with evidence of scoliosis to various extents. The dataset contains manual annotation by experts of 18 relevant vertebrae (cervical C7, thoracic T1-T12, lumbar L1–L5). We split the dataset into training (80), testing (15), and validation (5) sets. Baselines: As baselines, we use a regular U-Net model with a choice of binary cross-entropy (XE) and Dice as loss function. For simplicity, we denote the models as UD (UNet with Dice loss), UX (UNet with XE loss), PUD (Progressive UNet with Dice loss), and PUX (Progressive UNet with XE loss). Training: The models are trained on the training set while their performances were evaluated on the testing set. The validation set is used for hyper-parameter tuning and model selection. Inputs: All the images are resized and normalized to $1024 \times 512 \times 1$ before feeding them to the network. Hyperparameters: We use the Adam optimizer with adaptive learning rate starting with an initial rate of 0.01

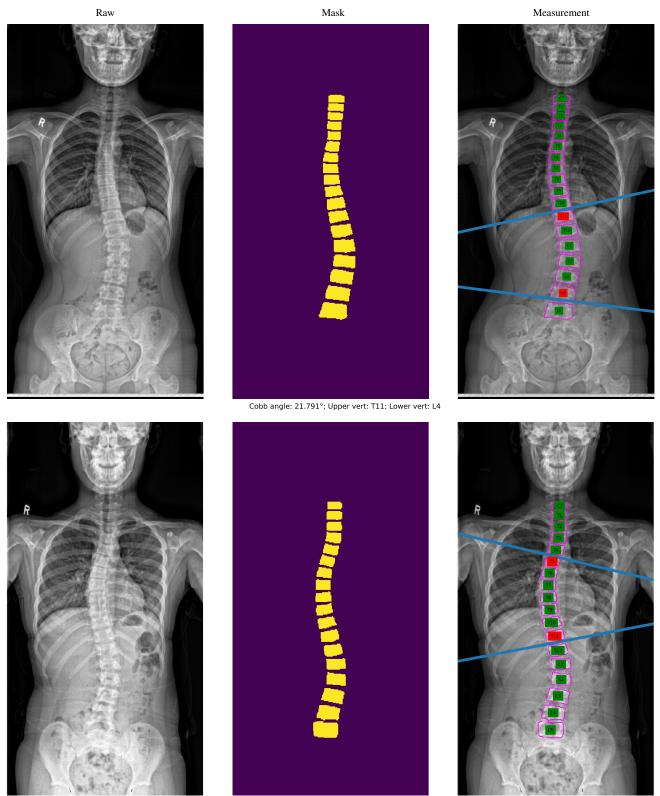

Cobb angle: 24.165°; Upper vert: T5; Lower vert: T11

Fig. 3. From input X-ray image (left), to segmentation mask prediction (middle), to vertebrae identification and scoliosis measurement (right) in our pipeline.

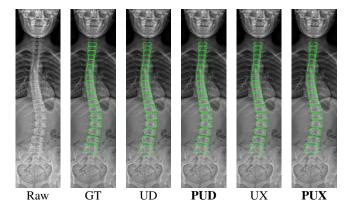

Fig. 4. Boundary visualization of the predicted vertebrae masks in a spine X-Ray shows consistent improvement by our model over all other models.

 TABLE II

 Performance comparison of the vertebrae segmentation models

Model	DI	SSIM	HD	F1
UD	0.970	0.961	5.246	0.896
UX	0.956	0.955	6.767	0.868
PUD	0.993	0.966	4.597	0.919
PUX	0.993	0.970	4.677	0.922

and decreasing 10 times after every 20 epochs. We apply dropout with a rate of 0.25. **Machine Configuration:** We implemented Algorithm 1 in TensorFlow running on a Tesla P40 GPU in a system with a 64-bit Intel(R) Xeon(R) 440G CPU. **Segmentation Evaluation:** For segmentation evaluation, along with qualitative visualization of masks and edges, we use the Dice index (DI), structural similarity index (SSIM), average Hausdorff distance (HD), and F1 score (F1). **Scoliosis Evaluation:** For the evaluation of scoliosis, we measure Cobb angles, the indices of upper and lower tilted vertebrae, and severity classification. Since the expert annotations include only the vertebrae labels for segmentation reference, we follow the same scoliosis measurement procedure for both the reference measurements and for our progressive U-Net-based approach.

B. Segmentation Results

Experimental results based on both qualitative and quantitative evaluations confirm the superiority of our model, which consistently provides improved segmentation with different losses (Dice and XE). Visualizations of the segmented vertebrae (Fig. 4 and Fig. 5) depict better distinctions of the individual vertebrae merely with binary segmentation. In all four quantitative measures, our models achieve better scores than the baseline models (Table II). The superiority of our models is further confirmed by the whisker-box plots in Fig. 6. Our endto-end vertebrae segmentation achieves a better Dice similarity score than the recently published patch-wise segmentation method [11] (0.993 vs 0.952). While superior DI and F1 justifies the progressive addition of the side-outputs in pixelwise predictions, better SSIM and HD depict the model's ability to learn the intrinsic shape and structure of the segmented vertebrae.

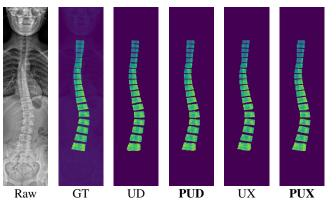

Fig. 5. Visualization (zoomed) of the predicted vertebrae masks in a spine X-Ray shows consistent improvement by our model over all other models.

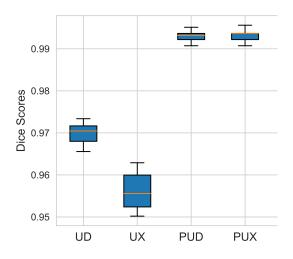

Fig. 6. Whisker-Box plots of all four models showing consistent performance of our model with varying losses in segmenting 18 scoliosis-relevant vertebrae from the spine X-ray test set.

C. Scoliosis Results

For the evaluation of scoliosis, we compare the performance of our PUX model-based measurement against the reference measurement obtained by processing the expert's annotations. As reported in Table III, our segmentation-based pipeline achieves very accurate Cobb angles. Good agreement is observed between our model and the reference measurement in each of the X-Rays in the test set with a mean angle difference of just 2.41 degrees, which is well below the acceptable error limit recommended by the experts [21]. Comparing with some of the existing Cobb angle measurement techniques, our method achieves lower measurement error than those reported in [13] and [11]. Moreover, the categorization of scoliosis [22] indicates 100% diagnostic accuracy of our approach relative to the reference.

V. CONCLUSIONS

The accurate and reliable segmentation of vertebrae is a prerequisite for the effective measurement of scoliosis. To this end, we have established a new state-of-the-art in fully automatic

 TABLE III

 Performance of our method for calculating Cobb angle and scoliosis severity in the test set relative to reference measurements

Test	Reference Measurement			Predicition of our PUX Model				
ID	Upper Vert	Lower Vert	Cobb Angle	Severity	Upper Vert	Lower Vert	Cobb Angle	Severity
1	T10	L3	21.92°	mild	T10	L3	19.26°	mild
2	T12	L4	9.52°	normal	T6	L3	4.75°	normal
3	T11	L3	13.88°	mild	T11	L3	14.48°	mild
4	T5	T10	18.78°	mild	T5	T11	16.16°	mild
5	T6	T10	20.53°	mild	T10	L4	20.22°	mild
6	T11	L4	20.38°	mild	T11	L4	23.35°	mild
7	T10	L2	40.71°	moderate	T11	L3	41.38°	moderate
8	T6	T12	23.96°	mild	T6	T12	20.93°	mild
9	T5	T11	21.07°	mild	T6	T11	23.22°	mild
10	T6	T10	14.81°	mild	T1	L3	16.10°	mild
11	T12	L4	31.94°	moderate	T12	L4	28.60°	moderate
12	T10	L1	24.82°	mild	Т9	L1	18.92°	mild
13	T12	L3	15.69°	mild	T10	L3	14.79°	mild
14	T12	L4	24.25°	mild	T8	T12	22.72°	mild
15	T12	L3	21.02°	mild	T11	L3	18.61°	mild

vertebrae segmentation in spinal X-Ray images. Our novel framework for accurately assessing scoliosis from anteriorposterior spine radiographs makes use of an end-to-end model that can accurately and reliably segments spinal vertebrae, outputting a vertebrae segmentation mask that enables the accurate measurement of scoliosis through calculation of the Cobb angle. Our pipeline promises to be an effective tool for the clinical diagnosis of scoliosis as well as for decision support in treatment planning. We envision combining the measurement of scoliosis with the training phase such that our model can make more intelligent predictions.

REFERENCES

- S. L. Weinstein, L. A. Dolan, J. C. Cheng, A. Danielsson, and J. A. Morcuende, "Adolescent idiopathic scoliosis," *The Lancet*, vol. 371, no. 9623, pp. 1527–1537, 2008.
- [2] H. Kim, H. S. Kim, E. S. Moon, C.-S. Yoon, T.-S. Chung, H.-T. Song, J.-S. Suh, Y. H. Lee, and S. Kim, "Scoliosis imaging: what radiologists should know," *Radiographics*, vol. 30, no. 7, pp. 1823–1842, 2010.
- [3] H. Wu, C. Bailey, P. Rasoulinejad, and S. Li, "Automatic landmark estimation for adolescent idiopathic scoliosis assessment using boostnet," in *International Conference on Medical Image Computing and Computer-Assisted Intervention*. Springer, 2017, pp. 127–135.
- [4] G. Kawchuk and R. McArthur, "Scoliosis quantification: an overview," *The Journal of the Canadian Chiropractic Association*, vol. 41, no. 3, p. 137, 1997.
- [5] M. Beauchamp, H. Labelle, G. Grimard, C. Stanciu, B. Poitras, and J. Dansereau, "Diurnal variation of cobb angle measurement in adolescent idiopathic scoliosis." *Spine*, vol. 18, no. 12, pp. 1581–1583, 1993.
- [6] J. Pruijs, M. Hageman, W. Keessen, R. Van Der Meer, and J. Van Wieringen, "Variation in cobb angle measurements in scoliosis," *Skeletal radiology*, vol. 23, no. 7, pp. 517–520, 1994.
- [7] M. Mateusiak and K. Mikolajczyk, "Semi-automatic spine segmentation method of ct data," in *Mechatronics 2019: Recent Advances Towards Industry 4.0*, 2019.
- [8] E. Taghizadeh, A. Terrier, F. Becce, A. Farron, and P. Büchler, "Automated ct bone segmentation using statistical shape modelling and local template matching," *Computer Methods in Biomechanics and Biomedical Engineering*, vol. 22, no. 16, pp. 1303–1310, 2019.
- [9] H. Anitha and G. Prabhu, "Automatic quantification of spinal curvature in scoliotic radiograph using image processing," *Journal of Medical Systems*, vol. 36, no. 3, pp. 1943–1951, 2012.
- [10] S. F. Qadri, Z. Zhao, D. Ai, M. Ahmad, and Y. Wang, "Vertebrae segmentation via stacked sparse autoencoder from computed tomography

images," in *Eleventh International Conference on Digital Image Processing (ICDIP 2019)*, vol. 11179. International Society for Optics and Photonics, 2019, p. 111794K.

- [11] M.-H. Horng, C.-P. Kuok, M.-J. Fu, C.-J. Lin, and Y.-N. Sun, "Cobb angle measurement of spine from x-ray images using convolutional neural network," *Computational and Mathematical Methods in Medicine*, vol. 2019, 2019.
- [12] N. Lessmann, B. van Ginneken, P. A. de Jong, and I. Išgum, "Iterative fully convolutional neural networks for automatic vertebra segmentation and identification," *Medical Image Analysis*, vol. 53, pp. 142–155, 2019.
- [13] B. A. Kusuma, "Determination of spinal curvature from scoliosis X-ray images using K-means and curve fitting for early detection of scoliosis disease," *ICITISEE*, 2017.
- [14] H. Wu, C. Bailey, P. Rasoulinejad, and S. Li, "Automated comprehensive adolescent idiopathic scoliosis assessment using MVC-Net," *Medical image analysis*, vol. 48, pp. 1–11, 2018.
- [15] H. Sun, X. Zhen, C. Bailey, P. Rasoulinejad, Y. Yin, and S. Li, "Direct estimation of spinal cobb angles by structured multi-output regression," in *International Conference on Information Processing in Medical Imaging*. Springer, 2017, pp. 529–540.
- [16] A.-A.-Z. Imran, C. Huang, H. Tang, W. Fan, K. M. Cheung, M. To, Z. Qian, and D. Terzopoulos, "Bipartite distance for shape-aware landmark detection in spinal X-ray images," in *Medical Imaging Meets NeurIPS Workshop*, Vancouver, Canada, December 2019.
- [17] A.-A.-Z. Imran, A. Hatamizadeh, S. P. Ananth, X. Ding, D. Terzopoulos, and N. Tajbakhsh, "Automatic segmentation of pulmonary lobes using a progressive dense V-network," in *Deep Learning in Medical Image Analysis and Multimodal Learning for Clinical Decision Support*. Springer, 2018, pp. 282–290.
- [18] A.-A.-Z. Imran, A. Hatamizadeh, S. P. Ananth, X. Ding, N. Tajbakhsh, and D. Terzopoulos, "Fast and automatic segmentation of pulmonary lobes from chest ct using a progressive dense V-network," *Computer Methods in Biomechanics and Biomedical Engineering: Imaging & Visualization*, vol. 0, no. 0, pp. 1–10, 2019.
- [19] O. Ronneberger, P. Fischer, and T. Brox, "U-net: Convolutional networks for biomedical image segmentation," in *International Conference on Medical Image Computing and Computer-Assisted Intervention*. Springer, 2015, pp. 234–241.
- [20] S. Yang, L. M. Andras, G. J. Redding, and D. L. Skaggs, "Early-onset scoliosis: a review of history, current treatment, and future directions," *Pediatrics*, vol. 137, no. 1, p. e20150709, 2016.
- [21] V. Cassar-Pullicino and S. Eisenstein, "Imaging in scoliosis: what, why and how?" *Clinical radiology*, vol. 57, no. 7, pp. 543–562, 2002.
- [22] J. Chowanska, T. Kotwicki, K. Rosadzinski, and Z. Sliwinski, "School screening for scoliosis: Can surface topography replace examination with scoliometer?" *Scoliosis*, vol. 7, no. 1, p. 9, 2012.