# Reduction of Surgical Risk Through the Evaluation of Medical Imaging Diagnostics

Marco A. V. M. Grinet<sup>a,\*</sup>, Nuno M. Garcia<sup>a</sup>, Ana I. R. Gouveia<sup>b</sup>, José A. F. Moutinho<sup>b</sup>, Abel J. P. Gomes<sup>a</sup>

<sup>a</sup> Department of Computer Science & Engineering, University of Beira Interior, Covilhã, Portugal

<sup>b</sup> Faculty of Health Sciences, University of Beira Interior, Covilhã, Portugal

# ABSTRACT

*Objective*: Computer-aided diagnosis (CAD) of Breast Cancer (BRCA) images has been an active area of research in recent years. One of the main goals of this research area is to develop reliable automatic methods for detecting and diagnosing different types of BRCA from diagnostic images. In this paper, we present a review of the state-of-the-art CAD methods applied to magnetic resonance imaging (MRI) and mammography images of BRCA patients. The review aims to: (i) provide an extensive introduction to different radiomic features extracted from BRCA images through texture and statistical analysis and (ii) to categorize and group deep learning frameworks and data structures capable of using metadata to aggregate relevant information that can assist oncologists and radiologists with a CAD.

*Methods and material*: We divide the existing literature according to the imaging modality (mammography and MRI) and into radiomic methods, machine learning methods, or combination of both. We also emphasize the difference between each imaging modality and method's strengths and weaknesses and analyze their performance in detecting BRCA through a quantitative comparison.

*Results*: We compare the results of various approaches for implementing computer-aided diagnosis systems for the detection of BRCA. Each approach's standard workflow components are reviewed and summary tables provided. We present an extensive literature review of radiomics feature extraction techniques and machine learning methods applied in BRCA diagnosis and detection, focusing on data-preparation, data-structures, pre-processing and post-processing strategies available in the literature.

*Conclusions*: There is a growing interest on radiomic feature extraction and machine learning methods for BRCA detection through histopathological images, MRI and mammography images. However, there is not yet a single CAD method able to combine distinct data types to provide the best diagnostic results. Employing data-fusion techniques to medical images and patient data could lead to improved detection and classification results.

Keywords: Breast cancer detection, Mammography, Magnetic resonance imaging, Review, Computer-aided diagnosis

# **Table of Contents**

Introdu	action	1
Breast	Cancer Imaging	2
2.1.	Histopathological Images	4
2.2.	Mammography	5
2.3.	Magnetic Resonance Imaging	7
2.4.	BRCA Prediction & Classification	8
. Rad	iomics	8
3.1.	Data mining	9
3.2.	Machine Learning1	0
3.3.	Image Fusion1	0
. <i>4</i> . C	linical Decision Support1	2
3.4.2.	Surgical Planning1	2
3.4.3.	False-negatives1	2
Image	Segmentation1	3
Conclu	sion1	6
	Breast 2.1. 2.2. 2.3. 2.4. 3.1. 3.2. 3.3. 2.4. C 3.4.2. 3.4.3. Image	2.2. Mammography.   2.3. Magnetic Resonance Imaging   2.4. BRCA Prediction & Classification   3.1. Data mining.   3.1. Data mining   3.2. Machine Learning   1   3.3. Image Fusion   1   2.4. Clinical Decision Support   1   3.4.2. Surgical Planning

#### **1. Introduction**

Breast cancer is a major cause of death for women around the world. In 2019, it an estimated 268,600 women will be diagnosed with invasive breast cancer (BRCA) and 62,930 women will be diagnosed with non-invasive BRCA, in the United States alone [1]. Early diagnosis of breast carcinomas can greatly improve the long-term survival rates. Medical imaging has been a powerful tool used for early cancer detection, as well as for monitoring the patient during and after treatment or surgery. The three main imaging modalities used for cancer detection and classification are (i) histopathological images, (ii) mammography images, and (iii) magnetic resonance images (MRI). The trend of scientific publications can be observed in Figure 1, in which the number of papers using the methods discussed in this review has increased yearly since 2015. To standardize cancer diagnosis, the American College of Radiology (ACR) has implemented the Breast Imaging Report and Data system (BIRADS) for breast cancer image diagnostics. Similarly, the Union for International Cancer Control (UICC) has implemented the Classification of Malignant Tumors (TNM) for histopathological images. Currently, breast cancer screening is the best way to diagnose the disease in early stages. However, manual classification within these systems can be subject to bias and human error.

Breast cancer screening, more specifically through mammography, is a proven method to reduce mortality of breast cancer between 10% and 30% [2, 3]. The sensitivity of mammography examinations is reduced in younger, pre-menopausal woman, as well as women with dense breast tissue [4, 5]. In some cases, when the patient presents palpable breast masses, mammography has a false-negative rate between 8% and 16% [6, 7]. Some studies show an increased rate of false-negative results for women aged 40 to 79 years with first-degree relatives with breast cancer. Women with previous benign breast biopsy results aged 50 to 89 years and women with lower BMI (30kg/m<sup>2</sup>) aged 50 to 59 years showed higher rates of false-negative [8]. MRI examination mitigates the problems of mammography, with increased detection sensitivity, and is often used in conjunction with mammography in breast cancer screenings. However, MRI screening is only applicable to women with elevated risks of breast cancer, such as genetic predisposition or dense breast tissue, due to its high cost.

According to Bray et al. [9], there will be an estimated increase of 75% in the number of cancer cases by 2030. Early detection of cancer is a key factor in reducing the mortality rate [10]. Currently, imaging modalities are used to detect cancer, however biopsy is still the most

applied method used by clinicians to diagnose cancer and determine the type of tumor [2]. Current literature shows that a high number of BRCA screenings are false-negatives [6-8]. In this report we present a review of research done in the field of CAD methods for the detection and diagnosis of BRCA images with emphasis on histopathological images, MRI and mammography images, as well as present our results in the development of BRCA segmentation algorithms, as presented in the original objectives during the duration of the Santander grant.

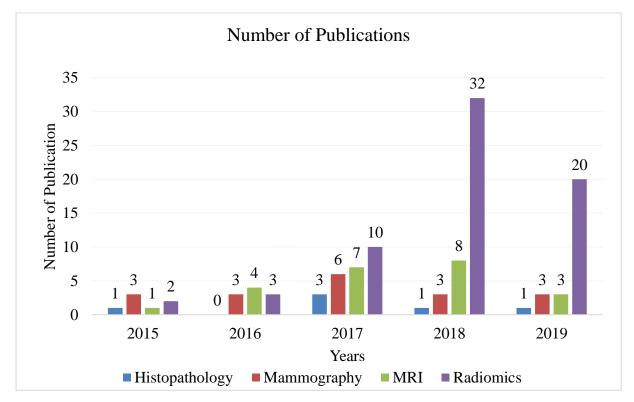

**Figure 1.** Number of publications per year in Pubmed containing "machine learning", "breast cancer" and one of the four modality keywords (histopathology, MRI, mammography, radiomics) from 2015 to 2019. (Queried: July 10th, 2019).

#### 2. Breast Cancer Imaging

For over 30 years, medical imaging techniques have been used to assist doctors in the accurate detection and classification of tumors. More recently, several different cancer imaging modalities have been employed to assist oncologists BRCA diagnosis. These state-of-the-art methods and techniques used in BRCA diagnosis apply advanced image processing algorithms to extract useful information from the MRI and mammography images. Some of the more prominent methods in the literature include, Wavelet Transform (Single, Stationary, Discrete)

[11], image fuzzyfication/defuzzyfication [12, 13], and image fusion techniques. This growing variety of cancer imaging methods [14 - 16] has led to the development of novel indicators for breast cancer risk factors and early diagnostics [17, 18]. Mammography is the most commonly used imaging modality for breast cancer screening and it has proven to be a useful tool in the early detection of the disease [19]. However, breast density has been shown to pose a challenge in mammograms, making cancer more difficult to detect in women with dense breasts [20]. In many cases, a secondary diagnostic method is employed to confirm the mammography results, such as MRI, histopathological image analysis, and biopsies [21 – 23].

MRI has been commonly used to detect and characterize breast lesions. In comparison to other imaging methods, MRI possesses a superior detection sensitivity for tumors, as well as metastasis [24 - 27], and has been shown to outperform ultrasound and mammography, when combined [20]. Recently, the literature shows that MRI can be an effective modality with good sensitivity for breast cancer [28 - 30]. However, tumor segmentation, in any imaging modality, is a process that is still widely performed in a manual or semi-automatic manner, and therefore is prone to human error [31 - 32].

Medical imaging techniques provide an enormous amount of patient and disease information. For breast cancer imaging, specially, multiple modalities are commonly used to reinforce a diagnosis, which leads to an even larger amount of data. The field of radiomics has been recently introduced as a solution to extract and compile the high-dimensional quantitative data obtained from imaging modalities into a more robust and descriptive analysis of tumors [28, 29]. Some examples of the application of radiomics is in patient diagnosis [15, 16], as well as patient prognosis [17 - 19]. Therefore, radiomics can be a powerful asset in breast cancer staging, as well as assist in surgical planning and treatment strategies. In the past few years, radiomics has shown to be an efficient method for high-throughput feature extraction from diagnostic images [30 - 32]. Machine learning methods can be employed to process these extracted features, and different machine learning architectures can be applied to identify and classify cancer, as well as predict cancer progression in patients. However, to extract relevant features from imaging data, it is necessary to have a complete understanding of the disease to avoid redundancy in the features and reduce dimensionality. Previous work has been done to evaluate and compare distinct feature selection methods and their impact on the classification of cancer patients [32].

# 2.1. Histopathological Images

Histopathology is an imaging modality that provides a visual examination of microscopic cellular tissue. This is an invasive diagnostic modality and is commonly used after less invasive imaging diagnostics to confirm a diagnosis, and requires a biopsy. In the biopsy, a small tissue sample is collected from the patient and placed into slides to perform the diagnosis. This imaging modality assists pathologists in BRCA grading, revealing important characteristics of the type and stage of the disease. The Nottingham Grading System (NGS) is currently the most commonly used method used by laboratories and clinicians for BRCA grading. More recently, with the growing implementation of digital slide scanners, imaging processing as well as machine learning algorithms can be employed to assist the grading of BRCA. Some notable datasets for histopathological BRCA images are the Breast Cancer Histopathological Database (BreCaHAD). Figure 2 shows an excerpt from the BreakHis dataset.

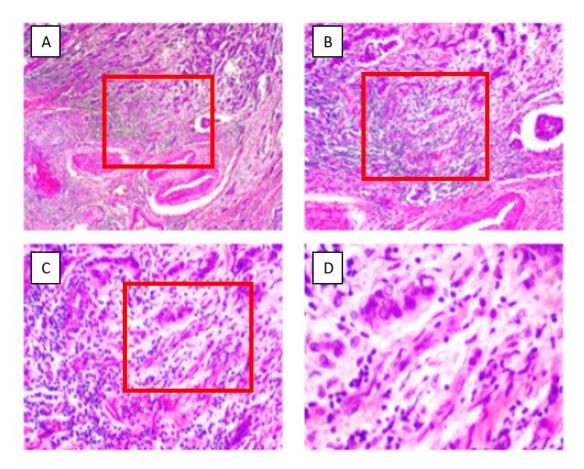

**Figure 2.** A slide of breast malignant tumor (stained with HE) extracted from the BreakHis dataset. Slides seen in different magnification factors: (A) 40X, (B) 100X, (C) 200X, and (D) 400X.

#### 2.2. Mammography

Mammography is an X-ray based imaging modality and is the most commonly used radiographic imaging used by clinicians to screen for and detect BRCA [33 - 36], microcalcifications [37], and to perform image registration [38]. However, it has a significantly lower performance for BRCA detection in women with dense breast tissue, which have been shown to be at a higher risk of BRCA compared to women with non-dense breast tissue [39 -42]. Image fusion of mammography images and other modalities, such as with Magnetic Resonance Imaging (MRI), can significantly improve diagnostic accuracy and lower abnormal tissue misclassification [33, 43]. Some of the most common mammography datasets are the Mammographic Image Analysis Society (MIAS) dataset, and the Curated Breast Imaging Subset of Digital Database for Screening Mammography (CBIS-DDSM). The MIAS dataset provides in depth information along with the diagnostic image, such as breast tissue type (fatty, fatty-glandular, dense-glandular), class of abnormality present (calcification, circumscribed mass, spiculated mass, Ill-defined mass, architectural distortion, asymmetry, or normal), tumor classification (benign, malignant), as well as X Y coordinates of center of mass and the mass radius. Figure 3 shows an arrangement of sample mammography images from the MIAS dataset.

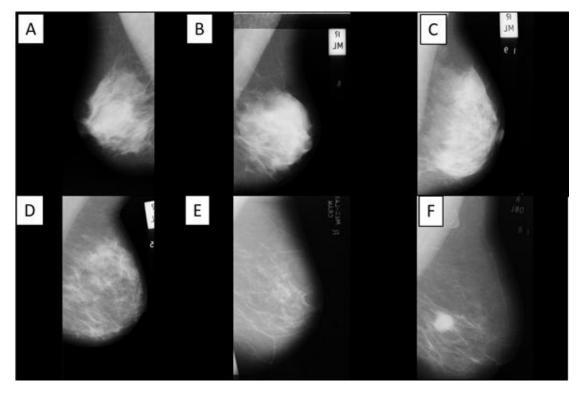

**Figure 3**. Sample of mammography images from MIAS dataset. (A) Fatty-glandular breast tissue presenting circumscribed benign mass [x:535, y:425, radius:197]. (B) Fatty-glandular breast tissue presenting circumscribed benign mass [x:522, y:280, radius:69]. (C) Dense breast tissue presenting no mass. (D) Fatty-glandular breast tissue presenting no mass. (E) Fatty-glandular breast tissue presenting no mass. (F) Fatty breast tissue presenting circumscribed malignant mass [x:338, y:314, radius:56].

# 2.3. Magnetic Resonance Imaging

Quantitative MRI is an essential imaging modality for cancer diagnosis in BRCA patients. Due MRI's flexible sensitivity and specificity to different types of BRCA, independent of breast density, it is an essential imaging modality when diagnosing BRCA in patients with genetic or familial tendencies to the disease [44].

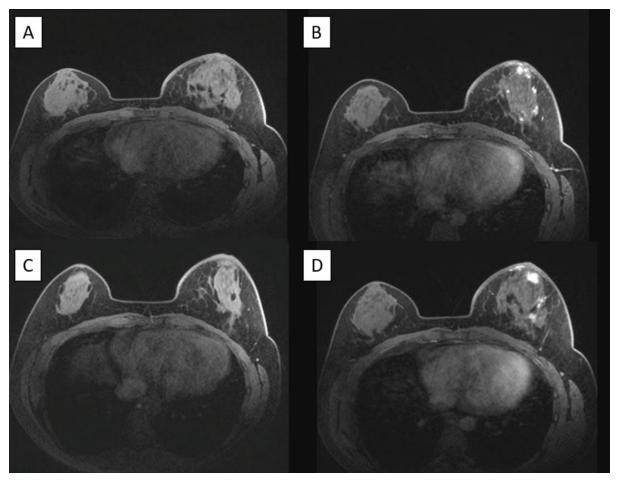

**Figure 4**. MRI images extracted from the QIN Breast DCE-MRI dataset. The dataset provides images from different patients under distinct conditions in the DICOM format, allowing us to use any of the 128 slices scanned from the examination.

#### 2.4. BRCA Prediction & Classification

Many different characteristics commonly depicted in the literature [43] are considered when diagnosing and classifying BRCA and can vary from clinical risk factors to image-specific properties. Focusing on mammography and MRI modalities, the characteristics that are commonly used in the literature as features for the classification of BRCA are the following:

• Mass Radius - Computed through the average length of radial line segments from the center of the imaged mass to its border.

• Mass Perimeter – Computed as the linear distance around the mass border.

• Mass Area – Calculated by counting the number of pixels in the interior of the established mass border and summing half of the total number of pixels in the perimeter.

• Mass Compactness – Feature engineering from the perimeter and area, using the following formula:

$$C_{mass} = rac{perimeter^2}{area}$$

• Mass smoothness – Quantified by calculating the difference between each individual radial length and the mean radial length.

• Mass Symmetry – Measured through the relative difference between line segments perpendicular to both sides of the major axis.

• Fractal Dimension – This feature can be approximated using the method proposed by *Mandelbrot et al.* which measures the mass border irregularity.

• Mass texture – Measured by evaluating the divergence of pixel tone concentrations inside the mass border.

# 3. Radiomics

Radiomics is a data-driven field within medical diagnostics and has more recently brought forth new potential solutions for accurate BRCA diagnosis, prognosis and treatment. With a combination of data mining from the patient file and image morphology from the diagnostic images, radiomics extracts extensible features providing quantifiable information that can be used for diagnosis [44 – 46]. Recent advances in the extraction of patient and disease information from diagnostics has permitted the field of radiomics to identify and define disease specific features for patient screening, diagnosis, prognosis, and treatment planning. Looking at the literature, we have seen radiomics pipelines applied to data mining, machine learning implementation, and image fusion.

#### 3.1. Data mining

With the increase of digital imaging and diagnostic modalities in healthcare, an unprecedented amount of patient data has become available to clinicians and researchers alike. Extracting useful information from such large amounts of data has become a difficult task. Patient data, Imaging diagnostics, and features extracted from both can present structured and unstructured formats. Data analytics can be applied to diagnose, stage, and predict disease, as well as assist in decision making for clinicians [47]. The literature shows many possible approaches to this problem, and we have considered the following:

• C5.0: This algorithm makes use of several splitting algorithms which include entropy-based information gain. It works by splitting a sample into subsamples to obtain low-level samples. Low-level samples are selected and removed based on their contribution to the value. This algorithm is robust even when the dataset presents missing data or a large number of inputs and offers a simple yet powerful method of increasing the accuracy of classification.

• Fuzzy C-Means (FCM): This method allows a piece of data to belong to one of more clusters. Each data point is assigned to a cluster based on the Euclidean distance between the cluster center and the data point. The smaller the Euclidean distance between the data point and the cluster center, the higher its membership towards that particular cluster.

• K-means Clustering (KMC): A partitioning method, this algorithm is the best squared error based clustering algorithm. It works by assigning clusters and cluster centers correspondent to the centroid of the dataset. Objects are assigned clusters according to their similarity to other objects in the clusters.

• K-Nearest Neighbors (KNN): This instance based non-parametric learning algorithm memorizes the observations to classify the unseen test data. The algorithm compares the test observations with the nearest training observations.

• Naïve Bayes (NB): Considered one of the most effective statistical classification algorithms, it predicts class membership probabilities of each sample considering that the impact of an attribute value on a certain class does not depend of other attribute values.

• Partition Around Medoid (PaM): This algorithm is used to find medoids located in the center of clusters. Aimed at minimizing the average dissimilarity of objects to their closest selected

object. In the same manner, we can minimize the dissimilarity between the object and the closest selected object. It works by first building an initial set of k objects, followed by exchanging selected objects with unselected objects to improve the quality of the clustering.

• Support Vector Machine (SVM): A machine learning technique based on statistical learning theory. This model generates a more complex boundary between classes, introducing margins on either side of the hyper plane. By maximizing margins, we can obtain the largest distance between the hyper plane and the samples.

#### 3.2. Machine Learning

Recently, many machine learning approaches have been suggested to solve the ever growing data management problem within healthcare [48]. Amongst some of the most successful methods, we can note Recurrent Neural Networks (RNN) for biological signal processing, Convolutional Neural Networks (CNN) for Medical Image processing, Convolutional Long-Short-Term-Memory 2D (ConvLSTM2D) networks and Geometric Deep Learning (GDL) networks for medical video or image sequence processing, as well as many others.

#### 3.3. Image Fusion

Medical Image Fusion is a process of combining two or more diagnostic images from the same or different modalities with the intention of improving the diagnostic quality of the image. Multi-modal medical image fusion encompasses several distinct techniques varying from image combinations to transformations. The process of medical image fusion can be broken down into two main stages, the first being image registrations, and the second being the fusion of relevant features from the registered images. For correctly performing medical image registration, it is important to consider spatial misalignment between different imaging modalities. This can be achieved through image rotation, scaling, and translation. In the case of BRCA diagnostic images, due to the soft tissue that compose the breasts, it is necessary to perform a nonrigid registration. Due to patient-specific breast morphology and heterogeneous nonlinear elastic properties of tissue in the breast, the implementation of deformable breast models is a current challenge [49]. A solution to this problem is the usage of fiducial skin markers along with a finite element method (FEM) software [50, 51].

The fusion of registered images requires accurate identification and selection of relevant features that are specific to the organ / disease under diagnosis. Presenting the information in a clinically relevant, user-friendly manner, as a single image is the main goal. However, some

notable limitations are the dynamic range between images, and loss of information when fusing images from two distinct modalities. Most importantly, clinicians need to be able to easily and intuitively understand the resulting fused image and consider it an asset in the diagnostic process. Some current techniques include image color overlay [52, 53], intensity variation [54], and the usage of different colorspaces such as CIE XYZ, HSV, and HSL [55 – 56]. In the case of this project, Table 2 shows a summary of published medical imaging fusion methodologies that are relevant for BRCA diagnosis using mammography and MRI.

# Table 2

Medical Image Fusion methods used with mammography and MRI, their applications, and algorithm strategy.

Method	Application	Strategy
Wavelets	Pseudo coloring, super resolution [57], medical diagnosis [58–61], feature level image fusion [62], segmentation [63], 3D conformal radiotherapy treatment planning [64] and color visualization [65]	Wavelet transform, multi resolution analysis [66], Discrete wavelet transform, Stationary wavelet transform, dual tree discrete wavelet transform
Knowledge	Segmentation [67], micro-calcification diagnosis [68], tissue classification [69], classifier fusion [70], breast cancer tumor detection [70,71], delineation & recognition of anatomical objects [67] and medical image retrieval [72–74]	Knowledge learning systems, expert systems
Fuzzy Logic	Cancer treatment [75], image segmentation and integration [75,76], maximization mutual information [77], tumor segmentation [78], image retrieval [79,80], spatial weighted entropy [79], feature fusion [79], multimodal image fusion [81 - 83], cancer diagnosis [84]	Neural networks, clustering neural network, fuzzy neural networks, wavelet neural networks
Neural Networks	Feature generation [85], classification [85], fusion [85,48,73,87,88,89–94], micro-calcification diagnosis [48], breast cancer detection [102,95,96], medical diagnosis [73,74,108], cancer diagnosis [97]	Image fuzzification, modification of membership values, Image defuzzification, fuzzy combination operators, neuro-fuzzy networks

#### 3.4. Clinical Decision Support

#### 3.4.1.Diagnosis & Prognosis

Advanced diagnosis and prognosis of BRCA can be an effective way of reducing the patient's risk of life, as well as potentially increase patient longevity. Healthcare clinicians need rapid, accurate diagnosis to achieve these goals. Currently, many distinct approaches varying from classical statistical methods, image processing method, to machine learning methods are being used to identify and classify BRCA, as well as predicting the patients prognosis [98].

# 3.4.2. Surgical Planning

Since its inception, medical imaging diagnostics have assisted surgeons by increasing the safety and accuracy as well as decreasing the invasiveness of medical procedures. Image guided surgery systems can assist surgeons by performing data analysis for surgical planning [99 - 101] and surgical guidance [102 - 107]. In the case of BRCA CAD systems, information obtained through data can assist surgeons in surgical planning when preparing for a mastectomy or lumpectomy procedure in BRCA patients. Surgical planning systems present the surgeon with information gathered prior to the procedure, providing an array of information derived from fused patient data and imaging diagnostics. Some of the challenges of these systems are the registering of distinct image data, fusion of differently formatted data, and the selection of truly relevant information that can be considered an asset to the surgeon, as previously presented in section 2.3.

#### 3.4.3. False-negatives

In Medical Imaging Diagnostics, the term false-negatives are exams which are incorrectly interpreted as negative, but the patient is diagnosed with BRCA within a certain timeframe (typically within 1 year), regardless of whether an abnormality is visible on the original examination or not [108]. Previous studies have shown the frequency of false-negative imaging diagnosis when correlated with a pathology examination to confirm the presence / lack of BRCA [108, 109]. These results are shown in Table 3 below.

#### Table 3

	(n=598) [109]	(n=23) [108]	
True Positive	39	6	
False Positive	27	0	
True Negative	511	5	
False Negative	21	10	

Frequency of True Positive (TP), False Positive (FP), True Negative (TN), and False Negative (FN), from diagnostic images of BRCA patients from sources [108, 109].

# 4.Image Segmentation

Image segmentation is a vital step in extracting relevant information from breast cancer images. In our proposed method, we considered special saliency in specific local regions, in order to extract information from the object of interest (tumor) and the surrounding tissue. The starting point is manually selected, and a conservative active contour algorithm delineates the tumor region. Next, the centroid and max distance of the borders are obtained in order to isolate a region of the image, which contains only tumor pixels. The border region, which contains both tumor pixels as well as surrounding tissue, is determined based on twice the maximum distance of the borders from the centroid. This region contains the gradient that will define the segmentation of tumor from surrounding tissue. Next, at the range of four times the maximum distance from the centroid, we select an area that contains only surrounding tissue. In order to quantify the pixel intensities for each selected area, and the contrast distribution of the background, we utilize a normalized histogram of the differences between the border region and the surrounding tissue region. Finally, we calculate the pixel saliency (for each specific pixel) in the border region through the following formula:

$$S(I_k) = S(c_l) = \sum_{j=1}^n f_j D(c_l, c_j),$$

where  $c_i$  is the pixel value, n is the number of possible shades of gray, and  $f_j$  is the probability of the pixel with color  $c_j$  being in the border region of the image. The distinct regions can be seen in Figure 5, below.

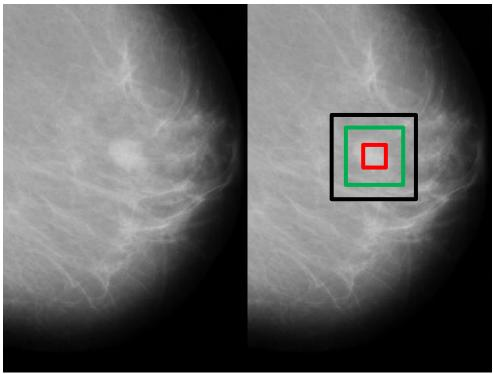

**Figure 5**. Distinct areas used during the feature extracting for the implementation of our proposed segmentation algorithm. Central Region (Red), Border Region (Green), Surrounding Region (Black).

We compared our developed method with two established segmentation algorithms, Active Contour (AC), and Region Growing (RG). The results can be seen below.

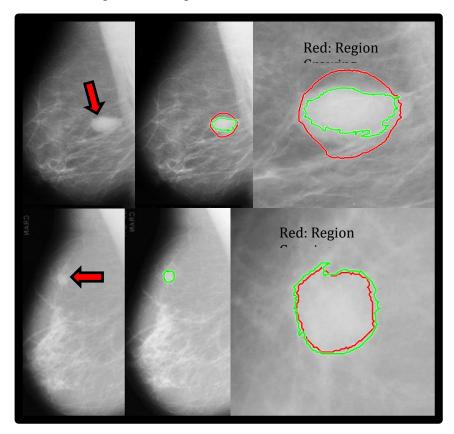

Figure 6. Comparison of our proposed segmentation algorithm with Region Growing method.

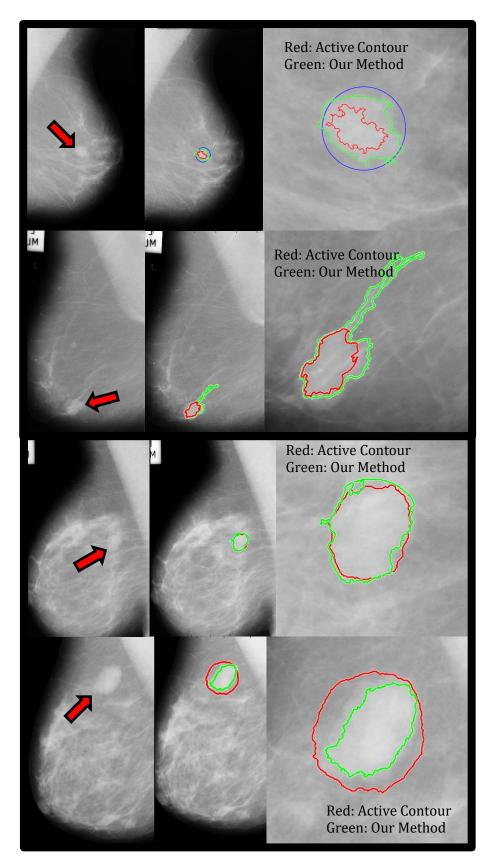

Figure 7. Comparison of our proposed segmentation algorithm with Active Contour method.

#### **5.** Conclusion

For well over two decades, imaging modalities have been used to assist doctors in the detection and diagnosis of, amongst other diseases, breast cancer. Some clear benefits of imaging diagnostics in breast cancer cases are non-invasive evaluation of internal masses, quantitative analysis of breast tissue and tumor masses, telemedicine, as well as digital breast imaging archives. In this paper, we present an overview of research in CAD methods for BRCA. We emphasized the distinction between the different imaging modalities involved in breast cancer diagnosis, and reviewed some of the most prominent feature extracting algorithms and machine learning methods in the present literature. In this review we also sought to provide a thorough and clear introduction to the multidisciplinary field of CAD systems, covering aspects from both radiology and computer vision. In particular, we classified recent publications related to computerized BRCA detection and diagnosis into distinct categories. In this report, we presented:

- An extensive review of the literature involving breast cancer diagnosis, including imaging modalities such as histopathological images, MRI and mammography images.
- State of the art radiomic feature extraction approaches used to solve this problem with data structures and statistical analysis, such as C5.0, KNN, KMC, SVM, FCM, NB, and PaM,
- Some of the current machine learning and image processing methods, such as Wavelet Transform, Fuzzy Systems, Knowledge Learning Systems, Expert Systems, and Neural Networks.
- iv) Finally, we proposed our breast cancer segmentation algorithm and presented some preliminary results. This segmentation algorithm will perform vital feature extraction from mammography images. The creation of a framework combining the aforementioned feature extraction, data-fusion, and machine learning methods capable of significantly reducing the false-negative rate of BRCA screening is of the utmost importance for future development of this field.

#### References

- [1] U.S. Breast Cancer Statistics http://www.breastcancer.org
- [2] Lee CH, Dershaw DD, Kopans D, Evans P, Monsees B, Monticciolo D, et al. Breast cancer screening with imaging: recommendations from the Society of Breast Imaging and the ACR on the use of mammography, breast MRI, breast ultrasound, and other technologies for the detection of clinically occult breast cancer. J Am Coll Radiol 2010;7:18-27.
- [3] Kerlikowske K, Grady D, Barclay J, et al. Effect of age, breast density, and family history on the sensitivity of first screening mammography. JAMA 1996;276:33e8.
- [4] Carney PA, Miglioretti DL, Yankaskas BC, et al. Individual and combined effects of age, breast density, and hormone replacement therapy use on the accuracy of screening mammography. Ann Intern Med 2003;138:168e75.
- [5] Pisano ED, Gatsonis C, Hendrick E, et al. Diagnostic performance of digital versus film mammography for breast-cancer screening. N Engl J Med 2005;353:1773e83.
- [6] Wallis MG, Walsh MT, Lee JR (1991) A review of false negative mammography in a symptomatic population. Clin Radiol 44:13–15
- [7] Murphy IG, Dillon MF, O'Doherty A et al (2007) Analysis of patients with false negative mammography and symptomatic breast carcinoma. J Surg Oncol 96:457–463
- [8] Nelson HD, O'Meara ES, Kerlikowske K, Balch S, Miglioretti D. Factors Associated With Rates of False-Positive and False-Negative Results From Digital Mammography Screening: An Analysis of Registry Data. Ann Intern Med. ;164:226–235. doi: 10.7326/M15-0971
- [9] F. Bray, A. Jemal and N. Grey, "Global cancer transitions according to the Human Development Index (2008-2030): a population-based study". Lancet Oncology, 2012, pp. 790.
- [10] Tabár L, Vitak B, Chen HH, Yen MF, Duffy SW, Smith RA. Beyond randomized controlled trials: organized mammographic screening substantially reduces breast carcinoma mortality. Cancer 2001; 91:1724-31.
- [11] J. Montagner, V. Barra, J. Boire, Synthesis of a functional information with anatomical landmarks by multiresolution fusion of brain images, in: 27<sup>th</sup> Annual International Conference of the Engineering in Medicine and Biology Society, IEEE, 2006, pp. 6547– 6550.
- [12] C. Kavitha, C. Chellamuthu, Multimodal medical image fusion based on integer wavelet transform and neuro-fuzzy, in: 2010 International Conference on Signal and Image Processing (ICSIP), IEEE, 2010, pp. 296–300.
- [13] J. Teng, S. Wang, J. Zhang, X. Wang, Fusion algorithm of medical images based on fuzzy logic, in: Seventh International Conference on Fuzzy Systems and Knowledge Discovery (FSKD), 2010, vol. 2, IEEE, 2010, pp. 546–550.
- [14] Prior FW, Clark K, Commean P, et al. TCIA: an information resource to enable open science. In: Proceedings of the 35th Annual International Conference of the IEEE Engineering in Medicine and Biology Society, Osaka, Japan. July 3–7, 2013:1282–85
- [15] Zhou M, Chaudhury B, Hall LO, et al. Identifying spatial imaging biomarkers of glioblastoma multiforme for survival group prediction. J Magn Reson Imaging 2016;46:115–23
- [16] Aerts HJ, Velazquez ER, Leijenaar RTH, et al. Decoding tumour phenotype by noninvasive imaging using a quantitative radiomics approach. Nat Commun 2014;5:4006 CrossRef Medline
- [17] Gatenby RA, Grove O, Gillies RJ. Quantitative imaging in cancer evolution and ecology. Radiology 2013;269:8–15 CrossRef Medline
- [18] I. Schreer, Dense breast tissue as an important risk factor for breast cancer and implications for early detection, Breast Care 4 (2009) 89–92, doi: 10.1159/000211954.

- [19] J.E. Joy, E.E. Penhoet, D.B. Petitti, I. of M. (US) and N.R.C. (US) C. on N.A. to E.D. and D. of B., Cancer, Benefits and Limitations of Mammography, National Academies Press, US, 2005 https://www.ncbi.nlm.nih.gov/books/NBK22311/ ac- cessed June 8, 2017.
- [20] K. Kerlikowske, P.A. Carney, B. Geller, M.T. Mandelson, S.H. Taplin, K. Malvin, V. Ernster, N. Urban, G. Cutter, R. Rosenberg, R. Ballard-Barbash, Performance of screening mammography among women with and without a first-degree relative with breast cancer, Ann. Intern. Med. 133 (20 0 0) 855–863.
- [21] L. Berlin, Radiologic errors, past, present and future, Diagnosis 1 (2014) 79–84, doi: 10.1515/dx- 2013- 0012.
- [22] J.S. Whang, S.R. Baker, R. Patel, L. Luk, A. Castro, The causes of medical malpractice suits against radiologists in the United States, Radiology 266 (2013) 548–554, doi: 10.1148/radiol.12111119/
- [23] E.A. Sickles, Periodic mammographic follow-up of probably benign lesions: re- sults in 3,184 consecutive cases, Radiology 179 (1991) 463–46 8, doi: 10.114 8/ radiology.179.2.2014293.
- [24] Prior FW, Clark K, Commean P, et al. TCIA: an information resource to enable open science. In: Proceedings of the 35th Annual International Conference of the IEEE Engineering in Medicine and Biology Society, Osaka, Japan. July 3–7, 2013:1282–85
- [25] Zhou M, Chaudhury B, Hall LO, et al. Identifying spatial imaging biomarkers of glioblastoma multiforme for survival group prediction. J Magn Reson Imaging 2016;46:115–23
- [26] Aerts HJ, Velazquez ER, Leijenaar RTH, et al. Decoding tumour phenotype by noninvasive imaging using a quantitative radiomics approach. Nat Commun 2014;5:4006 CrossRef Medline
- [27] Gatenby RA, Grove O, Gillies RJ. Quantitative imaging in cancer evolution and ecology. Radiology 2013;269:8–15 CrossRef Medline
- [28] I. Schreer, Dense breast tissue as an important risk factor for breast cancer and implications for early detection, Breast Care 4 (2009) 89–92, doi: 10.1159/000211954.
- [29] J.E. Joy, E.E. Penhoet, D.B. Petitti, I. of M. (US) and N.R.C. (US) C. on N.A. to E.D. and D. of B., Cancer, Benefits and Limitations of Mammography, National Academies Press, US, 2005 https://www.ncbi.nlm.nih.gov/books/NBK22311/ ac- cessed June 8, 2017.
- [30] L. Berlin, Radiologic errors, past, present and future, Diagnosis 1 (2014) 79–84, doi: 10.1515/dx- 2013- 0012.
- [31] K. Kerlikowske, P.A. Carney, B. Geller, M.T. Mandelson, S.H. Taplin, K. Malvin, V. Ernster, N. Urban, G. Cutter, R. Rosenberg, R. Ballard-Barbash, Performance of screening mammography among women with and without a first-degree relative with breast cancer, Ann. Intern. Med. 133 (20 0 0) 855–863.
- [32] C.P. Behrenbruch, K. Marias, P.A. Armitage, M. Yam, N. Moore, R.E. English, J.M. Brady, MRI–mammography 2D/3D data fusion for breast pathology assessment, in: Medical Image Computing and Computer-Assisted Intervention–MICCAI 2000, Springer, 2000, pp. 307–316.
- [33] F. Arena, T. DiCicco, A. Anand, Multimodality data fusion aids early detection of breast cancer using conventional technology and advanced digital infrared imaging, in: 26th Annual International Conference of the IEEE Engineering in Medicine and Biology Society, 2004, IEMBS'04, vol. 1, IEEE, 2004, pp. 1170–1173.
- [34] G.M. Duarte, G.H. Telles, S.T. Bianchessi, S.R. Segala, M.d.C.L. de Lima, E.C.S. de Camargo Etchebehere, E. Tinois, et al., Fusion of magnetic resonance and scintimammography images for breast cancer evaluation: a pilot study, Ann. Surg. Oncol. 14 (10) (2007) 2903–2910.

- [35] L. Vivona, D. Cascio, F. Fauci, and G. Raso, Fuzzy technique for microcalcifications clustering in digital mammograms, BMC medical imaging, vol. 14, no. 1, p. 23, 2014.
- [36] G.L. Rogova, P.C. Stomper, Information fusion approach to microcalcification characterization, Inform. Fus. 3 (2) (2002) 91–102.
- [37] M. Dietzel, T. Hopp, N. Ruiter, R. Zoubi, I.B. Runnebaum, W.A. Kaiser, P.A. Baltzer, Fusion of dynamic contrast-enhanced magnetic resonance mammography at 3.0T with Xray mammograms: Pilot study evaluation using dedicated semi-automatic registration software, Euro. J. Radiol. 79 (2) (2011) e98–e102.
- [38] McCormack VA, dos Santos Silva I. Breast density and parenchymal patterns as markers of breast cancer risk: a metaanalysis. Cancer Epidemiol Biomarkers Prev. 2006;15:1159–69.
- [39] Aitken Z, McCormack VA, Highnam RP, Martin L, Gunasekara A, Melnichouk O, et al. Screen-film mammographic density and breast cancer risk: a comparison of the volumetric standard mammogram form and the interactive threshold measurement methods. Cancer Epidemiol Biomarkers Prev. 2010;19:418–28.
- [40] Yaghjyan L, Colditz GA, Collins LC, Schnitt SJ, Rosener B, Vachon C, et al. Mammographic breast density and subsequent risk of breast cancer in postmenopausal women according to tumor characteristics. J Natl Cancer Inst. 2002;94:1546–54.
- [41] Park IH, Ko K, Joo J, Park B, Jung SY, Lee S, et al. High volumetric breast density predicts risk for breast cancer in postmenopausal, but not premenopausal Korean Women. Ann Surg Oncol. 2014;21:4124–32.
- [42] Chrddad A, Czene K, Eriksson M, Li J, Eastone D, Hall P, Humphreys K. Area and volumetric density estimation in processed full-field digital mammograms for risk assessment of breast cancer. PLoS One. 2014;9:e110690.
- [43] R. Gorniak, E. Kramer, G.Q. Maguire Jr, M.E. Noz, C. Schettino, M.P. Zeleznik, Evaluation of a semiautomatic 3D fusion technique applied to molecular imaging and MRI brain/frame volume data sets, J. Med. Syst. 27 (2) (2003) 141–156.
- [44] Boetes C, Stoutjesdijk M. MR imaging in screening women at increased risk for breast cancer. Magn Reson Imaging Clin N Am 2001; 9:357-372
- [45] Meijers-Heijboer H, van Geel B, van Putten WLJ, et al. Breast cancer after prophylactic bilateral mastectomy in women with a BRCA1 or BRCA2 mutation. N Engl J Med2001; 345:159-164.
- [46] William H. Wolberg et al., "Computer-Generated Nuclear Features Compared With Axillary Lymph Node Status and Tumor Size as Indicators Of Breast Cancer Survival", URL: https://dollar.biz.uiowa.edu/~street/research/hupath02.pdf, Pages: 1086-1091
- [47] E. Segal, CB. Sirlin, C. Ooi, "Decoding global gene expression programs in liver cancer by noninvasive imaging," Nat Biotechnol, 2007, pp. 675-80.
- [48] S. Yamamoto, R. L. Korn and R. Oklu. "ALK molecular phenotype in non-small cell lung cancer: CT radiogenomic characterization," Radiology, 2014, pp 568.
- [49] HJ. Aerts, ER. Velazquez and RT. Leijenaar, "Decoding tumour phenotype by noninvasive imaging using a quantitative radiomics approach," Nat Commun, 2014, pp.55-60.
- [50] H. Ponce and M. de Lourdes Martinez-Villaseñor, "Interpretability of artificial hydrocarbon networks for breast cancer classification," International Joint Conference on Neural Networks (IJCNN), Anchorage, AK, pp. 3535-3542,2017.
- [51] El Aboudi N, Benhlima L. Big Data Management for Healthcare Systems: Architecture, Requirements, and Implementation. Adv Bioinformatics. 2018;2018:4059018. Published 2018 Jun 21. doi:10.1155/2018/4059018

- [52] A. Samani, J. Bishop, D. B. Plewes, "A Constrained Modulus Reconstruction Technique for Breast Cancer Assessment." IEEE Trans. Med. Imaging 20(9), 877-885, 2001.
- [53] Baum, M. Unlu, and L. Wei, "Intermodality nonrigid breastimage registration," presented at IEEE International Symposium on Biomedical Imaging: Nano to Macro, April 15-18, 2004, 2004.
- [54] A. Krol, M.Z. Unlu, K. G. Baum, J. A. Mandel, W. Lee, I. L. Coman, E. D. Lipson, D. H. Feiglin; "MRI/PET Nonrigid Breast-Image Registration Using Skin Fiducial Markers", Physica Medica European Journal of Medical Physics, 2006- in print.
- [55] T. Porter and T. Duff, "Compositing Digital Images," SIGGRAPH '84 ConfProc (11th Annu Confon Comput Graph and Interact Tech), vol. 18, pp. 253-259, 1984.
- [56] P. G. Spetsieris, V. Dhawan, T. Ishikawa, and D. Eidelberg, "Interactive visualization of coregistered tomographic images," presented at Biomedical Visualization Conference, Atlanta, GA, USA, 1995.
- [57] J. C. Russ, The Image Processing Handbook, Fourth ed: CRC Press, Inc., 2002.
- [58] A. T. Agoston, B. L. Daniel, R. J. Herfkens, D. M. Ikeda, R. L. Birdwell, S. G. Heiss, and A. M. Sawyer-Glover, "Intensity-modulated parametric mapping for simultaneous display of rapid dynamic and high-spatial-resolution breast MR imaging data", Radiographics, 21, 217-26. 2001.
- [59] M. K. Sammi, C. A. Felder, J. S. Fowler, J.-H. Lee, A. V. Levy, X. Li, J. Logan, I. Palyka, W. D. Rooney, N. D. Volkow, G.-J. Wang, and C. S. Springer Jr, "Intimate Combination of Low- and High-Resolution Image Data: I. Real-Space PET and H20 MRI, PETAMRI," Magnetic resonance in medicine, vol. 42, pp. 345-360, 1999.
- [60] R. Kapoor, A. Dutta, D. Bagai, T. S. Kamal, Fusion for registration of medical imagesa study, in: Proceedings of the 32nd Applied Imagery Pattern Recognition Workshop, 2003, IEEE, 2003, pp. 180–185.
- [61] Q. Zhang, W. Tang, L. Lai, W. Sun, K. Wong, Medical diagnostic image data fusion based on wavelet transformation and self-organising features mapping neural networks, in: Proceedings of 2004 International Conference on Machine Learning and Cybernetics, 2004, vol. 5, IEEE, 2004, pp. 2708–2712.
- [62] Q. Zhang, M. Liang, W. Sun, Medical diagnostic image fusion based on feature mapping wavelet neural networks, in: Proceedings of the Third International Conference on Image and Graphics, 2004, IEEE, 2004, pp. 51–54.
- [63] K. Yuanyuan, L. Bin, T. Lianfang, M. Zongyuan, Multi-modal medical image fusion based on wavelet transform and texture measure, in: Chinese Control Conference, 2007, CCC 2007, IEEE, 2007, pp. 697–700.
- [64] B. Alfano, M. Ciampi, G.D. Pietro, A wavelet-based algorithm for multimodal medical image fusion, in: Semantic Multimedia, Springer, 2007, pp. 117–120.
- [65] S. Kor, U. Tiwary, Feature level fusion of multimodal medical images in lifting wavelet transform domain, in: 26th Annual International Conference of the IEEE on Engineering in Medicine and Biology Society, 2004, IEMBS'04, vol. 1, IEEE, 2004, pp. 1479–1482.
- [66] S. Garg, K. U. Kiran, R. Mohan, U. Tiwary, Multilevel medical image fusion using segmented image by level set evolution with region competition, in: 27th Annual International Conference of the Engineering in Medicine and Biology Society, 2005, IEEE-EMBS 2005, IEEE, 2006, pp. 7680–7683.
- [67] L. Bin, T. Lianfang, K. Yuanyuan, Y. Xia, Parallel multimodal medical image fusion in 3D conformal radiotherapy treatment planning, in: The 2<sup>nd</sup> International Conference on Bioinformatics and Biomedical Engineering, 2008, ICBBE 2008, IEEE, 2008, pp. 2600– 2604.

- [68] M. Ciampi, Medical image fusion for color visualization via 3D RDWT, in: 10<sup>th</sup> IEEE International Conference on Information Technology and Applications in Biomedicine (ITAB), 2010, IEEE, 2010, pp. 1–6.
- [69] J. Montagner, V. Barra, J. Boire, Synthesis of a functional information with anatomical landmarks by multiresolution fusion of brain images, in: 27<sup>th</sup> Annual International Conference of the Engineering in Medicine and Biology Society, IEEE, 2006, pp. 6547– 6550.
- [70] H. Li, R. Deklerck, B. De Cuyper, A. Hermanus, E. Nyssen, J. Cornelis, Object recognition in brain CT-scans: knowledge-based fusion of data from multiple feature extractors, IEEE Trans. Med. Imag. 14 (2) (1995) 212–229.
- [71] W. Dou, S. Ruan, Q. Liao, D. Bloyet, J.-M. Constans, Knowledge based fuzzy information fusion applied to classification of abnormal brain tissues from MRI, in: Proceedings of the Seventh International Symposium on Signal Processing and its Applications, 2003, vol. 1, IEEE, 2003, pp. 681–684.
- [72] M. Raza, I. Gondal, D. Green, R.L. Coppel, Classifier fusion to predict breast cancer tumors based on microarray gene expression data, in: Knowledge- Based Intelligent Information and Engineering Systems, Springer, 2005, pp. 866–874.
- [73] Y. Wu, J. Zhang, C. Wang, S. C. Ng, Linear decision fusions in multilayer perceptrons for breast cancer diagnosis, in: 17th IEEE International Conference on Tools with Artificial Intelligence, 2005, ICTAI 05, IEEE, 2005, p. 2.
- [74] S. Radhouani, J.K. -Cramer, S. Bedrick, B. Bakke, W. Hersh, Using media fusion and domain dimensions to improve precision in medical image retrieval, in: Multilingual Information Access Evaluation II – Multimedia Experiments, Springer, 2010, pp. 223–230.
- [75] J.R. Jensen, W.R. Hersh, Manual query modification and data fusion for medical image retrieval, in: Accessing Multilingual Information Repositories, Springer, 2006, pp. 673– 679.
- [76] D. Racoceanu, C. Lacoste, R. Teodorescu, N. Vuillemenot, A semantic fusion approach between medical images and reports using UMLS, in: Information Retrieval Technology, Springer, 2006, pp. 460–475.
- [77] R. Wasserman, R. Acharya, C. Sibata, K. Shin, A data fusion approach to tumor delineation, in: Proceedings of the International Conference on Image Processing, 1995, vol. 2, IEEE, 1995, pp. 476–479.
- [78] V. Barra, J.-Y. Boire, Automatic segmentation of subcortical brain structures in MR images using information fusion, IEEE Trans. Med. Imag. 20 (7) (2001) 549–558.
- [79] C.-H. Huang, J.-D. Lee, Improving MMI with enhanced-FCM for the fusion of brain MR and SPECT images, in: Proceedings of the 17th International Conference on Pattern Recognition, 2004, ICPR 2004, vol. 3, IEEE, 2004, pp. 562–565.
- [80] W. Dou, S. Ruan, Q. Liao, D. Bloyet, J.-M. Constans, Y. Chen, Fuzzy information fusion scheme used to segment brain tumor from MR images, in: Fuzzy Logic and Applications, Springer, 2006, pp. 208–215.
- [81] X. Tai, W. Song, An improved approach based on FCM using feature fusion for medical image retrieval, in: Fourth International Conference on Fuzzy Systems and Knowledge Discovery, 2007, FSKD 2007, vol. 2, IEEE, 2007, pp. 336–342.
- [82] W. Song, T. Hua, Analytic implementation for medical image retrieval based on FCM using feature fusion with relevance feedback, in: The 2<sup>nd</sup> International Conference on Bioinformatics and Biomedical Engineering, 2008, ICBBE 2008, IEEE, 2008, pp. 2590– 2595.
- [83] Y.-P. Wang, J.-W. Dang, Q. Li, S. Li, Multimodal medical image fusion using fuzzy radial basis function neural networks, in: International Conference on Wavelet Analysis and Pattern Recognition, 2007, ICWAPR'07, vol. 2, IEEE, 2007, pp. 778–782.

- [84] Y. Na, H. Lu, Y. Zhang, Content analysis based medical images fusion with fuzzy inference, in: Fifth International Conference on Fuzzy Systems and Knowledge Discovery, 2008, FSKD'08, vol. 3, IEEE, 2008, pp. 37–41.
- [85] A. Das, M. Bhattacharya, Evolutionary algorithm based automated medical image fusion technique: comparative study with fuzzy fusion approach, in: World Congress on Nature & Biologically Inspired Computing, 2009, NaBIC 2009, IEEE, 2009, pp. 269–274.
- [86] A. Assareh, L. G. Volkert, Fuzzy rule base classifier fusion for protein mass spectra based ovarian cancer diagnosis, in: IEEE Symposium on Computational Intelligence in Bioinformatics and Computational Biology, 2009, CIBCB'09, IEEE, 2009, pp. 193–199.
- [87] S.-H. Lai, M. Fang, Adaptive medical image visualization based on hierarchical neural networks and intelligent decision fusion, in: Proceedings of the 1998 IEEE Signal Processing Society Workshop on Neural Networks for Signal Processing VIII, 1998, IEEE, 1998, pp. 438–447.
- [88] S. Constantinos, M. S. Pattichis, E. M.Tzanakou, Medical imaging fusion applications: an overview, in: Conference Record of the Thirty-Fifth Asilomar Conference on Signals, Systems and Computers, 2001, vol. 2, IEEE, 2001, pp. 1263–1267.
- [89] H. Szu, I. Kopriva, P. Hoekstra, N. Diakides, M. Diakides, J. Buss, J. Lupo, Early tumor detection by multiple infrared unsupervised neural nets fusion, in: Proceedings of the 25th Annual International Conference of the IEEE Engineering in Medicine and Biology Society, 2003, vol. 2, IEEE, 2003, pp. 1133–1136.
- [90] W. Li, X.-f. Zhu, A new algorithm of multi-modality medical image fusion based on pulse-coupled neural networks, in: Advances in Natural Computation, Springer, 2005, pp. 995–1001.
- [91] L. Xiaoqi, Z. Baohua, G. Yong, Medical image fusion algorithm based on clustering neural network, in: The 1st International Conference on Bioinformatics and Biomedical Engineering, 2007, ICBBE 2007, IEEE, 2007, pp. 637–640.
- [92] Y.-P. Wang, J.-W. Dang, Q. Li, S. Li, Multimodal medical image fusion using fuzzy radial basis function neural networks, in: International Conference on Wavelet Analysis and Pattern Recognition, 2007, ICWAPR'07, vol. 2, IEEE, 2007, pp. 778–782.
- [93] Z. Wang, Y. Ma, Medical image fusion using m-PCNN, Inform. Fus. 9 (2) (2008) 176– 185.
- [94] J. Teng, S. Wang, J. Zhang, X. Wang, Neuro-fuzzy logic based fusion algorithm of medical images, in: 3rd International Congress on Image and Signal Processing (CISP), 2010, vol. 4, IEEE, 2010, pp. 1552–1556.
- [95] Y. Wu, C. Wang, S.C. Ng, A. Madabhushi, Y. Zhong, Breast cancer diagnosis using neural-based linear fusion strategies, in: Neural Information Processing, Springer, 2006, pp. 165–175.
- [96] D. Lederman, B. Zheng, X. Wang, X.H. Wang, D. Gur, Improving breast cancer risk stratification using resonance-frequency electrical impedance spectroscopy through fusion of multiple classifiers, Ann. Biomed. Eng. 39 (3) (2011) 931–945.
- [97] M. S. B. Sehgal, I. Gondal, L. Dooley, Support vector machine and generalized regression neural network based classification fusion models for cancer diagnosis, in: Fourth International Conference on Hybrid Intelligent Systems, 2004, HIS'04, IEEE, 2004, pp. 49–54.
- [98] Uma Ojha, Savita Goel, "A study on prediction of breast cancer recurrence using data mining techniques" 7<sup>th</sup> International Conference on Cloud Computing, Data Science& Engineering - Confluence,pp.527- 530,2017
- [99] ANALYZE Software. http://www.mayo.edu/bir/analyze/ANALYZE\_ Main.html
- [100] MEDx Software. http://www.sensor.com/medx\_info/medx\_docs.html
- [101] MNI Software. http://www.bic.mni.mcgill.ca/software/

- [102] Grimson WEL, Leventon M, Ettinger G, et al. Clinical experience with a high precision image-guided neurosurgery system. In: Wells III WM, Colchester A, Delp S, editors. First international conference on medical image computing and computer-assisted intervention. Boston: Springer-Verlag; 1998. p 63–73.
- [103] Colchester ACF, Zhao J, Holton-Tainter KS, et al. Development and preliminary evaluation of Vislan, a surgical planning and guidance system using intra-operative video imaging. Med Image Anal 1996; 191:73–90.
- [104] Galloway RL. Stereotactic frame systems and intraoperative localization devices. In: Maciunas RJ, editor. Interactive image-guided neurosurgery. American Association Neurological Surgeons; 1993. p 9–16.
- [105] Maciunas RJ, Fitzpatrick J, Galloway RL, Allen G. Beyond Stereotaxy: Extreme levels of application accuracy are provided by implantable fiducial markers for interactive imageguided neurosurgery. In: Maciunas RJ, editor. Interactive image-guided neurosurgery. American Association Neurological Surgeons; 1993. p 261–270.
- [106] Peters T, Davey B, Munger P, Comeau R, Evans A, Olivier A. Threedimensional multimodal image-guidance for neurosurgery. IEEE Trans Med Imaging 1996;15:121–128.
- [107] Ryan MJ, Erickson RK, Levin DN, Pelizzari CA, Macdonald RL, Dohrmann GJ. Frameless stereotaxy with real-time tracking of patient head movement and retrospective patient-image registration. J Neurosurgery 1996;85:287–292.
- [108] A.J. Maxwell, Y.Y. Lim, E Hurley, D.G. Evans, A. Howell, S. Gadde, False-Negative MRI Breast Screening in High-Risk Women, Clin Radiol. 2017; 73(3):207-216
- [109] Bukhari H, Shaukat A, Ahmad N. Breast cancer screening; mammography versus dynamic MRI breast. Professional Med J 2017;24(1):42-46.