Multiparametric Deep Learning Tissue Signatures for Muscular Dystrophy: Preliminary Results

Alex E. Bocchieri³, Vishwa S. Parekh^{1,3}, Kathryn R. Wagner⁴, Shivani Ahlawat¹

Vladimir Braverman³, Doris G. Leung⁴, Michael A. Jacobs^{1,2}

 ¹The Russell H. Morgan Department of Radiology and Radiological Sciences, ²Sidney Kimmel Comprehensive Center, The Johns Hopkins University School of Medicine, Baltimore, MD 21205, USA ³Department of Computer Science, The Johns Hopkins University, Baltimore, MD 21218 ⁴Kennedy Krieger Center, Baltimore, MD 21205

Abstract

A current clinical challenge is identifying limb girdle muscular dystrophy 21 (LGMD2I) tissue changes in the thighs, in particular, separating fat, fat-infiltrated muscle, and muscle tissue. Deep learning algorithms have the ability to learn different features by using the inherent tissue contrasts from multiparametric magnetic resonance imaging (mpMRI). To that end, we developed a novel multiparametric deep learning network (MPDL) tissue signature model based on mpMRI and applied it to LGMD21. We demonstrate that the new tissue signature model of muscular dystrophy with the MPDL algorithm segments different tissue types with excellent results.

Keywords: Deep learning, Machine learning, CNN, SSAE, Magnetic resonance imaging, Multiparametric MRI, Muscular dystrophy, Diffusion, Dixon, Tissue signature vector

1. Introduction

Deep learning algorithms are beginning to emerge in radiological applications for segmen- tation and classification of different diseases (Krizhevsky et al., 2012), (Ronneberger et al., 2015), (Litjens et al., 2017). These deep learning algorithms have the ability to learn differ- ent features by using the inherent tissue contrasts from multiparametric magnetic resonance imaging (mpMRI). To that end, we developed a novel multiparametric deep learning net- work (MPDL) tissue signature model based on mpMRI and applied to limb girdle muscular dystrophy 2I (LGMD2I) (Parekh et al., 2018). LGMD2I typically affects the muscles in the shoulder and pelvic girdle (Wicklund and Kissel, 2014). We focused on muscle groups in the thighs, in which separating fat, fat-infiltrated muscle, and muscle tissue can be challenging.

Deep Learning Segmentation of Muscular Dystrophy

2. Methods

We tested the MPDL segmentation with a total cohort of 30 subjects (19 patients and 11 normal subjects) that underwent whole body MRI (WB-MRI) (Leung et al., 2015). All studies were performed under the institutional guidelines for clinical research under a protocol approved by the Johns Hopkins University School of Medicine Institutional Review Board (IRB) and all HIPAA agreements. Whole body-MRI was performed at 3T with a Siemens scanner. WB-MRI sequences were obtained in the axial and coronal planes with continuous table movement (CTM) consisting of of T1, T2, Dixon, and diffusion weighted images. Figure 1 shows a typical WB-MRI and the resulting MPDL segmentation. Apparent Diffusion Coefficient (ADC) of water maps were constructed for quantitative analysis. The tissue signatures were defined for muscle, fat, fat-infiltrated tissue, and bone in the thighs from the Dixon images and used as inputs into a MPDL convolutional neural network (CNN) (Lecun et al., 1998), (Krizhevsky et al., 2012), (Ronneberger et al., 2015).

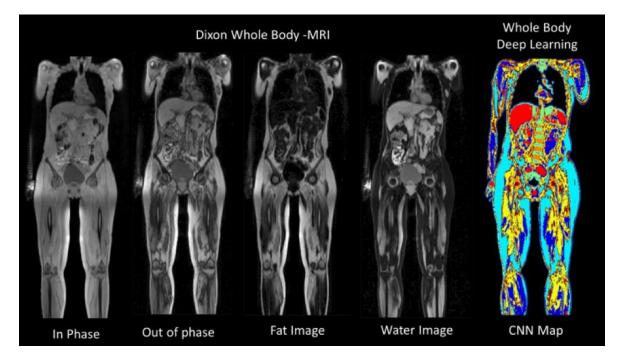

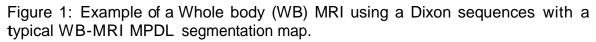

2.1. Multiparametric Deep Learning Tissue Signatures

The MPDL network builds a composite feature representation using the muscular dystrophy tissue signatures defined by a tissue signature vector as gray level intensity values corresponding to each voxel position within the images. Mathematically, the MPDL tissue signatures are defined as follows:

MPDL Tissue Signature =
$$TS^{(\tau)} = \begin{bmatrix} T_1^{(\tau)}, T_2^{(\tau)}, DIXON_n^{(\tau)}, \cdots, DWI_n^{(\tau)} \end{bmatrix}^T$$

Where, (τ) is the tissue type and n the number of the images in the sequence. We defined a tissue signature for each of the following: background, normal muscle, normal fat and fat infiltrated tissue, bone, and

Deep Learning Segmentation of Muscular Dystrophy

skin. The MPDL network was trained on the muscular dystrophy tissue signatures defined from the MR images and shown in Figure 2.

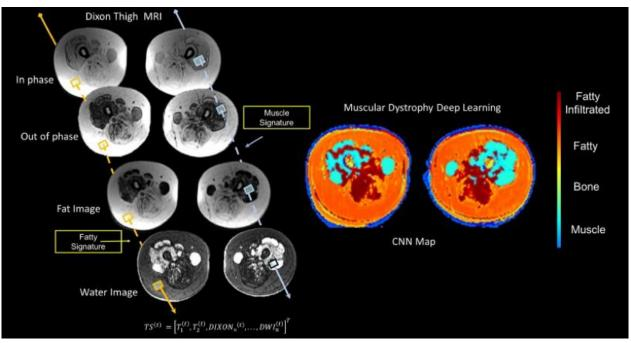

Figure 2: Demonstration of the MPDL tissue signature model and resulting CNN segmentation map.

2.2. Convolutional Neural Network

The patch-based CNN was implemented and trained on the tissue signature image patches of size 5x5xn corresponding to each N dimensional tissue signature. The 5x5 image patch of a tissue signature corresponds to the immediate 5x5 neighborhood of that voxel position. The 2D-CNN consisted of four layers with 128, 64, 32 and 16 filters respectively, followed by a fully connected layer and a SoftMax layer (Nair and Hilton, 2010) and shown in Figure 3. The cross-entropy loss function is used. Training is performed with the Adam optimizer (KIngma and Ba, 2014) with a learning rate of 0.001, momentum = 0.9, $\beta_1 = 0.9$, $\beta_2 = 0.999$, $\varepsilon = 10^{-8}$, and minibatch size of 1024.

2.3. Evaluation

To compare the MPDL segmentation, we used the Eigenimage (EI) algorithm, which is a semisupervised segmentation method to determine muscle and fatty tissue from the Dixon MRI and the MPDL signatures (Windham et al., 1988). Based on the segmentations of the different tissue types, we derived tissue fractions for each of the major tissue types of muscle, fatty, fatty infiltrated, and bone in both cohorts of subjects. The Dice Similarity (DS) metric was used for the overlap evaluation of the segmented regions (Dice, 1945). We calculated the DS metrics and ADC map values from segmented tissue types. A board- certified MSK radiologist confirmed the qualitative verification of the segmented regions. Regions of Interests (ROI) were drawn on the normal muscle and fat infiltrated tissue on the ADC map images for quantitative imaging metrics. Student's two-tailed t-test was used to determine any statistical significance between the ADC values of muscle and fat infiltrated tissue. We set statistical significance at p < 0.05.

3. Results

In this study there were a total of 30 subjects. Nineteen LGMD2I patients ((12 females and seven male (37±13 years old)) and 11 normal volunteers. The Dice metrics of the MPDL segmentation in normal volunteers were 0.92±0.04 for fat and 0.88±0.03 for muscle. In patients, the Dice metrics were 0.81±0.09 for fat and 0.82±0.04 using MPDL CNN. There were significant differences between normal and fat-infiltrated muscle ADC map values (Right Side:1.46±0.21 versus 0.92±0.21x10-3 mm²/s and Left Side:1.45±0.24 versus 0.88±0.20x10-3 mm²/s). There were no differences between each normal thigh muscle ADC values. The CNN segmentation maps of muscle, fat and fat infiltrated tissue was qualitatively confirmed by the radiologist.

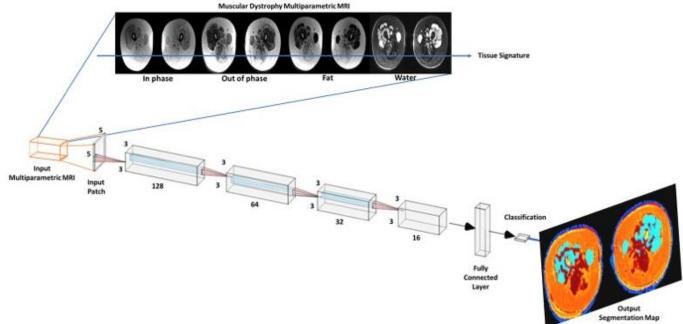

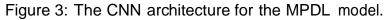

4. Conclusion

We have introduced a new tissue signature model of fat and muscle in LGMD2I muscular dystrophy patients that can be used as inputs into an MPDL network algorithm. The application of the MPDL tissue signature model resulted in excellent segmentation and classification of different tissue types in muscle and fat infiltration of muscle in muscular dystrophy. We could use these heterogeneous regions within the muscle for further classification of the degrees of muscle replacement by fat in muscular dystrophy using quantitative ADC maps.

There are ongoing research studies to compare the MPDL CNN results to Stacked Sparse Autoencoders and U-Net DLN. These initial results need to be validated in a larger cohort of subjects and more specifically to the present study, any assessment of the clinical value of MPDL network will require additional studies in a larger patient population with a prospective trial with subsequent followup and clinical correlation using MPDL. This would provide us with new data to explore the exact application and methods to apply to larger studies. In conclusion, we have demonstrated that integrated MPDL methods accurately segmented and classified different muscular dystrophy tissue from multiparametric muscular dystrophy MRI.

Acknowledgments

National Institutes of Health (NIH) grant numbers: 5P30CA006973 (Imaging Response Assessment Team - IRAT), U01CA140204, 1R01CA190299, and the Tesla K40s used for this research were donated by the NVIDIA Corporation

References

- 1. L. R. Dice. Measures of the amount of ecologic association between species. *Ecology*, 26(3): 297–302, 1945.
- 2. Diederik P. Kingma and Jimmy Ba. Adam: A method for stochastic optimization, 2014. Alex Krizhevsky, Ilya Sutskever, and Geoffrey E. Hinton. Imagenet classification with deep convolutional neural networks. In *Proceedings of the 25th International Conference on Neural Information Processing Systems Volume 1*, NIPS'12, pages 1097–1105, 2012.
- 3. Y. Lecun, L. Bottou, Y. Bengio, and P. Haffner. Gradient-based learning applied to document recognition. *Proceedings of the IEEE*, 86(11):2278–2324, Nov 1998.
- 4. D. G. Leung, J. A. Carrino, K. R. Wagner, and M. A. Jacobs. Whole-body magnetic resonance imaging evaluation of facioscapulohumeral muscular dystrophy. *Muscle & Nerve*,52(4):512–520, 2015.
- Geert Litjens, Thijs Kooi, Babak Ehteshami Bejnordi, Arnaud Arindra Adiyoso Setio, Francesco Ciompi, Mohsen Ghafoorian, Jeroen A.W.M. van der Laak, Bram van Gin- neken, and Clara I. Sánchez. A survey on deep learning in medical image analysis. *Medical Image Analysis*, 42:60 – 88, 2017.
- 6. Vinod Nair and Geoffrey E. Hinton. Rectified linear units improve restricted boltzmann machines. In *Proceedings of the 27th International Conference on International Conference on Machine Learning*, ICML'10, pages 807–814, 2010.
- 7. Vishwa S. Parekh, Katarzyna J. Macura, Susan Harvey, Ihab Kamel, Riham El-Khouli, David A. Bluemke, and Michael A. Jacobs. Multiparametric Deep Learning Tissue Signa- tures for a Radiological Biomarker of Breast Cancer: Preliminary Results. *arXiv e-prints*, art. arXiv:1802.08200, Feb 2018.
- 8. Olaf Ronneberger, Philipp Fischer, and Thomas Brox. U-net: Convolutional networks for biomedical image segmentation. In *Medical Image Computing and Computer-Assisted Intervention MICCAI 2015*, pages 234–241, 2015.
- 9. Matthew P. Wicklund and John T. Kissel. The limb-girdle muscular dystrophies. *Neurologic Clinics*, 32(3):729 749, 2014. Myopathies.
- 10. J. P. Windham, M. A. Abd-Allah, D. A. Reimann, J. W. Froelich, and A. M. Haggar. Eigenimage filtering in mr imaging. *Journal of Computer Assisted Tomography*, 12(1):1–9, 1988.