Contrast Enhancement of Medical X-Ray Image Using Morphological Operators with Optimal Structuring Element

Rafsanjany Kushol*, Md. Nishat Raihan[†], A. B. M. Ashikur Rahman[‡] and Md Sirajus Salekin[§]

*^{†‡}Department of Computer Science and Engineering, Islamic University of Technology, Dhaka, Bangladesh [§]Department of Computer Science and Engineering, University of South Florida, Florida, United States

*kushol@iut-dhaka.edu, [†]nishatraihan@iut-dhaka.edu, [‡]ashikiut@iut-dhaka.edu and [§]salekin@mail.usf.edu

Abstract—To guide surgical and medical treatment X-ray images have been used by physicians in every modern healthcare organization and hospitals. Doctors evaluation process and disease identification in the area of skeletal system can be performed in a faster and efficient way with the help of X-ray imaging technique as they can depict bone structure painlessly. This paper presents an efficient contrast enhancement technique using morphological operators which will help to visualize important bone segments and soft tissues more clearly. Top-hat and Bottom-hat transform are utilized to enhance the image where gradient magnitude value is calculated for automatically selecting the structuring element (SE) size. Experimental evaluation on different x-ray imaging databases shows the effectiveness of our method which also produces comparatively better output against some existing image enhancement techniques.

Index Terms—Bottom-hat, Contrast enhancement, Medical X-ray image, Structuring element size, Top-hat.

I. INTRODUCTION

With the rapid advancement of medical images, it has become quite common to accurately identify the diseases and perform diagnosis automatically in modern healthcare system. In most of the cases, it is essential to enhance the contrast of the image captured from the machine. The enhancement methods are fundamentally a collection of techniques which are applied in order to improve the visual quality of the image. In several types of medical images, proper pathology detection is quite challenging for the human eye. Without necessary contrast enhancement, some images are not always functional. Nowadays, medical image enhancement techniques are playing more and more important roles not only for disease identification but also in critical surgery operation, pregnancy complication monitoring, severe disease screening, health management, early diagnosis etc.

One of the major types of medical images is X-ray image which promoted the world of medical science in an advanced stage. When X-rays pass through human body it travels through the skin easily but takes a little bit more time to cross the bone segment. Thus produce a brighter region around bone-like structure in the photographic plane. There are far too many applications of X-ray images not only in medical science but also in some real-life scenarios. The most common applications are the detection of broken bones inside human body, detection of several types of diseases, assisting doctors during surgical treatment, and the radiation therapy. However, an X-ray image of human chest is a powerful way of human identification system during mass disasters [1]. Other than medical diagnostic applications, the X-ray imaging technique is applied for the airport luggage security measures to check dangerous or harmful items as well as quality monitoring program of different packaged components.

Medical science recognizes different types of X-ray images. Chest X-ray (CXR) images are prescribed in case of shortness of breath, fever, chest pain etc. Furthermore, different types of lung diseases like lung cancer, pneumonia, and pulmonary edema can be confirmed by CXR report. Dental X-ray guides physicians to identify oral and teeth related diseases. Another important type is the bone X-ray which provides a high level of details about bones and supporting tissues of different parts of the body. In case of bone X-ray images, detection of broken or cracked bones and related diseases can be identified straight from the X-ray image. Joint abnormalities of different bone segments of the body like arm, knee, foot, hip, wrist, shoulder etc. can be determined from bone X-ray images. Moreover, Xray images are also helpful to analyze pathology like kidney stones as well as orthopedic implant.

X-ray images are commonly grey-scale image with a high amount of noise and a low level of intensity. However, the contrast in the image and the boundary representation is comparatively poor and weak [2]. With very limited information and low-quality image, visually feature extraction from these X-ray images is quite a challenging task. The quality of these images can be enhanced by applying some contrast enhancement techniques. Thus segmentation and feature extraction from these images can be performed with more efficiency and comfort.

This study presents an efficient and robust contrast enhancement technique for different X-ray images using morphological operator top-hat and bottom-hat transform where the SE size is selected automatically from the gradient magnitude value.

II. LITERATURE REVIEW

Due to the huge amount of applications in the area of our lives, especially in the diagnosis of the medical diseases, the research field of medical image enhancement is a prominent one. Some research works in the area of X-ray imaging fully focused on image enhancement whereas a few papers focused on segmenting different parts or tissues after applying an image enhancement algorithm as a pre-processing step. Table I shows a complete summary of all the related works.

There are quite some notable works on X-ray images of the chest in recent years. A two-scale Retinex with different weighted factors was implemented by Chen and Zou [3] for enhancing the contrast of CXR images. While examining an X-ray image of the chest, it is important to know from which viewing angle it is observed. Xue et al. [4] developed a methodology to detect whether a CXR image is the frontal view or the lateral view based on histogram of oriented gradients and contour based shape descriptor. A deep learning model based on Convolution Neural Network (CNN) and Recurrent Neural Network (RNN) is also designed by Shin et al. [5] to detect common diseases from CXR images as well as provide information about severity, location, and the affected organs. Rajpurkar et al. [6] developed their own algorithm CheXNet based on a 121 layered CNN which can detect radiologist-level pneumonia from X-ray images of the chest.

In case of dental X-ray images sometimes also referred to as DXR images, these are used to detect several types of dental diseases, cracks and the overall condition of the teeth. A comparative analysis of four prominent enhancement methods is performed by Ahmad et al. [7] for DXR images. They are adaptive histogram equalization (AHE), contrast limited adaptive histogram equalization (CLAHE), sharp contrast limited adaptive histogram equalization (SCLAHE), and median adaptive histogram equalization (MAHE). Naam et al. [8] implemented a Multiple Morphological Gradient (mMG) method on panoramic DXR images to diagnose dental decay originated from bacterial infections. On the other hand, Ngan et al. [9] designed a framework where the image of dental X-ray is segregated into some segments first and then detect the potential diseases using fuzzy aggregation operators and Affinity Propagation Clustering (APC+).

For X-ray images of bones, it is important to enhance the quality of the image as it consists of a lot of critical information in it. An image enhancement technique based on image fusion using a discrete wavelet transform and Wiener filter is developed by Khan et al. [10] for X-ray images. Yijiang Zhang [11] implemented Fruit Fly optimization algorithm to enhance the quality of the medical X-ray image. Huang et al. [12] suggested a noise removal and contrast enhancement method based on two-stage filtering, adaptive filtering and bilateral filtering. They improved the contrast by applying grey-level morphology and CLAHE. On the other hand, Rui and Guoyu [13] used a different type of filter called TV-Homomorphic filter which was able to balance the brightness and enhancing the detail information.

III. PROPOSED METHOD

A. Apply Combined Top-hat and Bottom-hat Transform

To perform contrast enhancement of the image, feature extraction, and background equalization morphological tophat and bottom-hat transform have been utilized regularly in the area of digital image processing. The result of top-hat is constructed from the difference between the input image and its opening with an SE whereas the difference between the closing by an SE and the input image represents the output of bottom-hat transform. In case of top-hat transform bright objects are fetched which are shorter than the SE. On the other hand, dark elements are retrieved with bottom-hat transform which are smaller than the SE. Therefore by combining the addition result of top-hat and subtraction result of bottomhat with its original image, we can produce an enhanced image where the important objects will be visualized more

TABLE I: SUMMARY OF RELATED WORKS

X-Ray Type	Work	Year	Method Used
Chest	Chen and Zou [3]	2009	Two-scale Retinex with different weighted factors
	Xue et al. [4]	2015	Histogram of Oriented Gradients and Contour-based shape descriptor
	Shin et al. [5]	2016	CNN and Recurrent Neural Network (RNN)
	Rajpurkar et al. [6]	2017	121 layered CNN
Dental	Ahmad et al. [7]	2012	AHE, CLAHE, SCLAHE MAHE
	Naam et al. [8]	2016	Multiple Morphological Gradient (mMG)
	Ngan et al. [9]	2016	Fuzzy Aggregation Operators and Affinity Propagation Clustering
Bone or Mixed	Khan et al. [10]	2016	Discrete Wavelet transform and Wiener filter
	Yijiang Zhang [11]	2016	Fruit Fly optimization algorithm
	Huang et al. [12]	2016	Adaptive filtering, Bilateral filtering and CLAHE
	Rui and Guoyu [13]	2017	TV-Homomorphic filter

apparently. Fig. 1 shows the individual output of top-hat, bottom-hat, and combined transform result. The equation for top-hat, bottom-hat, and enhanced image can be measured as follows where A is the input image, B is the structuring element, \circ means opening and \bullet indicates closing.

$$A_{top} = A - (A \circ B) \tag{1}$$

$$A_{bot} = (A \bullet B) - A \tag{2}$$

$$A_{enhance} = A + A_{top} - A_{bot} \tag{3}$$

B. Finding Optimal Structuring Element (SE) Size

Changing the size of the SE can significantly shift the enhancement performance. Automatic and appropriate selection of the SE size is the most challenging and important task to achieve a better result. Fig. 2 shows an example of output variation for taking different SE size of an X-ray image. Firstly, the disk type of SE shape is picked because of its rotation invariance property. Next, for automatically selecting the SE size, the process of Kushol et al. [14] is followed where Edge content (EC) based contrast matrix is measured. We start our search with a small value of SE and calculate the value of EC. Then gradually increasing the value of SE also results in an increased value in EC. The increasing behavior becomes steady after a certain amount of iterations which suggests the most contrast enhanced image possible with the given Aenhance equation. The value of EC is basically generated from the magnitude of the gradient vector where (x, y) is any pixel position of the input image A and $m \times n$ is an image block size. The following equations represent the process of measuring EC value. Here, $1 \le x \le m$ and $1 \le y \le n$.

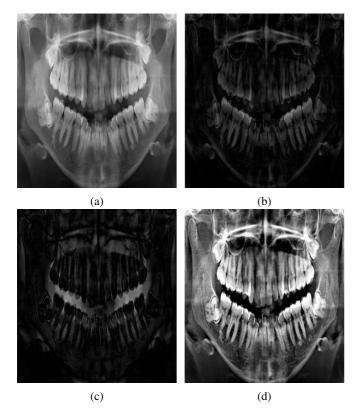

Fig. 1: Original dental X-ray image (a), output after applying top-hat transform (b), output after applying bottom-hat transform (c), output after applying combined equation $A_{enhance}$ (d).

$$\nabla A(x,y) = \begin{bmatrix} G_x \\ G_y \end{bmatrix} = \begin{bmatrix} \frac{\partial}{\partial x} A(x,y) \\ \frac{\partial}{\partial y} A(x,y) \end{bmatrix}$$
(4)

$$EC = \frac{1}{(m \times n)} \sum_{x} \sum_{y} |\nabla A(x, y)|$$
(5)

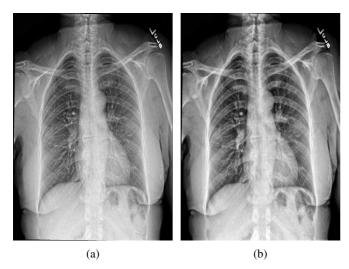

Fig. 2: Different output for taking different SE size. The size of SE is 5 for (a) and the size of SE is 15 for (b) which is more enhanced than (a).

IV. EXPERIMENTAL RESULT

The experiment is performed in MATLAB software with a system environment of 2.20 GHz processor and 8 GB RAM. At first, we have collected all publicly available benchmark X-ray image datasets to verify the efficiency of our proposed method. Different datasets focus on the different skeletal area of the body such as chest, teeth, knee etc. Furthermore, the resolution and format of the images are different from each other which help to justify the robustness of our proposed idea.

A. Dataset

We have used six different datasets [15] [19] for our experiment to test how our proposed method performs. Firstly, the Montgomery County chest X-ray set [15] is used which contains 138 frontal CXR images from Montgomery Countys Tuberculosis screening program. It includes 80 normal cases and 58 cases with manifestations of TB. Secondly, from the same work, Shenzhen chest X-ray set [15] is used, which consists of 662 frontal CXR images. Here, the number of normal cases and cases with manifestations of TB are 326 and 336 respectively. These two datasets are very well organized and comprise the patients age, gender, and lung abnormality information for each image.

Thirdly, the dataset evaluated by Wang et al. [16] is used. It contains 400 dental X-ray images in TIFF format and these were explored by certified doctors to label them. Fourthly, the JSRT dataset [17] is used which consists of 247 images of chest X-ray from 13 medical institutions in Japan. This dataset is quite old but heavily used in the field of X-ray image analysis. It has 154 CXR images with a lung nodule and rest of the 93 radiographs without a lung nodule.

Another great work, the ChestX-ray8 dataset [18] is tested which is the largest database we have worked with. From 32,717 unique patients, it creates 108,948 frontal view X-ray images with eight disease image labels. The eight types of diseases are Atelectasis, Cardiomegaly, Effusion, Infiltration, Mass, Nodule, Pneumonia, and Pneumothorax.

Finally, a publicly available dataset provided by Demner-Fushman et al. [19] is evaluated which is published through the National Library of Medicine (NLM) image retrieval services (Open-i). It consists of 7470 chest X-ray images both in DICOM and PNG format where most of the images are collected from the Indiana University hospital network. Table II depicts the summary of the aforementioned publicly available databases with major information.

B. Comparison with another method

We have compared our proposed method with one prominent image enhancement method CLAHE which is frequently used to enhance different types of medical images. The size of tiles by row and column was 8×8 whereas the number of bins for the histogram was 128 to implement the CLAHE method on MATLAB. Fig. 3 and Fig. 4 show the comparison of the output result of our method with CLAHE where the sample images are taken from ChestX-ray8 [18] and NLM (Open-i) dataset [19] respectively. In both of the images, we can observe that our proposed method generates more visually improved and clear output result which will eventually help the physicians to correctly identify the proper disease.

TABLE II: SUMMARY OF PUBLICLY AVAILABLE X-RAY IMAGE DATASET

Database Name	Year	Attributes
Montgomery County chest X-ray set [15]	2014	Number of Images: 138 Medical Organ: Chest (Frontal) Image Type: PNG Image Resolution: 4020×4892 or 4892×4020 pixels
Shenzhen chest X-ray set [15] 201		Number of Images: 662 Medical Organ: Chest (Frontal) Image Type: PNG Image Resolution: 3K×3K pixels
Dataset used by Wang et al. [16]	2016	Number of Images: 400 Medical Organ: Dental Image Type: TIFF Image Resolution: 1935 × 2400 pixels
JSRT Database 200		Number of Images: 247 Medical Organ: Chest, Lung Image Resolution: 2048 × 2048 pixels
ChestX-ray8 [18]	2017	Number of Images: 108948 Medical Organ: Chest (Frontal) Image Resolution: 2000 × 3000 pixels
NLM (Open-i) 2015 Dataset [19]		Number of Images: 7470 Medical Organ: Chest Image Type: PNG and DICOM

V. CONCLUSION

To speed up the diagnosis process in the medical health community, image enhancement plays an important role. Time consumption can be reduced significantly by assisting doctors with a clear image view. However, accuracy in correct disease detection is the most vital factor which can be increased through contrast enhanced image. The method proposed in this paper can automatically enhance the contrast of different X-ray images even if the resolution of the image is increased. Our future work can be segmentation of a specific region of interest for the identification of specific disease. For example, Heart, lung, clavicles etc. can be segmented from a clear chest X-ray image.

REFERENCES

- R. Ishigami, T.T. Zin, N. Shinkawa, R. Nishii, Human identification using X-Ray image matching. In Proceedings of the International Multi Conference of Engineers and Computer Scientists 2017 (Vol. 1).
- [2] R. Ramani, N. S. Vanitha, and S. Valarmathy, The pre-processing techniques for breast cancer detection in mammography images, Int. J. Image, Graph. Signal Process, vol. 5, no. 5, 2013, pp. 4754
- [3] S. Chen, and L. Zou, Chest Radiographic Image Enhancement Based on Multi-Scale Retinex Technique. In Bioinformatics and Biomedical Engineering, 2009. ICBBE 2009. 3rd Int. Conf. on (pp. 1-3). IEEE.
- [4] Z. Xue, D. You, S. Candemir, S. Jaeger, S. Antani, L.R. Long, and G.R. Thoma, Chest x-ray image view classification. In Computer-Based Medical Systems (CBMS), 2015 IEEE 28th International Symposium on (pp. 66-71). IEEE.
- [5] H.C. Shin, K. Roberts, L. Lu, D. Demner-Fushman, J. Yao, and R.M. Summers, Learning to read chest x-rays: Recurrent neural cascade model for automated image annotation. In Proceedings of the IEEE conf. on computer vision and pattern recognition 2016 (pp. 2497-2506)
- [6] P. Rajpurkar, J. Irvin, K. Zhu, B. Yang, H. Mehta, T. Duan, D. Ding, A. Bagul, C. Langlotz, K. Shpanskaya, and M.P. Lungren, Chexnet: Radiologist-level pneumonia detection on chest x-rays with deep learning. arXiv preprint arXiv:1711.05225 (2017).
- [7] S.A. Ahmad, M.N. Taib, N.E.A. Khalid, and H. Taib, An analysis of image enhancement techniques for dental X-ray image interpretation. Int. Journal of Machine Learning and Computing, 2(3), 2012, p.292.

- [8] J. Naam, J. Harlan, S. Madenda, and E.P. Wibowo, The Algorithm of Image Edge Detection on Panoramic Dental X-Ray Using Multiple Morphological Gradient (mMG) Method Int. J. on Advanced Science, Engineering and Information Technology, 6(6), 2016, pp.1012-1018.
 [9] T.T. Ngan, T.M. Tuan, N.H. Minh, and N. Dey, Decision making based
- [9] T.T. Ngan, T.M. Tuan, N.H. Minh, and N. Dey, Decision making based on fuzzy aggregation operators for medical diagnosis from dental X-ray images. Journal of medical systems, 40(12), 2016, p.280.
- [10] S.U. Khan, W.Y. Chai, C.S. See, and A. Khan, X-ray image enhancement using a boundary division wiener filter and wavelet-based image fusion approach. Journal of Information Processing Systems, 12(1), 2016, pp.35-45.
- [11] Y. Zhang. X-Ray Image Enhancement using the Fruit Fly Optimization Algorithm. International Journal of Simulation–Systems, Science and Technology, 17(36), 2016.
- [12] R.Y. Huang, L.R. Dung, C.F. Chu, and Y.Y. Wu, Noise Removal and Contrast Enhancement for X-Ray Images. Journal of Biomedical Engineering and Medical Imaging, 3(1), 2016, p.56.
- [13] W. Rui, and W. Guoyu, Medical X-ray image enhancement method based on TV-homomorphic filter. In Image, Vision and Computing (ICIVC), 2017 2nd Int. Conf. on (pp. 315-318). 2017, IEEE.
- [14] R. Kushol, M.H. Kabir, M.S. Salekin, and A.A. Rahman, Contrast Enhancement by Top-Hat and Bottom-Hat Transform with Optimal Structuring Element: Application to Retinal Vessel Segmentation. In International Conference Image Analysis and Recognition (pp. 533-540). 2017, Springer, Cham.
- [15] S. Jaeger, S. Candemir, S. Antani, Y.X.J. Wng, P.X. Lu, and G. Thoma, Two public chest X-ray datasets for computer-aided screening of pulmonary diseases. Quantitative imaging in medicine and surgery, 4(6), 2014, p.475.
- [16] C.W. Wang, C.T. Huang, J.H. Lee, C.H. Li, S.W. Chang, M.J. Siao, T.M. Lai, B. Ibragimov, T. Vrtovec, O. Ronneberger, and P. Fischer, A benchmark for comparison of dental radiography analysis algorithms. Medical image analysis, 31, 2016, pp.63-76.
- [17] J. Shiraishi, S. Katsuragawa, J. Ikezoe, T. Matsumoto, T. Kobayashi, K.I. Komatsu, M. Matsui, H. Fujita, Y. Kodera, and K. Doi, Development of a digital image database for chest radiographs with and without a lung nodule: receiver operating characteristic analysis of radiologists' detection of pulmonary nodules. American Journal of Roentgenology, 174(1), 2000, pp.71-74.
 [18] X. Wang, Y. Peng, L. Lu, Z. Lu, M. Bagheri, and R.M. Summers,
- [18] X. Wang, Y. Peng, L. Lu, Z. Lu, M. Bagheri, and R.M. Summers, Chestx-ray8: Hospital-scale chest x-ray database and benchmarks on weakly-supervised classification and localization of common thorax diseases. In Computer Vision and Pattern Recognition (CVPR), 2017 IEEE Conference on (pp. 3462-3471). IEEE.
- [19] D. Demner-Fushman, M.D. Kohli, M.B. Rosenman, S.E. Shooshan, L. Rodriguez, S. Antani, G.R. Thoma, and C.J. McDonald, Preparing a collection of radiology examinations for distribution and retrieval. Journal of the American Medical Informatics Association, 23(2), 2015, pp.304-310.

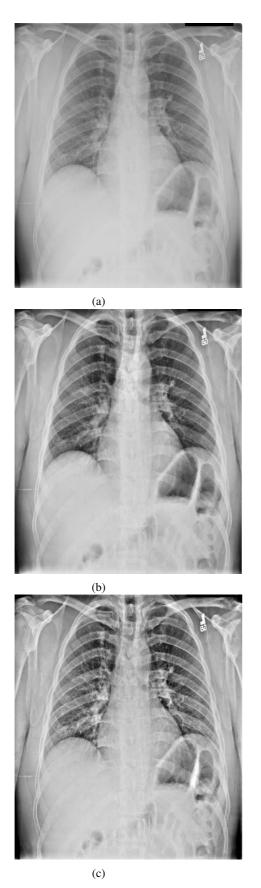

Fig. 3: CXR image taken from ChestX-ray8 [18], (a) original image, (b) CLAHE output, (c) proposed method output.

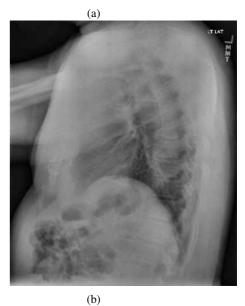

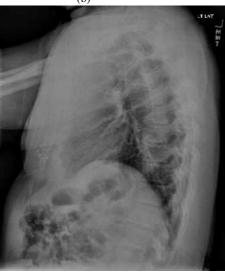



Fig. 4: X-ray image taken from NLM (Open-i) Dataset [19] (a) original image, (b) CLAHE output, (c) proposed method output.