Automatic Classification of Cancerous Tissue in Laserendomicroscopy Images of the Oral Cavity using Deep Learning

Marc Aubreville^{1,*}, Christian Knipfer^{2,3}, Nicolai Oetter^{3,4}, Christian Jaremenko¹, Erik Rodner⁵, Joachim Denzler⁵, Christopher Bohr⁶, Helmut Neumann^{7,3}, Florian Stelzle^{4,3}, and Andreas Maier^{1,3}

- ¹Pattern Recognition Lab, Computer Science, Friedrich-Alexander-Universität Erlangen-Nürnberg
- ²Department of Oral and Maxillofacial Surgery, University Medical Center Hamburg-Eppendorf
- ³ Erlangen Graduate School in Advanced Optical Technologies (SAOT), Friedrich-Alexander-Universität Erlangen-Nürnberg
- ⁴Department of Oral and Maxillofacial Surgery, University Medical Center Erlangen, Friedrich-Alexander- Universität Erlangen-Nürnberg
- ⁵Computer Vision Group, Friedrich-Schiller-Universität Jena, Germany
- ⁶Department of Otorhinolaryngology, Head and Neck Surgery, University Medical Center Erlangen, Friedrich-Alexander-Universität Erlangen-Nürnberg
- ⁷First Department of Internal Medicine, University Medical Center Mainz, Johannes Gutenberg-Universität Mainz *marc.aubreville@fau.de

ABSTRACT

Oral Squamous Cell Carcinoma (OSCC) is a common type of cancer of the oral epithelium. Despite their high impact on mortality, sufficient screening methods for early diagnosis of OSCC often lack accuracy and thus OSCCs are mostly diagnosed at a late stage. Early detection and accurate outline estimation of OSCCs would lead to a better curative outcome and an reduction in recurrence rates after surgical treatment.

Confocal Laser Endomicroscopy (CLE) records sub-surface micro-anatomical images for in vivo cell structure analysis. Recent CLE studies showed great prospects for a reliable, real-time ultrastructural imaging of OSCC in situ.

We present and evaluate a novel automatic approach for a highly accurate OSCC diagnosis using deep learning technologies on CLE images. The method is compared against textural feature-based machine learning approaches that represent the current state of the art.

For this work, CLE image sequences (7894 images) from patients diagnosed with OSCC were obtained from 4 specific locations in the oral cavity, including the OSCC lesion. The present approach is found to outperform the state of the art in CLE image recognition with an area under the curve (AUC) of 0.96 and a mean accuracy of 88.3 % (sensitivity 86.6 %, specificity 90 %).

1 Introduction

Squamous Cell Carcinoma is a form of cancer that originates from squamous cells of the skin or mucous membranes. In the area of the head and neck, the malignant transformation of these cells leads to a worldwide incidence of 1.3 million new cancer cases per year^{1,2}. Most cases of Head and Neck Squamous Cell Carcinoma (HNSCC) are already at an advanced stage when diagnosed which significantly reduces the survival rate after curative treatment³. The gold standard for diagnosis of HNSCC is an invasive biopsy of the lesion, followed by a histopathological assessment⁴. In addition imaging methods such as narrow band imaging³ and Raman spectroscopy^{4,5} are considered as emerging tools used for non-invasive detection of malign neoplasms of the head and neck. Recently, Confocal Laser Endomicroscopy (CLE)⁶, an imaging technique that has been widely used and validated in pathological tissue diagnosis of the gastrointestinal tract^{7,8}, has also been studied for its potential of reliably diagnosing HNSCC in situ^{9,10}.

Compared to bright light endomicroscopy, CLE does not only have the advantage of an exceptionally high magnification of up to $1000x^9$, but also provides a better depth penetration¹¹, allowing for diagnosis of malignancies approximately 100 microns below the surface. For this imaging technology, a fiber bundle that is connected to a laser source in the cyan spectrum (488 nm) is applied on biological tissue in cavities of the human body. A contrast agent (fluorescein) is administered to the patient by i.v.

injection prior to the examination. This agent accumulates in the intercellular gaps and emits light (at 520 nm) upon excitation by the laser light, thus enabling imaging of cell outlines. The beam path, including laser source and a pinhole are constructed in such a way that light reflected from outside the focal plane is geometrically eliminated ^{12,13}. As both, the detector and the laser source, are in the same focal plane, the system is called 'confocal'⁸.

Since the grayscale images of biological cells in its compound as acquired by CLE are unlike other imaging techniques, special training for the pathologist or surgeon interpreting the images is of great importance¹³, and examiner's experience has a distinct influence on the over-all CLE performance¹⁴. Thus, an automatic detection of HNSCC in micro-anatomical imaging techniques (such as CLE) could be a valuable tool for screening without the need of subjective image interpretation and extensive training in image interpretation. With an increased availability of CLE imaging devices, an examiner-independent screening of suspicious tissue could help diagnosing HNSCC at earlier stages and thus improve treatment outcomes.

Besides the diagnosis of cancer, another important field of application of an automatic classification in CLE imaging is the surgical therapy of the malignancy in terms of computer-aided surgery. Finding an adequate resection margin of a tumor is crucial for the overall success of the curative therapy. Failure to find this margin with a subsequent recurrence of the cancer is the most common cause of death for patients with HNSCC¹⁰. Since CLE images are taken at a greater depth than common endoscopic images, a larger field involvement beneath the surface can be detected, which has the potential to reduce morbidity and mortality after surgery¹⁰.

1.1 Automatic Classification of CLE images

The image sequences acquired using CLE imaging are very different to other forms of medical images, as they display a small horizontal layer, up to $100\,\mu\text{m}$ beneath the surface of the probe¹⁵. For the present study, images were acquired using a standalone probe-based CLE system (Cellvizio, Mauna Kea Technologies, Paris, France). The probes used for imaging were CystoFlex UHD R and ColoFlex UHD, both having a similar field of view and penetration depth. The inspected area is approximately $250\,\mu\text{m}$ in width and height, with a total number of 576 px. Automatic classification using CLE imaging has already been proven to show valid results in clinical studies^{16–18}. However, for each anatomical location, CLE images differ as the tissue under observation also differs. André *et al.* have shown that automatic image recognition using probe-based CLE can be used successfully for detection of neoplastic tissue in the colon region¹⁶. Their results indicate that automatic recognition can yield similar results to the diagnosis by endoscopy experts. Kamen *et al.* have successfully applied machine learning techniques on CLE images of brain tumors.¹⁷

Jaremenko *et al.* have first employed automatic image recognition on CLE images of the oral cavity, using the classical pattern recognition workflow with a number of textural features (local binary pattern (LBP), gray-level coocurrence matrix (GLCM) or local histogram statistics) and subsequent machine learning techniques (random forest (RF) and support vector machine) for the classification¹⁹. Dittberner²⁰ and Rodner²¹ have shown that also segmentation-based methods have the potential to be applied to cancer recognition in CLE images of the head and neck region. They extracted the cell borders from the image and used a distance transform with successive histogram calculation in order to use the cell size as a feature for classification. On the respective data set, they reached a mean cross-validation accuracy of 74 %²⁰. In both cases, the number of images used in the recognition task was rather limited, calling for validation of the techniques with a substantial increase in image material.

The present study features a rather large amount of data, enabling a different class of machine learning techniques: deep artificial neural networks (DNN). While the classical, feature-based approach incorporates prior knowledge about the classification task (by proper selection of features), deep learning techniques commonly are solely calculated on the raw input data. The number of unknown parameters is much higher for a DNN approach, compared to the classical workflow, which also calls for a much higher amount of training data.

1.2 Convolutional Neural Nets

For image recognition, one particularly successfully used method in recent years is the application of convolutional layers in these deep networks. Convolutional filters are inspired by the pattern recognition of the visual cortex, where so-called receptive fields show activations based on distinct spatial patterns of the visual scene²².

Methods employing Convolutional Neural Networks (CNNs) have won all major image recognition challenges (like the ILSVRC challenge²³) and have recently also been successfully applied in the field of medical image analysis^{24–27} and even reconstruction²⁸.

2 Material

For the present study, N = 116 video sequences from 12 patients with cancer in the oral cavity were acquired at the Department of Oral and Maxillofacial Surgery (University Hospital Erlangen). Written consent was obtained from all patients and

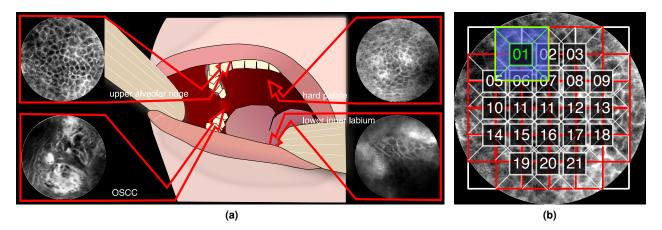

Figure 1. Left: CLE recording locations. Additionally, the region of the suspected HNSCC was recorded. Right: Division of (resized) image into patches of size 80x80 px. Only patches that were inside the image mask and had no artifact labels within them were considered for classification.

| Class | location | No. total | No. good images | Percentage in final data set |
|--------------|----------------|-----------|-----------------|------------------------------|
| normal | alveolar ridge | 2133 | 1951 | 24.71 % |
| normal | inner labium | 1327 | 1317 | 16.68 % |
| normal | hard palate | 955 | 811 | 10.27 % |
| carcinogenic | various | 6530 | 3815 | 48.33 % |

Table 1. Number of images of different regions

institutional review board approval was provided prior to the study (ethics committee of the University of Erlangen-Nürnberg; reference number: 243_12 B).

From each patient, image sequences from the suspected carcinogenic region were recorded. Additionally, images from three other (physiological) regions were made: From the inner lower labium, the upper alveolar ridge and the region of the hard palate (see Fig. 1a and table 1). Specimen from all tumorous regions were resected after image acquisition and histologically verified by a trained pathologist. The video sequences acquired before surgery, were hand-cut by a clinician expert in order to remove parts where the instrument was not properly placed or did not show the tissue to be investigated. This resulted in approximately 11.000 images, having different image qualities and some impaired by heavy artifacts.

The most common artifact (2659 images) in the data set was noise, ranging from slight added noise to images containing only noise. This may be related to an illumination problem, where no contrast agent is located under the probe, or the probe is not properly placed on the mucosa. Another common (1455 images) artifact is motion artifacts, originating from movement of the probe during image acquisition, resulting in shearing, compression or elongation of the image or parts of the image. This effect severely deteriorates the image, which is why affected images were also excluded. After also excluding images with optical artifacts (such as mucus or blood drops on the probe) and images of otherwise bad quality, 7894 images of good quality remain for the purpose of image recognition. This results in a mean image count of 658 images per patient ($\sigma = 399$). All images were either assigned to the class "clinically normal" or the class "carcinogenic", with an almost even distribution of both classes (see table 1).

3 Methods

3.1 Patch-extraction of images

In principal, we follow the workflow of Jaremenko *et al.* ¹⁹ in that images are divided into patches, where information is extracted and dimensionality reduced, and subsequent fusion of the information to achieve classification per image.

The images were extracted from the raw data container the CLE imaging system produces in a 16 bit grayscale format²⁹. Since CLE images are often noisy, we propose to reduce processing complexity and noise in the image by scaling the image down to half the size. This way also more relevant structures are captured in a single patch.

Each CLE image has a size of 576x576 px. The images have a circular shape which makes processing the whole image at

¹Due to manufacturing variances and subsequent calibration, the images actually have a width and/or height of 576px, 578px or 580px.

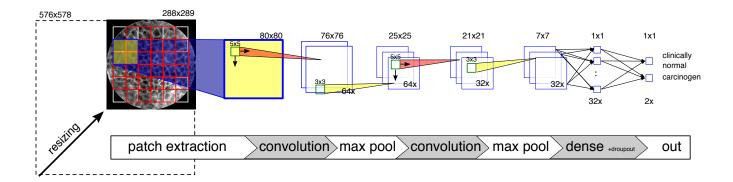

Figure 2. Overview of the CNN-based patch extraction and classification.

a time difficult. Because of this, we're dividing the resized image (denoted **I**) into patches (denoted **P**) of size 80x80 px with an 50% overlap, centered around the middle of the image, resulting in 21 patches out of 1 image (see Fig. 1b):

$$\mathbf{I} \xrightarrow{\text{patch extraction}} [\mathbf{P}_0, \mathbf{P}_1, \dots \mathbf{P}_{N_{\mathbf{I}}}] \qquad N_{\mathbf{I}} \le 21 \tag{1}$$

Each resulting patch P_n is assigned a coordinate quadruple that delimits the corners of the patch:

$$\vec{c}(\mathbf{P}_i) = [c_{1,i}, c_{2,i}, c_{3,i}, c_{4,i}] \tag{2}$$

where (c_1, c_3) is the left top corner and (c_2, c_4) the bottom right corner.

Within the images with overall good image quality, a number of images have minor known, annotated artifacts (annotated as rectangles within the image), only affecting the image slightly. Patches with artifacts are removed from the image recognition task, while the rest of said images is included. This means, however, that the number of patches per image is not constant, and thus restricts the possibilities for whole-image classification.

To assume no prior knowledge about illumination of the image, all patches were whitened using a standard scaling to achieve zero mean and unity standard deviation.

3.2 Data augmentation for training

Since CLE images have no natural orientation, a rotated CLE image is still a valid image. Because of this, we enrich the data provided to the classifier by arbitrarily, randomly rotated copies of known images. These augmented images however may not be used for testing the algorithm, since we can't completely eliminate the possibility that the images have some inherent properties that are indeed rotation-variant, for example originating from a common hand position of the physician. We used a 2-fold augmentation, meaning that out of each original image, two randomly rotated copies were created and fed to patch extraction.

In order to avoid introducing bias for one of the classes, each classifier receives an equal distribution of both classes for training by removing augmented images of the majority class.

3.3 Classification approaches

3.3.1 Textural feature-based classification

The approach described by Jaremenko *et al.* ¹⁹ uses different textural features. Amongst the best scoring were features based on local binary patterns (LBP) and gray-level co-occurance matrices (GLCM), which is why these were included for comparison.

LBPs describe a pixel gray value in relationship to its neighboring pixels and were successfully used for image recognition tasks such as face recognition³⁰ or cell phenotype classification³¹. Jaremenko et al. use rotation invariant uniform LBPs and calculate a histogram for each patch of these. Instead of using the histograms themselves as features for the classifier, the mean and standard deviation of the features over all patches of an image are used.

GLCMs, on the other side, describe the statistical occurrence of certain gray values in neighboring pixels within an image patch. From these matrices, certain features that characterize properties of the image can be calculated. Jaremenko *et al.* use the GLCM-based features described by Haralick³², as well as the extended features described by Baraldi *et al.*³³.

As classification approach, support vector machine (SVM) and random forest (RF) were used.

Jaremenko *et al.* reported very convincing results, especially for GLCMs with SVM classifier (accuracy = 99.2%) and also good values for LBPs (accuracy = 91.2%), on a small database of only 251 images ¹⁹, however. GLCM-based features were

calculated with different image-level configurations (8, 16 and 32 levels), and showed similar results. Since generalization of these results can't be assumed, we included both the GLCM-features and the LBP-features in our evaluation. The approaches were evaluated on patch sizes of 80x80 px and 105x105 px, with comparable results. Vo *et al.* re-evaluated both feature sets on a much larger database of vocal cords CLE images³⁴ and found comparable results for GLCM-features and LBP-features, with LBPs performing slightly better and little difference amongst the different configurations of features (i.e. image levels for GLCMs).

We included the following configurations for comparison:

- 1. **RF-LBP@1.0x** Random Forest-classified result using the LBP feature set (radii = [1,3,5], number of neighbors = [8,16,24], rotation invariant uniform LBPs, mean and std over all patches, number of trees=500)
- 2. **RF-LBP@0.5x** equal to RF-GLCM@1.0x, but calculated on a resized (factor 0.5) image
- 3. **RF-GLCM@1.0x** Random Forest-classified result using the GLCM-based feature set with 16 image levels (mean and std over all patches, number of trees=500)
- 4. RF-GLCM@0.5x equal to RF-GLCM@1.0x, but calculated on a resized (factor 0.5) image

3.3.2 Patch-based Convolutional Net Processing

Convolutional Neural Networks (CNNs) do not rely on feature extraction as a first step, but take an image as input and have feature extraction inherently within the network.

In principal, CNN machine learning can be run on the whole image as well as on patches. If patches can be considered a representative sample of the whole image, patch extraction is a beneficial approach because of the following reasons:

- Classification of patches reduces the order of the pattern recognition problem. As the number of parameters to be learned
 for the pattern recognition algorithm, in our case the neural network, goes quadratically with the image length and
 width, it is dramatically reduced. Since CNN approaches in general require a large amount of data in comparison with
 feature-based machine learning approaches, this is an important factor.
- Reduction of classification error. If an independent error is assumed on the result of the classification, fusion of the single patch classification results will reduce the overall error of the image classification.

In our case, we consider the whole image *cancerous* or *clinically normal*, since no sub-image labelling was performed and it was observed that the vast majority of patches show the same characteristics as the image classification.

Our convolutional network is based on the LeNet-5 network proposed by Lecun³⁵: A convolutional layer with 64 filters of size 5x5 px is followed by a max-pooling layer (3x3 px), another convolutional layer with 32 filters of size 5x5 px, another max-pooling layer (3x3 px), one fully connected layer with drop-out and an output layer (see Fig. 2). The network was trained with the TensorFlow framework³⁶ at a learning rate of 0.001 using the Adam optimizer³⁷ for cross-entropy minimization. The network has 103170 learnable parameters and was trained completely from scratch.

The convolutional net n assigns to each patch \mathbf{P} an a-posteriori probability \vec{p} for a given class c (c=1 is cancerous, c=0 is normal):

$$n: \mathbb{R}^2 \to \mathbb{R}, n(\mathbf{P}) \to egin{bmatrix} p(c=0) \\ p(c=1) \end{bmatrix}$$
 (3)

This probability can be mapped on the image again. For this, we define first of all the area function of a patch P_i :

$$A_{x,y}(\mathbf{P_i}) = \begin{cases} 1 & \text{if } (x,y) \in [c_1, c_2] \times [c_3, c_4] \\ 0 & \text{else} \end{cases}$$
 (4)

From this we derive the patch activity map:

$$PA_{x,y} = \left(\sum_{i} A_{x,y}(\mathbf{P}_i)\right) \ge 1 \tag{5}$$

and the patch count map:

$$PC_{x,y} = \max\left(1, \sum_{i} A_{x,y}(\mathbf{P}_i)\right)$$
(6)

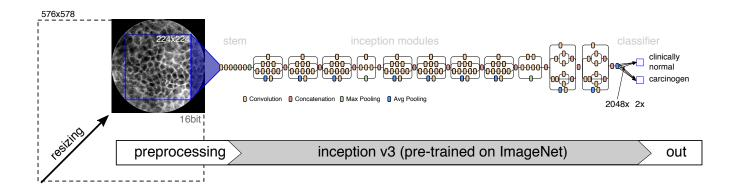

Figure 3. Overview of the transfer learning approach, based on Szegedy's Inception v3³⁹, pre-trained on the ImageNet database⁴⁰

These maps are constant and geometrically point-symmetric to the center in case no artifact is available in the image. Finally, the probability map of the image is:

$$PM_{x,y} = PA_{x,y} \cdot PC_{x,y}^{-1} \cdot \sum A_{x,y}(\mathbf{P}_i) \cdot p_i(c=1)$$

$$(7)$$

Since the classification approaches are balanced, we neglected the probability of the clinically normal class (c = 0) for this classification problem because the information is contained in the probability of the cancerous class (c = 1).

From this we derive a scalar probability number for the image I:

$$p(\mathbf{I}) = \left(\sum_{x,y} PA_{x,y}\right)^{-1} \sum_{x,y} PM_{x,y}$$
(8)

The a posteriori probabilities of the image are thus fused into a single probability number, thus we denote the approach **patch probability fusion (ppf)** method.

3.3.3 Whole image classification using Transfer Learning with CNNs

Besides the patch-based detection of images, it is also possible to feed the complete image to the classification method. While the number of images fed to the classification training decreases, the network complexity and thus the number of free parameters increases dramatically for this approach, fueling the need for a regularization in order to prevent the network from overfitting.

Commonly, this problem is solved using network architectures, that were pre-trained on images of a different domain (e.g. real-world photography images or other medical images) and are then fine-tuned on a new image data set (transfer learning)^{26,38}. We use the Inception v3 network from Szegedy et al.³⁹, pre-trained using ImageNet⁴⁰, and replace the final dense layer and softmax layer with a new two node dense layer and subsequent softmax layer (see figure 3).

Since CLE image data is 16 bit at a single wave length and the Inception v3 takes 8 bit RGB images, some pre-processing needs to be applied. In order to reduce 16 bit depth into 8 bit, we apply a dynamic compression: The image is scaled according to the following percentile scaling rule:

$$\mathbf{I}_{8 \text{ bit}} = \frac{255}{P_{99.5\%} - P_{0.5\%}} \cdot (I - P_{0.5\%})$$

with P_{ν} being the yth percentile of pixel intensity values within the circular view area.

The resulting 8 bit image is then mapped to a greyscale RGB image, from which the maximum square area is extracted. It is defined as a square with dimensions $w = h = \frac{2}{\sqrt{2}} \cdot r_{\text{CLE}}$ around the center of the image, where r_{CLE} is the radius of the circular CLE view area in pixels.

In order to fit the target input dimension of 224x224 pixels of the Inception v3 network, a final pre-scaling of approximately 0.55x is applied. For this task, too, data augmentation was applied during training. In this case, a random rotation was applied to the image, before cropping the maximum square image around the center. Other augmentation methods like arbitrary scaling have not been applied, because of absolute dimensions of the medical images.

Each network in the cross-validation was trained for 3000 epochs of 100 steps, using the Adam optimizer with a step size of 0.01 for the new layers and no adaptation for the layers taken from the Inception v3 network.

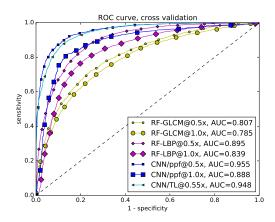

Figure 4. ROC curve of cross-validation. All results of the single cross-validation steps were combined into one result vector.

Evaluated approaches and configurations

In total, we evaluated three CNN-based approaches

- 1. **CNN/ppf@0.5x** CNN-based detection using patch probability fusion, patch size 80x80 px, resized image (scaling factor 0.5) (see figure 2)
- 2. CNN/ppf@1.0x CNN-based detection using patch probability fusion, patch size 80x80 px, original (unscaled) image
- 3. CNN/TF@0.55x Transfer learning approach using pre-trained CNNs, maximum square image, scaled to 224x224

The code for all approaches is publicly available at the following URL: filled in after paper acceptance.

4 Results

4.1 Cross-Validation

We evaluated both the feature- and the CNN-based methods using a leave-one-patient-out cross-validation, i.e. one patient always represented the test data and all others the training data. This way, inherent correlation within the image sequences (as these were recorded as videos) did not play a role in the evaluation. All classifications results from this validation are subsequently concatenated to a final result vector to ease comparison of the evaluated methods.

4.2 Textural feature-based Classification

The method by Jaremenko *et al.*¹⁹, using textural features on image patches, yielded cross-validation accuracy ratings of 77.9 % (sensitivity: 80.2 %, specificity: 72.2 %) on the LBP-based feature vector and 70.6 % (sensitivity: 75.5 %, specificity: 63.9 %) on the GLCM-based feature vector, both using random forest classifiers. This performance is significantly different to the original publication. The reason for this is that the image quality in the present data set is much more mixed as more patients and more anatomical locations were considered.

For both approaches, resizing the image to half the original dimensions (factor 0.5) before patch extraction yielded significant advances in detection performance: The LBP-based classifier improved to an accuracy of 81.4% (sensitivity: 84.7%, specificity: 78.2%) and the GLCM-based classifier to an accuracy of 73.1% (sensitivity: 77.5%, specificity: 69.5%). The receiver operating characteristic (ROC) curve evaluation in figure 4 shows the sensitivity and specificity for different discrimination thresholds. In result, the Area Under Curve (AUC) improved for the scaled patches and LBP features from 0.84 to 0.90, and for GLCM-features from 0.78 to 0.81.

4.3 CNN-based approaches

Patch-probability fusion

The CNN training was performed on 40 batches, each containing around 12.000 patches. Convergence was reached usually after around 200 epochs, yielding patch-training accuracies of between 83 % and 88 %. The cross-validation accuracy as evaluated on patches was 78.47 % (sensitivity=76.31 %, specificity=80.42 %).

Fusion of patch a posteriori probabilities to image probabilities as defined by the patch probability fusion method (Eqn. 8) leads to a substantial increase in accuracy: The leave-one-patient-out cross-validation accuracy increases to 88.3 %, at a sensitivity of 86.6 % and a specificity of 90.0 %. The AUC is 0.955 (see Fig. 4).

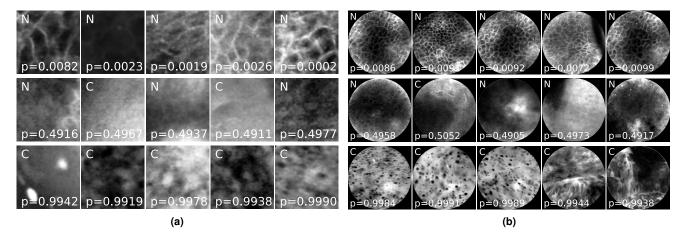

Figure 5. Randomly selected CNN patch (a) and image (b) classifications with overall high probability for clinically normal and carcinogenic tissue (top and bottom) and uncertain images (middle). N indicates images representing clinically normal (presumably healthy) tissue, C carcinogenic images. The probability given is the a posteriori probability for the class carcinogenic.

Transfer Learning on the whole Image

The transfer learning approach on the maximally sized square image as described in section 3.3.3 leads to remarkable results, given that a smaller portion of the image is considered for classification. The overall leave-one-patient out cross-validation accuracy is 87.02 % at a sensitivity of 90.71 % and specificity of 83.80 %. As seen in figure 4, the area-under-curve is 0.948.

5 Discussion

The textural-feature based methods performed worse as expected on the data set, especially compared to findings of Vo³⁴ and Jaremenko¹⁹. This may be explained by the much wider spread image qualities in the data set, which do however represent the clinical use case. The CNN-based method further has a greater inherent structural complexity and may be thus able to cope with different image qualities better.

Over full-image processing, the patch-extraction-based approach however reduces computational complexity significantly, as does the initial rescaling of the image. Reduced complexity will help implementation of a real-time system, and also often contributes to the robustness of a system.

One common criticism about non-feature driven machine learning techniques is that the resulting networks can not be easily interpreted, and it might be unclear what weaknesses and strengths the approach has. Analysis of the patches with high probabilities for one class or the other indicate, that the convolutional neural net primarily looks for cell border structures. To illustrate this, figure 5a shows a random pick of highly probable (as of the predicted classification probability) cancerous and clinically normal image patches, as well as images where the classifier was unsure what to choose (probability around chance). The latter would typically have rare occurrences of cell borders or no structure whatsoever. The structures assigned to being cancerous typically show signs of unorganized tissue structure like described by Oetter *et al.*⁹ or of fluorescein leakage (bright background) or cell clustering (black spots).

Analysis of images detected as being clinically normal with a high probability show typically intact cell border networks (see figure 5b, top). The images with an image class probability around chance show, why the image recognition task is sometimes even hard for experts on CLE images (Fig. 5b, middle). Although the images shown in the middle row of the figure are all from macroscopical normal epithelium, no clearly organized cell structures can be spotted. For the images where the classifier is sure about being cancerous (Fig. 5b, bottom), clear signs of carcinoma can be spotted: Fluorescein leakage as well as unorganized structure are clearly visible.

The principal drawback of rectangular patch extraction of a round image is, of course, that information at the borders is being discarded and thus not helping for the classification. We assumed that all patches of the image are highly representative of the overall image, and that the border regions can thus be neglected. However, for images where dysplastic or carcinogenic tissue characteristics are observable in these parts, inclusion of this data would be helpful.

Further, besides scaling, no preprocessing was considered at all for the images. Mualla⁴¹ and Bier⁴² however showed, that preprocessing can improve detection results in CLE images.

For a truly automatic assessment of CLE images, it would further be necessary to automatically annotate artifacts. Image quality-based gating should improve overall performance, as already shown for CLE images by Kamen *et al.*¹⁷. Especially for motion and noise artifacts, an accurate grading seems to be possible using textural descriptors. However, for anatomical structures – typically not relevant for the cancer diagnosis – this might be much more difficult and might be another interesting task for deep learning.

For the patch probability fusion method, we have chosen a rather simple network topology. However, deep learning does not stop at these basic structures but is aimed at networks with a much higher number of layers. Given enough training material, very deep approaches such as residual neural networks⁴³ could certainly show beneficial behavior on the given field.

For the transfer learning approach, one main downside is certainly the limitation to a squared image in the middle of the CLE view area, which discards 36 % of the available area and thus of the available information. Certainly, an approach tailored towards the round shape of CLE could lead to improvements in detection accuracy here.

One clinically very interesting task is staging of cancerous tissue - from hyperplasia over mild, moderate and severe dysplasia up to carcinoma in situ⁴⁴. The visual clinical oral examination (COE) can only be seen as a screening method for irregularities and lesions of the oral cavity⁴⁵. Thus, the gold standard of diagnosis is the histo-pathological diagnosis of the suspicious region. Even though this method allows for a highly accurate identification of malignant oral tissue, a grading of the oral cancer as well as the identification of pre-malignant lesions and cellular dysplasia is still subject to inter-rater as well as intra-rater variabilities. and thus considered as a subjective parameter with rather low reproducibility⁴⁶.

Also, from the machine learning point of view this is a challenging task as the occurrence of intermediate stage images is usually rare and the task is much more difficult as differentiation is much harder (even for a human expert viewer). This is also due to the fact that the used CellVizio system has a fixed penetration depth, and thus tissue can only be observed in a defined 2D layer. Yet, carcinogenesis is three-dimensional, and usually originating from deeper layers and thus early stages might not be observable using the imaging system.

One principal remaining question about our data is whether the images marked as clinically normal actually all show physiological tissue. Since no histopathology was performed to assess the tissue due to ethical restrictions, there might be undiscovered pathologies in the image material. In particular, as oral cancer can be seen as a disease based on the theory of field cancerisation with occurring pre-neoplastic processes all over the oral cavity, a general alteration of the mucosa in this type of patients can not be ruled out. As all patients that were part of the study were diagnosed with HNSCC, it can thus be assumed that the prevalence of physiologically abnormal tissue is increased in this patient group. For a clinically valid procedure, it would be important to include an (age and gender matched) healthy control group, which would yet have to be recorded. Since the intravenous administration of the fluorescent agent comes with a low risk which can not be excluded fully and, above all, taking an invasive biopsy has a remaining risk of complications (such as infection, secondary bleeding or cicatrization), performing this procedure on healthy persons is ethically questionable, and it is unclear to what degree a valid and histo-pathologically correlated acquisition of this data is possible at all.

6 Summary

In this work the huge potential of applying deep learning technologies to the field of cancer detection in confocal laser endomicroscopy has been outlined.

For the first time to our knowledge, image recognition based on Convolutional Neural Networks was successfully applied on CLE images of OSCC. The patch probability fusion method, described in this paper, is shown to significantly outperform the conventional approaches like image texture-based classifiers and even better than transfer learning-based image classification using CNNs.

The automatic identification of cancerous lesions in CLE imaging is a significant step towards a rater-independent, reproducible and real-time diagnostic tool that would surpass the conventional visual and tactile screening for oral cancer. Moreover, an accurate diagnostic test directly on site would accurately identify and outline high-risk regions that need further investigations by the current gold standard of an invasive biopsy and histopathological assessment.

This study shows a great prospect not only for the CLE imaging of carcinomas in the oral cavity, as squamous cells are omnipresent in the mucosa of the upper aero-digestive and respiratory tract. Further studies have to be conducted to a) to expand the present findings to the more complex task of identification and differentiation of pre-malignant lesions in situ and to b) transfer the findings to further entities of squamous cell carcinomas in the upper aero-digestive tract. Additionally, the task of a real-time identification of OSCC directly on the patient during the screening process will be pursued by our workgroup by optimization of the underlying mathematical algorithms.

References

- 1. Forastiere, A., Koch, W., Trotti, A. & Sidransky, D. Head and Neck Cancer. *The New England Journal of Medicine* 345, 1890–1900 (2001).
- **2.** Ferlay, J. *et al.* Cancer incidence and mortality worldwide: Sources, methods and major patterns in GLOBOCAN 2012. *International Journal of Cancer* **136**, E359–E386 (2014).
- **3.** Muto, M. *et al.* Squamous cell carcinoma in situ at oropharyngeal and hypopharyngeal mucosal sites. *Cancer* **101**, 1375–1381 (2004).
- **4.** Swinson, B., Jerjes, W., El-Maaytah, M., Norris, P. & Hopper, C. Optical techniques in diagnosis of head and neck malignancy. *Oral oncology* **42**, 221–228 (2006).
- **5.** Knipfer, C. *et al.* Raman difference spectroscopy: a non-invasive method for identification of oral squamous cell carcinoma. *Biomedical Optics Express* **5**, 3252–14 (2014).
- **6.** Laemmel, E. *et al.* Fibered confocal fluorescence microscopy (Cell-viZio) facilitates extended imaging in the field of microcirculation. A comparison with intravital microscopy. *Journal of vascular research* **41**, 400–411 (2004).
- **7.** Neumann, H., Kiesslich, R., Wallace, M. B. & Neurath, M. F. Confocal Laser Endomicroscopy: Technical Advances and Clinical Applications. *YGAST* **139**, 388–392.e1–2 (2010).
- **8.** Hoffman, A. *et al.* Confocal laser endomicroscopy: technical status and current indications. *Endoscopy* **38**, 1275–1283 (2006).
- **9.** Oetter, N. *et al.* Development and validation of a classification and scoring system for the diagnosis of oral squamous cell carcinomas through confocal laser endomicroscopy. *Journal of Translational Medicine* **14**, 1–11 (2016).
- **10.** Nathan, C. A. O. *et al.* Confocal Laser Endomicroscopy in the Detection of Head and Neck Precancerous Lesions. *Otolaryngology Head and Neck Surgery* **151**, 73–80 (2014).
- **11.** Helmchen, F. Miniaturization of fluorescence microscopes using fibre optics. *Experimental Physiology* **87.6**, 737–745 (2002).
- 12. Minsky, M. Memoir on inventing the confocal scanning microscope. Scanning 10, 128–138 (1988).
- **13.** Abbaci, M., Breuskin, I., Casiraghi, O. & De Leeuw, F. Confocal laser endomicroscopy for non-invasive head and neck cancer imaging: a comprehensive review. *Oral oncology* (2014).
- **14.** Neumann, H., Vieth, M., Atreya, R., Neurath, M. F. & Mudter, J. Prospective evaluation of the learning curve of confocal laser endomicroscopy in patients with IBD. *Histology and histopathology* **26**, 867–872 (2011).
- **15.** Mennone, A. & Nathanson, M. Needle-based confocal laser endomicroscopy to assess liver histology in vivo. *Gastrointestinal Endoscopy* **73**, 338–344 (2011).
- **16.** André, B. *et al.* Software for automated classification of probe-based confocal laser endomicroscopy videos of colorectal polyps. *World journal of Gastroenterology* **18**, 5560–5569 (2012).
- **17.** Kamen, A. *et al.* Automatic Tissue Differentiation Based on Confocal Endomicroscopic Images for Intraoperative Guidance in Neurosurgery. *BioMed Research International* **2016**, 1–8 (2016).
- **18.** Veronese, E. *et al.* Hybrid patch-based and image-wide classification of confocal laser endomicroscopy images in Barrett's esophagus surveillance. In *2013 IEEE 10th International Symposium on Biomedical Imaging (ISBI 2013)*, 362–365 (IEEE, 2013).
- **19.** Jaremenko, C. *et al.* Classification of Confocal Laser Endomicroscopic Images of the Oral Cavity to Distinguish Pathological from Healthy Tissue. In *Bildverarbeitung für die Medizin 2015*, 479–485 (Springer Berlin Heidelberg, 2015).
- **20.** Dittberner, A. *et al.* Automated analysis of confocal laser endomicroscopy images to detect head and neck cancer. *Head & Neck* **38**, E1419–E1426 (2016).
- **21.** Rodner, E. *et al.* Analysis and Classification of Microscopy Images with Cell Border Distance Statistics. In *Jahrestagung der Deutschen Gesellschaft für Medizinische Physik DGMP*, 1–2 (2015).
- **22.** Hubel, D. H. & Wiesel, T. N. Receptive fields and functional architecture of monkey striate cortex. *The Journal of physiology* **195**, 215–243 (1968).
- **23.** Russakovsky, O., Deng, J., Su, H. & Krause, J. Imagenet large scale visual recognition challenge. *International Journal of Computer Vision* **115**, 211–252 (2015).

- **24.** Shin, H.-C. *et al.* Deep Convolutional Neural Networks for Computer-Aided Detection: CNN Architectures, Dataset Characteristics and Transfer Learning. *IEEE Transactions on Medical Imaging* **35**, 1285–1298 (2016).
- **25.** Roth, H. R. *et al.* Improving Computer-Aided Detection Using Convolutional Neural Networks and Random View Aggregation. *IEEE Transactions on Medical Imaging* **35**, 1170–1181 (2016).
- 26. Esteva, A. et al. Dermatologist-level classification of skin cancer with deep neural networks. Nature 542, 115–118 (2017).
- **27.** Litjens, G. *et al.* Deep learning as a tool for increased accuracy and efficiency of histopathological diagnosis. *Nature Publishing Group* **6**, 26286 (2016).
- **28.** Würfl, T., Ghesu, F. C., Christlein, V. & Maier, A. Deep Learning Computed Tomography. In *Medical Image Computing and Computer-Assisted Intervention MICCAI 2016*, 432–440 (Springer International Publishing, Cham, 2016).
- **29.** Aubreville, M. *et al.* Correlation-based Alignment of Raw Endoscopic Sequence Data with Physician Selected Movies. *Workshop Germany Brazil 2016: Understanding the aggressiveness of cancer cells through novel imaging techniques* (2016).
- **30.** Ahonen, T., Hadid, A. & Pietikäinen, M. Face Description with Local Binary Patterns: Application to Face Recognition. *IEEE transactions on pattern analysis and machine intelligence* **28**, 2037–2041 (2006).
- **31.** Nanni, L., Lumini, A. & Brahnam, S. Local binary patterns variants as texture descriptors for medical image analysis. *Artificial intelligence in medicine* **49**, 117–125 (2010).
- **32.** Haralick, R. M., Shanmugam, K. & Dinstein, I. Textural Features for Image Classification. *IEEE Transactions on Systems, Man, and Cybernetics* **SMC-3**, 610–621 (1973).
- **33.** Baraldi, A. & Parmiggiani, F. An investigation of the textural characteristics associated with gray level cooccurrence matrix statistical parameters. *IEEE Transactions on Geoscience and Remote Sensing* **33**, 293–304 (1995).
- **34.** Vo, K., Jaremenko, C., Maier, A., Neumann, H. & Bohr, C. Automatic Classification and Pathological Staging of Confocal Laser Endomicroscopic Images of the Vocal Cords. *Bildverarbeitung für die Medizin, accepted* (2017).
- **35.** Lecun, Y., Bottou, L., Bengio, Y. & Haffner, P. Gradient-based learning applied to document recognition. *Proceedings of the IEEE* **86**, 2278–2324 (1998).
- **36.** Abadi, M. et al. TensorFlow: A system for large-scale machine learning. ArXiv e-prints (2016). arXiv:1605.08695.
- **37.** Kingma, D. & Ba, J. Adam: A method for stochastic optimization. *ICLR 2015*, reprint on arXiv.org (2014). arXiv: 1412.6980.
- **38.** Shin, H.-C. *et al.* Deep Convolutional Neural Networks for Computer-Aided Detection: CNN Architectures, Dataset Characteristics and Transfer Learning. *IEEE Transactions on Medical Imaging* **35**, 1285–1298 (2016).
- **39.** Szegedy, C., Vanhoucke, V., Ioffe, S., Shlens, J. & Wojna, Z. Rethinking the Inception Architecture for Computer Vision. In *2016 IEEE Conference on Computer Vision and Pattern Recognition (CVPR)*, 2818–2826 (IEEE, 2016).
- **40.** Deng, J. et al. ImageNet: A Large-Scale Hierarchical Image Database. In 2009 IEEE Conference on Computer Vision and Pattern Recognition (CVPR) (2009).
- **41.** Mualla, F., Schöll, S., Bohr, C., Neumann, H. & Maier, A. Epithelial Cell Detection in Endomicroscopy Images of the Vocal Folds. In *International Multidisciplinary Microscopy Congress*, 201–205 (Springer International Publishing, Cham, 2014).
- **42.** Bier, B. *et al.* Band-Pass Filter Design by Segmentation in Frequency Domain for Detection of Epithelial Cells in Endomicroscope Images. In *Bildverarbeitung für die Medizin 2015*, 413–418 (Springer Berlin Heidelberg, 2015).
- **43.** He, K., Zhang, X., Ren, S. & Sun, J. Deep Residual Learning for Image Recognition. In 2016 IEEE Conference on Computer Vision and Pattern Recognition (CVPR), 770–778 (IEEE, 2016).
- **44.** Keith, R. L. & Miller, Y. E. Lung cancer chemoprevention: current status and future prospects. *Nature Reviews Clinical Oncology* **10**, 334–343 (2013).
- **45.** Cleveland, J. L. & Robison, V. A. Clinical oral examinations may not be predictive of dysplasia or oral squamous cell carcinoma. *The journal of evidence-based dental practice* **13**, 151–154 (2013).
- **46.** Abbey, L. M., Kaugars, G. E., Gunsolley, J. C. & Burns, J. C. Intraexaminer and interexaminer reliability in the diagnosis of oral epithelial dysplasia. *Oral Surgery* **80**, 188–191 (1995).

Author contributions and competing financial interests statement

M.A., C.K and N.Oe wrote the main part of the manuscript. The images for this analysis were acquired by N.Oe and C.K. The toolchain of the new CNN approaches were set up by M.A. C.J. provided the toolchain for the textural features-approach. M.A., C.J. and N.Oe analyzed the results. E.R., J.D., F.S. and A.M. provided expertise through intense discussions. All authors reviewed the manuscript.

The authors declare no competing financial interest.