

Classification of Interstitial Lung Disease Patterns with Topological Texture Features

Markus B. Huber¹, Mahesh Nagarajan¹, Gerda Leinsinger², Lawrence A. Ray³ and Axel Wismüller¹

¹Departments of Imaging Sciences and Biomedical Engineering, University of Rochester, New York, United States;

²Department of Radiology, University of Munich, Germany;

³Carestream Health, Inc., Rochester, New York, United States

ABSTRACT

Topological texture features were compared in their ability to classify morphological patterns known as 'honey-combing' that are considered indicative for the presence of fibrotic interstitial lung diseases in high-resolution computed tomography (HRCT) images. For 14 patients with known occurrence of honey-combing, a stack of 70 axial, lung kernel reconstructed images were acquired from HRCT chest exams. A set of 241 regions of interest of both healthy and pathological (89) lung tissue were identified by an experienced radiologist. Texture features were extracted using six properties calculated from gray-level co-occurrence matrices (GLCM), Minkowski Dimensions (MDs), and three Minkowski Functionals (MFs, e.g. MF.euler). A k -nearest-neighbor (k -NN) classifier and a Multilayer Radial Basis Functions Network (RBFN) were optimized in a 10-fold cross-validation for each texture vector, and the classification accuracy was calculated on independent test sets as a quantitative measure of automated tissue characterization. A Wilcoxon signed-rank test was used to compare two accuracy distributions and the significance thresholds were adjusted for multiple comparisons by the Bonferroni correction. The best classification results were obtained by the MF features, which performed significantly better than all the standard GLCM and MD features ($p < 0.005$) for both classifiers. The highest accuracy was found for MF.euler (97.5%, 96.6%; for the k -NN and RBFN classifier, respectively). The best standard texture features were the GLCM features 'homogeneity' (91.8%, 87.2%) and 'absolute value' (90.2%, 88.5%). The results indicate that advanced topological texture features can provide superior classification performance in computer-assisted diagnosis of interstitial lung diseases when compared to standard texture analysis methods.

Keywords: texture analysis, quantitative image analysis, lung high resolution CT, supervised learning.

1. INTRODUCTION

The rapid progress in computed tomography (CT) acquisitions of the chest have been followed by a sharp increase in research on computer analysis of thoracic CT scans and the development of computer-aided diagnosis systems.¹ In high-resolution CT (HRCT) images of the chest, the classification of pathological patterns of interstitial lung diseases (ILDs) is a complicated classification task which requires substantial expertise. Such ILD disorders are characterized by specific abnormal findings with a distinct texture-like appearance. One morphological pattern related to the heterogenous group of ILDs is 'honeycombing'.²⁻⁴

HRCT images can provide an accurate assessment of lung tissue patterns that allow automated analysis tools to provide quick information to the radiologists (or even non-specialists). A reliable computer-aided diagnosis could improve the radiologists' efficiency and avoid surgical lung biopsies for some patients. Furthermore, the radiologist's ability to interpret HRCT depends on their expertise and might be subjective, whereas an automated classification of lung patterns is consistent and reproducible.

Further author information: (Send correspondence to M.B.H.)

M.B.H.: E-mail: mbh@bme.rochester.edu, Telephone: +1-585-276-4776

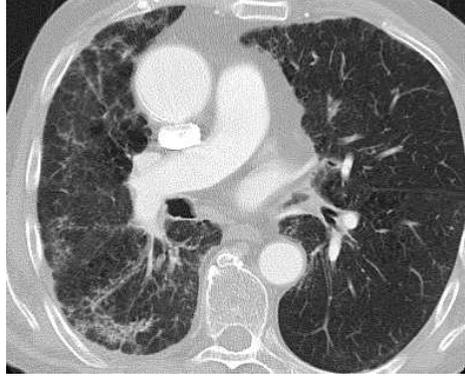

Figure 1. High-resolution computed tomography (HRCT) image of the lung).

Figure 2. ROIs extracted from HRCT images with healthy lung tissue (left) and pathological lung tissue (right).

A computer-aided diagnosis system should be used in a pre-screening step in order to label suspicious images and regions that include pathological patterns. This setting incorporates the valuable experience and judgement of the radiologist, improves the radiologist’s productivity and reduces reading fatigue. One approach to design such an image-based, automated detection tool is to extract relevant texture features from regions of interest (ROI) and the use of supervised machine learning techniques to classify the ROI as healthy or pathological pattern. The focus of this paper is the question whether recently developed texture features provide a better classification of lung patterns.

Standard measures like features extracted from gray-level occurrence matrices (GLCM)⁵ calculate second-order statistics of the gray-level distributions. Another popular approach to texture analysis is to assess global fractal dimensions, e.g. the Minkowski Dimension⁶). Both methods have been widely used in the medical image analysis problem, e.g. in the analysis of radiographs^{7,8}. Recently developed texture features like Minkowski Functionals (MF)⁹⁻¹¹ provide information about topology of the underlying gray-level pattern within the ROI and include higher-order statistics. Rather than representing the ROIs with statistical properties or fractal dimensions, the MF feature vectors represent the shape and the connectivity of the gray levels in the lung pattern. This concept has been successfully applied previously in the to assessment bone quality with various imaging modalities.^{8,12,13}

The purpose of this work is to compare a set of standard texture features with this new approach to texture analysis and to train two classifiers in order to detect healthy and pathological ROIs in lung HRCT images.

2. DATA

The used data set consists of chest scans of 14 patients with known occurrence of honeycombing patterns. For each patient, a stack of 70 axial images reconstructed with a lung kernel from high-resolution computed tomography (HRCT) of the chest was assessed by an experienced radiologist (Fig. 1). The resulting images are comparable to classical HRCT with the exception that reconstructions of a small number of slice positions are

also available. All images have a slice thickness of 1mm, an in-plane pixel size of 0.69x0.69 mm, and a slice distance of 5 mm. In this data set, 241 square, 2-dimensional ROIs with an edge length of 21 pixels were defined in 152 healthy and 89 pathological pattern occurrences in lung tissue (Fig. 2). In each of these ROIs, the set of the following feature vectors of texture descriptors were calculated.

3. METHODS

3.1 Texture Features

Gray level co-occurrence matrices (GLCM)^{5,14} are second order histograms that estimate the joint probability of a gray level pixel g_i and gray level pixel g_j for a given pixel spacing and direction. From the GLCMs, the least correlated and those most frequently used statistical features were calculated¹⁵ (see Appendix): absolute value (absval), entropy, contrast, energy, correlation (correl), and homogeneity (homogen). In each ROI, the gray levels were rescaled (min-max-scaling) to 256 gray level values and texture features were calculated for $n_{\text{dir}} = 4$ offset directions $\theta = \{0^\circ, 45^\circ, 90^\circ, 135^\circ\}$ and five pixel spacings $s_p = \{1, 2, 3, 4, 5\}$. Pixels pairs were excluded from the GLCM if the neighbor pixel was outside the ROI.

Fractal properties were assessed with the global Minkowski Dimension (MD)^{6,7,16} a robust estimator of fractal dimensions based on morphological operations. If a two-dimensional image I is regarded as a gray-level surface, a volume difference $V_g(s)$ can be calculated between a dilated and eroded conversion of the the image I , i.e. $(I \oplus sg)$ and $(I \ominus sg)$ respectively, for a given structuring element g and a given scale s :

$$V_g(s) = \sum_{m=0}^M \sum_{n=0}^N [(I \oplus sg) - (I \ominus sg)]. \quad (1)$$

The global MD can then be defined as⁶

$$\text{MD} = \lim_{s \rightarrow \infty} \frac{\log[V_g(s)/s^3]}{\log(1/s)}. \quad (2)$$

In practice, the MD features were assessed by plotting the numerator and the denominator in Equation (2) and finding the slope using a least-square fit. For the calculation, 6 structuring elements were used: 2 isotropic (a square and a disk) and 4 anisotropic elements pointing in four different directions ($0^\circ, 45^\circ, 90^\circ, 135^\circ$).

Morphological image analysis characterizes binary images in terms of shape (geometry) and connectivity (topology) given by the Minkowski Functionals (MFs)^{4,8-11}. It can be shown that those morphological properties of the objects in the binary image are completely described by the corresponding MFs.^{9,10} By defining a set of thresholds, the gray-level images of the lung pattern can be represented as a set of binary images. For each of those 2D binary images, three MF features can defined: area, perimeter (boundary length) and the Euler characteristic χ (connectivity):

$$\text{MF.area} = n_s \quad (3)$$

$$\text{MF.perim} = -4n_s + 2n_e \quad (4)$$

$$\text{MF.euler} = n_s - n_e + n_v \quad (5)$$

where n_s is the total number of white pixels, n_e the number of edges, and n_v the number of vertices. These three MFs are functions of the gray level threshold, which characterize the underlying topological features of the image texture. The gray level distributions in each ROI was divided into 100 quantiles which were then used as thresholds to calculate the three MF features. The resulting three feature vectors for each ROI was used as input for the classification task.

Features	k -NN			RBFN		
	Accu. [%]	Sens. [%]	Spec. [%]	Accu. [%]	Sens. [%]	Spec. [%]
GLCM.absval	90.2 ± 3.4	90.1 ± 5.8	90.1 ± 5.5	88.5 ± 3.7	96.0 ± 2.9	75.9 ± 7.6
GLCM.entropy	85.2 ± 3.6	85.3 ± 7.6	85.1 ± 4.8	71.1 ± 4.8	69.6 ± 6.9	73.5 ± 8.7
GLCM.contrast	82.8 ± 4.4	84.5 ± 6.9	82.0 ± 6.4	81.0 ± 5.0	87.9 ± 6.8	70.2 ± 9.3
GLCM.correl	77.4 ± 5.2	77.0 ± 9.1	78.0 ± 7.6	80.5 ± 5.0	84.2 ± 7.0	73.9 ± 9.7
GLCM.energy	86.2 ± 4.0	85.2 ± 6.6	86.8 ± 4.8	83.9 ± 3.8	83.0 ± 5.6	86.0 ± 7.2
GLCM.homogen	91.8 ± 2.9	88.3 ± 5.6	94.0 ± 3.5	87.2 ± 4.3	87.5 ± 5.6	86.6 ± 8.0
MD	86.7 ± 4.2	84.2 ± 7.7	88.4 ± 4.8	84.3 ± 3.2	84.7 ± 5.3	83.6 ± 7.8
MF.area	96.6 ± 2.0	96.9 ± 3.4	96.5 ± 2.5	93.3 ± 2.7	93.4 ± 3.7	93.4 ± 4.5
MF.perim	96.1 ± 2.2	94.8 ± 4.2	97.0 ± 2.4	95.3 ± 1.9	96.2 ± 2.7	93.9 ± 4.1
MF.euler	97.5 ± 1.4	97.5 ± 3.0	97.5 ± 1.8	96.6 ± 2.5	96.5 ± 3.2	96.8 ± 3.6

Table 1. Accuracy, sensitivity, and specificity for each texture feature vector and each classifier. The means and the standard deviations of the 50 iterations are reported.

3.2 Classification

After the calculation of the texture properties, the machine learning task consists of the classification between healthy and pathological lung patterns in a supervised learning step. Two classifiers were used in this study, a k -Nearest Neighbor (k -NN), which reflects learning by density estimation, and Multilayer Radial Basis Function Neural Network (RBFN), which is a nonlinear numerical approach for this classification task.¹⁷ In order to identify unknown ROIs, models are created from known labeled data in the training phase. The goal is to find the optimal classifier parameters that model the best boundaries between the two lung classes for each texture feature. For the k -NN classifier, the free parameter was the number of nearest neighbors k , for the RBFN classifier, the shape parameter of the Gaussian radial basis function. The performance of optimization was measured by the accuracy, i.e. the total number of correctly classified data points, as a quantitative measure of automated tissue characterization.

In order to generalize the resulting performance, the model parameters were calculated with a training set of labeled ROIs and the accuracy was calculated on an independent test set of ROIs. In one iteration, the data set is divided into a training set (70%) and a test set (30%). The training set is used to determine the best classifier parameter in a 10-fold cross-validation. This classifier model is then applied on the independent test set to calculate the accuracy of one iteration. This procedure was repeated 50 times resulting in an accuracy distribution for each texture feature and classifier. A Wilcoxon signed-rank test was used to compare two accuracy distributions and the significance thresholds were adjusted for multiple comparisons by the Bonferroni correction.

The RBF implementation was taken from the Neural Network Toolbox v6.0.1 in Matlab R2008b (TheMathWorks, Natick, MA); the texture analysis, the optimization and the statistical analysis were implemented in Matlab as well.

4. RESULTS

In Tab. 1, the measured accuracy, sensitivity, and specificity for each texture feature vector and both classifiers are presented. The best classification results were obtained by the MF features, which performed significantly better than the GLCM and MD features ($p < 0.001$) for both classifiers (Fig. 3). The highest accuracy of 97.5% and 96.6% was found for the MF.euler feature for the k -NN and RBFN classifier, respectively. The best standard texture features were GLCM.absval and GLCM.homogen, which had significantly higher accuracies than the other GLCM and MD features ($p < 0.005$ for k -NN, $p < 0.001$ for RBFN).

The superior classification performance of the MF features is also reflected in the corresponding high specificity and sensitivity values (Tab. 1). Only GLCM.absval had a comparable sensitivity of 96.0% but a has small specificity (RBFN), and only GLCM.homogen had a high specificity of 94% but a small sensitivity (k -NN).

5. DISCUSSION

In this study, recently developed texture features were used to classify a pathological pattern in lung HRCT images. The MF features extract topological information from the image patterns and had a significantly higher classification accuracy than established GLCM and MD texture features. The set up of this study allows an easy implementation of a clinical setting and the classification can reach a high accuracy.

Instead of extracting one feature from the set of MF,⁴ feature vectors were created that represent the complete topological of the MF as function of the threshold. An additional new approach was to use those high-dimensional feature vectors to train the k -NN and the RBFN classifiers in order to classify the lung patterns. This combination of topological texture analysis and pattern recognition techniques produced high classification accuracy that can be used in computer-aided diagnosis applications. Because the patches in this study were small, the analysis could be also used to segment the complete lung tissue. Each lung pixel can be classified based on the local surrounding tissue and the results of this classification can be visualized to the radiologists by marking pathological areas. The machine learning step of the presented analysis may even be improved by comparing more classifiers as different supervised learning techniques could also affect the performance of the texture features in the classification task.¹⁸

In addition, a different binning method was applied to calculate the MF features by using quantiles instead of bins of constant width⁴ to sample the MF properties as a function of the threshold. This approach guarantees that each bin is represented by a minimal number of gray levels and empty vector entries are avoided. This binning provides a more consistent and statistically stable representation of the MF features especially for small ROIs like used in this work,

The superior classification performance of the MF features correspond with the recent results on chest HRCT studies.⁴ In current research, MF features have also been successfully used to assess bone quality in magnetic resonance images,¹⁹ simulations,¹³ multidetector CT scans,¹² and radiographs.⁸ The approach of the MF features to represent the shape and the connectivity of the lung pattern in a quantifiable manner seems to be well-suited for the pathological patterns produced by ILDs disorders.

An advantage of this method is that it can be easily implemented and applied in a clinical setting where it can provide high classification performances in detecting those pathological patterns. It is our hope that this will improve the radiologists' ability to accurately classify ILDs. However, to complete the validation of clinical applications, further investigation is necessary. For completely automated differential diagnosis of ILDs, more information will be required to be incorporated into the computer system. In this study, a defined set of acquisition and reconstruction parameters was used to assess the results. In future studies, the influence of the these parameters on the accuracy of the texture features should be investigated. Due to the fact that classification is thin-slice CT scans is a difficult task even for experts, more radiologists should be involved to define a reference standard for the machine learning step.

Furthermore, a limiting factor of this study might be that only one typical pathological lung pattern, i.e. honeycombing, was classified. This represents only one of many interstitial lung disease patterns that are common in clinical chest CT. In addition, a final objective is not only to classify between healthy and diseased tissue, but to differentiate between various pathological lung patterns.¹⁸ The influence of those different pathological patterns on the accuracy of the texture features will be investigated in future studies. A further improvement of this approach is also the analysis of three dimensional volumes instead of two dimensional areas.

6. CONCLUSION

In conclusion, the presented results indicate that advanced topological texture features can provide superior classification performance in computer-assisted diagnosis of interstitial lung diseases compared to standard texture methods. However, future studies are necessary to validate these results in a clinical setting and to provide a reliable differential diagnosis.

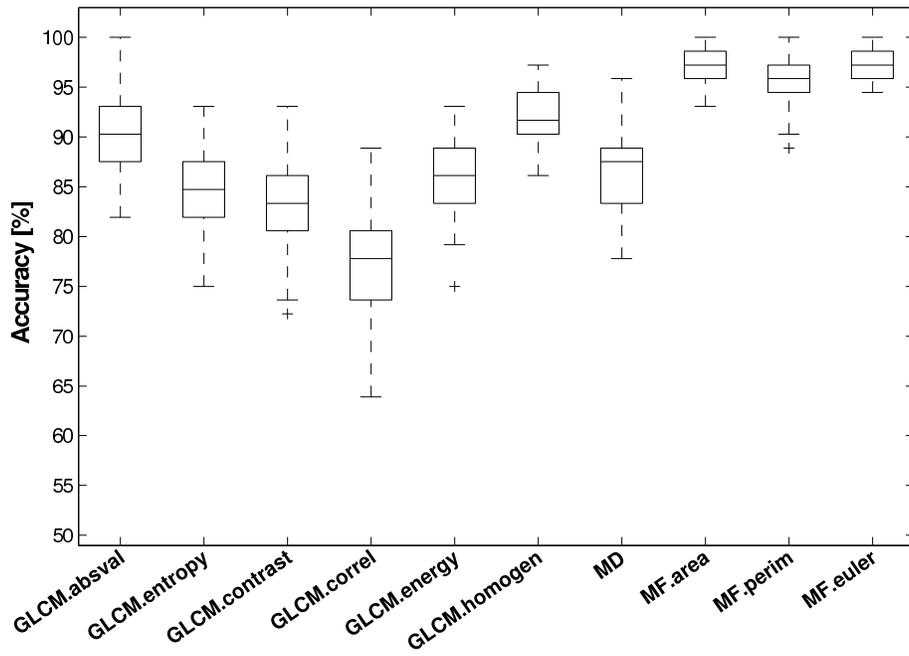

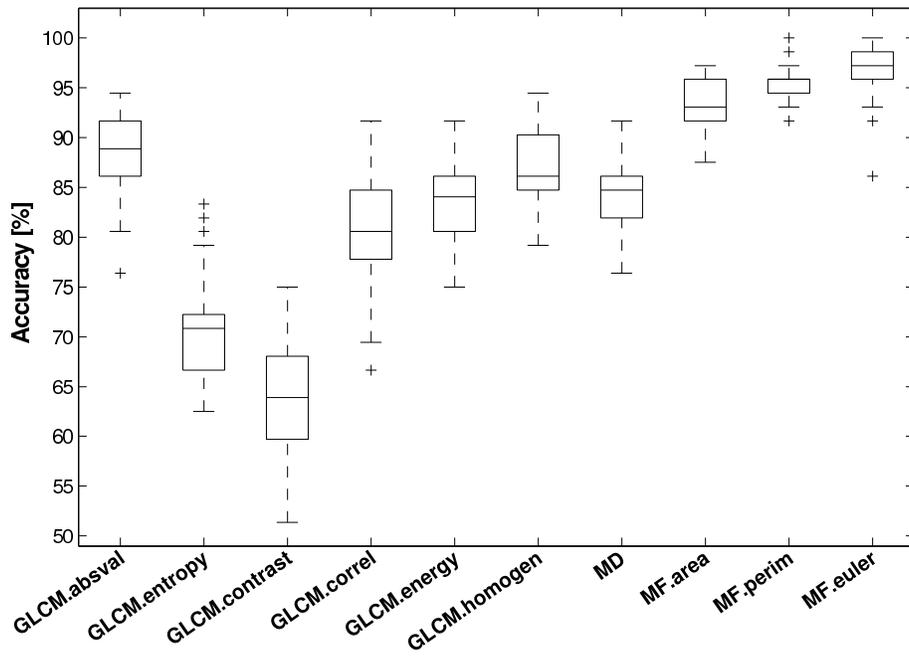

Figure 3. Accuracies of the texture features using the k -NN (top) and the RBFN (bottom) classifier. In each box, the central mark corresponds with the median, the edges of the box are the 25th and 75th percentile, and the error bars extend to the most extreme data points not considering outliers which are plotted individually (crosses).

7. APPENDIX

For a gray-level occurrence matrix P at a given pixel distance s_p and offset angle θ ,

$$P(i, j) = P(i, j, s_p, \theta), \quad (6)$$

the following definitions for the GLCM features were used:

$$\begin{aligned} \text{Absolute Value} &= \sum_{i=1}^N \sum_{j=1}^N |i - j| P(i, j) \\ \text{Entropy} &= \sum_{i=1}^N \sum_{j=1}^N P(i, j) \log_2 P(i, j) \\ \text{Contrast} &= \sum_{i=1}^N \sum_{j=1}^N (i - j)^2 P(i, j) \\ \text{Energy} &= \sum_{i=1}^N \sum_{j=1}^N [P(i, j)]^2 \\ \text{Correlation} &= \sum_{i=1}^N \sum_{j=1}^N [(i - \mu_x)(j - \mu_y)P(i, j)] / (\sigma_x \sigma_y) \\ \text{Homogeneity} &= \sum_{i=1}^N \sum_{j=1}^N P(i, j) / (1 + |i - j|) \end{aligned}$$

where μ_x and σ_x are the mean and the standard deviation of the rows in the GLCM, respectively, and μ_y and σ_y are the corresponding values for the columns.

REFERENCES

- [1] Sluimer, I., Schilham, A., Prokop, M., and van Ginneken, B., "Computer analysis of computed tomography scans of the lung: a survey," *Medical Imaging, IEEE Transactions on* **25**, 385–405 (April 2006).
- [2] Uppaluri, R., Hoffman, E. A., Sonka, M., Hartley, P. G., Hunninghake, G. W., and McLennen, G., "Computer Recognition of Regional Lung Disease Patterns," *Am. J. Respir. Crit. Care Med.* **160**(2), 648–654 (1999).
- [3] Uchiyama, Y., Katsuragawa, S., Abe, H., Shiraishi, J., Li, F., Li, Q., Zhang, C.-T., Suzuki, K., and Doi, K., "Quantitative computerized analysis of diffuse lung disease in high-resolution computed tomography," *Medical Physics* **30**(9), 2440–2454 (2003).
- [4] Boehm, H. F., Fink, C., Attenberger, U., Becker, C., Behr, J., and Reiser, M., "Automated classification of normal and pathologic pulmonary tissue by topological texture features extracted from multi-detector ct in 3d," *Eur Radiol* **18**(12), 2745–55 (2008).
- [5] Haralick, R. M., Shanmugam, K., and Dinstein, I., "Textural features for image classification," *IEEE Trans. Syst., Man, Cybern.* **3**(6), 610–621 (1973).
- [6] Maragos, P., "Fractal signal analysis using mathematical morphology," *Adv. Electron. Electron. Phys.* **88**, 199–246 (1994).
- [7] Jiang, C., Giger, M. L., Chinander, M. R., Martell, J. M., Kwak, S., and Favus, M. J., "Characterization of bone quality using computer-extracted radiographic features," *Med. Phys.* **26**(6), 872–879 (1999).
- [8] Huber, M. B., Carballido-Gamio, J., Fritscher, K., Schubert, R., Haenni, M., Hengg, C., Majumdar, S., and Link, T. M., "Development and testing of texture discriminators for the analysis of trabecular bone in proximal femur radiographs," *Medical Physics* **36**(11), 5089–5098 (2009).
- [9] Hadwiger, H., [*Vorlesungen ber Inhalt, Oberflche und Isoperimetrie (in German)*], Springer, Berlin (1957).

- [10] Mecke, K. R. and Wagner, H., “Euler characteristic and related measures for random geometric sets,” *Journal of Statistical Physics* **64** (1991).
- [11] Michielsen, K. and Raedt, H. D., “Integral-geometry morphological image analysis,” *Physics Reports* **347**(6), 461 – 538 (2001).
- [12] Boehm, H. F., Link, T. M., Monetti, R. A., Kuhn, V., Eckstein, F., Raeth, C. W., and Reiser, M., “Analysis of the topological properties of the proximal femur on a regional scale: evaluation of multi-detector ct-scans for the assessment of biomechanical strength using local minkowski functionals in 3d,” *Medical Imaging 2006: Image Processing* **6144**(1), 61446X, SPIE (2006).
- [13] Raeth, C. W., Mueller, D., Link, T. M., Boehm, H., and Monetti, R., “Quantifying changes in the bone microarchitecture using minkowski-functionals and scaling vectors: a comparative study,” *Medical Imaging 2006: Image Processing* **6144**(1), 61440C, SPIE (2006).
- [14] Haralick, R. M., “Statistical and structural approaches to texture,” *Proc. IEEE* **67**(5), 786–804 (1979).
- [15] Anys, H. and He, D.-C., “Evaluation of textural and multipolarization radar features for crop classification.,” *IEEE Transactions on Geoscience and Remote Sensing* **33**(5), 1170–1181 (1995).
- [16] Jiang, C., Pitt, R. E., Bertram, J. E., and Aneshansley, D. J., “Fractal-based image texture analysis of trabecular bone architecture,” *Med Biol Eng Comput* **37**(4), 413–8 (1999).
- [17] Duda, R. O., Hart, P. E., and Stork, D. G., [*Pattern Classification*], Wiley-Interscience Publication (2000).
- [18] Depeursinge, A., Iavindrasana, J., Hidki, A., Cohen, G., Geissbuhler, A., Platon, A., Poletti, P. A., and Muller, H., “Comparative performance analysis of state-of-the-art classification algorithms applied to lung tissue categorization,” *J Digit Imaging* (2008).
- [19] Boehm, H. F., Raeth, C., Monetti, R. A., Mueller, D., Newitt, D., Majumdar, S., Rummeny, E., Morfill, G., and Link, T. M., “Local 3d scaling properties for the analysis of trabecular bone extracted from high-resolution magnetic resonance imaging of human trabecular bone: comparison with bone mineral density in the prediction of biomechanical strength in vitro,” *Invest Radiol* **38**(5), 269–80 (2003).