

HEDI: First-Time Clinical Application and Results of a Biomechanical Evaluation and Visualisation Tool for Incisional Hernia Repair

Jacob J. Relle^{1,2*}, Samuel Voß³, Ramesch Raschidi⁴, Regine Nessel⁵, Johannes Görich⁶, Mark O. Wielpütz^{7,8}, Thorsten Löffler⁹, Vincent Heuveline^{1,2}, Friedrich Kallinowski^{10†}, Philipp D. Lösel^{1,2,11*†}

¹Engineering Mathematics and Computing Lab (EMCL), Interdisciplinary Center for Scientific Computing (IWR), Heidelberg University; Im Neuenheimer Feld 205, 69120 Heidelberg, Germany.

²Data Mining and Uncertainty Quantification (DMQ), Heidelberg Institute for Theoretical Studies (HITS); Schloss-Wolfsbrunnenweg 35, 69118 Heidelberg, Germany.

³Forschungscampus STIMULATE, Department of Fluid Dynamics and Technical Flows, Otto von Guericke University Magdeburg; Universitätsplatz 2, 39106 Magdeburg, Germany.

⁴Departement Chirurgie, Kantonsspital Graubünden; Spitalstrasse 5, 8880 Walenstadt, Switzerland.

⁵General, Visceral and Pediatric Surgery, Klinikum Am Gesundbrunnen; 74078 Heilbronn, Germany.

⁶Radiological Center, Kellereistrasse 32-34, 69412 Eberbach, Germany.

⁷Diagnostic and Interventional Radiology, Heidelberg University Hospital; Im Neuenheimer Feld 420, 69120 Heidelberg, Germany.

⁸Translational Lung Research Center (TLRC) Heidelberg, German Center for Lung Research (DZL); Im Neuenheimer Feld 130.3, 69120 Heidelberg, Germany.

⁹General and Visceral Surgery, GRN Hospital; Scheuerbergstrasse 3, 69412 Eberbach, Germany.

¹⁰General, Visceral and Transplantation Surgery, Heidelberg University Hospital; Im Neuenheimer Feld 420, 69120 Heidelberg, Germany.

¹¹Department of Materials Physics, Research School of Physics, The Australian National University; 60 Mills Rd, Acton ACT 2601, Australia

*Corresponding authors: Jacob Relle, Philipp Lösel; Email: jacob.relle@web.de, philipp.loesel@anu.edu.au

†These authors contributed equally to this work.

Abstract

Abdominal wall defects often lead to pain, discomfort, and recurrence of incisional hernias, resulting in significant morbidity and repeated surgical repairs worldwide. Mesh repair for large hernias is usually based on the defect area with a fixed overlap, without considering biomechanical aspects such as muscle activation, intra-abdominal pressure, tissue elasticity, and abdominal wall distention. To address this issue, we present a biomechanical approach to incisional hernia repair that takes into account the unstable abdominal wall. Additionally, we introduce HEDI, a tool that uses dynamic computed tomography with Valsalva maneuver to automatically detect and assess hernia size, volume, and abdominal wall instability. Our first clinical application of HEDI in the preoperative evaluation of 31 patients shows significantly improved success rates compared to reported rates, with all patients remaining pain-free and showing no hernia recurrence after three years of follow-up.

Introduction

Incisional hernia repair is associated with chronic pain and high recurrence rates of 22-32%¹⁻³. This is mostly due to an insufficient mechanical strength at the mesh-tissue interface. Despite the existence of various mesh types⁴, surgical techniques⁵, and fixation methods, each with their own advantages and disadvantages^{1,6}, the success of the repair greatly depends on the size and location of the mesh used. If the mesh is too small or fixed under tension, it can lead to postoperative complications.

Manual assessment is often used to evaluate hernia preoperatively and determine the risks of postoperative complications^{7,8}. However, this process is time-consuming, challenging, and observer-dependent^{9,10}.

Customising the mesh to the unstable area of the abdominal wall while accounting for cyclical stress is crucial for achieving a durable and biomechanically stable repair^{11,12}. It is worth noting that the unstable area is often larger than the hernial orifice, and the hernia opening may not be centred within this area (Fig. 1 and 2). Using a mesh that only overlaps the defect area with a fixed margin can create weak spots, increasing the risk of recurrence (Fig. 1). Unfortunately, conventional approaches do not consider this factor, and currently, there are no robust, fast, and automated preoperative evaluation techniques for hernias.

While pore size and weight of the mesh are considered critical factors, mesh size is typically selected to cover the defect area with a 5 to 7 cm overlap¹³. However, insufficient fixation of the mesh in unstable areas can lead to mesh sliding, shakedown, or ratcheting, which are caused by cyclic loading from external forces such as coughing or jumping that apply energy to the elastic-plastic structure of the composite material, ultimately leading to mesh failure^{14,15}. To prevent sliding, the mesh must cover the entire unstable abdominal wall area, all strain hotspots, and be securely fixed in areas of low displacement and distortion, or with reinforced fixation. The mesh-to-defect area ratio is also a critical factor in biomechanical approaches, such as the GRIP concept¹¹, where a lower ratio increases the risk of recurrence in elastic tissue. Tissue elasticity can be assessed through tissue distension, and greater elasticity, indicated by larger displacement under pulse loading, requires a larger mesh-to-defect area ratio or more fixation for a successful repair. However, manual evaluation of CT scans is time-consuming and can impede preoperative assessment.

To address these issues, we have developed HEDI (Hernia Evaluation, Detection, and Imaging). HEDI evaluates and visualises the unstable abdominal wall and hernia size and volume utilising abdominal computed tomography (CT) in combination with the Valsalva maneuver (Fig. 1). The Valsalva maneuver provokes strain and increases the size and volume of a hernia, revealing weaknesses in the surrounding tissue¹⁶. In this study, we define the unstable abdominal wall as the area of displacement greater than 15 mm during the Valsalva maneuver. In our first-time clinical application of HEDI, all 31 patients with follow-up data available were pain-free and showed no evidence of hernia recurrence after three years of follow-up (Fig. 3).

Results

Valsalva maneuver, segmentation, and registration of the unstable abdominal wall

The development of HEDI involved 141 patients (67 women and 74 men) with an average age of 62 ± 13 (\pm standard deviation) years. All patients underwent two consecutive CT scans: one in tidal expiration and another during a forced Valsalva maneuver, using either the Siemens SOMATOM Emotion 16 or Siemens SOMATOM Force CT scanner (Fig. 1 and 4). All patients were evaluated manually¹¹. HEDI was not applicable in seven patients due to a lack of scans at rest or during the Valsalva maneuver, or different slice thicknesses between both scans. Additionally, 20 patients had

flawed results due to scanning errors, such as different scaling, shift, or truncation of the abdomen (see “Inapplicable CT scans”). For the remaining 114 patients, the peak kilovoltage (kVp) ranged from 80 to 130, with an average of 109 ± 5 kVp. The exposure times ranged from 500 to 600 ms, with an average of 593 ± 26 ms. The slices were 1 mm or 5 mm thick, and the pixel spacing averaged at 0.85 ± 0.1 mm in the X and Y direction. The Biomedisa segmentation AI¹⁷ was used to segment the four muscle regions, the abdominal cavity volume, and the hernia volume in both instances (see “Automatic segmentation”, Fig. 1). Volumes and loss of domain ratios were calculated, and masks of the whole body were generated by thresholding the CT scans. These masks were used to determine the displacement field and the area of the unstable abdominal wall using symmetric diffeomorphic registration between the CT scans at rest and during the Valsalva maneuver (see “Symmetric diffeomorphic registration”, Fig. 1). A 3D model of the abdominal surface was created, where areas with displacement greater than 15 mm were coloured in red, yellow, and white, while areas with displacement less than 15 mm were coloured in cyan and blue. Additionally, a strain value was calculated based on the displacement field¹⁸ (Fig. 1). The 3D results were visualised using ParaView 5.10.1 and annotated with hernia-related characteristics. HEDI combined all the methods into a single tool. The final HEDI result was achieved by arranging screenshots of the results along with the tomographic slices that display the largest area of the hernia sac (Fig. 1).

Clinical application

Between March 2019 and July 2020, 31 patients of this study underwent surgery considering both the preoperative evaluation using HEDI and the GRIP concept, with three-year follow-up data available. The respective hernia related sizes were determined manually (at least by three observers) and with HEDI. Out of these 31 patients, 18 had primary repairs, and 13 had recurrent repairs, with a total of 55 risk factors for recurrence¹⁹. Six patients were immunosuppressed, and four were transplant recipients. Twenty-three patients had incisional hernias wider than 10 cm, and eight had hernias between 4 and 10 cm in width. The average clinically assessed defect area was 210 ± 136 cm² (median: 181 cm², average width and length: 13 x 19 cm). The average unstable abdominal wall area determined by HEDI was 445 ± 323 cm² (median: 379 cm²). The average computation time was 4 minutes 47 seconds using an Intel® Core™ i9-11900K Processor and an NVIDIA RTX A5000. In all cases, a Dynamesh® CICAT hernia mesh was used for repair, placed in a retromuscular, preperitoneal position. The mesh size ranged from 15 x 30 cm up to 49 x 49 cm, with an average size of 1009 ± 376 cm² (median: 1060 cm²). The minimum mesh extension over the hernia orifice averaged at 6.2 ± 1.8 cm (median: 6 cm), but varied significantly depending on the hernia orifice's location within the unstable abdominal wall (Fig. 1). A posterior release was necessary in 29 cases. Three cases required a sandwich repair (two with a concomitant parastomal hernia and one for a 25 x 25 cm opening with a 93% loss of domain). The mesh-defect area ratio was 6 ± 2.5 (median: 5.5). Strain values for each patient were graphically depicted from the HEDI result, and hot spots were identified and addressed using fixation elements (average number of points: 127 ± 69 , median: 115). Pain scores were collected from all patients before surgery and at increasing intervals up to three years after surgery. All 31 patients reported no pain and showed no evidence of hernia recurrence after three years of follow-up (Fig. 3).

Discussion

The study highlights the effectiveness of using HEDI to enhance preoperative evaluations for incisional hernia repair, providing a more comprehensive understanding of the biomechanical support required for a stable repair. Although HEDI offers a first step in visualising the stress-strain relationship of abdominal wall structures, it should be noted that the surgeon's judgement remains crucial. In addition, the study's findings are limited by the small sample size and short follow-up period. Future research should consider larger sample sizes, longer follow-up periods, and additional biomechanical aspects and advanced imaging techniques that complement the 14 research questions

already formulated²⁰. Moreover, the study was restricted to patients with large hernias treated by three surgeons, and further investigation is needed to determine the optimal value for the instability threshold. Given that the exact displacement of the abdominal wall at which the mesh becomes unstable is still uncertain, we chose a relatively low threshold in this study to ensure that the mesh covers all unstable areas.

In conclusion, HEDI visualises the effects of load on the abdominal wall, and the resulting displacement and distortion, enabling determination of the required mesh support for a successful repair and providing a patient-specific solution to individual biomechanical requirements for durability. HEDI is practical for routine clinical use, enabling surgeons to assess the hernia size, hernia volume, and area of unstable abdominal wall within minutes using only abdominal CT scans as input. The integration of HEDI into the surgical workflow led to excellent clinical outcomes in three German hospitals, including low recurrence rates and reduced pain levels after three years.

Materials and Methods

Automatic segmentation

The CT scans from 35 patients (including 10 women and 25 men, with 22 from the follow-up group) during shallow expiration and forced Valsalva maneuver were manually segmented twice by a clinical expert using FIJI²¹, resulting in 140 annotated CT scans (Fig. 1B). Biomedisa's deep neural network was trained on image and label data from 28 patients using its standard configuration²². The AI-driven segmentation was validated on the remaining CT scans of 7 patients (Fig. 1A). The neural network achieved Dice scores of 0.93 for abdominal cavity volume, 0.79 for lateral muscle structure, 0.76 for abdominal muscles, and 0.45 for hernia volume, while the segmentation of the hernia volume works significantly better for the CT scans during the Valsalva maneuver (Dice score of 0.52) compared to the CT scans at rest (Dice score of 0.37). The neural network ultimately used in HEDI was trained using all 140 data sets.

Symmetric diffeomorphic registration

The Symmetric diffeomorphic registration was performed using the DIPY 1.6.0 package in Python²³, following a previously described method²⁴. The method works on 2D slices of the CT images. The CT scans were first converted into masks of the abdomen, with the table removed using a threshold, resulting in an outline of the body. To speed up computation, only one slice per centimetre was used, and values in between were interpolated linearly. For each 2D slice, the mask at rest is transformed into the Valsalva mask by optimising an error measure using a symmetric diffeomorphic registration method. The registration produced a displacement field consisting of vectors pointing from a source pixel to its destination. The components of these vectors pointing away from the centre of the mask defined the outward displacement during the Valsalva maneuver, while inward displacements were set to zero, and vice versa for the inverse map.

Inapplicable CT scans

Achieving proper execution and reconstruction of the CT scans is critical for symmetric diffeomorphic registration. It is essential to maintain the same table position for both acquisitions. In obese patients with large hernias, the displacement of the abdominal wall may potentially reach the edge of the field of view, and this should be considered when planning the scan. To ensure accuracy, both CT scans should start and end on the same abdominal section in each patient, with identical slice number, thickness, increment, and field-of-view. As registration is performed slice by slice, missing slices or differences in scaling (Fig. 5D) or shifts (Fig. 5C) between corresponding slices can lead to inaccurate displacement calculation. Truncation of CT scans (Fig. 5A) can also cause errors. To avoid scanning

errors, any shift or scaling applied to one scan must be applied to the other scan. Moreover, objects or body parts such as arms (Fig. 5B) in the field-of-view can alter the surface and skew the calculated displacements.

Data availability

Patients participating in this study did not provide written consent for their data to be shared publicly. Therefore, the tomographic data of this study is not available to the public. Further data will be made available from the corresponding author upon reasonable request.

Code availability

The source code is available as part of the HEDI and Biomedisa open source projects. They have been developed and tested for Windows 10 and Ubuntu 22.04 LTS. The source code can be downloaded from <https://github.com/biomedisa/hernia-repair/> and installed according to the installation instructions.

Acknowledgements

We acknowledge the support by the Heidelberg Foundation of Surgery (grant numbers 2018/215, 2019/288, 2020/376, and 2021/444), and the Informatics for Life project funded by the Klaus Tschira Foundation.

Author contributions

J.J.R., R.N., V.H., F.K. & P.D.L. conceived and designed the study. J.J.R. & P.D.L. developed HEDI and carried out the evaluation. S.V. developed slice wise registration and strain tensor approach. R.R. segmented the training data and analysed the data. J.G. & M.O.W. performed original CT scans. F.K., T.L. and R.N. evaluated HEDI results, carried out hernia repair and follow-up evaluation. F.K. & P.D.L. supervised the project. J.J.R. & P.D.L. wrote the first draft of the manuscript. All authors contributed to the writing and discussion.

Competing financial interests

The authors declare no competing financial interests.

Materials & Correspondence

Correspondence should be addressed to J.J.R. or P.D.L.

Ethical Committee

The studies were reviewed and approved by the Ethics Committee of the Heidelberg University vote S-522/2020. The patients/participants provided their written informed consent to participate in this experimental study using non-certified procedures and software. The results were applied clinically by fully qualified, board certified surgeons using routine clinical procedures adapted to dimensionless measures of the stability towards dynamic intermittent strain.

References

1. Brown, C. N. & Finch, J. G. Which mesh for hernia repair? *Ann R Coll Surg Engl* **92**, 272–278 (2010).
2. Hoffmann, H. *et al.* Analysis of 4,015 recurrent incisional hernia repairs from the Herniated registry: risk factors and outcomes. *Hernia* **25**, 61–75 (2021).
3. Köckerling, F. *et al.* How Long Do We Need to Follow-Up Our Hernia Patients to Find the Real Recurrence Rate? *Front. Surg.* **2**, (2015).
4. Klosterhalfen, B., Junge, K. & Klinge, U. The lightweight and large porous mesh concept for hernia repair. *Expert Review of Medical Devices* **2**, 103–117 (2005).
5. Luijendijk, R. W. *et al.* A Comparison of Suture Repair with Mesh Repair for Incisional Hernia. *N Engl J Med* **343**, 392–398 (2000).
6. Wang See, C., Kim, T. & Zhu, D. Hernia Mesh and Hernia Repair: A Review. *Engineered Regeneration* **1**, 19–33 (2020).
7. Sabbagh, C. *et al.* Peritoneal volume is predictive of tension-free fascia closure of large incisional hernias with loss of domain: a prospective study. *Hernia* **15**, 559–565 (2011).
8. Tanaka, E. Y. *et al.* A computerized tomography scan method for calculating the hernia sac and abdominal cavity volume in complex large incisional hernia with loss of domain. *Hernia* **14**, 63–69 (2010).
9. Xu, Z. *et al.* Quantitative CT Imaging of Ventral Hernias: Preliminary Validation of an Anatomical Labeling Protocol. *PLoS ONE* **10**, e0141671 (2015).
10. Kallinowski, F., Nessel, R., Görich, J., Grimm, A. & Löffler, T. CT Abdomen with Valsalva's maneuver facilitates grip-based incisional hernia repair. *J Abdom Wall Reconstr* **2**, 1006 (2020).
11. Kallinowski, F. *et al.* The Grip Concept of Incisional Hernia Repair—Dynamic Bench Test, CT Abdomen With Valsalva and 1-Year Clinical Results. *Front. Surg.* **8**, 602181 (2021).
12. Kallinowski, F. *et al.* Biomechanical Influences on Mesh-Related Complications in

- Incisional Hernia Repair. *Front. Surg.* **8**, 763957 (2021).
13. LeBlanc, K. Proper mesh overlap is a key determinant in hernia recurrence following laparoscopic ventral and incisional hernia repair. *Hernia* **20**, 85–99 (2016).
 14. König, J. A. *Shakedown of elastic-plastic structures*. (Elsevier, 1987).
 15. Paul, S. K. A critical review of experimental aspects in ratcheting fatigue: microstructure to specimen to component. *Journal of Materials Research and Technology* **8**, 4894–4914 (2019).
 16. Bellio, G., Cipolat Mis, T., Del Giudice, R. & Munegato, G. Preoperative Abdominal Computed Tomography at Rest and During Valsalva's Maneuver to Evaluate Incisional Hernias. *Surg Innov* **26**, 519–527 (2019).
 17. Lösel, P. D. *et al.* Introducing Biomedisa as an open-source online platform for biomedical image segmentation. *Nat Commun* **11**, 5577 (2020).
 18. Abd-Elmoniem, K. Z., Stuber, M. & Prince, J. L. Direct three-dimensional myocardial strain tensor quantification and tracking using zHARP☆. *Medical Image Analysis* **12**, 778–786 (2008).
 19. Köckerling, F. *et al.* The reality of general surgery training and increased complexity of abdominal wall hernia surgery. *Hernia* **23**, 1081–1091 (2019).
 20. Scrimgeour, D. S. G. *et al.* A modified Delphi process to establish research priorities in hernia surgery. *Hernia* **26**, 751–759 (2022).
 21. Schindelin, J. *et al.* Fiji: an open-source platform for biological-image analysis. *Nat Methods* **9**, 676–682 (2012).
 22. Lösel, P. D. *et al.* *Natural variability in bee brain size and symmetry revealed by micro-CT imaging and deep learning*. Preprint at <http://biorxiv.org/lookup/doi/10.1101/2022.10.12.511944> (2022).
 23. Garyfallidis, E. *et al.* Dipy, a library for the analysis of diffusion MRI data. *Front. Neuroinform.* **8**, (2014).
 24. Voß, S. *et al.* Automated incisional hernia characterization by non-rigid registration of CT images – a pilot study. *Current Directions in Biomedical Engineering* **6**, 91–94 (2020).

Figures

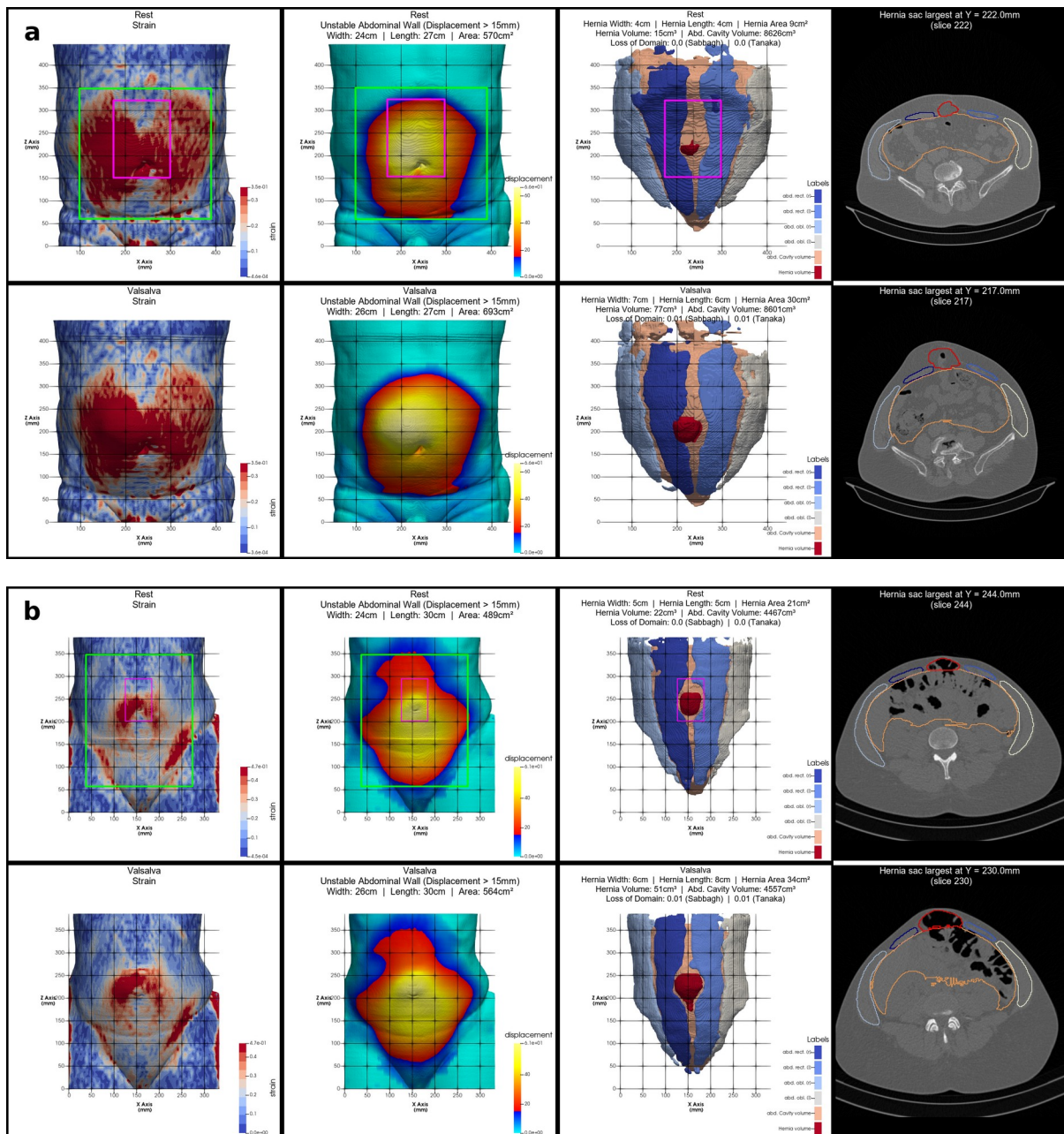

Fig. 1. HEDI results for two patients. (a) HEDI result of a male patient with an intraoperatively measured defect area of 14 x 20 cm², a mesh size of 30 x 45 cm² used, and an unstable abdominal wall of 576 cm² detected with HEDI. (b) HEDI result of a female patient with an intraoperatively measured defect area of 5 x 9 cm², a mesh size of 17 x 30 cm² used, and an unstable abdominal wall of 490 cm² detected with HEDI. Each result includes images of the patient at rest (top row) and during the Valsalva maneuver (bottom row), displaying the strain field, displacement field with the unstable abdominal wall, automatic segmentation, and CT cross-sections (from left to right). The segmentation includes the volume of the abdominal cavity (beige), the muscle structures of the rectus (middle) and three-layered lateral muscles (shades of blue), and the hernia volume (red). Magenta rectangles illustrate a mesh covering only the defect area with a fixed overlap, while green rectangles illustrate a mesh covering the entire unstable area. CT scans of the patient in (a) were not included in the automatic segmentation training data, while those of the patient in (b) were included.

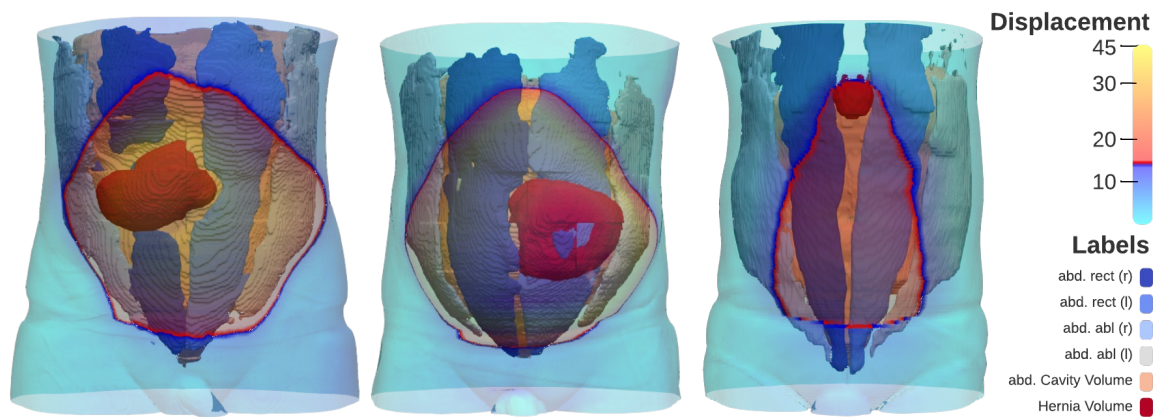

Fig. 2. Overlay of the unstable abdominal wall on the segmentation results. Asymmetrical hernia openings within the unstable area of the abdominal wall highlight the need for individual consideration and customised repair design, as fixed overlaps are insufficient.

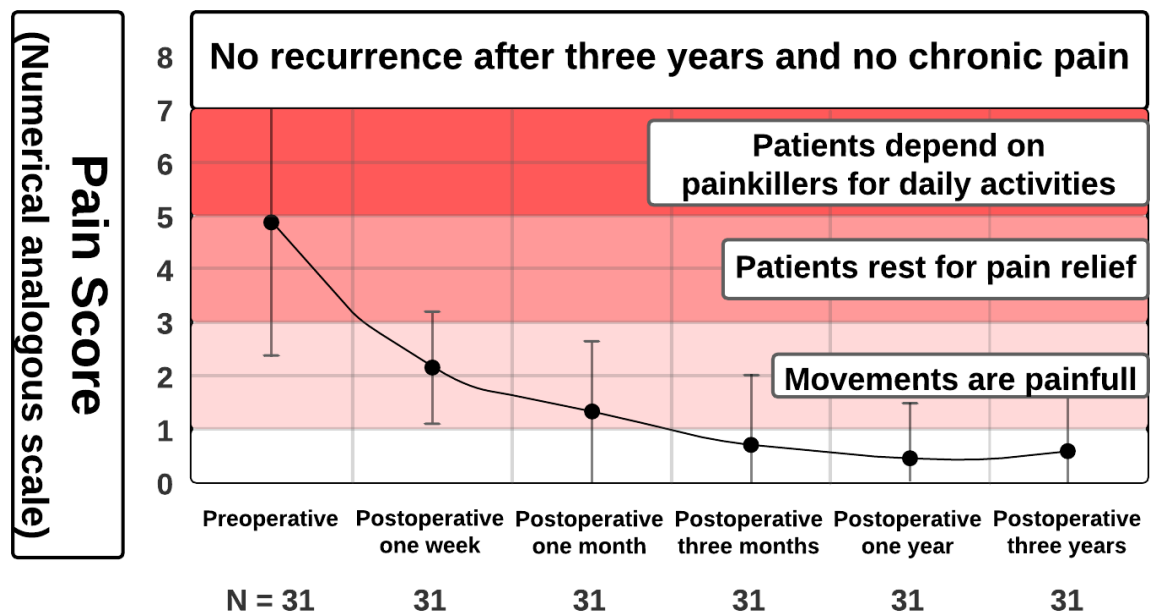

Fig. 3. Pain score of patients with incisional hernia repair. Follow-up data from 31 patients is presented, with pain scores recorded on a numeric analogue scale of 0 to 10 before surgery and at increasing intervals up to three years after surgery. Mean pain scores are shown with error bars indicating standard deviation. In our first-time clinical application, all 31 patients remained pain-free, and showed no evidence of hernia recurrence after three years of follow-up.

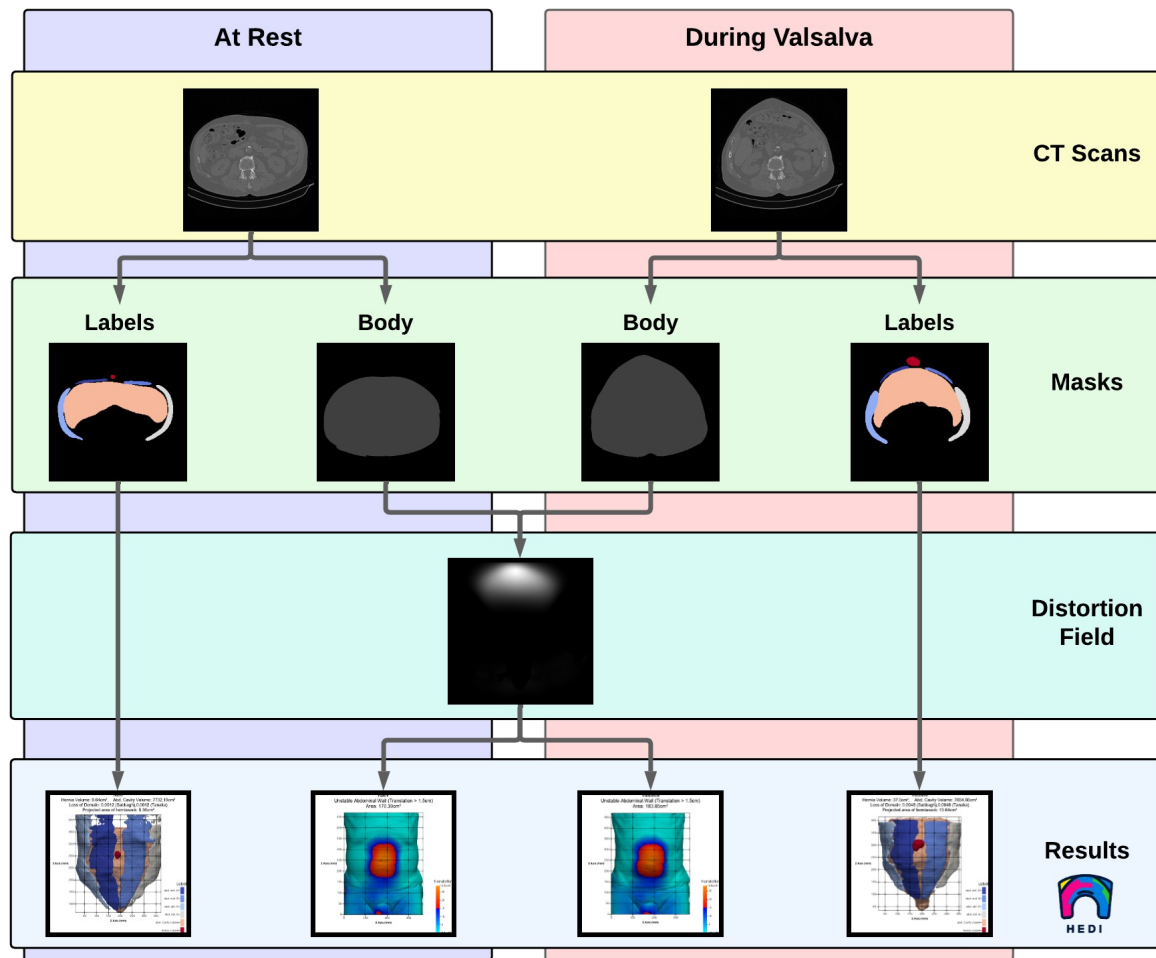

Fig. 4. Flow chart of the HEDI workflow. From top to bottom: CT Scans at rest and during the Valsalva maneuver. The generated masks of the labels and the body outline. The computed distortion field. The Results in front view of the labels (outside) and the body with distortion (inside).

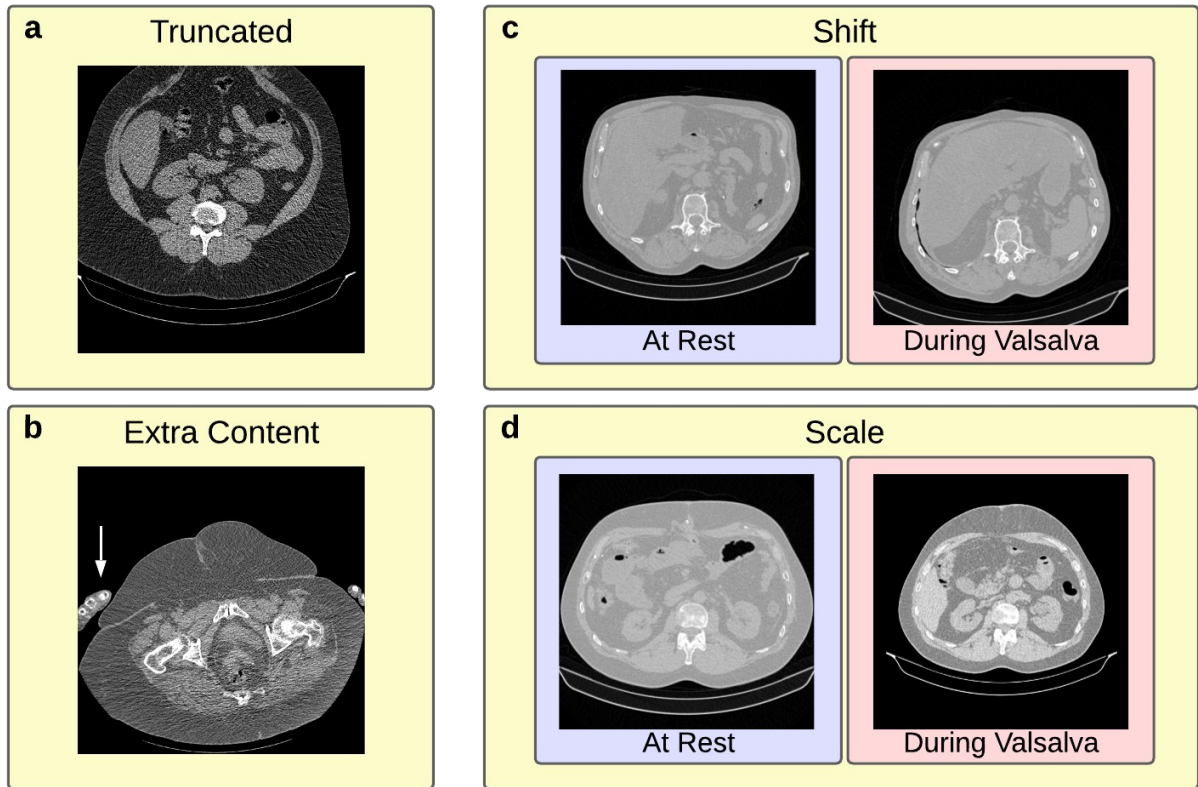

Fig. 5. Examples of HEDI unusable CT scans. (a) Truncation of the content. (b) Objects such as arms included in the CT scan. (c) Shift between CT scans at rest and during the Valsalva maneuver. (d) Different scaling between CT scans at rest and during the Valsalva maneuver.