

# Specular reflections removal in colposcopic images based on neural networks: Supervised training with no ground truth previous knowledge

Lauren Jimenez-Martin<sup>\*a</sup>, Daniel A. Valdés Pérez<sup>a</sup>, Ana M. Solares Asteasuainzarra<sup>b</sup>, Ludwig Leonard<sup>a</sup>,  
Marta L. Baguer Díaz-Romañach<sup>a</sup>

<sup>a</sup>*Facultad de Matemática y Computación. Universidad de la Habana. La Habana, Cuba*

<sup>b</sup>*Hospital Ginecobstétrico Universitario 'Ramón González Coro'. La Habana, Cuba*

---

## Abstract

Cervical cancer is a malignant tumor that seriously threatens women's health, and is one of the most common that affects women worldwide. For its early detection, colposcopic images of the cervix are used for searching for possible injuries or abnormalities. An inherent characteristic of these images is the presence of specular reflections (brightness) that make it difficult to observe some regions, which might imply a misdiagnosis. In this paper, a new strategy based on neural networks is introduced for eliminating specular reflections and estimating the unobserved anatomical cervix portion under the bright zones. We present a supervised learning method, despite not knowing the ground truth from the beginning, based on training a neural network to learn how to restore any hidden region of colposcopic images. Once the specular reflections are identified, they are removed from the image and the previously trained network is used to fulfill these deleted areas. The quality of the processed images was evaluated quantitatively and qualitatively. In 21 of the 22 evaluated images, the detected specular reflections were totally eliminated, whereas, in the remaining one, these reflections were almost completely eliminated. The distribution of the colors and the content of the restored images are similar to those of the originals. The evaluation carried out by a specialist in Cervix Pathology concluded that, after eliminating the specular reflections, the anatomical and physiological elements of the cervix are observable in the restored images, which facilitates the medical diagnosis of cervical pathologies. Our method has the potential to improve the early detection of cervical cancer.

## Keywords:

cervical cancer, colposcopic images, specular reflections, inpainting, supervised learning, ground truth

---

## 1. Introduction

Cancer is a serious health problem due to its high incidence and mortality rates in the world. In particular, cervical cancer is one of the most common that affects women and is the fourth leading cause of female mortality from cancer worldwide [1]. To increase the probability of successful treatment, early detection of the disease is necessary [19]. Before the appearance of cervical cancer, abnormal growth of squamous cells occurs in the cervical epithelium called cervical intraepithelial neoplasia. These precancerous and cancerous cells can be detected through a colposcopy, a visual inspection of the cervix by a clinical examination [15]. This test is performed by using a colposcope that captures and analyzes color images outside the cervix. Once regions suggestive of intraepithelial lesion or cervical cancer have been identified, a targeted biopsy is performed to confirm the diagnosis, which contributes to developing treatment strategies in correspondence with the size and location of the lesions.

The cervix is a humid area and, when the light of the colposcope falls on it, specular reflections (SRs) may appear in the image. Specular reflections raise challenging problems in medical image analysis, as it degrades (partially or entirely) the information in the affected pixels [10], which can lead to misdiagnosis. Therefore, it is imperative to find effective methods for eliminating the SRs and estimating the missing anatomical region under the bright zones. On this need, the present work is focused.

---

<sup>\*</sup>Corresponding author at: E-mail address: l.jimenez@matcom.uh.cu.

## 2. Related work

Previous studies on colposcopic image processing have allowed the detection of SR regions [4, 13, 18]. Once these regions are identified, SRs removal can be treated as an inpainting problem, which consists of filling in the missing regions based on the remaining image data [21]. The restored region must be consistent with the cervix anatomy. Different approaches have been taken to deal with SRs removal by inpainting methods in colposcopic images. The authors of [10] proposed filling in the affected regions by interpolating the RGB (Red, Green, Blue) color components individually from the surrounding regions based on Laplace’s equation and modifying the intensity component of the HSI (Hue, Saturation, Intensity) color space transformed image. In [25], it was assumed that the highlights formed on the moist surface of the cervix are very small and the color underneath each highlight is nearly constant and similar to the color of the pixels in the immediate surroundings. So, it was proposed to fill in the SR regions by propagating the surrounding color information. After the color value of the detected SR pixels is set to zero, an iterative process replaces each pixel value inside the SR region by the mean color of its non-zero neighbors. A similar idea was followed in [23], but the pixels inside the SR region were replaced by the weighted color values of their neighboring pixels based on the average gradient direction of the SR region. All these methods are based on the gradual propagation of colors from edges toward the specular reflection center, and they provide satisfactory results when applying to small areas. In contrast, [13] argues that SR regions are typically large, so reconstructing missing information by only considering neighboring pixels values is not realistic. They suggest applying the multi-resolution inpainting technique proposed in [20] to restore the SRs by blocks with different brightness levels and applying histogram equalization to homogenize each restored block and reduce the effect of dividing the SRs into several blocks. By considering the colposcopic image with SRs as a matrix with unknown entries, [5] proposes estimating SR regions employing Non-Negative Matrix Factorization. However, the quality of the reconstruction strongly depends on the initial parameters of the algorithm. The authors of [22] proposed inpainting of SRs in colposcopic images with an exemplar-based method.

In recent years, there has been an increasing amount of literature on Convolutional Neural Networks (CNNs) to perform image inpainting tasks. CNNs are used as a feature extraction method through the process of convolution. Particularly in medical image restoration, the use of neural networks to solve inpainting problems has been increasing due to the good performance they have shown on images from other domains. The authors of [2] chose to incorporate YOLOv3 with spatial pyramid pooling (YOLOv3-spp) for robust detection and improved inference time for endoscopic artifacts, which may affect the physician’s visual assessment, and propose the use of a Conditional Generative Adversarial Network (CGAN) to restore the affected areas in the image. The use of CNN combined with adversarial training [6] has produced excellent results on inpainting tasks, with perceptual similarity to the original image. The authors of [14] propose a new architecture based on generative adversarial networks, Reconstruction Global-Local GAN (Recon-GLGAN), for magnetic resonance image reconstruction. However, despite the good performance of the deep learning algorithms in these inpainting tasks, they have not been applied to specular reflection removal in colposcopic images.

In this paper, we present a new approach to eliminate specular reflections based on training a network to learn how to restore any hidden region of colposcopic images. Once the SRs are identified, they are removed from the image, and the previously trained network is used to fulfill these deleted areas. We use a convolutional denoising autoencoder trained for the completion task using a small database, contrary to the belief that, for optimal performance, large training datasets are needed for models based on deep architectures.

This article is organized as follows. The next section describes the neural network architecture selected to eliminate specular reflections in colposcopic images, and details the strategy followed for its training. The fourth section presents the experimental process carried out as well as a qualitative and quantitative analysis of the obtained results.

## 3. Specular Reflections Removal in colposcopic images using supervised learning

This section deals with the specular reflections removal in colposcopic images using deep learning techniques. Figure 1 presents two typical colposcopic images from different patients showing large differences in color and shape of the cervixes and the presence of scattered brightness (SRs). After considering the main limitation of the standard supervised learning for eliminating SRs in a colposcopic image, a new strategy for applying a supervised learning algorithm is introduced despite not knowing the ground truth of the problem to be solved.

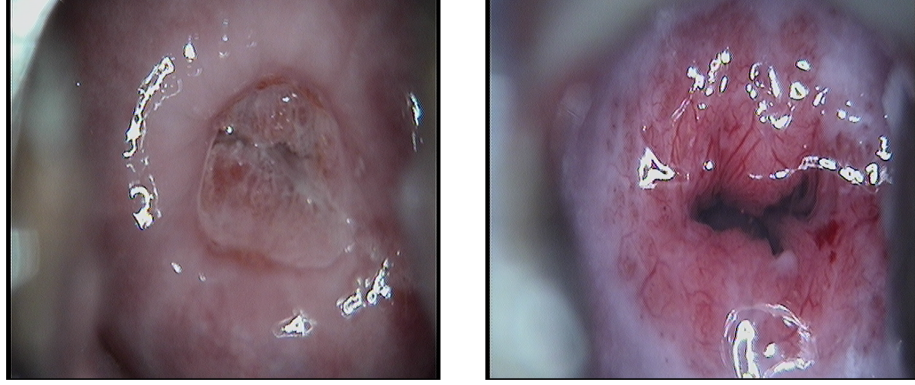

Figure 1: Colposcopic images with SRs from different patients.

### 3.1. Characterization and detection of specular reflections

Pixels belonging to regions with SRs are characterized by high intensity ( $Int$ ) and low color saturation ( $Sat$ ) [11]. These characteristics allow a preliminary identification of such regions by applying a threshold criterion to these image values [25]. The authors of [18] studied different approaches to detect SR regions on Cuban colposcopic images. They proposed an algorithm based on the application of thresholds to the maximum intensity  $Int_{max}$  of the image regardless of color saturation. The pixels with intensity higher than the thresholds were classified as SR. This algorithm was chosen to detect the SR region in this work.

### 3.2. Peculiarities of the problem to be solved and feasibility of supervised training

**Formulation of the problem to be solved.** Let us denoted by

- $A$  the area of the cervix focused with the colposcope
- $I$  the image of  $A$  captured by the colposcope (with possible SR regions)
- $I_e$  the ideal image showing the complete content of  $A$ .

*Target:* From image  $I$ , obtain image  $I_e$  using supervised learning.

The supervised training of a neural network depends on knowing in advance the training set consisting of  $N$  pairs  $(x_i, y_i)$  of inputs and outputs,  $i = 1, \dots, N$ . Adjusting this to the problem to be solved, the training set would have as input  $x_i$  a colposcopic image  $I$  and as output (ground truth)  $y_i$  the image  $I_e$ .

However, the presence of SRs is an inherent characteristic of colposcopic images produced by the reflection of the colposcope light on the wet areas of the cervix. Since the areas and the humidity level are different for each patient, the distribution of SRs in the images is heterogeneous (see Figure 1). Moreover, for a patient, the incidence of light on an area  $A$  at different angles may result in images  $I$  with SRs located on different regions, as seen in Figure 2. Therefore, for image  $I$  of the area  $A$ , the corresponding ground truth  $I_e$  is unknown. For this reason, applying supervised training of a neural network directly to solve this problem is not feasible.

### 3.3. Strategy for applying a supervised learning algorithm

Considering the above-mentioned peculiarities of the problem to solve, in this section, the problem of SRs removal in colposcopic images using supervised learning is reformulated, the architecture and training of the network defined, and the use of the network to solve the problem described.

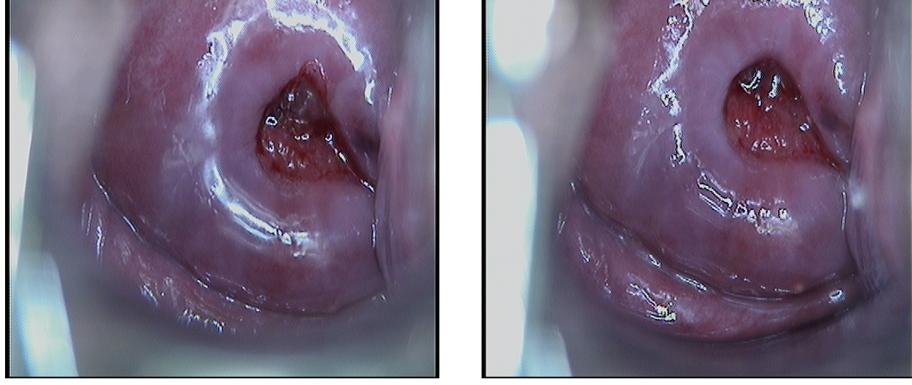

Figure 2: Colposcopic images with SRs of the same patient.

**Reformulation of the problem to solve.** Let us denote by

- $A$  the area of the cervix focused with the colposcope
- $I$  the image of  $A$  captured by the colposcope (with possible SR regions)
- $I'$  and  $I''$  modifications of image  $I$  such that there are hidden regions in the image  $I''$  that are known in the image  $I'$ .

*Targets:*

1. Train a network for learning to complete the hidden content in  $I''$  by trying to obtain  $I'$ .
2. Use the trained network to complete the regions with SRs in a colposcopic image  $D$ , which solves the original problem.

Since the network is trained to restore any hidden region of colposcopic images, it is expected that the network will be able to reconstruct any unobserved anatomical cervix portion under the SR regions.

**Image pre-processing.** The modified images  $I'$  and  $I''$  for training the network in the above-reformulated problem are constructed as follows:

1. The regions with SRs are identified using the algorithm mentioned in Section 3.1, and a binary mask  $M_r$  (real mask) was associated with them. The real mask of a colposcopic image  $I_{m \times n}$  is defined as

$$Mr_{ij} = \begin{cases} 0 & \text{if the pixel } I_{ij} \text{ has SR} \\ 1 & \text{otherwise} \end{cases}$$

where  $i = 1, \dots, m; j = 1, \dots, n$ . The image  $I' = I * M_r$  is constructed, where the symbol  $*$  denotes the Hadamard product for two matrices. See Figure 3 center.

2. From the regions without SRs of  $I$ , regions of interest will be selected as hidden regions (HR), and a new mask  $Mh_{m \times n}$  (hidden mask) will be associated with them. That is,

$$Mh_{ij} = \begin{cases} 0 & \text{if the pixel } I_{ij} \in HR \\ 1 & \text{otherwise} \end{cases},$$

where  $i = 1, \dots, m; j = 1, \dots, n$ . Then,  $I'' = I' * M_h$  is constructed. See Figure 3 right.

3. Applying steps 1 and 2 on a set of  $N$  colposcopic images  $I_i$ , we conform the tuple  $(I_i'', I_i')$  for the training, where  $i = 1, \dots, N$ .



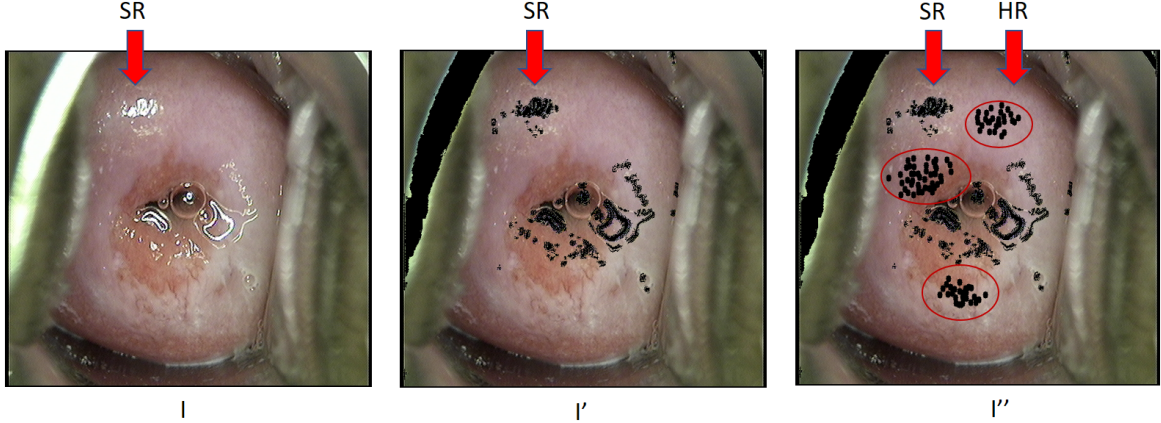

Figure 3: Example of the modified images  $I'$  and  $I''$  of  $I$ . The black regions marked inside the red circles in  $I''$  are the hidden regions ( $HR$ ).

### 3.3.1. Architecture of the neural network

The authors of [8] propose a Generative Adversarial Network (GAN) model that improves the results obtained by [3, 7, 17] for solving image inpainting problems arisen in different (non-medical) domains such as faces and landscapes. The model architecture by [8] comprises three networks: a generator, a global context discriminator, and a local context discriminator. The generative network is fully convolutional and is used to fill in the missing regions of the image, while the global and local context discriminators are auxiliary networks used exclusively for training. Unlike other approaches focused on image generation, their method does not generate images from noise.

To solve the reformulated problem specified in Section 3.3, we will use a network architecture based on the generative network architecture of [8]. This network follows an encoder-decoder structure that initially decreases the image resolution before its further processing, reducing memory usage and computation time. Subsequently, the network output is restored to the original resolution using deconvolution layers (the opposite process of a convolution filter). The resolution is decreased twice using convolutions of stride 1/4 of the original size, which is important to generate a non-blurred texture in the missing regions [8]. Using dilated convolutions at lower resolutions, the model can effectively process larger input image areas when computing each output pixel than with standard convolutional ones [8]. The model also has batch normalization layers after all convolutional layers except for the last one. Table 1 shows their proposed architecture.

Specifically, we use the above-described network architecture with the following modifications. The number of filters used in each layer is reduced by half to minimize the number of operations to be performed and the computation time. Instead of an RGB image with a mask representing the region to be filled, the model input is an RGB image with two masks. The first mask identifies the black pixels of the input image that should be retained in the output image. The second mask identifies the black pixels of the input image that must be restored. Both masks are binary arrays of the image size, where the positions with value 0 will be those representing the black pixels, and 1 the rest of the image. It is intended that, from these patterns, the network learns which areas to copy and which ones to restore. A general representation of this model can be seen in Figure 4.

To restore hidden regions of a colposcopic image  $I$  the input image is  $I''$  defined in Section 3.3. The first mask is the real  $M_r$  of  $I$ , and the second is the hidden  $M_h$ . On the other hand, to reconstruct anatomical cervix portion under the SR regions in a colposcopic image  $I$ , the input image is  $I'$ , the first mask is composed of a matrix full of 1, and the second mask is the real  $M_r$  of  $I$  representing the pixels to be restored.

Table 1: Architecture of the generative network proposed in [8]. The activation function of each layer is a Rectified Linear Unit (ReLU), except the last one. The last layer (output) is a convolutional layer with a sigmoid function to normalize the output to the  $[0, 1]$  range. Outputs column refer to the number of output channels for the output of the layer.

Type	Kernel	Dilation	Stride	Outputs
convolution	$5 \times 5$	1	$1 \times 1$	64
convolution	$3 \times 3$	1	$2 \times 2$	128
convolution	$3 \times 3$	1	$1 \times 1$	128
convolution	$3 \times 3$	1	$2 \times 2$	256
convolution	$3 \times 3$	1	$1 \times 1$	256
convolution	$3 \times 3$	1	$1 \times 1$	256
dilated convolution	$3 \times 3$	2	$1 \times 1$	256
dilated convolution	$3 \times 3$	4	$1 \times 1$	256
dilated convolution	$3 \times 3$	8	$1 \times 1$	256
dilated convolution	$3 \times 3$	16	$1 \times 1$	256
convolution	$3 \times 3$	1	$1 \times 1$	256
convolution	$3 \times 3$	1	$1 \times 1$	256
deconvolution	$4 \times 4$	1	$1/2 \times 1/2$	128
convolution	$3 \times 3$	1	$1 \times 1$	128
deconvolution	$4 \times 4$	1	$1/2 \times 1/2$	64
convolution	$3 \times 3$	1	$1 \times 1$	32
output	$3 \times 3$	1	$1 \times 1$	3

The optimizer used in training is the Adadelta algorithm [24], which automatically sets a learning rate for each weight in the network. Adadelta optimization is a stochastic gradient descent method that is based on adaptive learning rate per dimension to address two drawbacks:

1. The continual decay of learning rates throughout training, implying an incorrect update of the weights. In the worst case, this may prevent the neural network from continuing its training [16].
2. The need for a manually selected global learning rate [24].

This algorithm adapts learning rates based on a moving window of gradient updates, rather than accumulating all previous gradients. In this way, Adadelta continues to learn even when many updates have been made.

The loss function used for training the network is the Mean Squared Error (MSE)

$$\|h_{\theta}(x) - y\|_2$$

defined by the Euclidean norm  $\|\cdot\|_2$ , the obtained output  $h_{\theta}(x)$  of the network for the input  $x$ , and the expected output  $y$ . Since in our case we intend to compute the distance between RGB images, we use the objective function

$$\frac{1}{m \times n \times 3} \sum_{i=1}^m \sum_{j=1}^n \sum_{k=1}^3 (h_{\theta}(I''_{ijk}) - I'_{ijk})^2. \quad (1)$$

### 3.3.2. Image selection and hidden regions

We use a colposcopic imaging database from the University Gynecobstetric Hospital 'Diez de Octubre' and the University Gynecobstetric Hospital 'Ramón González Coro'. This database contains several images (from different angles) of each patient. The images were partitioned into three sets, training, validation, and test, so that they did not share images of the same patient. This partition guarantees the independence between the data of the different sets.

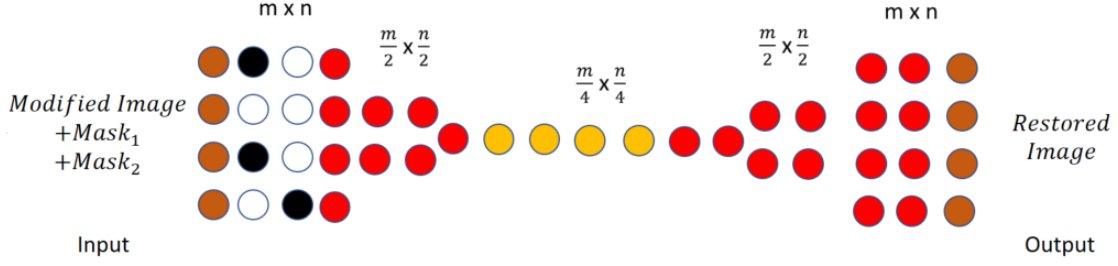

Figure 4: Proposed network architecture.

Frequently, colposcopic images may contain areas of the speculum<sup>2</sup> (see Figure 5) or areas outside the cervix that are not subject to clinical studies. For delimiting the cervical area in this type of image, several segmentation methods have been proposed [9, 12, 23]. However, they assume that the SR regions have been previously eliminated, so it is not realistic to use them in this research. Since hidden regions must be inside the gynecological interest areas, they were selected manually by visual inspection. The manual selection was carried out with the help of a program that displays the images and allows selecting the hidden pixels. The program also automatically generates the hidden mask  $Mh$  corresponding to the previously selected HRs.

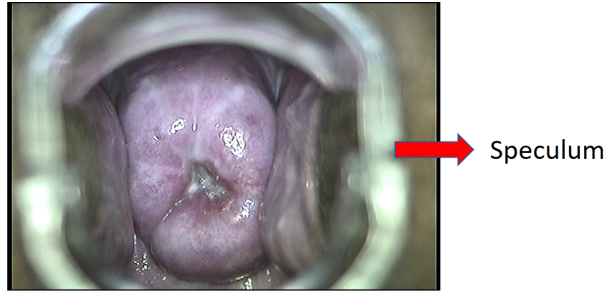

Figure 5: Example of a colposcopic image containing part of the speculum.

As mentioned above, the bright pixels do not have a fixed distribution and concentration in the images (see Figures 1 and 2). Therefore, the shape and concentration of the hidden regions were created heterogeneously. To ensure a varied representation of different features of the cervix during the network training process, the pixels of the hidden regions were chosen from distinctive regions of the cervix displayed in the images (as those with lesions, blood vessels, distinct textures, and clean areas) as well as from other areas of the images randomly selected.

#### 4. Experimentation and results

When initial values of the weights of a neural network are taken randomly, two networks trained with the same data set and the same number of epochs may result in networks with different final weights, thus with different generalization errors. For this reason, 16 networks were trained with the architecture proposed in Section 3.3.1, the same data set, and 240 epochs. With the purpose of restoring hidden regions, 120 images from the colposcopic image database were selected to construct the training set, 20 for the validation set and 22 for the test set. The last 22 images were also used to create the real test set for evaluating the performance of the trained network to restore SR regions. These sets were arranged in the way explained in the previous section.

<sup>2</sup>Medical instrument that holds open the entrance orifices of different body cavities such as the vagina to perform examinations.

Table 2: List of trained networks, identified by an ID, and their corresponding validation error (VE).

ID	R3	R14	R4	R2	R6	R10	R1	R7	R5	R12	R15	R11	R8	R0	R13	R9
$VE \times 10^{-3}$	4.12	4.34	4.41	4.52	4.59	4.60	4.66	4.68	4.76	4.96	5.16	5.37	5.44	5.46	5.50	5.77

#### 4.1. Performance of the trained networks to restore hidden regions of colposcopic images

An identifier **R** $x$  was assigned to each neural network, where  $x$  is the number associated with the network. Table 2 shows, in increasing order, the validation errors corresponding to each network. Taking into account that the trained network **R3** presents the lowest validation error, it was selected to restore the hidden regions. Figure 6 shows **R3** learning curves. It can be appreciated that there is no overfitting as training and validation curves behave similarly. To evaluate the performance of the selected network regarding the others, a series of qualitative and quantitative comparisons are carried out.

By visual inspection of the colposcopic images restored by the different networks, certain qualitative differences can be observed, for example, in the color tonality. Figure 7 shows a comparison of the restored images obtained by the networks with the lowest R3 and highest R9 validation errors (see Table 2).

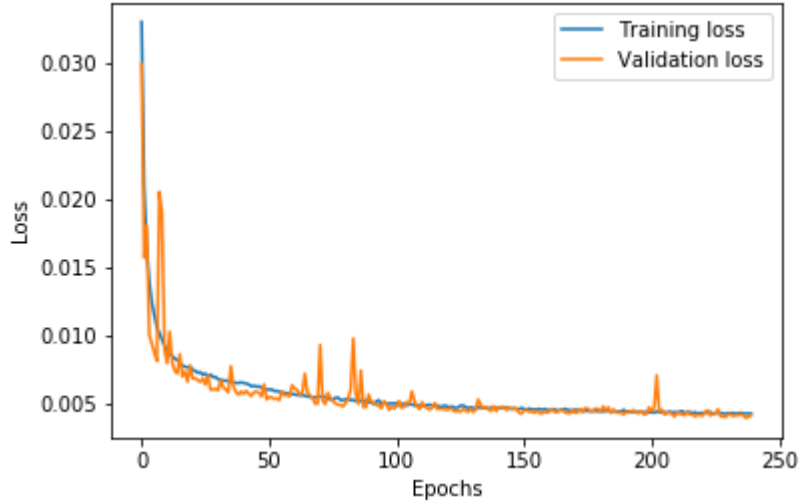

Figure 6: **R3** netwo- rk learning curves.

The color of a pixel in a colposcopic image depends on the combination of the intensities of its three channels (RGB). To analyze the restoration performed on each channel, the histograms of their pixel intensities were compared independently. Figure 8, top row, shows the results obtained when restoring the same image with the networks **R3**, **R5**, and **R9** (extreme and central values of Table 2). In the remaining rows of the Figure, histograms of the pixel intensities corresponding to expected output and obtained output images for each network, separated by channels, are superimposed. It can be seen that there is a considerable variation in the estimated pixel values of each channel among the three networks. The distribution of intensities estimated in each channel by the **R3** network is the closest to the expected distribution. By considering the whole test set of images, the test errors of the networks **R3**, **R5**, and **R9** are  $0.0037 \pm 0.0007$ ,  $0.0045 \pm 0.0008$ , and  $0.0058 \pm 0.0009$ , respectively, at the 95% of significance level. Observe that the confidence intervals  $[0.0030, 0.0044]$  and  $[0.0049, 0.0067]$  for the error of the networks **R3** and **R9** on the test set have null intercept, meaning that there is a significant difference in their capacity of generalization, i.e., of restoration of hidden regions of the colposcopic images.

In what follows, the performance of the trained network **R3** to restore the hidden regions in images of the test set is analyzed in detail.

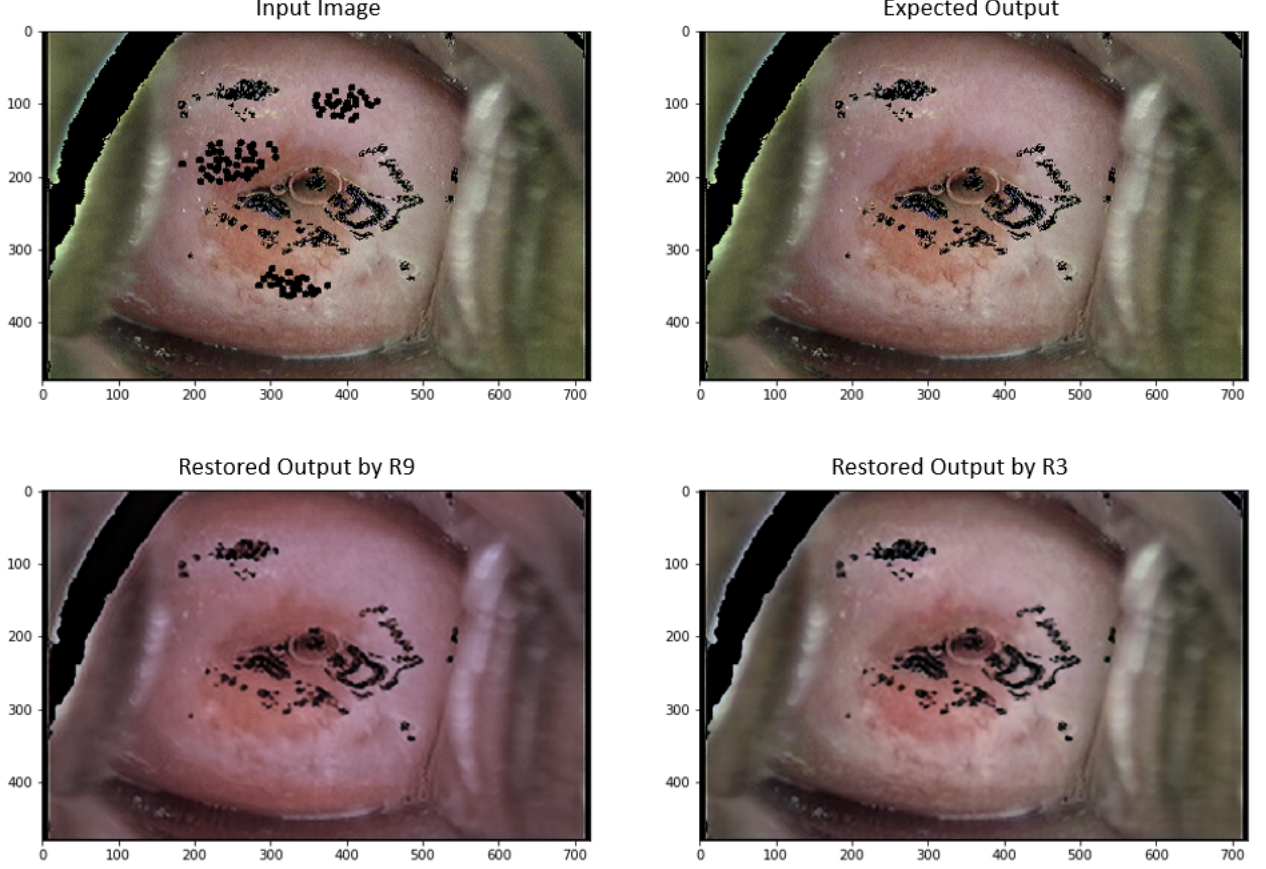

Figure 7: Comparison of the restored images obtained by the networks **R9** and **R3** with the highest and lowest validation error, respectively.

Figure 9 shows fine details in the estimation of various distinctive regions of a restored image. The top row presents the input image to the network (left), the expected output of the network (center), and the output obtained from the network (right). The remaining rows show areas of interest within the images as mentioned above, emphasizing some of their characteristics. These areas are shown in the column corresponding to their image. Rows 2, 4, and 5 contain hidden regions and their respective restoration. Row 3 enhances how the tissue features outside the unknown regions are maintained during the restoration.

Figure 10, top row, presents a restored image by the network **R3** and its corresponding expected image, whereas their histograms of the pixel intensity per channel are shown in the remaining rows. Observe the suitable reproduction of the expected intensities by the network **R3** for all the intensity values higher than 0. Note also that there is a higher error when restoring the pixels with intensity 0 in the three channels of the images. Looking in detail at the black areas in the expected output image (EO) and comparing them with the corresponding areas in the restored output image (RO), some scattered pixels can be seen around the black areas in EO, but not in RO. This reveals that black pixels (intensity 0 in the three channels) take color (intensities between 0 and 251 for these cases), and vice versa, pixels with colors become black. This is a predicted result that reveals certain impressions of the network to restore the color of the pixels in the abrupt border between the black and the colored regions. However, as seen from the images on the top row of the Figure, these inaccuracies do not produce some appreciable visual distortion in the restored image.

As mentioned in Section 3.3.1, the trained networks use as loss function the mean square error (4.1), which quantifies the average of the errors between the three channels of the obtained image and the expected output image. However, this does not imply that the performed optimization minimizes the errors of each channel independently. Indeed, if the channels have pixels with a very high error and another with a very small error,



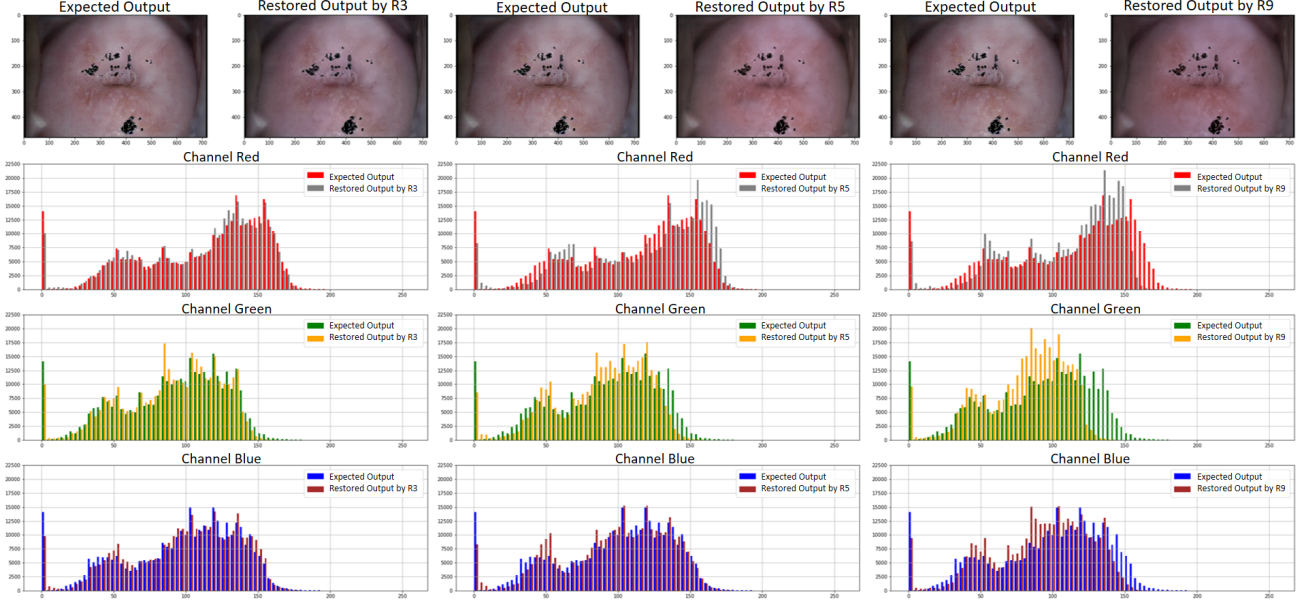

Figure 8: Result obtained after completing a colposcopic image using the network with lowest (**R3**, left), medium (**R5**, center), and highest (**R9**, right) validation error. The top row shows the expected and restored output images for each network, while the remaining rows show the histograms of color intensities per channel corresponding to the expected output image (in red, green, and blue) and obtained by each network (gray, yellow, brown).

it might result in an average error for the three channels lower than that which would be obtained from a restoration where all pixels per channel have a similar error. In this context, it is important to note that, for a pixel of the output obtained from a network having only one of the three RGB values correct and the others with a large error, the pixel’s color that would be appreciated is different from the expected one. Therefore, the mean square error (4.1) does not provide a good measure of the quality of the restored image.

To further analyze the existing inaccuracy in the image restoration, we use the supremum norm to measure the difference between each channel of the expected and restored output images. That is, for the expected and restored output images  $I'$  and  $I_r$ , the error  $e_k$  between the  $k$ -th channels  $I'_k$  and  $I_{r_k}$ , respectively, is computed as

$$e_k = \max_{i=1,\dots,m,j=1,\dots,n} |I'_{ijk} - I_{r_{ijk}}|.$$

The range of these errors for each channel is presented in Table 3 for the 22 restored images of the test set. This reveals that, for each image in the test set restored by the network **R3**, there is at least one pixel whose restoration error is greater than 184, 165, and 189 in the red, green, and blue channels respectively.

In order to know how frequently these large errors in the restored images appear, the distribution of the absolute errors

$$e_{i,j,k} = |I'_{ijk} - I_{r_{ijk}}|$$

of each pixel  $(i, j)$  in each channel  $k$  of a restored image is analyzed. Figure 11 plots the histogram of frequency of these errors for each channel of a restored image. It shows that the most frequent error value is 0, and the highest concentration of points is at the beginning of the graph.

Since the largest absolute error among channels obtained from calculating the supremum norm was 251 for the images of the test set (see Table 3), the range of possible errors among pixels was divided into three intervals, from 0 to 25, from 25 to 50, and from 50 to 251. Table 4 reports the percentage of pixels with absolute errors in these ranges, for each channel, in the 22 restored images of the test set. On average, for each channel, 95% of the pixels in the images restored by **R3** have an absolute error lower than 25. The green channel tends to be, on average, the channel with the highest percentage of pixels having errors greater than 50. This result demonstrates the good performance of the network **R3** for restoring the original colors of the test set images.

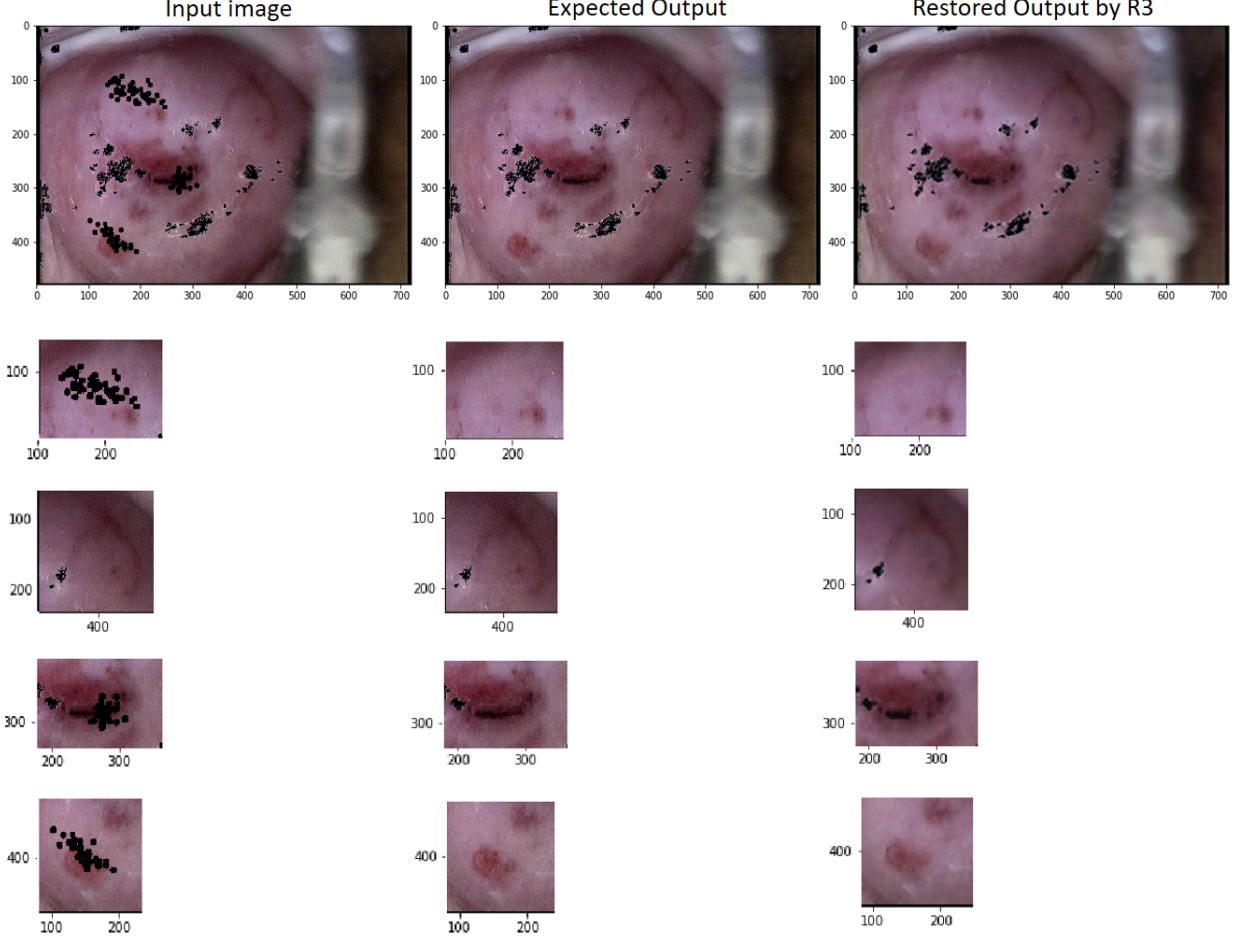

Figure 9: Result obtained after restoring a colposcopic image using the trained network with the lowest validation error **R3**. From left to right, the top row shows the input, expected output, and obtained output images, respectively. The remaining rows show some areas of interest of the image on the top of the column. The axes of these areas indicate their position within the restored image.

#### 4.2. Performance of the selected network to reconstruct unobserved anatomical cervix portion under the SR regions.

Once the trained network **R3** was selected for having the lowest validation error, and after evaluating its efficiency to restore hidden regions of colposcopic images, it was used to restore the cervix portion under the SR regions. Its performance in this problem was analyzed by a series of experiments on the real test set. Figure 12 shows, in the upper part, the image  $I$  and the corresponding restoration  $I_r$  obtained from **R3**. The lower part shows the histogram of the color intensities of both images. With color cyan, the real image is represented, and with red color, the network's output. The histograms illustrate how the pixels with high intensity of the original image disappear in the restored image. It also shows that the distribution of the remaining intensities is reproduced, observing the similarity in both histograms. This behavior was maintained in the 22 analyzed test images.

Denote by  $Int_{max}^I$ ,  $Int_{max}^{I'}$  and  $Int_{max}^r$  the maximum intensity corresponding to the original image  $I$ , to the modified image  $I'$ , and to the restored image  $I_r$  obtained by **R3**.  $Int_{max}^{I'}$  corresponds to the highest intensity that the algorithm mentioned in Section 3.1 does not classify as SR in that image. Therefore, if  $Int_{max}^I > Int_{max}^r$ , then all the SRs detected in  $I$  does not appear in  $I_r$ , and it can be argued that the SRs were removed. These three values computed over the images in the real test set are shown in Table 5. Clearly, in 21 of the 22 images, the SRs were successfully removed. It is important to note that this is a criterion for

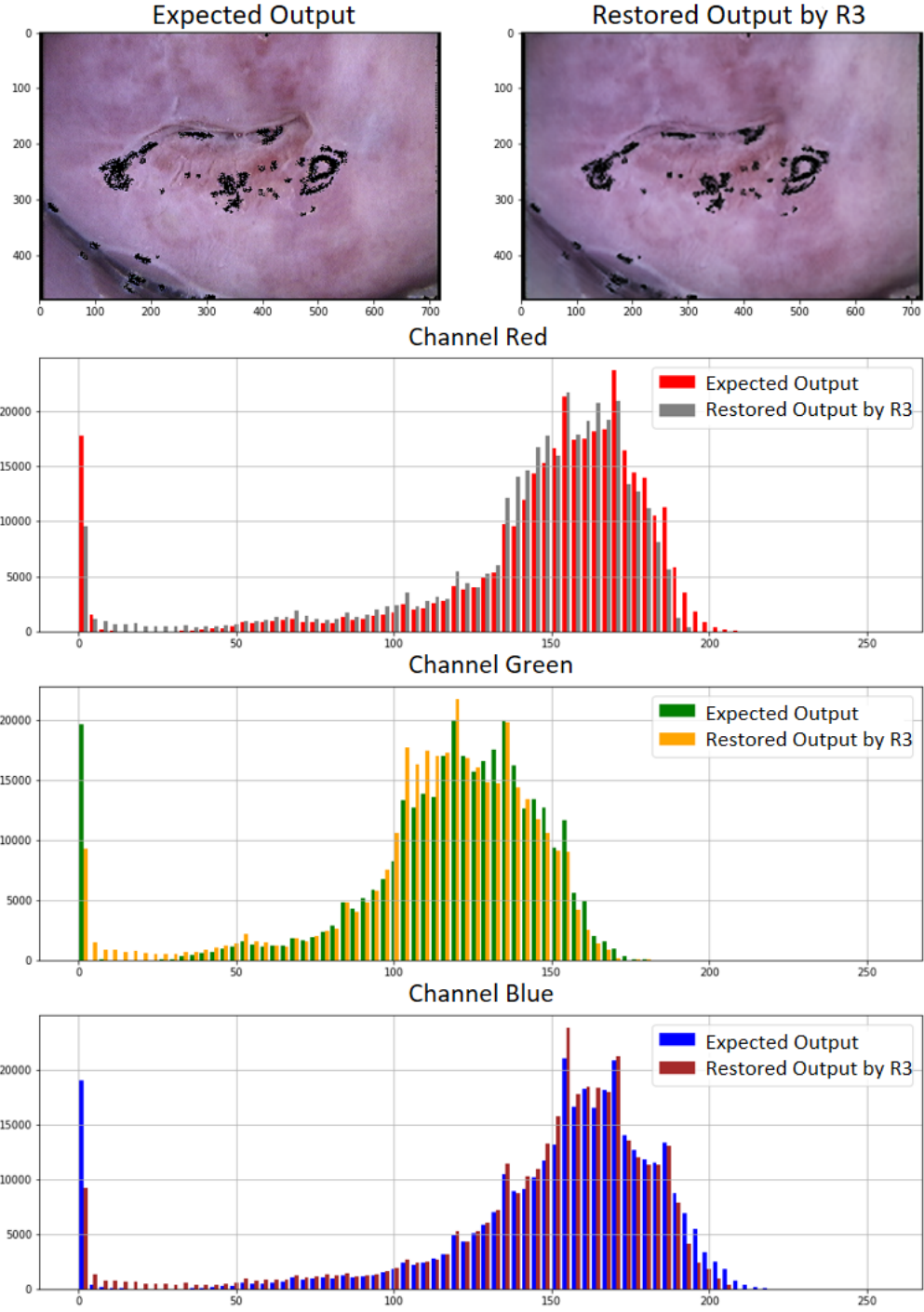

Figure 10: Result obtained after restoring a colposcopic image using the network with the lowest validation error **R3**. The top row shows the expected output image and obtained output image. The remaining rows show the histograms of color intensities per channel corresponding to the expected (red, green and blue) and obtained (gray, yellow, brown) output images.

removing SRs, but not for how well the anatomical content under them was estimated.

For evaluating the reconstruction of the missing anatomical regions, the expert criterion of a medical specialist was considered. After excluding the three images for which the SRs detection algorithm mentioned in Section 3.1 does not correctly select the SRs (compromising the quality of the image restoration as shown

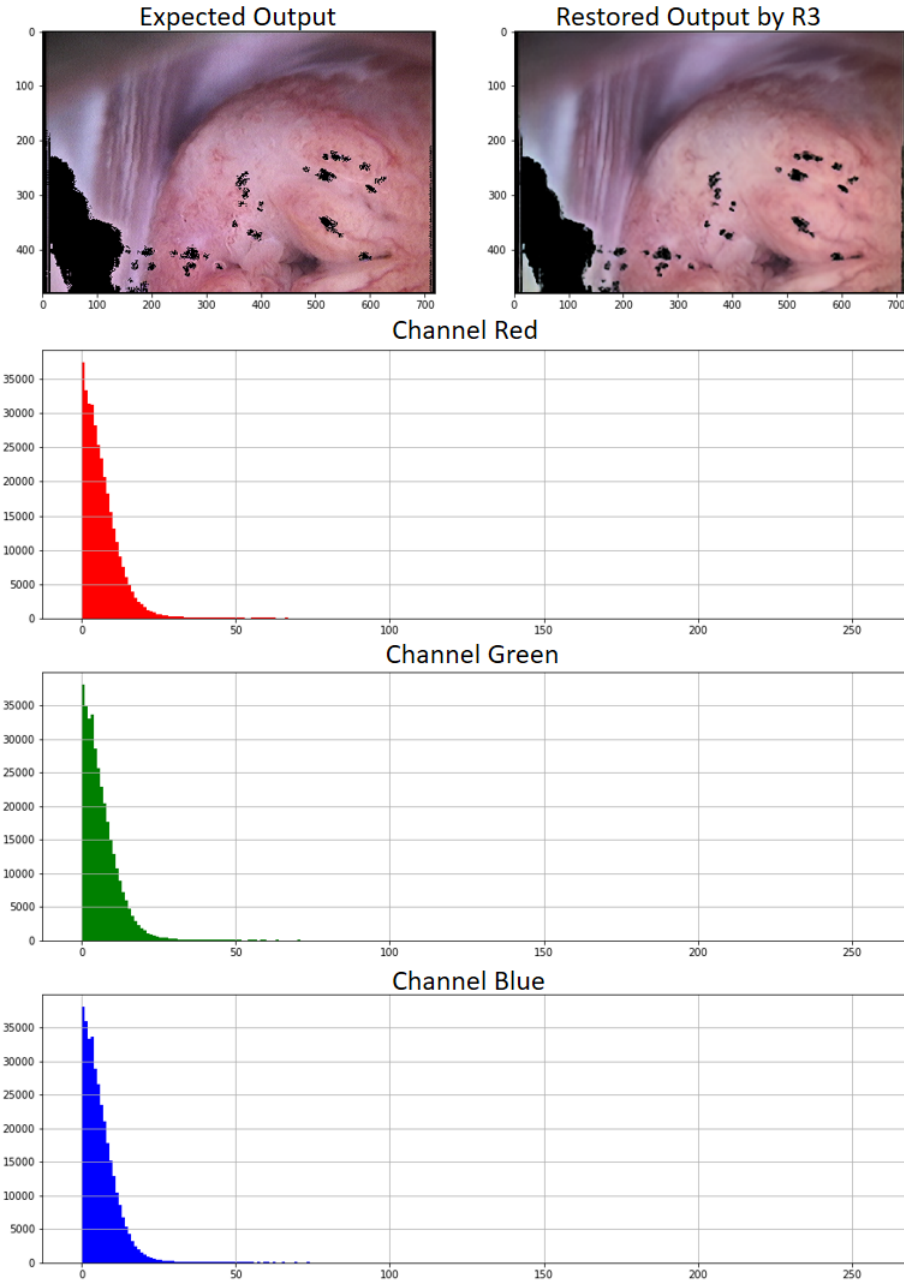

Figure 11: Histogram of frequency, per channel, of absolute errors between the pixel intensities in the images of the first row. Top left: expected output; Top right: output obtained by the network **R3** with the lowest validation error.

in Figure 13), the expert analysis of the remainder 19 restored images yields the following conclusion: "except for the image of Figure 14, for which appears some noise in the restored area, the brightness in the rest of the reconstructed images was satisfactorily eliminated, allowing the physician to observe the characteristics of the glandular and squamous epithelia of the cervix. In such images, the anatomical elements of the cervix such as glandular orifices (eggs) or Nabothian cyst and physiological characteristics of the cervical mucus are preserved allowing an evaluation of its quality". An example is shown in Figure 15.

Table 3: Maximum absolute error in the pixels per channel of each restored image of the test set, using the network **R3** with the lowest validation error.

Image \ Errors	Channel Red	Channel Green	Channel Blue
Image 1	208	186	210
Image 2	225	198	229
Image 3	186	182	208
Image 4	224	193	229
Image 5	231	187	209
Image 6	208	196	218
Image 7	194	237	208
Image 8	184	165	193
Image 9	188	173	199
Image 10	202	213	213
Image 11	186	175	192
Image 12	196	187	226
Image 13	198	182	235
Image 14	216	214	227
Image 15	192	210	211
Image 16	238	228	251
Image 17	207	203	219
Image 18	203	200	214
Image 19	199	192	196
Image 20	186	182	189
Image 21	224	245	245
Image 22	190	198	206
Average	203.8	197.0	214.8
Minimum	184	165	189
Maximum	238	245	251

Table 4: Percentage of pixels per channel within the specified absolute error ranges, for each image of the test set restored by the network **R3**.

	Error range 0-25			Error range 25-50			Error range 50-251		
	Red	Green	Blue	Red	Green	Blue	Red	Green	Blue
Image 1	95.6	96.1	95.9	1.8	1.7	1.7	2.5	2.0	2.3
Image 2	93.6	94.3	94.1	2.6	2.4	2.4	3.6	3.1	3.4
Image 3	96.3	96.5	96.1	1.7	1.9	1.8	1.8	1.5	1.9
Image 4	96.5	97.2	97.1	1.6	1.3	1.3	1.8	1.3	1.5
Image 5	96.8	97.4	97.3	1.4	1.3	1.2	1.6	1.2	1.4
Image 6	96.4	96.7	96.5	1.8	1.8	1.8	1.6	1.4	1.5
Image 7	96.5	93.9	95.5	2.3	4.7	3.4	1.0	1.2	1.0
Image 8	97.8	98.0	97.8	1.1	1.1	1.2	1.0	0.8	0.9
Image 9	96.6	97.0	96.8	1.7	1.7	1.7	1.6	1.2	1.4
Image 10	98.4	98.6	98.5	0.8	0.7	0.7	0.6	0.6	0.7
Image 11	98.3	98.3	98.3	0.6	0.7	0.7	0.9	0.8	0.9
Image 12	96.9	96.9	96.7	1.3	1.4	1.3	1.7	1.6	1.8
Image 13	98.3	98.5	95.8	0.9	0.8	2.8	0.7	0.6	1.3
Image 14	93.6	94.1	94.2	2.8	3.0	2.8	3.5	2.8	2.9
Image 15	96.1	95.6	95.7	1.9	2.4	2.6	1.9	1.8	1.6
Image 16	87.9	85.3	90.3	8.0	10.5	6.4	4.0	4.1	3.2
Image 17	92.8	90.8	91.6	3.1	5.6	5.3	4.0	3.5	3.0
Image 18	97.1	97.2	97.2	1.2	1.3	1.2	1.4	1.4	1.5
Image 19	96.9	97.0	97.1	1.6	1.5	1.5	1.4	1.3	1.2
Image 20	96.7	96.6	96.8	1.5	1.7	1.6	1.6	1.6	1.5
Image 21	89.6	85.6	91.0	6.6	10.7	5.6	3.6	3.6	3.2
Image 22	97.2	97.2	97.0	1.4	1.5	1.4	1.2	1.2	1.5
Average	95.7	95.4	95.8	2.2	2.7	2.3	2.0	1.8	1.8
Minimum	87.9	85.3	90.3	0.6	0.7	0.7	0.6	0.6	0.7
Maximum	98.4	98.6	98.5	8.0	10.7	6.4	4.0	4.1	3.4
Median	96.6	96.8	96.6	1.6	1.7	1.7	1.6	1.4	1.5



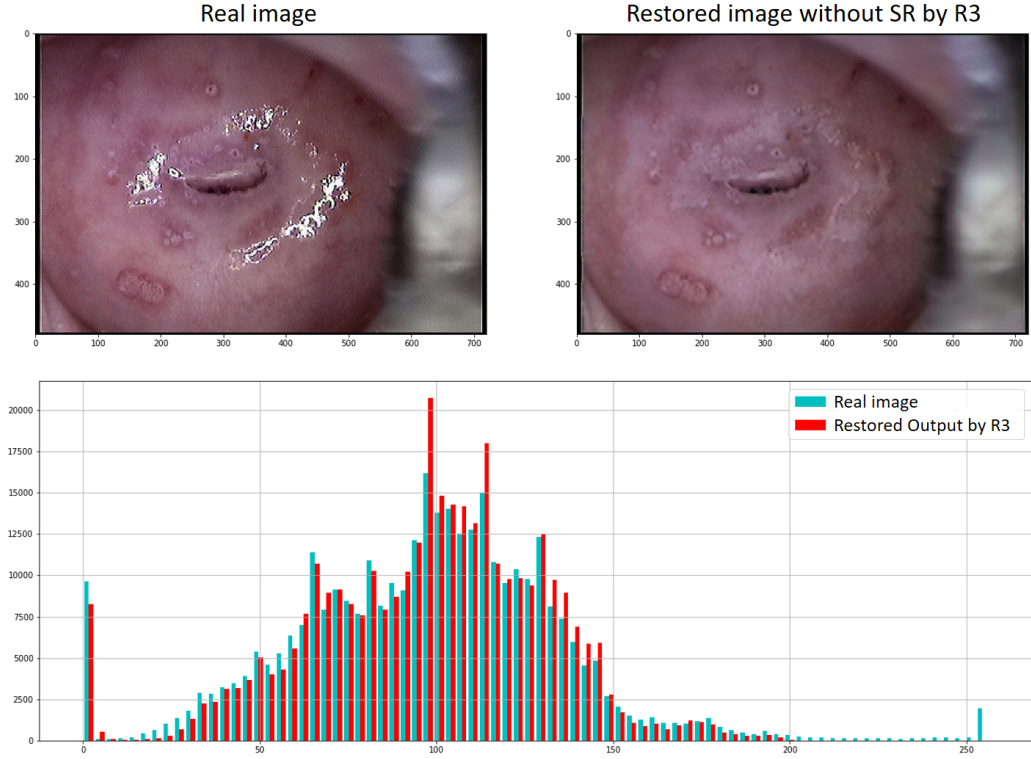

Figure 12: Result of restoring unobserved anatomical cervix portions under the SR regions using the network with the lowest validation error **R3**. Top row, left: real image with SRs; Top row, right: restored image without SRs; Bottom row: histogram of intensities of both images.

## Conclusions

In the present work, a neural network-based strategy for specular reflection elimination in colposcopic images was proposed to restore them successfully. A reformulation of the initial problem was done to perform supervised training since its ground truth is unknown from the beginning. The proposed SRs elimination strategy includes the use of an algorithm for SRs identification in colposcopic images, the training of a set of networks to restore any hidden region of colposcopic images, and the use of the network with the lower validation error to restore any unobserved anatomical cervix portion under the SR regions. A detailed qualitative and quantitative analysis on the performance of the trained networks shown their capability to restore different hidden regions of the colposcopic images. The networks with the lowest validation error restore, on average, the 95% of the pixels in each channel of the images with an error lower than 25 (of a possible maximum of 255).

When using the selected network to reconstruct the cervix portion under the SR regions, the brightness was eliminated in 21 of the 22 evaluated images, whereas the distribution of the color intensities of each channel was reproduced, being similar to the expected. The restorations of the missing anatomical regions under the SRs were evaluated by a medical expert concluding that -qualitatively- the SRs were satisfactorily eliminated and the gynecological elements of interest were conserved, which facilitates the correct clinical evaluation of the patients.

Table 5: Maximum intensity values of the original image  $I$ , of the image  $I'$  resulting from blacking out the pixels selected by the real mask, and of the image  $I_r$  obtained by the network **R3**. Last column indicates when the SRs were removed from the images.

	$Int_{max}^I$	$Int_{max}^{I'}$	$Int_{max}^r$	$Int_{max}^{I'} > Int_{max}^r$
Image 1	255.0	216.7	200.0	Yes
Image 2	255.0	216.7	206.3	Yes
Image 3	255.0	216.7	189.0	Yes
Image 4	255.0	216.3	205.3	Yes
Image 5	255.0	216.0	208.7	Yes
Image 6	255.0	216.0	198.3	Yes
Image 7	255.0	216.0	207.0	Yes
Image 8	255.0	215.3	199.7	Yes
Image 9	255.0	216.0	196.0	Yes
Image 10	248.0	210.3	197.3	Yes
Image 11	253.0	213.3	186.0	No
Image 12	255.0	216.7	202.7	Yes
Image 13	255.0	216.7	197.7	Yes
Image 14	255.0	216.3	204.0	Yes
Image 15	255.0	216.3	192.7	Yes
Image 16	255.0	216.7	208.3	Yes
Image 17	254.0	215.7	198.3	Yes
Image 18	255.0	216.3	204.0	Yes
Image 19	255.0	216.7	197.0	Yes
Image 20	255.0	216.7	179.3	Yes
Image 21	255.0	216.7	209.7	Yes
Image 22	239.7	203.7	212.0	Yes

Figure 13: Effect of the inaccurate SRs detection on the image restoration. From left to right: image of the real test set, input image with detected SR regions bigger than the true ones, and restored image by the network **R3** with distortions in color and structure.

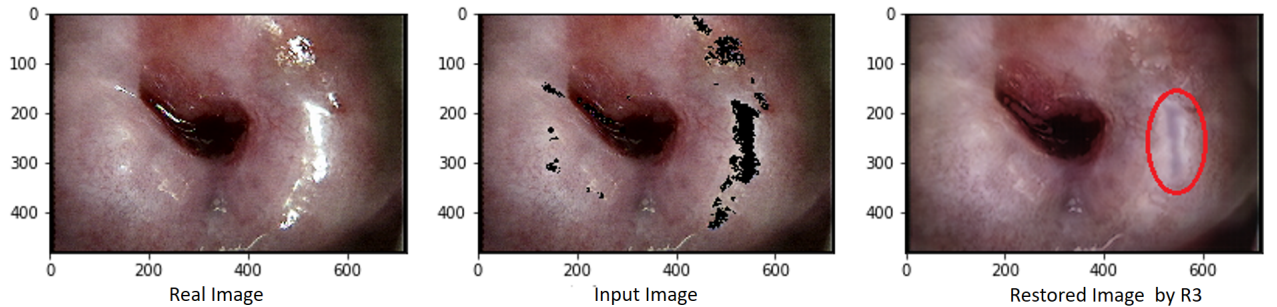

Figure 14: Example of undesired noise appearing in a restored image by **R3**, indicated in the center of the red circle.

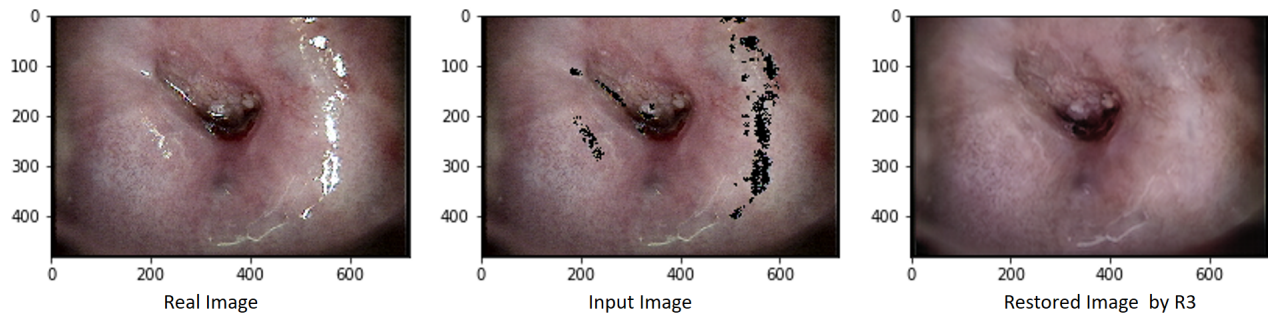

Figure 15: Example of restored image evaluated by the specialist as satisfactory.

## References

- [1] Cuba. Centro Nacional de Información de Ciencias Médicas. Biblioteca Médica Nacional Cáncer Cervicouterino. Estadísticas Mundiales. Factográfico salud. 2019 Dic. Citado 22 junio 2020; 5(12). Disponible en: <http://files.sld.cu/bmn/files/2019/12/factografico-de-salud-diciembre-2019.pdf>.
- [2] Sharib Ali, Felix Zhou, Adam Bailey, Barbara Braden, James East, Xin Lu, and Jens Rittscher. A deep learning framework for quality assessment and restoration in video endoscopy. *arXiv preprint arXiv:1904.07073*, 2019.
- [3] Connelly Barnes, Eli Shechtman, Adam Finkelstein, and Dan B Goldman. Patchmatch: A randomized correspondence algorithm for structural image editing. *ACM Trans. Graph.*, 28(3):24, 2009.
- [4] Abhishek Das, Avijit Kar, and Debasis Bhattacharyya. Elimination of specular reflection and identification of roi: The first step in automated detection of cervical cancer using digital colposcopy. In *2011 IEEE International Conference on Imaging Systems and Techniques*, pages 237–241. IEEE, 2011.
- [5] Danilo Gómez Gómez. Eliminación de zonas especulares en imágenes de colposcopia utilizando factorizaciones matriciales no-negativas. *Tesis de grado, Universidad de La Habana, Cuba*, 2018.
- [6] Ian Goodfellow, Jean Pouget-Abadie, Mehdi Mirza, Bing Xu, David Warde-Farley, Sherjil Ozair, Aaron Courville, and Yoshua Bengio. Generative adversarial nets. In *Advances in neural information processing systems*, pages 2672–2680, 2014.
- [7] Jia-Bin Huang, Sing Bing Kang, Narendra Ahuja, and Johannes Kopf. Image completion using planar structure guidance. *ACM Transactions on graphics (TOG)*, 33(4):1–10, 2014.
- [8] Satoshi Iizuka, Edgar Simo-Serra, and Hiroshi Ishikawa. Globally and locally consistent image completion. *ACM Transactions on Graphics (ToG)*, 36(4):1–14, 2017.
- [9] Holger Lange. Automatic detection of multi-level acetowhite regions in rgb color images of the uterine cervix. In *Medical Imaging 2005: Image Processing*, volume 5747, pages 1004–1017. International Society for Optics and Photonics, 2005.
- [10] Holger Lange. Automatic glare removal in reflectance imagery of the uterine cervix. In *Medical Imaging 2005: Image Processing*, volume 5747, pages 2183–2192. International Society for Optics and Photonics, 2005.
- [11] Thomas M Lehmann and Christoph Palm. Color line search for illuminant estimation in real-world scenes. *JOSA A*, 18(11):2679–2691, 2001.
- [12] Wenjing Li, Jia Gu, Daron Ferris, and Allen Poirson. Automated image analysis of uterine cervical images. In *Medical Imaging 2007: Computer-Aided Diagnosis*, volume 6514, page 65142P. International Society for Optics and Photonics, 2007.

- [13] Othmane Meslouhi, Mustapha Kardouchi, Hakim Allali, Taoufiq Gadi, and Yassir Benkaddour. Automatic detection and inpainting of specular reflections for colposcopic images. *Open Computer Science*, 1(3):341–354, 2011.
- [14] Balamurali Murugesan, S Vijaya Raghavan, Kaushik Sarveswaran, Keerthi Ram, and Mohanasankar Sivaprakasam. Recon-glgan: A global-local context based generative adversarial network for mri reconstruction. In *International Workshop on Machine Learning for Medical Image Reconstruction*, pages 3–15. Springer, 2019.
- [15] Saloney Nazeer and Mahmood I Shafi. Objective perspective in colposcopy. *Best Practice & Research Clinical Obstetrics & Gynaecology*, 25(5):631–640, 2011.
- [16] Razvan Pascanu, Tomas Mikolov, and Yoshua Bengio. On the difficulty of training recurrent neural networks. In *International conference on machine learning*, pages 1310–1318, 2013.
- [17] Deepak Pathak, Philipp Krahenbuhl, Jeff Donahue, Trevor Darrell, and Alexei A Efros. Context encoders: Feature learning by inpainting. In *Proceedings of the IEEE conference on computer vision and pattern recognition*, pages 2536–2544, 2016.
- [18] Alejandro Palmer San Pedro. Eliminación de regiones especulares en imágenes colposcópicas de cuello de útero. *Tesis de grado, Universidad de La Habana, Cuba*, 2015.
- [19] Sylvia C Robles. Introduction to the special issue: Timely detection of cervical cancer. *Bulletin of the Pan American Health Organization (PAHO)*; 30 (4), dec. 1996, 1996.
- [20] Timothy K Shih and Rong-Chi Chang. Digital inpainting-survey and multilayer image inpainting algorithms. In *Third International Conference on Information Technology and Applications (ICITA’05)*, volume 1, pages 15–24. IEEE, 2005.
- [21] Panagiotis-Rikarnto Siavelis, Nefeli Lamprinou, and Emmanouil Z Psarakis. An improved gan semantic image inpainting. In *International Conference on Advanced Concepts for Intelligent Vision Systems*, pages 443–454. Springer, 2020.
- [22] Xiaoxia Wang, Ping Li, DU Yongzhao, Yuchun Lv, and Yinglu Chen. Detection and inpainting of specular reflection in colposcopic images with exemplar-based method. In *2019 IEEE 13th International Conference on Anti-counterfeiting, Security, and Identification (ASID)*, pages 90–94. IEEE, 2019.
- [23] Zhiyun Xue, Sameer Antani, L Rodney Long, Jose Jeronimo, and George R Thoma. Comparative performance analysis of cervix roi extraction and specular reflection removal algorithms for uterine cervix image analysis. In *Medical Imaging 2007: Image Processing*, volume 6512, page 65124I. International Society for Optics and Photonics, 2007.
- [24] Matthew D Zeiler. Adadelata: an adaptive learning rate method. *arXiv preprint arXiv:1212.5701*, 2012.
- [25] Gali Zimmerman-Moreno and Hayit Greenspan. Automatic detection of specular reflections in uterine cervix images. In *Medical Imaging 2006: Image Processing*, volume 6144, page 61446E. International Society for Optics and Photonics, 2006.