

Applications of Deep Learning Techniques for Automated Multiple Sclerosis Detection Using Magnetic Resonance Imaging: A Review

Afshin Shoeibi^{1,*}, Marjane Khodatars², Mahboobeh Jafari³, Parisa Moridian⁴, Mitra Rezaei⁵, Roohallah Alizadehsani⁶, Fahime Khozeimeh⁶, Juan Manuel Gorriz^{7,8}, Jónathan Heras⁹, Maryam Panahiazar¹⁰, Saeid Nahavandi⁶, U. Rajendra Acharya^{11,12,13}

- ¹ Faculty of Electrical Engineering, Biomedical Data Acquisition Lab (BDAL), K. N. Toosi University of Technology, Tehran, Iran.
- ² Faculty of Engineering, Mashhad Branch, Islamic Azad University, Mashhad Iran.
- ³ Electrical and Computer Engineering Faculty, Semnan University, Semnan, Iran.
- ⁴ Faculty of Engineering, Science and Research Branch, Islamic Azad University, Tehran, Iran.
- ⁵ Electrical and Computer Engineering Dept., Tarbiat Modares University, Tehran, Iran.
- ⁶ Institute for Intelligent Systems Research and Innovations (IISRI), Deakin University, Geelong, Australia.
- ⁷ Department of Signal Theory, Networking and Communications, Universidad de Granada, Spain.
- ⁸ Department of Psychiatry, University of Cambridge, UK.
- ⁹ Department of Mathematics and Computer Science, University of La Rioja, La Rioja, Spain.
- ¹⁰ University of California San Francisco, San Francisco, CA, USA.
- ¹¹ Department of Biomedical Engineering, School of Science and Technology, Singapore University of Social Sciences, Singapore.
- ¹² Dept. of Electronics and Computer Engineering, Ngee Ann Polytechnic, Singapore 599489, Singapore.
- ¹³ Department of Bioinformatics and Medical Engineering, Asia University, Taiwan.

* Corresponding Author: afshin.shoeibi@gmail.com

Abstract

Multiple Sclerosis (MS) is a type of brain disease which causes visual, sensory, and motor problems for people with a detrimental effect on the functioning of the nervous system. In order to diagnose MS, multiple screening methods have been proposed so far; among them, magnetic resonance imaging (MRI) has received considerable attention among physicians. MRI modalities provide physicians with fundamental information about the structure and function of the brain, which is crucial for the rapid diagnosis of MS lesions. Diagnosing MS using MRI is time-consuming, tedious, and prone to manual errors. Hence, computer aided diagnosis systems (CADs) based on artificial intelligence (AI) methods have been proposed in recent years for accurate diagnosis of MS using MRI neuroimaging modalities. In the AI field, automated MS diagnosis is being conducted using (i) conventional machine learning and (ii) deep learning (DL) techniques. The conventional machine learning approach is based on feature extraction and selection by trial and error. In DL, these steps are performed by the DL model itself. In this paper, a complete review of automated MS diagnosis methods performed using DL techniques with MRI neuroimaging modalities are discussed. Also, each work is thoroughly reviewed and discussed. Finally, the most important challenges and future directions in the automated MS diagnosis using DL techniques coupled with MRI modalities are presented in detail.

KeyWords: Multiple Sclerosis, Diagnosis, MRI, Neuroimaging, Deep Learning

1. Introduction

Multiple sclerosis (MS) is a chronic autoimmune disease wherein the immune system wrongly targets the central nervous system including the brain and spinal cord [1]. In MS, the nervous system, including the myelin sheath, nerve fibers, and even the cells that produce the myelin, is usually damaged [2]. These injuries go away after few days to few weeks if they are not very severe, but may cause permanent changes in the spinal cord if they are severe [3, 4]. These permanent changes are called sclerosis, and

because these lesions occur in multiple and different areas, the disease is called multiple sclerosis [5, 6]. Due to this disease, the body immune system responds abnormally, causing inflammation and damage to parts of the body [7-8].

Many people around the world suffer from this disease. It is estimated worldwide that the number of people suffering from this disease has increased to 2.3 million from 2013 [9-10]. Figure (1) shows the number of people with MS worldwide [11]. As shown in Figure (1), North America, Europe, and Australia have most of the MS patients [11].

There are four categories in MS: (i) clinically isolated syndrome (CIS) [12-13], (ii) relapsing-remitting MS (RRMS) [14-15], (iii) primary progressive MS (PPMS) [16-17], and (iv) secondary progressive MS (SPMS) [18, 19]. The CIS refers to the first episode of neurological symptoms that lasts at least 24 hours and is caused by inflammation or demyelination of the central nervous system (CNS) [12-13] [20]. CIS can be either mono-focal or multi-focal [12-13] [20]. The RRMS is the most common type of MS disease, characterized by clearly defined attacks, also known as relapses or exacerbations of new or growing neurological symptoms, with intervals of remission in between [14-15], [21]. During remission, all symptoms may disappear, or some of them may continue and become permanent. However, there is no apparent progression of the disease during these periods. RRMS can be active or inactive, worsening or not worsening [14-15], [21-22]. Around 85% of people with MS are initially diagnosed with RRMS type of disease [14-15], [21-22]. PPMS type of MS disease is characterized by worsening of neurological function (i.e., increased disability) since the onset of symptoms, with no early recurrence or recovery [16-17], [23]. PPMS can be described as active or inactive, with or without progression [16-17], [23]. SPMS is followed by an early relapse period. Few people with RRMS eventually switch to SPMS, wherein there is a gradual deterioration of nerve function over time [18-19], [24]. It can be also be characterized as either active or inactive, with or without progression [18-19], [24].

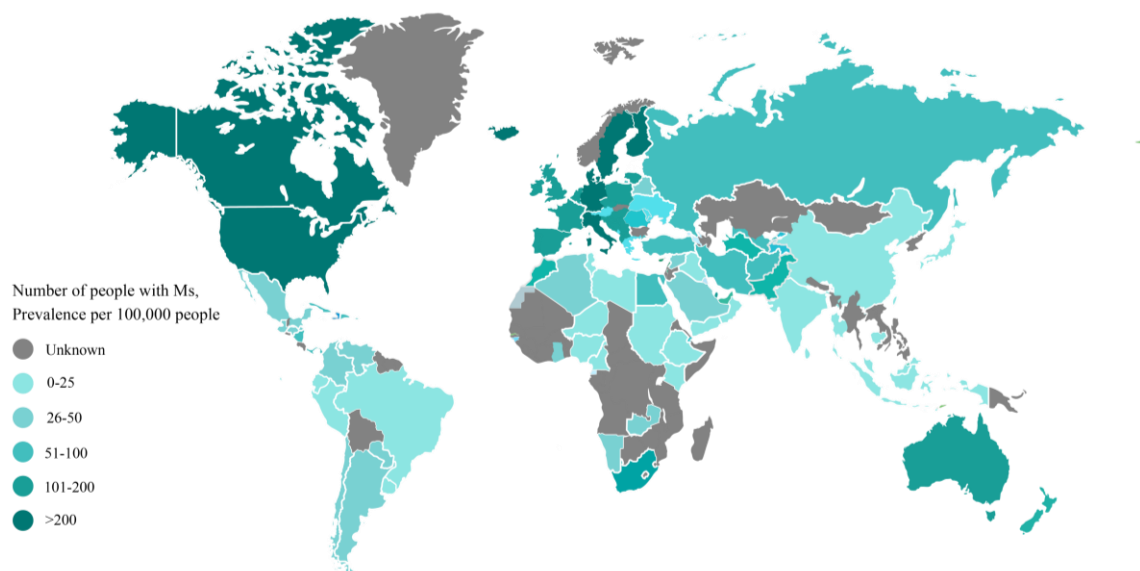

Fig. 1. Number of MS patients worldwide

Common symptoms of MS include fatigue, difficulty in walking, spasticity, weakness, vision problems, dizziness, cognitive changes, emotional changes, depression, and more [25-27]. There are no known causes of MS disease [28-29]. Scientists believe that a combination of environmental and genetic factors play a role in MS [30-31]. Environmental factors such as geography, vitamin D deficiency, obesity, and smoking may have some correlation with MS [32-33].

Unfortunately, there are currently no symptoms, physical findings, or laboratory tests to accurately diagnose MS [34-35]. For this reason, several methods are used to diagnose MS that include reviewing the patient's medical history [36-37], medical imaging techniques such as MRI [38-40], spinal fluid analysis [41-42], and blood tests [43-44]. Currently, MRI modalities are the best non-invasive method used for the diagnosis of MS [45-47]. The myelin sheath, which protects nerve cell fibers, contains fat and repels water. In areas where MS damages myelin sheath, fat is stripped away. As fat is lost, this area keeps more water, and depending on the type of MRI scan, it is seen as a light white spot or lesions [48-49]. Figure (2) shows typical MRI modalities of MS patients obtained using various modalities.

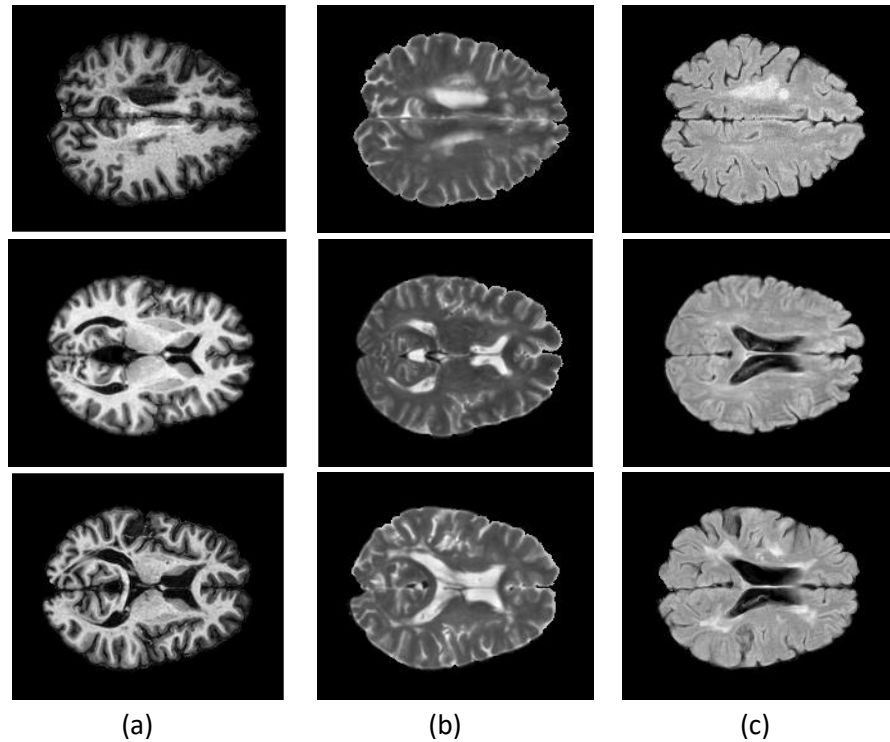

Fig. 2. Typical MRI modalities of MS patient obtained using various modalities

Detecting MS areas on MRI neuroimaging modalities are time-consuming and challenging for physicians. Therefore, researchers are proposing novel methods to accurately identify these areas. Nowadays, AI techniques have emerged as an important tool for various disease diagnoses with the help of physicians [50-54]. AI techniques for medical diagnosis can be mainly split into (i) conventional machine learning methods and (ii) DL techniques [55-58]. DL is one of the latest fields of AI which has gained considerable popularity to diagnose a variety of diseases using medical data [59-61]. This article provides a review of studies conducted on the diagnosis of MS using MRI modalities and DL techniques. DL techniques are used to segment the MS lesions, and to detect MS automatically using MRI modalities. These techniques are discussed in detail in the following sections.

Figure (3) shows the number of papers published in various journals on MS diagnosis using MRI modalities and DL techniques. The keywords "MS", "MRI", "sMRI", "Multiple sclerosis", and "Deep Learning" have been used to search the papers in various scientific databases. Google Scholar has also been used for search. It can be noted from the figure that research into the diagnosis of MS using MRI modalities and DL techniques started in 2016, and most of the papers are published in IEEE journals.

Other sections of the article are given below. In the second section, CADs for MS detection using MRI neuroimaging modalities and DL networks are described. Discussion on the various works done is provided in Section 3. The challenges in the accurate diagnosis of MS using MRI modalities and DL are discussed in Section 4. Finally, conclusions and possible future works are presented in Section 5.

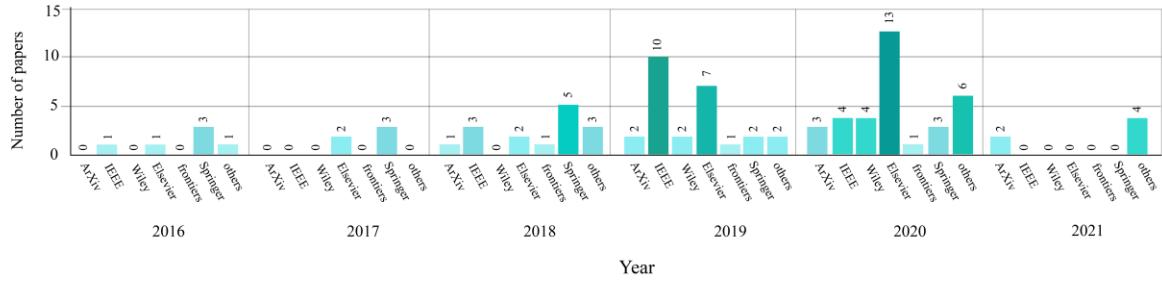

Fig. 3. Number of papers published on MS diagnosis yearly.

2. CADS for MS detection in MRI modalities

Many works have been developed on CADS of various diseases [62-65]. The CADS in medicine can be implemented using conventional machine learning and DL methods [66-68]. A CADS generally includes dataset, preprocessing, feature extraction, feature reduction, model construction, and model evaluation steps [69-70]. The main difference in CADS based on conventional machine learning and DL is in the feature extraction and feature selection steps [71-72]. CADS utilizing conventional machine learning involve feature extraction and feature selection algorithms using trial and error methods, requiring prior knowledge of image processing and AI techniques [73-74]. However, in CADS based on DL, these two steps are performed intelligently by deep layers [75-76]; this is common in DL techniques that are able to automatically learn a useful representation of data to solve a given task. Figure (4) shows the typical CADS block diagram developed using DL to diagnose MS using MRI modalities. First, the datasets available are fed to the MS diagnosis system. Then, a variety preprocessing techniques are performed on MRI modalities. Finally, a robust and accurate DL architecture is obtained to detect the MS automatically.

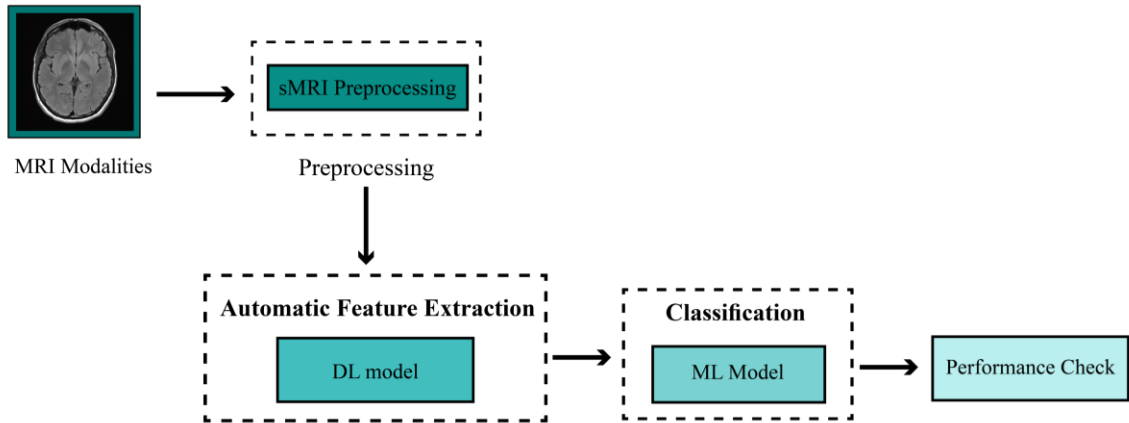

Fig. 4. Block diagram of CAD system using DL architecture for MS detection.

2.1. Datasets

In this section, the most important available datasets used to diagnose MS using MRI neuroimaging modalities are discussed. There are several datasets available for researchers to diagnose MS, including MICCAI 2008 [77], MICCAI 2016 [78], ISBI 2015 [79-80], and eHealth Lab [81]. In the following, the details for available MS datasets based on MRI neuroimaging modalities are presented. Also, a summary information of these datasets are provided in Table (1).

2.1.1. The MICCAI 2008 MS Lesion Segmentation Challenge Dataset

This dataset contains MR images of research subjects from the University of North Carolina (UNC) and Boston Children's Hospital (CHB) [77]. All dataset images were segmented by one CHB expert and 2 UNC experts. The training database has 20 samples, of which 10 CHB samples and 10 UNC

samples were manually segmented from the CHB expert [77]. The test dataset includes 25 samples (15 CHB samples and 10 UNC samples) without any segmentation [77]. In the dataset, all the modalities of T1WI, T2WI, FLAIR, DTI-derived FA, and MD images are presented. Also, several pre-processing steps have been performed on this database. More information is provided in [77].

2.1.2. The MICCAI 2016 MS Lesion Segmentation Challenge Dataset

The 2016 MICCAI dataset includes MR images of 53 people with MS [78]. The images in this dataset were recorded from three different centers in France with four MRI scanners (Siemens, Philips, and GE) and include three 3T magnets and one 1.5T magnet [78]. In this dataset, MR images have also been manually segmented by seven experts [78]. This dataset is divided into training and testing. The training and testing set includes 15 and 38 patients, respectively [78]. Modalities of 3D FLAIR sequence, T1 weighted sequence pre, and post-Gadolinium injection, axial dual PD-T2 weighted sequence are provided for each patient. This challenge provided raw and preprocessed data for each patient [78].

2.1.3. ISBI 2015 Longitudinal MS Lesion Segmentation Challenge Dataset

The ISBI 2015 dataset includes MR images of 19 MS patients with a training and two test packages [79-80]. The training set has five subjects, four subjects with four-time points and one subject with five-time points [79-80]. The test set A consists of 10 subjects, eight of them with four-time points, one with five-time points, and one with six-time points [79-80]. Test set B has four subjects, three with four-time points and two with five-time points. All subjects have T1-w MPRAGE, T2-w & PD-w DSE, and T2-w FLAIR modalities. In this dataset, the original images, as well as the pre-processed images, are available. Also, manual segmentation has been conducted by two experts [79-80].

2.1.4. eHealth Lab

This dataset provides MRI modalities of 38 patients (17 males, 21 females) with a mean age of 34.1 ± 10.5 years with CIS of MS and MRI brain lesions, recorded twice with an interval of 6-12 months and with 1.5 T protocol [81].

Table 1. Details of public datasets available for MS diagnosis

Ref	Dataset	Number of Cases		Modalities	Description	Link
[77]	MICCAI 2008	Train	20	T1WI, T2WI, FLAIR, DTI-derived FA and MD	Preprocessed	https://www.nitrc.org/projects/msseg
		Test	25			
[78]	MICCAI 2016	Train	15	T1-w weighted, T1-w gadolinium enhanced (T1-w Gd), T2-w, T2-FLAIR and PD-w images	Preprocessed	http://www.miccai2016.org/en/
		Test	38			
[79-80]	ISBI 2015	Train	5	T1-w MPRAGE, T2-w & PD-w DSE, T2-w FLAIR	Preprocessed	https://smart-stats-tools.org/lesion-challenge-2015
		Test A	10			
		Test B	4			
[81]	eHealth Lab	38		MRI	--	http://www.medinfo.cs.ucy.ac.cy/index.php/facilities/32-software/218-datasets

2.2. Preprocessing

Diagnosis of brain lesions using MRI modalities are clinically important for the diagnosis of MS. Segmentation and classification of brain lesions from MRI modalities are extremely problematic for physicians and are prone to misdiagnosis. Various factors such as artifacts, intensity heterogeneity, etc. have a destructive effect on the quality of MR image, which often can lead to misdiagnosis of the disease. In the following, the most common preprocessing approaches in MRI neuroimaging modalities for diagnosis of MS are discussed. Expressing these items prevents additional explanations of common preprocessing methods in Table (2).

2.2.1. Denoising

During the MRI recording process, images are usually corrupted by various random noises [82]. Hence, several approaches are utilized to remove noise from MRI modalities. Some of those methods are low-pass filters [83], Fourier filters [84], and wavelets [85].

2.2.2. Inhomogeneity correction

When the magnetic fields of MRI scanner strike the brain tissue, their intensity decline, creating an artifact in the images [82] [86]. This artifact is observed as a low-frequency variation in signal intensity of MRI images and should therefore be modified in the preprocessing step [82] [86]. Two important methods are applied for inhomogeneity correction [82] [86]. The first category is the expectation-maximization (EM) algorithm that models the bias field during the segmentation process [87] and the second category uses image properties [88].

2.2.3. Non-brain Tissue Removal (skull-stripped)

In neuroimaging studies, the regions of interest (ROI) are located in the brain tissue. Therefore, non-brain tissues such as skull, neck, eyes, nose, and mouth are not important and should be eliminated [82] [86]. This enhances the accuracy of CADs for MS detection [82] [86].

2.2.4. Registration

In MRI preprocessing, image registration is a prevalent step used to combine different types of image modalities or sequences (T1- and T2-weighted images of the same subject) or to place images in a standard space such as MNI [82] [86].

2.2.5. Intensity standardization

Typically, MR images acquired with the same protocol do not contain the same intensity among scanners. Even in a scanner with the same settings, in various sessions, the image intensity patterns vary [82] [86]. Intensity standardization techniques in MRI modalities attempt to correct these scanner-dependent intensity variations [82] [86]. The most popular procedures used for intensity standardization in MRI modalities are histogram matching techniques [82] [86].

2.2.6. De-Oblique

The oblique scanning is used to cover the whole brain while avoiding the artifacts caused by air and humidity in the eyes and nose. However, the oblique scanning makes registration of two different MR images challenging. So, a de-oblique preprocessing step should be done before registration [82] [86].

2.2.7. Re-orientation

The direction of the image depends on the settings of image registration process. Differences in direction may lead to misregistration, so all images must have identical directions. Hence, re-orientation techniques are employed [82] [86].

2.2.8. Segmentation

The aim of segmentation is to map the image into a set of meaningful areas containing identical characteristics in terms of intensity, depth, color, or structure [82] [86] [89]. In MRI modalities, the purpose of segmentation is to isolate three types of tissues: white matter (WM), gray matter (GM), and cerebrospinal fluid (CSF) [89].

2.3. Deep Learning Methods used for MS detection

Nowadays, DL techniques are used in various medical fields attracting lot of attention from many researchers [90-93]. One of these areas is the diagnosis of brain diseases such as MS using MRI modalities. Table 2 shows the types of DL networks used in MS diagnostic research using MRI modalities. It can be noted from after table 2, the most popular DL architectures used for MS detection

use convolutional neural networks (CNNs) [94-96], Autoencoders (AEs) [94-96], generative adversarial networks (GANs) [97-99], and CNN-RNN models [100]. CNNs are the first class of DL techniques used in the supervised learning methods category. It can be noted from Table (2), that most of the researchers used various 2D-CNN and 3D-CNN models for segmentation and classification of MRI modalities for MS detection. AEs are a group of DL networks that are based on unsupervised learning. GAN architectures are the recently developed DL models used for the MS diagnosis using MRI modalities. In the following sections, we have briefly discussed these various DL networks that have been used for the diagnosis of MS.

2.3.1. Convolutional Neural Networks

In this section, the most significant CNN architectures used for automatic segmentation and classification of MS using MRI neuroimaging modalities are presented. First, different 2D and 3D CNNs models developed for MS classification are presented. Then, CNN architectures namely U-Net [101] and FCN [102] developed for MS images segmentation are discussed.

1. 2D and 3D-CNNs

CNNs are one of the most popular DL techniques, with a variety of applications, including image segmentation [103-104], image classification [105, 106], and more [107-108]. These networks have a better compatibility with 2D and 3D images due to the reduction of parameter numbers and ability to reuse weights [94-96]. The most important components of a CNN architecture are convolutional, pooling, batch normalization, and fully connected layers [94-96]. By properly selecting layers on CNN, it is possible to learn the spatial and temporal dependencies of an image [94-96]. Figure (5) shows a 2D-CNN architecture for classification of MR images.

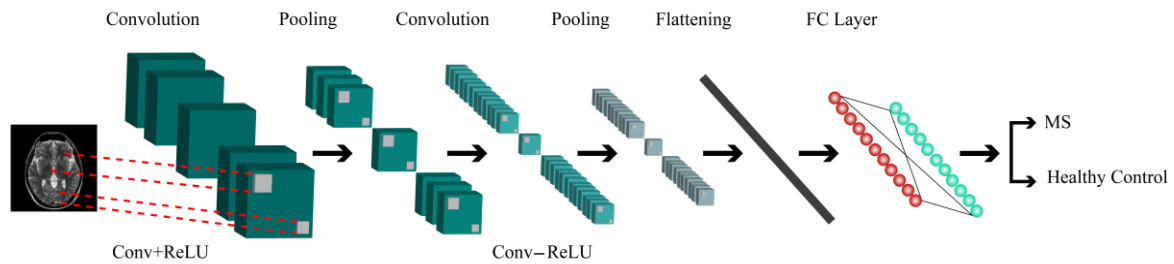

Fig. 5. Block diagram of 2D-CNN used for automated MS detection.

2. Pre-Trained CNN Networks

DL architectures have numerous training parameters; hence, when small datasets are used to train DL networks from scratch, they do not yield good classification results. Therefore, transfer learning with pre-trained models can be used to address these issues. Pre-trained models are first trained on a large dataset, such as ImageNet, and then their classification layer is replaced with a new layer specific for the problem at hand [110-111]. Subsequently, by feeding new data as input to the pre-trained models, their weights are updated, enabling them to classify the data [112]. The most popular pre-trained models for classifying MRI modalities for MS diagnosis include LeNet, AlexNet, GoogleNet, VGGNet, ResNet, etc. [109-112].

3. U-Net

U-Net is a well-known CNN architecture used for image segmentation that was first introduced by Ronneberger et al. [101]. This network possesses two parts: an encoder and a decoder, by which image segmentation operations are carried out [101]. In U-Net, the encoder section consists of several down-sampling and convolutional layers [101]. The decoder section also comprises a number of up-sampling

and convolution layers. In this network, skip connections relations are placed between the corresponding up-sampling and down-sampling layers [101]. Figure (6) shows the general U-Net block diagram used for brain MR images segmentation.

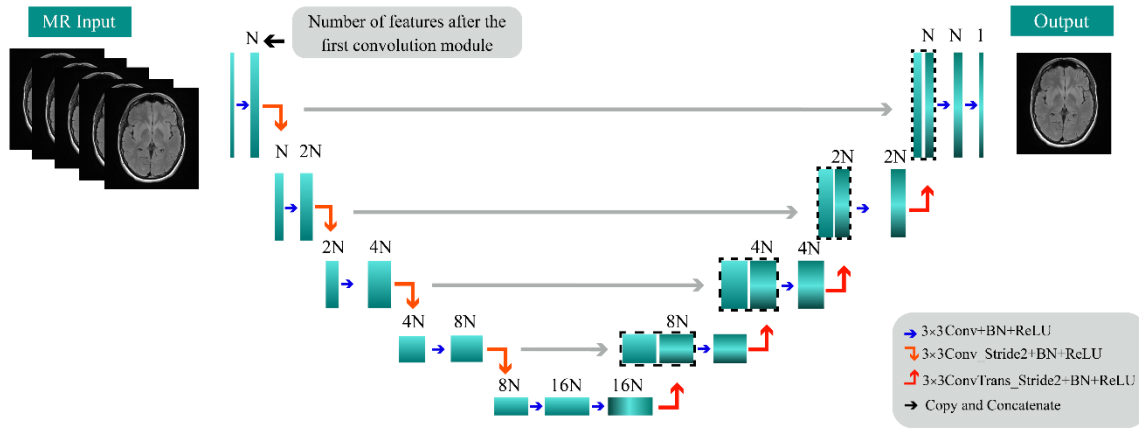

Fig. 6. Block diagram of U-Net used for automated MS detection.

4. FCN Network

This network was introduced by Long et al., which has taken advantage of available CNNs that learn hierarchies of features [102]. In this model, popular networks have transformed entirely convolutional models by replacing FC layers with convolution layers to capture output as a local map. These maps are up-sampled using the introduced method. The deconvolution method is as follows: to simulate up-sampling with size f , backward convolution method with stride size f is employed on the output. These layers are also capable of learning. At the end of the network, there is a 1×1 convolution layer that yields the corresponding pixel label as the output. The exiting stride in the deconvolution stage constraints the output detail quantity of this layer. To address this issue and enhance the quality of results, several skip connections have been added to the network from the lower layers to the end layer [102]. Figure (7) shows the general fully convolutional network (FCN) block diagram used for automated brain MR images segmentation.

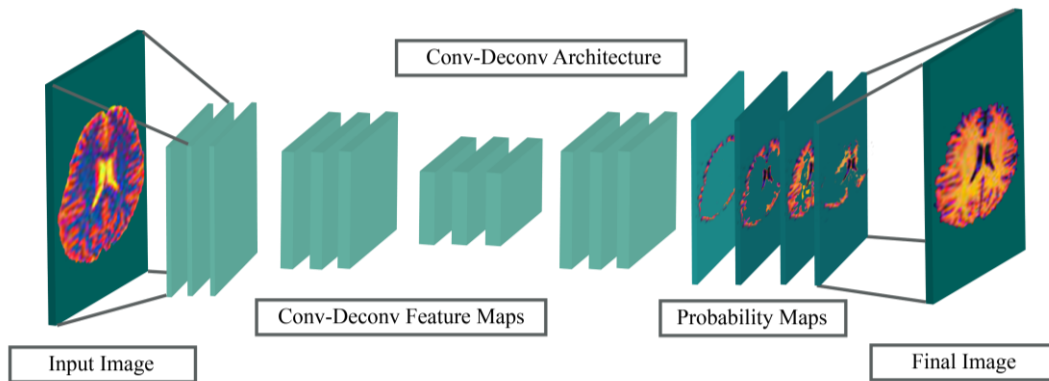

Fig. 7. Block diagram of FCN used for automated MS detection.

5. Generative adversarial network (GAN)

GAN architectures are a novel class of DL models applied to a wide variety of applications in various fields [98-99]. In general, GAN networks consist of two neural networks called the generator, G , and the discriminator, D , [98-99]. The role of generator is to estimate the probability distribution of the original data to generate samples similar to the original data [98-99]. The Discriminator, on the other hand, is trained to determine by likelihood estimation whether the sample is from original data or artificial data generated by the generator [98-99]. The term GAN is used because the generator and

discriminator are trained to compete with each other. In this way, the generator tries to mislead the discriminator, whereas the discriminator attempts to identify better-generated samples [98-99]. Figure (8) displays a GAN model used for the brain MR images classification.

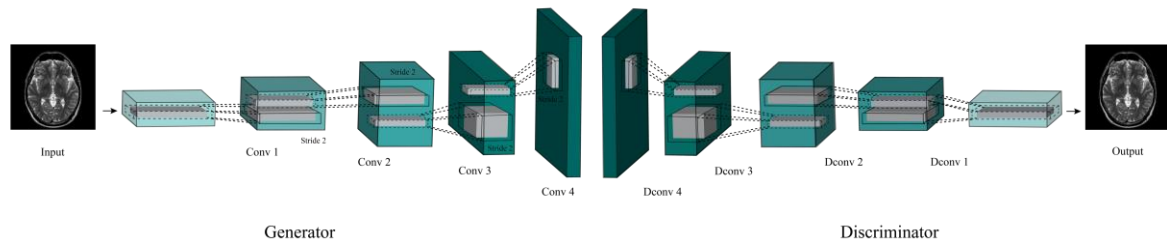

Fig. 8. Block diagram of GAN used for automated MS detection.

2.3.2. Autoencoder

Autoencoders (AEs) are a particular type of DL network aimed to find a low-dimensional representation of input data [95-96]. These models consist of two parts, an encoder and a decoder. The encoder compresses high-dimensional input data into lower-dimensional displays, known as latent space or bottleneck representation [95, 96]. The decoder returns the data to the original dimensions of the input. Denoising AE, Sparse AE, and Stacked AE are the most significant types of AE [95, 96].

2.3.3. CNN-RNN

Hybrid CNN-RNN architecture has become popular among AI professionals. This is due to the ability of CNN networks to learn spatial features and the ability of Recurrent Neural Network (RNN) architectures to learn temporal features [100]. In CNN-RNN architectures, data is often first fed to the CNN network input, and after passing through several layers of convolution, feature maps that are the output of the CNN network are applied to an RNN network [100]. The results reveal that adopting hybrid models such as CNN-RNN has been extremely successful in increasing the accuracy of CADs in brain disease diagnosis. Figure (9) shows the CNN-RNN architecture for MR images classification.

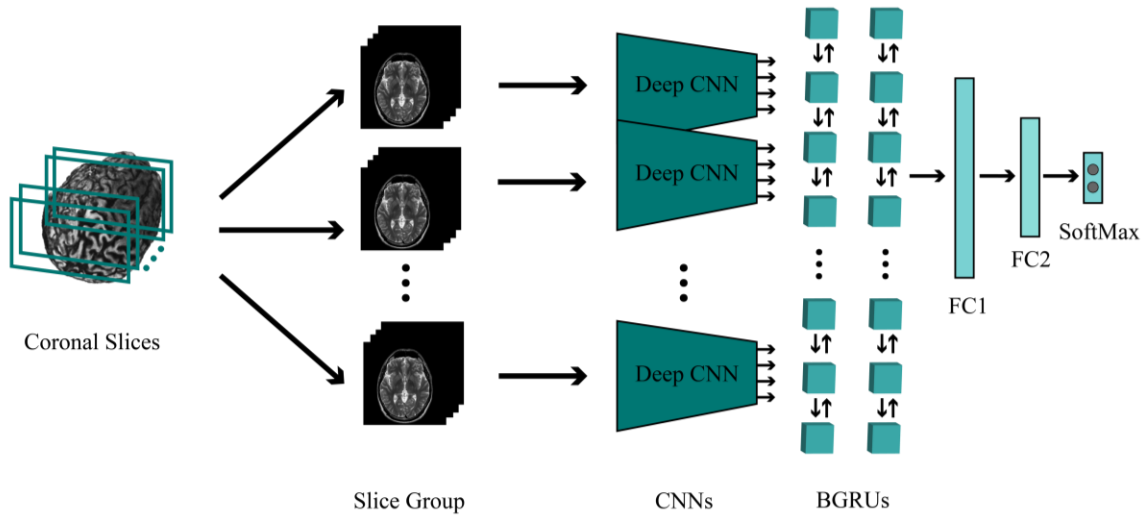

Fig. 9. Block diagram of CNN-RNN used for automated MS detection.

Table 2. Summary of CADs developed for MS using MRI neuroimaging modalities and DL methods.

Ref	Application	Dataset	Modalities	Number of Cases	Preprocessing Toolbox	Other Preprocessing	DNN	Details of DNN Layers	Classifier	Toolbox	K Fold	Performance Criteria (%)
Gessert [113]	Segmentation	University Hospital of Zurich, Switzerland	MRI	44 MS	--	--	Enc-convGRU-Dec	2 Conv + 12 ResBlock + 3 Conv Down + 3 Conv Up + 4 convGRU	--	--	--	DSC=64 LTPr=84
Vincent [114]	Segmentation	Clinical	MRI	642 MS	--	--	FiLMed-Unet	NA	--	PyTorch	--	DSC=72
Finck [115]	Produce synthDIR	Clinical	MRI	100 MS	--	--	DiamondGAN	2 Generators, 2 Discriminators	2 Neuroradiologists	--	--	Detection Rate=31.4 CNR=22
Sepahvand [116]	Segmentation and Detection	Clinical	MRI	886 MS	--	--	NE SubNet	17 Conv + 7 BN + 3 Max Pooling + 3 De-Conv + 4 Concatenation	Sigmoid	--	5	Sen=97.74 Spe=69.26 AUC=90.83
Narayana [117]	Classification	Clinical	MRI	1008 MS	--	Data Augmentation (DA)	VGG16+FCN	Modified Architecture + 3 FC	Sigmoid	Keras, TensorFlow	5	Acc=70 Sen=72 Spe=70
Aslani [118]	Segmentation	Clinical	MRI	117 MS	FSL	--	Traditional Encoder-Decoder Network with Regularization Network	Encoder Network + Decoder Network + Regularization Network	Softmax	Keras, TensorFlow	5	DSC=50
Coronado [119]	Segmentation and Detection	CombiRx	MRI	1006 MS	--	MRIAP Pipeline	3D U-Net	5 Conv + 4 Context Modules + 3 Up Sampling Modules + 2 Localization Modules + 2 Segmentation + 3 Strides + 3 De-Conv + 1 Upscaling	Softmax	--	--	DSC=77
Narayana [120]	Segmentation	CombiRx	MRI	1008 MS	--	MRIAP Pipeline	Multiclass U-net	18 Conv + 4 Max Pooling + 4 De-Conv and Up Sampling + 4 Copy and Concatenation	Softmax	Keras, TensorFlow	--	GM-DSC=94 WM-DSC=94 CSF-DSC=96 Lesion-DSC=86
McKinley [121]	Lesion Quantification	Bern Zurich	MRI	26 MS 8 MS	FreeSurfer	--	DeepSCAN	2 Conv Blocks + 1 Max Pooling block +	--	NA	--	Acc=85 AUC=99.9

		Munich		--				4 Dilated Dense Blocks + 1 Up Sampling				
Ackaouy [122]	Segmentation	MICCAI 2016	MRI	53 Images of MS Patients	--	--	Seg-JDOT	6 Conv + 5 Context Modules + 4 Up Sampling + 3 Localization Modules	Softmax	Keras	--	--
Rosa [123]	Segmentation and Detection	Clinical	MRI	60 MS	--	DA	Multi-task 3D U-Net + ICD	9 Conv + 2 Max Pooling + 2 Up Sampling + 3 Concatenation	--	TensorFlow	6	Acc=86
Rosa [124]	Segmentation	Basel University Hospital	MRI	54 MS	NiftyNet	DA	3D U-Net	7 Conv + 2 Max Pooling + 2 De-Conv + 2 Concatenation	--	TensorFlow	6	Detection Rate=76 DSC=60
		Lausanne University Hospital		36 MS								
Wei [125]	Predicting PET-Derived Myelin Content from Multi Sequence MRI	Clinical	MRI and PET Scan	18 MS, 10 Healthy	FSL, FreeSurfer	DA, Lesion-Filling Procedure	Conditional Flexible Self-Attention GAN (two CF-SAGAN used as Sketcher and Refiner)	Generator: 2 Conv + 4 ResDown Blocks + 2 Flexible Self-Attention + 4 ResUp Blocks + 4 Long Connections Discriminator: Conv + 4 ResDown Blocks + 1 Flexible Self-Attention + 1 Dense	Sigmoid	TensorFlow	3	DSC= 91
Narayana [126]	Segmentation	CombiRx	MRI	1008 MS	--	MRIAP Pipeline, DA	2D U-net	16 Conv + 4 Max Pooling + 4 De-Conv and Up Sampling + 4 Copy and Concatenation	Softmax	Keras, TensorFlow	--	DSC= 90 TPR= 81 FPR= 28
Roca [127]	Predict EDSS Score of MS Patients	OFSEP Cohort	MRI	DS1: 480	--	DA	3D-CNN	6 Conv + 3 BN + 3 Max Pooling + 2 Dense	Linear Activation	TensorFlow.	--	MSE=3
				DS2: 491								
				DS3: 475								
Maggi [128]	CVS Assessment in White Matter MS Lesions	Multicenter Cohort	MRI	42 MS, 33 MS Mimics, 5 Uncertain Diagnosis	--	DA	CVSnet	3 Conv + 3 Max Pooling + 3 Dropout + FC	Softmax	Keras, TensorFlow	10	Lesion-Wise Median Balanced Acc=81 Subject-Wise Balanced Acc= 89

Nair [129]	Uncertainty Estimates	Clinical	MRI	1064 MS	--	--	3D-CNN	12 Conv + 4 De-Conv + 4 Dropout +4 Skip Connection	Sigmoid	--	--	--
Vang [130]	Segmentation	Clinical	MRI	261 patients	LST	--	Synergy-Net	Fusing U-Net and Mask R-CNN and RPN Sub-Networks	--	NA	--	DSC=61.52 Prec=42.27 Sen=59.11
		ISBI 2015		5 patients								
Andermatt [131]	Segmentation	ISBI 2015	MRI	20 MS	--	DA	MD-GRU	--	Softmax	--	--	DSC= 62.85 HD= 32.60 AVD= 1.83
Brown [132]	Segmentation and Calibration	CPDDS	MRI	256 Participants	--	--	3D-CNN	6 Conv + 4 De-Conv and Up Sampling + 4 Concatenation	Softmax	Theano	--	Mean J=74
Barquero [133]	Classification of rim+/rim-Lesions	Clinical	MRI	124 MS	FreeSurfer, FSL	Different Methods, DA	RimNet (two parallel CNNs inspired by VGGNet)	12 Conv + 6 Max Pooling + 3 BN + 3 FC	--	NA	4	Acc= 93.8 Sen= 75.8 Spe= 95.1 F1-S= 62.3
Essa [134]	Segmentation	MICCAI 2008	MRI	45 scans	--	3D Patches Extraction	2 Parallel R-CNN	6 Conv + 3 Polling + 2 FC + Softmax	ANFIS	--	--	Sen=61.8
Ulloa [135]	Segmentation	ISBI 2015	MRI	19 MS	--	ICBM452 Atlas, Patch Extraction, DA	V-Net CNN architecture	3 Conv + 3 Max Pooling + 2 FC + 5 Dropout	Sigmoid	Keras, TensorFlow	5	DSC=68.77
Krüger [136]	Segmentation	Different Dataset	MRI	Different Number of Cases	SPM, LST	DA	Fully 3D Convolutional Encoder-Decoder Architecture	37 Conv + 5 Up Sampling and Conv + 9 Concatenation + 12 Element Wise Sum + 3 Segmentation + 2 Up Scale	--	NA	--	Sen=60 DSC=45
Salem [137]	Segmentation	VH dataset	MRI	60 MS	ROBEX, ITK, Nifty Reg	3D Patch Extraction	FCNN	3D Registration Architecture + 3D Segmentation Architecture	--	Keras, TensorFlow	--	DSCs=55 DSCd=83
Shaul [138]	Subsampled Brain MRI Reconstruction	ISBI 2015	MRI	80 MS	--	Inverse Orthonormal 2D FT	GAN	2 Generator (2 U-Nets), 1 Discriminator	Sigmoid	--	--	PSNR=28.26 SSIM=90 DSC=90.4
Tripathi [139]	Denoising Of MRI Scans.	University of Syprus Dataset	MRI	--	--	--	CNN-DMRI	3 Conv + 2 Down Sampling + 4 Residual Blocks + 2 De-Conv	--	TensorFlow	--	PSNR= 38.51 SSIM=97
Ye [140]	Classification	Clinical	MRI	38 MS	--	DTI and DBSI Analyses	DNN	10 Hidden FC + 10 BN	Softmax	MATLAB, TensorFlow	--	Acc= 93.4 Sen= 99.1 Spe= 97.3

												F1-Score= 97.3 AUC=99.8
Abolvardi [141]	Registration Based Data Augmentation	Longitudinal MS lesion Dataset	MRI	19 MS	--	--	3D U-Net	19 Conv + 4 Max Pooling + 4 Up Sampling and Conv + 4 Copy and Crop	--	--	5	DSC=61.4
Falvo [142]	Accelerating MRI	Public Dataset	MRI	30 MS	--	--	Multimodal Dense U-Net (MDU)	11 Conv + 3 Pooling + 1 Merge and Conv + 2 De-Conv + 6 Dense Blocks + 3 Copy and Concatenation	--	MATLAB, Keras	--	Acc=97
Ghosal [143]	Segmentation	MICCAI 2016	MRI	15 MS	--	--	light-weighted U-net	10 Conv + 8 BN + 4 Max Pooling + 4 Up Sampling	Sigmoid	Keras, TensorFlow	5	Acc=96.79 Sen=65 Spe=86 DSC=76
Kumar [144]	Segmentation	MICCAI 2016	MRI	15 MS	--	DA	Modified Dense U-Net	6 Dense Blocks + 3 Max Pooling + 5 Conv + 3 Up Sampling + 3 Concatenation	Softmax	Keras	5	DSC=86.6 Sen=85.6
Sujit [145]	Automatically Evaluate the Quality of Multicenter Structural Brain MRI Images	ABIDE	MRI	1112 Subjects	SPM	DA	Ensemble DL Model	3 Cascaded Networks (Each Cascaded Network Consists of a DCNN Followed by a Fully Connected Network	Averaging the Quality Scores	Keras, TensorFlow	--	Acc=84 Sen=77 Spe=85 AUC=90
		CombiRx		110 MS								
Kats [146]	Segmentation	ISBI 2015	MRI	19 MS	--	Soft Labeled Mask	2D U-net based FCNN	6 Conv + 2 Max Pooling + 2 Dropout + 2 De-Conv + 2 Concatenation	Sigmoid	--	5	DSC=57.8 Prec=83.8 Recall=46.6
Feng [147]	Segmentation	ISBI 2015	MRI	19 MS	--	Different Methods	3D U-Net	15 Conv + 14 BN + 3 Max Pooling + 3 De-Conv and Up Sampling + 3 Copy and Crop	--	--	--	DSC=68.4
Hou [148]	Segmentation	ISBI 2015	MRI	19 MS	--	DA	Cross Attention Densely-Connected	3 Cross Attention Block + 12 Conv + 3 Down Sampling + 3 Up Sampling + 8 Concatenation	3 Softmax	Keras, TensorFlow	--	DSC=64.3 LFPR=10.5 LTPR=441

							Network (CA-DCN)					
Marzullo [149]	EDSS Estimation	Clinical	MRI	83 MS	--	Brain Structural Connectivity Generation	CNN	2 Conv + 2 Max Pooling + 2 Dropout + 2 BN + 2 FC	Linear	--	5	RMSE= 0.09
Ulloa [150]	Segmentation	ISBI 2015	MRI	19 MS	--	Circular Non-Uniform Sampling Patch, DA	Single-View Multi-Channel (SVMC)	3 Conv + 3 Max Pooling + 4 Dropout + 1 FC	Softmax	Keras, TensorFlow	5	DSC=67.10
Zhang [151]	Segmentation	Clinical	MRI	43 MS	FSL	--	Recurrent Slice-Wise Attention Network (RSANet)	3D U-Net Backbone with RSA Blocks	--	PyTorch	--	Sample avg. dice= 66.011 Voxel avg. dice= 71.054 Sample avg. IoU= 50.917 Voxel avg. IoU= 55.201
Sepahvand [152]	Future Disease Activity Prediction	Clinical	MRI	1068 MS	--	--	3D CNN	10 Conv + 4 Max Pooling + 4 BN + 4 Dropout + 2 FC	Sigmoid	--	--	Acc=80.21 Sen=80.11 Spe=79.16 Prec=91.82
	Segmentation						Modified U-net	17 Conv + 7 BN + Dropout + 3 Max Pooling + 3 De-Conv + 3 Concatenation				
Rosa [153]	Segmentation	Clinical	MRI	105 MS	FSL	Manual Segmentation, LeMan-PV	cascade of two 3D patch-wise CNNs	4 Conv + 2 Max Pooling + 4 BN + 1 FC + 1 Dropout	Softmax	NA	--	DSC=60 VD=40
Siar [154]	Diagnosing and Classification	Clinical	MRI	791 HC, and 320 MS	--	--	CNN	25 Layers	Softmax	--	--	Acc=96.88 Sen=94.64 Spe=100
Aslani [155]	Segmentation	ISBI 2015	MRI	19 MS	--	DA	2D-CNN	ResNet50 + UFF Blocks	--	Keras	--	DSC=69.80
SALEM [156]	Generating Synthetic MS Lesions	Clinical	MRI	65 MS 15 HC	Nifty Reg Tools, ROBEX Tool, ITK Library,	WMH Mask and the Intensity Level Masks, WMH FILLING, DA	Encoder-Decoder U-NET	2 Encoders and 2 Decoders	--	Python, Keras, TensorFlow	--	DSC=63 Sen=55 Pre=79
		ISBI 2015		19 MS			Cascaded 3D CNNs	Cascade of 2 Identical CNNs				
Narayana [157]	Tissue Classification	CombiRx	MRI	1008 MS	MRIAP	DA	Multi-Class U-Net	18 Conv + 4 Max Pooling + 3 De-Conv and Up Sampling + 4	--	Keras, TensorFlow	--	WM-DSC=94 GM-DSC=94 CSF-DSC=97

								Copy and Concatenation				Lesion-DSC=85
Eitel [158]	Harnessing Spatial MRI Normalization	Clinical	MRI	76 MS 71 HC	--	DA	2D-CNN	5 Conv + 5 BN + PIF	--	--	--	Acc=80.92
Afzal [159]	Classification	John Hunter Hospital's Dataset	MRI	21 patients	--	DA	CNN	2 Conv + 2 Max Pooling + 1 FC	Multinomial LR	Keras	--	Acc=100
Hu [160]	Lesion Segmentation	ISBI 2015	MRI	19 MS	--	Data Enhancement	3D attention context U-Net (ACU-Net)	2 Conv + 5 3D Context Guided Modules + 2 3D Spatial Attention Blocks + 3 De-Conv + 3 Channel-Wise Concatenation	Softmax	Keras, TensorFlow	--	DSC= 63.45 PPV= 86.82 LTPR= 47.87 LFPR= 12.99
Yoo [161]	Distinguishing NMOSD from MS	Clinical	MRI, DWI	82 NMOSD, 52 MS	--	--	Hierarchical Multimodal Fusion (HMF) Model	3 Conv + 3 Max Pooling + 6 FC + 3 RBM + 2 mf-fc + 1 hf-fc + 6 Dropout	Logistic Regression	--	7	Acc= 81.3 Sen= 85.3 Spe= 75 AUC= 80.1
Tousignant [162]	Prediction of Disability Progression of MS Patients	Clinical	MRI	465 MS	--	2 Lesion Masks	3D-CNN	3 Consecutive Conv Blocks + 2 FC + 5 Dropout	Sigmoid.	--	4	AUC=70.1
Yoo [163]	Predicting Future Disease Activity in Patients with Early Symptoms Of MS	Clinical	MRI	140 Subjects	--	DA	3D-CNN	3 Conv + 3 Max Pooling +2 FC + 2 Dropout	Logistic Regression	Theano, cuDNN	7	Acc=72.9 Sen=78.6 Spe=65.1 AUC=71.8
Gabr [164]	Brain and Lesion Segmentation	CombiRx	MRI	1008 MS	--	MRIAP Pipeline, DA	Multiclass U-net FCNN	18 Conv + 4 Max Pooling + 4 De-Conv and Up Sampling + 4 Copy and Concatenation	--	Keras, TensorFlow	--	WM-DSC=95 GM-DSC=96 CSF-DSC=99 T2 lesions-DSC=82
Birenbaum [165]	Lesion Segmentation	ISBI 2015	MRI	19 MS	--	Candidate Extraction, DA	4 CNN Models	V-Net	NA	Keras, Theano	5	DSC=62.7
								L-Net				
								Multi-View Longitudinal CNN				
								Multi-View CNN				

Karaca [166]	Classification of MS Subgroups	Clinical	MRI	120 MS	--	Lesion Diameter Data	SSAE	2 Autoencoders	Softmax	MATLAB	10	Acc=99.78
Fenneteau [167]	Lesions Segmentation	Different Datasets	MRI	Different Cases	FSL	Patch Extraction	3D-CNN	--	--	NA	--	DSC=67.63 Sen=61.47 Pre=79.30
Kazancli [168]	Lesion Segmentation and Classification	Clinical	MRI	59 MS	FreeSurfer	Patch Extraction	Two 3D-CNNs in a Cascade Fashion	2 Conv + 2 Average Pooling + 2 BN + 1 FC + 1 Dropout	Softmax	TensorFlow	--	DSC=57.5
Gros [169]	Segmentation of The Spinal Cord and Lesions	Clinical	MRI	459 HC, 471 MS, 112 With Other Spinal Pathologies	FSL	Manual Segmentation	Sequence of Two CNNs	First CNN with 2D Dilated Convolutions, Second CNN with 3D Convolutions	--	Keras, TensorFlow	--	MSE=1
												DSC=94.6
												DSC=60.4
Gessert [170]	Lesion Segmentation	Clinical	MRI	89 MS	--	Lesions Extraction	Attention-Guided Two-Path CNNs	2 Conv In + 21 ResBlocks + 6 Conv Down + 3 Conv Up + Fusion Block + Conv Out	--	--	3	LFPR=26.4 LTPR=74.2 DSC=62.2
				33 MS								
McKinley [171]	Lesion Segmentation	Insel90	MRI	90 Datasets	Freesurfer, FSL	Manual Segmentation Weak Label	DeepSCAN	Cascade of two CNNs	Softmax	--	--	DSC=59 Sen=50 Pre=68
		Insel32		32 MS								
Roy [172]	Lesion Segmentation	ISBI 2015	MRI	19 MS	--	--	2D-CNN	15 Conv	--	TensorFlow, Keras	--	DSC=52.43
		Clinical		128 MS								
Valverde [173]	Lesion Segmentation	MICCAI 2008	MRI	60 patients	FSL	--	3D-CNN	4 Conv + 2 Max-Pooling + 4 BN + 3 FC + 3 Dropout	Softmax	Keras, TensorFlow	--	DSC= 63 SEN= 55 Pre= 79 Score= 91.33
		MICCAI 2016										
		ISBI 2015										
		Clinical										
Brosch [174]	Lesion Segmentation	MICCAI 2008	MRI	43 MS	FSL	ground truth segmentations via semiautomatic 2D region-growing technique	Convolutional Encoder Network with Shortcut Connections (CEN-s)	2 Conv + 1 Average Pooling + 2 De-Conv + 1 UnPooling	--	--	--	DSC= 63.83 LTPR= 62.49 LFPR= 36.10 VD= 32.89
		ISBI 2015		21 MS								
		clinical		195 MS								
Valverde [175]		MICCAI 2008	MRI	45 MS	FSL, SPM				Softmax	Theano	--	VD=40.8 TPR=68.7

	White Matter Lesion Segmentation	Clinical		60 MS		Patch Extraction, DA	Cascade of two 3D Patch-Wise CNNs	2 Conv + 2 Max Pooling + 2 BN + 1 FC + 1 Dropout				FPR=46
Zhang [176]	MS Identification	eHealth Laboratory and Private Data	MRI	38 MS 26 HC	--	HS, DA	3D-CNN	7 Conv + 7 Pooling + 3 FC + 3 Dropout	Softmax	--	--	Acc=98.23 Sen=98.22 Spe=98.24
Yoo [177]	Distinguish Between MS Patients and HC	Clinical	MRI	55 MS 44 HC	FSL	Lesion Masks, Patch Extraction	Multimodal Deep Learning Network	2 DBNs	RF	--	11	Acc= 87.9 Sen=87.3 Spe=88.6
Yoo [178]	Predicting Conversion to MS from CIS	Clinical	MRI	140 Subjects	--	DA	3D-CNN	3 Conv + 3 Max Pooling + 2 FC + 2 Dropout	LR	Theano	7	Acc=75 Sen=78.7 Spe=70.4
Birenbaum [179]	Lesion Segmentation	ISBI 2015	MRI	19 MS	--	Lesion Extraction, DA	4 CNN Models	V-Net	Softmax	Keras, Theano	5	Score=91.267 DSC=62.7
								L-Net				
								Multi-View CNN				
								Multi-View Longitudinal CNN				
Zhang [180]	Lesion Segmentation	Clinical	MRI	69 MS	FSL	DA, Pseudo 3D Slice Extraction	MS-GAN	Multimodal Encoder-Decoder Generator + Multiple Discriminators	--	PyTorch	--	DSC=67.2 Recall=69.2 Prec=72.4
Wang [181]	MS Identification	eHealth Laboratory and Private Data	MRI	38 MS 26 HC	--	HS, DA	CNN	11 Conv + 11 BN + 4 Pooling + 3 FC + 2 Dropout	Softmax	--	--	Acc=98.77 Sen=98.77 Spe=98.76
Wei [182]	Predicting PET-Derived Demyelination from Multimodal MRI	Clinical	MRI, PET	18 MS 10 HC	FSL	ROIs Extraction,	Sketcher-Refiner GANs	2 cGANs named Sketcher and Refiner	Softmax	Keras, Theano	3	MSE=0.0083 PSNR=30.044
Dewey [183]	Contrast Harmonization Across Scanner Changes	Clinical	MRI	10 MS 2 HC 45 MS	--	Super-Resolved and Anti-Aliased, Gain-Correction	DeepHarmony	10 Conv + 8 Strided Conv + 17 BN + 5 Concatenation	--	Keras, TensorFlow	6	--
Aslani [184]	Lesion Segmentation	NRU Dataset	MRI	37 MS	FSL	Decomposing 3D Data Into 2D Images	2D-CNN	3 Parallel ResNet50s + 5 MMFF Blocks +	Softmax	Keras, TensorFlow	4	DSC= 66.55

								4 MSFU Blocks + MPR Block				
Wei [185]	Predict The PET-Derived Myelin Content Map from a Combination of MRI Modalities	Clinical	MRI, PET	18 MS 10 HC	--	ROIs Extraction	Sketcher-Refiner GANs	2 cGANs named Sketcher and Refiner	Softmax	Keras	3	--
Marzullo [186]	Classification into 4 Clinical Profiles	Clinical	MRI, DTI	90 MS (12 CIS, 30 RRMS, 28 SPMS, 20 PPMS) 24 HC	--	Brain Structural Connectivity Graph, Graph Local Features	Graph Convolutional Neural Network (GCNN)	1 Graph Conv + FC + Dropout	Softmax	--	3	Pre=92 Recall=92 F1-S=92
Dai [187]	Compressed Sensing MRI	eHealth Laboratory	MRI	500 Images	--	3 Sampling Masks	MDN	Cascading 2 Basic Blocks (Dilated Convolutions, Global and Local Residual Learnings, Concatenation Layers)	--	Caffe, MATLAB	--	PSNR= 38.73 SSIM=98.6
Eitel [188]	Classification	Clinical	MRI	76 MS 71 HC	FSL	DA	3D-CNN	4 Conv + 4 Max-Pooling + 4 Dropout	Sigmoid	Keras, TensorFlow	--	Acc=87.04 AUC=96.08
HASHEMI [189]	Data Imbalance	MICCAI 2016	MRI	53 MS	--	Patch Extraction	FC-DenseNet	5 Conv + 3 BN + 11 DenseBlocks + 5 Transition Down + 5 Transition Up + 1 De-Conv + 5 Concatenation	Sigmoid	--	5	DSC=69.9
		ISBI 2015		19 MS								DSC=65.74
Alijamaat [190]	Identification	eHealth Laboratory	MRI	38 MS 20 HC	--	DA, Histogram Stretching, DWT	2D-CNN	15 Conv + 1 Average Pooling + 1 FC + Dropout	Sigmoid	Keras, TensorFlow	--	Acc=99.05 Sen=99.14 Spe=98.89 Prec=98.43
McKinley [191]	Lesion Segmentation	MICCAI 2016	MRI	53 MS	--	Lesion Mask	Nabla-Net	17 Conv + 16 BN + 3 Max Pooling + 3UnPooling + Concatenation	Sigmoid	Keras, Theano	--	--
Valverde [192]	Lesion Detection and Segmentation	MICCAI 2016	MRI	53 MS	--	3D Patch Extraction	3D-CNN	2 Conv + 2 Pooling + 1 Dropout + 1 FC	Softmax	Theano	--	--

Calimeri [193]	Classification of MS into 4 Clinical Profiles CIS, RR, SP, PP	Clinical	MRI	90 MS	--	Brain Structural Connectivity Graph	Neural Network	Vertex Sequential Fully Connected (vs-FC) + the Graph Sequential Fully Connected (gs-FC) + Dropout	Softmax	--	10	Prec=82 Recall=79 F1-Score=80
Sander [194]	Brainstem Segmentation	Clinical	MRI	Different Number of Cases	--	DA	MD-GRU	--	--	--	--	DSC=98
Shrwan [223]	Classification	Clinical	MRI	38 MS	--	--	2D-CNN	3 Conv + 3 BN + 3 Max Pooling + 2 FC	Softmax	MATLAB R2020a	--	Acc=99.55 Pre=99.15 Recall=99.15 F1-S= 99.15
Hagiwara [224]	Improving the Quality of Synthetic FLAIR Images	Clinical	MRI	40 MS	SyMRI Software, FSL		Conditional GAN	Generator: 2 Parallel Fully Connected Neural Network Streamlines Discriminator: Similar to The Structure Of U-Net	Sigmoid	Python, Chainer	--	PSNR= 35.9 NRMSE=27
Afzal [225]	Segmentation	MICCAI 2016	MRI	45 Scans	FSL	Patch Extraction	Two 2D-CNN	6 Conv + 6 Max Pooling	--	Python, Keras, TensorFlow	--	DSC=67 Sen=48 Pre=90
		ISBI 2015		82 Scans								
Vogelsanger [226]	Latent Space Analysis	Clinical	MRI	616 MS	ITK, Framework, FSL	Trimming and Down Sampling, Bounding the voxel values	Introspective Variational Autoencoder (intro-VAE or IVAE)	Encoder: Conv + BN + Pooling + Dense + Dropout Decoder: Dense + Dropout + BN + De-Conv + Up Sampling	LDA	Keras, TensorFlow	--	Pre=92 Recall= 89
McKinley [227]	Simultaneous Lesion and Brain Segmentation	MSSEG 2016	MRI	15 Datasets	FSL	--	DeepSCAN	2 Conv + 4 Dense Blocks + Max Pooling + Up Sampling	--	--	--	DSC=60 F1-S=57
		Insel90		90 Datasets								
		Insel32		32 Patients								

3. Discussion

The purpose of this paper is to provide a complete overview of works done in the field of automated MS diagnosis using MRI modalities and DL techniques. It can be noted from Table (2), all works in this table have used DL techniques. In such a table, important information namely type of application (classification or segmentation), dataset, modality, number of subjects, preprocessing toolboxes, preprocessing techniques, DL network, details of DL layers, classification techniques, DL toolboxes, K-fold, and evaluation parameters are presented.

It can be noted from Table (2), the majority of works have been focused on segmentation and classification approaches, or combination of both as shown in Figure (10). It can be noted from the figure, it is important to perform segmentation to diagnose MS. This will help to identify the MS lesions on MR images. The DL techniques can be used to recognize the exact location and dimensions of the MS lesion, which will help the clinicians to confirm their diagnosis. There are datasets available with manual segmentation of MR images. This has paved the way to have more segmentation works being done using DL techniques with MRI neuroimaging modalities.

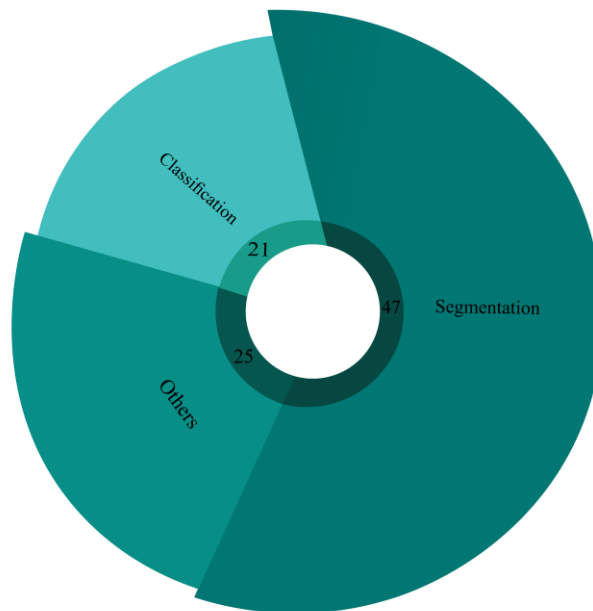

Fig. 10. Number of Applications used for MS diagnosis.

The available MRI datasets for the automated MS diagnosis are given in Table (1). In Table (2), the clinical datasets on diagnosis of MS are listed. Figure (11) illustrates the number of datasets employed to diagnose MS. It can be seen, that most of the works have used clinical data.

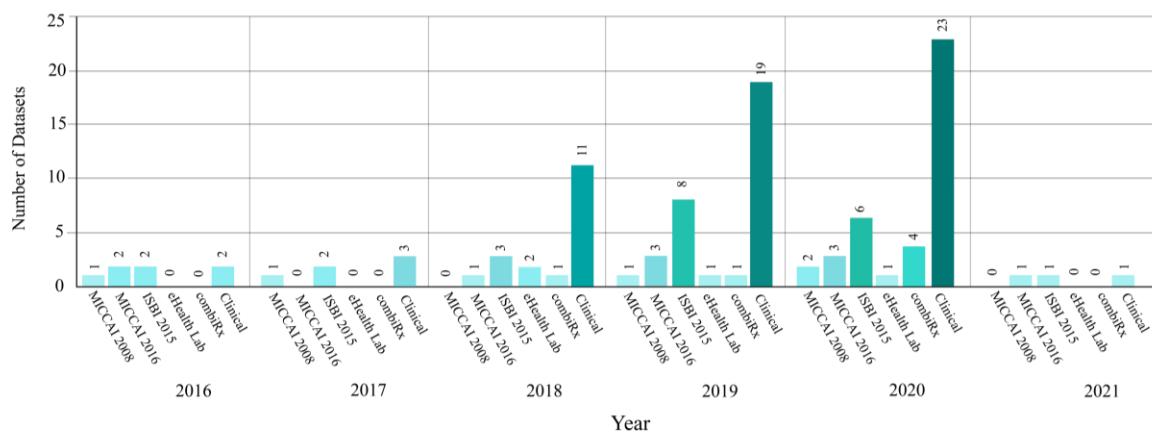

Fig. 11. Number of datasets used for MS diagnosis.

MRI neuroimaging modalities for the diagnosis of MS are explained in another section of Table (2). It can be noted from Table (2) that, the number of MRI modalities used in the MS diagnosis is depicted in Figure (12). It can be seen from this figure, that the use of structural MRI (sMRI) modalities to diagnose MS has grown more than other neuroimaging modalities. As mentioned in the previous sections, preprocessing is an important step in MRI. Various toolboxes have been used for low-level preprocessing of MRI modalities, the most important of which are the FMRIB software library (FSL) [195], FreeSurfer [196], statistical parametric mapping (SPM) [197], and Matlab. The number of MRI preprocessing toolboxes used to detect MS are shown in Figure (13). It can be seen, that the FSL toolbox is widely used in many works.

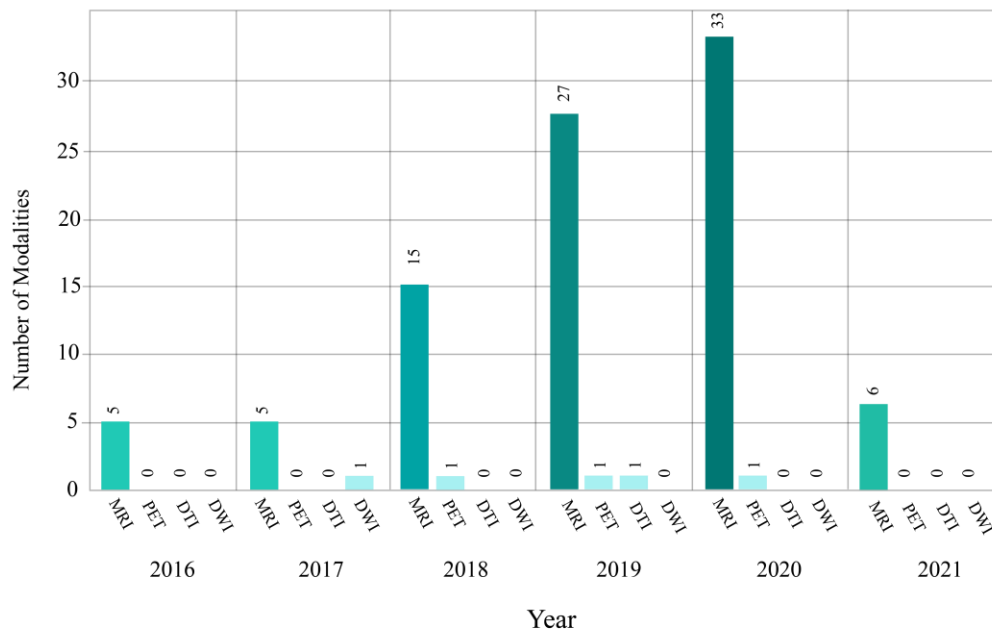

Fig. 12. Number of neuroimaging modalities used in the MS diagnosis.



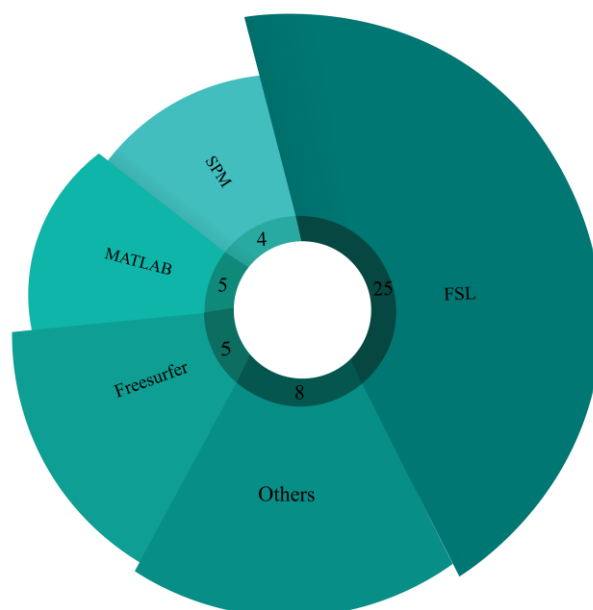

Fig. 13. Number of MR images preprocessing toolboxes used for MS diagnosis.

The type of DL model used for automated MS detection using MRI modalities are given in Table (2). The number of DL networks used every year for MS diagnosis is shown in Figure (14). It can be noted from this figure that CNN models have been widely used to diagnose MS from MRI modalities.

The various tools used to develop DL architectures are shown in Table (2). The most important DL tools are TensorFlow, Keras, Caffe, and PyTorch [198-200]. Various DL toolboxes used by authors are also shown in Table 2. The number of DL toolboxes used in automated MS diagnosis is displayed in Figure 15. It can be noted from Figure (15) that the Keras toolbox is the most used system to MS detection using MRI modalities.

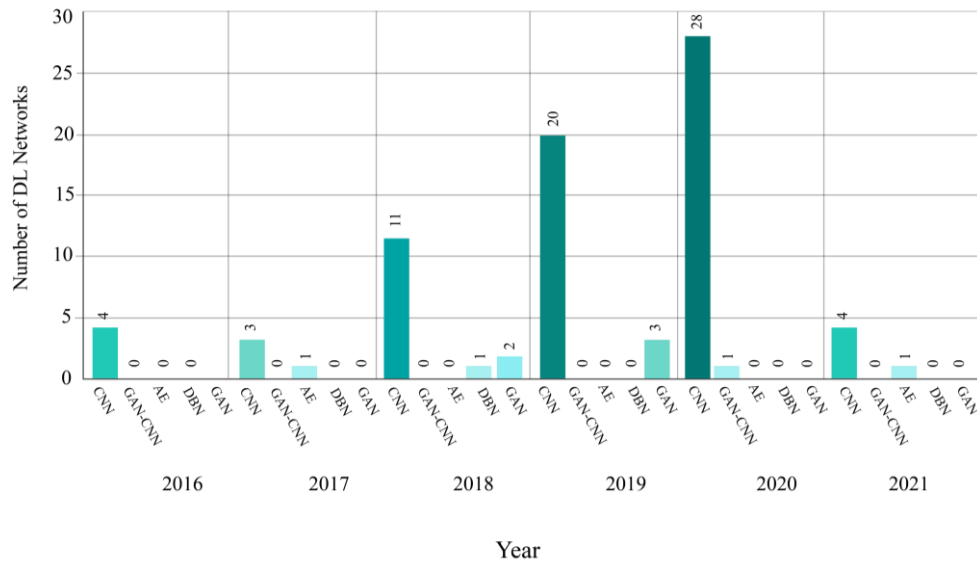

Fig. 14. Types of DL networks used for MS diagnosis.

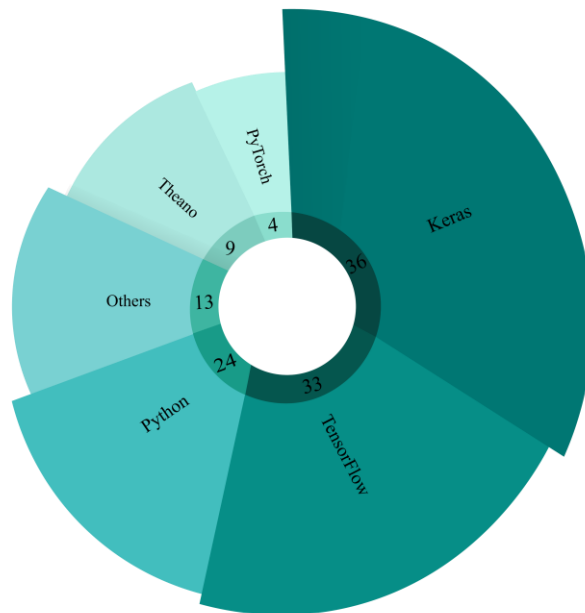

Fig. 15. Types of DL toolboxes used for MS diagnosis.

The activation function of the last layer used for classification in DL models is the last part of the DL-based CADs shown in Table (2). The number of activation functions used in DL-based CADs for MS detection is shown in Figure (16). It can be noted that, the softmax function has yielded the highest classification performance.

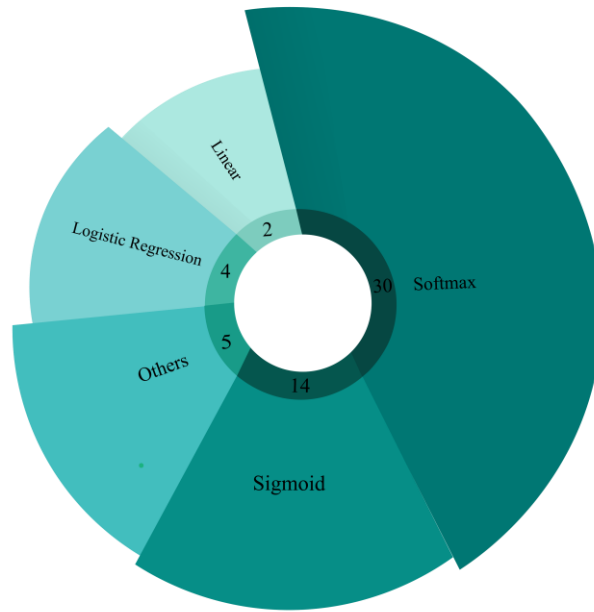

Fig. 16. Number of MS classification works proposed using DL methods.

4. Challenges

In this section, the most important challenges in the automated MS diagnosis using MRI neuroimaging modalities and DL techniques are discussed. These challenges are data constraints, selection of suitable DL model, and hardware issues.

In the automated MS diagnosis, huge datasets are needed to obtain highest classification performance. The datasets available have a finite number of subjects and therefore advanced DL models cannot be employed to investigate them. In segmentation applications, the principal objective is to apply a DL method to delineate the MS lesions in the MRI modalities. This can be achieved when the DL network is first trained using a huge number of MR images. This huge number of images obtained from large number of subjects need to be manually delineated and fed as input to perform automated segmentation.

The unavailability of functional MRI (fMRI) datasets is the key challenge. In clinical studies, there have been much debate on the importance of using fMRI to automatically diagnose MS [201-203]. Additionally, few researchers in [204-205] have taken the advantage of fMRI neuroimaging modalities with AI techniques to detect MS and have achieved satisfactory results. Therefore, the availability of huge fMRI datasets helps to develop novel accurate MS diagnosis using DL methods.

Furthermore, the lack of accessibility to datasets from other structural neuroimaging modalities is another challenge. Few clinical studies have used electroencephalogram (EEG), functional near-infrared spectroscopy (fNIRS), and magnetoencephalography (MEG) to diagnose MS [206-210]. Also, few authors have used EEG signals with conventional machine learning algorithms to detect MS [211-213] automatically.

Recently many multimodality techniques have been proposed to accurately diagnose brain disorders with satisfactory outcomes [214-216]. Very few clinical works have been conducted to diagnose MS using multimodality techniques such as EEG-fMRI [217] and MEG-fMRI [218]. The performance of the system can be improved by using data fusion techniques.

Another challenge is the selection of DL approach and hardware resources. The development of DL method to distinguish MS using MRI modalities demands more images and experience. Lack of access to adequate hardware resources to implement DL architectures is another big challenge. Although

servers such as Google Colab, Amazon, and cater good hardware resources are available for researchers to train DL networks, using these servers in the real world is a big challenge.

5. Conclusion and Future Works

MS is a chronic disease that directly attacks the central nervous system, including the brain, spinal cord, and optic nerves. MS has unknown symptoms, but specialists believe that environmental and genetic factors play a role in the incidence of this disease [219-220]. Vision problems, muscle cramps, and changes in emotions are the most important symptoms of MS that beget serious problems in the daily activities of people with the disease [221-222]. Early diagnosis of MS is of great significance as it can prevent the progression of the disease and save life.

Various methods have been proposed to diagnose MS, using MRI neuroimaging modalities, which are extremely popular with physician's images. MRI neuroimaging modalities provide important information about brain tissue and structure to specialist physicians. Therefore, MRI modalities are widely used to obtain the presence of MS lesions.

In this paper, CADs for the MS diagnosis using DL and their components are discussed in detail. Then, automated MS detection systems developed using MRI modalities and DL methods are reported. The details of all the works performed on automated MS diagnosis using MRI modalities and DL networks are presented in Table 2. In the discussion section, preprocessing techniques, DL network, DL layer details, classifier technique, and DL toolboxes are presented.

The challenges faced (datasets and DL techniques) during the automated MS diagnosis are discussed. In future, it will be advantageous to use huge datasets collected from large number of subjects with a variety of structural and MRI modalities for the automated MS diagnosis (segmentation and classification approaches).

MRI modalities have been used to classify or segment MS lesions [223]. The T1-w modality, however, is often used to segment the brain tissue. MS lesions are usually manifest as hyperintensities in the T2-w and PD-w modalities [223]. The major drawback of these two modalities are the similarity in lesion intensities and CSF, which makes the segmentation difficult. In such cases, the T2-FLAIR modality can be of great significance, but this modality becomes problematic when dealing with subcortical structures [223]. Therefore, in future, DL models with several neuroimaging modalities can help to identify and segment the lesion of MS disease.

Recently, GAN models have been introduced in medical applications and a lot of research is being done in this field [228-230]. As mentioned, the lack of medical data is an obstacle for training DL networks. GAN models have mostly been able to address the lack of medical data to train DL networks [228-230]. For this purpose, various GANs can be employed to generate large amounts of MRI modalities in future MS diagnostic work. Additionally, some novel models such as graph theory-based architectures [231, 232], zero-shot learning [233-235], and representation learning [236-237] can be used by researchers as further work in MS diagnosis using MRI modalities.

References

1. Goldenberg, M. M. (2012). Multiple sclerosis review. *Pharmacy and Therapeutics*, 37(3), 175.
2. Dobson, R., & Giovannoni, G. (2019). Multiple sclerosis—a review. *European journal of neurology*, 26(1), 27-40.
3. McFarlin, D. E., & McFarland, H. F. (1982). Multiple sclerosis. *New England Journal of Medicine*, 307(20), 1246-1251.
4. International Multiple Sclerosis Genetics Consortium. (2007). Risk alleles for multiple sclerosis identified by a genomewide study. *New England Journal of Medicine*, 357(9), 851-862.
5. Ebers, G. C. (2008). Environmental factors and multiple sclerosis. *The Lancet Neurology*, 7(3), 268-277.
6. Sadovnick, A. D., Remick, R. A., Allen, J., Swartz, E., Yee, I. M. L., Eisen, K., ... & Paty, D. W. (1996). Depression and multiple sclerosis. *Neurology*, 46(3), 628-632.
7. Murray, T. J. (2004). *Multiple sclerosis: the history of a disease*. Demos medical publishing.
8. Weinshenker, B. G. (1994). Natural history of multiple sclerosis. *Annals of Neurology: Official Journal of the American Neurological Association and the Child Neurology Society*, 36(S1), S6-S11.
9. Harirchian, M. H., Fatehi, F., Sarraf, P., Honarvar, N. M., & Bitarafan, S. (2018). Worldwide prevalence of familial multiple sclerosis: A systematic review and meta-analysis. *Multiple sclerosis and related disorders*, 20, 43-47.
10. Walton, C., King, R., Rechtman, L., Kaye, W., Leray, E., Marrie, R. A., ... & Baneke, P. (2020). Rising prevalence of multiple sclerosis worldwide: Insights from the Atlas of MS. *Multiple Sclerosis Journal*, 26(14), 1816-1821.
11. Howard, J., Trevick, S., & Younger, D. S. (2016). Epidemiology of multiple sclerosis. *Neurologic clinics*, 34(4), 919-939.
12. Chung, K. K., Altmann, D., Barkhof, F., Miszkiel, K., Brex, P. A., O'Riordan, J., ... & Chard, D. T. (2020). A 30-Year Clinical and Magnetic Resonance imaging observational study of multiple sclerosis and clinically isolated syndromes. *Annals of neurology*, 87(1), 63-74.
13. Metz, L. M., Li, D. K., Traboulsee, A. L., Duquette, P., Eliasziw, M., Cerchiaro, G., ... & Yong, V. W. (2017). Trial of minocycline in a clinically isolated syndrome of multiple sclerosis. *New England Journal of Medicine*, 376(22), 2122-2133.
14. Burt, R. K., Balabanov, R., Burman, J., Sharrack, B., Snowden, J. A., Oliveira, M. C., ... & Helenowski, I. B. (2019). Effect of nonmyeloablative hematopoietic stem cell transplantation vs continued disease-modifying therapy on disease progression in patients with relapsing-remitting multiple sclerosis: a randomized clinical trial. *Jama*, 321(2), 165-174.
15. Carlström, K. E., Ewing, E., Granqvist, M., Gyllenberg, A., Aeinehband, S., Enoksson, S. L., ... & Piehl, F. (2019). Therapeutic efficacy of dimethyl fumarate in relapsing-remitting multiple sclerosis associates with ROS pathway in monocytes. *Nature communications*, 10(1), 1-13.
16. Rocca, M. A., Sormani, M. P., Rovaris, M., Caputo, D., Ghezzi, A., Montanari, E., ... & Filippi, M. (2017). Long-term disability progression in primary progressive multiple sclerosis: a 15-year study. *Brain*, 140(11), 2814-2819.
17. Tsagkas, C., Magon, S., Gaetano, L., Pezold, S., Naegelin, Y., Amann, M., ... & Parmar, K. (2019). Preferential spinal cord volume loss in primary progressive multiple sclerosis. *Multiple Sclerosis Journal*, 25(7), 947-957.
18. Kappos, L., Bar-Or, A., Cree, B. A., Fox, R. J., Giovannoni, G., Gold, R., ... & Kaida, K. (2018). Siponimod versus placebo in secondary progressive multiple sclerosis (EXPAND): a double-blind, randomised, phase 3 study. *The Lancet*, 391(10127), 1263-1273.
19. Kapoor, R., Ho, P. R., Campbell, N., Chang, I., Deykin, A., Forrestal, F., ... & Cohan, S. (2018). Effect of natalizumab on disease progression in secondary progressive multiple sclerosis (ASCEND): a phase 3, randomised, double-blind, placebo-controlled trial with an open-label extension. *The Lancet Neurology*, 17(5), 405-415.

20. Miller, A. E., Vermersch, P., Kappos, L., Comi, G., Freedman, M. S., Oh, J., ... & TOPIC study group. (2019). Long-term outcomes with teriflunomide in patients with clinically isolated syndrome: Results of the TOPIC extension study★★. *Multiple sclerosis and related disorders*, 33, 131-138.
21. Casanova, B., Jarque, I., Gascón, F., Hernández-Boluda, J. C., Pérez-Miralles, F., de la Rubia, J., ... & Coret, F. (2017). Autologous hematopoietic stem cell transplantation in relapsing-remitting multiple sclerosis: comparison with secondary progressive multiple sclerosis. *Neurological Sciences*, 38(7), 1213-1221.
22. Novakova, L., Axelsson, M., Khademi, M., Zetterberg, H., Blennow, K., Malmeström, C., ... & Lycke, J. (2017). Cerebrospinal fluid biomarkers as a measure of disease activity and treatment efficacy in relapsing-remitting multiple sclerosis. *Journal of neurochemistry*, 141(2), 296-304.
23. Gajofatto, A., Turatti, M., & Benedetti, M. D. (2017). Primary progressive multiple sclerosis: current therapeutic strategies and future perspectives. *Expert review of neurotherapeutics*, 17(4), 393-406.
24. Macaron, G., & Ontaneda, D. (2019). Diagnosis and management of progressive multiple sclerosis. *Biomedicines*, 7(3), 56.
25. Calabresi, P. A. (2004). Diagnosis and management of multiple sclerosis. *American family physician*, 70(10), 1935-1944.
26. Zhao, Y., Healy, B. C., Rotstein, D., Guttmann, C. R., Bakshi, R., Weiner, H. L., ... & Chitnis, T. (2017). Exploration of machine learning techniques in predicting multiple sclerosis disease course. *PLoS One*, 12(4), e0174866.
27. Eshaghi, A., Young, A. L., Wijeratne, P. A., Prados, F., Arnold, D. L., Narayanan, S., ... & Ciccarelli, O. (2021). Identifying multiple sclerosis subtypes using unsupervised machine learning and MRI data. *Nature Communications*, 12(1), 1-12.
28. García-Lorenzo, D., Francis, S., Narayanan, S., Arnold, D. L., & Collins, D. L. (2013). Review of automatic segmentation methods of multiple sclerosis white matter lesions on conventional magnetic resonance imaging. *Medical image analysis*, 17(1), 1-18.
29. Hartmann, M., Fenton, N., & Dobson, R. (2021). Current Review and Next Steps for Artificial intelligence in Multiple Sclerosis risk research. *Computers in Biology and Medicine*, 104337.
30. Oksenberg, J. R., Begovich, A. B., Erlich, H. A., & Steinman, L. (1993). Genetic factors in multiple sclerosis. *Jama*, 270(19), 2362-2369.
31. Sawcer, S., Franklin, R. J., & Ban, M. (2014). Multiple sclerosis genetics. *The Lancet Neurology*, 13(7), 700-709.
32. Ascherio, A. (2013). Environmental factors in multiple sclerosis. *Expert review of neurotherapeutics*, 13(sup2), 3-9.
33. Milo, R., & Kahana, E. (2010). Multiple sclerosis: geoepidemiology, genetics and the environment. *Autoimmunity reviews*, 9(5), A387-A394.
34. Buyukturkoglu, K., Zeng, D., Bharadwaj, S., Tozlu, C., Mormina, E., Igwe, K. C., ... & Leavitt, V. M. (2021). Classifying multiple sclerosis patients on the basis of SDMT performance using machine learning. *Multiple Sclerosis Journal*, 27(1), 107-116.
35. Zhang, H., Alberts, E., Pongratz, V., Mührlau, M., Zimmer, C., Wiestler, B., & Eichinger, P. (2019). Predicting conversion from clinically isolated syndrome to multiple sclerosis—An imaging-based machine learning approach. *NeuroImage: Clinical*, 21, 101593.
36. Pelidou, S. H., Tsifetaki, N., Giannopoulos, S., Deretzi, G., Voulgari, P., & Kyritsis, A. (2007). Multiple sclerosis associated with systemic sclerosis. *Rheumatology international*, 27(8), 771-773.
37. Ghadirian, P., Dadgostar, B., Azani, R., & Maisonneuve, P. (2001). A case-control study of the association between socio-demographic, lifestyle and medical history factors and multiple sclerosis. *Canadian journal of public health*, 92(4), 281-285.
38. Fadda, G., Brown, R. A., Longoni, G., Castro, D. A., O'Mahony, J., Verhey, L. H., ... & Nandamalavan, D. (2018). MRI and laboratory features and the performance of international criteria in the diagnosis of multiple

sclerosis in children and adolescents: a prospective cohort study. *The Lancet Child & Adolescent Health*, 2(3), 191-204.

39. Chitnis, T., Gonzalez, C., Healy, B. C., Saxena, S., Rosso, M., Barro, C., ... & Kuhle, J. (2018). Neurofilament light chain serum levels correlate with 10-year MRI outcomes in multiple sclerosis. *Annals of clinical and translational neurology*, 5(12), 1478-1491.

40. Høgestøl, E. A., Kaufmann, T., Nygaard, G. O., Beyer, M. K., Sowa, P., Nordvik, J. E., ... & Westlye, L. T. (2019). Cross-sectional and longitudinal MRI brain scans reveal accelerated brain aging in multiple sclerosis. *Frontiers in neurology*, 10, 450.

41. Lo Sasso, B., Agnello, L., Bivona, G., Bellia, C., & Ciaccio, M. (2019). Cerebrospinal fluid analysis in multiple sclerosis diagnosis: An update. *Medicina*, 55(6), 245.

42. Gastaldi, M., Zardini, E., & Franciotta, D. (2017). An update on the use of cerebrospinal fluid analysis as a diagnostic tool in multiple sclerosis. *Expert review of molecular diagnostics*, 17(1), 31-46.

43. Levy, N. L., Auerbach, P. S., & Hayes, E. C. (1976). A blood test for multiple sclerosis based on the adherence of lymphocytes to measles-infected cells. *New England Journal of Medicine*, 294(26), 1423-1427.

44. Offner, H., Konat, G., & Clausen, J. (1977). A blood test for multiple sclerosis. *New England Journal of Medicine*, 296(8), 451-452.

45. Matias-Guiu, J. A., Cortés-Martínez, A., Montero, P., Pytel, V., Moreno-Ramos, T., Jorquera, M., ... & Matías-Guiu, J. (2018). Structural MRI correlates of PASAT performance in multiple sclerosis. *BMC neurology*, 18(1), 1-8.

46. Pontillo, G., Coccozza, S., Lanzillo, R., Russo, C., Stasi, M. D., Paoletta, C., ... & Brunetti, A. (2019). Determinants of deep gray matter atrophy in multiple sclerosis: a multimodal MRI study. *American Journal of Neuroradiology*, 40(1), 99-106.

47. Brownlee, W. J., Hardy, T. A., Fazekas, F., & Miller, D. H. (2017). Diagnosis of multiple sclerosis: progress and challenges. *The Lancet*, 389(10076), 1336-1346.

48. Mottershead, J. P., Schmierer, K., Clemence, M., Thornton, J. S., Scaravilli, F., Barker, G. J., ... & Miller, D. H. (2003). High field MRI correlates of myelin content and axonal density in multiple sclerosis. *Journal of neurology*, 250(11), 1293-1301.

49. Ouellette, R., Mangeat, G., Polyak, I., Warntjes, M., Forslin, Y., Bergendal, Å., ... & Granberg, T. (2020). Validation of rapid magnetic resonance myelin imaging in multiple sclerosis. *Annals of neurology*, 87(5), 710-724.

50. Mohammadpoor, M., Shoeibi, A., & Shojaei, H. (2016). A hierarchical classification method for breast tumor detection. *Iranian Journal of Medical Physics*, 13(4), 261-268.

51. Alizadehsani, R., Khosravi, A., Roshanzamir, M., Abdar, M., Sarrafzadegan, N., Shafie, D., ... & Acharya, U. R. (2020). Coronary Artery Disease Detection Using Artificial Intelligence Techniques: A Survey of Trends, Geographical Differences and Diagnostic Features 1991-2020. *Computers in Biology and Medicine*, 104095.

52. Sharifrazi, D., Alizadehsani, R., Roshanzamir, M., Joloudari, J. H., Shoeibi, A., Jafari, M., ... & Acharya, U. R. (2021). Fusion of convolution neural network, support vector machine and Sobel filter for accurate detection of COVID-19 patients using X-ray images. *Biomedical Signal Processing and Control*, 102622.

53. Liu, J., Pan, Y., Li, M., Chen, Z., Tang, L., Lu, C., & Wang, J. (2018). Applications of deep learning to MRI images: A survey. *Big Data Mining and Analytics*, 1(1), 1-18.

54. Akkus, Z., Galimzianova, A., Hoogi, A., Rubin, D. L., & Erickson, B. J. (2017). Deep learning for brain MRI segmentation: state of the art and future directions. *Journal of digital imaging*, 30(4), 449-459.

55. Sadeghi, D., Shoeibi, A., Ghassemi, N., Moridian, P., Khadem, A., Alizadehsani, R., ... & Nahavandi, S. (2021). An Overview on Artificial Intelligence Techniques for Diagnosis of Schizophrenia Based on Magnetic Resonance Imaging Modalities: Methods, Challenges, and Future Works. *arXiv preprint arXiv:2103.03081*.

56. Martín-Noguerol, T., Paulano-Godino, F., López-Ortega, R., Górriz, J. M., Riascos, R. F., & Luna, A. (2020). Artificial intelligence in radiology: relevance of collaborative work between radiologists and engineers for building a multidisciplinary team. *Clinical Radiology*.

57. Górriz, J. M., Ramírez, J., Ortíz, A., Martínez-Murcia, F. J., Segovia, F., Suckling, J., ... & Ferrández, J. M. (2020). Artificial intelligence within the interplay between natural and artificial computation: Advances in data science, trends and applications. *Neurocomputing*, 410, 237-270.
58. Liesbeth, V., Michaël, C., Anna, M. D., Charlotte, L. B., Wouter, C., & Dirk, V. (2020). Overview of artificial intelligence-based applications in radiotherapy: recommendations for implementation and quality assurance. *Radiotherapy and Oncology*.
59. Shoeibi, A., Ghassemi, N., Khodatars, M., Jafari, M., Hussain, S., Alizadehsani, R., ... & Acharya, U. R. (2020). Epileptic seizure detection using deep learning techniques: A Review. *arXiv preprint arXiv:2007.01276*.
60. Khodatars, M., Shoeibi, A., Ghassemi, N., Jafari, M., Khadem, A., Sadeghi, D., ... & Srinivasan, D. (2020). Deep Learning for Neuroimaging-based Diagnosis and Rehabilitation of Autism Spectrum Disorder: A Review. *arXiv preprint arXiv:2007.01285*.
61. Shoeibi, A., Khodatars, M., Alizadehsani, R., Ghassemi, N., Jafari, M., Moridian, P., ... & Srinivasan, D. (2020). Automated detection and forecasting of covid-19 using deep learning techniques: A review. *arXiv preprint arXiv:2007.10785*.
62. Afzal, H. R., Luo, S., Ramadan, S., & Lechner-Scott, J. (2020). The emerging role of artificial intelligence in multiple sclerosis imaging. *Multiple Sclerosis Journal*, 1352458520966298.
63. Roca, P., Attye, A., Colas, L., Tucholka, A., Rubini, P., Cackowski, S., ... & OFSEP Investigators. (2020). Artificial intelligence to predict clinical disability in patients with multiple sclerosis using FLAIR MRI. *Diagnostic and Interventional Imaging*, 101(12), 795-802.
64. Arani, L. A., Hosseini, A., Asadi, F., Masoud, S. A., & Nazemi, E. (2018). Intelligent computer systems for multiple sclerosis diagnosis: a systematic review of reasoning techniques and methods. *Acta Informatica Medica*, 26(4), 258.
65. Seccia, R., Gammelli, D., Dominici, F., Romano, S., Landi, A. C., Salvetti, M., ... & Palagi, L. (2020). Considering patient clinical history impacts performance of machine learning models in predicting course of multiple sclerosis. *PloS one*, 15(3), e0230219.
66. Alizadehsani, R., Sharifrazi, D., Izadi, N. H., Joloudari, J. H., Shoeibi, A., Górriz, J. M., ... & Acharya, U. R. (2021). Uncertainty-Aware Semi-supervised Method using Large Unlabelled and Limited Labeled COVID-19 Data. *arXiv preprint arXiv:2102.06388*.
67. Alizadehsani, R., Roshanzamir, M., Hussain, S., Khosravi, A., Koohestani, A., Zangooei, M. H., ... & Acharya, U. R. (2021). Handling of uncertainty in medical data using machine learning and probability theory techniques: a review of 30 years (1991–2020). *Annals of Operations Research*, 1-42.
68. Jiménez-Mesa, C., Ramírez, J., Suckling, J., Vöglein, J., Levin, J., Górriz, J. M., ... & DIAN, D. I. A. N. (2021). Deep Learning in current Neuroimaging: a multivariate approach with power and type I error control but arguable generalization ability. *arXiv preprint arXiv:2103.16685*.
69. Zurita, M., Montalba, C., Labbé, T., Cruz, J. P., da Rocha, J. D., Tejos, C., ... & Uribe, S. (2018). Characterization of relapsing-remitting multiple sclerosis patients using support vector machine classifications of functional and diffusion MRI data. *NeuroImage: Clinical*, 20, 724-730.
70. Saccà, V., Sarica, A., Novellino, F., Barone, S., Tallarico, T., Filippelli, E., ... & Quattrone, A. (2019). Evaluation of machine learning algorithms performance for the prediction of early multiple sclerosis from resting-state FMRI connectivity data. *Brain imaging and behavior*, 13(4), 1103-1114.
71. Ebrahimighahnavieh, M. A., Luo, S., & Chiong, R. (2020). Deep learning to detect Alzheimer's disease from neuroimaging: A systematic literature review. *Computer methods and programs in biomedicine*, 187, 105242.
72. Vieira, S., Pinaya, W. H., & Mechelli, A. (2017). Using deep learning to investigate the neuroimaging correlates of psychiatric and neurological disorders: Methods and applications. *Neuroscience & Biobehavioral Reviews*, 74, 58-75.
73. Yuan, J., Ran, X., Liu, K., Yao, C., Yao, Y., Wu, H., & Liu, Q. (2021). Machine Learning Applications on Neuroimaging for Diagnosis and Prognosis of Epilepsy: A Review. *arXiv preprint arXiv:2102.03336*.

74. Janssen, R. J., Mourão-Miranda, J., & Schnack, H. G. (2018). Making individual prognoses in psychiatry using neuroimaging and machine learning. *Biological Psychiatry: Cognitive Neuroscience and Neuroimaging*, 3(9), 798-808.
75. Pellegrini, E., Ballerini, L., Hernandez, M. D. C. V., Chappell, F. M., González-Castro, V., Anblagan, D., ... & Wardlaw, J. M. (2018). Machine learning of neuroimaging for assisted diagnosis of cognitive impairment and dementia: a systematic review. *Alzheimer's & Dementia: Diagnosis, Assessment & Disease Monitoring*, 10, 519-535.
76. Zhang, L., Wang, M., Liu, M., & Zhang, D. (2020). A Survey on Deep Learning for Neuroimaging-Based Brain Disorder Analysis. *Frontiers in neuroscience*, 14.
77. Styner, M., Lee, J., Chin, B., Chin, M., Commowick, O., Tran, H., ... & Warfield, S. (2008). 3D segmentation in the clinic: A grand challenge II: MS lesion segmentation. *Midas Journal*, 2008, 1-6
78. Commowick, O., Istace, A., Kain, M., Laurent, B., Leray, F., Simon, M., ... & Kerbrat, A. (2018). Objective evaluation of multiple sclerosis lesion segmentation using a data management and processing infrastructure. *Scientific reports*, 8(1), 1-17.
79. Carass, A., Roy, S., Jog, A., Cuzzocreo, J. L., Magrath, E., Gherman, A., ... & Cardoso, M. J. (2017). Longitudinal multiple sclerosis lesion segmentation: resource and challenge. *NeuroImage*, 148, 77-102.
80. Carass, A., Roy, S., Jog, A., Cuzzocreo, J. L., Magrath, E., Gherman, A., ... & Crainiceanu, C. M. (2017). Longitudinal multiple sclerosis lesion segmentation data resource. *Data in brief*, 12, 346-350.
81. <http://www.medinfo.cs.ucy.ac.cy/index.php/facilities/32-software/218-datasets>
82. Manjón, J. V. (2017). MRI preprocessing. In *Imaging Biomarkers* (pp. 53-63). Springer, Cham.
83. Rajeshwari, S., & Sharmila, T. S. (2013, April). Efficient quality analysis of MRI image using preprocessing techniques. In *2013 IEEE Conference on Information & Communication Technologies* (pp. 391-396). IEEE.
84. Stetter, E., Graumann, R., & Schmitt, F. (1985). Preprocessing Steps on Fourier MRI Raw Data. In *Computer Assisted Radiology/Computergestützte Radiologie* (pp. 44-49). Springer, Berlin, Heidelberg.
85. Pérez, G., Conci, A., Moreno, A. B., & Hernandez-Tamames, J. A. (2014). Rician noise attenuation in the wavelet packet transformed domain for brain MRI. *Integrated Computer-Aided Engineering*, 21(2), 163-175.
86. Park, B. Y., Byeon, K., & Park, H. (2019). FuNP (fusion of neuroimaging preprocessing) pipelines: a fully automated preprocessing software for functional magnetic resonance imaging. *Frontiers in neuroinformatics*, 13, 5.
87. Manjón, J. V., Lull, J. J., Carbonell-Caballero, J., García-Martí, G., Martí-Bonmatí, L., & Robles, M. (2007). A nonparametric MRI inhomogeneity correction method. *Medical image analysis*, 11(4), 336-345.
88. Vovk, U., Pernus, F., & Likar, B. (2007). A review of methods for correction of intensity inhomogeneity in MRI. *IEEE transactions on medical imaging*, 26(3), 405-421.
89. Yazdani, S., Yusof, R., Karimian, A., Pashna, M., & Hematian, A. (2015). Image segmentation methods and applications in MRI brain images. *IETE Technical Review*, 32(6), 413-427.
90. Martinez-Murcia, F. J., Górriz, J. M., Ramírez, J., & Ortiz, A. (2018). Convolutional neural networks for neuroimaging in parkinson's disease: is preprocessing needed?. *International journal of neural systems*, 28(10), 1850035.
91. Jiménez-Mesa, C., Ramírez, J., Suckling, J., Vöglein, J., Levin, J., Górriz, J. M., ... & DIAN, D. I. A. N. (2021). Deep Learning in current Neuroimaging: a multivariate approach with power and type I error control but arguable generalization ability. *arXiv preprint arXiv:2103.16685*.
92. Górriz, J. M., Ramírez, J., Ortíz, A., Martínez-Murcia, F. J., Segovia, F., Suckling, J., ... & Ferrández, J. M. (2020). Artificial intelligence within the interplay between natural and artificial computation: Advances in data science, trends and applications. *Neurocomputing*, 410, 237-270.
93. Wang, T., Lei, Y., Fu, Y., Wynne, J. F., Curran, W. J., Liu, T., & Yang, X. (2021). A review on medical imaging synthesis using deep learning and its clinical applications. *Journal of Applied Clinical Medical Physics*, 22(1), 11-36.

94. Goodfellow, I., Bengio, Y., Courville, A., & Bengio, Y. (2016). *Deep learning* (Vol. 1, No. 2). Cambridge: MIT press.
95. Gulli, A., & Pal, S. (2017). *Deep learning with Keras*. Packt Publishing Ltd.
96. Wani, M. A., Bhat, F. A., Afzal, S., & Khan, A. I. (2020). *Advances in deep learning*. Springer.
97. Goodfellow, I. (2016). Nips 2016 tutorial: Generative adversarial networks. *arXiv preprint arXiv:1701.00160*.
98. Goodfellow, I. J., Pouget-Abadie, J., Mirza, M., Xu, B., Warde-Farley, D., Ozair, S., ... & Bengio, Y. (2014). Generative adversarial networks. *arXiv preprint arXiv:1406.2661*.
99. Liu, M. Y., & Tuzel, O. (2016). Coupled generative adversarial networks. *arXiv preprint arXiv:1606.07536*.
100. Hope, T., Resheff, Y. S., & Lieder, I. (2017). *Learning tensorflow: A guide to building deep learning systems*. " O'Reilly Media, Inc. ".
101. Ronneberger, O., Fischer, P., & Brox, T. (2015, October). U-net: Convolutional networks for biomedical image segmentation. In *International Conference on Medical image computing and computer-assisted intervention* (pp. 234-241). Springer, Cham.
102. Long, J., Shelhamer, E., & Darrell, T. (2015). Fully convolutional networks for semantic segmentation. In *Proceedings of the IEEE conference on computer vision and pattern recognition* (pp. 3431-3440).
103. Calisto, M. B., & Lai-Yuen, S. K. (2020). AdaEn-Net: An ensemble of adaptive 2D–3D Fully Convolutional Networks for medical image segmentation. *Neural Networks*, 126, 76-94.
104. Weng, W., & Zhu, X. (2021). INet: Convolutional Networks for Biomedical Image Segmentation. *IEEE Access*, 9, 16591-16603.
105. Ghassemi, N., Shoeibi, A., & Rouhani, M. (2020). Deep neural network with generative adversarial networks pre-training for brain tumor classification based on MR images. *Biomedical Signal Processing and Control*, 57, 101678.
106. Kaur, T., & Gandhi, T. K. (2020). Deep convolutional neural networks with transfer learning for automated brain image classification. *Machine Vision and Applications*, 31(3), 1-16.
107. Yadav, S. S., & Jadhav, S. M. (2019). Deep convolutional neural network based medical image classification for disease diagnosis. *Journal of Big Data*, 6(1), 1-18.
108. Dolz, J., Desrosiers, C., & Ayed, I. B. (2018). 3D fully convolutional networks for subcortical segmentation in MRI: A large-scale study. *NeuroImage*, 170, 456-470.
109. Talo, M., Baloglu, U. B., Yildirim, Ö., & Acharya, U. R. (2019). Application of deep transfer learning for automated brain abnormality classification using MR images. *Cognitive Systems Research*, 54, 176-188.
110. Tan, C., Sun, F., Kong, T., Zhang, W., Yang, C., & Liu, C. (2018, October). A survey on deep transfer learning. In *International conference on artificial neural networks* (pp. 270-279). Springer, Cham.
111. Zhuang, F., Qi, Z., Duan, K., Xi, D., Zhu, Y., Zhu, H., ... & He, Q. (2020). A comprehensive survey on transfer learning. *Proceedings of the IEEE*, 109(1), 43-76.
112. Long, M., Zhu, H., Wang, J., & Jordan, M. I. (2017, July). Deep transfer learning with joint adaptation networks. In *International conference on machine learning* (pp. 2208-2217). PMLR.
113. Gessert, N., Bengs, M., Krüger, J., Opfer, R., Ostwaldt, A. C., Manogaran, P., ... & Schlaefer, A. (2020). 4D Deep Learning for Multiple Sclerosis Lesion Activity Segmentation. *arXiv preprint arXiv:2004.09216*.
114. Vincent, O., Gros, C., Cohen, J. P., & Cohen-Adad, J. (2020). Automatic segmentation of spinal multiple sclerosis lesions: How to generalize across MRI contrasts?. *arXiv preprint arXiv:2003.04377*.
115. Finck, T., Li, H., Grundl, L., Eichinger, P., Bussas, M., Mühlau, M., ... & Wiestler, B. (2020). Deep-Learning Generated Synthetic Double Inversion Recovery Images Improve Multiple Sclerosis Lesion Detection. *Investigative Radiology*, 55(5), 318-323.

116. Sepahvand, N. M., Arnold, D. L., & Arbel, T. (2020, April). CNN Detection of New and Enlarging Multiple Sclerosis Lesions from Longitudinal Mri Using Subtraction Images. In 2020 IEEE 17th International Symposium on Biomedical Imaging (ISBI) (pp. 127-130). IEEE.
117. Narayana, P. A., Coronado, I., Sujit, S. J., Wolinsky, J. S., Lublin, F. D., & Gabr, R. E. (2020). Deep learning for predicting enhancing lesions in multiple sclerosis from noncontrast MRI. *Radiology*, 294(2), 398-404.
118. Aslani, S., Murino, V., Dayan, M., Tam, R., Sona, D., & Hamarneh, G. (2020, April). Scanner invariant multiple sclerosis lesion segmentation from MRI. In 2020 IEEE 17th International Symposium on Biomedical Imaging (ISBI) (pp. 781-785). IEEE.
119. Coronado, I., Gabr, R. E., & Narayana, P. A. (2020). Deep learning segmentation of gadolinium-enhancing lesions in multiple sclerosis. *Multiple Sclerosis Journal*, 1352458520921364.
120. Narayana, P. A., Coronado, I., Sujit, S. J., Wolinsky, J. S., Lublin, F. D., & Gabr, R. E. (2020). Deep-learning-based neural tissue segmentation of MRI in multiple sclerosis: Effect of training set size. *Journal of Magnetic Resonance Imaging*, 51(5), 1487-1496.
121. McKinley, R., Wepfer, R., Grunder, L., Aschwanden, F., Fischer, T., Friedli, C., ... & Wiestler, B. (2020). Automatic detection of lesion load change in Multiple Sclerosis using convolutional neural networks with segmentation confidence. *NeuroImage: Clinical*, 25, 102104.
122. Ackaouy, A., Courty, N., Vallée, E., Commowick, O., Barillot, C., & Galassi, F. (2020). Unsupervised domain adaptation with optimal transport in multi-site segmentation of multiple sclerosis lesions from MRI data. *Frontiers in computational neuroscience*, 14, 19.
123. La Rosa, F., Beck, E. S., Abdulkadir, A., Thiran, J. P., Reich, D. S., Sati, P., & Cuadra, M. B. (2020, October). Automated Detection of Cortical Lesions in Multiple Sclerosis Patients with 7T MRI. In International Conference on Medical Image Computing and Computer-Assisted Intervention (pp. 584-593). Springer, Cham.
124. La Rosa, F., Abdulkadir, A., Fartaria, M. J., Rahmanzadeh, R., Lu, P. J., Galbusera, R., ... & Cuadra, M. B. (2020). Multiple sclerosis cortical and WM lesion segmentation at 3T MRI: a deep learning method based on FLAIR and MP2RAGE. *NeuroImage: Clinical*, 27, 102335.
125. Wei, W., Poirion, E., Bodini, B., Tonietto, M., Durrleman, S., Colliot, O., ... & Ayache, N. (2020). Predicting PET-derived myelin content from multisequence MRI for individual longitudinal analysis in multiple sclerosis. *NeuroImage*, 223, 117308.
126. Narayana, P. A., Coronado, I., Sujit, S. J., Sun, X., Wolinsky, J. S., & Gabr, R. E. (2020). Are multi-contrast magnetic resonance images necessary for segmenting multiple sclerosis brains? A large cohort study based on deep learning. *Magnetic resonance imaging*, 65, 8-14.
127. Roca, P., Attys, A., Colas, L., Tucholka, A., Rubini, P., Cackowski, S., ... & Barbier, E. L. (2020). Artificial intelligence to predict clinical disability in patients with multiple sclerosis using FLAIR MRI. *Diagnostic and Interventional Imaging*.
128. Maggi, P., Fartaria, M. J., Jorge, J., La Rosa, F., Absinta, M., Sati, P., ... & Granziera, C. (2020). CVSnet: A machine learning approach for automated central vein sign assessment in multiple sclerosis. *NMR in Biomedicine*, 33(5), e4283.
129. Nair, T., Precup, D., Arnold, D. L., & Arbel, T. (2020). Exploring uncertainty measures in deep networks for multiple sclerosis lesion detection and segmentation. *Medical image analysis*, 59, 101557.
130. Vang, Y. S., Cao, Y., Chang, P. D., Chow, D. S., Brandt, A. U., Paul, F., ... & Xie, X. (2020, April). SynergyNet: A Fusion Framework for Multiple Sclerosis Brain MRI Segmentation with Local Refinement. In 2020 IEEE 17th International Symposium on Biomedical Imaging (ISBI) (pp. 131-135). IEEE.
131. Andermatt, S., Pezold, S., & Cattin, P. C. (2017, September). Automated segmentation of multiple sclerosis lesions using multi-dimensional gated recurrent units. In *International MICCAI Brainlesion Workshop* (pp. 31-42). Springer, Cham.

132. Brown, R. A., Fetco, D., Fratila, R., Fadda, G., Jiang, S., Alkhawajah, N. M., ... & Canadian Pediatric Demyelinating Disease Network. (2020). Deep learning segmentation of orbital fat to calibrate conventional MRI for longitudinal studies. *NeuroImage*, 208, 116442.
133. Barquero, G., La Rosa, F., Kebiri, H., Lu, P. J., Rahmanzadeh, R., Weigel, M., ... & Sati, P. (2020). RimNet: A deep 3D multimodal MRI architecture for paramagnetic rim lesion assessment in multiple sclerosis. *NeuroImage: Clinical*, 28, 102412.
134. Essa, E., Aldesouky, D., Hussein, S. E., & Rashad, M. Z. (2020). Neuro-fuzzy patch-wise R-CNN for multiple sclerosis segmentation. *Medical & Biological Engineering & Computing*, 58(9), 2161-2175.
135. Ulloa, G., Veloz, A., Allende-Cid, H., & Allende, H. (2020, June). Improving Multiple Sclerosis Lesion Boundaries Segmentation by Convolutional Neural Networks with Focal Learning. In *International Conference on Image Analysis and Recognition* (pp. 182-192). Springer, Cham.
136. Krüger, J., Opfer, R., Gessert, N., Ostwaldt, A. C., Manogaran, P., Kitzler, H. H., ... & Schippling, S. (2020). Fully automated longitudinal segmentation of new or enlarged multiple sclerosis lesions using 3D convolutional neural networks. *NeuroImage: Clinical*, 28, 102445.
137. Salem, M., Valverde, S., Cabezas, M., Pareto, D., Oliver, A., Salvi, J., ... & Lladó, X. (2020). A fully convolutional neural network for new T2-w lesion detection in multiple sclerosis. *NeuroImage: Clinical*, 25, 102149.
138. Shaul, R., David, I., Shitrit, O., & Raviv, T. R. (2020). Subsampled Brain MRI Reconstruction by Generative Adversarial Neural Networks. *Medical Image Analysis*, 101747.
139. Tripathi, P. C., & Bag, S. (2020). CNN-DMRI: A Convolutional Neural Network for Denoising of Magnetic Resonance Images. *Pattern Recognition Letters*.
140. Ye, Z., George, A., Wu, A. T., Niu, X., Lin, J., Adusumilli, G., ... & Song, S. K. (2020). Deep learning with diffusion basis spectrum imaging for classification of multiple sclerosis lesions. *Annals of Clinical and Translational Neurology*, 7(5), 695-706.
141. Abolvardi, A. A., Hamey, L., & Ho-Shon, K. (2019, December). Registration Based Data Augmentation for Multiple Sclerosis Lesion Segmentation. In *2019 Digital Image Computing: Techniques and Applications (DICTA)* (pp. 1-5). IEEE.
142. Falvo, A., Communiello, D., Scardapane, S., Scarpiniti, M., & Uncini, A. (2019, October). A Multimodal Dense U-Net For Accelerating Multiple Sclerosis MRI. In *2019 IEEE 29th International Workshop on Machine Learning for Signal Processing (MLSP)* (pp. 1-6). IEEE.
143. Ghosal, P., Prasad, P. K. C., & Nandi, D. (2019, November). A Light Weighted Deep Learning Framework for Multiple Sclerosis Lesion Segmentation. In *2019 Fifth International Conference on Image Information Processing (ICIIP)* (pp. 526-531). IEEE.
144. Kumar, A., Murthy, O. N., Ghosal, P., Mukherjee, A., & Nandi, D. (2019, October). A Dense U-Net Architecture for Multiple Sclerosis Lesion Segmentation. In *TENCON 2019-2019 IEEE Region 10 Conference (TENCON)* (pp. 662-667). IEEE.
145. Sujit, S. J., Coronado, I., Kamali, A., Narayana, P. A., & Gabr, R. E. (2019). Automated image quality evaluation of structural brain MRI using an ensemble of deep learning networks. *Journal of Magnetic Resonance Imaging*, 50(4), 1260-1267.
146. Kats, E., Goldberger, J., & Greenspan, H. (2019, April). Soft labeling by distilling anatomical knowledge for improved ms lesion segmentation. In *2019 IEEE 16th International Symposium on Biomedical Imaging (ISBI 2019)* (pp. 1563-1566). IEEE.
147. Feng, Y., Pan, H., Meyer, C., & Feng, X. (2019, April). A self-adaptive network for multiple sclerosis lesion segmentation from multi-contrast mri with various imaging sequences. In *2019 IEEE 16th International Symposium on Biomedical Imaging (ISBI 2019)* (pp. 472-475). IEEE.

148. Hou, B., Kang, G., Xu, X., & Hu, C. (2019, November). Cross Attention Densely Connected Networks for Multiple Sclerosis Lesion Segmentation. In 2019 IEEE International Conference on Bioinformatics and Biomedicine (BIBM) (pp. 2356-2361). IEEE.
149. Marzullo, A., Kocevar, G., Stamile, C., Calimeri, F., Terracina, G., Durand-Dubief, F., & Sappey-Marini, D. (2019, July). Prediction of Multiple Sclerosis Patient Disability from Structural Connectivity using Convolutional Neural Networks. In 2019 41st Annual International Conference of the IEEE Engineering in Medicine and Biology Society (EMBC) (pp. 2087-2090). IEEE.
150. Ulloa, G., Naranjo, R., Allende-Cid, H., Chabert, S., & Allende, H. (2018, November). Circular non-uniform sampling patch inputs for CNN applied to multiple sclerosis lesion segmentation. In Iberoamerican Congress on Pattern Recognition (pp. 673-680). Springer, Cham.
151. Zhang, H., Zhang, J., Zhang, Q., Kim, J., Zhang, S., Gauthier, S. A., ... & Wang, Y. (2019, October). RSANet: Recurrent Slice-wise Attention Network for Multiple Sclerosis Lesion Segmentation. In International Conference on Medical Image Computing and Computer-Assisted Intervention (pp. 411-419). Springer, Cham.
152. Sepahvand, N. M., Hassner, T., Arnold, D. L., & Arbel, T. (2018, September). CNN Prediction of Future Disease Activity for Multiple Sclerosis Patients from Baseline MRI and Lesion Labels. In International MICCAI Brainlesion Workshop (pp. 57-69). Springer, Cham.
153. La Rosa, F., Fartaria, M. J., Kober, T., Richiardi, J., Granziera, C., Thiran, J. P., & Cuadra, M. B. (2018, September). Shallow vs deep learning architectures for white matter lesion segmentation in the early stages of multiple sclerosis. In International MICCAI Brainlesion Workshop (pp. 142-151). Springer, Cham.
154. Siar, H., & Teshnehlab, M. (2019, January). Diagnosing and classification tumors and MS simultaneous of magnetic resonance images using convolution neural network. In 2019 7th Iranian Joint Congress on Fuzzy and Intelligent Systems (CFIS) (pp. 1-4). IEEE.
155. Aslani, S., Dayan, M., Murino, V., & Sona, D. (2018, September). Deep 2D encoder-decoder convolutional neural network for multiple sclerosis lesion segmentation in brain MRI. In International MICCAI Brainlesion Workshop (pp. 132-141). Springer, Cham.
156. Salem, M., Valverde, S., Cabezas, M., Pareto, D., Oliver, A., Salvi, J., ... & Lladó, X. (2019). Multiple sclerosis lesion synthesis in MRI using an encoder-decoder U-NET. *IEEE Access*, 7, 25171-25184.
157. Narayana, P. A., Coronado, I., Robinson, M., Sujit, S. J., Datta, S., Sun, X., ... & Gabr, R. E. (2018, December). Multimodal MRI Segmentation of Brain Tissue and T2-Hyperintense White Matter Lesions in Multiple Sclerosis using Deep Convolutional Neural Networks and a Large Multi-center Image Database. In 2018 9th Cairo International Biomedical Engineering Conference (CIBEC) (pp. 13-16). IEEE.
158. Eitel, F., Albrecht, J. P., Paul, F., & Ritter, K. (2019). Harnessing spatial MRI normalization: patch individual filter layers for CNNs. *arXiv preprint arXiv:1911.06278*.
159. Afzal, H. R., Luo, S., Ramadan, S., Lechner-Scott, J., & Li, J. (2018, December). Automatic Prediction of the Conversion of Clinically Isolated Syndrome to Multiple Sclerosis Using Deep Learning. In Proceedings of the 2018 the 2nd International Conference on Video and Image Processing (pp. 231-235).
160. Kang, G., Hou, B., Ma, Y., Labeau, F., & Su, Z. (2020, May). Acu-Net: A 3D Attention Context U-Net for Multiple Sclerosis Lesion Segmentation. In ICASSP 2020-2020 IEEE International Conference on Acoustics, Speech and Signal Processing (ICASSP) (pp. 1384-1388). IEEE.
161. Yoo, Y., Tang, L. Y., Kim, S. H., Kim, H. J., Lee, L. E., Li, D. K., ... & Tam, R. (2017, September). Hierarchical multimodal fusion of deep-learned lesion and tissue integrity features in brain mris for distinguishing neuromyelitis optica from multiple sclerosis. In International Conference on Medical Image Computing and Computer-Assisted Intervention (pp. 480-488). Springer, Cham.
162. Tousignant, A., Lemaître, P., Precup, D., Arnold, D. L., & Arbel, T. (2019, May). Prediction of disease progression in multiple sclerosis patients using deep learning analysis of MRI data. In International Conference on Medical Imaging with Deep Learning (pp. 483-492).

163. Yoo, Y., Tang, L. W., Brosch, T., Li, D. K., Metz, L., Traboulsee, A., & Tam, R. (2016). Deep learning of brain lesion patterns for predicting future disease activity in patients with early symptoms of multiple sclerosis. In *Deep Learning and Data Labeling for Medical Applications* (pp. 86-94). Springer, Cham.
164. Gabr, R. E., Coronado, I., Robinson, M., Sujit, S. J., Datta, S., Sun, X., ... & Narayana, P. A. (2020). Brain and lesion segmentation in multiple sclerosis using fully convolutional neural networks: A large-scale study. *Multiple Sclerosis Journal*, 26(10), 1217-1226.
165. Birenbaum, A., & Greenspan, H. (2016). Longitudinal multiple sclerosis lesion segmentation using multi-view convolutional neural networks. In *Deep Learning and Data Labeling for Medical Applications* (pp. 58-67). Springer, Cham.
166. Karaca, Y., Cattani, C., & Moonis, M. (2017, July). Comparison of deep learning and support vector machine learning for subgroups of multiple sclerosis. In *International Conference on Computational Science and Its Applications* (pp. 142-153). Springer, Cham.
167. Fenneteau, A., Bourdon, P., Helbert, D., Fernandez-Maloigne, C., Habas, C., & Guillemin, R. (2020, January). Learning a CNN on multiple sclerosis lesion segmentation with self-supervision. In *3D Measurement and Data Processing, IS&T Electronic Imaging 2020 Symposium*.
168. Kazancli, E., Prchkovska, V., Rodrigues, P., Villoslada, P., & Igual, L. (2018). Multiple Sclerosis Lesion Segmentation using Improved Convolutional Neural Networks. In *VISIGRAPP (4: VISAPP)* (pp. 260-269).
169. Gros, C., De Leener, B., Badji, A., Maranzano, J., Eden, D., Dupont, S. M., ... & Ouellette, R. (2019). Automatic segmentation of the spinal cord and intramedullary multiple sclerosis lesions with convolutional neural networks. *Neuroimage*, 184, 901-915.
170. Gessert, N., Krüger, J., Opfer, R., Ostwaldt, A. C., Manogaran, P., Kitzler, H. H., ... & Schläfer, A. (2020). Multiple sclerosis lesion activity segmentation with attention-guided two-path CNNs. *Computerized Medical Imaging and Graphics*, 84, 101772.
171. McKinley, R., Wepfer, R., Aschwanden, F., Grunder, L., Muri, R., Rummel, C., ... & Chan, A. (2019). Simultaneous lesion and neuroanatomy segmentation in multiple sclerosis using deep neural networks. *arXiv preprint arXiv:1901.07419*.
172. Roy, S., Butman, J. A., Reich, D. S., Calabresi, P. A., & Pham, D. L. (2018). Multiple sclerosis lesion segmentation from brain MRI via fully convolutional neural networks. *arXiv preprint arXiv:1803.09172*.
173. Valverde, S., Salem, M., Cabezas, M., Pareto, D., Vilanova, J. C., Ramió-Torrentà, L., ... & Lladó, X. (2019). One-shot domain adaptation in multiple sclerosis lesion segmentation using convolutional neural networks. *NeuroImage: Clinical*, 21, 101638.
174. Brosch, T., Tang, L. Y., Yoo, Y., Li, D. K., Traboulsee, A., & Tam, R. (2016). Deep 3D convolutional encoder networks with shortcuts for multiscale feature integration applied to multiple sclerosis lesion segmentation. *IEEE transactions on medical imaging*, 35(5), 1229-1239.
175. Valverde, S., Cabezas, M., Roura, E., González-Villà, S., Pareto, D., Vilanova, J. C., ... & Lladó, X. (2017). Improving automated multiple sclerosis lesion segmentation with a cascaded 3D convolutional neural network approach. *NeuroImage*, 155, 159-168.
176. Zhang, Y. D., Pan, C., Sun, J., & Tang, C. (2018). Multiple sclerosis identification by convolutional neural network with dropout and parametric ReLU. *Journal of computational science*, 28, 1-10.
177. Yoo, Y., Tang, L. Y., Brosch, T., Li, D. K., Kolind, S., Vavasour, I., ... & Tam, R. C. (2018). Deep learning of joint myelin and T1w MRI features in normal-appearing brain tissue to distinguish between multiple sclerosis patients and healthy controls. *NeuroImage: Clinical*, 17, 169-178.
178. Yoo, Y., Tang, L. Y., Li, D. K., Metz, L., Kolind, S., Traboulsee, A. L., & Tam, R. C. (2019). Deep learning of brain lesion patterns and user-defined clinical and MRI features for predicting conversion to multiple sclerosis from clinically isolated syndrome. *Computer Methods in Biomechanics and Biomedical Engineering: Imaging & Visualization*, 7(3), 250-259.

179. Birenbaum, A., & Greenspan, H. (2017). Multi-view longitudinal CNN for multiple sclerosis lesion segmentation. *Engineering Applications of Artificial Intelligence*, 65, 111-118.
180. Zhang, C., Song, Y., Liu, S., Lill, S., Wang, C., Tang, Z., ... & Cai, W. (2018, December). MS-GAN: GAN-based semantic segmentation of multiple sclerosis lesions in brain magnetic resonance imaging. In *2018 Digital Image Computing: Techniques and Applications (DICTA)* (pp. 1-8). IEEE.
181. Wang, S. H., Tang, C., Sun, J., Yang, J., Huang, C., Phillips, P., & Zhang, Y. D. (2018). Multiple sclerosis identification by 14-layer convolutional neural network with batch normalization, dropout, and stochastic pooling. *Frontiers in neuroscience*, 12, 818.
182. Wei, W., Poirion, E., Bodini, B., Durrleman, S., Ayache, N., Stankoff, B., & Colliot, O. (2019). Predicting PET-derived demyelination from multimodal MRI using sketcher-refiner adversarial training for multiple sclerosis. *Medical image analysis*, 58, 101546.
183. Dewey, B. E., Zhao, C., Reinhold, J. C., Carass, A., Fitzgerald, K. C., Sotirchos, E. S., ... & van Zijl, P. C. (2019). DeepHarmony: a deep learning approach to contrast harmonization across scanner changes. *Magnetic resonance imaging*, 64, 160-170.
184. Aslani, S., Dayan, M., Storelli, L., Filippi, M., Murino, V., Rocca, M. A., & Sona, D. (2019). Multi-branch convolutional neural network for multiple sclerosis lesion segmentation. *NeuroImage*, 196, 1-15.
185. Wei, W., Poirion, E., Bodini, B., Durrleman, S., Ayache, N., Stankoff, B., & Colliot, O. (2018, September). Learning myelin content in multiple sclerosis from multimodal MRI through adversarial training. In *International Conference on Medical Image Computing and Computer-Assisted Intervention* (pp. 514-522). Springer, Cham.
186. Marzullo, A., Kocevar, G., Stamile, C., Durand-Dubief, F., Terracina, G., Calimeri, F., & Sappey-Mariniér, D. (2019). Classification of multiple sclerosis clinical profiles via graph convolutional neural networks. *Frontiers in neuroscience*, 13, 594.
187. Dai, Y., & Zhuang, P. (2019). Compressed sensing MRI via a multi-scale dilated residual convolution network. *Magnetic resonance imaging*, 63, 93-104.
188. Eitel, F., Soehler, E., Bellmann-Strobl, J., Brandt, A. U., Ruprecht, K., Giess, R. M., ... & Scheel, M. (2019). Uncovering convolutional neural network decisions for diagnosing multiple sclerosis on conventional MRI using layer-wise relevance propagation. *NeuroImage: Clinical*, 24, 102003.
189. Hashemi, S. R., Salehi, S. S. M., Erdogmus, D., Prabhu, S. P., Warfield, S. K., & Gholipour, A. (2018). Asymmetric loss functions and deep densely-connected networks for highly-imbalanced medical image segmentation: Application to multiple sclerosis lesion detection. *IEEE Access*, 7, 1721-1735.
190. Alijamaat, A., NikravanShalmani, A., & Bayat, P. (2020). Multiple sclerosis identification in brain MRI images using wavelet convolutional neural networks. *International Journal of Imaging Systems and Technology*.
191. McKinley, R., Gundersen, T., Wagner, F., Chan, A., Wiest, R., & Reyes, M. (2016). Nbla-net: a deep dag-like convolutional architecture for biomedical image segmentation: application to white-matter lesion segmentation in multiple sclerosis. *MSSEG Challenge Proceedings: Multiple Sclerosis Lesions Segmentation Challenge Using a Data Management and Processing Infrastructure*, 37.
192. Valverde, S., Cabezas, M., Roura, E., González-Villa, S., Salvi, J., Oliver, A., & Lladó, X. (2016). Multiple sclerosis lesion detection and segmentation using a convolutional neural network of 3D patches. *MSSEG Challenge Proceedings: Multiple Sclerosis Lesions Segmentation Challenge Using a Data Management and Processing Infrastructure*, 75.
193. Calimeri, F., Marzullo, A., Stamile, C., & Terracina, G. (2018, April). Graph based neural networks for automatic classification of multiple sclerosis clinical courses. In *ESANN*.
194. Sander, L., Pezold, S., Andermatt, S., Amann, M., Meier, D., Wendebourg, M. J., ... & Kappos, L. (2019). Accurate, rapid and reliable, fully automated MRI brainstem segmentation for application in multiple sclerosis and neurodegenerative diseases. *Human brain mapping*, 40(14), 4091-4104.

195. Jenkinson, M., Beckmann, C. F., Behrens, T. E., Woolrich, M. W., & Smith, S. M. (2012). Fsl. *Neuroimage*, 62(2), 782-790.
196. Fischl, B. (2012). FreeSurfer. *Neuroimage*, 62(2), 774-781.
197. Ashburner, J. (2009). Computational anatomy with the SPM software. *Magnetic resonance imaging*, 27(8), 1163-1174.
198. Zhong, G., Wang, L. N., Ling, X., & Dong, J. (2016). An overview on data representation learning: From traditional feature learning to recent deep learning. *The Journal of Finance and Data Science*, 2(4), 265-278.
199. Yalçın, O. G. (2021). Deep Learning and Neural Networks Overview. In *Applied Neural Networks with TensorFlow 2* (pp. 57-80). Apress, Berkeley, CA.
200. Aggarwal, M., & Murty, M. N. (2021). Deep Learning. In *Machine Learning in Social Networks* (pp. 35-66). Springer, Singapore.
201. Mainero, C., Caramia, F., Pozzilli, C., Pisani, A., Pestalozza, I., Borriello, G., ... & Pantano, P. (2004). fMRI evidence of brain reorganization during attention and memory tasks in multiple sclerosis. *Neuroimage*, 21(3), 858-867.
202. Dobryakova, E., Rocca, M. A., Valsasina, P., Ghezzi, A., Colombo, B., Martinelli, V., ... & Filippi, M. (2016). Abnormalities of the executive control network in multiple sclerosis phenotypes: An fMRI effective connectivity study. *Human brain mapping*, 37(6), 2293-2304.
203. Fleischer, V., Muthuraman, M., Anwar, A. R., Gonzalez-Escamilla, G., Radetz, A., Gracien, R. M., ... & Groppa, S. (2020). Continuous reorganization of cortical information flow in multiple sclerosis: A longitudinal fMRI effective connectivity study. *Scientific reports*, 10(1), 1-11.
204. Genova, H. M., Rajagopalan, V., DeLuca, J., Das, A., Binder, A., Arjunan, A., ... & Wylie, G. (2013). Examination of cognitive fatigue in multiple sclerosis using functional magnetic resonance imaging and diffusion tensor imaging. *PloS one*, 8(11), e78811.
205. Eijlers, A. J., Wink, A. M., Meijer, K. A., Douw, L., Geurts, J. J., & Schoonheim, M. M. (2019). Reduced network dynamics on functional MRI signals cognitive impairment in multiple sclerosis. *Radiology*, 292(2), 449-457.
206. Striano, P., Orefice, G., Morra, V. B., Boccella, P., Sarappa, C., Lanzillo, R., ... & Striano, S. (2003). Epileptic seizures in multiple sclerosis: clinical and EEG correlations. *Neurological Sciences*, 24(5), 322-328.
207. Keune, P. M., Hansen, S., Weber, E., Zapf, F., Habich, J., Muenssinger, J., ... & Oschmann, P. (2017). Exploring resting-state EEG brain oscillatory activity in relation to cognitive functioning in multiple sclerosis. *Clinical Neurophysiology*, 128(9), 1746-1754.
208. Barratt, E. L., Tewarie, P. K., Clarke, M. A., Hall, E. L., Gowland, P. A., Morris, P. G., ... & Brookes, M. J. (2017). Abnormal task driven neural oscillations in multiple sclerosis: A visuomotor MEG study. *Human brain mapping*, 38(5), 2441-2453.
209. Van Schependom, J., Vidaurre, D., Costers, L., Sjøgård, M., Sima, D. M., Smeets, D., ... & Nagels, G. (2021). Increased brain atrophy and lesion load is associated with stronger lower alpha MEG power in multiple sclerosis patients. *NeuroImage: Clinical*, 30, 102632.
210. Saleh, S., Sandroff, B. M., Vitiello, T., Owoeye, O., Hoxha, A., Hake, P., ... & DeLuca, J. (2018). The role of premotor areas in dual tasking in healthy controls and persons with multiple sclerosis: An fNIRS imaging study. *Frontiers in behavioral neuroscience*, 12, 296.
211. Kiiski, H., Jollans, L., Donnchadha, S. Ó., Nolan, H., Lonergan, R., Kelly, S., ... & Whelan, R. (2018). Machine learning EEG to predict cognitive functioning and processing speed over a 2-year period in multiple sclerosis patients and controls. *Brain topography*, 31(3), 346-363.
212. Karaca, B. K., Akşahin, M. F., & Öcal, R. (2021). Detection of multiple sclerosis from photic stimulation EEG signals. *Biomedical Signal Processing and Control*, 67, 102571.

213. Ahmadi, A., Davoudi, S., & Daliri, M. R. (2019). Computer Aided Diagnosis System for multiple sclerosis disease based on phase to amplitude coupling in covert visual attention. *Computer methods and programs in biomedicine*, 169, 9-18.
214. de Lange, A. M. G., Anatürk, M., Suri, S., Kaufmann, T., Cole, J. H., Griffanti, L., ... & Ebmeier, K. P. (2020). Multimodal brain-age prediction and cardiovascular risk: The Whitehall II MRI sub-study. *NeuroImage*, 222, 117292.
215. Bricq, S., Collet, C., & Arnsperger, J. P. (2008). Unifying framework for multimodal brain MRI segmentation based on Hidden Markov Chains. *Medical image analysis*, 12(6), 639-652.
216. Tomić, A., Agosta, F., Sarasso, E., Svetel, M., Kresojević, N., Fontana, A., ... & Filippi, M. (2021). Brain Structural Changes in Focal Dystonia—What About Task Specificity? A Multimodal MRI Study. *Movement Disorders*, 36(1), 196-205.
217. Gasparini, E., Benuzzi, F., Pugnaghi, M., Ariatti, A., Sola, P., Nichelli, P., & Meletti, S. (2010). Focal sensory-motor status epilepticus in multiple sclerosis due to a new cortical lesion. An EEG–fMRI co-registration study. *Seizure*, 19(8), 525-528.
218. Stickland, R., Allen, M., Magazzini, L., Singh, K. D., Wise, R. G., & Tomassini, V. (2019). Neurovascular coupling during visual stimulation in multiple sclerosis: a MEG-fMRI study. *Neuroscience*, 403, 54-69.
219. Van Leemput, K., Maes, F., Vandermeulen, D., Colchester, A., & Suetens, P. (2001). Automated segmentation of multiple sclerosis lesions by model outlier detection. *IEEE transactions on medical imaging*, 20(8), 677-688.
220. Leray, E., Moreau, T., Fromont, A., & Edan, G. (2016). Epidemiology of multiple sclerosis. *Revue neurologique*, 172(1), 3-13.
221. Rietberg, M. B., Brooks, D., Uitdehaag, B. M., & Kwakkel, G. (2005). Exercise therapy for multiple sclerosis. *Cochrane database of systematic reviews*, (1).
222. Poser, S., Kurtzke, J. F., Poser, W., & Schlaf, G. (1989). Survival in multiple sclerosis. *Journal of clinical epidemiology*, 42(2), 159-168.
223. Shrawan, R., & Gupta, A. (2021). Classification of Pituitary Tumor and Multiple Sclerosis Brain Lesions through Convolutional Neural Networks. In *IOP Conference Series: Materials Science and Engineering* (Vol. 1049, No. 1, p. 012014). IOP Publishing.
224. Hagiwara, A., Otsuka, Y., Hori, M., Tachibana, Y., Yokoyama, K., Fujita, S., ... & Aoki, S. (2019). Improving the quality of synthetic FLAIR images with deep learning using a conditional generative adversarial network for pixel-by-pixel image translation. *American Journal of Neuroradiology*, 40(2), 224-230.
225. Afzal, H. M., Luo, S., Ramadan, S., Lechner-Scott, J., Amin, M. R., Li, J., & Afzal, M. K. (2021). Automatic and Robust Segmentation of Multiple Sclerosis Lesions with Convolutional Neural Networks. *CMC-COMPUTERS MATERIALS & CONTINUA*, 66(1), 977-991.
226. Vogelsanger, C., & Federau, C. (2021). Latent Space Analysis of VAE and Intro-VAE applied to 3-dimensional MR Brain Volumes of Multiple Sclerosis, Leukoencephalopathy, and Healthy Patients. *arXiv preprint arXiv:2101.06772*.
227. McKinley, R., Wepfer, R., Aschwanden, F., Grunder, L., Muri, R., Rummel, C., ... & Wiest, R. (2021). Simultaneous lesion and brain segmentation in multiple sclerosis using deep neural networks. *Scientific reports*, 11(1), 1-11.
228. Singh, N. K., & Raza, K. (2021). Medical Image Generation Using Generative Adversarial Networks: A Review. *Health Informatics: A Computational Perspective in Healthcare*, 77-96.
229. Ghassemi, N., Shoeibi, A., Khodatars, M., Heras, J., Rahimi, A., Zare, A., ... & Gorriz, J. M. (2021). Automatic Diagnosis of COVID-19 from CT Images using CycleGAN and Transfer Learning. *arXiv preprint arXiv:2104.11949*.

230. Gui, J., Sun, Z., Wen, Y., Tao, D., & Ye, J. (2020). A review on generative adversarial networks: Algorithms, theory, and applications. *arXiv preprint arXiv:2001.06937*.
231. Zhang, S., Tong, H., Xu, J., & Maciejewski, R. (2019). Graph convolutional networks: a comprehensive review. *Computational Social Networks*, 6(1), 1-23.
232. Kim, J., Hong, Y., Chen, G., Lin, W., Yap, P. T., & Shen, D. (2019, October). Graph-based deep learning for prediction of longitudinal infant diffusion MRI data. In *International Conference on Medical Image Computing and Computer-Assisted Intervention* (pp. 133-141). Springer, Cham.
233. Wang, W., Zheng, V. W., Yu, H., & Miao, C. (2019). A survey of zero-shot learning: Settings, methods, and applications. *ACM Transactions on Intelligent Systems and Technology (TIST)*, 10(2), 1-37.
234. Socher, R., Ganjoo, M., Sridhar, H., Bastani, O., Manning, C. D., & Ng, A. Y. (2013). Zero-shot learning through cross-modal transfer. *arXiv preprint arXiv:1301.3666*.
235. Rezaei, M., & Shahidi, M. (2020). Zero-shot learning and its applications from autonomous vehicles to covid-19 diagnosis: A review. *Intelligence-based medicine*, 100005.
236. Butepage, J., Black, M. J., Kragic, D., & Kjellstrom, H. (2017). Deep representation learning for human motion prediction and classification. In *Proceedings of the IEEE conference on computer vision and pattern recognition* (pp. 6158-6166).
237. Qi, J., & Tejedor, J. (2016, March). Deep multi-view representation learning for multi-modal features of the schizophrenia and schizo-affective disorder. In *2016 IEEE International Conference on Acoustics, Speech and Signal Processing (ICASSP)* (pp. 952-956). IEEE.